

MIEMBRO SUPERIOR

2009

FUNCIONES:

**Manipulación
Prensión**



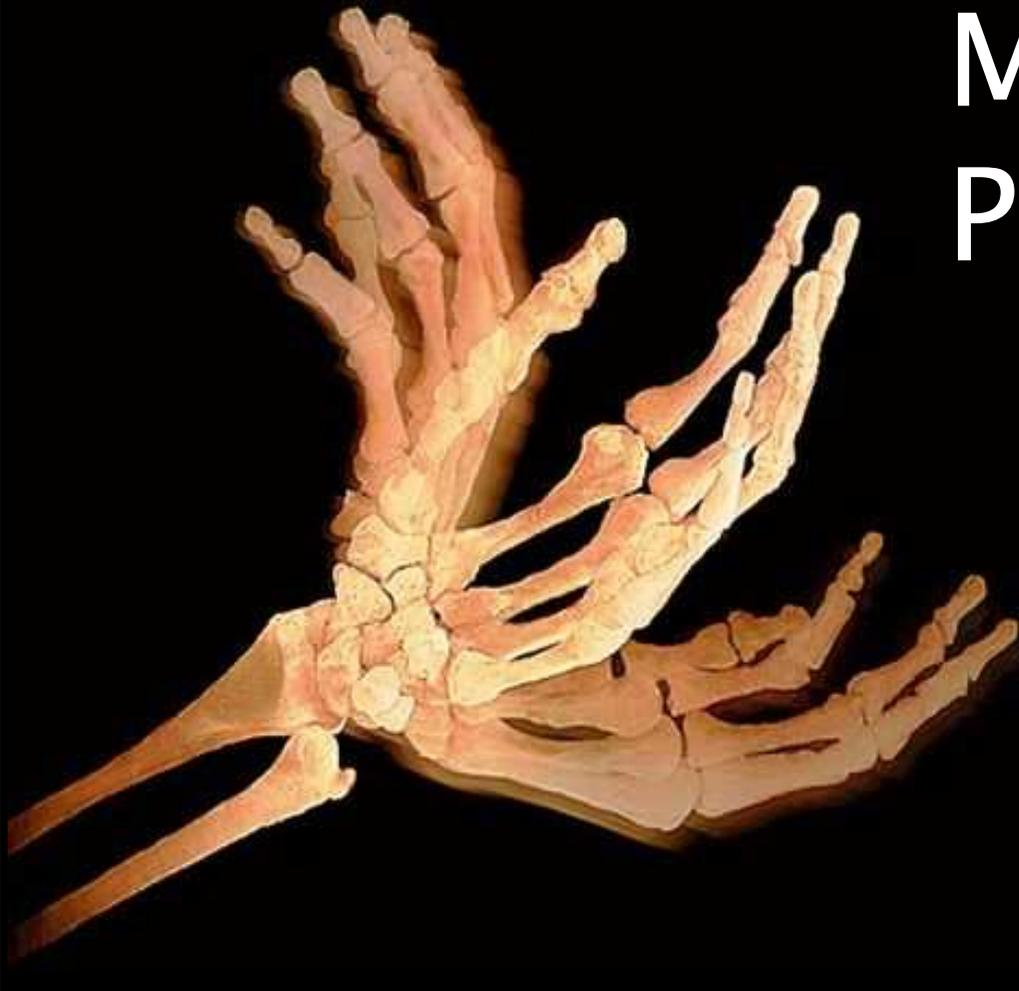

MOVIMIENTOS



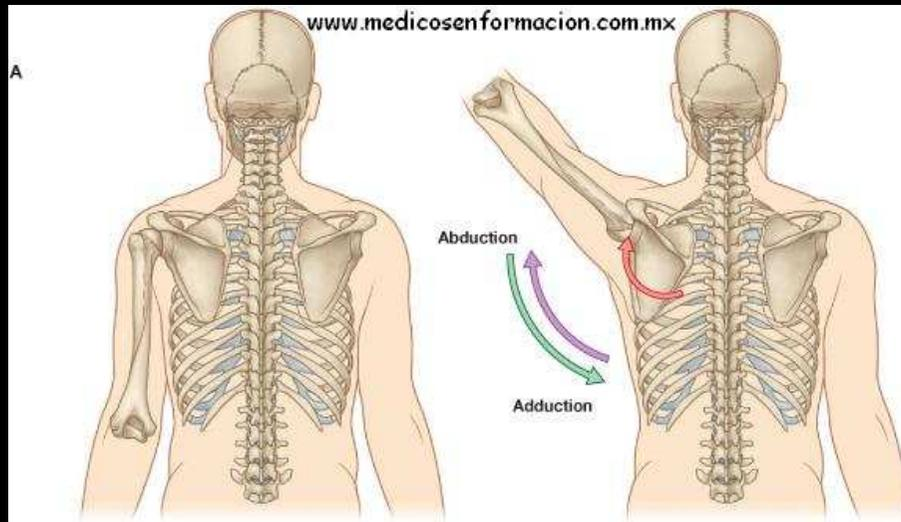

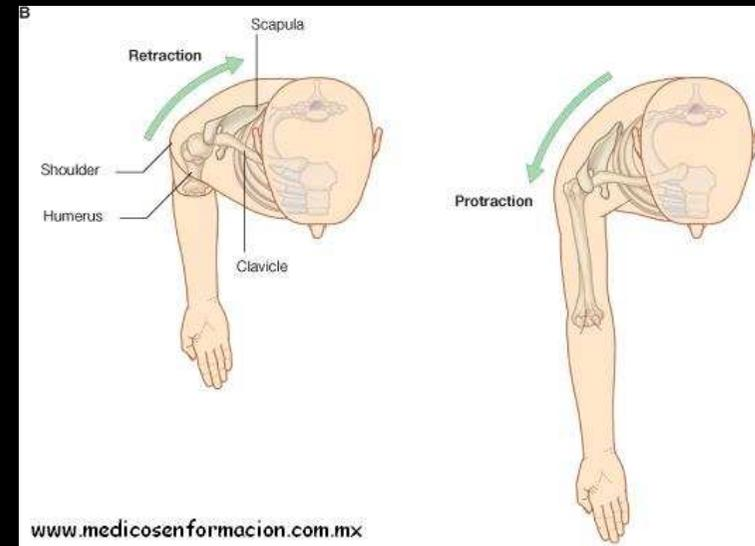

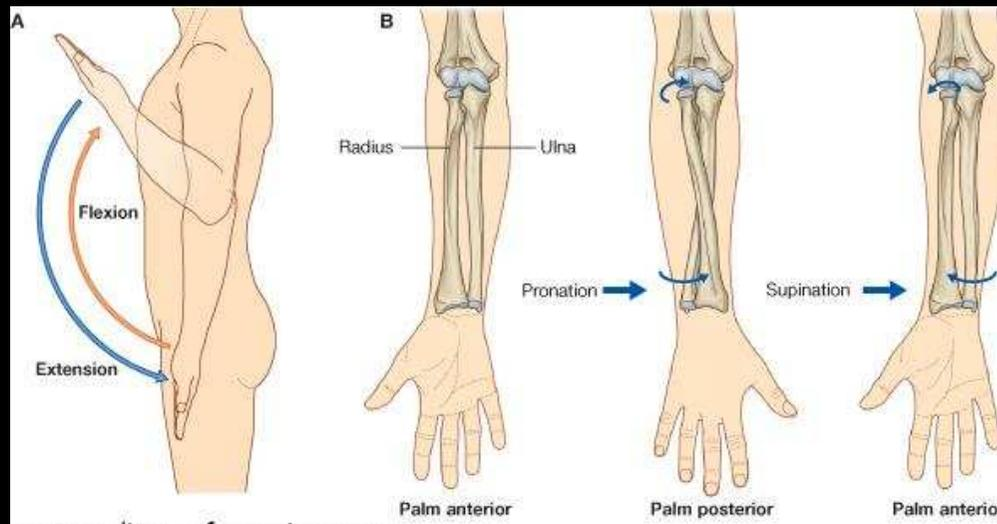

MOVIMIENTOS



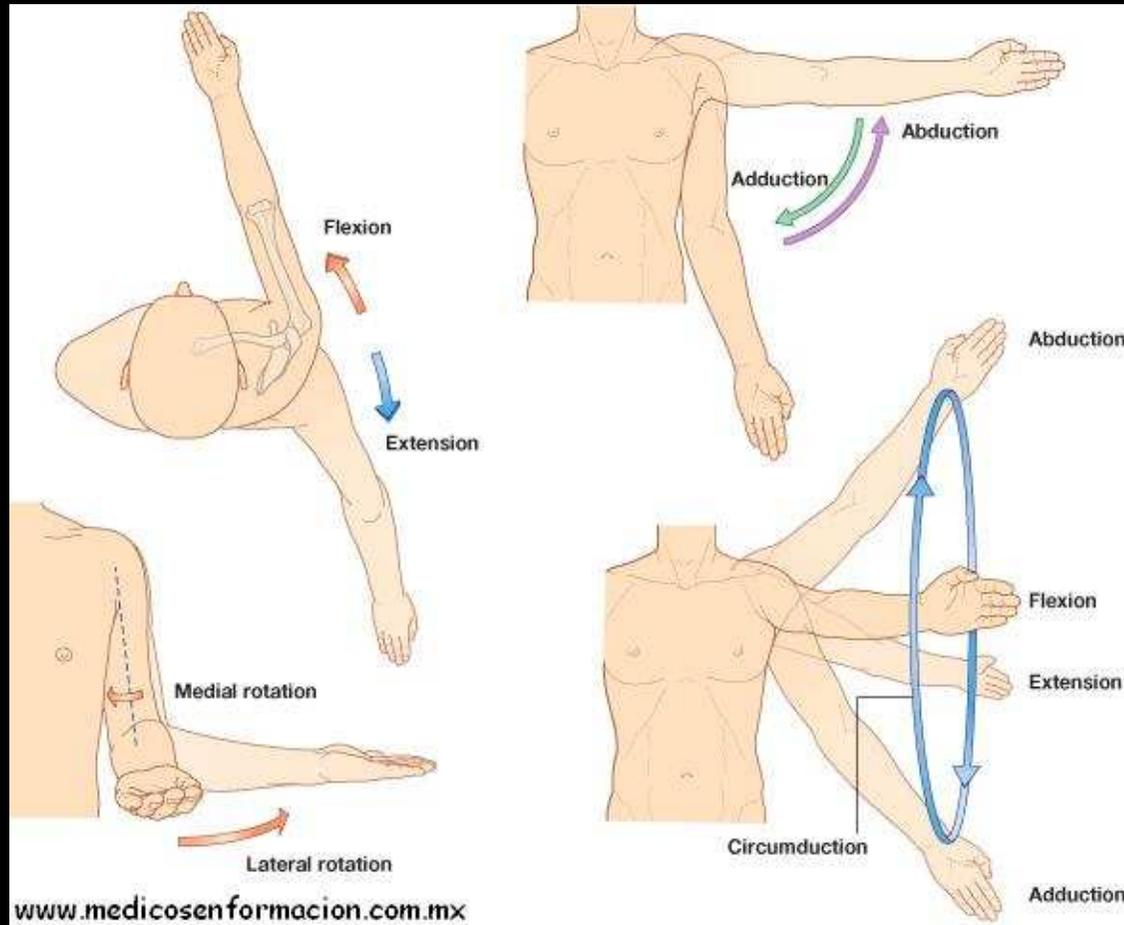

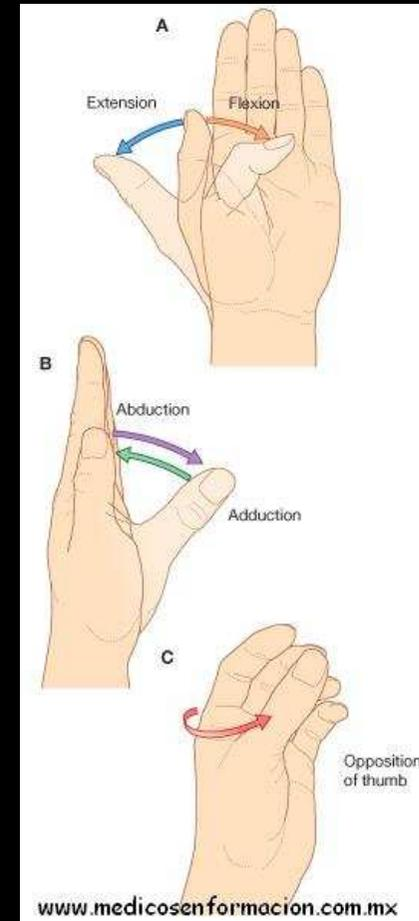

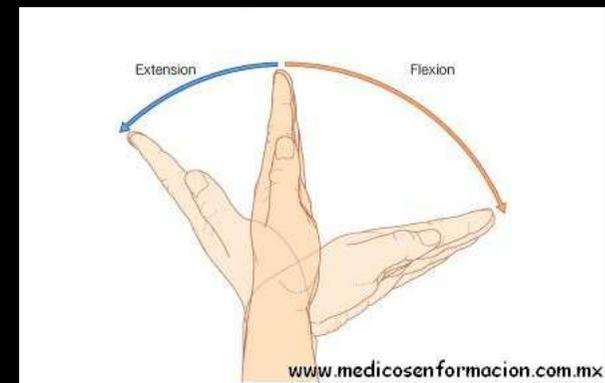

CINTURA ESCAPULAR



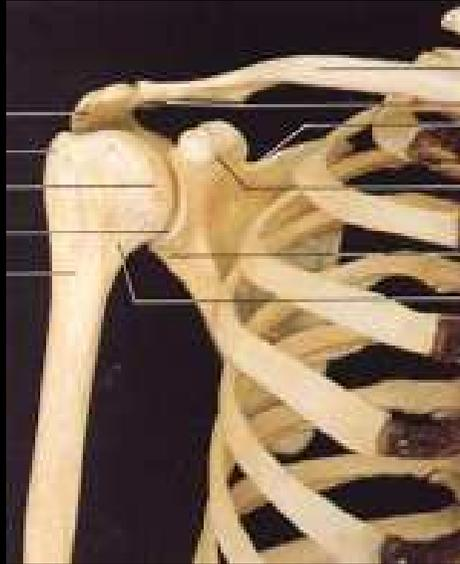

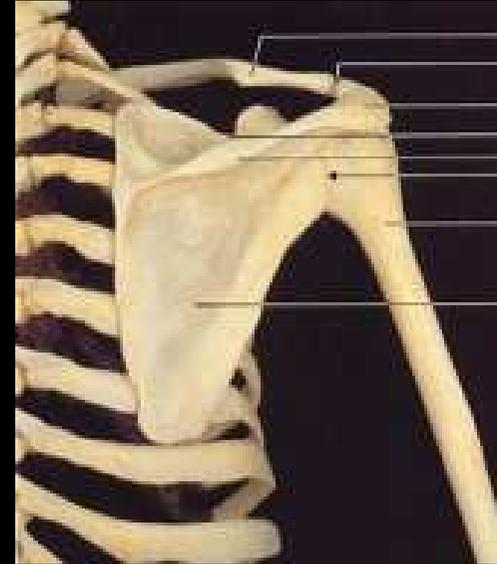

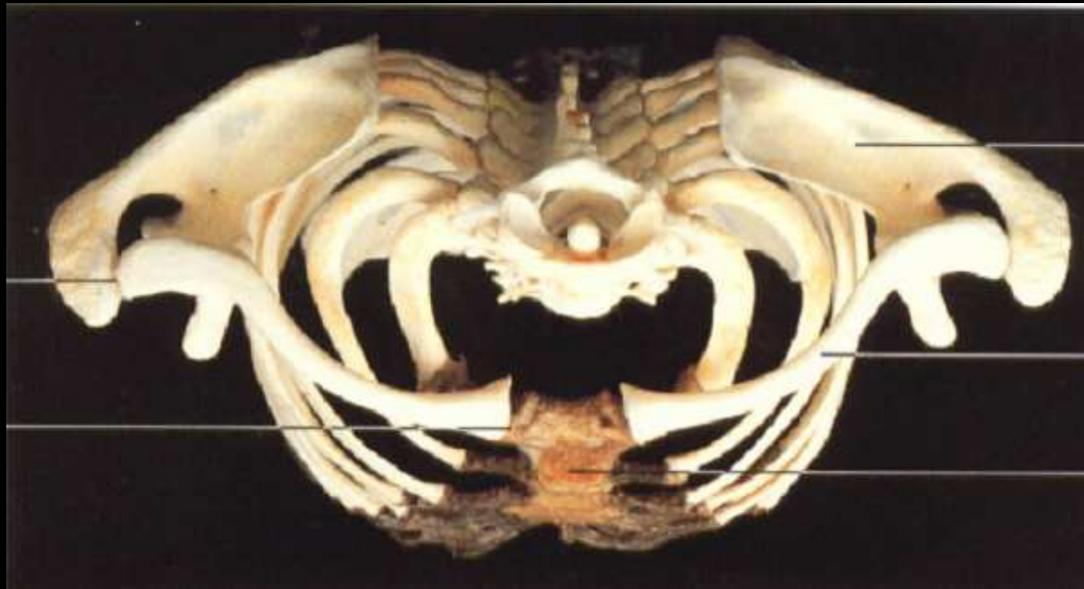

CINTURA ESCAPULAR

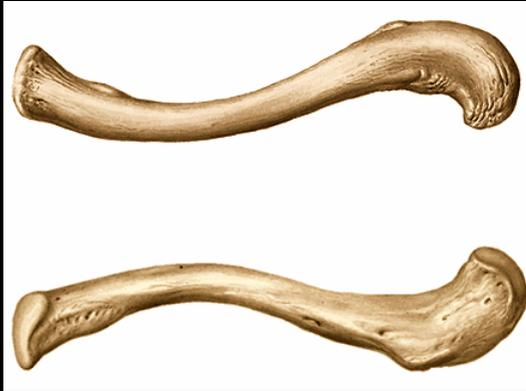

CLAVÍCULA

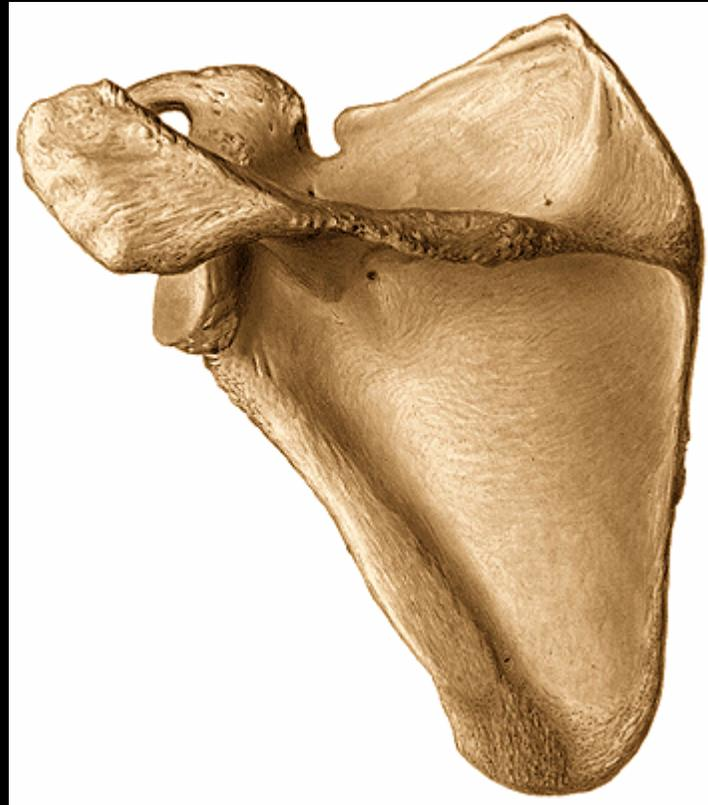

**ESCÁPULA u
OMÓPLATO**

CLAVÍCULA



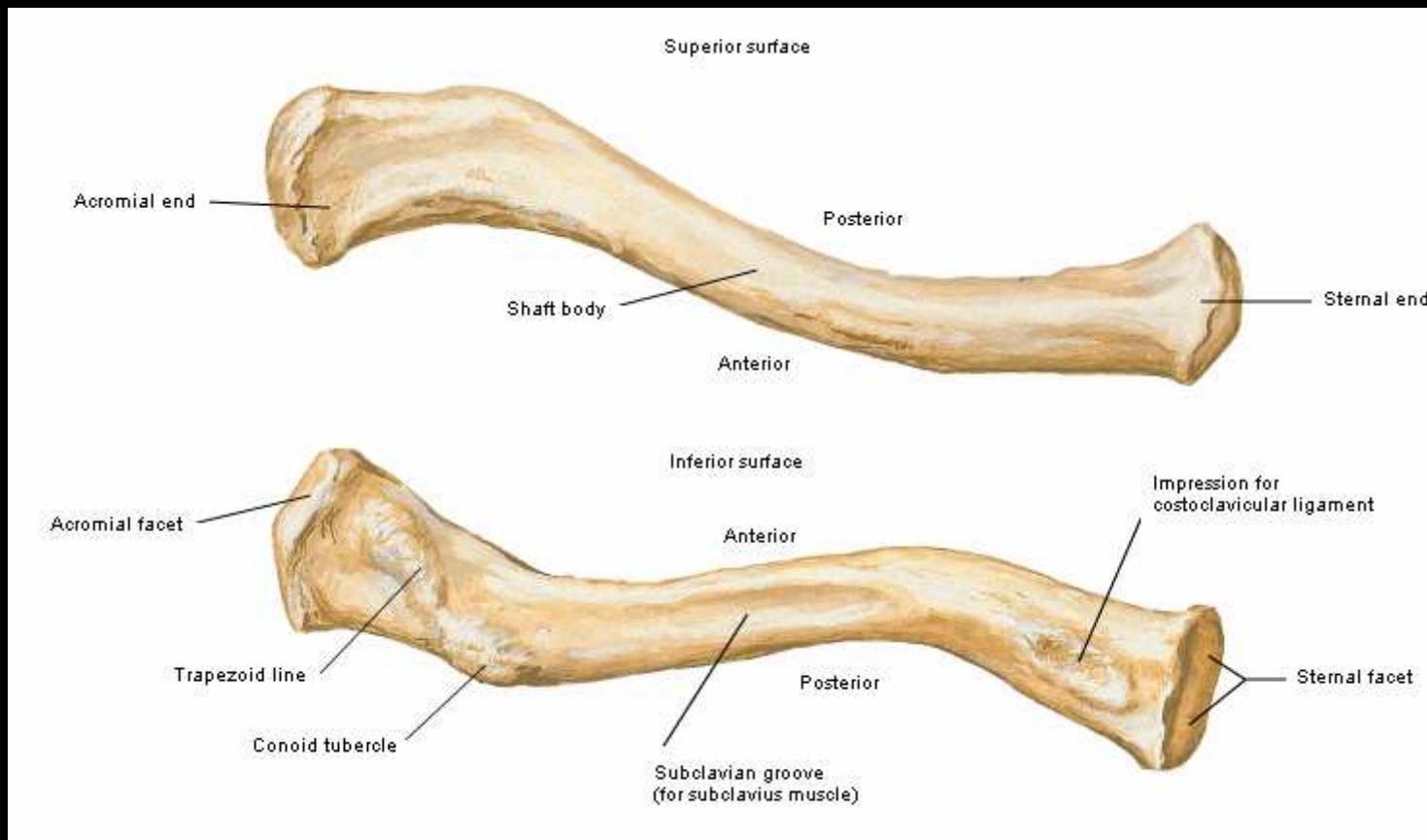

ESCÁPULA. Cara anterior

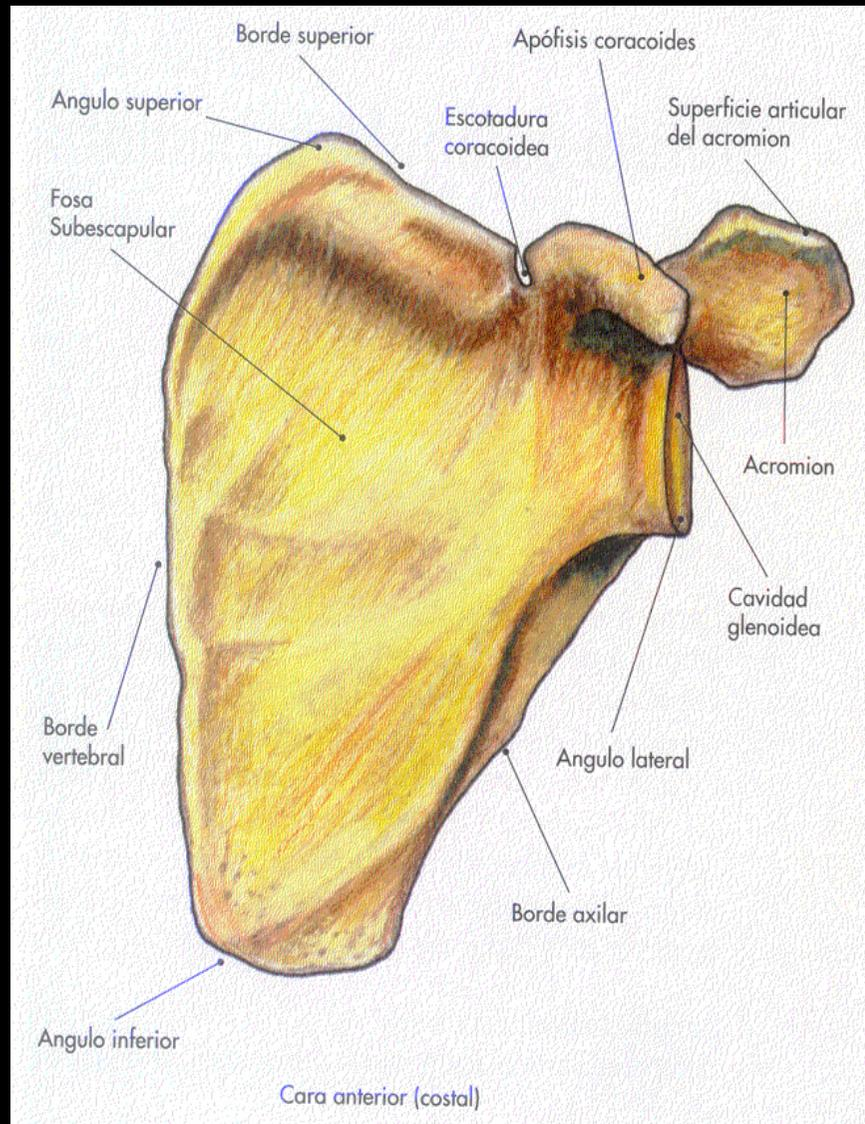

ESCÁPULA. Cara posterior



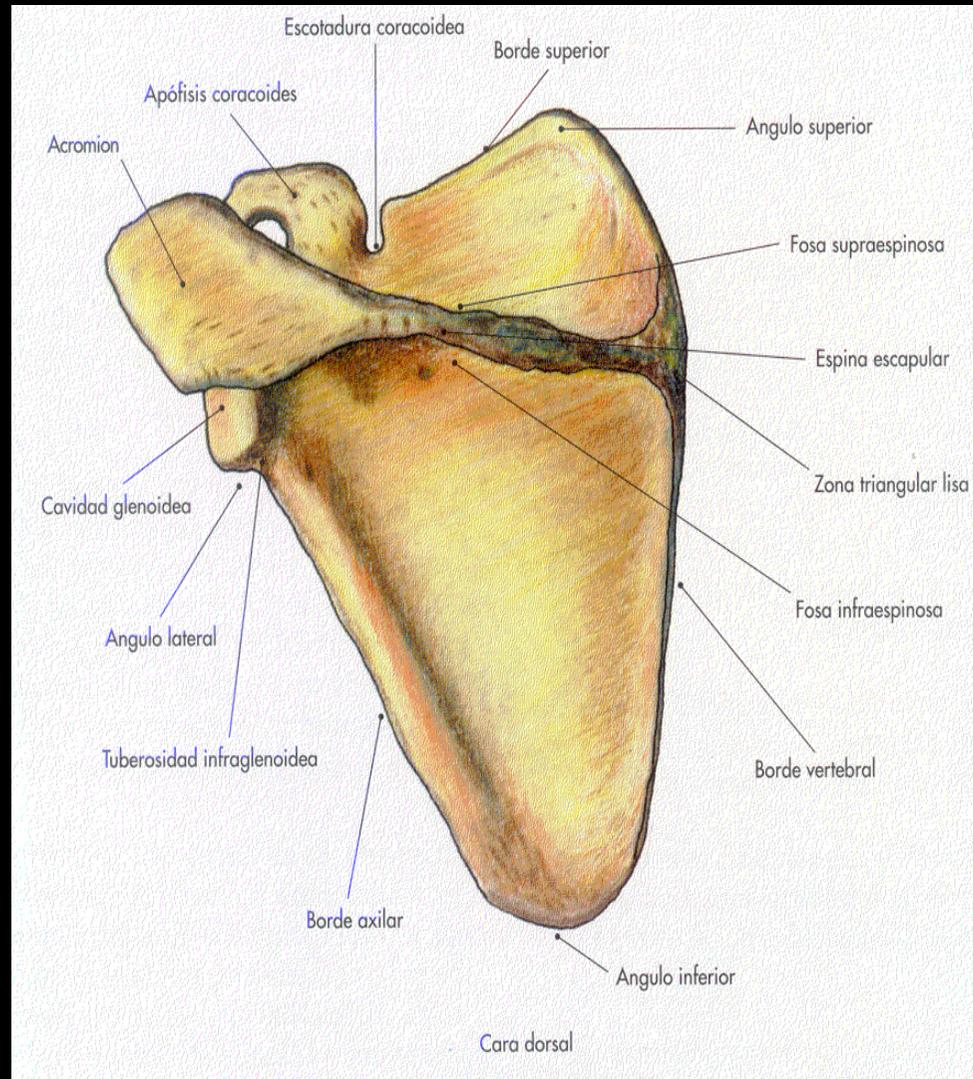

ESCÁPULA

CARA LATERAL



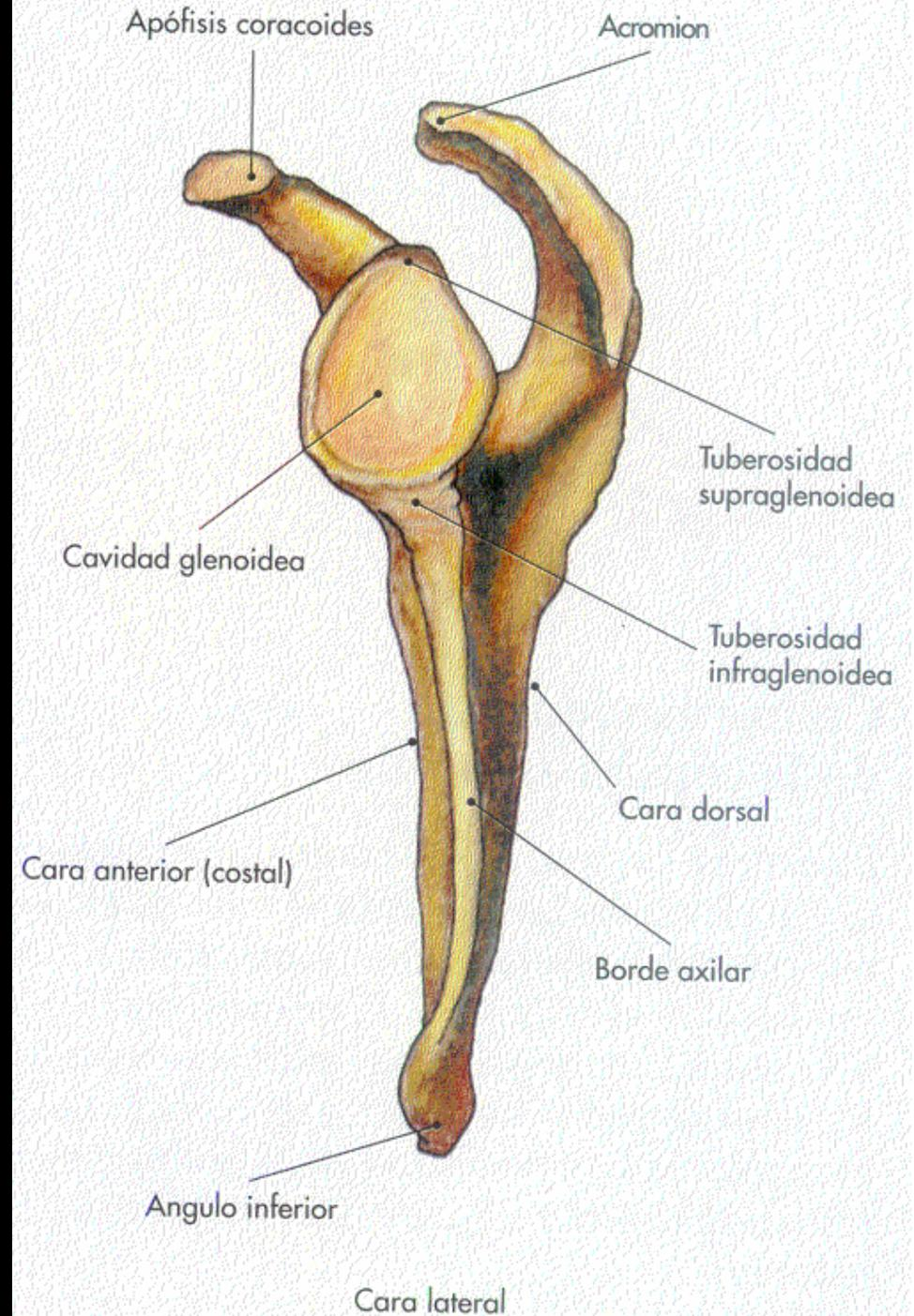

ESQUELETO DE BRAZO Y ANTEBRAZO



HÚMERO



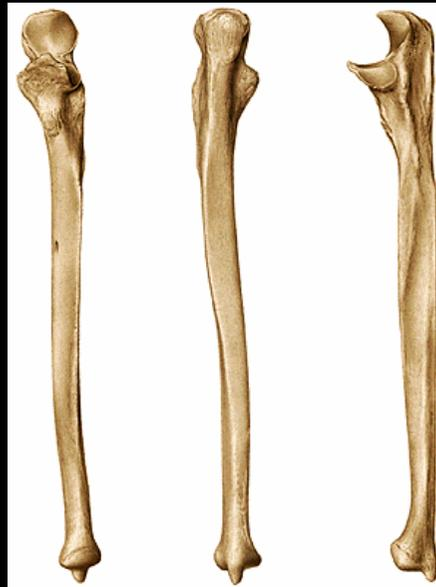

CÚBITO



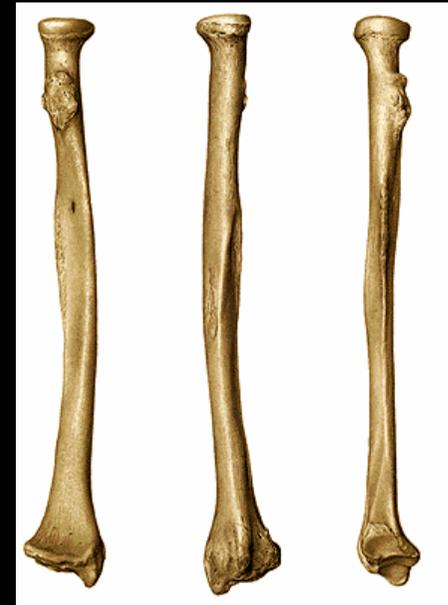

RADIO

HUMERO

EPÍFISIS PROXIMAL Y DIÁFISIS



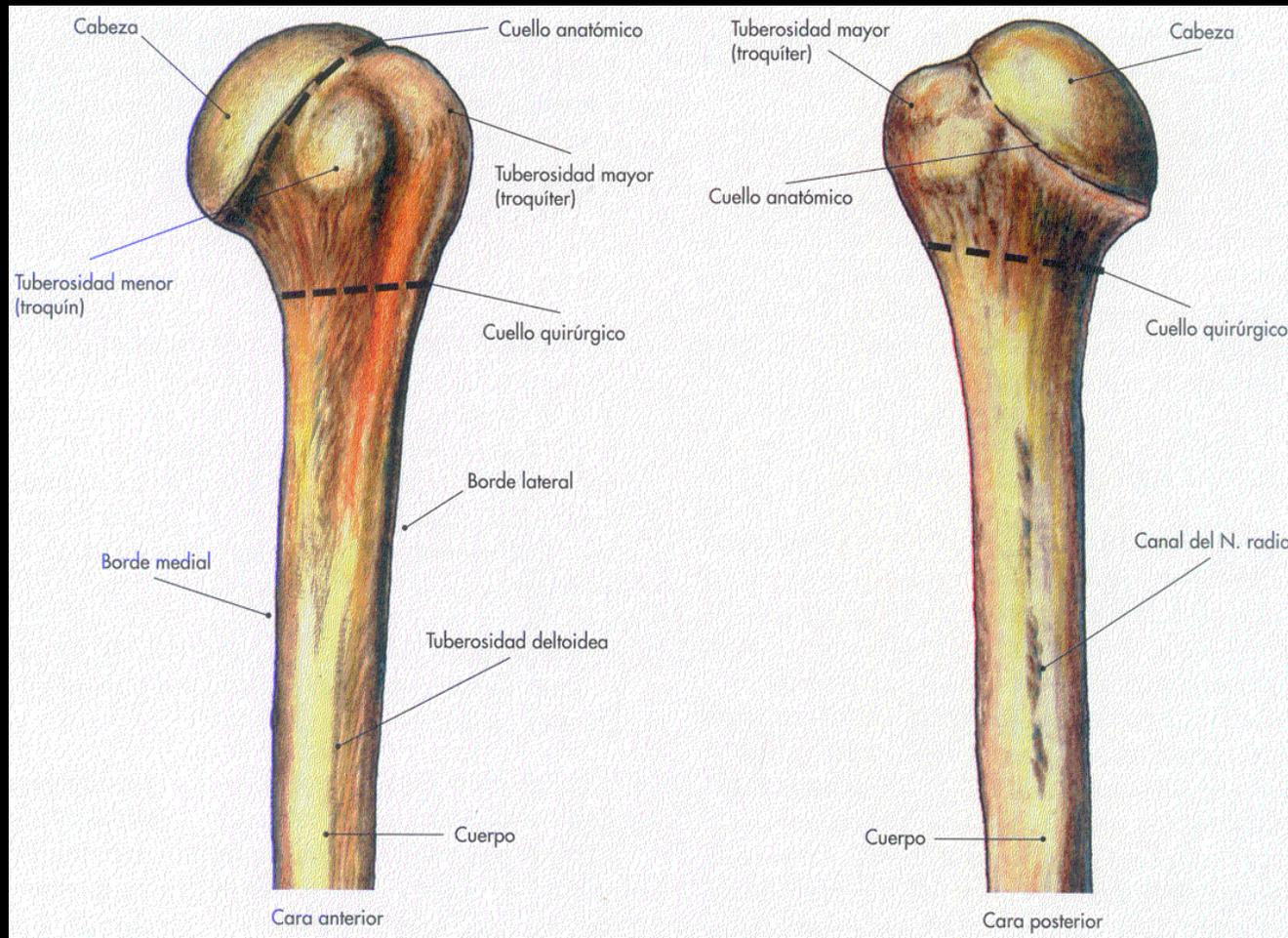

DIÁFISIS Y EPÍFISIS DISTAL



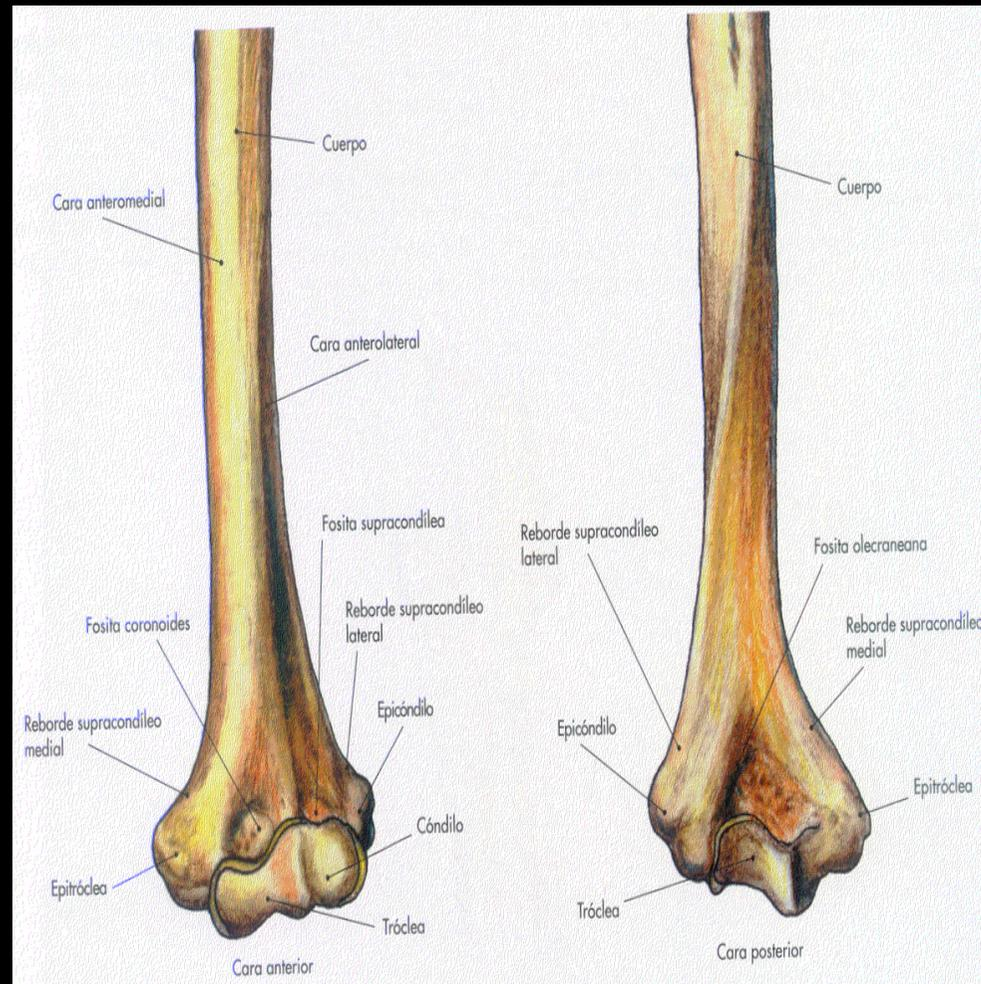

CÚBITO

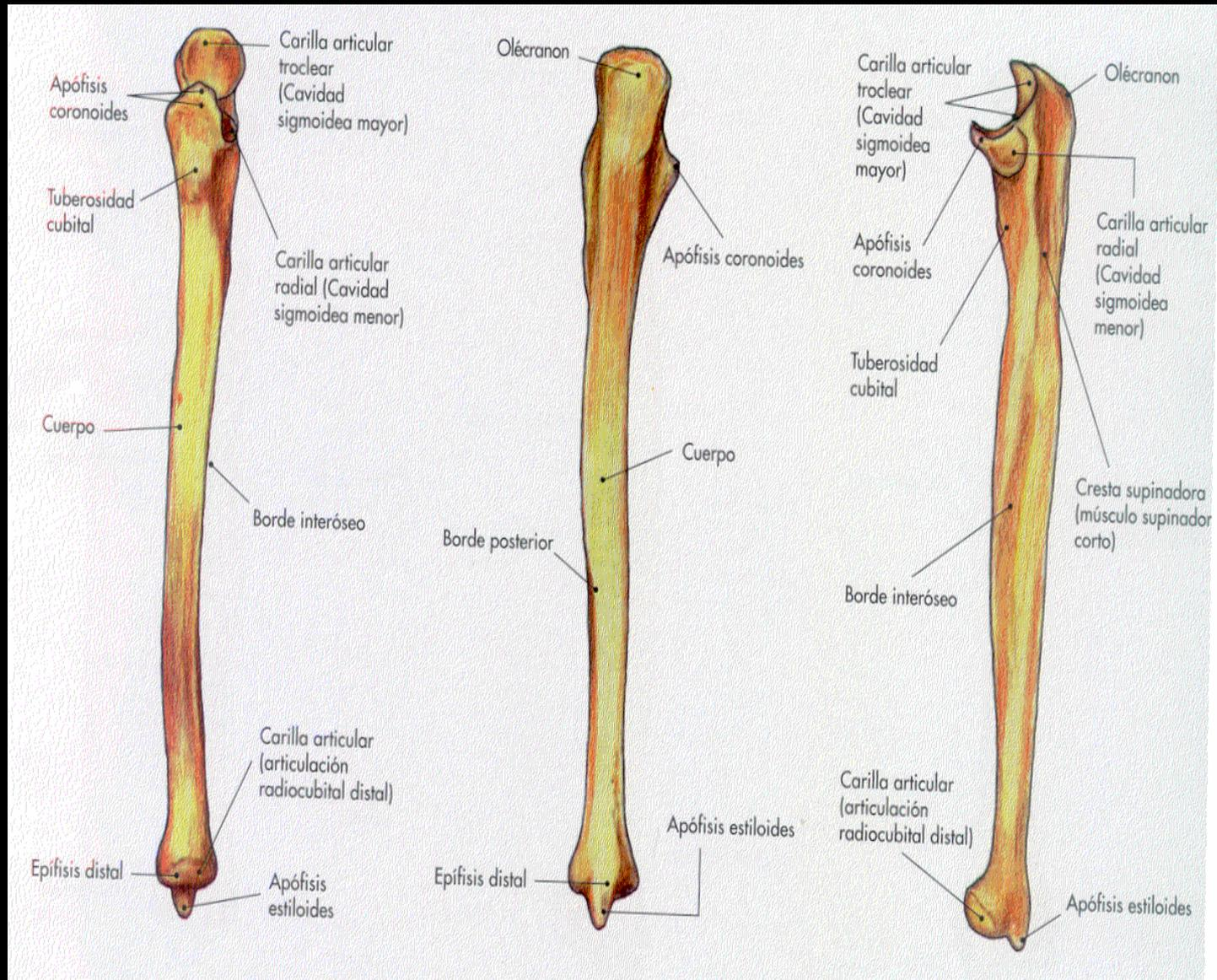

ANTERIOR

POSTERIOR

LATERAL

RADIO

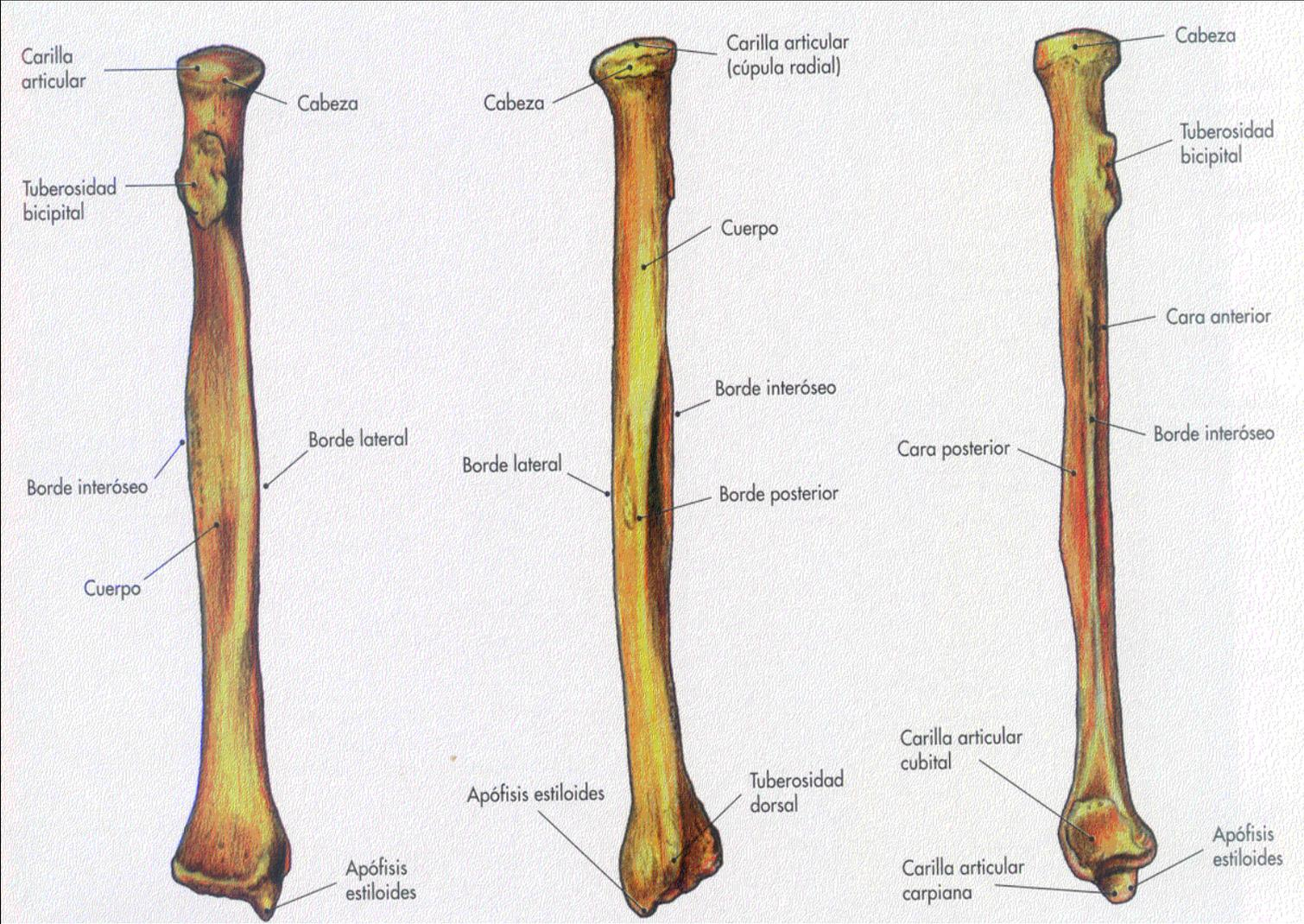

ANTERIOR

POSTERIOR

MEDIAL

MANO



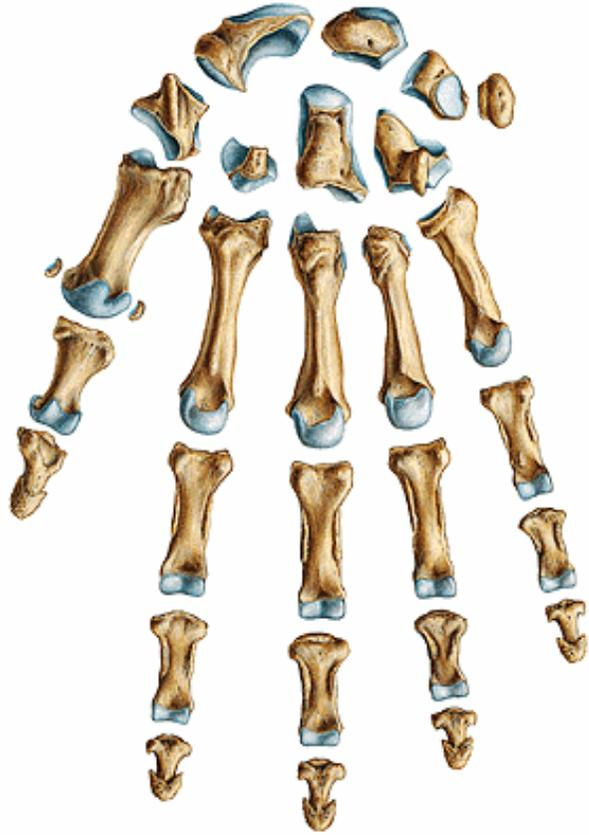

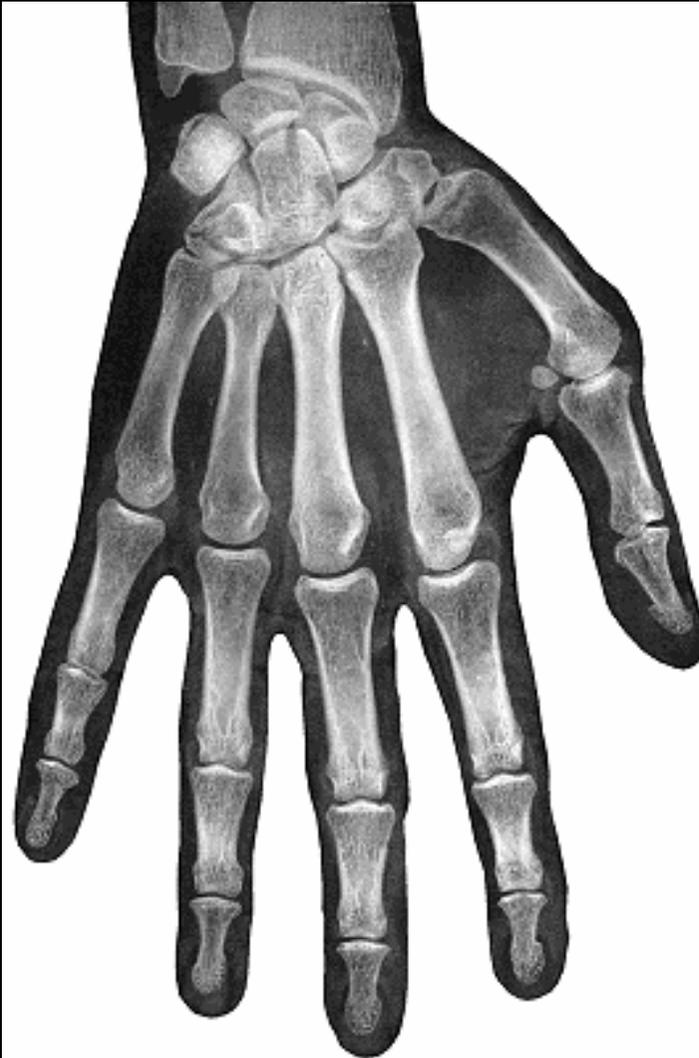

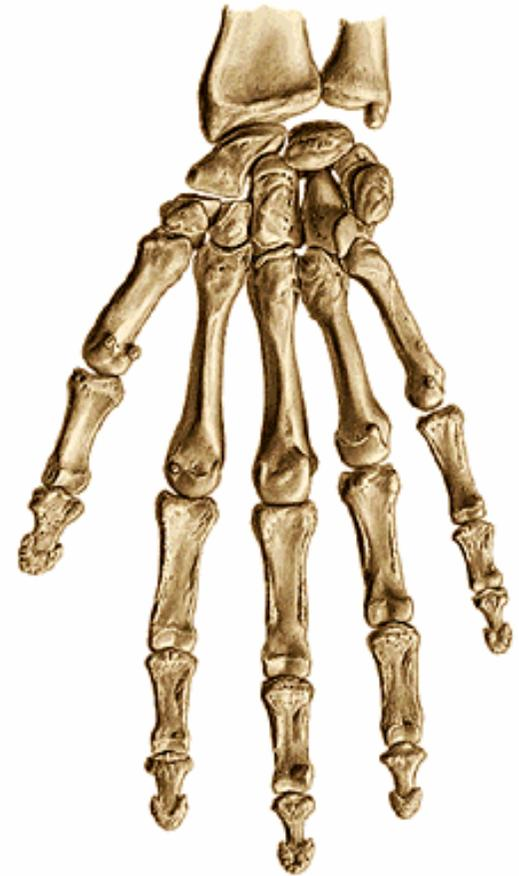

CARPO

MANO IZQUIERDA



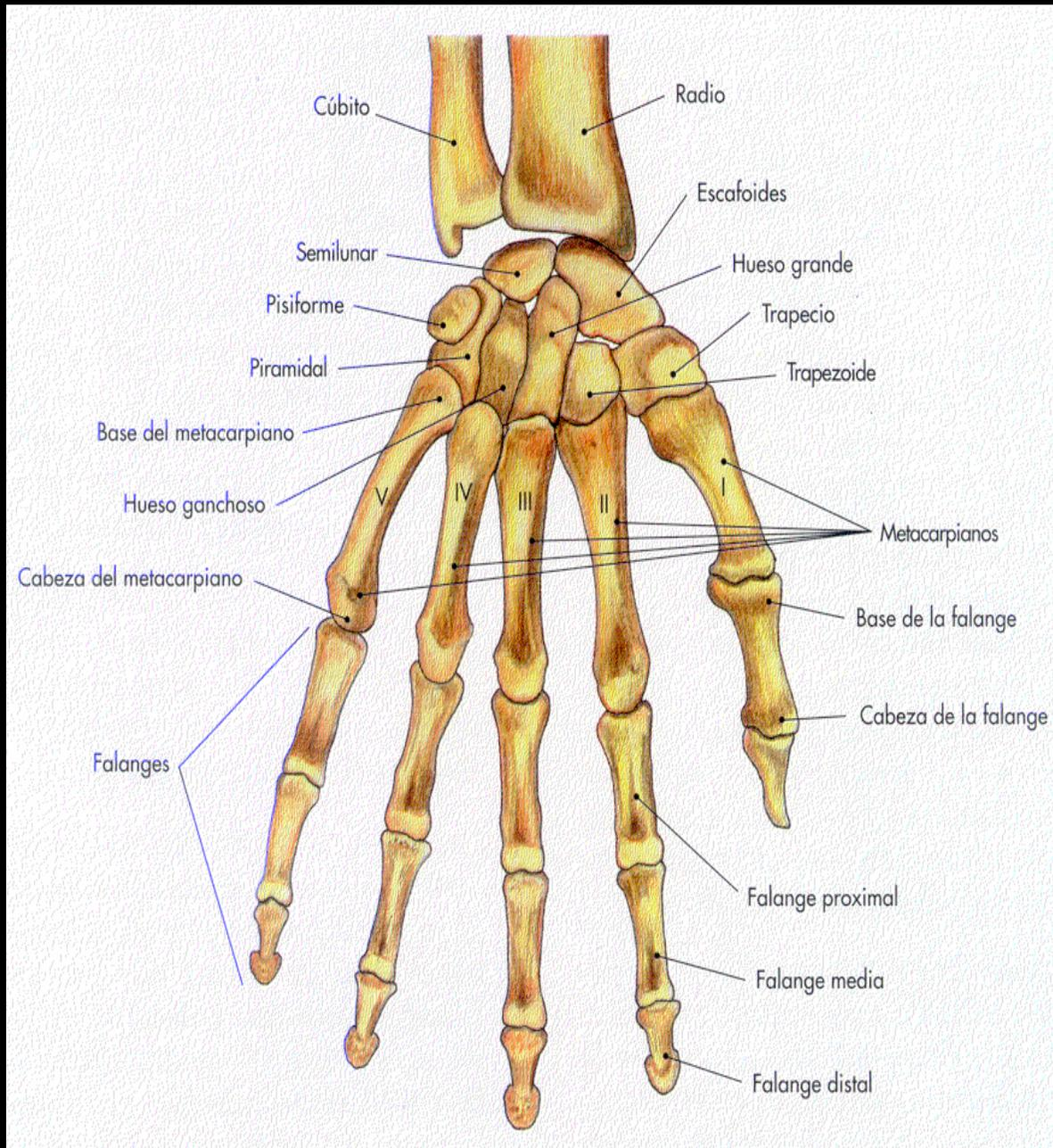

CARA
PALMAR

CARPO

MANO IZQUIERDA



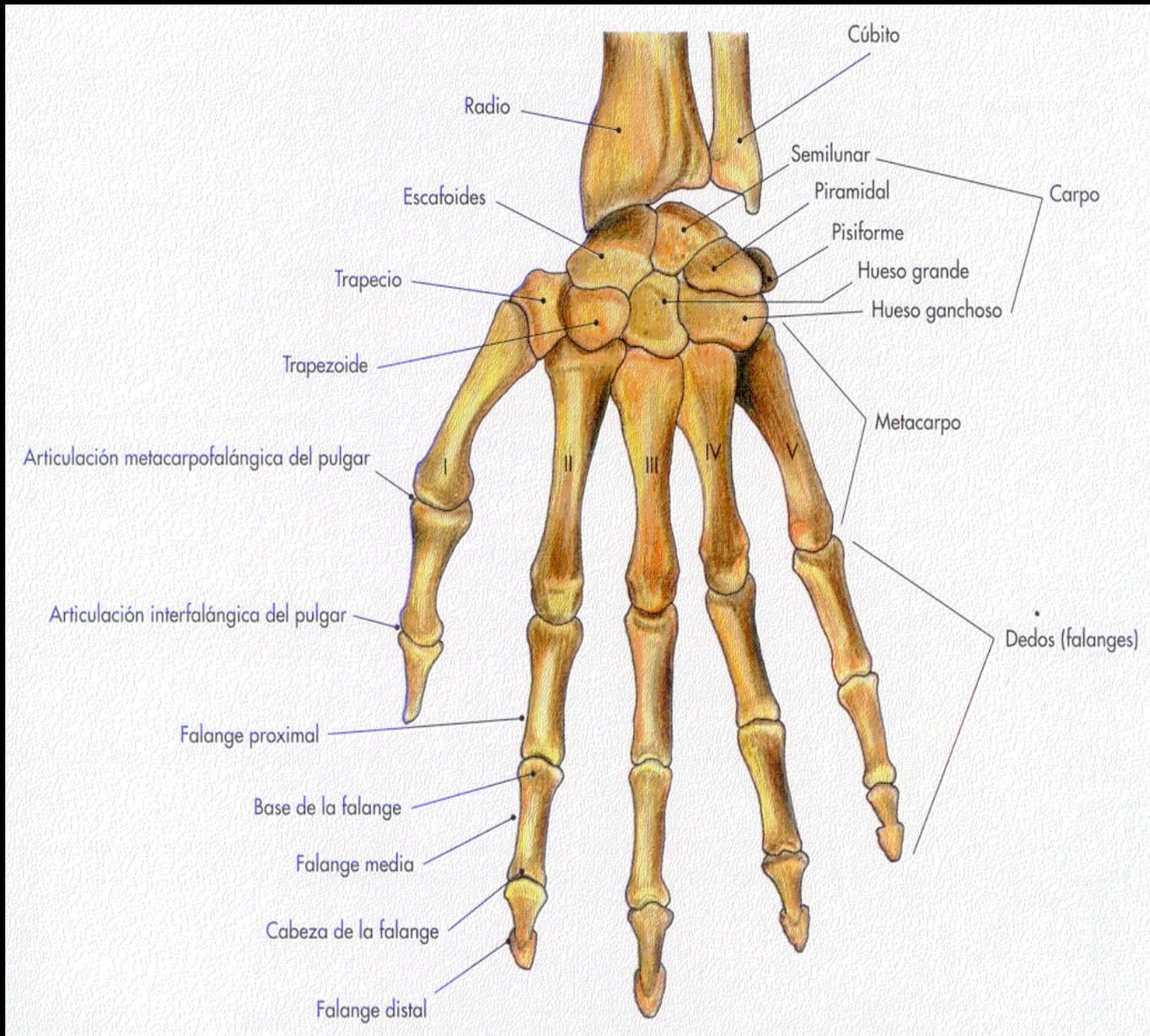

CARA
DORSAL

ARTICULACIONES

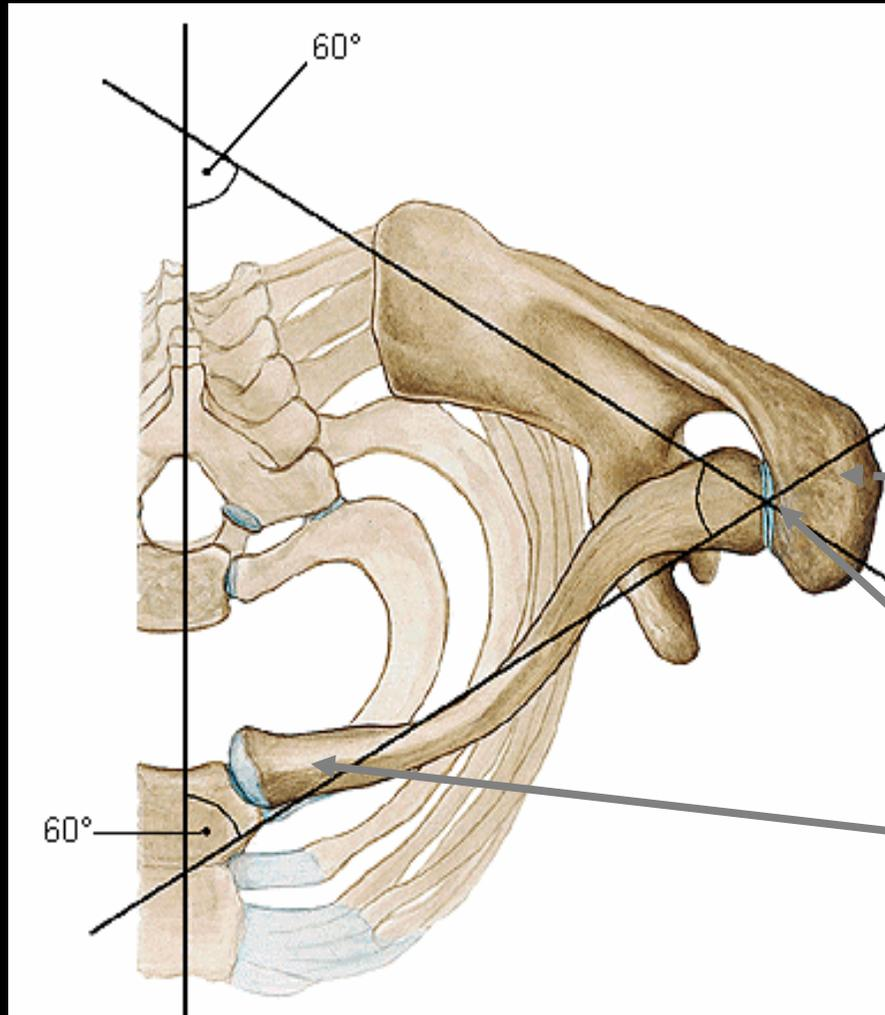

Escápulo Humeral

Acromio Clavicular

Esterno Clavicular

1. ART. ESTERNOCLAVICULAR



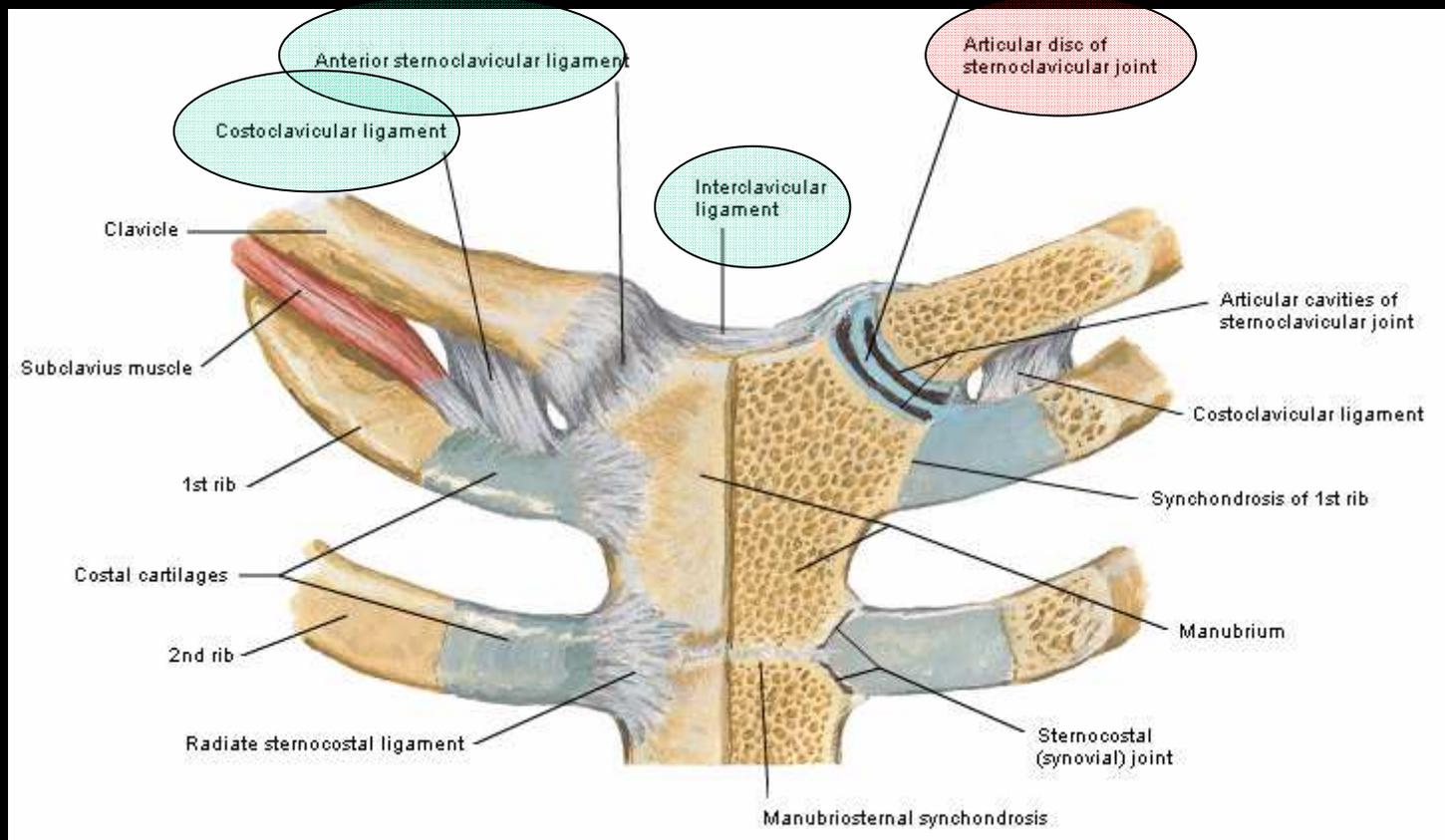

2. ART. ACROMIOCLAVICULAR

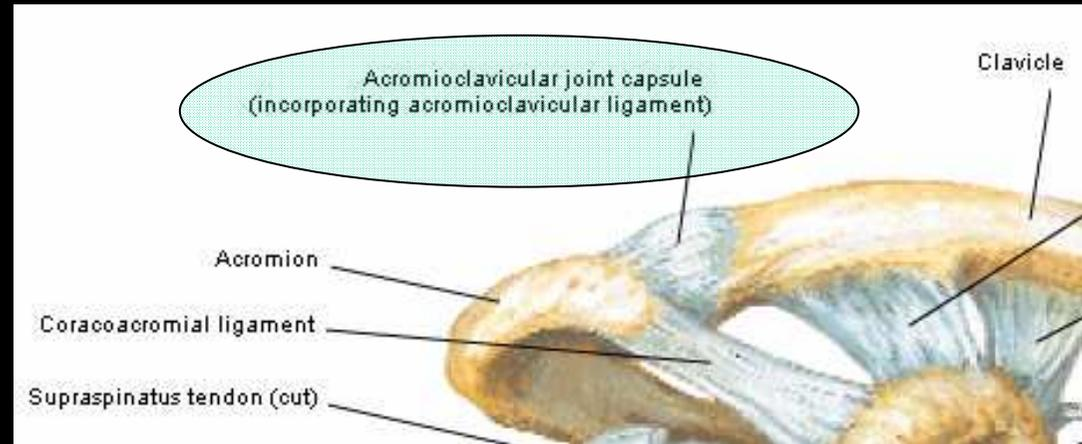

3. ART. DEL HOMBRO. ESCAPULOHUMERAL

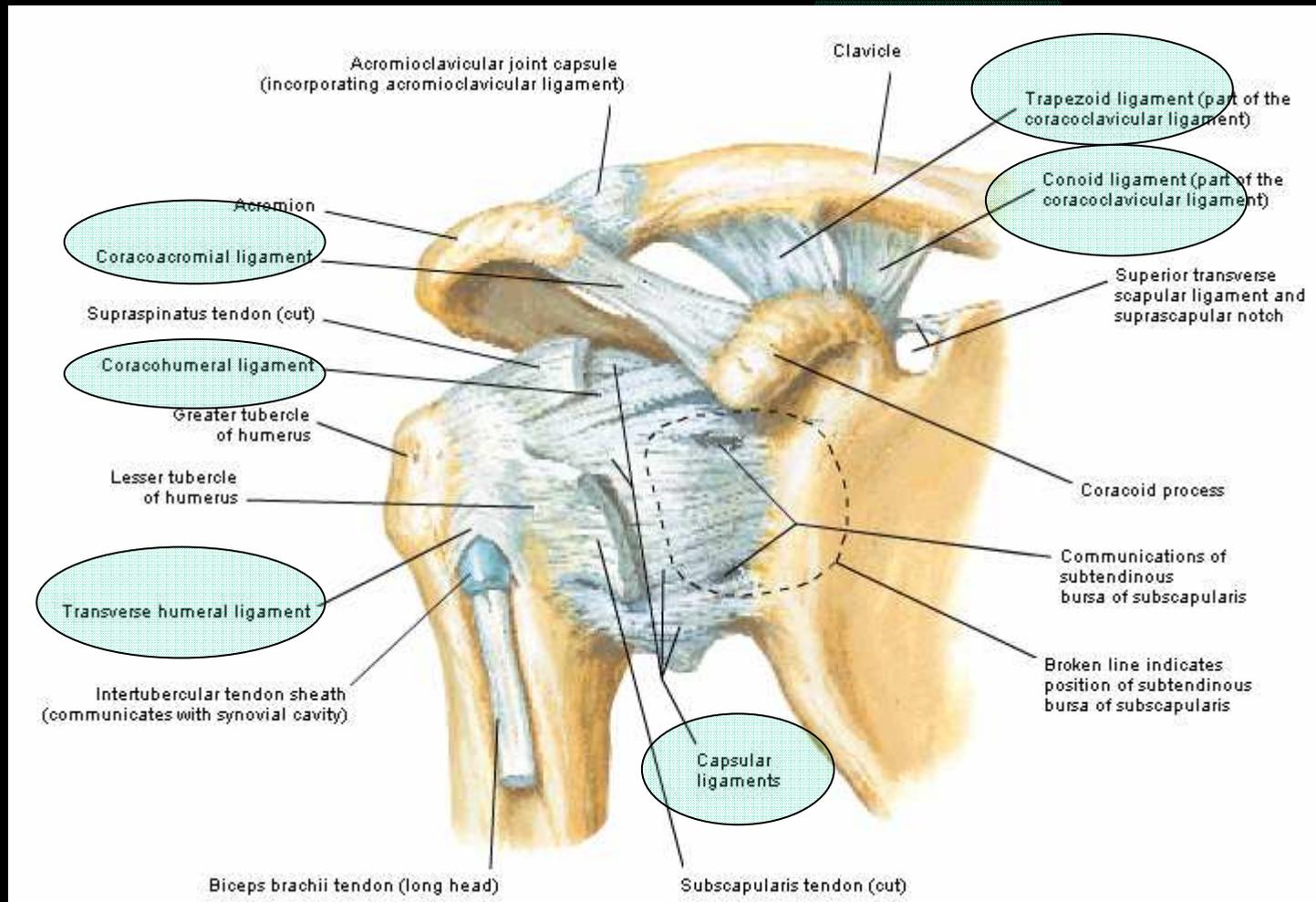

Enartrosis (SINOVIAL ESFEROIDEA)

3. ART. DEL HOMBRO. ESCAPULOHUMERAL



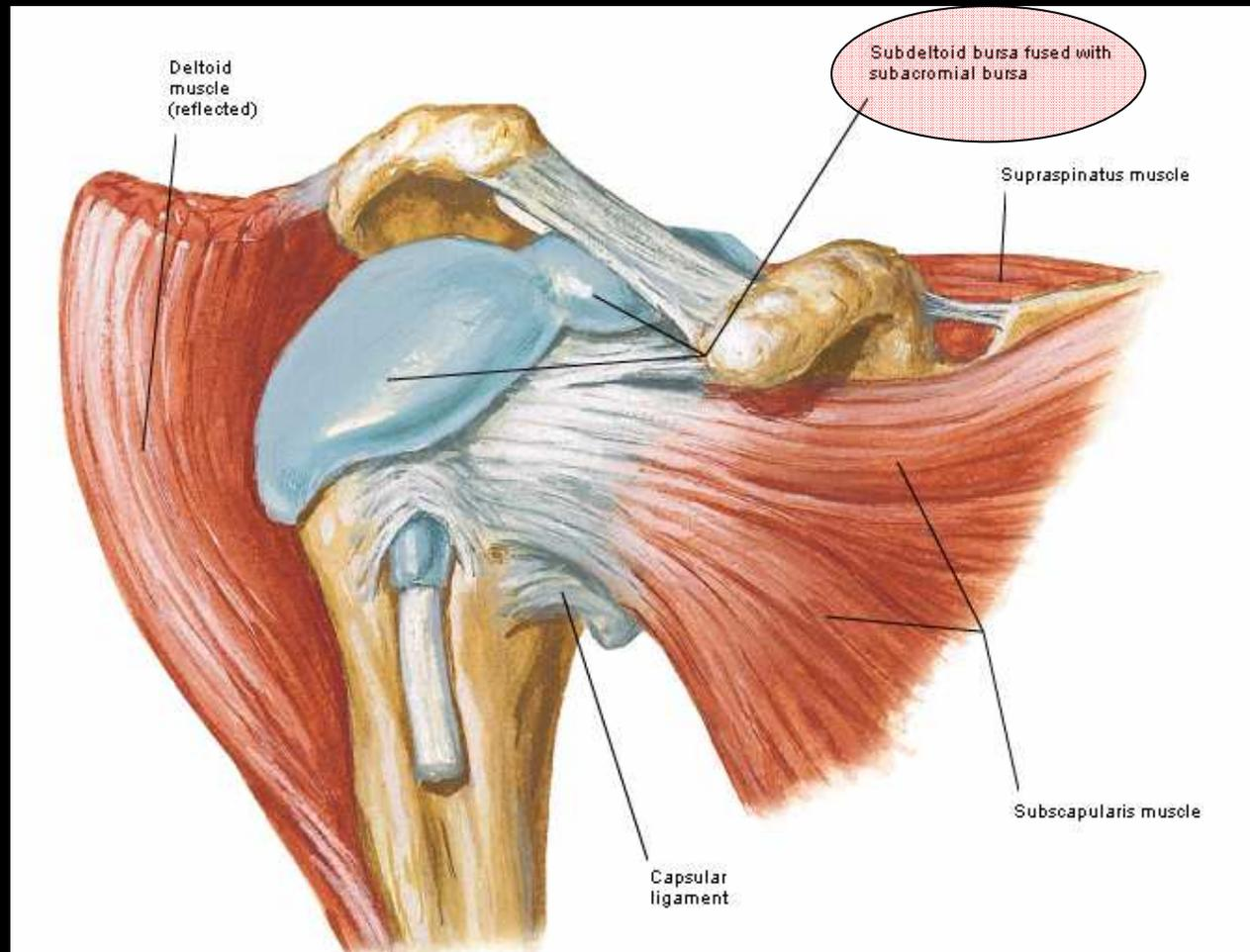

3. ART. DEL HOMBRO. ESCAPULOHUMERAL



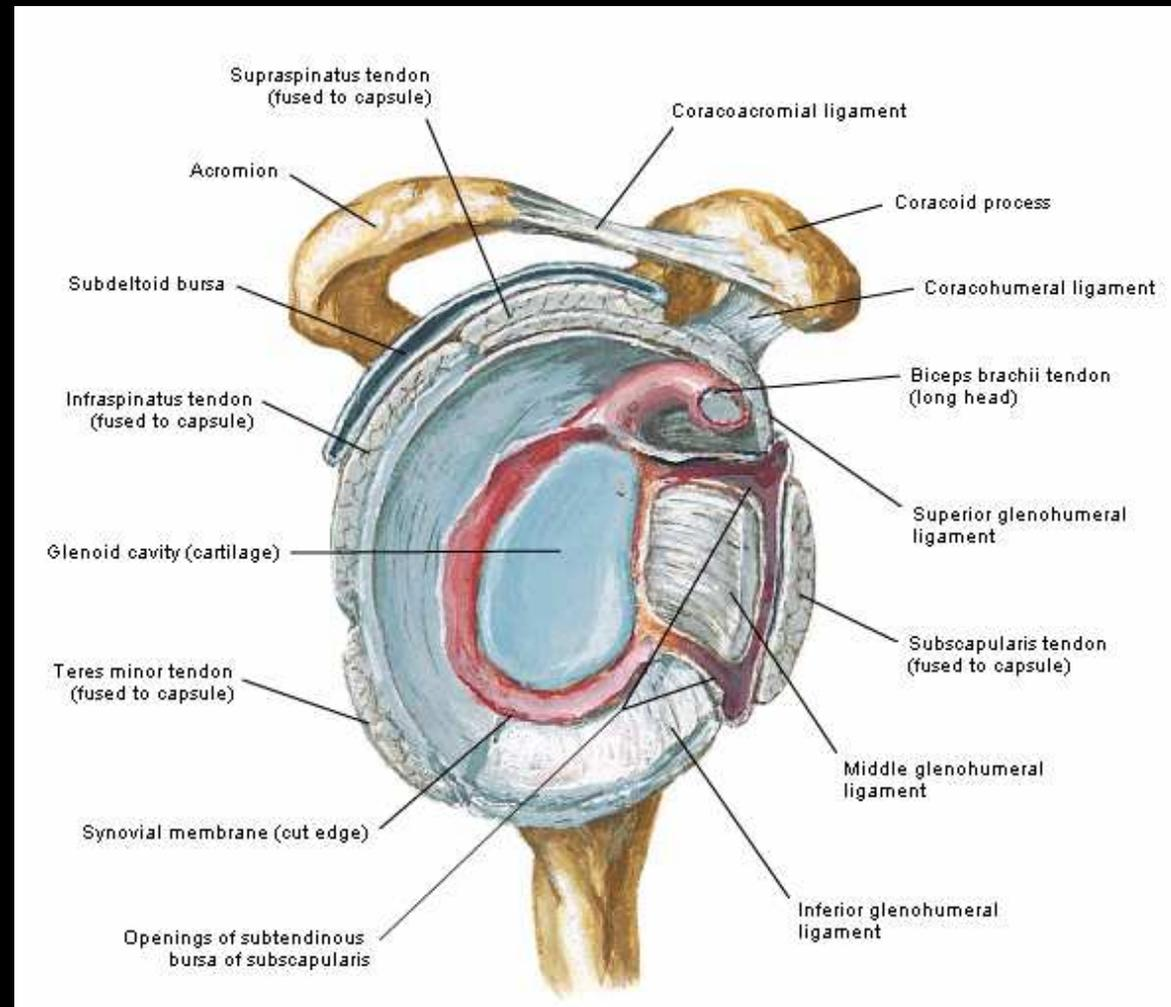

4. ART. DEL CODO

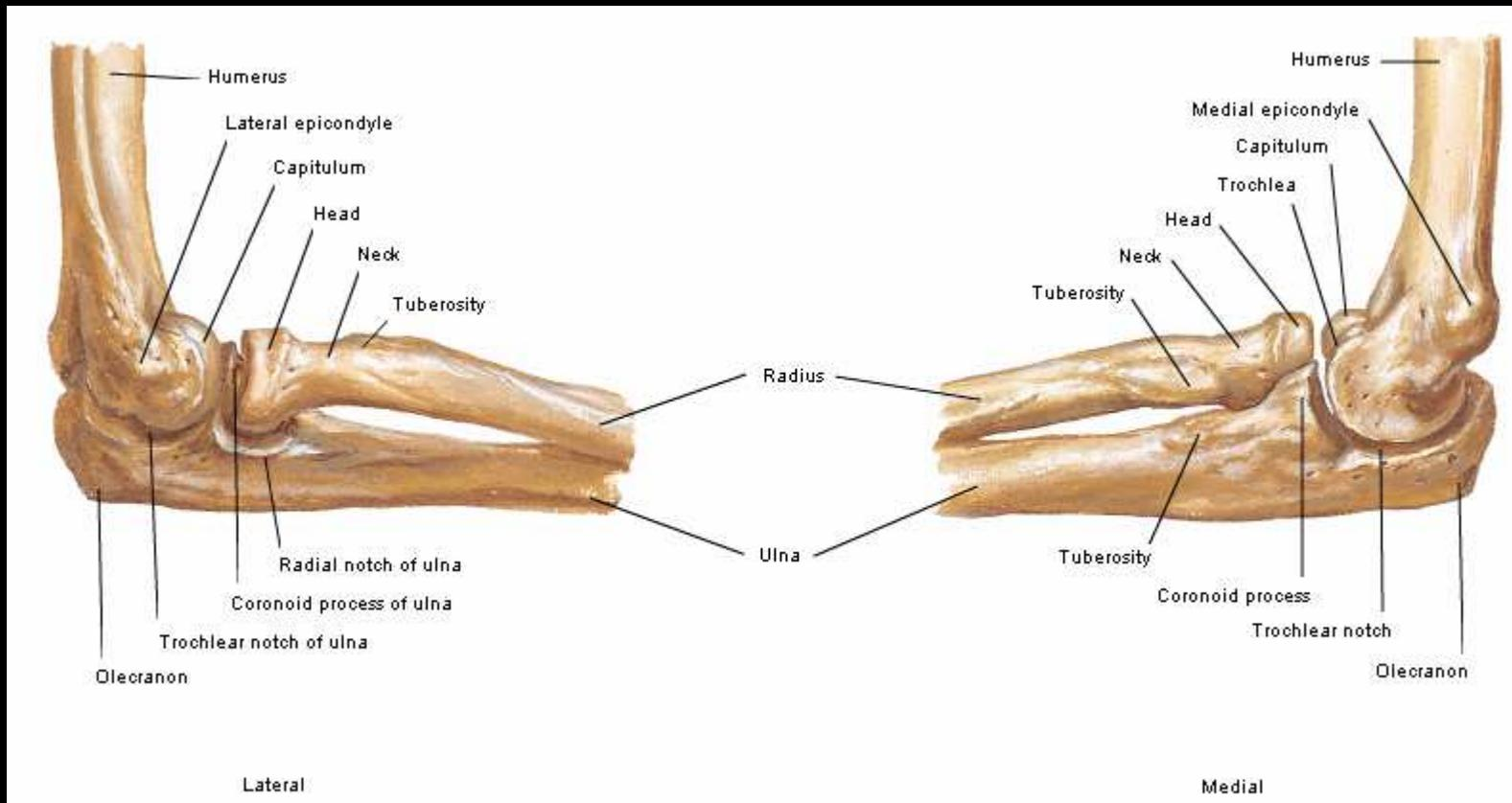

4. ART. DEL CODDO

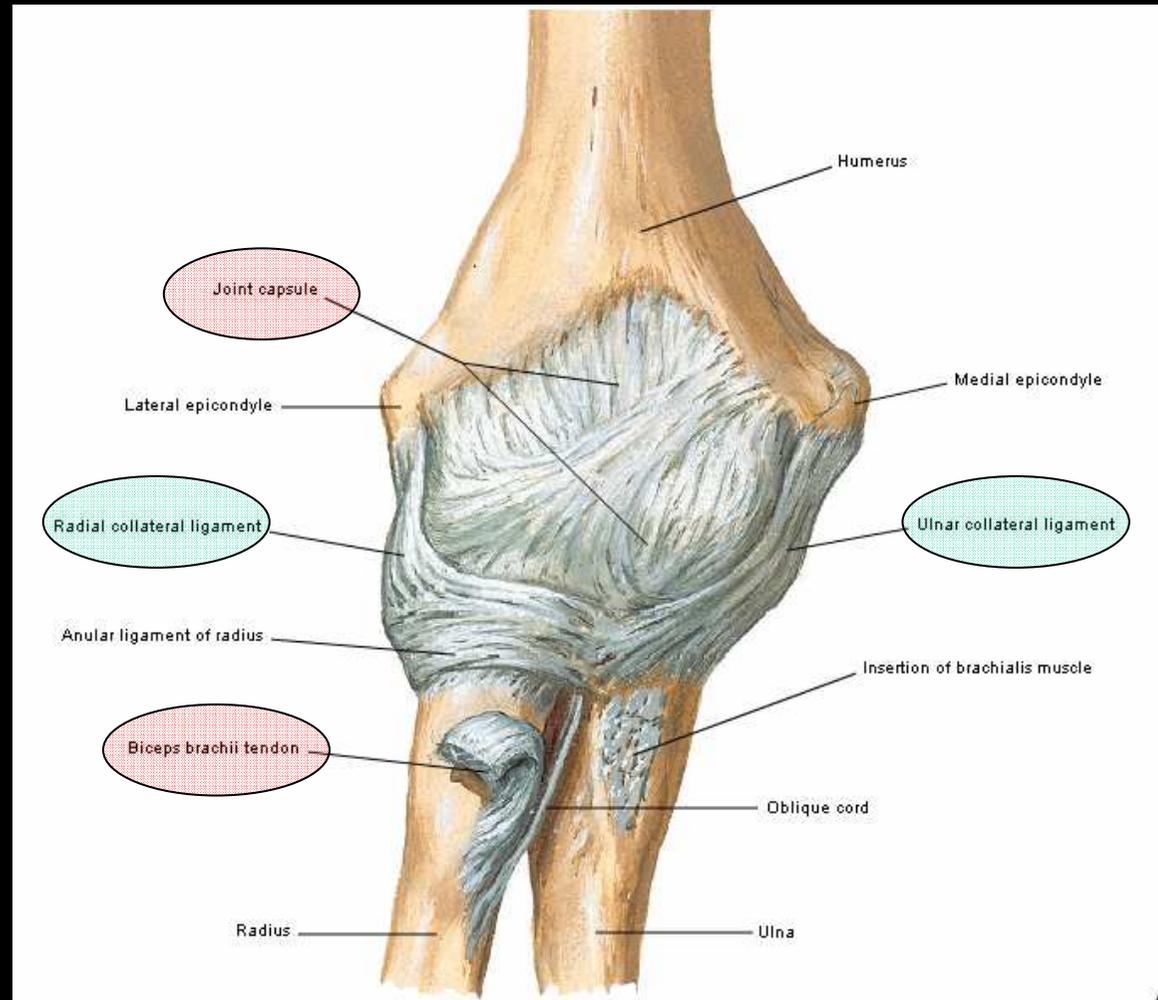

Art. Humeroantebraquial
Sinovial

4. ART. DEL CODO



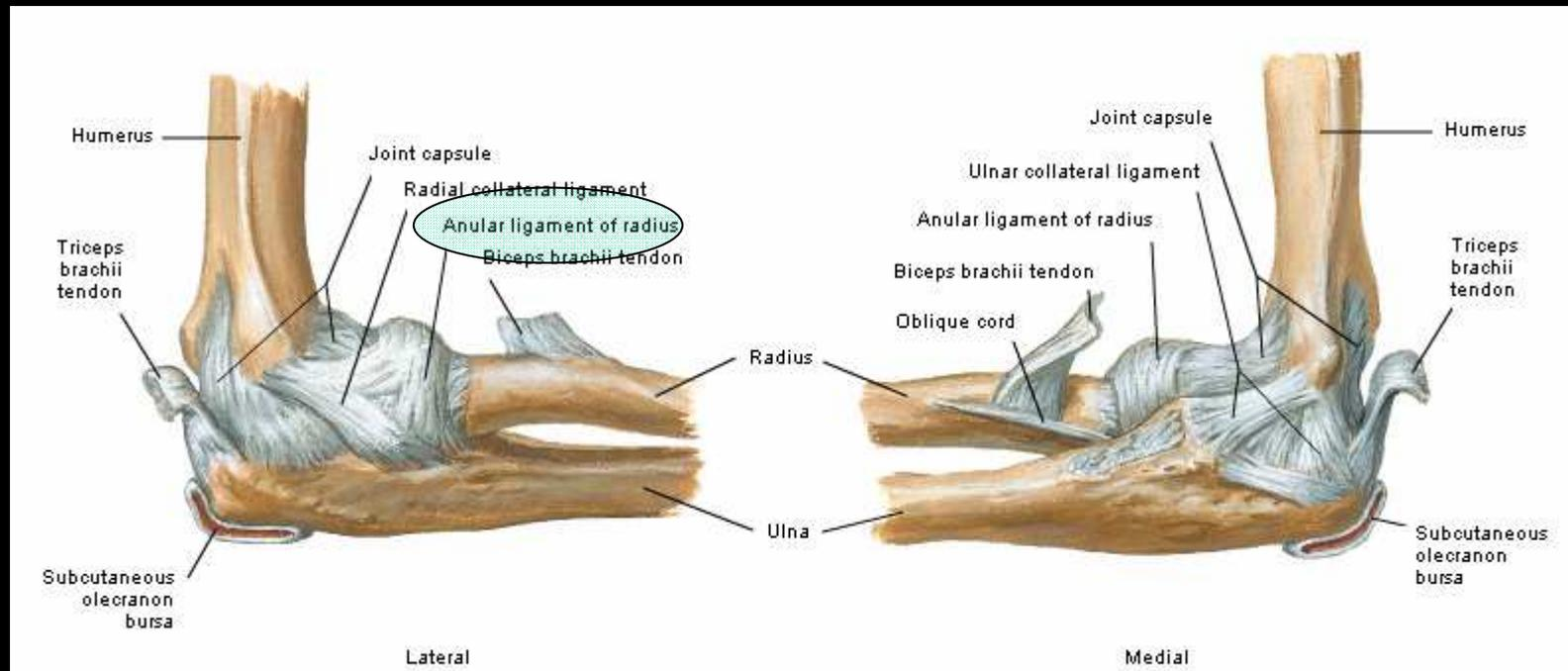

4. ART. DEL CODO



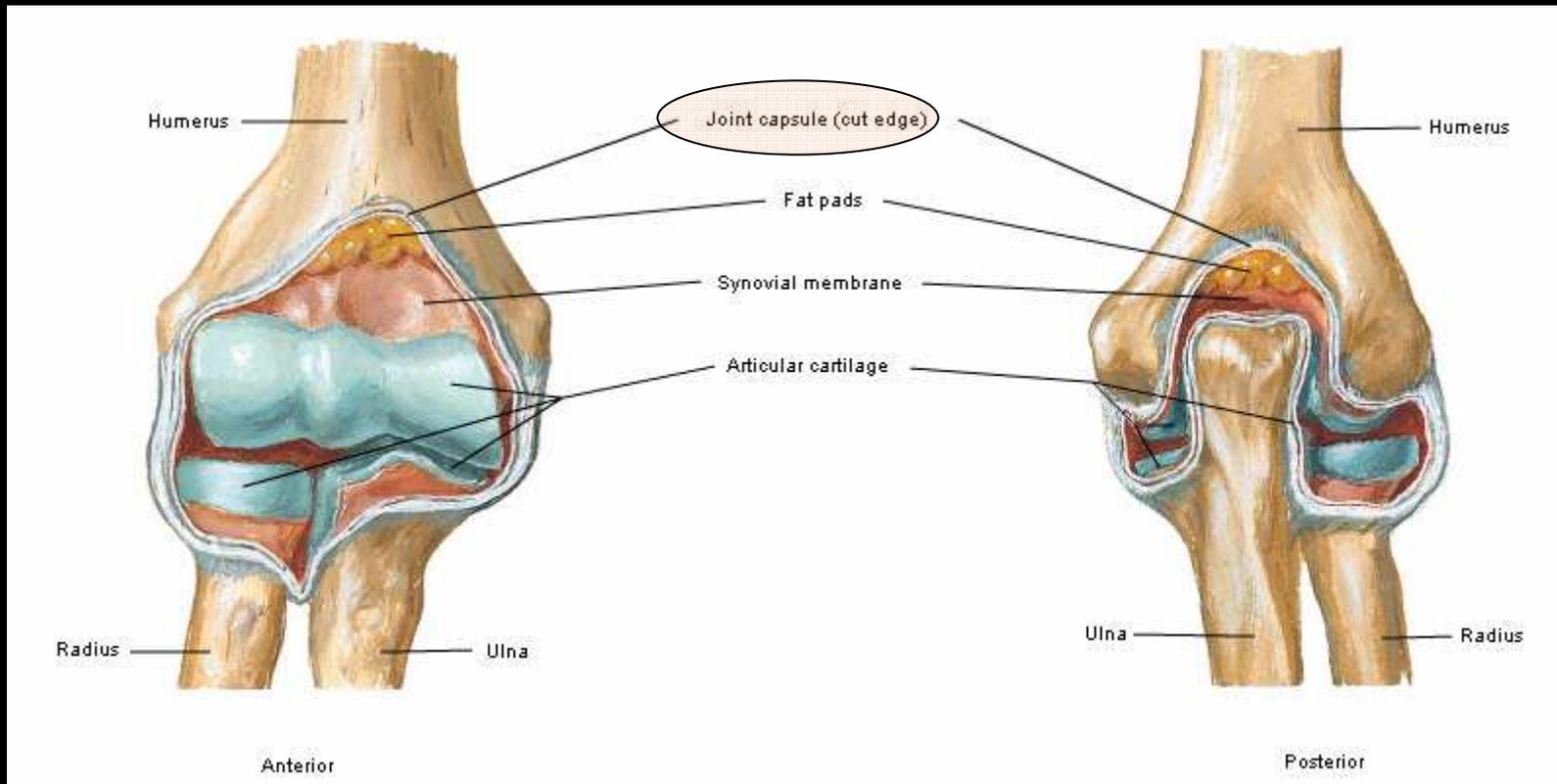

5. RADIO Y CÚBITO EN SUPINACION Y PRONACION



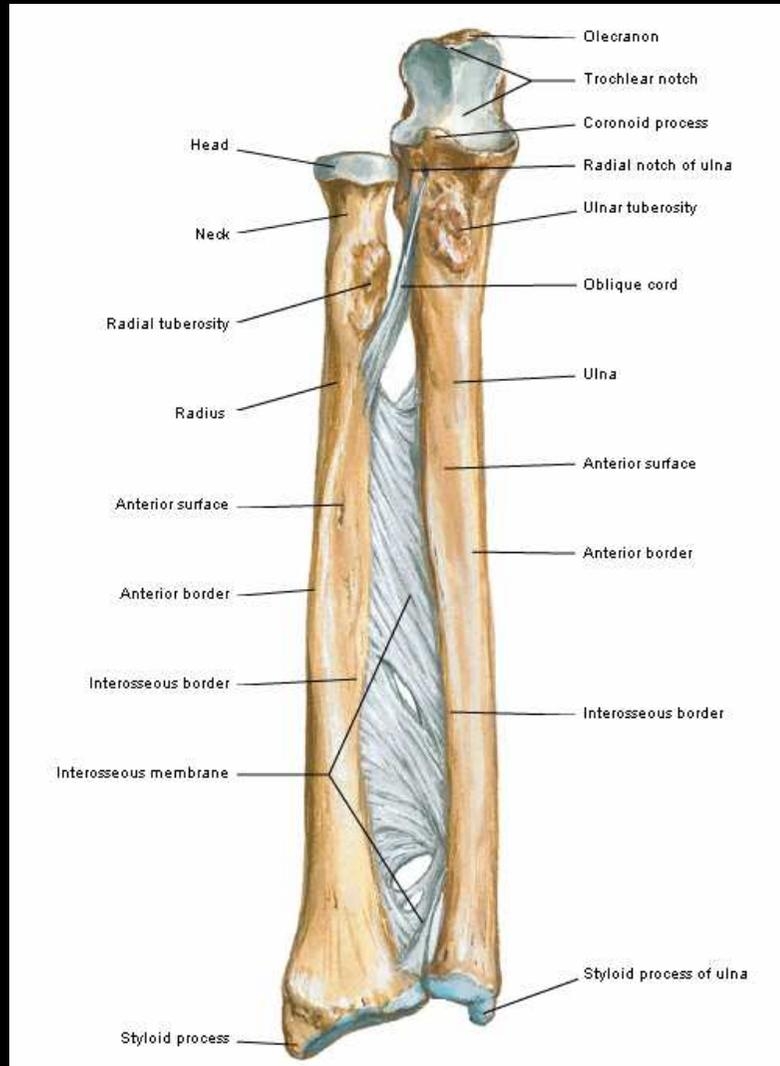

Radiocubital proximal
Trocoide



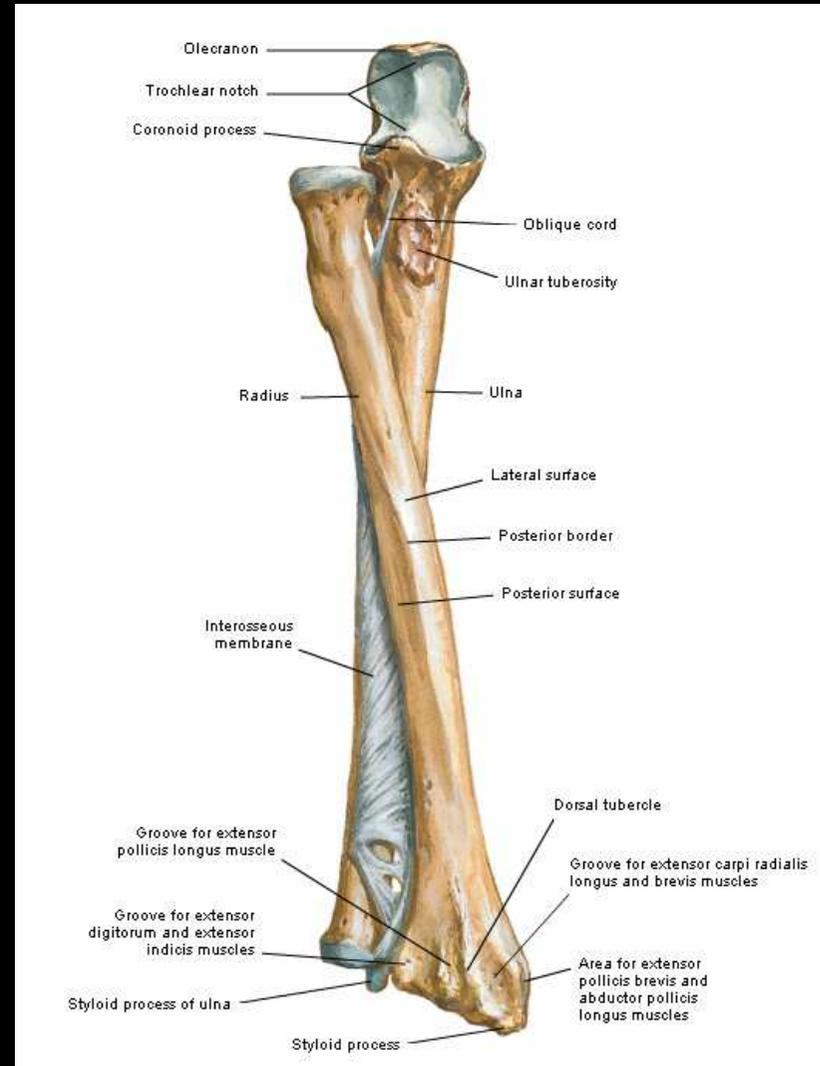

Radiocubital distal
Trocoide

6. ART. DE LA MUÑECA

Diartrosis condílea

Dos superficies: “ cavidad glenoidea”: radio + disco art.
cóndilo carpiano: escafoides, semilunar, piramidal

Medios de unión:
cápsula

Ligamentos : anterior, posterior, colateral cubital, colateral radial, Radioescafolunar

6. LIGAMENTOS DE MUÑECA. TÚNEL CARPIANO

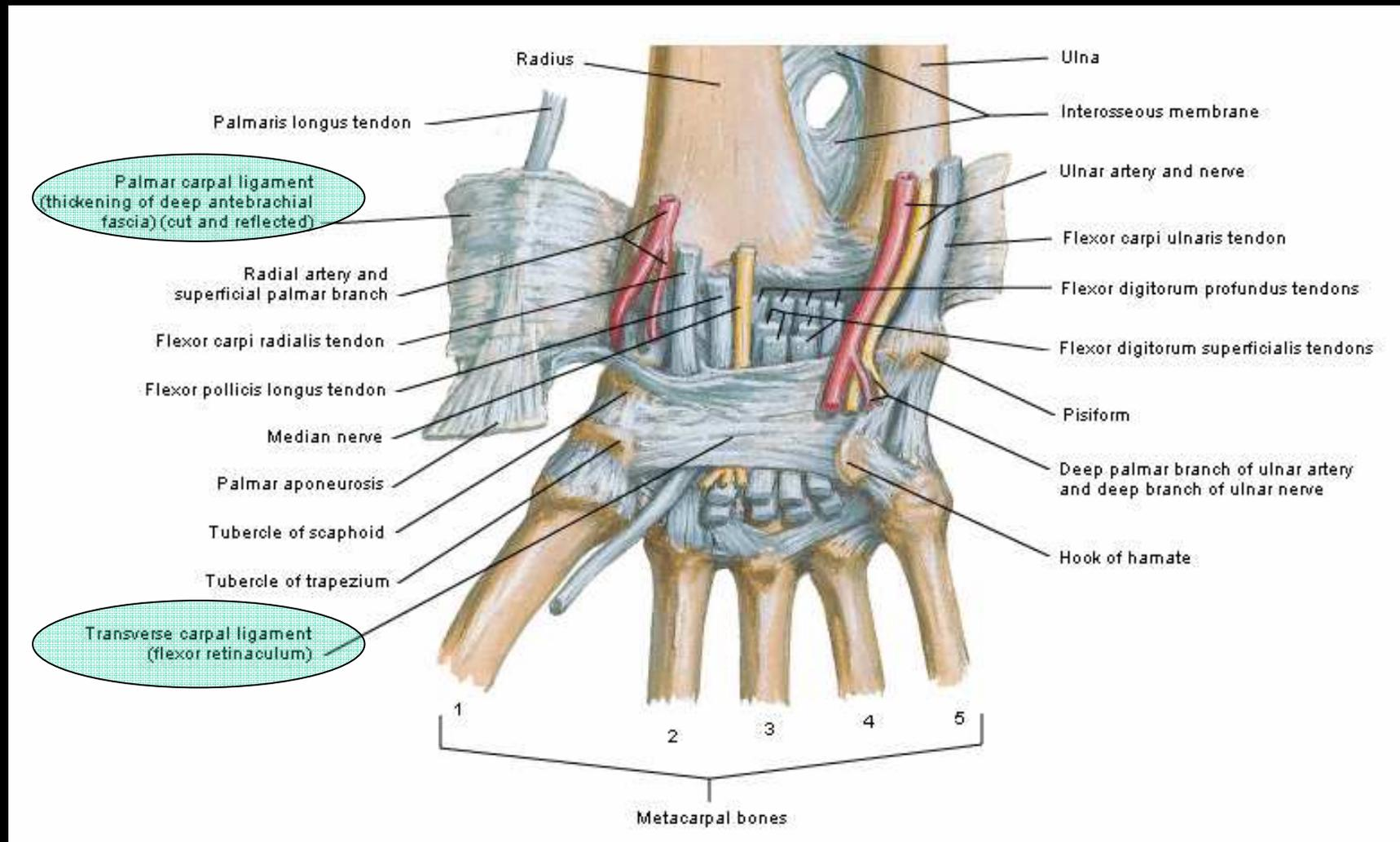

7. ARTICULACIONES DE LA MANO

ARTICULACIONES DE LA MANO:
Carpometacarpianas
Intermetacarpianas
Metacarpofalángicas
Interfalángicas



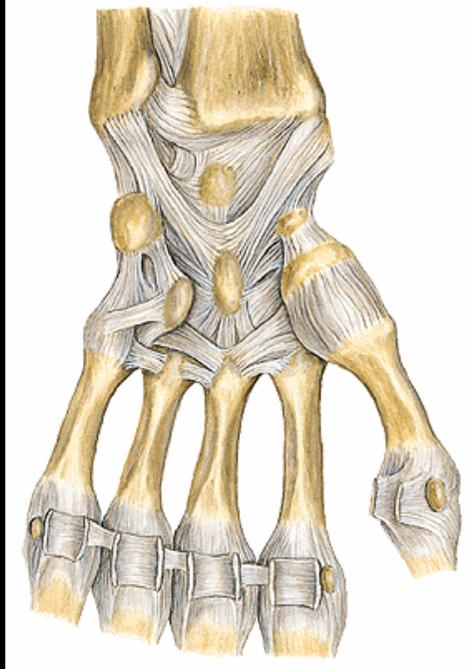

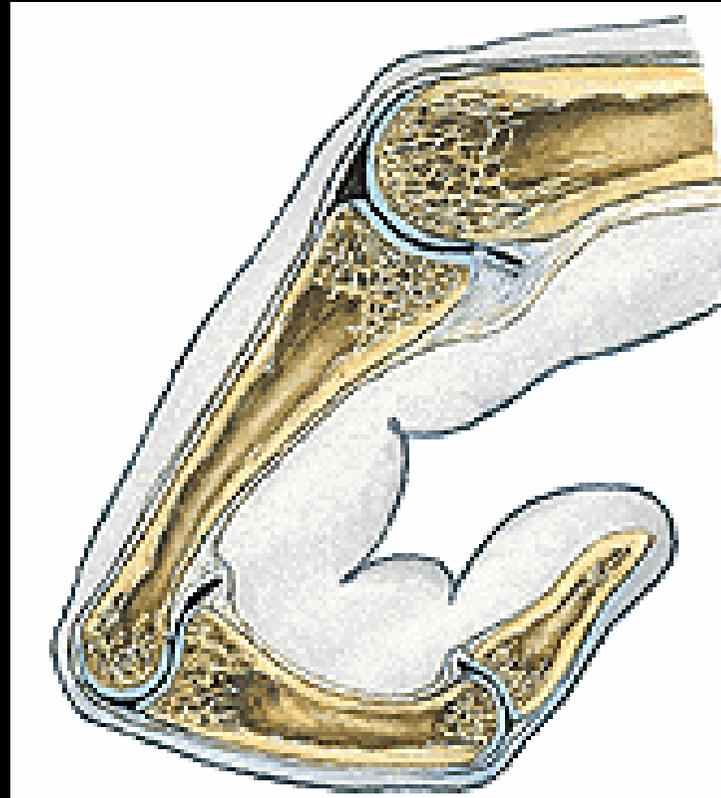

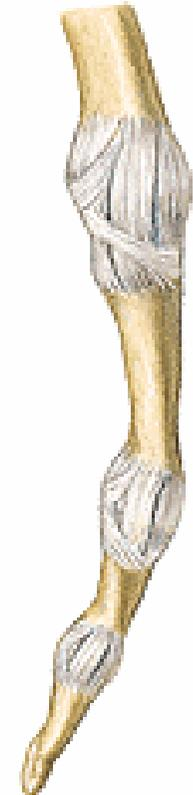

Metacarpofalángicas Interfalángicas



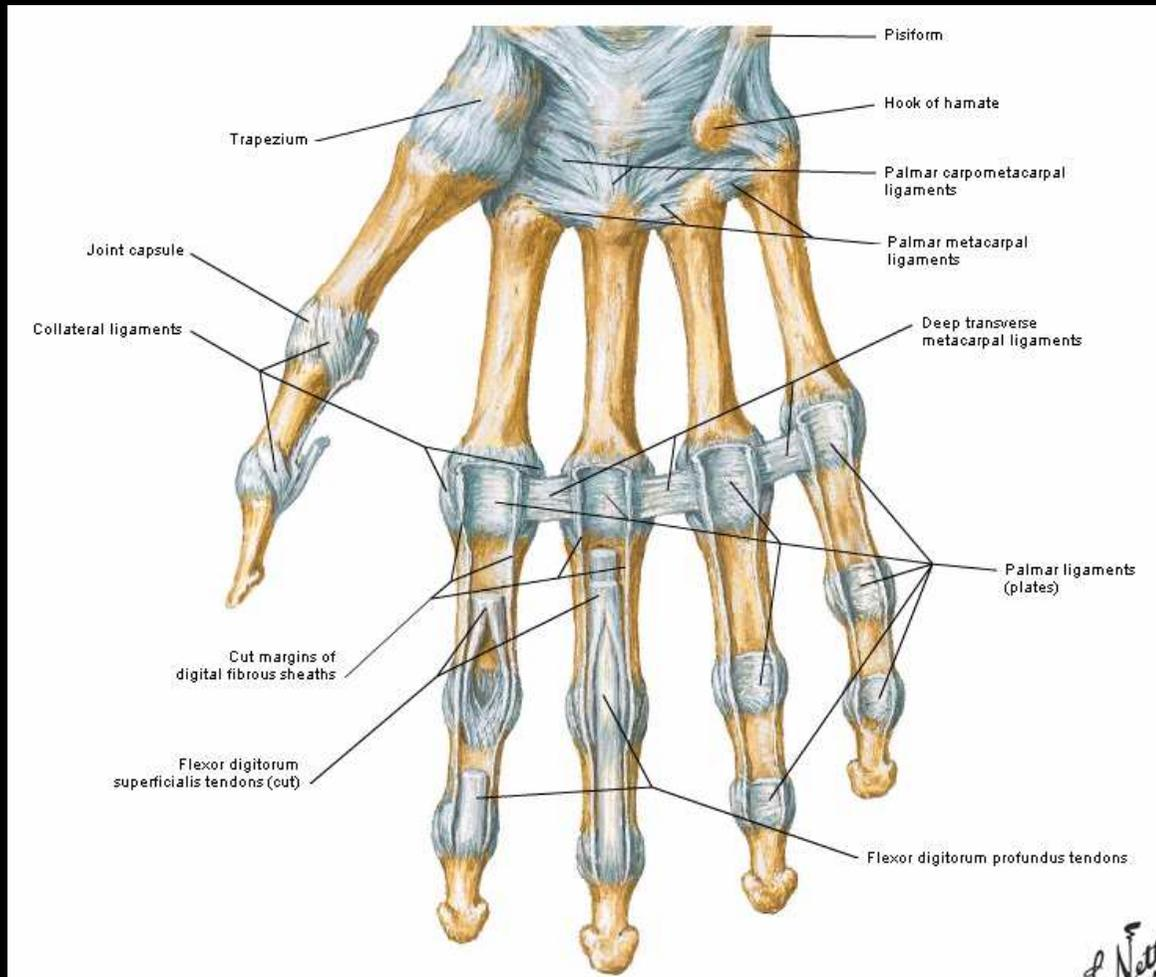

1. Art. de los huesos entre sí. Sinoviales, diartrodias Unidos por cápsulas y ligamentos
2. Art entre primera y segunda fila: Sinovial bicondílea Ligamentos palmares y dorsales

Metacarpofalángicas Interfalángicas

