Available online on www.ijtpr.com

International Journal of Toxicological and Pharmacological Research 2022; 12(6); 115-127

Original Research Article

Comparison Between Transcranial Ultrasound And Magnetic Resonance Imaging In The Evaluation Of Neonatal Hypoxic-Ischemic Encephalopathy

Dibyajyoti Nath¹, Rabin Mili², Pranjit Thapa¹, Aditi Das³ ¹Associate Professor, Dept of Radiology, Silchar Medical College and Hospital, Silchar, Assam, India ²PGT, Dept of Radiology, Silchar Medical College and Hospital, Silchar, Assam, India ³Assistant Professor, Dept of Radiology, Silchar Medical College and Hospital, Silchar, Assam, India Received: 10-04-2022 / Revised: 15-05-2022 / Accepted:05-06-2022 Corresponding author: Dr. Pranjit Thapa

Conflict of interest: Nil

Abstract

Background: Hypoxic-ischemic encephalopathy (HIE) is the condition that is diagnosed based on specific clinical findings of profound acidosis, poor Apgar score (0–3) at birth, seizure, coma, hypotonia, and multi-organ dysfunction and it is the most common cause of cerebral palsy. The essential role of neuroimaging in the evaluation of the early cerebral injury in neonatal encephalopathy (NE) is to establish the time, severity, extent, location, and pattern of injury, and the probable neurological outcome. Ultrasound is an ideal screening modality in the neonate because it is widely available, non-ionizing, painless, and no need for sedation or intravenous contrast. Magnetic Resonance Imaging (MRI) is the most sensitive and specific imaging technique for examining infants with suspected HIE of the brain. MRI can demonstrate better soft-tissue contrast differentiation, the exact extent, and site of brain injury.

Aim: The goal of this study is to compare the Transcranial ultrasound (TCUS) with MRI in the evaluation of HIE in neonates.

Methods: This is an observational cross sectional study conducted in the Department of Radiology, Silchar Medical College and Hospital, Silchar for one year from 1st of June 2019 to 30th of May 2020. Forty-nine neonates with HIE have undergone TCUS and MRI brain examinations, and the findings were compared using suitable statistical methods.

Result: Out of 49 HIE cases, MRI detected basal ganglia-thalamus injury in 23 (46.9%), cortex and subcortical white matter predominant in 14 (28.6%), white matter injury in 5 (10.2%), Germinal matrix hemorrhage (GMH) in 4 (8.2%), and mixed pattern in 2 (6.1%). Out of 49 HIE

cases; TCUS was positive in 46 cases. The overall sensitivity of the TCUS in comparison with MRI was 93.87% in the evaluation of HIE.

Conclusions: Hypoxic-ischemic encephalopathy (HIE) following birth asphyxia is the most common cause of neonatal encephalopathy (NE) that is associated with high mortality and morbidity. The main role of neuroimaging in the evaluation of HIE is to establish the time, severity, extent, location, and pattern of injury, and the probable neurological sequelae. TCUS is an ideal screening modality in the neonate, which can be performed at the bedside without sedation, and

suitable for follow-up. MRI is the most sensitive and specific imaging technique for examining infants with suspected HIE.

Keywords: Hypoxic-ischemic encephalopathy (HIE), Transcranial ultrasonography (TCUS), magnetic resonance imaging (MRI), germinal matrix hemorrhage (GMH), periventricular leukomalacia (PVL)..

This is an Open Access article that uses a fund-ing model which does not charge readers or their institutions for access and distributed under the te rms of the Creative Commons Attribution License (http://creativecommons.org/licenses/by/4.0) and the Budapest Open Access Initiative (http://w ww.budapestopenaccessinitiative.org/read), which permit unrestricted use, distribution, and reproduction in any medium, provided original work is properly credited.

Introduction

HIE is the most common cause of Neonatal Encephalopathy (NE)[1]. Hypoxic-ischemic encephalopathy (HIE) is the condition that is diagnosed based on specific clinical findings of profound acidosis, poor Apgar score (0–3) at birth, seizure, coma, hypotonia, and multiorgan dysfunction and it is the most common cause of cerebral palsy[2]. Approximately 20% and 50% of newborn infants with HIE die during the newborn period. Among the survivors, as many as 25% exhibit permanent neurologic damage that is typically manifested as cerebral palsy, mental retardation, or seizures[3].

The pattern of injury depends on the maturity of the brain, period, and severity at the time of insult[4]. Early detection of cerebral injury in NE has a very important role in neuroprotective interventions, particularly induced hypothermia, and prognosis of the diseases. Therapeutic hypothermia, when initiated within 6 hours of perinatal asphyxia, increases infant survival and reduces the incidence of disability, cerebral palsy, and developmental delays[5,6].

The essential role of neuroimaging in the evaluation of the early cerebral injury in NE is to establish the time, severity, extent, location, and pattern of injury, and the probable neurological outcome[7].

Ultrasound is an ideal screening modality in the neonate because it is widely available, non-

ionizing, no pain, and no need for sedation or intravenous contrast. Transcranial ultrasound (TCUS) can be performed at the bedside, suitable for screening and follow-up[8]. Transcranial ultrasound (TCUS) is sensitive for the detection of hemorrhage, periventricular leukomalacia (PVL), and hydrocephalus. Doppler interrogation and the assessment of resistive index (RI) provide additional information on cerebral perfusion. Normally, the RI decreases with increasing gestational age, and thus correlation with gestational age is necessary for accurate interpretation of RI results[9].

However, TCUS is operator-dependent and less sensitive to structural abnormalities in the cerebral convexity and the brainstem[10]. Parenchymal abnormalities, such as PVL and cerebral edema, identified at TCUS are also often nonspecific[11].

Magnetic resonance imaging is the most sensitive and specific imaging technique for neonatal brain examination with HIE. The soft tissue contrast differentiation, the exact extent, and site of brain injury can be displayed by MRI[12]. Diffusion-weighted MR imaging (DWI) and MR spectroscopy (MRS) provide further insight into HIE and the potential for possible therapeutic intervention[11]. DWI performed with apparent diffusion coefficient (ADC) maps between 24 hours and 8 days of life is more sensitive for the detection of cytotoxic edema, as it reveals restricted diffusion earlier than the signal intensity abnormalities evident on conventional T1- or T2-weighted image[12]. Magnetic resonance spectroscopy provides a gross biochemical analysis of the "compromised anaerobic" cerebral tissues, as it reveals changes in the concentrations of lactate, choline, creatine, Nacetylaspartate (NAA), and glutamine. Elevated lactate and diminished NAA concentrations are common findings in infants with late neurologic sequelae[13]. However, MRI cannot be used for screening purposes. possible MRI evaluation is not in hemodynamically unstable neonates due to prolonged examination time and the need for sedation.

The aim of the study was to establish a statistical breakdown of neonatal encephalopathy with respect to gestational age, sex, and etiology, to evaluate the diagnostic accuracy of the role of MRI and TCUS in the evaluation of HIE, to evaluate the advantages and disadvantages of each imaging modality for evaluating HIE.

Methods and materials:

It was an cross-sectional study carried out in the Department of Radiology, Silchar Medical College and Hospital, Silchar for one year from 1st of June 2019 to 30th of May 2020 consisting of 49 neonates with HIE. The sample size was calculated using sample size formula of = [z2 * p(1-p)] / e2 / 1 + [z 2 * p(1-p)] / e 2 * N. Approval from the ethical committee was taken for the study. In all the cases thorough history was taken and physical examination was done and informed consent was obtained from the parents before commencing the investigation. In all the cases trans-cranial ultrasound (TCUS) and MRI examinations were done.

Transcranial ultrasound study (TCUS) was performed using a **SAMSUNG RS80A PRESTIGE** in a warm environment to avoid hypothermia with a linear probe (3-12 MHz) transducer and a curvilinear array probe (1-7 MHz). The images were obtained through the anterior fontanelle (AF), posterior fontanelle (PF), temporosquamous fontanelle, and mastoid fontanelle.

Magnetic Resonance Imaging (MRI) evaluation was carried out on a SIEMENS TIM AVANTO 1.5T SCANNER using a head coils under supervision. Scanning was done in the axial, coronal, and sagittal planes. Sequences used were T1WI, T2WI, Fluid attenuation inversion recovery (FLAIR), GRE in all patients and Proton density (PD), Post Gadolinium T1WI, susceptibility-weighted imaging (SWI), Diffusion-weighted imaging Apparent diffusion coefficient (DWI), mapping (ADC Map), Multivoxel MR Proton Spectroscopy (MRS), 3D Spoiled Gradient Recalled (SPGR) sequence. The procedure and duration of the examination were explained in understandable terms to the parents and informed consent taken. Babies were checked for MR imaging contraindications, wrapped with a warm cloth, and positioning is done inappropriate supine position. The sedation was done with a slow intravenous bolus dose (2-5mg/kg) of Propofol. Atropine in a dose of 0.02 mg/kg was used to prevent oropharyngeal secretion.

Chi-square test and Fisher Exact test were done using statistical package for the Social Sciences (SPSS IBM) version 20. Microsoft Word and Excel were used to generate tables. The sensitivity and specificity calculations were done using MedCalc's Diagnostic test evaluation calculator.

Inclusion criteria:

- 1. All cases of suspected perinatal cerebral injury.
- 2. All hemodynamically stable neonates with a clinical diagnosis of neonatal encephalopathy referred to the department of Radiodiagnosis for neuroimaging studies.
- 3. Neurologically abnormal in the first 48 hours of life, with abnormalities of tone

with or without convulsions and altered consciousness.

4. Fetal distress, diagnosed in the presence of cardiotocographic abnormalities of bradycardia (<100/minutes) with or without meconium stained liquor and with low Apgar scores and the necessity for resuscitation.

Exclusion criteria:

- 1. Hemodynamically unstable patients.
- 2. General contraindication of MRI examinations.
- 3. Parent's refusal.

Result:

Out of the 49 HIE cases 31(63.3%) were term and 18 (36.7%) were preterm, and 32 (65.3%) were male and 17 (34.7%) were female.

Central pattern of injury (basal gangliathalamus) was more common in term infant, 20 out 23 (87%) than preterm, 3 out of 23 (13%). Whereas peripheral pattern (cortex and subcortical white matter) was more common in preterm 8 out of 14 (57%). Germinal matrix hemorrhage (GMH) were more common in preterm than term, 3 out of 4 (75%).

Table 1. Fatterns of fills in term and preterm infants					
Term	Preterm	Total			
20(87%)	3(13%)	23(46.9%)			
6(42.9%)	8(57.1%)	14(28.6%)			
1(25%)	3(75%)	4(8.2%)			
2(40%)	3(60%)	5(10.2%)			
2(67%)	1(33%)	3(6.1%)			
31(63.3%)	18(36.7%)	49(100%)			
	Term 20(87%) 6(42.9%) 1(25%) 2(40%) 2(67%)	Term Preterm 20(87%) 3(13%) 6(42.9%) 8(57.1%) 1(25%) 3(75%) 2(40%) 3(60%) 2(67%) 1(33%)			

Table 1: Patterns of HIE in term and preterm infants

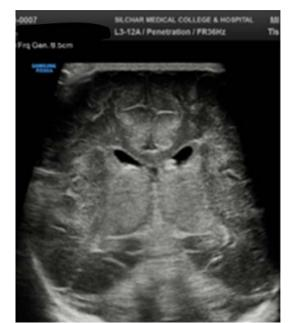

Figure 2: Coronal TCUS showing increased echogenicity involving the thalami andbasal ganglia bilaterallyin an 11 days old term (38 weeks 1day) female neonate presents with a history of low

Apgar score, abnormal cord blood pH (6.4), and lethargy suggestive of central grey matter pattern of HIE

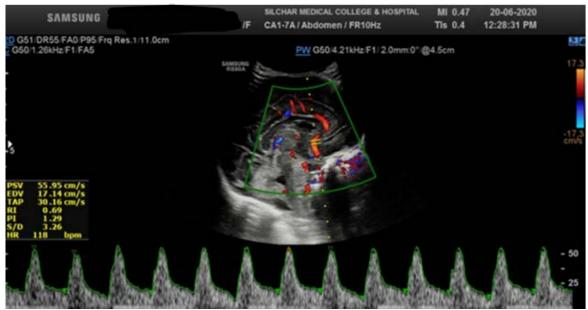

Figure 3: Duplex USG examination of the ACA of the same above patient shows decreased resistive index (RI=0.69) for an infant at this age (expected RI for age = 0.90).

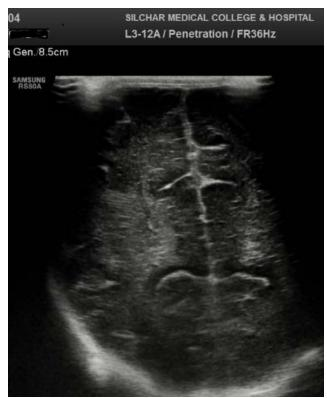

Figure 4: TCUS showing increased periventricular echogenicity in a 5 day old female preterm baby with a history of birth asphyxia suggestive of periventricular leukomalacia.

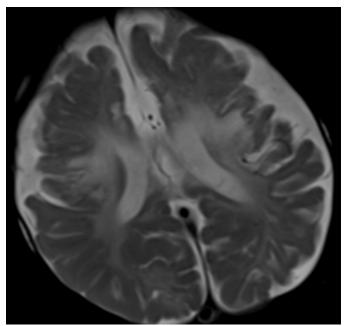

Figure 5: showing T2 hyperintensity involving the bilateral periventricular white matter in the same above-mentioned patients, suggestive of periventricular leukomalacia.

MRI detected involvement of basal ganglia in 40.8%, thalamus in 46.9%, brainstem in 16.3%, cortex in 22.4%, subcortical white matter in 28.6%, watershed zone in 8.2%, GMH in 8.2%, PVL in 10.2%, and mixed pattern in 6.1% out of the 49 HIE cases. The

sensitivity of TCUS in the detection of the site of involvement in HIE were as follows: basal ganglia 80%, thalamus 86.95%, cortex 63.6%, subcortical white matter 71.4%, watershed zone 50%, GMH 100%, and periventricular leukomalacia (PVL) 60%.

Findings	MRI		TCUS		
	Positive	Negative	Positive	Negative	Sensitivity
Basal ganglia	20	29	16	33	80%
Thalamus	23	26	20	29	86.95%
Brainstem	8	41	3	46	37.5%
Cortex	11	38	7	42	63.6%
Sub-cortical white matter	14	35	10	39	71.4%
Watershed zone	4	45	2	47	50%
GMH	4	45	4	45	100%
PVL	5	44	4	46	60%
Mixed pattern	3	46	3	46	100%

Table 2: Comparison of MRI and TCUS findings in HIE

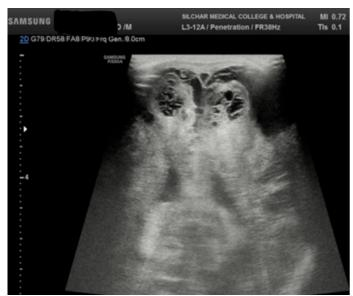

Figure 6: A 25 days old male preterm (34 weeks) neonate presents with a history of birth asphyxia showing multi-cystic changes with volume loss noted in the bilateral parietal regiononcoronal TCUS image, suggestive of cystic encephalomalacic changes due to sever peripheral pattern of HIE.

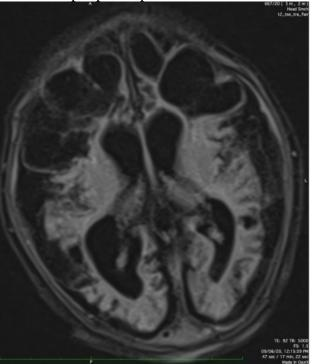

Figure 7: Axial FLAIR MR images showing cystic encephalomalacia involving the bilateral cerebral hemisphere with volume loss and compensatory ventriculomegaly of the same above mentioned patient.

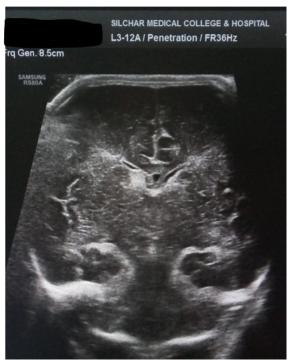

Figure 8: Axial TCUS Images showing expansile hyperechoic focus involving the bilateral caudothalamic grooves (CTG) (right more than left) without intraventricular extension in a 4 days old preterm (34 weeks 5 days) female baby present with a history of birth asphyxia, suggestive of Grade I Germinal Matrix Hemorrhage (GMH).

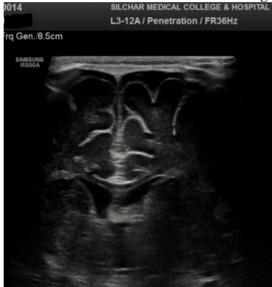

Figure 9: Axial TCUS showing left side GMH with intraventricular extension causing foramen of Monro obstruction resulting in mild dilatation of the bilateral frontal hornsin6 days old, preterm (35weeks 5days) infant presents with history of birth asphyxia, delayed cry at birth, unable to breastfeed, and decrease tone. This is a case of grade III Germinal Matrix Haemorrhage.

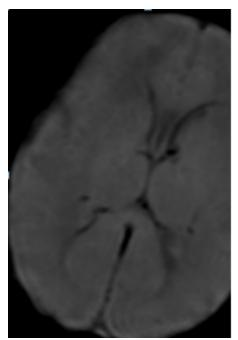

Figure 10: Axial SWI MR image showing blooming focus involving the left caudothalamic groove with ventricular extension, suggestive of GMH.

Out of the 49 HIE cases; the number of diffusion restricted cases was 34. TCUS was positive in 30 cases and negative in 19 cases. On the correlation with DWI, the overall

sensitivity, specificity, positive predictive value (PPV), negative predictive value (NPV), and diagnostic accuracy were 88.2%, 100%, 100%, 78.95%, and 91.84%, respectively.

Tuble et comparison seen een 2 vit and 1 e es intaings				
DWI	TCUS		Total	
	Negative	Positive		
Negative	15	0	15	
Positive	04	30	34	
Total	19	30	49	

Table 3: Comparison between DWI and TCUS findings

Out of the 47 MRS positive cases, TCUS was positive in 42 and negative in 7 cases. The sensitivity and specificity of the TCUS on correlation with MRS were 89.4% and 100%, respectively. PPV, NPV, and diagnostic accuracy were 100%, 28.6% and 89.8%, respectively.

MRS	TCUS	TCUS	
	Negative	Positive	
Negative	02	0	02
Positive	05	42	47
Total	07	42	49

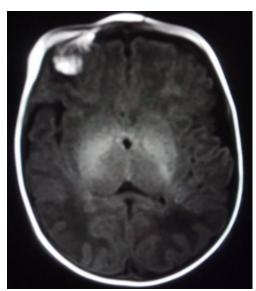

Figure 11: ShowingT1 hyperintensity involving the bilateral basal ganglia in 6 days old preterm male baby, suggestive of central pattern of HIE.

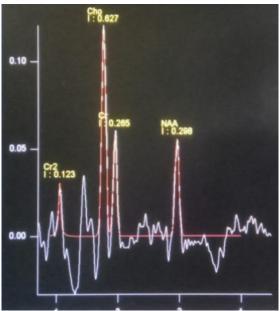

Figure 12: Magnetic resonance spectroscopy (MRS) image of the basal ganglia showing low levels of N-acetylaspartate (NAA) in the above-mentioned same patient.

Discussion:

Gestational age distribution

In the present study, out of 49 HIE cases, 31(63%) were term and 18 (37%) were preterm. Genedi et al[14] in a study of 38 neonatal encephalopathy cases, 25 (65.8%) were full-term and 13 (34.2%) were

preterm. The study conducted by Bhagat H et al[15] demonstrated out of 101 cases, 61.4% (62) were term and 38.6% (39) were preterm. The present study correlates with the previous studies mentioned above shown that the percentage of HIE is more in term than preterm.

Gender distribution

In the present study, out of 49 HIE cases, 32 (65.3%) were male and 17 (34.7%) were female. Bhagat H et al[15] in their study of 101 NE cases, 63 (62.4%) were males and 38 (37.6%) were females. Jose et al[16] in the study of 30 newborns with HIE, 19 (63.3%) were male and 11 (36.7%) were female. The present study and the other previous studies have shown that the frequency and percentage of HIE are more in males than females.

Pattern of HIE distribution

In the present study, out of 49 HIE cases, central pattern (basal ganglia-thalamus) injury was found in 23 (46.9%), peripheral pattern subcortical white (cortex and matter predominant) in 14 (28.6%), white matter injury in 5 (10.2%), GMH in 4 (8.2%), and mixed pattern in 2 (6.1%). The study conducted by Genedi et al[14], revealed out of 38 HIE cases the central pattern of injury was detected in 16 cases (42.5%) and white matter injury in 4 cases (10.5%), mixed pattern in one case (2.6%) and the other 2 cases (5.2%)elicited GMH. The present study is in conformity to that of Genedi et al[14] with respect to pattern of distribution of HIE

Comparison of pattern of HIE in term and preterm

The current study shows, in term infants central pattern of injury is 87% (20/23), peripheral pattern 42.9% (6/14), white matter injury 40% (2/5), mixed pattern 67% (2/3) and GMH 25% (1/4) whereas in preterm infant's peripheral pattern 57.1% (8/14), GMH 75% (3/4), white matter injury 60% (3/5), and mixed pattern 33% (1/3). Jose et al[16] in the study of 30 HIEcases found central pattern of injury in 50% of term neonates and 87.5% of babies with periventricular leukomalacia are preterm. Intracranial hemorrhage was seen in 7.4% of the neonates and all of them were preterm. Bhagat H et al[15] in a study of 101 HIE cases, the term infants had predominant central pattern of injury and preterm infants had a peripheral pattern of involvement. So, the

present study, Bhagat H et al (2017)[15] and Jose et al (2017)[16] shown that the central pattern of injury is more common in term infants than the preterm, whereas the peripheral pattern and GMH are more common in preterm than term infants.

Comparison of MRI and TCUS findings in HIE

In the present study, in correlation with MRI, the sensitivity of TCUS for detecting thalamic, basal ganglia and periventricular white matter, brain stem, cerebral cortex, and subcortical white matter lesions, watershed zone, GMH, and Mixed pattern was as follows 86.95%, 80%, 60%, 37.5%, 63.6%, and 71.4%, 50%, 100%, and 100%, respectively. Genedi et al[14] in their study of 38 neonates with HIE, the sensitivity of TCUS for detecting thalamic, basal ganglia, and periventricular white matter lesions, the corpus callosum, brain stem, cerebellar white matter, cerebral cortex, and subcortical white matter was 88.2%, 81.2%, 80%, 37.5%, 33.3%, 33.3%, 28.6%, and 50%, respectively. The present study and Genedi et al.[14] suggest that TCUS had better sensitivity the central for detecting pattern of abnormalities in HIE rather than the peripheral pattern of lesions. In the present study and Genedi et al.[14] the sensitivity of TCUS in the detection of GMH was 100%.

Comparison between DWI and TCUS findings

In the current study on the correlation with DWI, the overall sensitivity, specificity, PPV, NPV, and diagnostic accuracy of the TCUS were 88.2%, 100%, 100%, 78.95%, and 91.84%, respectively. Aun AE et al[17] in their study of 36 NE cases, the sensitivity, specificity, PPV, NPV, and diagnostic accuracy in correlation with MRI Diffusion were as follows 80.65%, 80%, 96.15%, 40%, and 80.56%, respectively (P-value=0.015). So, the current study is not matching with study conducted by Aun AE et al[17].

Comparison between MRS and TCUS findings

Out of the 47 MRS positive cases, TCUS was positive in 42 and negative in 7 cases. The sensitivity and specificity of the TCUS on correlation with MRS were 89.4% and 100%, respectively. PPV, NPV, and diagnostic accuracy were 100%, 28.6% and 89.8%, respectively. Aun AE et al[17] in their study of 36 NE cases, the sensitivity, specificity, PPV, NPV, and diagnostic accuracy were 81.3%, 100%, 100%, 40%, and 83.33%, respectively (P-value=0.004).The present study conforms with that of Aun AE et al[17].

Conclusion:

TCUS is an ideal screening modality in the neonate. It can be performed at the bedside without sedation, and suitable for follow-up.It has good sensitivity for the detection of hemorrhage, and periventricular leukomalacia (PVL). The Duplex ultrasound provides additional information on cerebral perfusion. However, TCUS is operator dependent and less sensitive to abnormalities located in the cerebral convexity and the brainstem. MRI is the most sensitive and specific imaging technique for examining infants with suspected HI due to its better soft-tissue contrast differentiation and it can demonstrated the exact extent, and the site of brain injury. Diffusion-weighted (DWI) MR imaging and MR spectroscopy (MRS) provide additional information in HIE and the potential for possible therapeutic intervention.

Acknowledgements: The authors would like to thank the Department of Paediatrics, Silchar Medical College & Hospital, Assam, India for referring cases of HIE from indoor and outdoor services.

Funding: No funding source

Reference:

1. Shroff MM, Soares-Fernandes JP, Whyte H, Raybaud C. MR imaging for diagnostic

evaluation of encephalopathy in the newborn. Radiographics. 2010.

- Ghei SK, Zan E, Nathan JE, Choudhri A, Tekes A, Huisman TA, Izbudak I. MR imaging of hypoxic-ischemic injury in term neonates: pearls and pitfalls. Radiographics. 2014 Jul;34(4):1047-61.
- 3. Vannucci RC, Vannucci SJ. Perinatal hypoxic-ischemic brain damage: evolution of an animal model. Developmental neuroscience. 2005;27(2-4):81-6.
- 4. Barkovich AJ. Pediatric neuroimaging. Lippincott Williams & Wilkins; 2005
- Edwards, A David et al. "Neurological outcomes at 18 months of age after moderate hypothermia for perinatal hypoxic ischaemic encephalopathy: synthesis and meta-analysis of trial data." BMJ (Clinical research ed.) vol. 340 c363. 9 Feb. 2010, doi:10.1136/bmj.c363.
- Rutherford M, Ramenghi LA, Edwards AD, Brocklehurst P, Halliday H, Levene M, Strohm B, Thoresen M, Whitelaw A, Azzopardi D. Assessment of brain tissue injury after moderate hypothermia in neonates with hypoxic-ischaemic encephalopathy: a nested substudy of a randomised controlled trial. The Lancet Neurology. 2010 Jan 1;9(1):39-45.
- Chao CP, Zaleski CG, Patton AC. Neonatal hypoxic-ischemic encephalopathy: multimodality imaging findings. Radiographics. 2006 Oct;26 Suppl 1:S159-72. doi: 10.1148/rg.26si065504. PMID: 17050513
- 8. Diagnostic Radiology: Paediatrics Imaging: (AIIMS-MAMC-PGI-imaging course series): third edition: 2011/Chapter 26(page no: 439).
- 9. Kurmanavicius J, Florio I, Wisser J, Hebisch G, Zimmermann R, Müller R, Huch R, Huch A. Reference resistance indices of the umbilical, fetal middle cerebral and uterine arteries at 24–42 weeks of gestation. Ultrasound in Obstetrics and Gynecology: The Official

Journal of the International Society of Ultrasound in Obstetrics and Gynecology. 1997 Aug 1;10(2):112-20.

- 10. Blankenberg FG, Loh NN, Bracci P, D'Arceuil HE, Rhine WD, Norbash AM, Lane B, Berg A, Person B, Coutant M, Enzmann DR. Sonography, CT, and MR imaging: a prospective comparison of neonates with suspected intracranial ischemia and hemorrhage. American journal of neuroradiology. 2000 Jan 1;21(1):213-8.
- 11. Barkovich AJ. The encephalopathic neonate: choosing the proper imaging technique. American journal of neuroradiology. 1997 Nov 1;18(10):1816-20.
- Robertson RL, Ben-Sira L, Barnes PD, Mulkern RV, Robson CD, Maier SE, Rivkin MJ, du Plessis AJ. MR line-scan diffusion-weighted imaging of term neonates with perinatal brain ischemia. American journal of neuroradiology. 1999 Oct 1;20(9):1658-70.
- 13. Barkovich AJ, Baranski K, Vigneron D, Partridge JC, Hallam DK, Hajnal BL, Ferriero DM. Proton MR spectroscopy for

the evaluation of brain injury in asphyxiated, term neonates. American journal of neuroradiology. 1999 Sep 1;20(8):1399-405.

- 14. Genedi EA, Osman NM, El-deeb MT. Magnetic resonance imaging versus transcranial ultrasound in early identification of cerebral injuries in neonatal encephalopathy. The Egyptian Journal of Radiology and Nuclear Medicine. 2016 Mar 1;47(1):297-304.
- 15. Bhagat H, Kawade R, Sachdev YP. Study of role of MRI brain in evaluation of hypoxic ischemic encephalopathy. 2017 December, 7(1): 28-33.
- 16. Jose O, Sheena V (2017): MRI changes of brain in newborns with hypoxic ischemic encephalopathy clinical stage II or stage III- a descriptive study. Int. J. Med. Pediatr. Oncol., 3 (1): 29-33.
- 17. Aun, A., Hassan, H., Ali, W., Ataky, M. Transcranial Ultrasound in Comparison to MRI in Evaluation of Hypoxic Ischemic Injury in Neonates. The Egyptian Journal of Hospital Medicine, 2019; 74(4): 842-852.