Acute Erythroleukemia (AML-Type M-6)

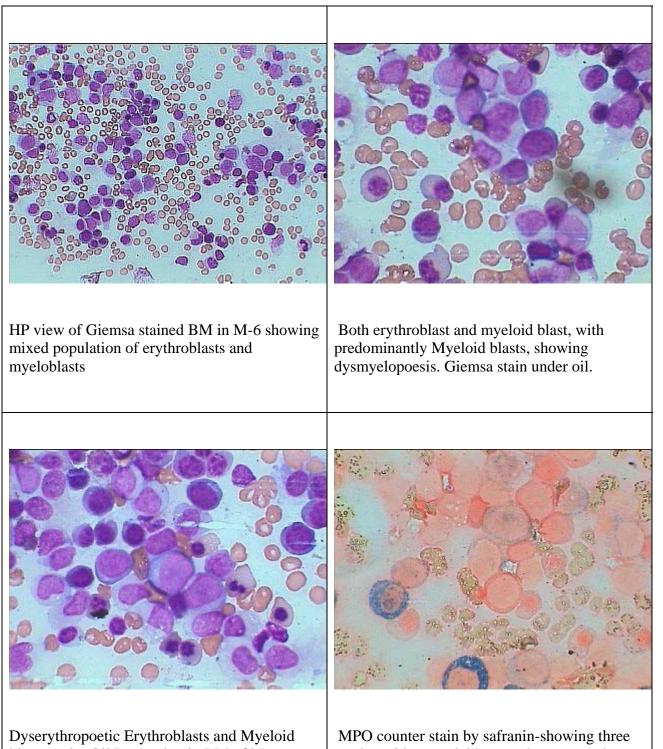

blasts under Oil Immersion in BM of M-6

weak positive myeloblasts and two strongly positive Promyelo and myelocyte with good no. of erythroblasts.