mittee for several years, but acted as its Chairman from February, 1929, until the time of his death. His unceasing work on behalf of overseas post-graduates will not be forgotten by those who were fortunate enough to come into contact with him. Dame Mary Scharlieb, Sir Andrew Balfour, Mr. Dunn, and Dr. Soltau were all loyal supporters of the work of the Fellowship and have been associated with it since its first days.

Conclusion.

The sincere thanks of the Fellowship are due to the President and Council of the Royal Society of Medicine for their continued generosity in placing an office and Committee rooms at the disposal of the Association. Your Honorary Secretaries desire also to thank very heartily the members of the staffs of the various hospitals for their cordial co-operation, and especially those who have taken part in the Special Courses, without whose help it would have been impossible to show the results recorded in this report.

Lastly, the Honorary Secretaries desire to thank sincerely Miss Mary Roy and Miss Mona Worth for their services during the past year.

Signed Herbert J. Paterson, Arthur J. Whiting,

Honorary Secretaries.

FACIO-CERVICAL ACTINOMYCOSIS.

By HAMILTON BAILEY,

F.R.C.S.ENG.

Surgeon, Royal Northern Hospital.

On several occasions medical science has been advanced by late-comers from other walks of life. One such advance was made when Bollinger [1], a veterinary surgeon, embraced the medical profession and found in the necks of men a condition similar to that which he had seen in the mouths of cattle. After Bollinger had led the way lesions due to actinomycosis were found in human patients by clinicians the world over. This has occurred within living memory, as

will be appreciated when we are reminded that the great John B. Murphy [2] reported the first case of actinomycosis in the continent of America.

Two-thirds of all human cases of actinomycosis occur in the neck and face. At the present time this disease is often misdiagnosed, indeed, actinomycosis vies with branchial cyst [3] for the premier place as the most frequently missed lesion in the facio-cervical region. This is a strange concidence for these two conditions are the very ones above all others where the diagnosis can be confirmed with irrefutable precision and scientific accuracy there and then by the clinician himself.

Clinical Features of Facio-cervical Actinomycosis.

There is increasing evidence to show that the ray fungus gains entrance through wound of the mucosa, particularly from the lacerated gum after tooth extraction. Christ [4] saw three consecutive cases actinomycosis following an accidental wound of the mouth. Boyksen [5] has seen two cases develop in old war wounds.

A sinus, or sinuses, about the upper part of the neck or over the jaw (see figs.) particularly indurated sinuses, should arouse suspicion immediately.

The skin about the sinus may appear somewhat mottled. On palpation each burrow feels hard like a strand of whipcords usually enlarged glands are conspicuous by their absence. There is no pain unless the disease is very advanced and nerves become implicated in fibrous tissue. As the disease progresses the patient becomes anæmic. The pus is thin and watery, which brings us to the most important point in the diagnosis of the case.

Clinical Confirmatory Tests.

Method 1.—Collect a drop of pus on a glass slide. Press another slide or a cover slip over it so as to make a sandwich, and hold it to the light. If the sinus has recently



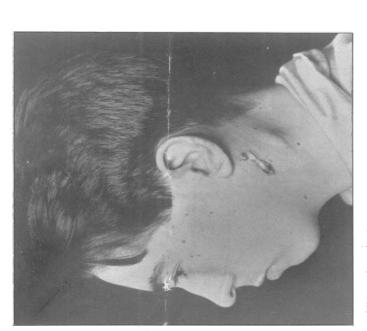

The patient had received treatment for an abscess of the neck. The resulting sinus continued to discharge. "Sulphur granules" easily demonstrated in the pus.



Sulphur granules were easily demonstrated in a sample of pus expressed from the sinus over the jaw.

stration of sulphur granules from pus in above right-hand figure. A granule is seen in each of the four compressed pus drops.

The four compressed pus drops.

The four compressed pus drops. Colour photograph of a clinical demon-



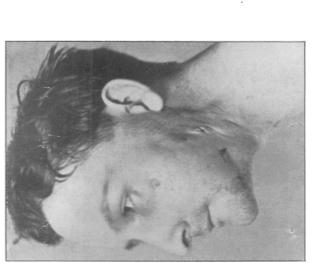

Indurated sinuses spread up the neck to the orbit. Sulphur granules discovered by the test-tube method. This patient had treatment for a dental abscess.



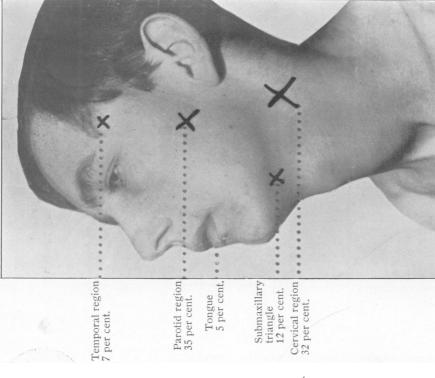

Relative frequency of the initial lesion in cases of facio-cervical actinomycosis. (New and Figi's statistics.)

commenced to discharge, or if an abscess has been recently opened, sulphur granules (see colour figure), which are clumps of the fungus, are often seen.

Method 2.—When a sinus has been discharging for weeks or months the granules are more difficult to demonstrate. Express a few drops of pus from a sinus into a test tube half full of water and plug the tube with a cork. Now shake vigorously, and the elements of pus become emulsified, but sulphur granules are not broken up. They sink to the bottom and can be distinguished by holding the tube up to a strong light. When secondary infection has occurred this process may have to be repeated at intervals of one or two days for some time, but if the case is one of actinomycosis it will not be long before the all-important granules can be demonstrated to everyone's satisfaction.

Modes of Spread.—The disease spreads by direct continuity. It burrows upwards towards the scalp or downwards into the supraclavicular fossa, when the mediastinum is endangered. Spread by the lymphatic stream is practically unknown, and it is truly remarkable that this favourite channel for dissemination of all other infective processes should enjoy such a degree of immunity in in the case of the ray fungus. Late in the course of the disease blood-borne metastases are not very rare, the liver and the brain being the two regions most commonly invaded in this way. Untreated the disease runs a rather chronic, but nevertheless surely fatal course. To recognize it early is to be enabled to cure it regularly.

Treatment.—Bollinger, to whom we owe so much, applying his veterinary knowledge, treated human actinomycosis with massive doses of potassium iodide. The results, on the whole, were good, but a further advance in treatment was made in 1923 when H. Chitty introduced iodized milk therapy. We will proceed to describe the present methods of procedure. An X-ray of the jaw is taken, but in none of the cases which I have seen has there been any bone disease

present. In each of the cases illustrated the radiograms, sometimes repeated, were negative. The dental surgeon attends to carious teeth, erring on the side of extraction rather than repair. Forty-eight hours later the surgeon lays open the sinuses along their course and packs with narrow strips of gauze soaked in iodine. These are removed in forty-eight hours and a gauze dressing is substituted. As soon as the diagnosis has been confirmed intensive iodine therapy is commenced. Three times a day the patient drinks half a pint of iodized milk prepared in the following manner: Five drops of fresh 2 per cent. tincture of iodine are stirred into the cupful of milk, to which, if possible, a teaspoonful of cream has been added. The iodine forms a colourless organic compound with the cream, chemically said to be and iodized fat. The dose of iodine is gradually increased until 10 minims are taken three? times a day in milk. There is no necessity to push the dose of iodine beyond 10 minims, nor is there any method of administering the iodine half as effective as that described by Chitty. For instance, intravenous colloidal of nosed to be superior, is comparatively useposed to be superior, is comparatively useless. The patient can, if necessary, continue his iodine in milk for months. He should be watched for signs of iodism which are characterized by a heavy pain over the frontal sinuses, running from the nose, salivation and erythematous blotches of the skin. Usually the drug is well tolerated, and in \odot addition it acts as a general tonic. As improvement sets in a course of local and general artificial sunlight is beneficial. Under this régime the sinuses soon heal and a cure can be hopefully anticipated except in the most advanced cases.

In the first and second of the cases illustrated the method proved effective. Within six weeks the lesion had completely and permanently healed. In the third case, which was very advanced, progress has been slow, but sure. He is still under treatment.

Even with this treatment there are a few rebellious cases. Implantation of radon seeds or radium itself may be tried, and to judge by the few reported cases radium is highly beneficial.

REFERENCES.

- [1] HARGER, J. R. Surg. Gynec. and Obstet., 1920, xxxi, 305 (Ochsner, A. J., in Discussion.)
- [2] SANFORD, A. H. Journ. Amer. Med. Assoc., 1923, xxxi, 655.
- [3] Bailey, Hamilton. " Branchial Cvsts." London, 1929.
- [4] CHRIST, A. Schweiz. med. Woch., 1925, lv, 643.
- [5] BOYKSEN, A. Zentralbl. f. Chirur., 1928, lv,
- [6] NEW, G. B., and Figi, F. A. Surg. Gynec. and Obstet., 1923, xxxvii, 617.
- [7] CHITTY, H. Brit. Med. Journ., 1926, i, 418.
- [8] Idem. Ibid., 1929, i, 347.
- [9] HALE-WHITE, Sir W. "Materia Medica," 14th Edition, 1915, p. 253, London.

"HAMMER-TOE."

By S. L. HIGGS,

Surgeon, Royal National Orthopædic Hospital; Assistant Surgeon, Orthopædic Department, St. Bartholomew's Hospital, &c.

THE term "hammer-toe" should be confined to that type of flexion deformity which cannot be overcome by simple stretching. It therefore excludes all types of "clawtoes" which are commonly associated with the wearing of short stockings and shoes, or with other foot deformities, such as pes cavus or loss of the transverse arches.

The true "hammer-toe" cannot be straightened by traction because this is prevented by actual contracture of the skin and soft tissues beneath the flexed joint.

CAUSE.

The condition is rarely found in infants. It is an acquired deformity and the chief factor in its development is an over-long toe. If short socks or shoes are worn the projecting toe is pressed back into line with the others and has to assume the flexed position. As growth proceeds this deformity becomes fixed and later on pressure symptoms develop.

TYPES.

The typical "hammer-toe" shows a flexion deformity of the proximal interphalangeal joint whilst the metatarso phalangeal and distal interphalangeal joint are hyper-extended. The only fixed dea formity in this type is the flexed middle joint. This is by far the commonest variety and the easiest to treat.





Occasionally the terminal joint is flexed instead of extended, producing a double flexion deformity.

A third type shows flexion of the terminal strictle/668/128/706600.

Symptoms.

Pain occurs in three situations. Firstly of the common type over the prominent. joint only.



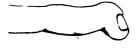

in the common type, over the prominent joint from pressure of the shoe. A corn and underlying bursa develop, and attacks of acute inflammation are not uncommons Secondly, pain may be complained of beneath? the ball of the foot. The hyper-extended first phalanx presses downwards the head of the corresponding metatarsal, leading to loss of the transverse arch and consequent metatarsalgia. Lastly, if the end joint is flexed a painful corn may develop around the nail at the tip of the toe where pressure occurs.

TREATMENT.

The development of a "hammer-toe" can be prevented in children by the wearing of full-length socks or stockings.