Figure 1.1

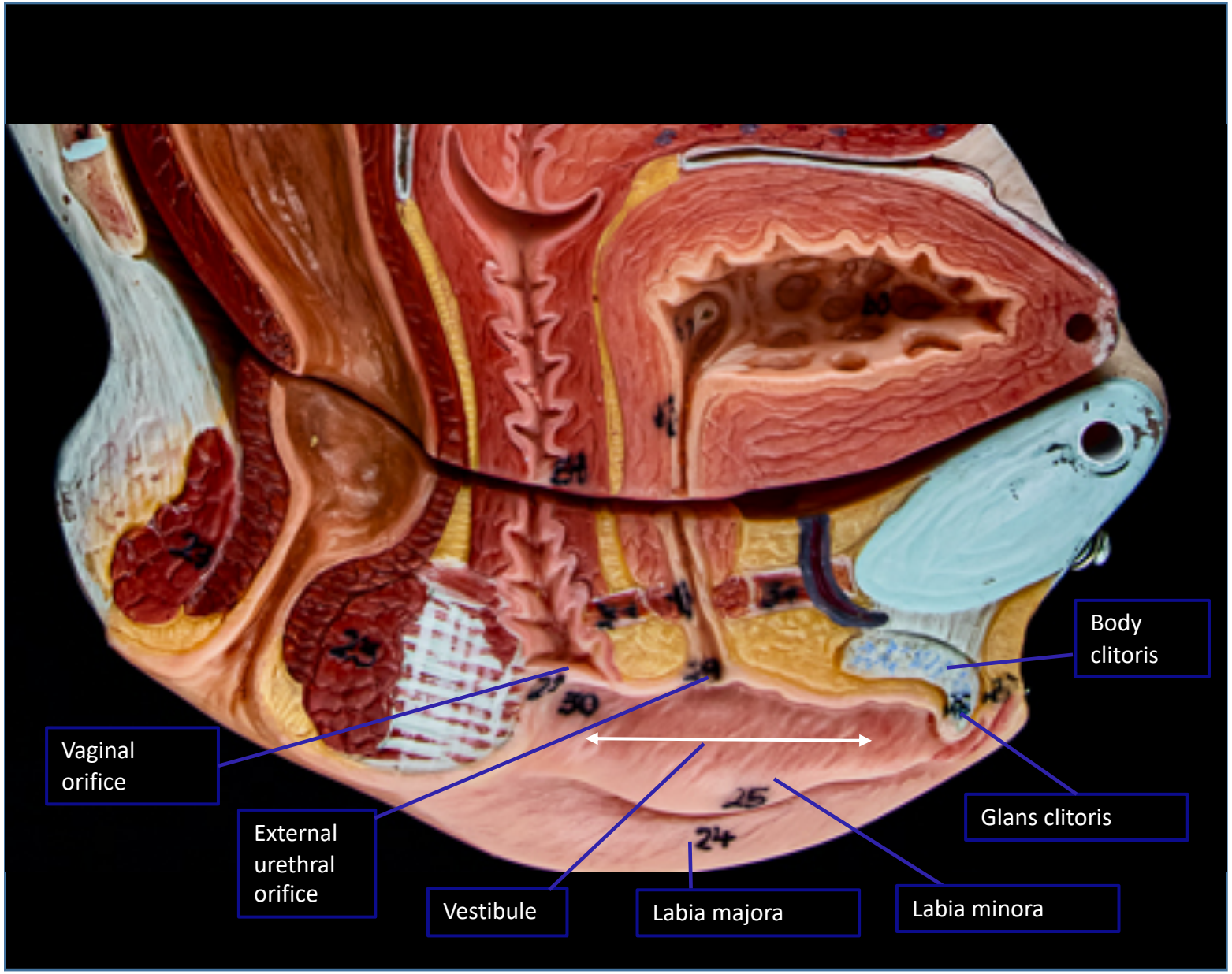
Body clitoris
Vaginal orifice
External urethral orifice
Glans clitoris
Vestibule
Labia majora
Labia minora

Figure 2.1

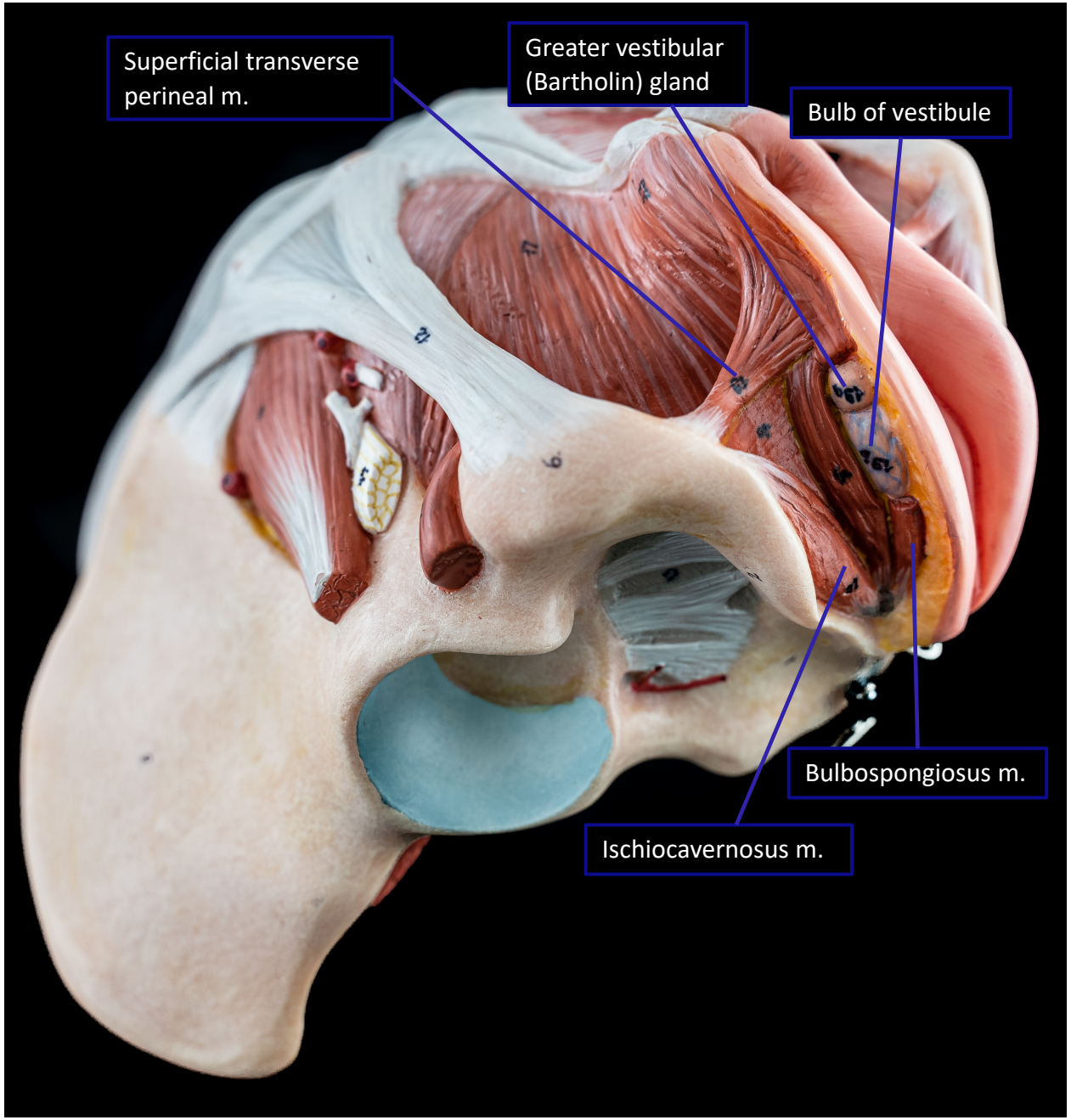

Figure 2.2

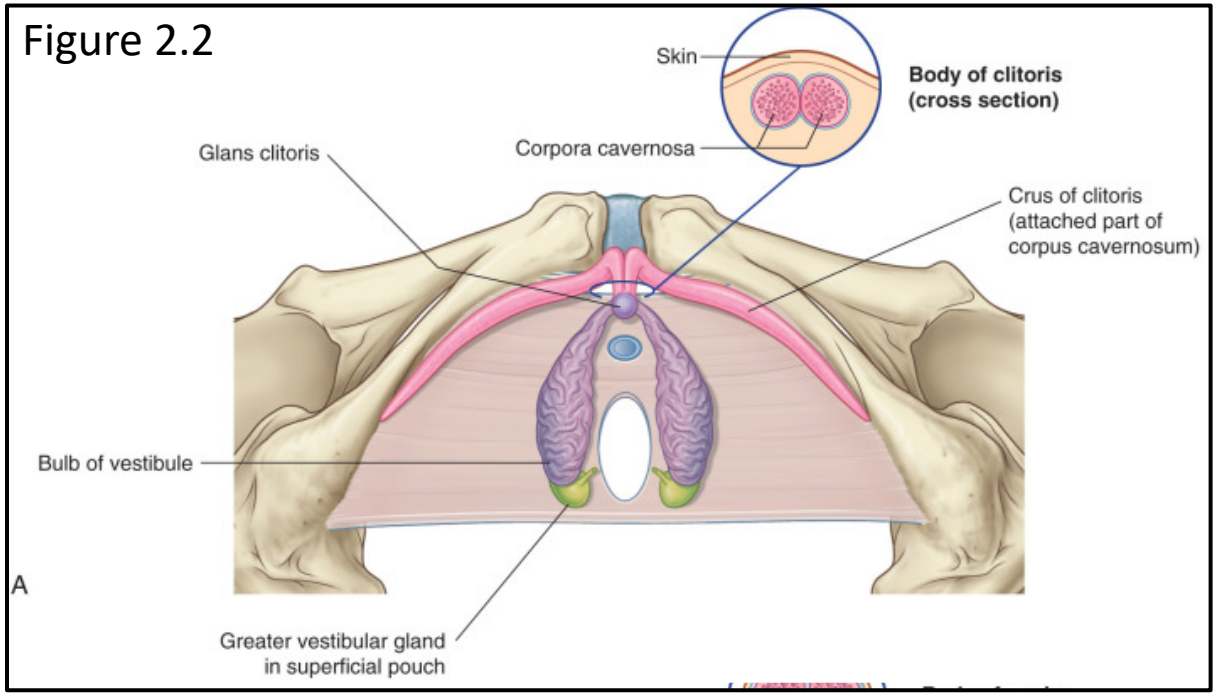

Figure 2.3

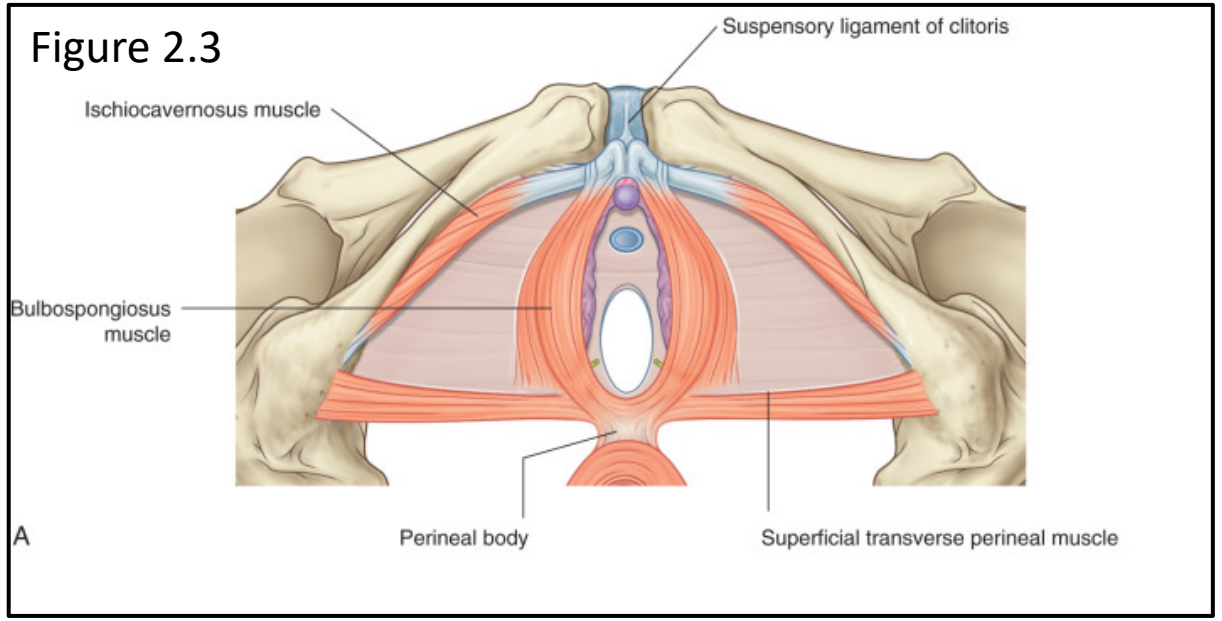

Figure 3.1

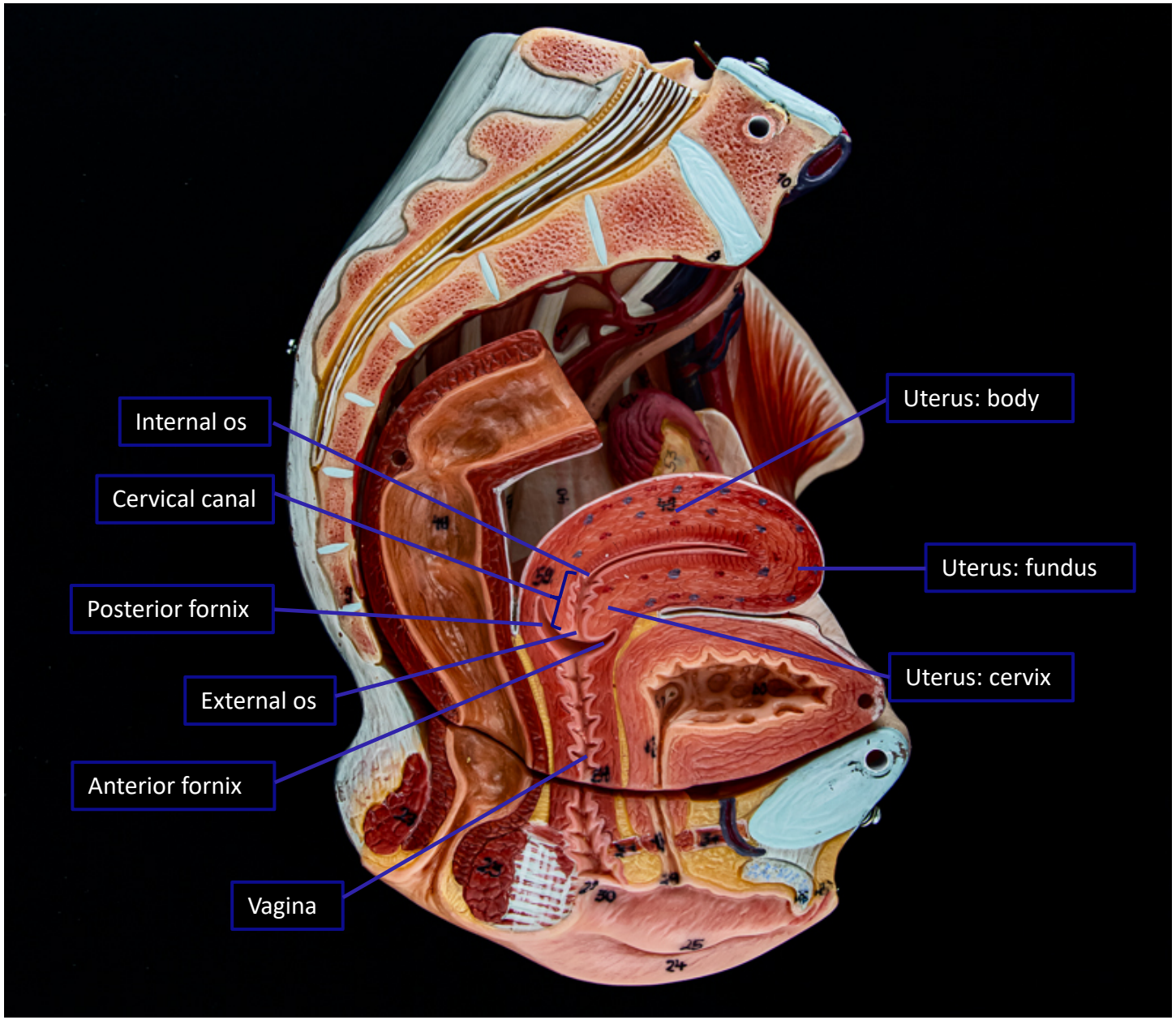
Internal os
Cervical canal
Posterior fornix
External os
Anterior fornix
Vagina
Uterus: body
Uterus: fundus
Uterus: cervix

Figure 4.1

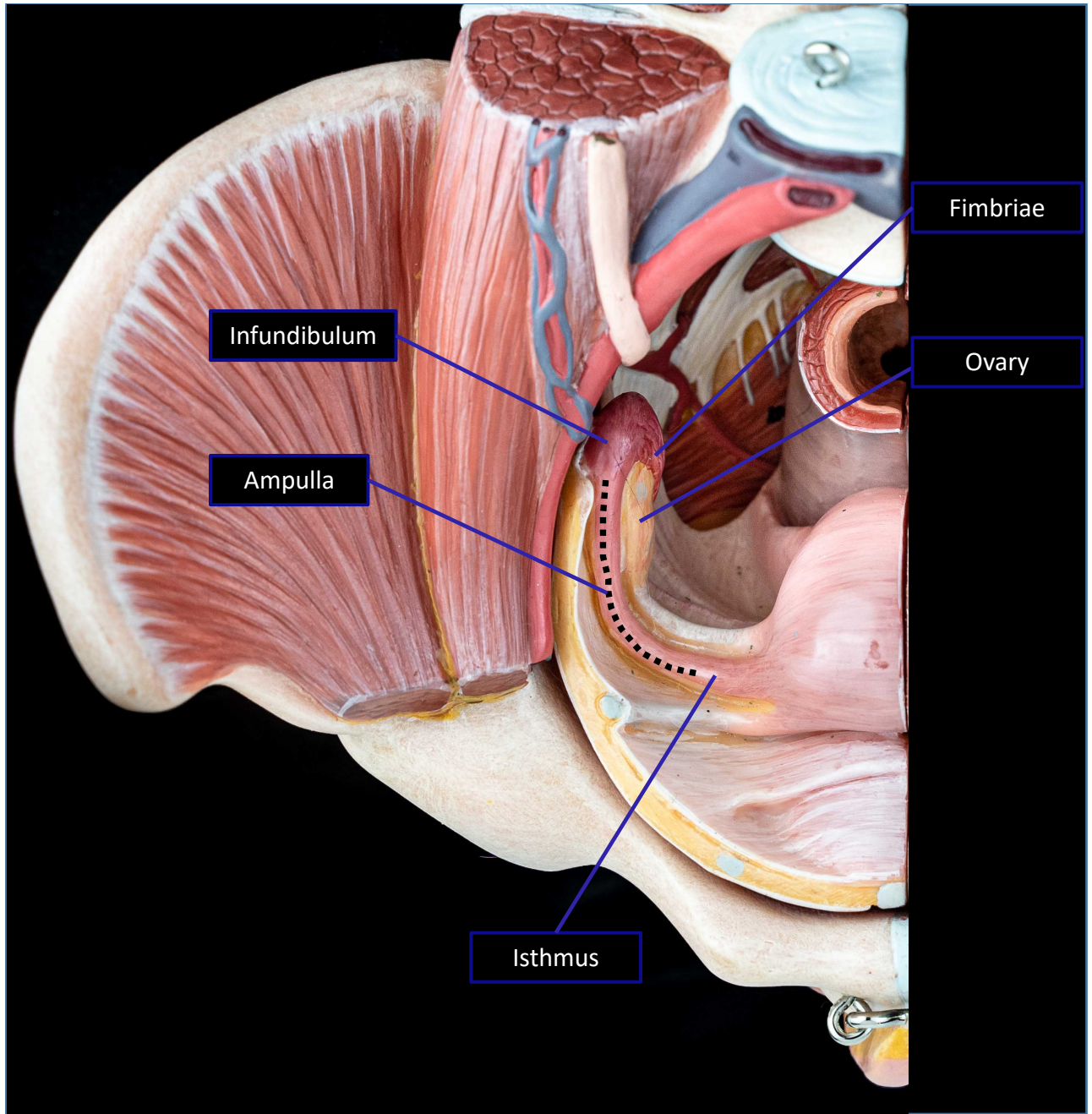

Figure 4.2

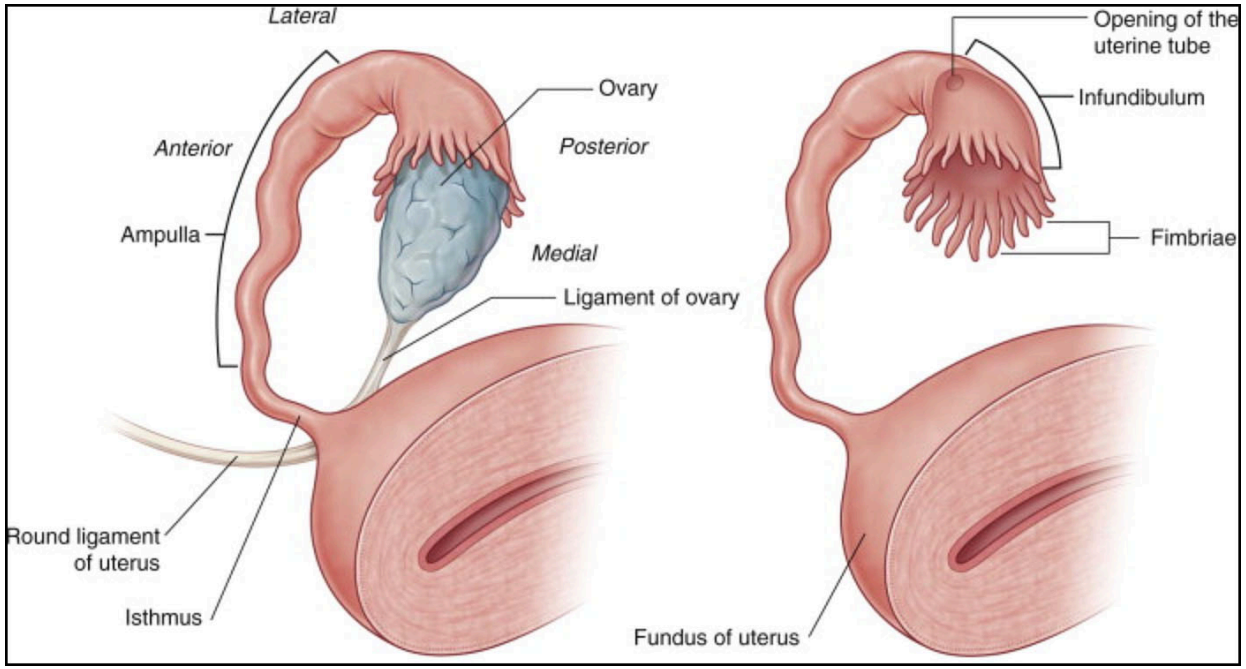

Figure 4.3

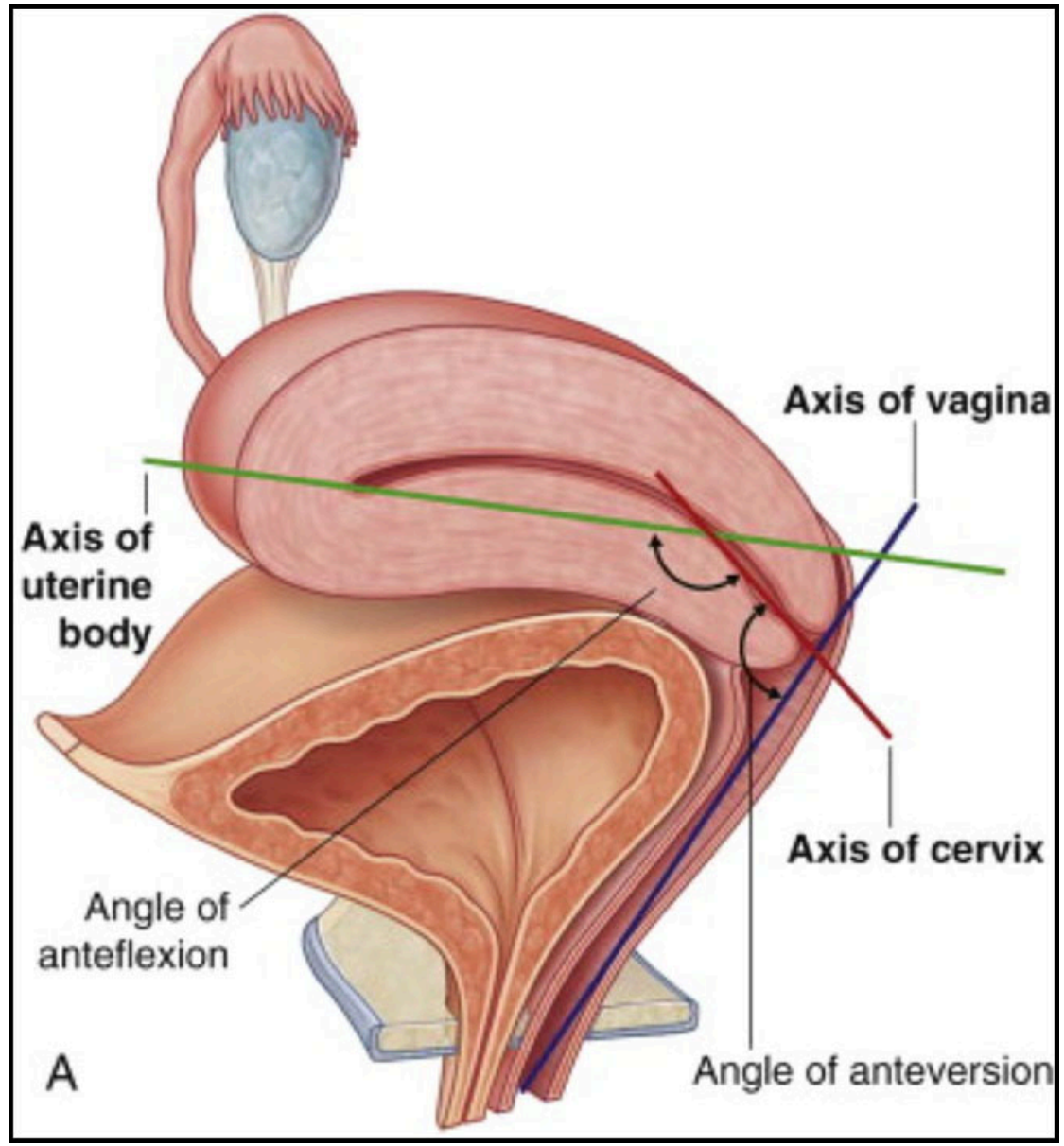
Axis of vagina
Axis of uterine body
Axis of cervix
Angle of anteflexion
Angle of anteversion
A

Figure 5.1

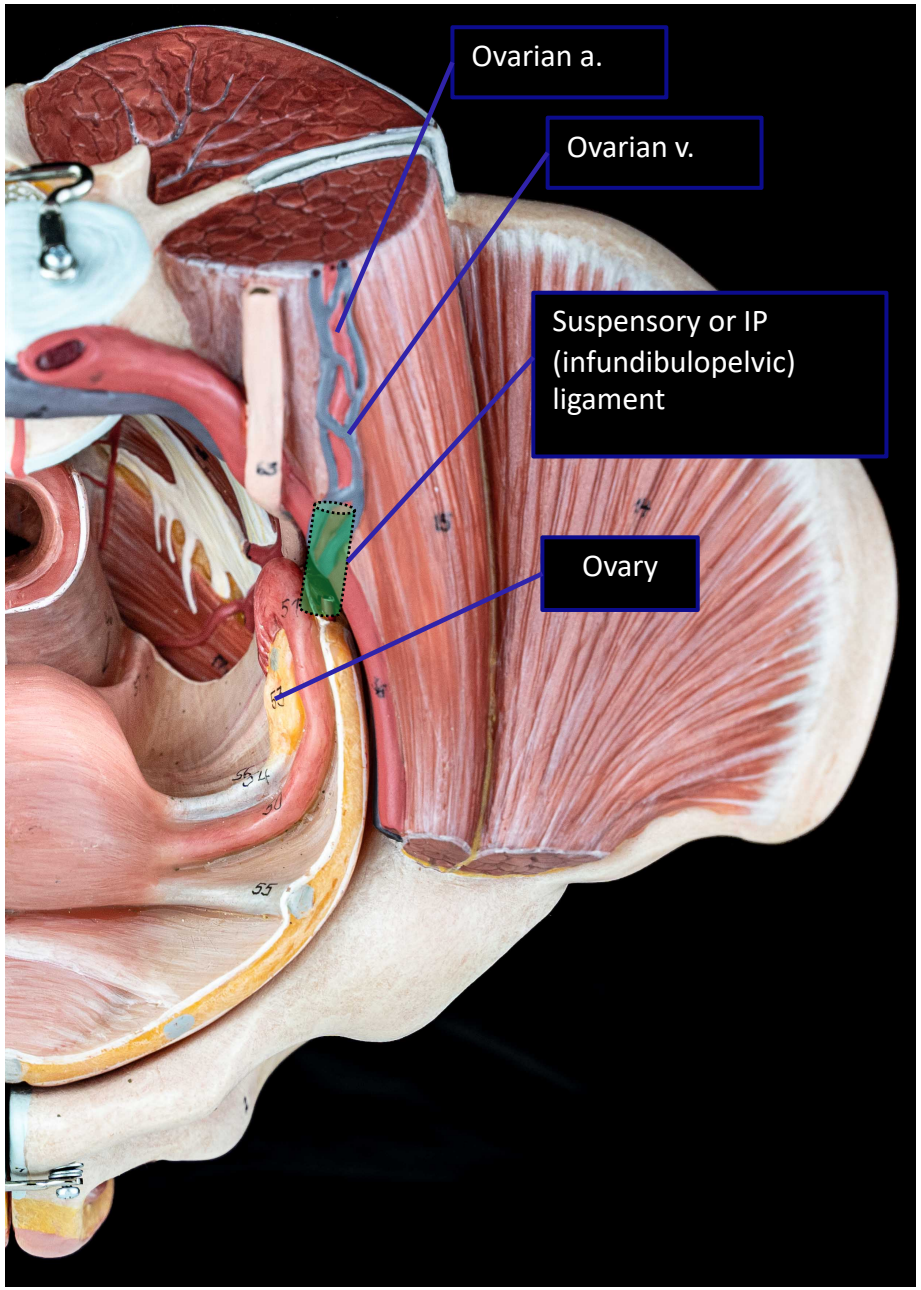

Figure 5.2

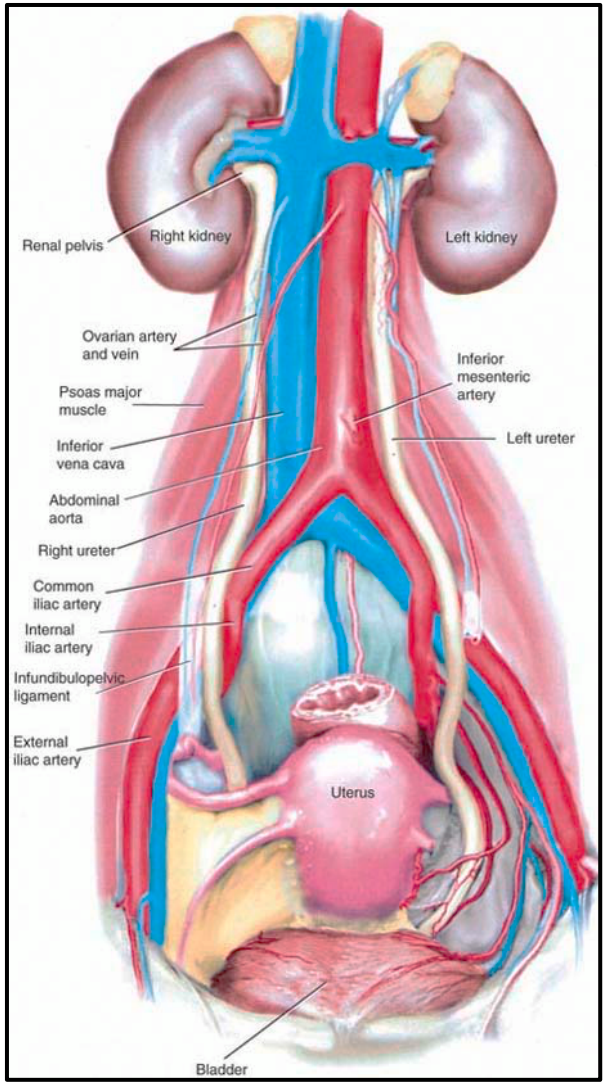

Figure 5.3

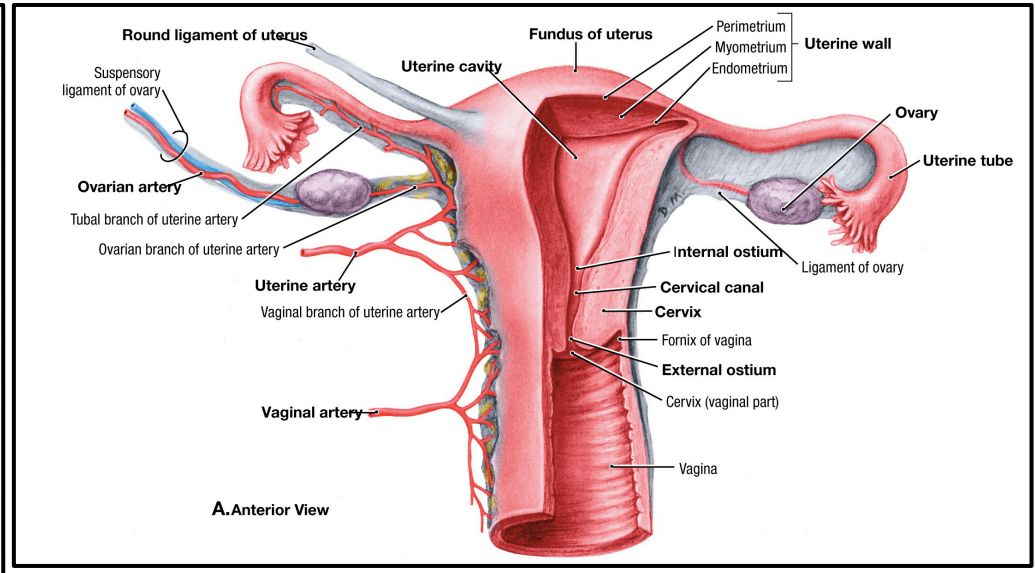

Figure 6.1

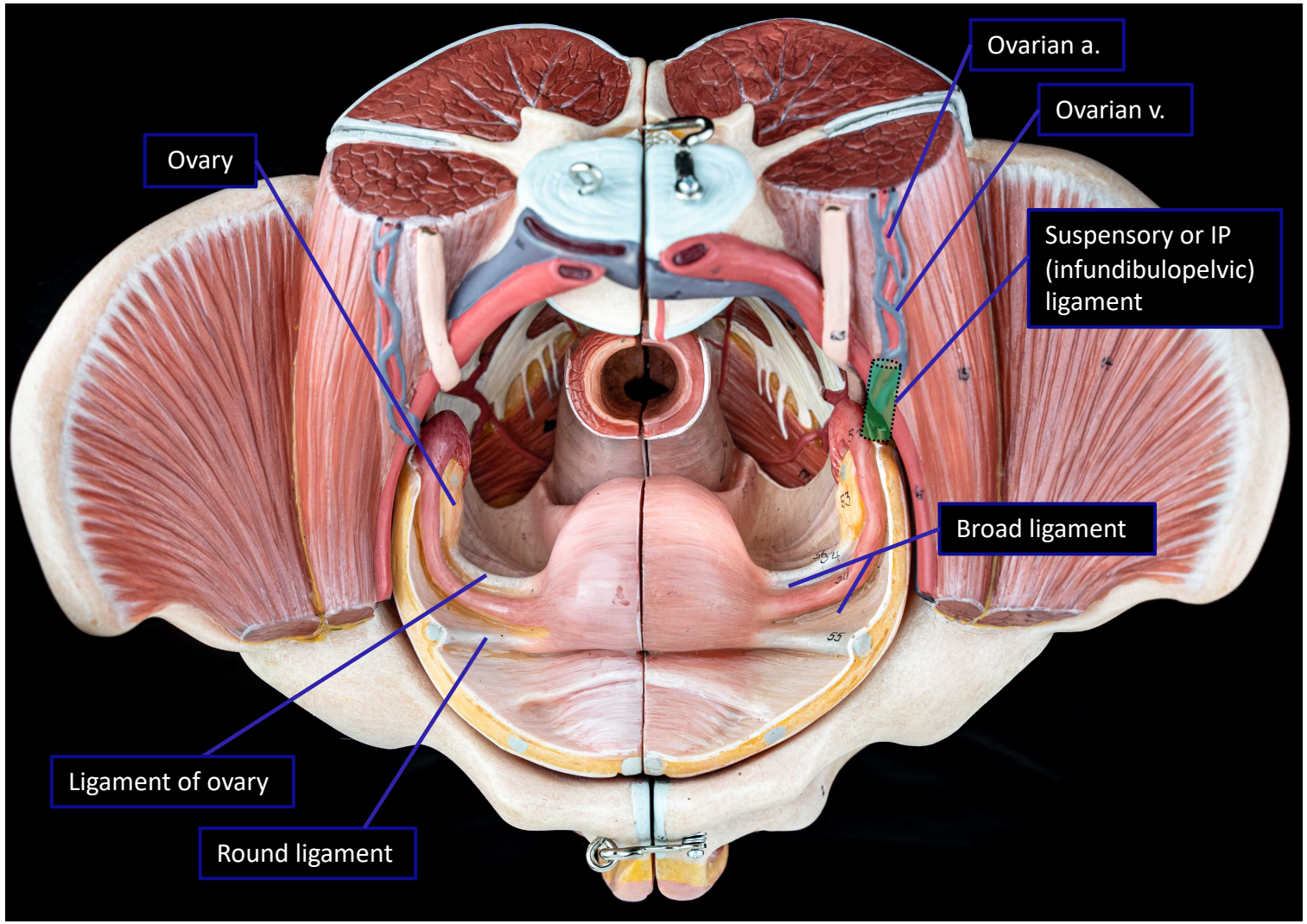
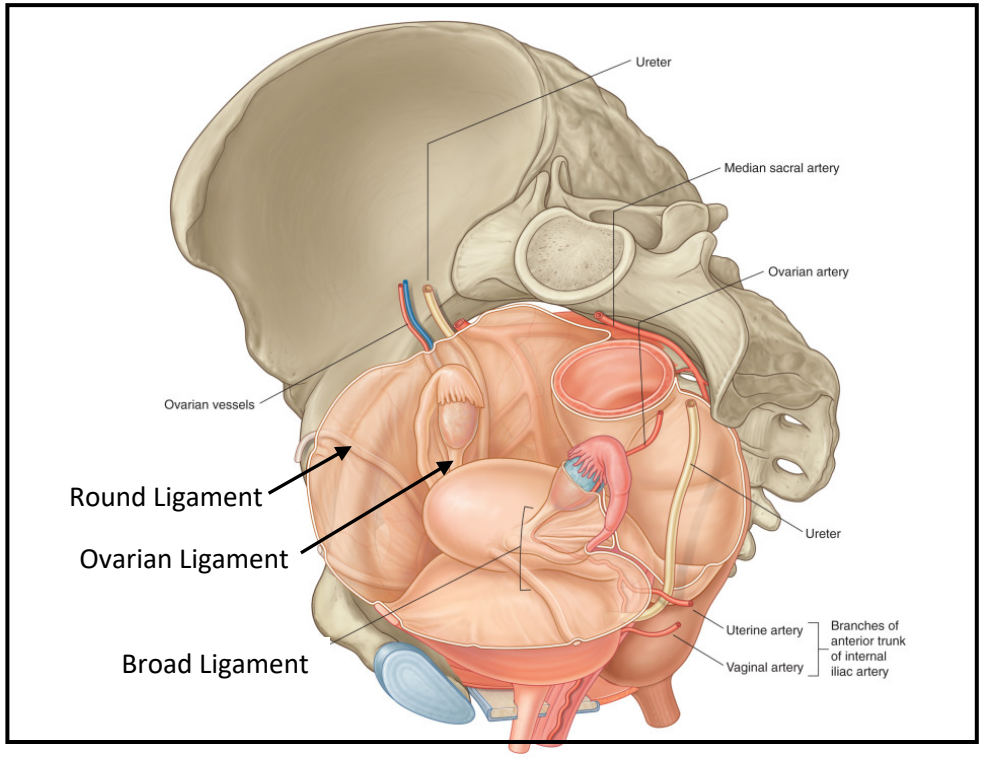
Figure 6.2