Original papers

Endoparasites of pet reptiles based on coprosopic methods

Bartosz Rom, Sławomir Kornaś, Marta Basiaga

Department of Zoology and Ecology, University of Agriculture in Cracow, ul. A. Mickiewicza 24/28, 30-059 Cracow, Poland

Corresponding Author: Bartosz Rom; e-mail: bartosz.rom@student.urk.edu.pl

ABSTRACT. Due to the growing popularity of reptiles as a household animals and the development of numerous reptile farms, they have become a common sight in veterinary clinics. As parasitic infections represent a serious problem among pet reptiles obtained by captive breeding and from pet shops, the purpose of the present study was to determine the species composition of parasites present in reptiles bred privately or in Cracow Zoological Garden, and those obtained from pet shops. Fecal samples collected from 91 reptiles (30 turtles, 40 lizards, and 21 snakes) were examined using the quantitative McMaster method. Parasite eggs or protozoan oocysts were identified in 59.3% of samples. These included the eggs of the Pharyngodonidae, Ascarididae and Rhabditoidea (Nematoda), and Trematoda, as well as oocysts of *Isospora* and *Eimeria*. In addition, pseudoparasites belonging to the Mesostigmata, Demodecidae and Myobiidae were found.

Key words: pet reptiles, endoparasites, coproscopic methods, lizards, snakes, turtles

Introduction

One of the most popular groups of exotic animals found in the home is exotic reptiles. Some are purchased as surplus from private breeders or bought in specialist pet shops, while others have been sourced from the wild. Parasitic infections are common in reptiles, and they are common sight at veterinary practices. Studies on pet reptiles from Slovenia revealed parasitic infection levels of 81.8%, with eight different groups of endoparasites found in 498 of 563 tested turtles (88.5%), 19 groups of parasites (endo- and ectoparasites) in 252 of 331 tested lizards (76.1%) and 12 groups of endoparasites and two species of ectoparasites in 26 of 55 tested snakes (47.3%); the most common type of parasite was the nematode [1]. Elsewhere, the prevalence of endoparasites in tortoises from the Zoological Garden in Wrocław was found to be 81.2%. all of which belonging to the Pharyngodonidae family (Nematoda; Oxyurida) [2]. The lizard species Laudakia caucasia and Laudakia stellio of the Agamidae family from Turkey demonstrated parasite infection levels of 87% and 96%, respectively, with the most prevalent type of parasites in both being nematodes (particularly the Oxyuridae and Ascarididae) [3].

Other than nematodes, one of the most common reptile parasites are the coccidia. Abdel-Wasae [4] found coccidia from the genus Isospora in 64.3% of examined chameleons Chamaeleo calyptratus, one of the most popular species of pet reptiles. Seven species of coccidia from the Eimeria genus were described in snakes (Colubridae) during the period 1998-2000 in Guatemala [5]. Many of the reptiles obtained from the wild come from Africa, and a large number of these are lizards of the Varanus genus. Captive varanidae are often fed rodents that may be infected with parasites such as Trematoda. The prevalence of Trematoda in the Ornate monitor (Varanus ornatus) from Nigeria was 33.3% [6]. In 2002, a new species of Trematoda, Meristocotyle provitellari (Digenea: Meristocotylidae), was found to infect Varanus salvator from the Guanxi region in China [7]. New species of parasites are constantly being described, and many of these can be passed to captive-bred pet reptiles from imported reptiles which have been caught in the wild.

The aim of the study was to estimate the level of gastrointestinal parasite infection in reptiles obtained by different types of breeding.

Materials and Methods

A total of 91 reptiles representing 30 species were examined for the presence of endoparasites. Twenty-seven were housed in the Zoological Garden in Cracow, 34 in pet shops, and 30 in private homes (Table 1). Fecal samples from 91 different reptiles (lizards n=40, snakes n=21, tortoises n=30) were collected from live animals and examined by flotation according to the standard procedure but with the samples being centrifuged at 1200 rpm for five minutes. For flotation, saturated NaCl solution with a specific gravity of 1.2 was used. Samples in McMaster egg counting chambers were observed under the light microscope with 40–400× magnification.

Results

The prevalence of endoparasites in examined reptiles was 59.3%. The highest prevalence was in pet shops (61.8%) and the lowest in private breeding (43.3%), with a prevalence of 51.9% found in the Zoological Garden (Table 2).

In total, coccidian oocysts were found in 15.4% of fecal samples, *Eimeria* sp. (Fig. 1) in 12.1% and *Isospora* sp. in 3.3% (Fig. 2). Coccidia were detected in reptiles from pet shops and private breeding, with very high intensity of infection: mean value 219 695 OPG (range 20–429600 OPG).

The most prevalent parasites were found to be the Pharyngodonidae (Oxyurida), with nematode eggs being found in 46.2% of fecal samples (Fig. 3). The Pharyngodonidae were also detected in lizards and snakes from pet shops and private breeding, and

Table 1. Species, number of individuals and origin of the examined reptiles

Reptiles n=91	Common name	Zoo n=27	Pet shop n=34	Private breeding n=30
Testudines				
Testudo horsfieldii	Horsfield's tortoise	19	1	2
Testudo hermanii	Hermann's tortoise	3		
Testudo graeca	Spur-thighed tortoise	5		
Lacertilia				
Gerrhosaurus major	Sudan plated lizard			4
Tiliqua gigas	Indonesian blue-tongued scink			2
Tiliqua scincoides	Australian blue-tongued scink		2	
Varanus acanthurus	Spiny-tailed monitor		1	
Phelsuma madagascariensis	Madagascar giant day gecko		1	
Phelsuma dubia	Zanzibar day gecko		1	
Gecko gecko	Tokay gecko		1	
Correlophus ciliatus	New Caledonian crested gecko		3	1
Eublepharis macularius	Leopard gecko		3	
Physignathus cocincinus	Chinese water dragon		1	
Pogona vitticeps	Bearded dragon		2	5
Pogona henrylawsoni	Rankin's dragon			1
Chamaeleo calyptratus	Veiled chameleon		4	1
Furcifer pardalis	Panther chameleon			1
Kinyongia fischeri	Fisher's chameleon			1
Basiliscus plumifrons	Plumed basilisk		1	
Iguana iguana	Green iguana	Green iguana		
Anolis equestris	Knight anole		1	1
Serpentes				
Morelia spilota cheynei	Jungle carpet python		1	
Morelia viridis	Green tree python		1	
Python regius	Ball python		2	8
Lampropeltis mexicana	Mexican kingsnake			1
Lampropeltis polyzona	Pueblan milk snake		1	1
Lampropeltis californiae	California kingsnake			1
Orthriophis taeniurus	Beauty rat snake		1	
Pantherophis guttatus	Corn snake		3	
Pituophis catenifer	Pacific gopher snake		1	

Endoparasites of pet reptiles

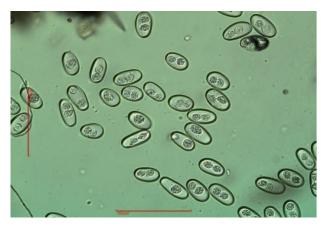

Fig. 1. Eimeria sp. oocysts from Chamaeleo calyptratus

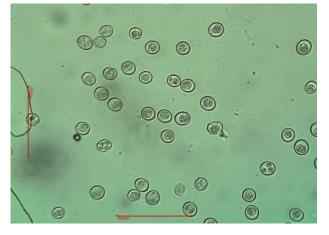

Fig. 2. Isospora sp. oocysts from Phelsuma dubia

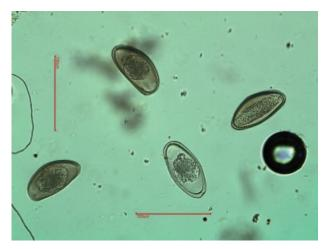

Fig. 3. Pharyngodonidae (Oxyurida) eggs from *Pogona* vitticeps

tortoises from the Zoological Garden. Rhabditoidea eggs were found in 7.7% of samples (Fig. 4). Larvae were present in the fecal samples from one specimen of *Python regius*, obtained from a pet shop.

Only one of the 91 examined specimens, an *Iguana iguana*, was infected by the Ascarididae family. The intensity of infection was 20 EPG.

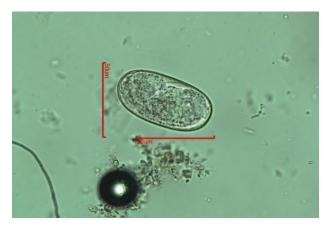

Fig. 4. Rhabditoidea egg from Chamaeleo calyptratus

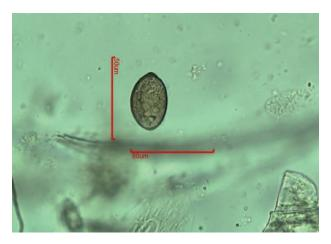

Fig. 5. Trematoda egg from Tiliqua gigas

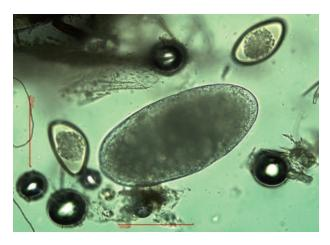

Fig. 6. Mesostigmata (Acari) egg from *Eublepharis* macularius

Trematoda eggs were detected in the faeces of two specimens of *Tiliqua gigas* from a private owner (Fig. 5). The intensity was found to be 90 EPG.

Pseudoparasites were also detected. Eggs of the Mesostigmata (Acari) (Fig. 6) were found in 12.1% samples. *Myobia musculi* was detected in a single *Lampropeltis polyzona*, and *Demodex* sp. in one

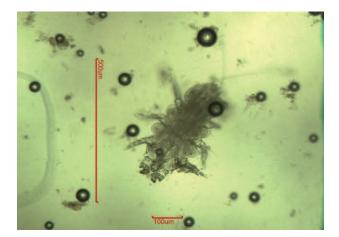

Fig. 7. Myobia musculi (Acari) from Lampropeltis polyzona

specimen of *Pituophis catenifer* (Fig. 7). All of the pseudoparasites were derived from the crickets and rodents eaten by the reptiles.

A small proportion of the reptiles demonstrated some symptoms characteristic of parasitic infection, including weight loss, diarrhea or anorexia. This was particularly true in specimens with a high intensity of coccidian infection.

Discussion

Based on the results of the coproscopic examination, endoparasite infection appears very common in pet reptiles, with 59.3% of them demonstrating signs of infection. Studies on pet reptiles from Slovenia revealed parasitic infection levels of 81.8%, but only 1.5% of them were infected by coccidia [1]. A similar result to the present study was obtained by Papini, who

Table 2. Prevalence of parasites in examined pet reptiles

identified coccidian oocysts in 12.3% of reptiles [8]. In the present study, lizards were much more likely to be hosts of coccidia than any other group of examined reptiles. A study of pet reptiles in Italy identified oocysts of *Eimeria* sp. and *Isospora* sp. only in lizards; snakes and tortoises were not infected [8]. *Eimeria* and *Isospora* are the most common protozoans found in reptiles, with oocysts of *Isospora taizii* having been found in 64.3% of *Chamaeleo calyptratus* from the Republic of Yemen [4] and *Eimeria* sp. (mostly *Eimeria tenella*) in 63% of *Agama agama* from Nigeria [9]. In addition, another type of protozoan, one of the *Choleoeimeria* genus, was found in a captive-bred *Python regius* [10].

The most common parasites of pet reptiles are nematodes, being found to infect over half of the examined animals in the present study, with the most commonly-observed group of nematodes being the oxyurids from the Pharyngodonidae family. The Pharyngodonidae are the only members of the Oxyuroidea superfamily which can infect reptiles [11]. Oxyurid infection was found in reptiles from pet shops, private owners and the Cracow Zoological Garden. According to Rataj et al. [1] the Pharyngodonidae are common parasites of lizards, snakes and tortoises, infecting 649 of 949 studied reptiles. Okulewicz et al. [12] report the presence of Pharyngodonidae in 37.5% of samples taken from lizards, and Papini found oxyurids in only 16% of tested fecal samples [8]. In the present study, the Pharyngodonidae were also found to be more likely to infect lizards than other tested reptiles, with a prevalence of 29.7%.

The Rhabditoidea were also found to be quite

	Testudines (n=30)	Lacertilia (n=40)	Serpentes (n=21)	Total	Prevalence (%)
Parasites					
Isospora sp.	0	3	0	3	3.3
<i>Eimeria</i> sp.	0	10	1	11	12.1
Pharyngodonidae	14	27	1	42	46.2
Ascarididae	0	1	0	1	1
Rhabditoidea	0	5	2	7	7.7
Trematoda	0	2	0	2	2.2
Pseudoparasites					
Mesostigmata	0	8	3	11	12.1
Myobia musculi	0	0	1	1	1
Demodex sp.	0	0	1	1	1

common. All genera in this superfamily have freeliving and parthenogenetic parasitic cycles, and mostly affect the respiratory system. The *Rhabdias* genus has been detected in a number of popular lizard and snake families, such as the Agamidae, Chamaeleonidae, Gekkonidae, Boidae and Colubridae [13]. Previous studies have found them to have a prevalence of only 2.8%. Rataj et al. [1] report the presence of *Strongyloides* sp. (Rhabditoidea) eggs in 0.3% of tested lizards, 5.6% of snakes and 3.7% of tortoises.

In the present study, only one specimen of *Iguana iguana* from the pet shop was found to be infected by members of the Ascarididae. Okulewicz et al. [12] report the presence of Ascarididae eggs in one specimen of *Gonocephalus chamaeleontinus* obtained from wholesale suppliers, which had probably been caught from the wild, giving a prevalence of 0.6% within the tested sample. Ascarididae eggs were also identified in 2.5% of pet reptiles from Germany [13].

The last group of endoparasites detected in our study was the Trematoda. Unfortunately, this species was identified based solely on morphological features, and measurement of the eggs was impossible. Trematoda eggs were also found in fecal samples from an Indonesian bluetongued scythe (Tiliqua gigas) obtained from a pet shop, and which had been caught from the wild. Trematoda are rather unusual parasites of pet reptiles: only 80 infections were found from 949 pet reptiles tested in Slovenia [1]. Pasmans et al. [13] detected Trematoda eggs in 0.6% of examined lizards and snakes.

The reptiles from pet shops examined in the present study were found to be rich in endoparasite species, and this could be attributed to the fact that some were caught from the wild and most had not been dewormed. As well as the helminth species typically found in reptiles, pseudoparasites like Mesostigmata groups, Myobia musculi and Demodex sp. were also detected; these had probably infected the reptiles from insects or rodents in their diet [14]. Similarly, Rinaldi et al. [15] detected various pseudoparasites including Hymenolepis nana, Trichuris murius and Syphacia obvelata in 39.2% of examined snakes, and mite eggss were found in 12% of examined lizards. Raś-Noryńska and Sokół [16] also found eggs of Hymenolepis sp. eggs in the feces of Lampropeltis sp.

In conclusion, endoparasites are common in pet reptiles caught from the wild and in those kept in pet stores. To improve the welfare of these animals, the level of parasitic infections should be monitored and appropriate zoohygienic conditions should be maintained. Reptiles, like other domestic animals, should receive regular veterinary care and be periodically dewormed, because high parasitic invasions can contribute to losses in captive breeding. While the reptiles are being treated the reptiles should be kept on an aseptic substrate like paper towels or lignin, which should be replaced daily. It is also important to regularly inspect faeces in order to determine the effectiveness of treatment [17].

References

- Rataj A.V., Lindtner-Knific R., Vlahović K., Mavri U., Dovič A. 2011. Parasites in pet reptiles. *Acta Veterinaria Scandinavica* 53: 1-20. doi:10.1186/1751-0147-53-33
- [2] Buńkowska K., Okulewicz A., Perec-Matysiak A., Hildebrand J. 2011. Preliminary coproscopic examination of tortoises in the City Zoological Garden in Wroclaw, Poland. *Wiadomości Parazytologiczne* 57: 249-251.
- [3] Yildirimhan H.S., Goldberg S.R., Bursey C.R. 2006. Helminth parasites of the Caucasian Agama, *Laudakia caucasia*, and the Roughtail Rock Agama, *Laudakia stellio* (Squamata: Agamidae), from Turkey. *Comparative Parasitology* 73: 257-262. doi:10.1654/4205.1
- [4] Abdel-Wasae B.M. 2004. Isospora taizii (Apicomplexa: Eimeriidae), a new coccidian parasites from the yemen chameleon (*Chameleon calyptratus*) (Sauria: Chamaeleonidae) in Taiz City, Yemen Republic. Assiut University Bulletin for Environmental Researches 7: 29-34.
- [5] Asmundsson I.M., Duszynski D.W., Campbell J.A. 2006. Seven new species of *Eimeria* Schneider, 1875 (Apicomplexa: Eimeriidae) from colubrid snakes of Guatemala and a discussion of what to call ellipsoid tetrasporocystic, dizoic *Coccidia* of reptiles. *Systematic Parasitology* 64: 91-103. doi:10.1007/s11230-005-9022-6
- [6] Enabulele E.E., Ozemoka H.J., Awharitoma A.O., Aisien M.S.O. 2013. Parasitic infections of the African dwarf crocodile (*Osteolaemu stetraspis*) and the ornate Nile monitor (*Varanus ornatus*) from Nigeria. Acta Parasitologica 58: 191-197.
- doi:10.2478/s11686-013-0131-0
- [7] Wei L., Quink-Kui L., Hsiu-Hui S., Zhao-Zhi Q. 2002. Meristocotyle provitellaria sp. nov. (Digenea: Meristocotylidae) from Varanus salvator in China. Zoological Studies 41: 283-287.
- [8] Papini R., Manetti C., Mancianti F. 2011.

Coprological survey in pet reptiles in Italy. *Veterinary Record* 169: 207. doi:10.1136/vr.d4398

- [9] Wekhe S.N., Olayinka F.O. 1999. The role of Agama agama in the transmission of coccidiosis in poultry. Nigerian Veterinary Journal 20: 34-36.
- [10] Okulewicz A., Kaźmierczyk M., Zdrzalik K. 2014. Endoparasites of exotic snake (Ophidia). *Helminthologia* 51: 31-36. doi:10.2478/s11687-014-0205-z
- [11] Petter A.J., Quentin J.C. 2009. Keys to genera of the Oxyuroidea. In: *Keys to the Nematode Parasites of Vertebrates*. (Eds. R.C. Anderson, A.G. Chabaud, S. Willmott). CABI Pub., Cambridge, UK.
- [12] Okulewicz A., Kaźmierczyk M., Hildebrand J., Adamczyk M. 2015. Endoparasites of lizards (Lacertilia) from captive breeding and trade networks. *Helminthologia* 52: 34-40. doi:10.1515/helmin-2015-0008
- [13] Pasmans F., Blahak S., Martel A., Pantchev N. 2008. Introducing reptiles into a captive collection: The role

of the veterinarian. *The Veterinary Journal* 175: 53-68. doi:10.1016/j.tvjl.2006.12.009

- [14] Wright K. 2009. Differentiation of reptilian parasites and pseudoparasites. NAVC. Comparative imagery. *Exotics* 12: 28-30.
- [15] Rinaldi L., Mihalca A. D., Cirillo R., Maurelli M. P., Montesano M., Capasso M., Cringoli G. 2012. FLOTAC can detect parasitic and pseudoparasitic elements in reptiles. *Experimental Parasitology* 130: 282-284. doi:10.1016/j.exppara.2012.01.011
- [16] Raś-Noryńska M., Sokół R. 2015. Internal parasites of reptiles. *Annals of Parasitology* 61: 115-117.
- [17] Jańczak D., Barszcz K., Toborek M. 2014. Inwazje Isospora amphiboluri u agamy brodatej (Pogona vitticeps). Życie Weterynaryjne 89: 778-780 (in Polish with summary in English).

Received 31 January 2018 Accepted 23 April 2018