NEUROPSYCHOCUTANEOUS DISORDERS

Maren Gaul, DO
Tri County Dermatology

Disclosures

 No relevant financial relationships or conflicts of interest to disclose.

Psychodermatology

 Cutaneous disorders psychiatric in nature, with absence of organic dermatologic causes.

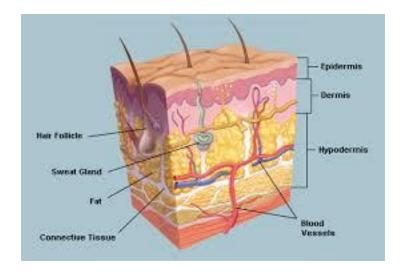

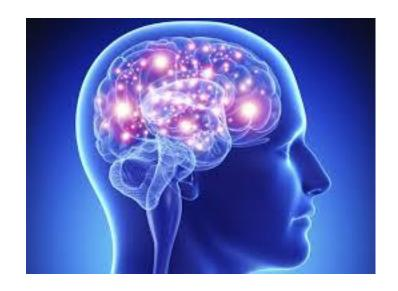

Delusions of Parasitosis

- Firm fixation that he/she has parasitic infection.
 - Close contact may share delusion.
- □ Female: Male 2:1, middle to older age.
- "ziplock sign" patient will often bring in epithelial debris in ziplock as proof.
- Associated with schizophrenia, depression, anxiety, drug/alcohol abuse, dementia and obsessive states.
- May experience sensations of biting, crawling or stinging.
- Practitioner needs to distinguish delusion from substance-induced formication.
- Skin Findings range from none to excoriations, lichenification, prurigo nodularis and/or frank ulcerations.



Delusions of Parasitosis: Management

- Establish rapport with the patient and to address the chief complaint seriously, making sure to do a thorough dermatologic examination.
 - Diagnosis of exclusion, rule out infestation, underlying dermatologic condition.
 - Consider biopsy and laboratory workup to rule out organic etiology.
- Present antipsychotic medication in pragmatic manner.

Delusions of parasitosis: Management

- Psychiatry is preferable but is often rejected by the patient.
- □ Past: Pimozide 1-4mg treatment of choice.
 - SE extrapyramidal & prolonged QT interval
- Newer atypical antipsychotic agents like risperidone and olanzapine are now consider firstline agents.
- □ With appropriate pharmacologic intervention, some literature suggestion 50% of patients will remit.

Psychogenic (neurotic) excoriations

- Unconscious compulsive habit of picking at themselves, so persistent that excoriations develop.
 - Typical on contralateral side of hand dominance.
 - Could be ritualistic or random areas.
- Most common in middle-aged women.
- Different degrees of healing and scarring.

Most commonly associated with depression, obsessive-compulsive disorder and anxiety

disorder and anxiety.

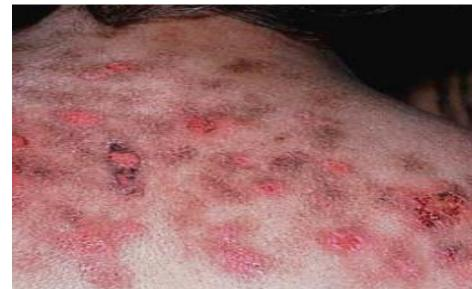

Neurotic Excoriations - Management

- Treatment is difficult, psychiatric and behavioral intervention can be very useful.
- IL corticosteroids, flurandrenolide tape for old lesions.
- On average lasts 5-8 years with exacerbations paralleling stressful events.
- Treatment of choice is doxepin.
 - if major depression is present use antidepressant dose 100mg/day. 50-75mg or 10-20mg per day for elderly also works.
 - If underlying OCD component, consider SSRIs.
- A case study of treatment-resistant excoriation disorder found that the addition of aripiprazole to venlafaxine resolved her disorder.
 - Turner GA, et al. Augmentation of Venlafaxine with Aripiprazole in a Case of Treatment-resistant Excoriation Disorder. *Innov Clin Neurosci.* 2014 Jan;11(1-2):29-31.

Acne Excoriee

- □ Frequently seen in young women.
- Subset of neurotic excoriations.
- Ritualistic picking of acne lesions.
- □ Tx: Doxepin and SSRIs.

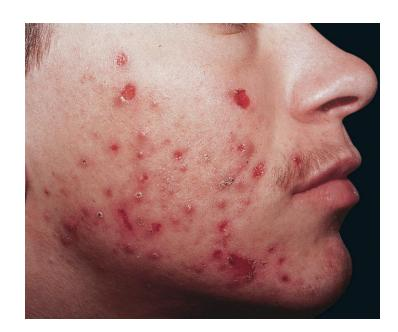

Factitious dermatitis (dermatitis artefacta)

- Self-inflicted cutaneous lesions often induced by foreign objects with intent to elicit sympathy, escape responsibility, or collect financial benefit.
- □ F:M 3:1, typically midlife.
- Most suffer from borderline personality disorder.
- Dermatologic findings that do not match history.
 - Typically located in areas that are easily reached by the hands.

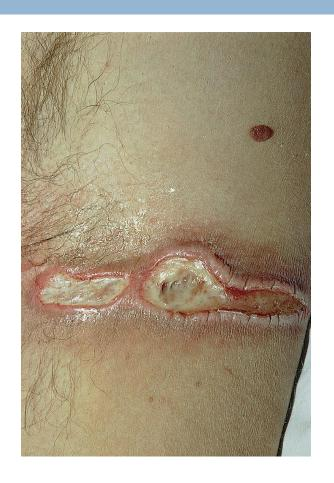

Factitious dermatitis (dermatitis artefacta)

- Various forms and subsets.
- Munchausen syndrome: patients create lesions to match a particular known condition.
- Munchausen by proxy: patients induce lesions and abuse on a child to gain attention.

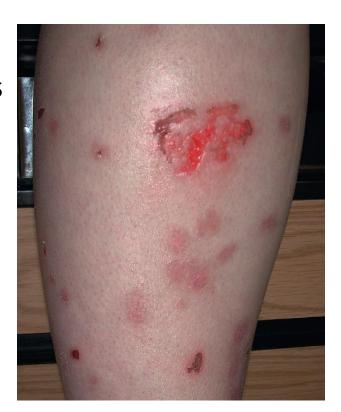

Factitious Dermatitis - Management

- Wound care.
- Exclude possible primary skin disorder.
- Recognize signs of anxiety disorder and signs of depression.
 - Psychiatry, psychotherapy, antidepressant, antianxiety or antipsychotic medications.

Gardner- Diamond syndrome

- Factitial disorder.
- Clinically presents with painful swollen
 ecchymoses at sites of trauma.
- Women with underlying psychiatric disorder.
- Treatment: difficult, psychiatry.

Trichotillomania (trichotillosis or neuromechanical alopecia)

- Neurosis characterized by abnormal urge to pull out hair.
- Commonly affecting the scalp, eyebrows, eyelashes, pubic hair and the beard.
 - On the vertex crown it is known as the "friar tuck" form.
- Nails may show onychophagy.
- Occasionally, trichophagy: patients may eat the hair causing intestinal obstruction with a trichobezoar.
 - Rapunzel syndrome: When the benzoar develops a tail of hair extending to and obstructing the small intestine.

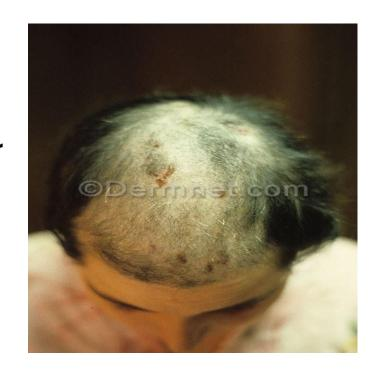

Trichotillomania

- Look for hairs of varying lengths.
- In some patients an area can be shaved to watch hair regrowth.

Epidemiology:

- 8 yo boys, 12 yo girls
- □ F:M 5:1
- Population prevalence 0.6%

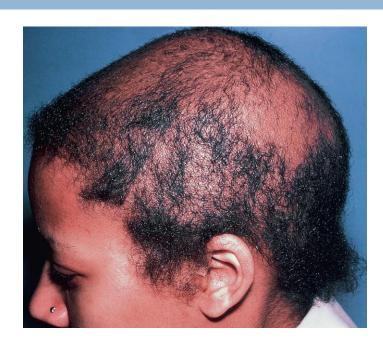

Trichotillomania

Pathology:

- Presence of pigmented hair casts (also seen in traction alopecia).
- Perifollicular lymphocytes, plasma cells and neutrophils are usually sparse or absent.
- Perifollicular hemorrhage occasionally found in early lesions.
- Perifollicular fibrosis late change.
- If the follicle is destroyed, a vertical fibrous tract often remains at the site.
- DDx: Alopecia areata, tinea capitis

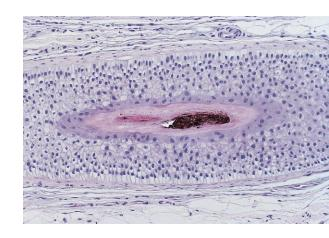

Trichotillomania

Treatment:

- Cognitive-behavioral therapy.
 - Self-monitoring, teaching the patients to do something else whenever they are feeling the urge to pull their hair, relaxation techniques and positive reinforcement.
- Pharmacotherapy with clomipramine and SSRIs.
 - Olanzapine or N-acetylcysteine also show promise.
 - Effects of inositol are currently being studied.

Leppink EW, et al. A double-blind, placebo-controlled study of inositol in trichotillomania. *Int Clin Psychopharmacol.* 2016 Nov 7. [Epub ahead of print]

Dermatothlasia

 Cutaneous compulsion to pinch and rub skin until bruising.

Often a defense to pain at a different location.

Bromidrosiphobia

- Delusion of bromhidrosis.
 - Patient is convinced his/her sweat is creating a repugnant odor keeping people away, despite contrary evidence.
- Male: Female 3:1, average age 25.
- Atypical antipsychotics pimozide may be beneficial.
- Can be an early sign of schizophrenia.

Body dysmorphic disorder

- Excessive preoccupation with having an ugly body part.
- □ 10-14% of dermatology patients.
- Starts commonly in early childhood.
- Patient is preoccupied with slightest defects in appearance.
- Associated with compulsive, ritualistic behaviors.
- Frequently centered around nose, mouth, genitalia, breasts and hair.
- Commonly present for cosmetic surgery evaluation.
- Presence of varying degrees of insight (in contrast to psychosis, where, by definition, there is essentially no insight).
- Associated with depression, somatoform disorder and social isolation.

Body Dysmorphic Disorder -Management

Two categories:

- Obsessive compulsive display OCD behaviors, come in for multiple visits.
 - Tx: SSRI (first line)
- Delusional no insight on their condition.
 - Tx: Antipsychotocs
- Both categories are never satisfied with their surgeries.
- Treatment includes cognitive-behavioral therapy.
 - Harrison et al. Cognitive-behavioral therapy for body dysmorphic disorder: A systematic review and meta-analysis of randomized controlled trials. Clin Psychol Rev. 2016 Aug;48:43-51. doi: 10.1016/j.cpr.2016.05.007.
 - Hollander, et al. Relapse Prevention and the Need for Ongoing Pharmacological Treatment in Body Dysmorphic Disorder. Am J Psychiatry. 2016 Sep 1;173(9):857-9. doi: 10.1176/appi.ajp.2016.16050624.

Scalp dysesthesia

- A subset of "cutaneous dysesthesia syndromes".
- Characterized by pain and burning sensations without objective findings.
- Primarily women middle-age to elderly.
- Associated with cervical spine degenerative disc disease.
- Hypothesized to be from chronic tension on the occipitofrontalis muscle and scalp aponeurosis.
- Treatment is gabapentin and low dose SSRIs.

Burning mouth syndrome (glossodynia, burning tongue)

- A subset of "cutaneous dysesthesia syndromes".
- Burning sensation of oral mucosa without objective skin findings.
- Frequently postmenopausal women.
- Diagnosis of exclusion, rule out other causes.
- Treatment include topical lidocaine, capsaicin, doxepin, and alpha-lipoic acid as well as oral medications (SSRIs, TCAs and gabapentin).
- Low level laser therapy has shown some promise with larger studies needed.
 - Al-Maweri, et al. Efficacy of Low Level Laser Therapy in the Treatment of Burning Mouth Syndrome: A Systematic Review. *Photodiagnosis Photodyn Ther.* 2016 Dec 2. pii: S1572-1000(16)30253-8. doi: 10.1016/j.pdpdt.2016.11.017.

Vulvodynia

- Si/sx: Vulvar discomfort; burning pain; lasts 3 mo or longer.
 - Provoked by physical contact.
- Subtypes: localized and generalized.
- Epidemiology: Typically nulligravid woman in late
 30s.
- Underlying causes must be ruled out (candida, endometriosis, neoplasia, contact dermatitis, hypoestrogenism, neurological etiologies).

Vulvodynia

- Tx: Pt education, psychological support, lubricants, elimination of irritants, antidepressants (SSRIs or TCAs), gabapentin, pregabalin.
- □ Topical analgesics are also a treatment option with a recent study supporting treatment with compounded creams (baclofen 5% & autacoid palmitoylethanolamide 1%).
 - Hesselink K. New topical treatment of vulvodynia based on the pathogenetic role of cross talk between nociceptors, immunocompetent cells, and epithelial cells. J Pain Res. 2016 Oct 3;9:757-762. eCollection 2016.

Trigeminal trophic lesions

- Interruption of peripheral or central sensory pathways of trigeminal nerve, resulting in a slowly enlarging anesthetic unilateral ulcer on nasal ala or adjacent cheek.
 - Nasal tip is spared.
- Biopsy to exclude tumor or infection.
- Etiology: ulcer is typically due to self-inflicted trauma to anesthetic skin.

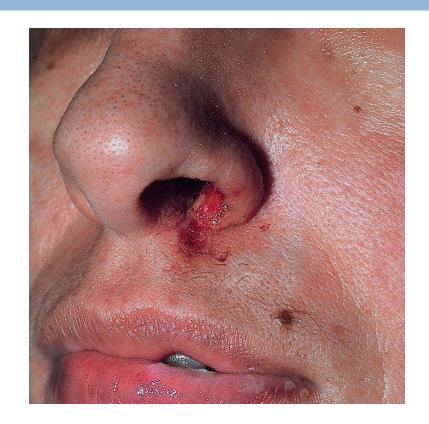

Trigeminal trophic lesions

- Tx: Prevention by occlusion and psychotrophic medicine.
- Carbamazepine has also been investigated as a potential treatment option.
 - □ Upshaw WN, Bilyeu CW. Carbamazepine as a Treatment for Trigeminal Trophic Syndrome: A Case Report and Literature Review. *Psychosomatics*. 2015 Sep-Oct;56(5):580-2. doi: 10.1016/j.psym.2015.05.004. Review.
- A recent case report displayed successful treatment of TTS with a thermoplastic dressing.
 - Brewer JD, et al. The Treatment of Trigeminal Trophic Syndrome With a Thermoplastic Dressing. Dermatol Surg. 2016 Mar;42(3):438-40. doi: 10.1097/DSS.0000000000000636.

References

- □ Dermatology Bolognia 3rd edition Chapter 7
- Andrew's Dermatology 12th edition Chapter 4
- □ Sima Jain Dermatology 2012 p. 151

Acknowledgements

- Program director: Schield Wikas, DO
- Assistant program director: Erine Kupetsky, DO
- Coresidents:
 - Cole Cahill, DO
 - Stephie Campbell, DO
 - □ Olga Demidova, DO
 - Laura Jordan, DO