

### Imaging in the Evaluation of Esophageal Trauma Including Surgery

Ali Salehpoor, MD, Masoud Shiehmorteza, MD, Martha Terrazas, MD, and William Thompson, MD

After participating in this educational activity, the radiologist should be better able to describe an approach to the imaging evaluation of suspected esophageal perforation and identify key imaging features of native and neoesophageal rupture.

Category: Gastrointestinal Modality: Multiple

**Key Words:** Esophageal Perforation, Esophageal Rupture, Boerhaave Syndrome, CT Esophagography, Fluoroscopic Esophagography, Esophagectomy, Postoperative Leak

Esophageal perforation and anastomotic leak of the postsurgical esophagus place patients at significant risk for morbidity and mortality, requiring prompt and accurate diagnosis through imaging. Plain radiographs may be obtained during the initial evaluation of symptoms but have low sensitivity and specificity for esophageal perforation. With clinical suspicion for perforation, CT with oral contrast should be obtained initially due to its high sensitivity, utility in surgical planning, and usefulness in evaluating underlying causes or other etiologies for symptoms. With a negative CT, perforation is ruled out and subsequent fluoroscopic esophagography is unnecessary. In patients with postsurgical anatomy such as esophagectomy, diagnosis is difficult and concurrent review of CT and fluoroscopy is more sensitive than either modality alone.

Esophageal perforation or rupture is a rare but potentially life-threatening condition with a variable clinical presentation

and significant morbidity and mortality, especially with delay in diagnosis.<sup>1-3</sup> It is defined as a full-thickness tear of the esophagus and most commonly results from iatrogenic causes including endoscopy or intraoperative injury and less commonly from foreign body ingestion, trauma, caustic substance ingestion, malignancy, and after repeated and forceful vomiting, known as Boerhaave syndrome (Table 1).<sup>2</sup> Because of a relative anatomic weak point at the margin of esophageal muscle fibers, the distal left posterolateral wall is the point of rupture in most spontaneous perforations.<sup>4,5</sup> Symptoms may vary depending on the location of the perforation and include chest pain, dysphagia, epigastric, back, and shoulder pain, pain with neck movement, dyspnea, and crepitus resulting from subcutaneous emphysema (chest pain, vomiting, and subcutaneous emphysema are known as Mackler's triad).<sup>2,6</sup> In advanced presentations, systemic signs of fever, tachycardia, and hypotension may be present.

Esophageal perforation or rupture is a rare but potentially life-threatening condition with a variable clinical presentation and significant morbidity and mortality, especially with delay in diagnosis.

Conditions that are associated with higher risk for perforation include esophageal malignancy, strictures, achalasia, gastroesophageal reflux disease, scleroderma, and hiatal hernias (Table 1).<sup>2</sup> Previous research has demonstrated the importance of timely diagnosis and treatment

Lippincott Continuing Medical Education Institute, Inc., is accredited by the Accreditation Council for Continuing Medical Education to provide continuing medical education for physicians. Lippincott Continuing Medical Education Institute, Inc., designates this enduring material for a maximum of 2 *AMA PRA Category 1 Credits*<sup>TM</sup>. Physicians should claim only the credit commensurate with the extent of their participation in the activity. To earn CME credit, you must read the CME article and complete the quiz and evaluation on the enclosed answer form, answering at least seven of the 10 quiz questions correctly. This continuing medical education activity expires on July 30, 2024.

Dr. Salehpoor is a Resident, Dr. Shiehmorteza is Assistant Professor, Dr. Terrazas is Assistant Professor, and Dr. Thompson is Professor, Department of Radiology, MSC10 5530, 1 University of New Mexico, Albuquerque, NM 87131; E-mail: aasalehpoor@salud.unm.edu.

All authors, faculty, and staff have no relevant financial relationships with any ineligible organizations regarding this educational activity.

#### **Co-EDITORS**

Biren A. Shah, MD Detroit Medical Center bshah@dmc.org

Paul J. Spicer, MD University of Kentucky paul.spicer4@uky.edu

#### **SECTION EDITORS**

Aiden Abidov, MD John D. Dingell VA Medical Center

Gulcin Altinok, MD Detroit Medical Center

Steven L. Blumer, MD, MBA

Nemours Children's Hospital, Delaware

Liem T. Bui-Mansfield, MD

Uniformed Services University of the Health Sciences

**Ishani Dalal, MD** Henry Ford Hospital

Adrian Dawkins, MD University of Kentucky

Prachi Dubey, MBBS, MPH Houston Methodist Hospital

Christopher Fung, MD University of Alberta

Janice Y. Jeon, MD MedStar Georgetown University Hospital

James T. Lee, MD University of Kentucky

Haresh Naringrekar, MD Thomas Jefferson University

Rakesh Navuluri, MD University of Chicago

Sheena Saleem, MD Children's Hospital of Michigan

Michael Seidler, MD University of Alberta

Sameer Tipnis, PhD Medical University of South Carolina

William Thompson, MD University of New Mexico

**EDITOR EMERITUS** Robert E. Campbell, MD

Table 1. Causes of and Risk Factors for Esophageal Perforation		
Causes	Risk Factors	
latrogenic (most common)—endoscopy, intraoperative injury	Gastroesophageal reflux disease	
Spontaneous after severe vomiting (Boerhaave syndrome)	Malignancy	
Foreign body ingestion	Esophageal stricture	
Caustic substance ingestion	Achalasia	
Malignancy	Hiatal hernia	
Trauma (blunt or penetrating)	Scleroderma	

in reducing mortality from perforations; however, accurate and early diagnosis remains challenging due to nonspecific presenting symptoms.<sup>7-9</sup> Given the increased mortality with delayed diagnosis, imaging studies performed in the emergency department should be high in both sensitivity and specificity. Traditionally, fluoroscopic esophagography has been used in the initial evaluation of suspected esophageal perforation, with CT esophagography performed to confirm leak and guide possible surgical management.<sup>4,7</sup> Studies have shown that CT esophagography has superior sensitivity and negative predictive value for esophageal perforations and is much less time, resource, and personnel intensive compared with fluoroscopy.<sup>3,4,7,10</sup>

The published literature is limited regarding the appearance of esophageal perforations in both the native and postsurgical, or neoesophagus, on different imaging modalities. The purpose of this article is to summarize the evaluation of esophageal injury, including the use of fluoroscopy compared with CT, and review the positive findings of both native and neoesophageal perforations in various imaging modalities (Tables 1–3). Our algorithm for the evaluation of patients with suspected pharyngeal and esophageal perforations is shown in Figure 1.

# Table 2. Imaging Findings ofEsophageal Perforation on PlainRadiograph, Fluoroscopy, and CT

Imaging Modality	Imaging Findings
Plain radiography	Pneumomediastinum— lucency visualized superolateral to heart, great vessels
	Air visualized along superior diaphragm
	Subcutaneous emphysema
	Pneumopericardium
Fluoroscopy	Extravasation of oral contrast
	Periesophageal air or fluid collections
СТ	Pneumomediastinum
	Subcutaneous emphysema
	Extravasation of oral contrast
	Esophageal thickening
	Loculated air or fluid collections
	Pleural effusion
	Opacification of surgical drains by contrast in postsurgical patients

The continuing education activity in Contemporary Diagnostic Radiology is intended for radiologists.

Contemporary Diagnostic Radiology (ISSN 0149-9009) is published bi-weekly by Wolters Kluwer Health, Inc. at 14700 Citicorp Drive, Bldg 3, Hagerstown, MD 21742. Customer Service: Phone (800) 638-3030; Fax (301) 223-2400; E-mail: customerservice@lww.com. Visit our website at LWW.com. Publisher, Sharon Zinner.

## 🕒 Wolters Kluwer

Copyright © 2022 Wolters Kluwer Health, Inc. All rights reserved. Priority Postage paid at Hagerstown, MD, and at additional mailing offices. POSTMASTER: Send address changes to *Contemporary Diagnostic Radiology*, Subscription Dept., Wolters Kluwer, P.O. Box 1610, Hagerstown, MD 21740.

PAID SUBSCRIBERS: Current issue and archives (from 1999) are available FREE online at www.cdrnewsletter.com.

Subscription rates: *Individual*: US \$786; international \$1248. *Institutional*: US \$1687, international \$1885. *In-training*: US resident \$156 with no CME, international \$178. GST Registration Number: 895524239. Send bulk pricing requests to Publisher. *Single copies*: \$73. COPYING: Contents of *Contemporary Diagnostic Radiology* are protected by copyright. Reproduction, photocopying, and storage or transmission by magnetic or electronic means are strictly prohibited. Violation of copyright will result in legal action, including civil and/or criminal penalties. Permission to reproduce in any way must be secured in writing; go to the journal website (www.cdrnewsletter.com), select the article, and click "Request Permissions" under "Article Tools," or e-mail customercare@copyright.com. **Reprints:** For commercial reprints and all quantities of 500 or more, e-mail reprintsolutions@wolterskluwer.com. For quantities of 500 or under, e-mail reprints@lww.com, call 866-903-6951, or fax 410-528-4434.

Opinions expressed do not necessarily reflect the views of the Publisher, Editor, or Editorial Board. A mention of products or services does not constitute endorsement. All comments are for general guidance only; professional counsel should be sought for specific situations. Indexed by Bio-Science Information Services.

Imaging Modality	Benefits	Limitations
Plain radiography	Quickly and easily obtained	Lower sensitivity
	Not resource intensive	Limited in identifying site of perforation
		Limited in assessing underlying cause of perforation
Fluoroscopy	Complementary to CT in evaluating postsurgical patients	Time and resource intensive
	Able to discern contained leaks from redundant stomach in postsurgical patients	Requires patient participation and exertion
		Requires radiologist experienced in fluoroscopy
		Does not evaluate nonesophageal causes of symptoms
		Risk of pulmonary edema with water-soluble contrast aspiration and mediastinitis with use of barium
СТ	Sensitive for small-volume extraluminal air	In postsurgical patients, difficult to differentiate between signs of perforation and normal postoperative findings
	Less time and resource intensive than fluoroscopy	
	Able to identify site of perforation and aid in surgical planning	
	High sensitivity allows negative examination to rule out perforation	
	Able to assess underlying etiology or nonesophageal causes for symptoms	

#### **Imaging of Esophageal Perforation**

#### **Plain Radiography**

Owing to the speed and ease of acquisition, plain radiography may be the first imaging study obtained in the evaluation of possible esophageal perforation. Upright views of

the chest and supine views of the abdomen may reveal lucency suggestive of extraluminal air or pneumomediastinum, and possible findings include air visualized as lucency superolateral to the heart, surrounding the great vessels, or along the superior diaphragm on an upright chest radiograph

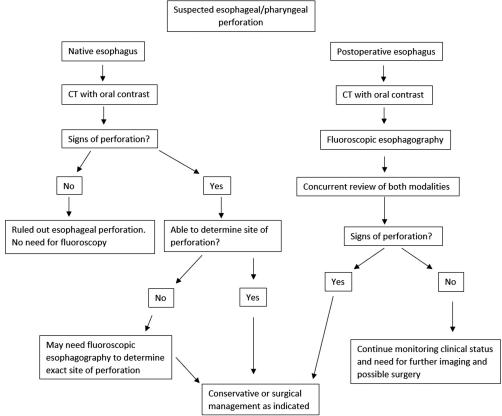

Figure 1. Imaging approach in patients with clinical suspicion for esophageal perforation.

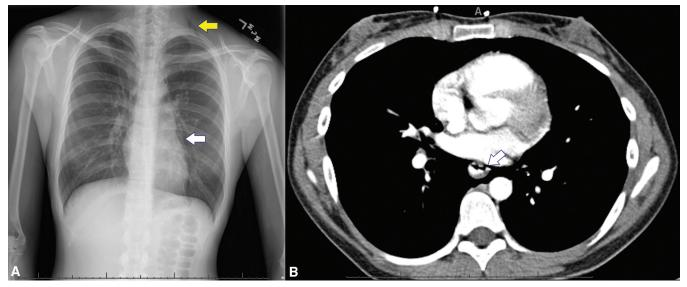

**Figure 2.** Chest radiograph and subsequent CT scan in a patient with a history of repeated vomiting after alcohol binge. *A*: Upright chest radiograph demonstrating pneumomediastinum with subcutaneous emphysema of the neck (*yellow arrow*) and pneumopericardium (*white arrow*). *B*: Axial CT image of the chest demonstrating a subtle area of focal disruption/tear (*arrow*) in the left anterolateral distal esophagus, which is consistent with Boerhaave syndrome.

(Figure 2 and Table 2).<sup>11,12</sup> Limitations of plain radiographs in evaluating hollow viscus perforation include its lower sensitivity, especially for smaller volumes of free air, limited utility in assessing the site of perforation, and limited ability to assess for an underlying cause (Table 3).<sup>11,13</sup>

#### Fluoroscopic Esophagography

Fluoroscopic esophagography has historically been used as the initial imaging modality for detection of esophageal perforation and is indicated per the American College of Radiology appropriateness criteria.<sup>7,14,15</sup> It is also used to assess for pharyngeal leak after trauma and sometimes obtained routinely in the postoperative period to evaluate for leak. Water-soluble oral contrast has a false-negative rate of up to 10% but is used before barium in the setting of possible perforation to reduce the risk of barium-induced mediastinitis.<sup>2</sup> If esophagography with water-soluble contrast is negative, then it should be repeated with barium due to its higher sensitivity for detecting perforation (Figure 3).<sup>7,14,16</sup> Imaging findings include extravasation of oral contrast or periesophageal air or fluid collections in the case of contained leak (Table 2). There are several notable drawbacks to the use of fluoroscopic esophagography in the evaluation of possible perforation: it requires the use of a fluoroscopy suite, is more time and resource intensive compared with CT, requires the patient to be able to swallow oral contrast and reposition themselves

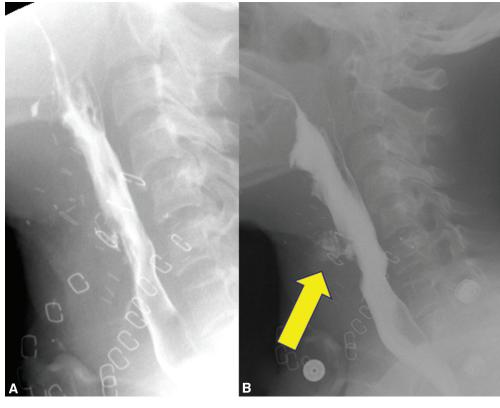

**Figure 3.** Postoperative leak not shown by water-soluble contrast. *A*: Esophagogram with water-soluble contrast in the postsurgical patient without evidence of leak. *B*: Subsequent barium esophagogram of the same patient showing extravasation of contrast (*arrow*) confirming postoperative leak.

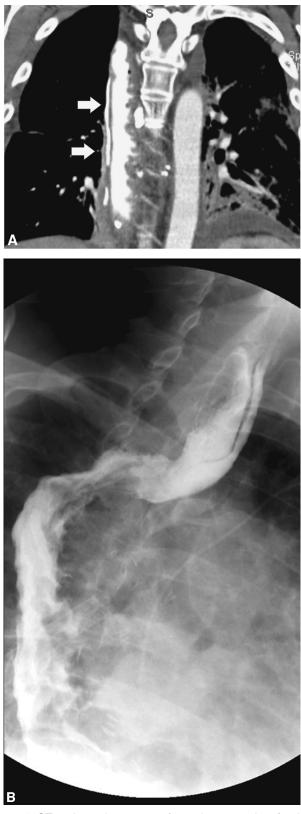

**Figure 4.** CT and esophagogram of a patient 5 weeks after lvor-Lewis esophagectomy representative of a false-negative esophagogram. *A*: Coronal CT scan shows extravasation of oral contrast medium (*arrows*) confirming perforation. *B*: Fluoroscopic esophagogram in the same patient is without evidence of contrast extravasation or other signs of perforation and thus a false negative.

during the examination, is more operator-dependent requiring a radiologist experienced in fluoroscopy, and does not reveal nonesophageal causes for the patient's symptoms.<sup>4,7</sup> Additionally, aspiration of water-soluble contrast poses a risk for pneumonitis and pulmonary edema leading to significant morbidity and mortality (Table 3).<sup>4,7</sup> If esophagography with barium is performed before CT, residual barium may cause streak artifacts on CT, whereas the diluted oral contrast used for CT does not interfere with subsequent fluoroscopy.

If esophagography with water-soluble contrast is negative, then it should be repeated with barium due to its higher sensitivity for detecting perforation.

#### **Computed Tomography**

CT esophagography offers multiple benefits over both plain radiographs and fluoroscopic esophagography (Table 3) and typically includes imaging after low-osmolar iodinated oral contrast, with IV contrast used as indicated. It is the most sensitive imaging modality for detection of small-volume extraluminal air and thin collimation images and reformats allow for accurate evaluation at the site of perforation, which is useful for surgical planning (Figure 4).<sup>11,17</sup> Sensitivity of CT for esophageal perforation or postanastomotic leak is 59% to 100% whereas specificity is 80% to 100%.4,18-20 Additionally, CT is less time and resource intensive than fluoroscopy. Although fluoroscopy requires the patient to possibly stand and reposition themselves for image acquisition, CT is less physically demanding, which is a significant benefit in critically-ill individuals or those with limited mobility or trauma.<sup>4</sup> Fluoroscopy is also more operator dependent and less consistent compared with the images obtained with CT, necessitating radiologists with extensive fluoroscopy experience for detection of small leaks. Findings of esophageal perforation on CT include pneumomediastinum, extravasation of oral contrast media, esophageal thickening with surrounding fluid, loculated fluid or air collections, pleural effusions (distal perforations are associated with left-sided effusions, whereas mid-esophageal perforations are associated with right-sided effusions), and in postsurgical patients, direct opacification of surgical drains by contrast (Figure 5).6,11,13,16,17

#### **Considerations in the Postoperative Patient**

Evaluation for esophageal perforation or anastomotic leak in the postoperative or neoesophagus (e.g., esophagectomy) presents a diagnostic challenge, given varying anatomy from different surgical techniques and the presence of redundant stomach at the site of anastomosis. Although extraluminal air or fluid suggests esophageal perforation in the native esophagus, these may be normal postoperative findings after esophagectomy, thus leading to false-positive diagnosis of conduit leak on CT (Figure 6).<sup>19,21</sup> Opacification of surgical drains with oral contrast on CT is a key finding of conduit leak in these patients (Figure 5 and Table 2).<sup>19</sup> The appearance of side-to-side anastomosis is similar to a contained conduit leak and may also result in false positives on fluoroscopic esophagography.<sup>19,21</sup>

In the native esophagus, CT esophagography should always be performed first because, if negative, fluoroscopic esophagography is not needed.

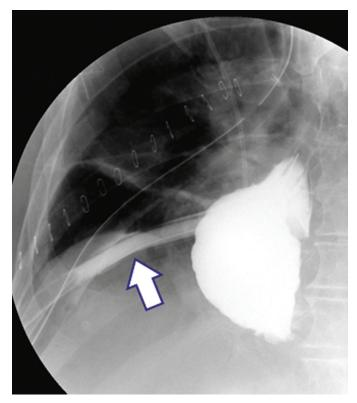

**Figure 5.** Esophagogram obtained from a patient 1 week after lvor-Lewis esophagectomy for gastroesophageal adenocarcinoma demonstrating contrast filling predominantly within the right lower perihilar chest tube (*arrow*) suggesting conduit leak.

Although CT esophagography has superior sensitivity and specificity to fluoroscopy for diagnosing esophageal perforation in the native esophagus, fluoroscopy and CT are complementary in the postoperative patient with concurrent review of both modalities resulting in greater sensitivity and specificity.<sup>10,19,21</sup> This is exemplified in Figure 6 where CT obtained post-esophagectomy is concerning for contained leak but fluoroscopic examination shows contrast is not fixed in that area, suggesting the CT findings are a result of redundant stomach.<sup>10</sup>

Although CT esophagography has superior sensitivity and specificity to fluoroscopy for diagnosing esophageal perforation in the native esophagus, fluoroscopy and CT are complementary in the postoperative patient with concurrent review of both modalities resulting in greater sensitivity and specificity.

#### Treatment

Esophageal perforation and postoperative leaks can lead to mediastinitis and sepsis, which are the most common severe complications and result in severe postoperative morbidity and mortality. These complications may require immediate drainage by either surgery or image-guided drainage. The approach depends upon the location and accessibility. In some patients, leaks may be managed nonoperatively by endoscopic stent placement. Endoscopically placed fibrin glue has also been used in some centers.<sup>22</sup> Other nonoperative management for patients with mild

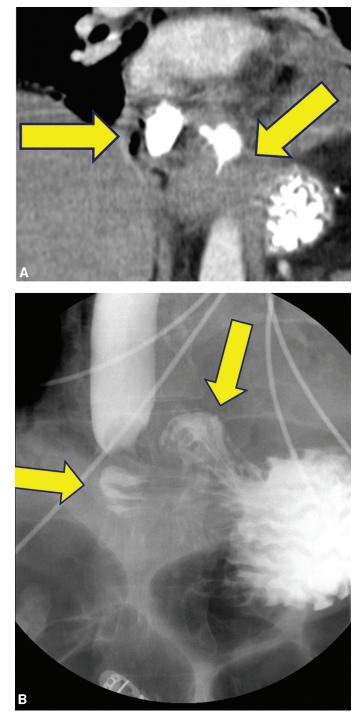

**Figure 6.** CT and esophagogram from a patient with a history of fundoplication representative of a false-positive CT. *A*: Coronal CT image with oral contrast shows apparent extravasation of contrast with loculated air collections (*arrows*) suggestive of perforation. *B*: Fluoroscopic esophagogram demonstrating blindending stomach pouches (*arrows*) in the postsurgical patient without evidence of perforation.

symptoms and no signs of sepsis includes broad-spectrum antibiotics and parenteral nutrition with the patient having nothing by mouth until the leak has sealed.<sup>2</sup>

#### Conclusion

Esophageal perforations are rare but may result in serious complications, including sepsis and death. Early and accurate diagnosis through imaging is vital in reducing morbidity and

mortality and guiding management. CT esophagography is more sensitive but less specific than fluoroscopic esophagography in the evaluation of patients with a suspected esophageal perforation and is also less time and resource intensive, leading to more prompt diagnosis. Findings on CT include extravasation of contrast, loculated fluid collections, and direct opacification of surgical drains by contrast. In the native esophagus, CT esophagography should always be performed first because, if negative, fluoroscopic esophagogra-phy is not needed.<sup>3,4,7,23</sup> In the postoperative patient, concurrent review of both modalities is complementary. When esophagography is indicated, water-soluble contrast should be used first and, if negative, followed with a barium study given the potential for false negatives with water-soluble contrast. An algorithm is presented for the imaging management of patients with clinical findings suggesting a pharyngeal or esophageal leak.

#### References

- Sdralis EIK, Petousis S, Rashid F, et al. Epidemiology, diagnosis, and management of esophageal perforations: systematic review. *Dis Esophagus*. 2017;30(8):1-6. doi:10.1093/dote/dox013.
- Nirula R. Esophageal perforation. Surg Clin North Am. 2014;94(1):35-41. doi:10.1016/j.suc.2013.10.003.
- Wu CH, Chen CM, Chen CC, et al. Esophagography after pneumomediastinum without CT findings of esophageal perforation: is it necessary? *AJR Am J Roentgenol*. 2013;201(5):977-984. doi:10.2214/AJR.12.10345.
- Norton-Gregory AA, Kulkarni NM, O'Connor SD, et al. CT esophagography for evaluation of esophageal perforation. *Radiographics*. 2021;41(2):447-461. doi:10.1148/rg.2021200132.
- Korn O, Oñate JC, López R. Anatomy of the Boerhaave syndrome. *Surgery*. 2007;141(2):222-228. doi:10.1016/j.surg.2006.06.034.
- Søreide JA, Viste A. Esophageal perforation: diagnostic work-up and clinical decision-making in the first 24 hours. *Scand J Trauma Resusc Emerg Med.* 2011;19:66. doi:10.1186/1757-7241-19-66.
- Wei CJ, Levenson RB, Lee KS. Diagnostic utility of CT and fluoroscopic esophagography for suspected esophageal perforation in the emergency department. AJR Am J Roentgenol. 2020;215(3):631-638. doi:10.2214/AJR.19.22166.
- Vermeulen BD, van der Leeden B, Ali JT, et al. Early diagnosis is associated with improved clinical outcomes in benign esophageal perforation: an individual patient data meta-analysis. *Surg Endosc.* 2021;35(7):3492-3505. doi:10.1007/s00464-020-07806-y.

- Young CA, Menias CO, Bhalla S, et al. CT features of esophageal emergencies. *Radiographics*. 2008;28(6):1541-1553. doi:10.1148/rg.286085520.
- Terrazas M, Marjon L, Geter M, et al. Esophagography and chest CT for detection of perforated esophagus: what factors influence accuracy? *Abdom Radiol*. 2020;45(10):2980-2988. doi:10.1007/s00261-019-02187-w.
- 11. Sahani D, Samir A, Soto J, et al. Hollow viscus perforation. In: Abdominal Imaging. 2nd ed. Philadelphia, PA: Elsevier; 2017:105-110. wwwclinicalkey-com.libproxy.unm.edu/#!/content/book/3-s2.0-B978032 3377980000167. Accessed January 25, 2022.
- Bejvan SM, Godwin JD. Pneumomediastinum: old signs and new signs. *AJR Am J Roentgenol*. 1996;166(5):1041-1048. doi:10.2214/ajr.166.5.86 15238.
- Long B, Koyfman A, Gottlieb M. Esophageal foreign bodies and obstruction in the emergency department setting: an evidence-based review. *J Emerg Med.* 2019;56(5):499-511. doi:10.1016/j.jemermed.2019.01.025.
- American College of Radiology. ACR practice parameter for the performance of esophagrams and upper gastrointestinal examinations in adults. www.acr. org/~/media/ACR/Files/Practice-Parameters/UpperGIAdults.pdf. Published 2019.
- Vial C, Whyte R. Boerhaave's syndrome: diagnosis and treatment. Surg Clin North Am. 2005;85(3):515-524.
- Madan R, Bair RJ, Chick JFB. Complex iatrogenic esophageal injuries: an imaging spectrum. AJR Am J Roentgenol. 2015;204(2):W116-W125. doi:10.2214/AJR.14.12476.
- Del Gaizo AJ, Lall C, Allen BC, et al. From esophagus to rectum: a comprehensive review of alimentary tract perforations at computed tomography. *Abdom Imaging*. 2014;39(4):802-823. doi:10.1007/s00261-014-0110-4.
- Suarez-Poveda T, Morales-Uribe CH, Sanabria A, et al. Diagnostic performance of CT esophagography in patients with suspected esophageal rupture. *Emerg Radiol.* 2014;21(5):505-510. doi:10.1007/s10140-014-1222-4.
- Palacio D, Marom EM, Correa A, et al. Diagnosing conduit leak after esophagectomy for esophageal cancer by computed tomography leak protocol and standard esophagram: is old school still the best? *Clin Imaging*. 2018;51:23-29. doi:10.1016/j.clinimag.2018.01.010.
- Upponi S, Ganeshan A, D'Costa H, et al. Radiological detection of postoesophagectomy anastomotic leak—a comparison between multidetector CT and fluoroscopy. *Br J Radiol.* 2008;81(967):545-548. doi:10.1259/ bjr/30515892.
- Lantos JE, Levine MS, Rubesin SE, et al. Comparison between esophagography and chest computed tomography for evaluation of leaks after esophagectomy and gastric pull-through. *J Thorac Imaging*. 2013;28(2):121-128. doi:10.1097/RTI.0b013e31826ff062.
- Tolan DJ, Harris KM, Prasad D, et al. The esophagus. In: Brittenden J, Tolan DJ, eds. *Radiology of the Post Surgical Abdomen*. London, England: Springer; 2012:52.
- 23. Awais M, Qamar S, Rehman A, et al. Accuracy of CT chest without oral contrast for ruling out esophageal perforation using fluoroscopic esophagography as reference standard: a retrospective study. *Eur J Trauma Emerg Surg.* 2019;45(3):517-525. doi:10.1007/s00068-018-0929-4.

### CME QUIZ: VOLUME 45, NUMBER 16

To earn CME credit, you must read the CME article and complete the quiz and evaluation on the enclosed answer form, answering at least seven of the 10 quiz questions correctly. **Select the best answer and use a blue or black pen to completely fill in the corresponding box on the enclosed answer form.** Please indicate any name and address changes directly on the answer form. If your name and address do not appear on the answer form, please print that information in the blank space at the top left of the page. Make a photocopy of the completed answer form for your own files and <u>mail the original answer form</u> in the enclosed postage-paid business reply envelope. Only two entries will be considered for credit. Your answer form must be received by Lippincott CME Institute, Inc., by **July 30, 2024.** For more information, call (800) 638-3030.

All CME credit earned via *Contemporary Diagnostic Radiology* will apply toward continuous certification requirements. ABR continuous certification requires 75 CME credits every 3 years, at least 25 of which must be self-assessment CME (SA-CME) credits. All SAM credits earned via *Contemporary Diagnostic Radiology* are now equivalent to SA-CME credits (www.theabr.org).

Online quiz instructions: To take the quiz online, log on to your account at www.cdrnewsletter.com, and click on the "CME" tab at the top of the page. Then click on "Access the CME activity for this newsletter," which will take you to the log-in page for http://cme.lww.com. Enter your username and password. Follow the instructions on the site. You may print your official certificate immediately. Please note: Lippincott CME Institute will not mail certificates to online participants. Online quizzes expire on the due date.

- 1. Mackler's triad refers to clinical symptoms suggestive of esophageal rupture and includes
  - A. ptosis, miosis, and anhidrosis.
  - **B.** vomiting, chest pain, and subcutaneous emphysema.
  - C. hypotension, flank pain, and pulsatile abdominal mass.
  - D. right upper quadrant pain, fever, and jaundice.
- 2. Which one of the following imaging modalities is *most* sensitive for detecting esophageal rupture?
  - A. ultrasound
  - B. plain radiograph
  - **C.** fluoroscopy
  - D. CT
- **3.** Most spontaneous esophageal ruptures arise from the **A.** distal left posterolateral wall.
  - **B.** distal right posterolateral wall.
  - **C.** proximal left posterolateral wall.
  - **D.** proximal right posterolateral wall.
- 4. A patient with no history of abdominal surgery presents to the emergency department with clinical suspicion for esophageal rupture. CT esophagography is negative for perforation. Which one of the following subsequent imaging studies is *most* appropriate to rule out perforation?
  - A. fluoroscopic esophagography
  - B. ultrasound
  - C. plain radiography
  - D. no further imaging is needed
- 5. Which one of the following imaging findings on CT is *most* suggestive of postesophagectomy conduit leak?
  - A. extraluminal air
  - B. extraluminal fluid
  - C. loculated fluid and air collections
  - D. contrast in surgical drain
- 6. Fluoroscopic esophagography with water-soluble contrast is negative in a patient with clinical suspicion for esophageal perforation. Which one of the following is the *best* next step in diagnosis?
  - A. monitor clinical status
  - **B.** obtain upright chest radiograph
  - **C.** repeat esophagogram with barium
  - D. no further imaging is necessary
- 7. In which one of the following scenarios is obtaining an esophagogram *most* appropriate?
  - A. after CT in a postsurgical patient with suspected perforation
  - **B.** as the first study obtained in the emergency department with suspected perforation
  - C. routinely in the postsurgical patient to evaluate for leak
  - **D.** after chest radiograph in a patient with chest pain and vomiting

- 8. A full-thickness tear of the esophagus from forceful retching is known as
  - A. Boerhaave syndrome.
  - **B.** Brugada syndrome.
  - C. Mallory-Weiss syndrome.
  - **D.** Mirizzi syndrome.
- **9.** In the postsurgical patient, which one of the following imaging findings is *most* suggestive of a redundant loop of stomach, as opposed to contained leak, on fluoroscopy?
  - A. extraluminal air
  - B. free-moving extraluminal contrast
  - C. fixed extraluminal contrast
  - **D.** periesophageal air/fluid collections
- 10. A 23-year-old man presents with vomiting, midthoracic back pain, and shortness of breath several hours after endoscopy. Figure 7 shows the esophagogram with water-soluble contrast obtained and shown below. Which one of the following is the *most* likely diagnosis?
  - A. squamous cell carcinoma
  - B. free esophageal perforation
  - C. reflux esophagitis ulcer
  - **D.** intramural perforation

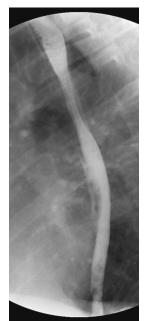

Figure 7.