

Review Article

The electrocardiogram in Down syndrome

Milagros Caro,¹ Diego Conde,¹ Andrés R. Pérez-Riera,² Adail P. de Almeida,³ Adrian Baranchuk⁴

¹*Department of Cardiology, Instituto Cardiovascular de Buenos Aires, Buenos Aires, Argentina;* ²*Department of Cardiology, Electro-Vectorcardiographic Section, ABC Medical School, ABC Foundation, Santo Andre, Sao Paulo;* ³*Department of Cardiology, Universidade Federal do Ceará, Recife, Brazil;* ⁴*Department of Cardiology, Queen's University, Kingston, Ontario, Canada*

Abstract Down syndrome is the most common chromosomal abnormality, with an incidence of one case in every 650 live births. It is strongly associated with heart disease, which constitutes the main cause of mortality during the first 2 years of life in this population. Most of the cardiac abnormalities in patients with Down syndrome can be suspected by analysing the surface 12-lead ECG. The purpose of this systematic review was to analyse all available published material on surface ECG and cardiac rhythm and conduction abnormalities in patients with Down syndrome to facilitate the search to the clinical cardiologist and paediatrician.

Keywords: Down syndrome; 21 trisomy; electrocardiography; electrocardiogram

Received: 3 February 2014; Accepted: 23 February 2014; First published online: 2 April 2014

DOWN SYNDROME, CAUSED BY TRISOMY 21, IS THE most common chromosomal abnormality, with an incidence of one case in every 650 live births¹; however, this rate varies according to mother's age. In mothers who are 45 years of age or older, the incidence reaches one in every 30 live births.¹

Down syndrome is strongly associated with structural heart disease due to abnormalities in heart development and with functional abnormalities, which constitute the main cause of mortality during the first 2 years of life in this population. The incidence of congenital heart defects in newborns with Down syndrome is 40–60%.^{2–5} The most common heart defects are atrioventricular septal defect, atrial septal defect, ventricular septal defect, and patent ductus arteriosus. These cardiac abnormalities may be accompanied by changes in the heart axis evidenced by QRS axis deviations in the ECG.^{1,2,4} As these conditions are generally detected and treated early during the perinatal period, life expectancy has increased in these patients from 12 years in the 1940s

to 60 years presently.^{6,7} In the Swedish registry, mortality has considerably decreased in the last decade.⁸ The same trend was observed in a recent registry from the United States of America, showing a decrease in admissions of adult patients with Down syndrome.⁹

In the absence of structural heart disease, the incidence of primary electrical diseases may present similar distribution than in patients without Down syndrome. Data on patients with Down syndrome and electrical disease and without structural heart disease are limited or unavailable.^{2,3} Early identification of electrical disturbances in this population is crucial to reduce cardiovascular events. It has been demonstrated that echocardiography can detect subtle cardiac abnormalities – that is diastolic dysfunction – even in Down syndrome patients with normal surface ECGs.¹⁰

The ECG is an easily accessible diagnostic tool that is widely available and has low cost. The thorough analysis of the ECG could be very useful for the initial screening of these conditions, which in some cases present ECG abnormalities either with specific patterns, such as long-QT interval or Wolff-Parkinson-White or pre-excitation patterns – several times mentioned in the literature but scarce “real case data” – or through indirect signs produced by anatomical abnormalities

Correspondence: Dr D. Conde, MD, Blanco Encalada 1543, Buenos Aires 1428, Argentina. Tel: +54 9 11 381 6339; Fax: +54 11 4787 7500 ext 3170; E-mail: drconde@hotmail.com

with ECG manifestations, such as QRS axis deviations or signs of hypertrophy.

The aim of this nonsystematic review was to provide a succinct overview of the most common electrocardiographic findings and rhythm disturbances associated with Down syndrome.

Methods

The study was a nonsystematic review consisting in a bibliographic search using PubMed and EMBASE. MESH terms were “Down syndrome”; “21 trisomy”; “electrocardiography”; and “electrocardiogram”. Original articles, review articles, and cases reports published between 1981 and 2012 in either English or Spanish were included. Manuscripts were selected by two investigators (Milagros Caro, Diego Conde) and confirmed by an expert electrocardiologist (Adrian Baranchuk). Manuscripts were included at the discretion of the coauthors.

Results

Down syndrome and impaired automaticity

Patients with Down syndrome may commonly exhibit impaired cardiac automaticity even in the absence of structural heart disease, which would manifest with inadequate heart rate response to exercise or chronotropic incompetence and impaired heart rate variability.^{11,12}

Recent studies have proposed an imbalance of the autonomic nervous system with reduced sympathetic activity and persistent vagal tone during exercise, and impaired baroreflex sensitivity.^{13,14} In a study published by Fernhall et al,¹¹ which evaluated blood pressure and heart rate responses during treadmill exercise test, handgrip test, and cold pressure test in 24 patients – 12 patients with Down syndrome and 12 without it – the maximal heart rate achieved and blood pressure response were reduced in the Down syndrome group ($p < 0.05$). All patients with Down syndrome exhibited markedly reduced haemodynamic responses regardless of excessive weight. These findings are similar to those published by Figueroa et al¹³ who evaluated heart rate variability and systolic blood pressure response during 2-minute isometric handgrip and during recovery in 13 patients with Down syndrome as against 14 patients without it. The increases in heart rate and systolic blood pressure and the decrease in the high frequency component were significantly greater in controls than in individuals with Down syndrome ($p < 0.05$). The attenuated heart rate and systolic blood pressure response to handgrip test in patients with Down syndrome was attributed to impaired vagal modulation. In another

study, Iellamo et al¹² evaluated whether patients with Down syndrome but without structural heart disease exhibited impaired autonomic cardiac regulation. Blood pressure and R-R interval variability at rest and during active orthostatism in 10 patients with Down syndrome and in 10 healthy controls were compared. During standing, the decrease in the R-R interval was significantly lower in the Down syndrome group compared with the control group. These data indicate that patients with Down syndrome exhibited reduced heart rate response to orthostatic stress associated with blunted sympathetic activation and reduced vagal withdrawal and with a lesser reduction in baroreflex sensitivity in response to active orthostatism.

Conduction disturbances in Down syndrome

Atrioventricular conduction disturbances, especially complete atrioventricular block, occur in Down syndrome associated with atrioventricular septation defects. Patients with Down syndrome and complete or partial atrioventricular canal defects frequently present atrioventricular conduction disturbances varying from first-degree atrioventricular block to complete atrioventricular block,^{15,16} which may be present since birth or may develop immediately or late after corrective surgery. In Figure 1, a classic 12-lead ECG of a child with atrioventricular canal defect can be seen. The accompanying vectorcardiogram illustrates the classic ECG disorder.

In atrioventricular septal defects, the conduction system has anatomical abnormalities in the atrioventricular node, which is posteriorly displaced, and in the bundle branches producing a combination of proximal and distal conduction disorders (Figs 1 and 2). Combined distal conduction defect – left anterior fascicular block + right bundle branch block – are frequently seen (Table 1).

Electrophysiologic studies of non-surgical Down syndrome patients with atrioventricular block and atrioventricular septal defects demonstrate a high incidence of intra-atrial and atrioventricular nodal conduction delay that in 50% of cases or greater are manifested as first-degree atrioventricular block.¹⁶

Fournier et al¹⁷ evaluated 32 children with atrioventricular canal: 18 underwent preoperative electrophysiologic studies and 14 underwent postoperative studies. In the preoperative group, the mean age was 3 years (range 6 months to 16 years). First-degree atrioventricular block was observed in five patients due to internodal conduction delay and in one patient due to atrioventricular nodal conduction delay. A total of four patients had internodal conduction delay but normal PR interval in the surface ECG, and sinus node disease was seen in one patient. In the postoperative group, the following abnormalities were

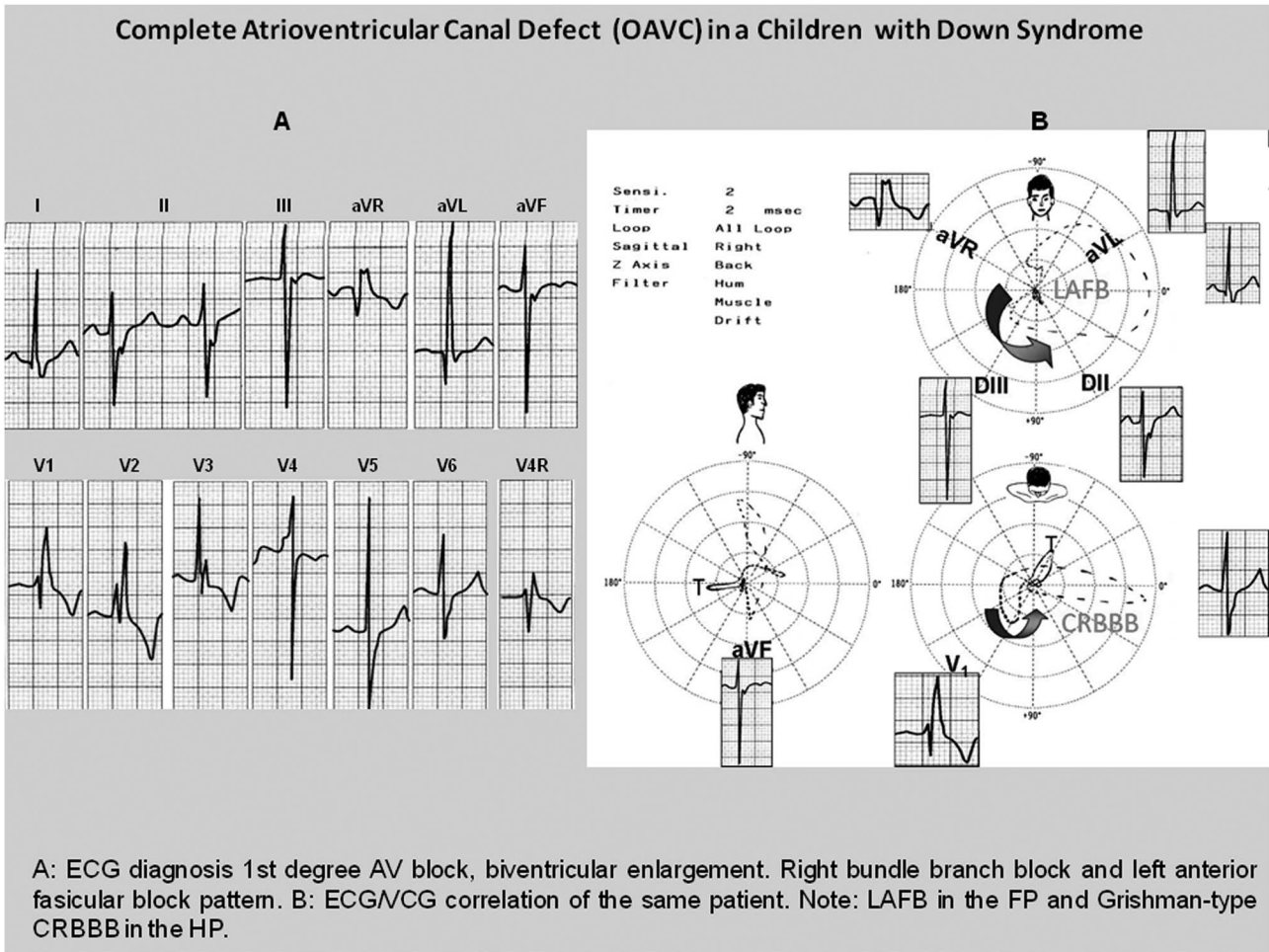

Figure 1. 12-lead ECG and vectorcardiogram (VCG) of a child with Down syndrome and complete atrioventricular canal defect.

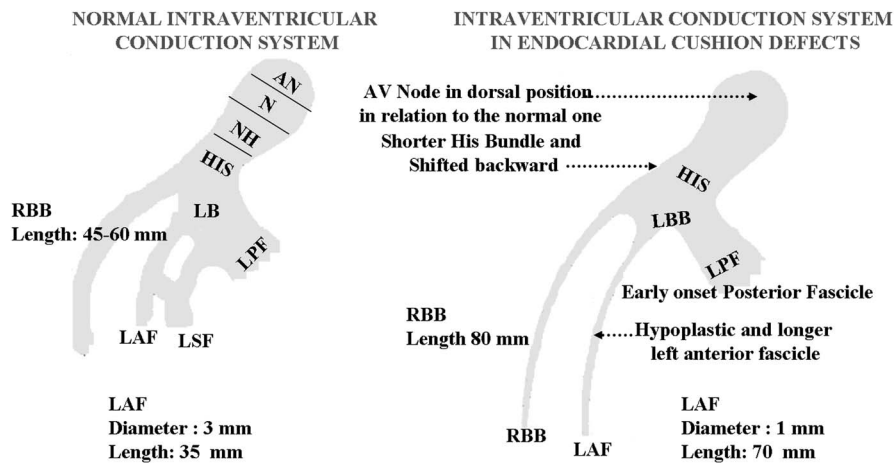

Figure 2. Anatomical comparison of the normal conduction system and the conduction system of a patient with atrioventricular endocardial cushion defect.

observed: first-degree atrioventricular block in nine patients – due to atrioventricular nodal conduction delay in two, His-Purkinje system conduction delay

in one, upper normal intracardiac intervals in three, and unidentified in three – prolongation of the right ventricular apical activation time was observed in

Table 1. ECG characteristics of patients with AV canal defects.

ECG conduction disturbances in patients with DS and AV canal defect	
P wave	Normal variable, with LAE, RAE or BAE
PR interval	Prolonged in 50% of the cases by increase in AV conduction time
SAQRS	With extreme shift in superior quadrants and counterclockwise rotation of QRS loop in the frontal plane
QRS	In DII, DIII, and aVF, rS-type complexes with notch in the ascending limb of S wave. qR complexes in DI and aVL: LAFB; aVR: qR complexes with broader T wave; More evident signs of RVE in its complete form (ostium atrium ventricularis comunis). There may be criteria for BVE or LVE; Triphasic QRS (rsR' or rSR') nearly always present in right precordial leads V3R, V1 and V2 and broader S wave in DI, aVL, V5 and V6

AV = atrioventricular; BAE = biatrial enlargement; BVE = biventricular enlargement; DS = Down syndrome; LAE = left atrium enlargement; LAFB = left anterior fascicular block; LVE = left ventricular enlargement; RAE = right atrium enlargement; RVE = right ventricular enlargement

11 of the 13 patients with complete right bundle branch block. Sinus node dysfunction was detected in three patients and abnormal atrioventricular nodal function in four patients. Left ventricular systolic function was normal in both groups. This study reflects that postoperative conduction disease in patients with repaired atrioventricular canal can be due to either the original condition, the postoperative damage of the conduction system, or both.

Complete atrioventricular block after corrective surgery of congenital heart defects may occur during the early postoperative period or late after surgery. Early postoperative atrioventricular blocks resolve spontaneously within 9 days after surgery in 60% of cases.^{16,18} Late atrioventricular block develops between 2 days and 25 years after surgery.

In a retrospective analysis, Banks et al¹⁹ analysed the patients included in the *Pediatric Cardiology Database* between 1977 and 2000, who had undergone corrective congenital heart surgery and had presented postoperative atrioventricular blocks of different degrees requiring implantation of a permanent pacemaker. In all, 53 patients were eligible and were divided into two groups: group I included patients with early atrioventricular block and permanent pacemaker implant before discharge and group II included patients with late atrioventricular block. Group I included 45 patients, five with Down syndrome.

There were eight patients with late atrioventricular block; six had Down syndrome and developed symptomatic atrioventricular block between 5 days and 12 years after surgery. These patients presented sinus heart rate between 75 and 166 beats/minute and a PR interval for the conducted beats between 140 and 260 milliseconds. Of these patients, six had complete or incomplete right bundle branch block and was associated with left anterior fascicular block in two patients. First-degree atrioventricular block associated with paroxysmal complete atrioventricular block was present in four patients. The remaining four patients presented high-degree atrioventricular block or complete atrioventricular block. The R-R

interval measured at the moment of the diagnosis ranged between 1.1 and 25.8 seconds. Documented escape rhythms had a heart rate between 24 and 75 beats/minute. This study suggests that, in patients with Down syndrome, late atrioventricular block after corrective heart surgery for congenital heart defects is more common (5/45 versus 6/8 patients; $p < 0.001$).

Supraventricular arrhythmias in Down syndrome

Some registries of patients with Down syndrome have reported a high incidence of Wolff-Parkinson-White syndrome, but there are no studies including a large number of patients to establish the real prevalence of pre-excitation syndromes in this population.

Cabeza-Ruiz et al² analysed the electrocardiographic findings in 22 athletes with Down syndrome and found that 14 of the 22 had ECG abnormalities, whereas 8 (36.4%) did not. Among the 14 individuals with abnormal ECG, three presented Wolff-Parkinson-White pattern, one had congenital long-QT syndrome, three had increased S-wave amplitude, one had increased S-wave and R-wave amplitude, one had T-wave inversion in 3-lead ECG, and one had sinus bradycardia.

Data on Down syndrome and atrial fibrillation are scarce. They come from few case reports of children with 21 trisomy mosaic and stroke. As the usual studies for cryptogenic stroke – echocardiogram, 24-hour Holter monitoring – did not demonstrate the cause, implantation of loop recorder, to establish symptom–rhythm correlation, was suggested.²⁰

Repolarisation abnormalities in Down syndrome (long-QT syndrome)

Some data suggest that the incidence of long-QT interval is increased in Down syndrome; however, we have not found publications with statistical information to estimate its real frequency. Patients with Down syndrome usually have conditions associated with prolonged long-QT interval, such as hypothyroidism or

congenital heart defects and pulmonary hypertension.²¹ In a case report published by Tisma-Dupanovic et al, a 13-year-old girl with Down syndrome and atrioventricular canal defect presented with QT prolongation and non-specific T-wave changes and pronounced U-waves. A diagnosis of concomitant Andersen–Tawil syndrome was genetically confirmed. The first ECG performed at 13 days of age demonstrated normal sinus rhythm, right atrial enlargement, superior QRS axis, and right ventricular hypertrophy. No arrhythmias associated with long QT were observed.^{21,22}

Down syndrome and congenital defects: its impact on the ECG

The Atlanta Down Syndrome Project²³ reported that among 227 Down syndrome infants with congenital heart defects, 45% had atrioventricular canal defects, 35% had ventricular septal defect, 8% had ostium secundum atrial septal defect, 7% had persistent patent ductus arteriosus, 4% had isolated tetralogy of Fallot, and 1% had other. Each defect will have its own ECG expression depending on the type and magnitude of the defect. In atrioventricular canal defects, the QRS axis in the frontal plane is directed superiorly with extreme right or left axis deviation.¹⁵

Conduction disturbances are common, particularly first-degree atrioventricular block frequently seen in partial or complete atrioventricular canal defect, due to altered organisation of the atrioventricular node anatomy and bundle of His branches and due to a conduction defect in the trabecular myocardium^{3,15} (Figs 1 and 2). Fragmented QRS complex has been identified as a predictor of arrhythmias, a common complication of Down syndrome patients with congenital heart defects. However, no specific data on this association have been published.

In a study published by Narchi,²⁴ who studied the value of ECG within the first 48 hours of life to diagnose congenital heart disease in 37 neonates with Down syndrome, 24 had no clinical evidence of congenital heart disease and had normal ECGs and normal echocardiograms and 13 had congenital heart defects. The ECG was normal in seven neonates with congenital heart disease: four with atrial septal defect, two with tetralogy of Fallot, and one with ventricular septal defect. A left QRS axis deviation was found in six neonates: five with complete atrioventricular septal defect and one with ventricular septal defect and mitral valve prolapse. The study concluded that surface ECG is useful to detect atrioventricular canal defects but has a low sensitivity for other congenital heart defects.

Tubman et al⁴ conducted a prospective study to evaluate the effectiveness of clinical examination, chest radiography and electrocardiography compared

with echocardiography in detecting heart disease early in the life of children with Down syndrome. Among 81 patients, 34 had congenital heart disease detected by echocardiography: 13 had atrioventricular septal defects, seven had ostium secundum atrial septal defect, six had solitary patent ductus arteriosus, five had isolated ventricular septal defect, and three had combinations of heart defects. Individual examination methods had low sensitivity – clinical examination 53%, chest radiography 44% and ECG 41% – but high specificity – clinical examination 94%, chest radiography 98% and ECG 100% – for diagnosis, although sensitivity improved when the three techniques were combined – the sensitivity increased to 71%, with a specificity of 91%.

A total of 66 babies had a normal ECG, but 19 of them had congenital heart disease – two had atrioventricular septal defects, four had ventricular septal defect, five had ostium secundum atrial septal defect, five had patent ductus arteriosus and three had a combination of defects.

Patients with Down syndrome and partial atrioventricular canal defects reaching adulthood usually have ostium primum atrial septal defect and cleft mitral valve or surgically repaired atrioventricular canal. These patients present conduction disturbances due to the anatomical displacement of the atrioventricular node and also have signs of hypertrophy in the ECG depending on the dominant physiology and on the development of Eisenmenger's syndrome.

After surgery, about 5% of patients may present episodes of atrial fibrillation or atrial flutter.^{25,26} In addition, about 30% may develop ventricular arrhythmias,^{25,26} particularly ventricular premature beats. Complex arrhythmias are more common in the presence of left ventricular dysfunction.

In adults with Down syndrome and partial atrioventricular septal defects, first-degree atrioventricular block is the most distinctive ECG finding in 50% of cases or greater, generally due to intra-atrial conduction delays. In these patients, the right bundle branch is particularly long and emerges from a bundle of His inferiorly displaced with hypoplasia of the anterior fascicle resulting in rSr' ECG pattern in the right precordial leads and extreme left axis deviation (Fig 2). Q-waves can be seen in leads I and aVL, and S-waves in leads II, III and aVF with notched QRS.¹⁹

Atrial septal defect can also occur in Down syndrome, depending on the series, in about 33% of cases.¹ Ostium secundum is the most common form. The ECG in unrepaired ostium secundum atrial septal defect usually shows sinus rhythm, but atrial fibrillation and atrial flutter are not uncommon and its incidence increases with age.^{27,28} Atrioventricular node conduction is usually preserved, but first-degree atrioventricular block can be seen in 6–19% of cases,

with rare progression to high-grade atrioventricular block.^{26,29} Typically, QRS morphology shows a rSr' pattern or rsR' pattern in the right precordial leads.^{26,30} QRS duration is usually slightly prolonged at the expense of delay in the right bundle.

Patent ductus arteriosus is relatively common as presented by Rubens et al.¹ Its ECG manifestations depend on various factors such as the duration of the disease, the size of the ductus, and its association with other malformations or not.

When patent ductus arteriosus is small, it has no electrocardiographic expression. In moderate size patent ductus arteriosus, electrocardiographic manifestations are non-specific and are mainly due to atrium and left ventricle overload. First-degree atrioventricular block can be seen.^{26,31} The QRS axis remains unchanged and deep S-waves in lead V1 and tall R-waves in the precordial leads V5 and V6 as secondary repolarisation changes can be seen.^{31,32}

Ventricular septal defect may also occur in patients with Down syndrome. The most common form is perimembranous and its ECG manifestations depend on the size of the defect and the degree of volume overload and pressure in the ventricles. ECG manifestations vary from normal to florid abnormalities such as long and notched P-waves in leads I and II and large negative terminal P-wave in lead V1 due to right atrial overload. The QRS axis usually has a slight deviation to the right but between 3% and 15% of patients may have left axis deviation.^{26,31,33}

Signs of biventricular overload can be found in 23–61% of cases and complete right bundle branch block can be seen in up to 60% of the cases.^{26,34,35}

Arrhythmias may be seen as isolated premature ventricular beats and couplets. Episodes of non-sustained and sustained ventricular tachycardia may occur in about 6% of the cases, especially associated with increased pulmonary artery pressure.^{26,36}

Limitations

The major limitation of this review is the lack of specific literature on this topic. Most of the data provided in this review come from articles that did not specifically address electrical problems associated with Down syndrome. Information on ventricular arrhythmias is quite limited and it seems its prevalence after surgery does not differ from other forms of congenital heart diseases.

Conclusions

Down syndrome is associated with a broad spectrum of cardiovascular abnormalities, which may present isolated or in combination. Its correct and early diagnosis is essential to achieve impact in the quality of life and survival in these patients.

Acknowledgements

None.

Financial Support

This research received no specific grant from any funding agency, commercial or not-for-profit sectors.

Conflicts of Interest

None.

References

- Rubens J, del Pozzo B, Pablos JL, Calderón C, Castrejón R. Malformaciones cardíacas en los niños con síndrome de Down. *Rev Esp Cardiol* 2003; 56: 894–899.
- Cabeza- Ruiz R, Beas-Jiménez J, Centeno-Prada R, Naranjo-Orellana J. Examen de aptitud deportiva en jóvenes activos con síndrome de Down. Hallazgos electrocardiográficos. *Rev Andal Med Deporte* 2009; 2: 52–55.
- Raveau M, Lignon JM, Nalesso V, et al. The App-Runx1 region is critical for birth defects and electrocardiographic dysfunctions observed in a Down syndrome mouse model. *PLoS Genet* 2012; 8: e1002724.
- Tubman TR, Shields MD, Craig BG, Mulholland HC, Nevin NC. Congenital heart disease in Down's syndrome: two year prospective early screening study. *BMJ* 1991; 302: 1425–1427.
- Roizen NJ, Magyar CI, Kuschner ES, et al. A Community Cross-Sectional Survey of Medical Problems in 440 Children with Down Syndrome in New York State. *J Pediatr* 2013, in press.
- Yang Q, Rasmussen SA, Friedman JM. Mortality associated with Down's syndrome in the USA from 1983 to 1997: a population-based study. *Lancet* 2002; 359: 1019–1025.
- van der Bom T, Zomer AC, Zwinderman AH, et al. The changing epidemiology of congenital heart disease. *Nat Rev Cardiol* 2011; 8: 50–60.
- Englund A, Jonsson B, Zander CS, Gustafsson J, Annerén G. Changes in mortality and causes of death in the Swedish Down syndrome population. *Am J Med Genet A* 2013; 161A: 642–649.
- Baraona F, Gurvitz M, Landzberg MJ, Opatowsky AR. Hospitalizations and mortality in the United States for adults with Down syndrome and congenital heart disease. *Am J Cardiol* 2013; 111: 1046–1051.
- Al-Biltagi M, Serag AR, Hefidah MM, Mabrouk MM. Evaluation of cardiac functions with Doppler echocardiography in children with Down syndrome and anatomically normal heart. *Cardiol Young* 2013; 23: 174–180.
- Fernhall B, Otterstetter M. Attenuated responses to sympathoexcitation in individuals with Down syndrome. *J Appl Physiol* 2003; 94: 2158–2165.
- Iellamo F, Galante A, Legramante JM, et al. Altered autonomic cardiac regulation in individuals with Down syndrome. *Am J Physiol Heart Circ Physiol* 2005; 289: H2387–H2391.
- Figueroa A, Collier SR, Baynard T, Giannopoulou I, Gouloupoulou S, Fernhall B. Impaired vagal modulation of heart rate in individuals with Down syndrome. *Clin Auton Res* 2005; 15: 45–50.
- Heffernan KS, Baynard T, Gouloupoulou S, et al. Baroreflex sensitivity during static exercise in individuals with Down syndrome. *Med Sci Sports Exerc* 2005; 37: 2026–2031.
- Seale A, Shinebourne EA. Cardiac problems in Down syndrome. *Curr Pediatr* 2004; 14: 33–38.
- Blom NA, Ottenkamp J, Deruiter MC, Wenink ACG, Gittenberger-De Groot AC. Development of the cardiac conduction system in atrioventricular septal defect in human trisomy 21. *Pediatr Res* 2005; 58: 516–520.

17. Fournier A, Young ML, García OL, Tamer DF, Wolff GS. Electrophysiologic cardiac function before and after surgery in children with atrioventricular canal. *Am J Cardiol* 1986; 57: 1137–1141.
18. Kugler JD, Gillette PC, Gutgesell HP, McNamara DG. Nonsurgically-acquired complete atrioventricular block in endocardial cushion defect. *Cardiovasc Dis* 1981; 8: 205–209.
19. Banks MA, Jenson J, Kugler JD. Late development of atrioventricular block after congenital heart surgery in Down syndrome. *Am J Cardiol* 2001; 88: 86–89.
20. Stöllberger C, Weiss S, Zlabinger G, Finsterer J. Cryptogenic embolic stroke in a girl with a trisomy 21 mosaic. *Acta Neurol Belg* 2012; 112: 203–204.
21. Tisma-Dupanovic S, Gowdamarajan R, Goldenberg I, Huang DT, Knilans T, Towbin JA. Prolonged QT in a 13-year-old patient with Down syndrome and complete atrioventricular canal defect. *Ann Noninvasive Electrocardiol* 2011; 16: 403–406.
22. Rodríguez LH, Reyes JN. Cardiopatías congénitas en el síndrome de Down. *Bol Med Hosp Infant Mex* 1984; 41: 622–625.
23. Freeman SB, Taft LF, Dooley KJ, et al. Population based study of congenital heart defects in Down syndrome. *Am J Med Genet* 1998; 80: 213–217.
24. Narchi H. Neonatal ECG screening for congenital heart disease in Down syndrome. *Ann Trop Paediatr* 1999; 19: 51–54.
25. Khairy P, Marelli AJ. Clinical use of electrocardiography in adults with congenital heart disease. *Circulation* 2007; 116: 2734–2746.
26. D'Aliento L, Rizzoli G, Marchiori MC, et al. Electrical instability in patients undergoing surgery for atrioventricular septal defect. *Int J Cardiol* 1991; 30: 15–21.
27. Gatzoulis MA, Freeman MA, Siu SC, Webb GD, Harris L. Atrial arrhythmia after surgical closure of atrial septal defects in adults. *N Engl J Med* 1999; 340: 839–846.
28. Attie F, Rosas M, Granados N, Zabal C, Buendia A, Calderon J. Surgical treatment for secundum atrial septal defects in patients > 40 years old: a randomized clinical trial. *J Am Coll Cardiol* 2001; 38: 2035–2042.
29. Anderson PA, Rogers MC, Canent RV Jr, Spach MS. Atrioventricular conduction in secundum atrial septal defects. *Circulation* 1973; 48: 27–31.
30. Rodríguez-Alvarez A, Martínez De Rodríguez G, Goggans AM, et al. The vectorcardiographic equivalent of the “crochetage” of the QRS of the electrocardiogram in atrial septal defect of the ostium secundum type: preliminary report. *Am Heart J* 1959; 58: 388–394.
31. Mirowski M, Arevalo F, Medrano GA, Cisneros FA. Conduction disturbances in patent ductus arteriosus: a study of 20 cases before and after surgery with determination of the P-R index. *Circulation* 1962; 25: 807–813.
32. Marquis RM, Miller HC, McCormack RJ, Matthews MB, Kitchin AH. Persistence of ductus arteriosus with left to right shunt in the older patient. *Br Heart J* 1982; 48: 469–484.
33. Moller JH, Patton C, Varco RL, Lillehei CW. Late results (30 to 35 years) after operative closure of isolated ventricular septal defect from 1954 to 1960. *Am J Cardiol* 1991; 68: 1491–1497.
34. Riggs T, Mehta S, Hirschfeld S, Borkat G, Liebman J. Ventricular septal defect in infancy: a combined vectorgraphic and echocardiographic study. *Circulation* 1979; 59: 385–394.
35. Kidd L, Driscoll DJ, Gersony WM, et al. Second natural history study of congenital heart defects: results of treatment of patients with ventricular septal defects. *Circulation* 1993; 87 (Suppl I): I38–I59.
36. Kaufman S, Alfayyadh M, Hordof AJ, Apfel HD. Noninvasive prediction of pulmonary artery pressure in patients with isolated ventricular septal defect. *Pediatr Cardiol* 2000; 21: 197–201.