World Journal of *Clinical Cases*

World J Clin Cases 2022 January 7; 10(1): 1-396





Published by Baishideng Publishing Group Inc

W J C C World Journal of Clinical Cases

Contents

Thrice Monthly Volume 10 Number 1 January 7, 2022

MINIREVIEWS

- 1 Omicron variant (B.1.1.529) of SARS-CoV-2: Mutation, infectivity, transmission, and vaccine resistance Ren SY, Wang WB, Gao RD, Zhou AM
- 12 Hepatitis B virus reactivation in rheumatoid arthritis

Wu YL, Ke J, Zhang BY, Zhao D

Paradoxical role of interleukin-33/suppressor of tumorigenicity 2 in colorectal carcinogenesis: Progress 23 and therapeutic potential

Huang F, Chen WY, Ma J, He XL, Wang JW

ORIGINAL ARTICLE

Case Control Study

35 Changes in rheumatoid arthritis under ultrasound before and after sinomenine injection

Huang YM, Zhuang Y, Tan ZM

43 Benefits of multidisciplinary collaborative care team-based nursing services in treating pressure injury wounds in cerebral infarction patients

Gu YH, Wang X, Sun SS

Retrospective Study

- Outcomes and complications of open, laparoscopic, and hybrid giant ventral hernia repair 51 Yang S, Wang MG, Nie YS, Zhao XF, Liu J
- 62 Surgical resection of intradural extramedullary tumors in the atlantoaxial spine via a posterior approach Meng DH, Wang JQ, Yang KX, Chen WY, Pan C, Jiang H
- 71 Vancomycin lavage for the incidence of acute surgical site infection following primary total hip arthroplasty and total knee arthroplasty

Duan MY, Zhang HZ

79 Distribution of transient receptor potential vanilloid-1 channels in gastrointestinal tract of patients with morbid obesity

Atas U, Erin N, Tazegul G, Elpek GO, Yıldırım B

91 Value of neutrophil-lymphocyte ratio in evaluating response to percutaneous catheter drainage in patients with acute pancreatitis

Gupta P, Das GC, Bansal A, Samanta J, Mandavdhare HS, Sharma V, Naseem S, Gupta V, Yadav TD, Dutta U, Varma N, Sandhu MS, Kochhar R



World Journal of Clinical Cas				
Conter	Thrice Monthly Volume 10 Number 1 January 7, 2022			
104	Influence of overweight and obesity on the mortality of hospitalized patients with community-acquired pneumonia			
	Wang N, Liu BW, Ma CM, Yan Y, Su QW, Yin FZ			
117	Minimally invasive open reduction of greater tuberosity fractures by a modified suture bridge procedure			
	Kong LP, Yang JJ, Wang F, Liu FX, Yang YL			
128	Increased levels of lactate dehydrogenase and hypertension are associated with severe illness of COVID-19 Jin ZM, Shi JC, Zheng M, Chen QL, Zhou YY, Cheng F, Cai J, Jiang XG			
136	Age, alcohol, sex, and metabolic factors as risk factors for colonic diverticulosis			
	Yan Y, Wu JS, Pan S			
143	Evaluation of right-to-left shunt on contrast-enhanced transcranial Doppler in patent foramen ovale- related cryptogenic stroke: Research based on imaging			
	Xiao L, Yan YH, Ding YF, Liu M, Kong LJ, Hu CH, Hui PJ			
155	Characterization of focal hypermetabolic thyroid incidentaloma: An analysis with F-18 fluorodeoxyglucose positron emission tomography/computed tomography parameters			
	Lee H, Chung YS, Lee JH, Lee KY, Hwang KH			
	Clinical Trials Study			
166	Low-dose intralesional injection of 5-fluorouracil and triamcinolone reduces tissue resident memory T cells in chronic eczema			
	Wu Y, Wang GJ, He HQ, Qin HH, Shen WT, Yu Y, Zhang X, Zhou ML, Fei JB			
	Observational Study			
177	Alterations in blink and masseter reflex latencies in older adults with neurocognitive disorder and/or diabetes mellitus			
	Bricio-Barrios JA, Ríos-Bracamontes E, Ríos-Silva M, Huerta M, Serrano-Moreno W, Barrios-Navarro JE, Ortiz GG, Huerta-Trujillo M, Guzmán-Esquivel J, Trujillo X			
189	Predicting adolescent perfectionism: The role of socio-demographic traits, personal relationships, and media			
	Livazović G, Kuzmanović K			
205	Novel m 4268TNC mutation in the mitachendrial tPNA ^{lls} gaps is associated with hearing loss in two			
	Novel m.4268T>C mutation in the mitochondrial tRNA ^{lle} gene is associated with hearing loss in two Chinese families			
	Zhao LJ, Zhang ZL, Fu Y			
217	Superior mesenteric venous thrombosis: Endovascular management and outcomes			
	Alnahhal K, Toskich BB, Nussbaum S, Li Z, Erben Y, Hakaim AG, Farres H			
	Randomized Controlled Trial			
227	Zinc carnosine-based modified bismuth quadruple therapy <i>vs</i> standard triple therapy for <i>Helicobacter pylori</i> eradication: A randomized controlled study			
	Ibrahim N, El Said H, Choukair A			

Contents

CASE REPORT

Acquired coagulation dysfunction resulting from vitamin K-dependent coagulation factor deficiency 236 associated with rheumatoid arthritis: A case report

Huang YJ, Han L, Li J, Chen C

242 Intraoperative thromboelastography-guided transfusion in a patient with factor XI deficiency: A case report

Guo WJ, Chen WY, Yu XR, Shen L, Huang YG

249 Positron emission tomography and magnetic resonance imaging combined with computed tomography in tumor volume delineation: A case report Zhou QP, Zhao YH, Gao L

254 Successful response to camrelizumab in metastatic bladder cancer: A case report Xie C, Yuan X, Chen SH, Liu ZY, Lu DL, Xu F, Chen ZQ, Zhong XM

260 HER2 changes to positive after neoadjuvant chemotherapy in breast cancer: A case report and literature review

Wang L, Jiang Q, He MY, Shen P

268 Hyper-accuracy three-dimensional reconstruction as a tool for better planning of retroperitoneal liposarcoma resection: A case report

Ye MS, Wu HK, Qin XZ, Luo F, Li Z

275 Recurrent postmenopausal bleeding - just endometrial disease or ovarian sex cord-stromal tumor? A case report

Wang J, Yang Q, Zhang NN, Wang DD

- 283 Complex proximal femoral fracture in a young patient followed up for 3 years: A case report Li ZY, Cheng WD, Qi L, Yu SS, Jing JH
- 289 Bilateral Hypertrophic Olivary Degeneration after Pontine Hemorrhage: A Case Report Zheng B, Wang J, Huang XQ, Chen Z, Gu GF, Luo XJ
- 296 Clinical characteristics and outcomes of primary intracranial alveolar soft-part sarcoma: A case report Chen JY, Cen B, Hu F, Qiu Y, Xiao GM, Zhou JG, Zhang FC
- Removal of laparoscopic cerclage stitches via laparotomy and rivanol-induced labour: A case report and 304 literature review Na XN, Cai BS
- 309 Cerebral venous sinus thrombosis in pregnancy: A case report Zhou B, Huang SS, Huang C, Liu SY
- 316 Eustachian tube teratoma: A case report Li JY, Sun LX, Hu N, Song GS, Dou WQ, Gong RZ, Li CT



Contents World Journal of Clinical Cases					
Conte	Thrice Monthly Volume 10 Number 1 January 7, 2022				
323	Protein-losing enteropathy caused by a jejunal ulcer after an internal hernia in Petersen's space: A case report				
	Yasuda T, Sakurazawa N, Kuge K, Omori J, Arai H, Kakinuma D, Watanabe M, Suzuki H, Iwakiri K, Yoshida H				
331	Lunate dislocation with avulsed triquetral fracture: A case report				
	Li LY, Lin CJ, Ko CY				
338	Clinical manifestations and prenatal diagnosis of Ullrich congenital muscular dystrophy: A case report				
	Hu J, Chen YH, Fang X, Zhou Y, Chen F				
345	Diagnosis and guidance of treatment of breast cancer cutaneous metastases by multiple needle biopsy: A case report				
	Li ZH, Wang F, Zhang P, Xue P, Zhu SJ				
353	Test of incremental respiratory endurance as home-based, stand-alone therapy in chronic obstructive pulmonary disease: A case report				
	Dosbaba F, Hartman M, Batalik L, Brat K, Plutinsky M, Hnatiak J, Formiga MF, Cahalin LP				
361	Diagnostic and surgical challenges of progressive neck and upper back painless masses in Madelung's disease: A case report and review of literature				
	Yan YJ, Zhou SQ, Li CQ, Ruan Y				
371	Suspected cerebrovascular air embolism during endoscopic esophageal varices ligation under sedation with fatal outcome: A case report				
	Zhang CMJ, Wang X				
381	An atypical primary malignant melanoma arising from the cervical nerve root: A case report and review of literture				
	Shi YF, Chen YQ, Chen HF, Hu X				
388	Epidural blood patch for spontaneous intracranial hypotension with subdural hematoma: A case report and review of literature				
	Choi SH, Lee YY, Kim WJ				



Contents

Thrice Monthly Volume 10 Number 1 January 7, 2022

ABOUT COVER

Editorial Board Member of World Journal of Clinical Cases, Ravi Kant, MD, Associate Professor, Division of Endocrinology, Diabetes and Metabolism, Medical University of South Carolina/Anmed Campus, Anderson, SC 29621, United States. rkant82@hotmail.com

AIMS AND SCOPE

The primary aim of World Journal of Clinical Cases (WJCC, World J Clin Cases) is to provide scholars and readers from various fields of clinical medicine with a platform to publish high-quality clinical research articles and communicate their research findings online.

WJCC mainly publishes articles reporting research results and findings obtained in the field of clinical medicine and covering a wide range of topics, including case control studies, retrospective cohort studies, retrospective studies, clinical trials studies, observational studies, prospective studies, randomized controlled trials, randomized clinical trials, systematic reviews, meta-analysis, and case reports.

INDEXING/ABSTRACTING

The WJCC is now indexed in Science Citation Index Expanded (also known as SciSearch®), Journal Citation Reports/Science Edition, Scopus, PubMed, and PubMed Central. The 2021 Edition of Journal Citation Reports® cites the 2020 impact factor (IF) for WJCC as 1.337; IF without journal self cites: 1.301; 5-year IF: 1.742; Journal Citation Indicator: 0.33; Ranking: 119 among 169 journals in medicine, general and internal; and Quartile category: Q3. The WJCC's CiteScore for 2020 is 0.8 and Scopus CiteScore rank 2020: General Medicine is 493/793.

RESPONSIBLE EDITORS FOR THIS ISSUE

Production Editor: Lin-YnTong Wang, Production Department Director: Xiang Li, Editorial Office Director: Jin-Lei Wang.

NAME OF JOURNAL	INSTRUCTIONS TO AUTHORS
World Journal of Clinical Cases	https://www.wignet.com/bpg/gerinfo/204
ISSN	GUIDELINES FOR ETHICS DOCUMENTS
ISSN 2307-8960 (online)	https://www.wjgnet.com/bpg/GerInfo/287
LAUNCH DATE	GUIDELINES FOR NON-NATIVE SPEAKERS OF ENGLISH
April 16, 2013	https://www.wignet.com/bpg/gerinfo/240
FREQUENCY	PUBLICATION ETHICS
Thrice Monthly	https://www.wjgnet.com/bpg/GerInfo/288
EDITORS-IN-CHIEF Bao-Gan Peng, Jerzy Tadeusz Chudek, George Kontogeorgos, Maurizio Serati, Ja Hyeon Ku	PUBLICATION MISCONDUCT https://www.wjgnet.com/bpg/gerinfo/208
EDITORIAL BOARD MEMBERS	ARTICLE PROCESSING CHARGE
https://www.wjgnet.com/2307-8960/editorialboard.htm	https://www.wjgnet.com/bpg/gerinfo/242
PUBLICATION DATE	STEPS FOR SUBMITTING MANUSCRIPTS
January 7, 2022	https://www.wignet.com/bpg/GerInfo/239
COPYRIGHT	ONLINE SUBMISSION
© 2022 Baishideng Publishing Group Inc	https://www.f6publishing.com

© 2022 Baishideng Publishing Group Inc. All rights reserved. 7041 Koll Center Parkway, Suite 160, Pleasanton, CA 94566, USA E-mail: bpgoffice@wjgnet.com https://www.wjgnet.com



W J C C World Journal of Clinical Cases

Submit a Manuscript: https://www.f6publishing.com

World J Clin Cases 2022 January 7; 10(1): 117-127

DOI: 10.12998/wjcc.v10.i1.117

Retrospective Study

ISSN 2307-8960 (online)

ORIGINAL ARTICLE

Minimally invasive open reduction of greater tuberosity fractures by a modified suture bridge procedure

Ling-Peng Kong, Juan-Juan Yang, Fu Wang, Fan-Xiao Liu, Yong-Liang Yang

ORCID number: Ling-Peng Kong 0000-0003-4809-6825; Juan-Juan Yang 0000-0003-2405-2414; Fu Wang 0000-0001-7641-3475; Fan-Xiao Liu 0000-0002-1412-849X; Yong-Liang Yang 0000-0001-8110-3949.

Author contributions: Yang YL is the guarantor and designed the study; Kong LP and Yang JJ participated in the acquisition, analysis, and interpretation of the data, and drafted the initial manuscript; Wang F and Liu FX revised the article critically for important intellectual content.

Institutional review board

statement: The study was reviewed and approved by the Shandong Provincial Hospital Affiliated to Shandong First Medical University Ethics Committee.

Informed consent statement: All study participants, or their legal guardian, provided informed written consent prior to study enrollment.

Conflict-of-interest statement: The authors declare that they have no conflicting interests.

Data sharing statement: All data analyzed during this study are included in this published article. Ling-Peng Kong, Fu Wang, Fan-Xiao Liu, Yong-Liang Yang, Department of Orthopaedics, Shandong Provincial Hospital Affiliated to Shandong First Medical University, Jinan 250021, Shandong Province, China

Juan-Juan Yang, Department of Radiotherapy, Shandong Cancer Hospital and Institute, Shandong First Medical University and Shandong Academy of Medical Sciences, Jinan 250117, Shandong Province, China

Corresponding author: Yong-Liang Yang, MD, PhD, Associate Chief Physician, Associate Professor, Surgeon, Department of Orthopaedics, Shandong Provincial Hospital Affiliated to Shandong First Medical University, No. 324 Jingwu Road, Jinan 250021, Shandong Province, China. yyljn@163.com

Abstract

BACKGROUND

Most greater tuberosity fractures can be treated without surgery but some have a poor prognosis. The surgical procedures for avulsion fractures of the humeral greater tuberosity include screw fixation, suture anchor fixation, and plate fixation, all of which have treatment-associated complications. To decrease surgical complications, we used a modified suture bridge procedure under direct vision and a minimally invasive small incision to fix fractures of the greater tuberosity of the humerus.

AIM

To investigate the clinical efficacy and outcomes of minimally invasive modified suture bridge open reduction of greater tuberosity evulsion fractures.

METHODS

Sixteen patients diagnosed between January 2016 and January 2019 with an avulsion-type greater tuberosity fracture of the proximal humerus and treated by minimally invasive open reduction and modified suture bridges with anchors were studied retrospectively. All were followed up by clinical examination and radiographs at 3 and 6 wk, 3, 6 and 12 mo after surgery, and thereafter every 6 mo. Outcomes were assessed preoperatively and postoperatively by a visual analog scale (VAS), the University of California Los Angeles (UCLA) shoulder score, the American Shoulder and Elbow Surgeon score (ASES), and range of motion (ROM) for shoulders.



WJCC | https://www.wjgnet.com

Supported by China Scholarship

Council, No. 201808080126; Incubation Fund of Shandong Provincial Hospital, No. 2020FY019; Young Scholars Program of Shandong Provincial Hospital; and Natural Science Foundation of Shandong Province, No. ZR202102180575.

Country/Territory of origin: China

Specialty type: Medicine, research and experimental

Provenance and peer review:

Unsolicited article; Externally peer reviewed.

Peer-review model: Single blind

Peer-review report's scientific quality classification

Grade A (Excellent): 0 Grade B (Very good): 0 Grade C (Good): C, C Grade D (Fair): 0 Grade E (Poor): 0

Open-Access: This article is an open-access article that was selected by an in-house editor and fully peer-reviewed by external reviewers. It is distributed in accordance with the Creative Commons Attribution NonCommercial (CC BY-NC 4.0) license, which permits others to distribute, remix, adapt, build upon this work non-commercially, and license their derivative works on different terms, provided the original work is properly cited and the use is non-commercial. See: htt ps://creativecommons.org/Licens es/by-nc/4.0/

Received: June 18, 2021 Peer-review started: June 18, 2021 First decision: September 28, 2021 Revised: October 4, 2021 Accepted: November 26, 2021 Article in press: November 26, 2021 Published online: January 7, 2022

P-Reviewer: Buckley RE, Pavone V S-Editor: Gao CC L-Editor: A P-Editor: Gao CC

RESULTS

Seven men and nine women, with an average age of 44.94 years, were evaluated. The time between injury and surgery was 1-2 d, with an average of 1.75 d. The mean operation time was 103.1 ± 7.23 min. All patients achieved bone union within 3 mo after surgery. VAS scores were significantly decreased (P = 0.002), and the mean degrees of forward elevation (P = 0.047), mean degrees of abduction (P = 0.035), ASES score (P = 0.092) were increased at 3 wk. The UCLA score was increased at 6 wk (P = 0.029) after surgery. The average degrees of external rotation and internal rotation both improved at 3 mo after surgery (P = 0.012 and P = 0.007, respectively). No procedure-related deaths or incision-related superficial or deep tissue infections occurred.

CONCLUSION

Modified suture bridge was effective for the treatment of greater tuberosity evulsion fractures, was easier to perform, and had fewer implants than other procedures.

Key Words: Minimally invasive; Greater tuberosity fracture; Open reduction; Suture bridge; Anchor

©The Author(s) 2022. Published by Baishideng Publishing Group Inc. All rights reserved.

Core Tip: Greater tuberosity fractures are special proximal humerus fractures that are often accompanied by rotator cuff injury. We used a modified suture bridge procedure with a minimally invasive small incision under direct vision to fix fractures of the greater tuberosity. The technique reduces the risk of weakly or loosely fixed implants, and avoids secondary surgery to remove the screw and plate internal fixation. The limited incision and direct vision not only allows repair of rotator cuff injury but also eliminates the use of knotless anchors, reducing the cost of implants.

Citation: Kong LP, Yang JJ, Wang F, Liu FX, Yang YL. Minimally invasive open reduction of greater tuberosity fractures by a modified suture bridge procedure. World J Clin Cases 2022; 10(1): 117-127

URL: https://www.wjgnet.com/2307-8960/full/v10/i1/117.htm DOI: https://dx.doi.org/10.12998/wjcc.v10.i1.117

INTRODUCTION

Proximal humerus fractures are common injuries, accounting for approximately 5% of all fractures^[1]. About 20% involve the greater tuberosity and are often accompanied by rotator cuff injuries of varying severity. The greater tuberosity of the humerus is the point of attachment of the rotator cuff, which often pulls the fractured fragments apart after avulsion[2,3]. Most greater tuberosity fractures can be treated without surgery, but some have a poor prognosis because of shoulder joint pain, movement limitation, acromion impingement, limb weakness, and other functional disorders[4-6]. The main surgical procedures for simple avulsion fractures are screw fixation, suture anchor fixation, and plate fixation[3]. Open reduction and internal plate fixation are widely used but are not free of problems, such as relatively large incision, damage to blood circulation in the bone and periosteum, and influence on fracture healing[7]. Conventional plates and locking plates have differing effects on fracture management[8,9], with locking plates being associated with a higher than expected incidence of plate fixation complications, such as ischemic necrosis, delayed healing, malunion, nonunion, and implant failure[10-12]. Procedures using cannulated screws and washers are simple and of short duration, but the incidence of postoperative stiffness and pain is higher that seen with other procedures [13]. Arthroscopic double-row anchor suture procedures are expensive and complicated to perform [14-16]. Inability to achieve adequate reduction and fixation of severely displaced fracture fragments with wire anchors in an arthroscopic procedure can lead to postoperative stiffness^[17]. Inspired by the repair of rotator cuff injuries using the suture bridge technique, we





modified that procedure to fix avulsion fractures of the greater tuberosity of the humerus through a minimally invasive small incision under direct vision. The aim was to reduce surgical complications and improve treatment. In this study, we retrospectively evaluated the clinical outcomes of 16 patients, including resuming work activity as well as restoration of strength and function.

MATERIALS AND METHODS

Study population

Patients with avulsion fractures of the greater tuberosity of the humerus confirmed by X-ray, computed tomography (CT) or magnetic resonance imaging were eligible for study inclusion, provided that the fractures were closed, surgically fixed within 3 wk, and followed-up for more than 1 year. The fractures were classified as described by Mutch et al[18]. Patients were excluded according to: (1) Split and compressed fractures of the greater tuberosity; (2) Fractures of the greater tuberosity associated with proximal humerus fracture; (3) Shoulder joint dysfunction before admission; or (4) Greater tuberosity fracture of the humerus combined with brachial plexus injury. Between January 2016 and January 2019, 16 patients with avulsed fractures of the greater tuberosity were treated by a single orthopedic trauma surgeon in our orthopedics department using minimally invasive open reduction by a modified suture bridge with anchors.

Radiologic assessment

Avulsion fractures of the humeral greater tuberosity were diagnosed preoperatively by X-ray (Figure 1A), axial CT scan (Figure 1B), coronal CT scan (Figure 1C), and three-dimensional reconstruction image (Figure 1D) of the humerus. Fragment size and displacement were measured by the longest fracture line observed in coronal and axial views on CT. After surgery, true anteroposterior views (i.e., neutral, 20° of external rotation, and axillary) were taken at 3 and 6 wk, 3, 6 and 12 mo, and then every 6 mo.

Surgical procedures

Surgery was performed under general anesthesia, with the patient in a 20° beach chair position. A 3-cm longitudinal skin incision was made from the anterolateral angle of the acromion. The deltoid muscle was dissected bluntly to expose the subacromial bursa. Supraspinatus and infraspinatus muscle avulsion fractures, greater tuberosity area fractures, multiple fracture fragments and rotator cuff lacerations were observed (Figure 2A). The broken end of the bone was cleaned, and the free bone fragments were removed. Two 5.0-mm anchors were inserted into the cartilaginous margin of the humeral head, and then the anchor lines were passed through the rotator cuff tissue and knotted (Figure 2B). A Kirschner wire was used for temporary fixation of the greater tuberosity fracture fragments, and a bone tunnel of appropriate length and 5-10 mm diameter (depending on the size of the fracture fragment) was drilled at the distal outer edge of the fracture line. One end of the anchor lines was guided through the bone tunnel by ordinary sutures and a knot was tied at the other end of the bone tunnel. The large tubercle fracture was reduced and fixed by the suture bridge technique, and the torn rotator cuff tissue was repaired. Intraoperative fluoroscopy showed the position of the anchors and the reduction of the fracture (Figure 2C). Figure 3 shows the main steps of the surgical procedure.

Postoperative rehabilitation

The arm was immobilized in a neutral position with a brace for 4 wk, to prevent internal rotation. The patients began pendulum exercises and continuous passive motion exercises within 48 h of surgery, similar to rehabilitation after rotator cuff repair. Passive forward flexion and abduction by use of a bar were allowed after 1 wk. After 4 wk, passive range of motion (ROM) exercises, including table sliding and stretching exercises, in addition to forward flexion in the supine position, were encouraged and preferably performed during or after a hot bath or shower. Three months after surgery, complete active ROM and strengthening exercises were allowed.

Functional assessment

All patients were followed-up, with clinical examinations carried out at 3 and 6 wk, 3, 6 and 12 mo after surgery, and thereafter every 6 mo. Visual analog scale (VAS) pain



Kong LP et al. Suture bridge for greater tuberositiy fractures

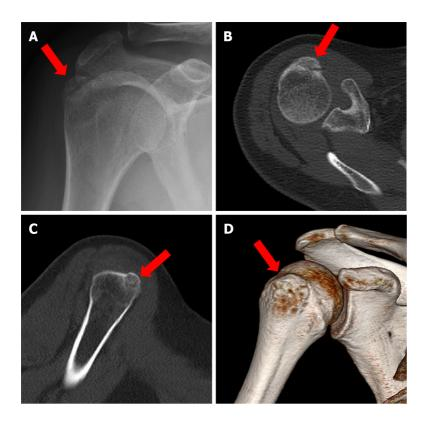

Figure 1 Imaging shows significant displacement of the fracture block of the humeral greater tuberosity of the patient. A: Shoulder joint X-ray orthotopic film; B: Axial computed tomography (CT) scan; C: Coronal CT scan; D: Three-dimensional reconstruction image of the humerus.

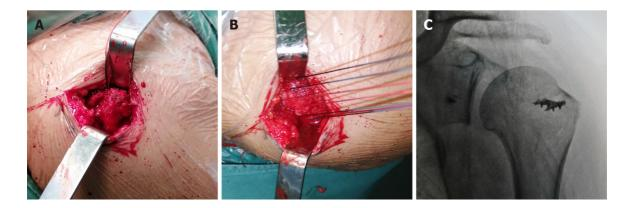

Figure 2 Intraoperative procedures and perspective. A: Avulsion fracture of supraspinatus and infraspinatus stopper, greater tuberosity fracture, multiple fracture fragments, rotator cuff tear; B: Anchor lines were passed through the rotator cuff tissue and knotted; C: Intraoperative fluoroscopy shows good reduction of the fracture block.

assessment, American Shoulder and Elbow Surgeon (ASES) score, University of California Los Angeles (UCLA) shoulder score and ROM of the joint were used to assess the function of the affected shoulder joint. Active joint ROM was measured by the forward flexion of the scapula plane and the external and internal rotation of the lateral arm. Internal rotation was estimated by determining the highest spinal segment the patient could reach with the thumb. For ease of statistical analysis, spinal segments were converted into numbers: segments T1 through T12 were designated as 1 through 12, segments L1 through L5 were designated as 13 through 17, and the sacrum was designated as 18[19,20]. The pain scale, shoulder function score, and active ROM were assessed by an independent reviewer.

Statistical analysis

The statistical analysis was performed with SPSS Statistics 20.0 (IBM Corp., Armonk, NY, United States). Postoperative clinical results, including ASES, UCLA and VAS scores, and degrees of ROM, were each reported as mean ± SE. Differences were



Zaisbideng® WJCC | https://www.wjgnet.com

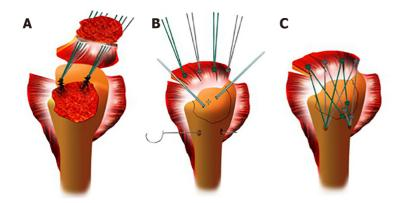

Figure 3 Schematic diagram of the operation procedure. A: Two 5.0-mm anchors were inserted into the cartilaginous margin of the humeral head, and then the anchor lines were threaded through the rotator cuff tissue; B: A Kirschner wire was used for temporary fixation of the greater tuberosity and a bone tunnel of appropriate length was drilled at the distal outer edge of the fracture line at approximately 5-10 mm, depending on the size of the fracture block; C: The larger tuberosity fracture block was reduced and fixed by the suture bridge technique, to repair the torn rotator cuff tissue. Because there should not be too many knots, the number of sutures used depended on the size of the fracture fragment. Generally, three sutures can be firmly fixed for avulsion fractures.

compared using Student's *t*-tests. Proportional values were compared using the χ^2 exact test, where applicable. For each test, a *P* value < 0.05 was considered significant.

RESULTS

Patient demographic characteristics

The 16 patients included 7 men and 9 women, with an average age of 45 (range: 20-65) years. The injuries had resulted from falls for 9 patients, traffic accidents for 4, and a crash for 3. Six fractures involved the left shoulder and ten involved the right shoulder. The time between injury and surgery was between 1 d and 2 d, with an average of 1.75 d. Seven patients had other fractures. One had had a right clavicle fracture, one patient had a left tibia and fibula fractures, and one patient had a left radius fracture. The demographic data are summarized in Table 1.

Radiologic outcomes and operative records

As shown in Table 2, the average height and width of the fracture fragments were 22.69 ± 1.88 (range: 10-33) mm and 16.94 ± 1.71 (range: 8-26) mm, respectively. The average displacement was 19.75 ± 2.05 (range: 5-30) mm. The average length of stay was 4.94 ± 0.25 (range: 4-7) d, mean procedure time was 103.1 ± 7.23 (range: 60-150) min, and mean operative blood loss was 51.88 ± 6.40 (range: 30-100) mL. Radiography and CT evaluation at 1 d after surgery demonstrated satisfactory reduction of the greater tuberosity (Figure 4A-C), and the fracture was healed at 1 mo after surgery (Figure 4D).

Follow-up results

The mean patient follow-up 16.31 ± 1.01 (range: 12-24) mo. Plain radiographs or CT scans demonstrated solid fusion at 3 mo after surgery for all 16 patients. Postoperative outcomes observed at the follow-up evaluations from 3 wk to 1 year after surgery are shown in Table 3. Forward elevation was significantly improved at 3 wk, from 65.63° ± 1.82° preoperatively to 71.88° \pm 2.41° (P = 0.047). External rotation improved from 9.38° \pm 1.93° to 15.00° \pm 2.19° at 3 mo (P = 0.012), and internal rotation improved from 17.56° $\pm 0.16^{\circ}$ to $16.81^{\circ} \pm 0.21^{\circ}$ at 3 mo (P = 0.007). Abduction increased from $48.13^{\circ} \pm 2.09^{\circ}$ to 56.88° \pm 3.38° 6 wk after surgery (*P* = 0.035). The VAS score significantly decreased from 6.19 \pm 0.21 points to 5.19 \pm 0.21 points at 3 wk (P = 0.002). The ASES score was significantly improved at 6 wk, from 38.69 ± 2.03 points to 43.56 ± 1.93 points (P = 0.092). The mean UCLA score improved from 9.94 ± 0.52 points to 11.5 ± 0.44 points at 6 wk (P = 0.029). The mean VAS score was 0.63 ± 0.22 , UCLA score was 29.75 ± 0.90 at 12 mo, and the mean ASES score was 89.81 ± 1.69 . The mean active forward flexion, external rotation, abduction and internal rotation of vertebral levels were 138.1° ± 2.23°, 33.44° ± 2.53°, 140.60° ± 3.35° and 13.31° ± 0.25°, respectively. None of the patients developed superficial or deep infections at the surgical site, and there were no wound healing problems in any of the patients. No sensory loss in the upper arm or shoulder associated with the axillary nerve or displacement was observed during the



Table 1 Patient demographic data											
Patient	Sex	Age	BMI	Complication				 Other fractures 	Cause of	Side	Time between injury
i attent	Jex	Aye		HBP	DM	CHD	Other		injury	Side	and surgery
1	F	63	22.86	No	No	No	COPD	No	Fall	R	1
2	F	52	27.66	No	No	No	No	No	Fall	L	2
3	F	62	20.57	Yes	Yes	No	No	Right clavicle fracture	Crash	R	2
4	М	25	23.62	No	No	No	No	No	Traffic accident	L	2
5	М	50	22.65	No	No	Yes	CVA	No	Crash	L	1
6	М	44	20.33	Yes	No	No	No	No	Fall	L	2
7	М	49	23.95	No	No	No	No	No	Fall	R	2
8	F	28	22.87	No	No	No	No	No	Fall	R	2
9	F	30	25.69	No	No	No	No	No	Fall	R	2
10	F	46	21.61	No	No	No	No	No	Fall	L	2
11	М	53	23.69	No	Yes	No	No	No	Traffic accident	R	2
12	М	20	26.33	No	No	No	No	Left tibia and fibula fracture	Traffic accident	L	2
13	F	30	28.57	No	No	No	No	No	Crash	R	2
14	F	65	21.50	No	No	No	No	No	Traffic accident	R	1
15	М	41	28.78	No	No	No	HCV	No	Fall	R	2
16	F	61	29.33	Yes	No	No	No	Left radius fracture	Fall	R	1

BMI: Body mass index; CHD: Coronary heart disease; COPD: Chronic obstructive pulmonary disease; CVA: Cough variant asthma; DM: Diabetes mellitus; HBP: High blood pressure; HCV: Hepatitis C virus.

follow-up period. No procedure-related deaths occurred.

DISCUSSION

When selecting the optimal surgical fixation procedure for fractures of the greater tuberosity of the humerus, the deforming force caused by rotator cuff muscle elongation should be taken into account. The insertions of the supraspinatus, infraspinatus, and teres minor are on the greater tuberosity of the humerus, and their coupling force controls the function of the shoulder joint. Ogawa et al[21] reported that most fractures of the greater tubercle of the humerus (57%) involve the supraspinatus and supraspinatus, resulting in upward and backward displacement of the tubercle in the same direction as the rotator cuff pull by an intact supraspinatus tendon, and noted that posterior displacement is important because it is often underestimated and delays treatment. On the other hand, Mutch et al [18,22] reported that 20% of the fractured pieces of the greater tuberculum shifted downward. Bahrs et al [23] reported that downward displacement occurred in 25.2% of fractures, suggesting that it might be caused by direct downward force or the impact of the greater tuberculum on the acromion during extreme abduction of the upper limb. With anterior dislocation of the shoulder, the shear force at the glenoid margin can also lead to fracture of the greater tuberosity. Figure 5 shows a case of steel plate treatment failure for a greater tuberosity fracture. Its attachment to the rotator cuff moves the greater tuberosity of the humerus closer to the shoulder joint, and because of its anatomical position, it is difficult achieve fixation with traditional steel plates. The greater tuberosity was displaced because rotator cuff traction was neglected. After a second operation, the fracture was fixed with screws and steel wire against rotator cuff pull, and satisfactory results were obtained.

The suture bridge technique covers the fracture block with high-strength thread at the end of the anchor, which effectively disperses the shear and torsion forces of the suture line to achieve satisfactory suture and fixation effects. The network structure



WJCC | https://www.wjgnet.com

Table 2 Bone fragments, displacement, and intraoperative data								
Patients	Height of the fragments (mm)	Width of the fragments (mm)	Displacement (mm)	Operative time (h)	Bleeding volume (mL)	Length of stay (d)		
1	15	25	10	2	100	4		
2	20	19	15	1	50	4		
3	30	8	5	1.5	50	4		
4	10	26	20	1.5	30	6		
5	33	8	30	1.5	30	5		
6	25	10	16	3	30	4		
7	17	19	20	1	50	5		
8	33	9	15	2.5	100	6		
9	26	15	30	2	50	6		
10	30	10	26	2	30	5		
11	19	22	30	2	50	4		
12	20	24	8	2	100	4		
13	28	15	25	2	50	6		
14	16	23	14	1.5	30	5		
15	12	26	24	1	50	7		
16	29	12	28	1.5	30	4		

Table 3 Postoperative outcomes

		Postoperative				
Outcome	Preoperative	3 wk	6 wk	3 mo	6 mo	12 mo
VAS	6.19 ± 0.21	5.19 ± 0.21^{a}	3.81 ± 0.16^{a}	2.38 ± 0.20^{a}	1.0 ± 0.20^{a}	0.63 ± 0.22^{a}
Forward elevation (degree)	65.63 ± 1.82	71.88 ± 2.41^{a}	77.81 ± 2.12 ^a	95.31 ± 1.91 ^a	116.3 ± 2.07^{a}	138.1 ± 2.23 ^a
External rotation (degree)	8.13 ± 1.36	9.38 ± 1.93	10.94 ± 2.1	15 ± 2.19 ^a	27.81 ± 2.28 ^a	33.44 ± 2.53 ^a
Abduction (degree)	48.13 ± 2.09	50.63 ± 2.66	56.88 ± 3.38^{a}	82.5 ± 3.10^{a}	108.8 ± 3.52^{a}	138.8 ± 2.72 ^a
Internal rotation	17.56 ± 0.16	17.44 ± 0.16	17.19 ± 0.16	16.81 ± 0.21^{a}	15.19 ± 0.23^{a}	13.31 ± 0.25 ^a
ASES	38.69 ± 2.03	40.13 ± 2.05	43.56 ± 1.93 ^a	58.69 ± 1.82^{a}	74.44 ± 1.98^{a}	89.81 ± 1.69 ^a
UCLA	9.94 ± 0.52	10.19 ± 0.65	11.5 ± 0.44^{a}	14.69 ± 0.51^{a}	22.25 ± 0.64^{a}	29.75 ± 0.90^{a}

^a*P* < 0.05 preoperative *vs* postoperative.

ASES: American Shoulder and Elbow Surgeons score; UCLA: University of California Los Angeles score; VAS: Visual analog scale.

formed by the high-strength thread crossing firmly fixes the avulsion bone and rotator cuff. Lin et al[24] reported that the supraspinatus muscle has obvious superiority to the traction tension of the greater tuberosity fragment using suture bridge in comparison to canulated screw fixation. The fracture fragment covered 100% of the rotator cuff footprint by the suture bridge technique. It not only reduced the tension of the supraspinatus muscle but also provided maximum contact area, which increased the fixation strength of the fracture block and decreased gap formation. In this study, clinical follow-up was conducted at 3 and 6 wk, 3, 6 and 12 mo after surgery, and every 6 mo afterward. Figure 4 shows good reduction of the greater tuberosity and a firmly fixed fractured mass. Operative records (Table 2) and follow-up results (Table 3) showed that the surgical trauma was small, postoperative complications were few, pain was light, and recovery was rapid. The suture bridge procedure achieved good therapeutic results and patient benefits. Minimally invasive open reduction by a modified suture bridge with anchors reconstructed the original footprint area of the rotator cuff, which allowed an increase in surface and fixation

Baishidena® WJCC | https://www.wjgnet.com

Kong LP et al. Suture bridge for greater tuberositiy fractures

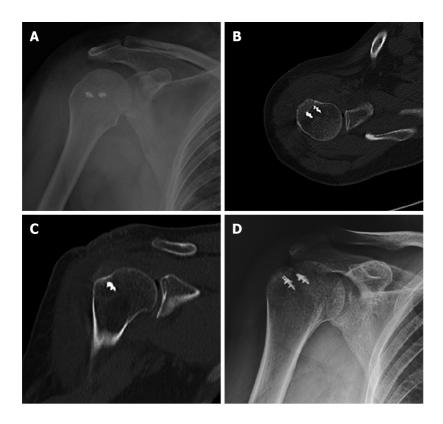

Figure 4 Postoperative radiograph and computed tomography showed good reduction of the greater tuberosity. Fracture block alignment was good 1 d after surgery. A: Shoulder joint X-ray orthotopic film; B: Axial computed tomography (CT) scan; C: Coronal CT scan; D: The patient achieved bone union 1 mo after surgery.

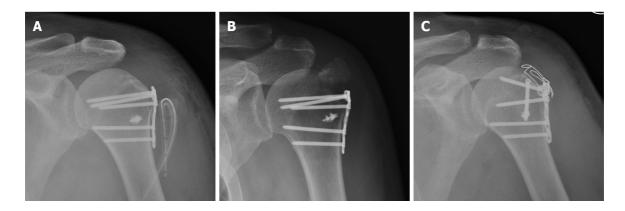

Figure 5 Failure of steel plate treatment for a greater tuberosity fracture. A: Because of the anatomical position, it is difficult to appropriate the position of a traditional steel plate; B: The greater tuberosity became displaced due to rotator cuff traction being neglected; C: After a second operation, the fracture was fixed with screws and steel wire against rotator cuff pull, and a satisfactory result was obtained.

area. Our technique allows for a broad contact surface and fixation area, the stability of the greater tuberosity was enhanced, which facilitated fracture union and allowed early functional exercise. We also found that an even distribution of load was provided by the four fixation points, which dispersed stress and was conducive to recovery of rotator cuff function.

The double-row anchor bridge suture technique has been widely used in arthroscopic surgery [25]. Compared with traditional surgical methods, it has better biomechanical advantages for repairing rotator cuff injuries and fixing fractures of the greater tuberosity[17]. However arthroscopic surgery also has some limitations, including complicated operations and longer operation time that increase surgical risk, and the procedures have a high learning curve[26]. It has also been reported that arthroscopic double-row anchoring is unlikely to adequately reduce and repair severely displaced fracture fragments and may even damage the rotator cuff[27]. Using minimally invasive open reduction with suture bridge technology can overcome the disad-



Zaishidena® WJCC | https://www.wjgnet.com

vantages of canulated screw fixation and steel plate internal fixation, reduce the risk of weak or loose implant fixation, and avoid second operations to remove the internal fixation devices, decreasing the cost compared with arthroscopy. Benefits of the modified suture bridge technique are good reduction of fracture fragments and the examination and repair of rotator cuff injury through a limited incision and direct vision.

Rouleau et al[3] described a surgical approach similar to ours that used three anchors in the proximal row, with two anchors or an interference screw placed distal to the fracture bed in the distal row. They did not drill a bone tunnel at the distal outer edge of the fracture line, but both techniques use the suture bridge technique to cover the fracture block and 100% of the rotator cuff footprint, providing maximum contact area and increasing the fixation strength of the fracture block. However, our technique eliminates the use of knotless anchors, which not only reduces the cost of implants but also reduces the rejection reaction of some patients with external anchors and reduces the risk of surgical infection. For some patients with osteoporosis, the use of knotless anchors increases the risk of anchor extraction, leading to failure of fixation. Also, more procedure steps, a longer procedure time, and a longer learning curve are involved in positioning and inserting knotless anchors. Although there is a possibility of suture cut-out with our surgical approach to the bone tunnel, our follow-up results (Table 3) indicate that the efficacy of this technique is reliable. We use more than three sutures through the bone tunnel, and by selecting the right location of the bone tunnel, we can reduce the pressure and the risk of suture cut-out. In short, our technique is not only effective but also has fewer implants, lower cost, a simpler surgical procedure, and easier promotion compared with their technique.

However, this technique is only suitable for avulsion fractures of the greater tuberosity of the humerus. An analysis of 199 cases by Mutch et al[18] in 2014, described avulsion fractures (smaller fracture mass, horizontal fracture line), crackle fractures (larger fracture mass, vertical fracture line), and compression fractures (internal displacement of fracture mass into the cancellous bone). In this study, the average height and width of the fracture blocks were 22.69 ± 1.88 (range: 10-33) mm and 16.94 ± 1.71 (range: 8-26) mm. Because the avulsion fracture fragments were small, it was difficult to fix the blocks with canulated screws. The avulsion fracture block is often located above the greater tuberosity, and plates cannot be positioned properly, which leads to complications and possible failure of fixation. However, the split fracture block is so large that is difficult to maintain stability of the fracture fragment with the suture bridge. If the compression fracture block is stable, then nonoperative treatment is generally adopted.

Our study has some limitations. First, it was a retrospective study without a control group using other fixation techniques, such as locking compression plates or arthroscopic fixation. Second, the average age of the patients was 44.94 (range: 20-65) years. As there were few patients with overt osteoporosis, to determine whether they would be suited for this procedure will require further investigation. Last, the sample size was small, with only 16 cases, and the follow-up durations were no more than 2 years. Further evaluation of the effectiveness of our minimally invasive suture bridge open reduction technique for the treatment of fractures of the greater tuberosity requires accumulation of more cases, longer follow-up, and inclusion of a control group using other treatment methods.

CONCLUSION

Minimally invasive open reduction of greater tuberosity avulsion fractures by a modified suture bridge with anchors of the humerus yielded an acceptable clinical result, with firm fixation that allowed early postoperative passive shoulder movement. The technique requires fewer implants than other procedures, is simpler to perform, and easier to begin using compared with other techniques. It is an efficient and reliable method for the treatment of avulsion-type greater tuberosity fractures of the humerus.

ARTICLE HIGHLIGHTS

Research background

Most greater tuberosity fractures can be treated without surgery but some have a poor prognosis. The main surgical procedures for avulsion fractures of the humeral greater



tuberosity are screw fixation, suture anchor fixation, and plate fixation; there are some complications after surgery.

Research motivation

Our experience with repair of rotator cuff injuries by the suture bridge technique led us adapt it to fixation of fractures of the greater tuberosity of the humerus using a modified minimally invasive small incision under direct vision. The aim was to improve patient care and reduce surgical complications.

Research objectives

The purpose of the study was to describe a modified minimally invasive surgical technique for the treatment of avulsion fractures of the greater tuberosity of the humerus. To this end, we investigated the clinical efficacy and outcomes of the procedure.

Research methods

Sixteen patients with avulsion fractures of the greater tuberosity of the proximal humerus and were treated with minimally invasive open reduction by modified suture bridges with anchors between January 2016 and January 2019 were retrospectively studied. All were followed-up by clinical examinations and radiographs at 3 and 6 wk, 3, 6 and 12 mo after surgery, and every 6 mo afterward. Outcomes were assessed preoperatively and postoperatively with a visual analog scale (VAS), the University of California Los Angeles (UCLA) shoulder score, the American Shoulder and Elbow Surgeons score (ASES), and shoulder range of motion (ROM).

Research results

All patients achieved bone union within 3 mo after surgery. VAS scores significantly decreased within 3 wk after surgery (P = 0.002). The mean degrees of forward elevation increased at 3 wk (P = 0.047). The mean degrees of abduction, ASES and UCLA scores increased at 6 wk (P = 0.035, P = 0.092 and P = 0.029, respectively). The average degrees of external and internal rotation improved at 3 mo (P = 0.012 and P =0.007, respectively).

Research conclusions

Minimally invasive open reduction of avulsion fractures of the greater tuberosity of the humerus by a modified suture bridge with anchors yielded an acceptable clinical result, with firm fixation and allowed early postoperative passive shoulder movement. The technique requires fewer implants, is a simpler procedure, and is easier to begin using compared with other techniques. It is an effective and reliable method for the treatment of avulsion fractures of the greater tuberosity of the humerus.

Research perspectives

This retrospective study lacked a control group using other fixation techniques, such as locking compression plates or arthroscopic fixation. Further evaluation of the effectiveness of our minimally invasive suture bridge open reduction technique for the treatment of fractures of the greater tuberosity requires accumulation of more cases, longer follow-up, and inclusion of a control group using other treatment methods.

REFERENCES

- Vijayvargiya M, Pathak A, Gaur S. Outcome Analysis of Locking Plate Fixation in Proximal Humerus Fracture. J Clin Diagn Res 2016; 10: RC01-RC05 [PMID: 27656515 DOI: 10.7860/JCDR/2016/18122.8281
- 2 Kim DR, Noh YM, Lee SY. Arthroscopic Reduction and Suture Bridge Fixation of a Large Displaced Greater Tuberosity Fracture of the Humerus. Arthrosc Tech 2019; 8: e975-e985 [PMID: 31687329 DOI: 10.1016/j.eats.2019.05.0071
- Rouleau DM, Mutch J, Laflamme GY. Surgical Treatment of Displaced Greater Tuberosity Fractures 3 of the Humerus. J Am Acad Orthop Surg 2016; 24: 46-56 [PMID: 26700632 DOI: 10.5435/JAAOS-D-14-00289]
- 4 Chen YF, Zhang W, Chen Q, Wei HF, Wang L, Zhang CQ. AO X-shaped midfoot locking plate to treat displaced isolated greater tuberosity fractures. Orthopedics 2013; 36: e995-e999 [PMID: 23937765 DOI: 10.3928/01477447-20130724-13]
- White EA, Skalski MR, Patel DB, Gross JS, Tomasian A, Heckmann N, Matcuk GR Jr. Isolated greater tuberosity fractures of the proximal humerus: anatomy, injury patterns, multimodality



imaging, and approach to management. Emerg Radiol 2018; 25: 235-246 [PMID: 29453500 DOI: 10.1007/s10140-018-1589-8]

- Sofu H, Gürsu S, Koçkara N, Oner A, Issin A, Camurcu Y. Recurrent anterior shoulder instability: 6 Review of the literature and current concepts. World J Clin Cases 2014; 2: 676-682 [PMID: 25405191 DOI: 10.12998/wjcc.v2.i11.676]
- Alberio RL, Del Re M, Grassi FA. Minimally Invasive Plate Osteosynthesis for Proximal Humerus 7 Fractures: A Retrospective Study Describing Principles and Advantages of the Technique. Adv Orthop 2018; 2018: 5904028 [PMID: 29971167 DOI: 10.1155/2018/5904028]
- 8 George MS. Fractures of the greater tuberosity of the humerus. J Am Acad Orthop Surg 2007; 15: 607-613 [PMID: 17916784 DOI: 10.5435/00124635-200710000-00005]
- 9 Augat P, von Rüden C. Evolution of fracture treatment with bone plates. Injury 2018; 49 Suppl 1: S2-S7 [PMID: 29929687 DOI: 10.1016/S0020-1383(18)30294-8]
- Thanasas C, Kontakis G, Angoules A, Limb D, Giannoudis P. Treatment of proximal humerus 10 fractures with locking plates: a systematic review. J Shoulder Elbow Surg 2009; 18: 837-844 [PMID: 19748802 DOI: 10.1016/j.jse.2009.06.004]
- 11 Kavuri V, Bowden B, Kumar N, Cerynik D. Complications Associated with Locking Plate of Proximal Humerus Fractures. Indian J Orthop 2018; 52: 108-116 [PMID: 29576637]
- 12 Panagiotopoulou VC, Varga P, Richards RG, Gueorguiev B, Giannoudis PV. Late screw-related complications in locking plating of proximal humerus fractures: A systematic review. Injury 2019; 50: 2176-2195 [PMID: 31727401 DOI: 10.1016/j.injury.2019.11.002]
- 13 Yoon TH, Choi CH, Choi YR, Oh JT, Chun YM. Clinical outcomes of minimally invasive open reduction and internal fixation by screw and washer for displaced greater tuberosity fracture of the humerus. J Shoulder Elbow Surg 2018; 27: e173-e177 [PMID: 29305100 DOI: 10.1016/j.jse.2017.11.029
- 14 Huang AL, Thavorn K, van Katwyk S, MacDonald P, Lapner P. Double-Row Arthroscopic Rotator Cuff Repair Is More Cost-Effective Than Single-Row Repair. J Bone Joint Surg Am 2017; 99: 1730-1736 [PMID: 29040127 DOI: 10.2106/JBJS.16.01044]
- 15 Bisson L, Zivaljevic N, Sanders S, Pula D. A cost analysis of single-row vs double-row and suture bridge rotator cuff repair methods. Knee Surg Sports Traumatol Arthrosc 2015; 23: 487-493 [PMID: 23229385 DOI: 10.1007/s00167-012-2338-21
- Song HS, Williams GR Jr. Arthroscopic reduction and fixation with suture-bridge technique for 16 displaced or comminuted greater tuberosity fractures. Arthroscopy 2008; 24: 956-960 [PMID: 18657746 DOI: 10.1016/j.arthro.2008.01.009]
- 17 Ji JH, Shafi M, Song IS, Kim YY, McFarland EG, Moon CY. Arthroscopic fixation technique for comminuted, displaced greater tuberosity fracture. Arthroscopy 2010; 26: 600-609 [PMID: 20434656 DOI: 10.1016/j.arthro.2009.09.011]
- Mutch J, Laflamme GY, Hagemeister N, Cikes A, Rouleau DM. A new morphological classification 18 for greater tuberosity fractures of the proximal humerus: validation and clinical implications. Bone Joint J 2014; 96-B: 646-651 [PMID: 24788500 DOI: 10.1302/0301-620X.96B5.32362]
- 19 Kim SJ, Choi YR, Lee HH, Chun YM. Surgical Results of Delaminated Rotator Cuff Repair Using Suture-Bridge Technique With All-Layers or Bursal Layer-Only Repair. Am J Sports Med 2016; 44: 468-473 [PMID: 26646515 DOI: 10.1177/0363546515615573]
- 20 Park JS, Park HJ, Kim SH, Oh JH. Prognostic Factors Affecting Rotator Cuff Healing After Arthroscopic Repair in Small to Medium-sized Tears. Am J Sports Med 2015; 43: 2386-2392 [PMID: 26286879 DOI: 10.1177/0363546515594449]
- Ogawa K, Yoshida A, Ikegami H. Isolated fractures of the greater tuberosity of the humerus: 21 solutions to recognizing a frequently overlooked fracture. J Trauma 2003; 54: 713-717 [PMID: 12707533 DOI: 10.1097/01.TA.0000057230.30979.49]
- 22 Mutch JA, Rouleau DM, Laflamme GY, Hagemeister N. Accurate Measurement of Greater Tuberosity Displacement Without Computed Tomography: Validation of a Method on Plain Radiography to Guide Surgical Treatment. J Orthop Trauma 2014; 28: 445-451 [PMID: 24270356 DOI: 10.1097/BOT.00000000000038]
- 23 Bahrs C, Lingenfelter E, Fischer F, Walters EM, Schnabel M. Mechanism of injury and morphology of the greater tuberosity fracture. J Shoulder Elbow Surg 2006; 15: 140-147 [PMID: 16517355 DOI: 10.1016/j.jse.2005.07.004]
- 24 Lin CL, Hong CK, Jou IM, Lin CJ, Su FC, Su WR. Suture anchor vs screw fixation for greater tuberosity fractures of the humerus--a biomechanical study. J Orthop Res 2012; 30: 423-428 [PMID: 21858857 DOI: 10.1002/jor.21530]
- Li R, Cai M, Tao K. Arthroscopic reduction and fixation for displaced greater tuberosity fractures 25 using the modified suture-bridge technique. Int Orthop 2017; 41: 1257-1263 [PMID: 28401278 DOI: 10.1007/s00264-017-3461-y]
- 26 Lee SU, Jeong C, Park IJ. Arthroscopic fixation of displaced greater tuberosity fracture of the proximal humerus. Knee Surg Sports Traumatol Arthrosc 2012; 20: 378-380 [PMID: 22057357 DOI: 10.1007/s00167-011-1748-x]
- 27 Bhatia DN, van Rooyen KS, du Toit DF, de Beer JF. Surgical treatment of comminuted, displaced fractures of the greater tuberosity of the proximal humerus: a new technique of double-row sutureanchor fixation and long-term results. Injury 2006; 37: 946-952 [PMID: 16934265 DOI: 10.1016/j.injury.2006.06.009]





Published by Baishideng Publishing Group Inc 7041 Koll Center Parkway, Suite 160, Pleasanton, CA 94566, USA Telephone: +1-925-3991568 E-mail: bpgoffice@wjgnet.com Help Desk: https://www.f6publishing.com/helpdesk https://www.wjgnet.com

