World Journal of *Clinical Cases*

World J Clin Cases 2021 April 6; 9(10): 2160-2418





Published by Baishideng Publishing Group Inc

W J C C World Journal of Clinical Cases

Contents

Thrice Monthly Volume 9 Number 10 April 6, 2021

MINIREVIEWS

2160 Tertiary peritonitis: A disease that should not be ignored Marques HS, Araújo GRL, da Silva FAF, de Brito BB, Versiani PVD, Caires JS, Milet TC, de Melo FF

2170 SARS-CoV-2, surgeons and surgical masks

Khalil MI, Banik GR, Mansoor S, Alqahtani AS, Rashid H

ORIGINAL ARTICLE

Case Control Study

2181 Iguratimod promotes transformation of mononuclear macrophages in elderly patients with rheumatoid arthritis by nuclear factor-KB pathway

Liu S, Song LP, Li RB, Feng LH, Zhu H

Retrospective Study

2192 Factors associated with overall survival in early gastric cancer patients who underwent additional surgery after endoscopic submucosal dissection

Zheng Z, Bu FD, Chen H, Yin J, Xu R, Cai J, Zhang J, Yao HW, Zhang ZT

- 2205 Epidemiological and clinical characteristics of 65 hospitalized patients with COVID-19 in Liaoning, China Zhang W, Ban Y, Wu YH, Liu JY, Li XH, Wu H, Li H, Chen R, Yu XX, Zheng R
- 2218 Comprehensive clinicopathologic characteristics of intraabdominal neurogenic tumors: Single institution experience

Simsek C, Uner M, Ozkara F, Akman O, Akyol A, Kav T, Sokmensuer C, Gedikoglu G

2228 Distribution and drug resistance of pathogens in burn patients in China from 2006 to 2019 Chen H, Yang L, Cheng L, Hu XH, Shen YM

Observational Study

2238 Impact of simethicone on bowel cleansing during colonoscopy in Chinese patients Zhang H, Liu J, Ma SL, Huang ML, Fan Y, Song M, Yang J, Zhang XX, Song QL, Gong J, Huang PX, Zhang H

Prospective Study

Effect of suspension training on neuromuscular function, postural control, and knee kinematics in anterior 2247 cruciate ligament reconstruction patients

Huang DD, Chen LH, Yu Z, Chen QJ, Lai JN, Li HH, Liu G

CASE REPORT

2259 Turner syndrome with positive SRY gene and non-classical congenital adrenal hyperplasia: A case report He MN, Zhao SC, Li JM, Tong LL, Fan XZ, Xue YM, Lin XH, Cao Y



 Mechanical thrombectomy for acute occlusion of the posterior inferior cerebellar artery: A case report <i>Zhang HB, Wang P, Wang Y, Wang JH, Li Z, Li R</i> Bilateral retrocorneal hyaline scrolls secondary to asymptomatic congenital syphilis: A case report <i>Jin YQ. Hu YP. Dai Q. Wu SQ</i> Recurrent undifferentiated embryonal sarcoma of the liver in adult patient treated by pembrolizumab: case report <i>Yu XH, Huang J, Ge NJ, Yang YF, Zhao JY</i> Adult onset type 2 familial hemophagocytic lymphohistiocytosis with <i>PRF1</i> c.65delC/c.163C>T compoun heterozygous mutations: A case report <i>Liu XY, Nie YB, Chen XJ, Gao XH, Zhai LJ, Min FL</i> Salvage of vascular graft infections <i>via</i> vacuum sealing drainage and rectus femoris muscle flat transposition: A case report <i>Zhang P, Tao FL, Li QH, Zhou DS, Liu FX</i> Innovative chest wall reconstruction with a locking plate and cement spacer after radical resection chondrosarcoma in the sternum: A case report <i>Lin CW, Ho TY, Yeh CW, Chen HT, Chiang IP, Fong YC</i> Changes in sleep parameters following biomimetic oral appliance therapy: A case report <i>Singh GD, Kherani S</i> Bone remodeling in sigmoid sinus diverticulum after stenting for transverse sinus stenosis in pulsati timuitus: A case report <i>Qiu XY, Zhao PF, Ding HY, Li XS, Lv H, Yang ZH, Gong SS, Jin L, Wang ZC</i> Prolonged use of bedaquiline in two patients with pulmonary extensively drug-resistant tuberculosis: Tv case reports <i>Gao JT, Xie L, Ma LP, Shu W, Zhang LJ, Ning YJ, Xie SH, Liu YH, Gao MQ</i> Low-grade mucinous appendiceal neoplasm mimicking an ovarian lesion: A case report and review literature <i>Barges AL, Reis-de-Carvalho C, Chordo M, Pereira H, Djokovic D</i> 	World Journal of Clinical Cases				
 <i>Zhung HB, Wang P, Wang Y, Wang JH, Li Z, Li R</i> 2274 Bilateral retrocorneal hyaline scrolls secondary to asymptomatic congenital syphilis: A case report <i>Jin YQ, Hu YP, Dai Q, Wu SQ</i> 2281 Recurrent undifferentiated embryonal sarcoma of the liver in adult patient treated by pembrolizumab: case report <i>Yu XH, Huang J, Ge NJ, Yang YF, Zhao JY</i> 2289 Adult onset type 2 familial hemophagocytic lymphohistiocytosis with <i>PRF1</i> c.65delC/c.163C>T compoun heterozygous mutations: A case report <i>Liu XY, Nie YB, Chen XJ, Gao XH, Zhai LJ, Min FL</i> 2296 Salvage of vascular graft infections <i>via</i> vacuum sealing drainage and rectus femoris muscle flit <i>Zhang P, Tao FL, Li QH, Zhou DS, Liu FX</i> 2302 Innovative chest wall reconstruction with a locking plate and cement spacer after radical resection chondrosarcoma in the sternum: A case report <i>Lin CW, Ho TY, Yeh CW, Chen HT, Chiang IP, Fong YC</i> 2310 Changes in sleep parameters following biomimetic oral appliance therapy: A case report <i>Singh GD, Kherani S</i> 2300 Bone remodeling in sigmoid sinus diverticulum after stenting for transverse sinus stenosis in pulsati funtitus: A case report <i>Qiu XY, Zhao PF, Ding HY, Li XS, Lv H, Yang ZH, Gong SS, Jin L, Wang ZC</i> 2316 Prolonged use of bedaquiline in two patients with pulmonary extensively drug-resistant tuberculosis: Tv case reports <i>Gao JT, Xie J, Ma LP, Shu W, Zhang LJ, Ning YJ, Xie SH, Liu YH, Gao MQ</i> 2334 Low-grade mucinous appendiceal neoplasm mimicking an ovarian lesion: A case report and review literature <i>Borges AL, Reis-de-Carvalho C, Chordo M, Pereira H, Djokovic D</i> 2344 Granulomatosis with polyangiitis presenting as high fever with diffuse alveolar hemorrhage and oth media: A case report 	Conter	its Thrice Monthly Volume 9 Number 10 April 6, 2021			
 2274 Bilateral retrocorneal hyaline scrolls secondary to asymptomatic congenital syphilis: A case report <i>Jin YQ. Hu YP. Dai Q. Wu SQ</i> 2281 Recurrent undifferentiated embryonal sarcoma of the liver in adult patient treated by pembrolizumab: case report <i>Yu XH, Huang J. Ge NJ, Yang YF, Zhao JY</i> 2289 Adult onset type 2 familial hemophagocytic lymphohistiocytosis with <i>PRF1</i> c.65delC/c.163C>T compour heterozygous mutations: A case report <i>Liu XY, Nie YB, Chen XJ, Gao XH, Zhai LJ, Min FL</i> 2296 Salvage of vascular graft infections <i>via</i> vacuum sealing drainage and rectus femoris muscle flat maposition: A case report <i>Zhang P, Tao FL, Li QH, Zhou DS, Liu FX</i> 2302 Innovative chest wall reconstruction with a locking plate and cement spacer after radical resection chondrosarcoma in the sternum: A case report <i>Lin CW, Ho TY, Yeh CW, Chen HT, Chiang IP, Fong YC</i> 2312 Changes in sleep parameters following biomimetic oral appliance therapy: A case report <i>Singh GD, Kherani S</i> 2320 Bone remodeling in sigmoid sinus diverticulum after stenting for transverse sinus stenosis in pulsati funtitus: A case report <i>Qiu XY, Zhao PF, Ding HY, Li XS, Lv H, Yang ZH, Gong SS, Jin L, Wang ZC</i> 2336 Prolonged use of bedaquiline in two patients with pulmonary extensively drug-resistant tuberculosis: Tv case reports <i>Gao JT, Xie L, Ma LP, Shu W, Zhang LJ, Ning YJ, Xie SH, Liu YH, Gao MQ</i> 2334 Low-grade mucinous appendiceal neoplasm mimicking an ovarian lesion: A case report and review literature <i>Borges AL, Reis-de-Carvalho C, Chorão M, Pereira H, Djokovic D</i> 2344 Granulomatosis with polyangiitis presenting as high fever with diffuse alveolar hemorrhage and otim media: A case report 	2268	Mechanical thrombectomy for acute occlusion of the posterior inferior cerebellar artery: A case report			
 Jin YQ, Hu YP, Dai Q, Wu SQ 2281 Recurrent undifferentiated embryonal sarcoma of the liver in adult patient treated by pembrolizumab: case report Yu XH, Huang J, Ge NJ, Yang YF, Zhao JY 2289 Adult onset type 2 familial hemophagocytic lymphohistiocytosis with <i>PRF1</i> c.65delC/c.163C>T compound heterozygous mutations: A case report Liu XY, Nie YB, Chen XJ, Gao XH, Zhai LJ, Min FL 2296 Salvage of vascular graft infections via vacuum sealing drainage and rectus femoris muscle flattransposition: A case report Zhang P, Tao FL, Li QH, Zhou DS, Liu FX 2302 Innovative chest wall reconstruction with a locking plate and cement spacer after radical resection chondrosarcoma in the sternum: A case report Lin CW, Ho TY, Yeh CW, Chen HT, Chiang IP, Fong YC 2312 Changes in sleep parameters following biomimetic oral appliance therapy: A case report <i>Singh GD, Kherani S</i> 2320 Bone remodeling in sigmoid sinus diverticulum after stenting for transverse sinus stenosis in pulsati tinnitus: A case report <i>Qiu XY, Zhao PF, Ding HY, Li XS, Lv H, Yang ZH, Gong SS, Jin L, Wang ZC</i> 2326 Prolonged use of bedaquiline in two patients with pulmonary extensively drug-resistant tuberculosis: Tv case reports <i>Gao JT, Xie L, Ma LP, Shu W, Zhang LJ, Ning YJ, Xie SH, Liu YH, Gao MQ</i> 2334 Low-grade mucinous appendiceal neoplasm mimicking an ovarian lesion: A case report and review literature <i>Borges AL, Reis-de-Carvalho C, Chorão M, Pereira H, Djokovic D</i> 2344 Granulomatosis with polyangiitis presenting as high fever with diffuse alveolar hemorrhage and ottimedia: A case report 		Zhang HB, Wang P, Wang Y, Wang JH, Li Z, Li R			
 2281 Recurrent undifferentiated embryonal sarcoma of the liver in adult patient treated by pembrolizumab: case report <i>Yu XII, Huang J, Ge NJ, Yang YF, Zhao JY</i> 2289 Adult onset type 2 familial hemophagocytic lymphohistiocytosis with <i>PRF1</i> c.65delC/c.163C>T compound heterozygous mutations: A case report <i>Liu XY, Nie YB, Chen XJ, Gao XH, Zhai LJ, Min FL</i> 2296 Salvage of vascular graft infections <i>via</i> vacuum sealing drainage and rectus femoris muscle flat transposition: A case report <i>Zhang P, Tao FL, Li QH, Zhou DS, Liu FX</i> 2302 Innovative chest wall reconstruction with a locking plate and cement spacer after radical resection chondrosarcoma in the sternum: A case report <i>Lin CW, Ho TY, Yeh CW, Chen HT, Chiang IP, Fong YC</i> 2312 Changes in sleep parameters following biomimetic oral appliance therapy: A case report <i>Singh GD, Kherani S</i> 2320 Bone remodeling in sigmoid sinus diverticulum after stenting for transverse sinus stenosis in pulsati tinnitus: A case report <i>Qiu XY, Zhao PF, Ding HY, Li XS, Lv H, Yang ZH, Gong SS, Jin L, Wang ZC</i> 2326 Prolonged use of bedaquiline in two patients with pulmonary extensively drug-resistant tuberculosis: Tv case reports <i>Gao JT, Xie L, Ma LP, Shu W, Zhang LJ, Ning YJ, Xie SH, Liu YH, Gao MQ</i> 2334 Low-grade mucinous appendiceal neoplasm mimicking an ovarian lesion: A case report and review literature <i>Borges AL, Reis-de-Carvalho C, Chorão M, Pereira H, Djokovic D</i> 2344 Granulomatosis with polyangiitis presenting as high fever with diffuse alveolar hemorrhage and oth media: A case report 	2274	Bilateral retrocorneal hyaline scrolls secondary to asymptomatic congenital syphilis: A case report			
 case report Yu XH, Huang J, Ge NJ, Yang YF, Zhao JY 2289 Adult onset type 2 familial hemophagocytic lymphohistiocytosis with <i>PRF1</i> c.65delC/c.163C>T compoun heterozygous mutations: A case report <i>Liu XY, Nie YB, Chen XJ, Gao XH, Zhai LJ, Min FL</i> 2296 Salvage of vascular graft infections <i>via</i> vacuum sealing drainage and rectus femoris muscle flat transposition: A case report <i>Zhang P, Tao FL, Li QH, Zhou DS, Liu FX</i> 2302 Innovative chest wall reconstruction with a locking plate and cement spacer after radical resection chondrosarcoma in the sternum: A case report <i>Lin CW, Ho TY, Yeh CW, Chen HT, Chiang IP, Fong YC</i> 2310 Changes in sleep parameters following biomimetic oral appliance therapy: A case report <i>Singh GD, Kherani S</i> 2320 Bone remodeling in sigmoid sinus diverticulum after stenting for transverse sinus stenosis in pulsati tinnitus: A case report <i>Qiu XY, Zhao PF, Ding HY, Li XS, Lv H, Yang ZH, Gong SS, Jin L, Wang ZC</i> 2326 Prolonged use of bedaquiline in two patients with pulmonary extensively drug-resistant tuberculosis: Tw case reports <i>Gao JT, Xie L, Ma LP, Shu W, Zhang LJ, Ning YJ, Xie SH, Liu YH, Gao MQ</i> 2334 Low-grade mucinous appendiceal neoplasm mimicking an ovarian lesion: A case report and review literature <i>Borges AL, Reis-de-Carvalho C, Chorão M, Pereira H, Djokovic D</i> 2344 Granulomatosis with polyangiitis presenting as high fever with diffuse alveolar hemorrhage and oth media: A case report 		Jin YQ, Hu YP, Dai Q, Wu SQ			
 Adult onset type 2 familial hemophagocytic lymphohisticytosis with <i>PRF1</i> c.65delC/c.163C>T compour heterozygous mutations: A case report <i>Liu XY, Nie YB, Chen XJ, Gao XH, Zhai LJ, Min FL</i> Salvage of vascular graft infections <i>via</i> vacuum sealing drainage and rectus femoris muscle flat transposition: A case report <i>Zhang P, Tao FL, Li QH, Zhou DS, Liu FX</i> Innovative chest wall reconstruction with a locking plate and cement spacer after radical resection chondrosarcoma in the sternum: A case report <i>Lin CW, Ho TY, Yeh CW, Chen HT, Chiang IP, Fong YC</i> Changes in sleep parameters following biomimetic oral appliance therapy: A case report <i>Singh GD, Kherani S</i> Bone remodeling in sigmoid sinus diverticulum after stenting for transverse sinus stenosis in pulsati tinnitus: A case report <i>Qiu XY, Zhao PF, Ding HY, Li XS, Lv H, Yang ZH, Gong SS, Jin L, Wang ZC</i> Prolonged use of bedaquiline in two patients with pulmonary extensively drug-resistant tuberculosis: Tv case reports <i>Gao JT, Xie L, Ma LP, Shu W, Zhang LJ, Ning YJ, Xie SH, Liu YH, Gao MQ</i> Low-grade mucinous appendiceal neoplasm mimicking an ovarian lesion: A case report and review literature <i>Borges AL, Reis-de-Carvalho C, Chorão M, Pereira H, Djokovic D</i> Granulomatosis with polyangiitis presenting as high fever with diffuse alveolar hemorrhage and otil media: A case report 	2281	Recurrent undifferentiated embryonal sarcoma of the liver in adult patient treated by pembrolizumab: A case report			
 heterozygous mutations: A case report Liu XY, Nie YB, Chen XJ, Gao XH, Zhai LJ, Min FL Salvage of vascular graft infections via vacuum sealing drainage and rectus femoris muscle flattansposition: A case report Zhang P, Tao FL, Li QH, Zhou DS, Liu FX Innovative chest wall reconstruction with a locking plate and cement spacer after radical resection chondrosarcoma in the sternum: A case report Lin CW, Ho TY, Yeh CW, Chen HT, Chiang IP, Fong YC Changes in sleep parameters following biomimetic oral appliance therapy: A case report Singh GD, Kherani S Bone remodeling in sigmoid sinus diverticulum after stenting for transverse sinus stenosis in pulsati tinnitus: A case report Qiu XY, Zhao PF, Ding HY, Li XS, Lv H, Yang ZH, Gong SS, Jin L, Wang ZC Prolonged use of bedaquiline in two patients with pulmonary extensively drug-resistant tuberculosis: Tw case reports Gao JT, Xie L, Ma LP, Shu W, Zhang LJ, Ning YJ, Xie SH, Liu YH, Gao MQ Low-grade mucinous appendiceal neoplasm mimicking an ovarian lesion: A case report and review literature Borges AL, Reis-de-Carvalho C, Chorão M, Pereira H, Djokovic D Granulomatosis with polyangiitis presenting as high fever with diffuse alveolar hemorrhage and otil media: A case report 		Yu XH, Huang J, Ge NJ, Yang YF, Zhao JY			
 2296 Salvage of vascular graft infections <i>via</i> vacuum sealing drainage and rectus femoris muscle flatransposition: A case report <i>Zhang P, Tao FL, Li QH, Zhou DS, Liu FX</i> 2302 Innovative chest wall reconstruction with a locking plate and cement spacer after radical resection chondrosarcoma in the sternum: A case report <i>Lin CW, Ho TY, Yeh CW, Chen HT, Chiang IP, Fong YC</i> 2312 Changes in sleep parameters following biomimetic oral appliance therapy: A case report <i>Singh GD, Kherani S</i> 2320 Bone remodeling in sigmoid sinus diverticulum after stenting for transverse sinus stenosis in pulsati tinnitus: A case report <i>Qiu XY, Zhao PF, Ding HY, Li XS, Lv H, Yang ZH, Gong SS, Jin L, Wang ZC</i> 2326 Prolonged use of bedaquiline in two patients with pulmonary extensively drug-resistant tuberculosis: Tv case reports <i>Gao JT, Xie L, Ma LP, Shu W, Zhang LJ, Ning YJ, Xie SH, Liu YH, Gao MQ</i> 2334 Low-grade mucinous appendiceal neoplasm mimicking an ovarian lesion: A case report and review literature <i>Borges AL, Reis-de-Carvalho C, Chorão M, Pereira H, Djokovic D</i> 2344 Granulomatosis with polyangiitis presenting as high fever with diffuse alveolar hemorrhage and otil media: A case report 	2289	Adult onset type 2 familial hemophagocytic lymphohistiocytosis with <i>PRF1</i> c.65delC/c.163C>T compound heterozygous mutations: A case report			
 transposition: A case report <i>Zhang P, Tao FL, Li QH, Zhou DS, Liu FX</i> 2302 Innovative chest wall reconstruction with a locking plate and cement spacer after radical resection chondrosarcoma in the sternum: A case report <i>Lin CW, Ho TY, Yeh CW, Chen HT, Chiang IP, Fong YC</i> 2312 Changes in sleep parameters following biomimetic oral appliance therapy: A case report <i>Singh GD, Kherani S</i> 2320 Bone remodeling in sigmoid sinus diverticulum after stenting for transverse sinus stenosis in pulsati tinnitus: A case report <i>Qiu XY, Zhao PF, Ding HY, Li XS, Lv H, Yang ZH, Gong SS, Jin L, Wang ZC</i> 2326 Prolonged use of bedaquiline in two patients with pulmonary extensively drug-resistant tuberculosis: Tv case reports <i>Gao JT, Xie L, Ma LP, Shu W, Zhang LJ, Ning YJ, Xie SH, Liu YH, Gao MQ</i> 2334 Low-grade mucinous appendiceal neoplasm mimicking an ovarian lesion: A case report and review literature <i>Borges AL, Reis-de-Carvalho C, Chorão M, Pereira H, Djokovic D</i> 2344 Granulomatosis with polyangiitis presenting as high fever with diffuse alveolar hemorrhage and oth media: A case report 		Liu XY, Nie YB, Chen XJ, Gao XH, Zhai LJ, Min FL			
 2302 Innovative chest wall reconstruction with a locking plate and cement spacer after radical resection chondrosarcoma in the sternum: A case report Lin CW, Ho TY, Yeh CW, Chen HT, Chiang IP, Fong YC 2312 Changes in sleep parameters following biomimetic oral appliance therapy: A case report Singh GD, Kherani S 2300 Bone remodeling in sigmoid sinus diverticulum after stenting for transverse sinus stenosis in pulsati tinnitus: A case report Qiu XY, Zhao PF, Ding HY, Li XS, Lv H, Yang ZH, Gong SS, Jin L, Wang ZC 2326 Prolonged use of bedaquiline in two patients with pulmonary extensively drug-resistant tuberculosis: Tw case reports Gao JT, Xie L, Ma LP, Shu W, Zhang LJ, Ning YJ, Xie SH, Liu YH, Gao MQ 2334 Low-grade mucinous appendiceal neoplasm mimicking an ovarian lesion: A case report and review literature Borges AL, Reis-de-Carvalho C, Chorão M, Pereira H, Djokovic D 2344 Granulomatosis with polyangiitis presenting as high fever with diffuse alveolar hemorrhage and other media: A case report 	2296	Salvage of vascular graft infections <i>via</i> vacuum sealing drainage and rectus femoris muscle flap transposition: A case report			
 chondrosarcoma in the sternum: A case report <i>Lin CW, Ho TY, Yeh CW, Chen HT, Chiang IP, Fong YC</i> 2312 Changes in sleep parameters following biomimetic oral appliance therapy: A case report <i>Singh GD, Kherani S</i> 2320 Bone remodeling in sigmoid sinus diverticulum after stenting for transverse sinus stenosis in pulsati tinnitus: A case report <i>Qiu XY, Zhao PF, Ding HY, Li XS, Lv H, Yang ZH, Gong SS, Jin L, Wang ZC</i> 2326 Prolonged use of bedaquiline in two patients with pulmonary extensively drug-resistant tuberculosis: Tv case reports <i>Gao JT, Xie L, Ma LP, Shu W, Zhang LJ, Ning YJ, Xie SH, Liu YH, Gao MQ</i> 2334 Low-grade mucinous appendiceal neoplasm mimicking an ovarian lesion: A case report and review literature <i>Borges AL, Reis-de-Carvalho C, Chorão M, Pereira H, Djokovic D</i> 2344 Granulomatosis with polyangiitis presenting as high fever with diffuse alveolar hemorrhage and othmedia: A case report 		Zhang P, Tao FL, Li QH, Zhou DS, Liu FX			
 2312 Changes in sleep parameters following biomimetic oral appliance therapy: A case report <i>Singh GD, Kherani S</i> 2320 Bone remodeling in sigmoid sinus diverticulum after stenting for transverse sinus stenosis in pulsati tinnitus: A case report <i>Qiu XY, Zhao PF, Ding HY, Li XS, Lv H, Yang ZH, Gong SS, Jin L, Wang ZC</i> 2326 Prolonged use of bedaquiline in two patients with pulmonary extensively drug-resistant tuberculosis: Tw case reports <i>Gao JT, Xie L, Ma LP, Shu W, Zhang LJ, Ning YJ, Xie SH, Liu YH, Gao MQ</i> 2334 Low-grade mucinous appendiceal neoplasm mimicking an ovarian lesion: A case report and review literature <i>Borges AL, Reis-de-Carvalho C, Chorão M, Pereira H, Djokovic D</i> 2344 Granulomatosis with polyangiitis presenting as high fever with diffuse alveolar hemorrhage and othmedia: A case report 	2302	Innovative chest wall reconstruction with a locking plate and cement spacer after radical resection of chondrosarcoma in the sternum: A case report			
 Singh GD, Kherani S 2320 Bone remodeling in sigmoid sinus diverticulum after stenting for transverse sinus stenosis in pulsati tinnitus: A case report <i>Qiu XY, Zhao PF, Ding HY, Li XS, Lv H, Yang ZH, Gong SS, Jin L, Wang ZC</i> 2326 Prolonged use of bedaquiline in two patients with pulmonary extensively drug-resistant tuberculosis: Tw case reports <i>Gao JT, Xie L, Ma LP, Shu W, Zhang LJ, Ning YJ, Xie SH, Liu YH, Gao MQ</i> 2334 Low-grade mucinous appendiceal neoplasm mimicking an ovarian lesion: A case report and review literature <i>Borges AL, Reis-de-Carvalho C, Chorão M, Pereira H, Djokovic D</i> 2344 Granulomatosis with polyangiitis presenting as high fever with diffuse alveolar hemorrhage and otil media: A case report 		Lin CW, Ho TY, Yeh CW, Chen HT, Chiang IP, Fong YC			
 2320 Bone remodeling in sigmoid sinus diverticulum after stenting for transverse sinus stenosis in pulsati tinnitus: A case report <i>Qiu XY, Zhao PF, Ding HY, Li XS, Lv H, Yang ZH, Gong SS, Jin L, Wang ZC</i> 2326 Prolonged use of bedaquiline in two patients with pulmonary extensively drug-resistant tuberculosis: Tv case reports <i>Gao JT, Xie L, Ma LP, Shu W, Zhang LJ, Ning YJ, Xie SH, Liu YH, Gao MQ</i> 2334 Low-grade mucinous appendiceal neoplasm mimicking an ovarian lesion: A case report and review literature <i>Borges AL, Reis-de-Carvalho C, Chorão M, Pereira H, Djokovic D</i> 2344 Granulomatosis with polyangiitis presenting as high fever with diffuse alveolar hemorrhage and other media: A case report 	2312	Changes in sleep parameters following biomimetic oral appliance therapy: A case report			
 tinnitus: A case report <i>Qiu XY, Zhao PF, Ding HY, Li XS, Lv H, Yang ZH, Gong SS, Jin L, Wang ZC</i> 2326 Prolonged use of bedaquiline in two patients with pulmonary extensively drug-resistant tuberculosis: Tw case reports <i>Gao JT, Xie L, Ma LP, Shu W, Zhang LJ, Ning YJ, Xie SH, Liu YH, Gao MQ</i> 2334 Low-grade mucinous appendiceal neoplasm mimicking an ovarian lesion: A case report and review literature <i>Borges AL, Reis-de-Carvalho C, Chorão M, Pereira H, Djokovic D</i> 2344 Granulomatosis with polyangiitis presenting as high fever with diffuse alveolar hemorrhage and other media: A case report 		Singh GD, Kherani S			
 2326 Prolonged use of bedaquiline in two patients with pulmonary extensively drug-resistant tuberculosis: Tw case reports <i>Gao JT, Xie L, Ma LP, Shu W, Zhang LJ, Ning YJ, Xie SH, Liu YH, Gao MQ</i> 2334 Low-grade mucinous appendiceal neoplasm mimicking an ovarian lesion: A case report and review literature <i>Borges AL, Reis-de-Carvalho C, Chorão M, Pereira H, Djokovic D</i> 2344 Granulomatosis with polyangiitis presenting as high fever with diffuse alveolar hemorrhage and other media: A case report 	2320	Bone remodeling in sigmoid sinus diverticulum after stenting for transverse sinus stenosis in pulsatile tinnitus: A case report			
 case reports <i>Gao JT, Xie L, Ma LP, Shu W, Zhang LJ, Ning YJ, Xie SH, Liu YH, Gao MQ</i> 2334 Low-grade mucinous appendiceal neoplasm mimicking an ovarian lesion: A case report and review literature <i>Borges AL, Reis-de-Carvalho C, Chorão M, Pereira H, Djokovic D</i> 2344 Granulomatosis with polyangiitis presenting as high fever with diffuse alveolar hemorrhage and other media: A case report 		Qiu XY, Zhao PF, Ding HY, Li XS, Lv H, Yang ZH, Gong SS, Jin L, Wang ZC			
 2334 Low-grade mucinous appendiceal neoplasm mimicking an ovarian lesion: A case report and review literature <i>Borges AL, Reis-de-Carvalho C, Chorão M, Pereira H, Djokovic D</i> 2344 Granulomatosis with polyangiitis presenting as high fever with diffuse alveolar hemorrhage and other media: A case report 	2326	Prolonged use of bedaquiline in two patients with pulmonary extensively drug-resistant tuberculosis: Two case reports			
 literature Borges AL, Reis-de-Carvalho C, Chorão M, Pereira H, Djokovic D 2344 Granulomatosis with polyangiitis presenting as high fever with diffuse alveolar hemorrhage and other media: A case report 		Gao JT, Xie L, Ma LP, Shu W, Zhang LJ, Ning YJ, Xie SH, Liu YH, Gao MQ			
2344 Granulomatosis with polyangiitis presenting as high fever with diffuse alveolar hemorrhage and othe media: A case report	2334	Low-grade mucinous appendiceal neoplasm mimicking an ovarian lesion: A case report and review of literature			
media: A case report		Borges AL, Reis-de-Carvalho C, Chorão M, Pereira H, Djokovic D			
Li XJ, Yang L, Yan XF, Zhan CT, Liu JH	2344	Granulomatosis with polyangiitis presenting as high fever with diffuse alveolar hemorrhage and otitis media: A case report			
		Li XJ, Yang L, Yan XF, Zhan CT, Liu JH			
2352 Primary intramedullary melanoma of lumbar spinal cord: A case report	2352	Primary intramedullary melanoma of lumbar spinal cord: A case report			
Sun LD, Chu X, Xu L, Fan XZ, Qian Y, Zuo DM		Sun LD, Chu X, Xu L, Fan XZ, Qian Y, Zuo DM			
2357 Proliferative glomerulonephritis with monoclonal immunoglobulin G deposits in a young woman: A ca report	2357	Proliferative glomerulonephritis with monoclonal immunoglobulin G deposits in a young woman: A case report			
Xu ZG, Li WL, Wang X, Zhang SY, Zhang YW, Wei X, Li CD, Zeng P, Luan SD		Xu ZG, Li WL, Wang X, Zhang SY, Zhang YW, Wei X, Li CD, Zeng P, Luan SD			



World Journal of Clinical Ca Contents	
Thrice Monthly Volume 9 Number 10 April 6, 2021	
Nocardia cyriacigeorgica infection in a patient with pulmonary sequestration: A case report	
Lin J, Wu XM, Peng MF	
Long-term control of melanoma brain metastases with co-occurring intracranial infection and involuntary drug reduction during COVID-19 pandemic: A case report	
Wang Y, Lian B, Cui CL	
Solitary bone plasmacytoma of the upper cervical spine: A case report	
Li RJ, Li XF, Jiang WM	
Two-stage transcrestal sinus floor elevation-insight into replantation: Six case reports	
Lin ZZ, Xu DQ, Ye ZY, Wang GG, Ding X	
Programmed cell death protein-1 inhibitor combined with chimeric antigen receptor T cells in the treatment of relapsed refractory non-Hodgkin lymphoma: A case report	
Niu ZY, Sun L, Wen SP, Song ZR, Xing L, Wang Y, Li JQ, Zhang XJ, Wang FX	
Pancreatic cancer secondary to intraductal papillary mucinous neoplasm with collision between gastric cancer and B-cell lymphoma: A case report	
Ma YH, Yamaguchi T, Yasumura T, Kuno T, Kobayashi S, Yoshida T, Ishida T, Ishida Y, Takaoka S, Fan JL, Enomoto N	
Acquired haemophilia in patients with malignant disease: A case report	
Krašek V, Kotnik A, Zavrtanik H, Klen J, Zver S	



Contents

Thrice Monthly Volume 9 Number 10 April 6, 2021

ABOUT COVER

Editorial Board Member of World Journal of Clinical Cases, Deb Sanjay Nag, Senior Consultant, Department of Anaesthesiology, Tata Main Hospital, C-Road (West), Bistupur, Jamshedpur 831 001, India. ds.nag@tatasteel.com

AIMS AND SCOPE

The primary aim of World Journal of Clinical Cases (WJCC, World J Clin Cases) is to provide scholars and readers from various fields of clinical medicine with a platform to publish high-quality clinical research articles and communicate their research findings online.

WJCC mainly publishes articles reporting research results and findings obtained in the field of clinical medicine and covering a wide range of topics, including case control studies, retrospective cohort studies, retrospective studies, clinical trials studies, observational studies, prospective studies, randomized controlled trials, randomized clinical trials, systematic reviews, meta-analysis, and case reports.

INDEXING/ABSTRACTING

The WJCC is now indexed in Science Citation Index Expanded (also known as SciSearch®), Journal Citation Reports/Science Edition, Scopus, PubMed, and PubMed Central. The 2020 Edition of Journal Citation Reports® cites the 2019 impact factor (IF) for WJCC as 1.013; IF without journal self cites: 0.991; Ranking: 120 among 165 journals in medicine, general and internal; and Quartile category: Q3. The WJCC's CiteScore for 2019 is 0.3 and Scopus CiteScore rank 2019: General Medicine is 394/529.

RESPONSIBLE EDITORS FOR THIS ISSUE

Production Editor: Yan-Xia Xing, Production Department Director: Yun-Xiaojian Wu; Editorial Office Director: Jin-Lei Wang.

NAME OF JOURNAL	INSTRUCTIONS TO AUTHORS	
World Journal of Clinical Cases	https://www.wjgnet.com/bpg/gerinfo/204	
ISSN	GUIDELINES FOR ETHICS DOCUMENTS	
ISSN 2307-8960 (online)	https://www.wjgnet.com/bpg/GerInfo/287	
LAUNCH DATE	GUIDELINES FOR NON-NATIVE SPEAKERS OF ENGLISH	
April 16, 2013	https://www.wjgnet.com/bpg/gerinfo/240	
FREQUENCY Thrice Monthly	PUBLICATION ETHICS https://www.wjgnet.com/bpg/GerInfo/288	
EDITORS-IN-CHIEF	PUBLICATION MISCONDUCT	
Dennis A Bloomfield, Sandro Vento, Bao-Gan Peng	https://www.wjgnet.com/bpg/gerinfo/208	
EDITORIAL BOARD MEMBERS	ARTICLE PROCESSING CHARGE	
https://www.wjgnet.com/2307-8960/editorialboard.htm	https://www.wjgnet.com/bpg/gerinfo/242	
PUBLICATION DATE	STEPS FOR SUBMITTING MANUSCRIPTS	
April 6, 2021	https://www.wjgnet.com/bpg/GerInfo/239	
COPYRIGHT	ONLINE SUBMISSION	
© 2021 Baishideng Publishing Group Inc	https://www.f6publishing.com	

© 2021 Baishideng Publishing Group Inc. All rights reserved. 7041 Koll Center Parkway, Suite 160, Pleasanton, CA 94566, USA E-mail: bpgoffice@wjgnet.com https://www.wjgnet.com



W J C C World Journal of Clinical Cases

World Journal of

Submit a Manuscript: https://www.f6publishing.com

World J Clin Cases 2021 April 6; 9(10): 2160-2169

DOI: 10.12998/wjcc.v9.i10.2160

ISSN 2307-8960 (online)

MINIREVIEWS

Tertiary peritonitis: A disease that should not be ignored

Hanna Santos Margues, Glauber Rocha Lima Araújo, Filipe Antônio França da Silva, Breno Bittencourt de Brito, Paulo Victor Dias Versiani, Jaqueline Silva Caires, Thiago de Carvalho Milet, Fabrício Freire de Melo

ORCID number: Hanna Santos Marques 0000-0001-5741-1570; Glauber Rocha Lima Araújo 0000-0002-5195-3632; Filipe Antônio França da Silva 0000-0002-0550-1109; Breno Bittencourt de Brito 0000-0002-1831-7909; Paulo Victor Dias Versiani 0000-0001-6229-8525; Jaqueline Silva Caires 0000-0002-3461-9528; Thiago de Carvalho Milet 0000-0001-7816-6383; Fabrício Freire de Melo 0000-0002-5680-2753.

Author contributions: Marques HS contributed with study design, research, writing, and critical revision; Araujo GRL, da Silva FAF, Versiani PVD and Caires JS contributed with research and writing; de Brito BB contributed with research, writing, critical revision, and language editing; Milet TC contributed with critical revision and study design; de Melo FF coordinated the study and contributed with study design and critical revision.

Conflict-of-interest statement:

There is no conflict of interest associated with the senior author or any of the other coauthors who contributed their efforts to this manuscript

Open-Access: This article is an open-access article that was selected by an in-house editor and fully peer-reviewed by external reviewers. It is distributed in accordance with the Creative

Hanna Santos Marques, Campus Vitória da Conquista, Universidade Estadual do Sudoeste da Bahia, Vitória da Conquista 45083-900, Bahia, Brazil

Glauber Rocha Lima Araújo, Filipe Antônio França da Silva, Breno Bittencourt de Brito, Paulo Victor Dias Versiani, Fabrício Freire de Melo, Instituto Multidisciplinar em Saúde, Universidade Federal da Bahia, Vitória da Conquista 45029-094, Bahia, Brazil

Jaqueline Silva Caires, Thiago de Carvalho Milet, Department of Surgery, Hospital Geral de Vitória da Conquista, Vitória da Conquista 45029-094, Bahia, Brazil

Corresponding author: Fabrício Freire de Melo, MSc, PhD, Professor, Instituto Multidisciplinar em Saúde, Universidade Federal da Bahia, Rua Hormindo Barros, 58, Quadra 17, Lote 58, Vitória da Conquista 45029-094, Bahia, Brazil. freiremelo@yahoo.com.br

Abstract

Intra-abdominal infections can be classified into uncomplicated or complicated (peritonitis). Peritonitis is divided into primary, secondary, and tertiary. Tertiary peritonitis is the less common but the most severe among peritonitis stratifications, being defined as a recurrent intra-abdominal infection that occurs 48 h after a well-succeeded control of a secondary peritonitis. This disease has a complex pathogenesis that is closely related to the capacity of the peritoneal cavity to activate immunological processes. Patients who progress to persistent peritonitis are at an increased risk of developing several infectious complications such as sepsis and multiple organ failure syndrome. Moreover, tertiary peritonitis remains an important cause of hospital death mainly among patients with associated risk factors. The microbiological profile of organisms causing tertiary peritonitis is often different from that observed in other types of peritonitis. In addition, there is a high prevalence of multidrug-resistant pathogens causing this condition, and an appropriate and successful clinical management depends on an early diagnosis, which can be made easier with the use of clinical scores presenting a good prediction value during the intensive care unit admission. Complementarily, immediate therapy should be performed to control the infectious focus and to prevent new recurrences. In this sense, the treatment is based on initial antimicrobial therapy and well-performed peritoneal drainage.

Key Words: Tertiary peritonitis; Pathogenesis; Clinical manifestation; Diagnosis; Treatment; Prognosis

©The Author(s) 2021. Published by Baishideng Publishing Group Inc. All rights reserved.



Commons Attribution

NonCommercial (CC BY-NC 4.0) license, which permits others to distribute, remix, adapt, build upon this work non-commercially, and license their derivative works on different terms, provided the original work is properly cited and the use is non-commercial. See: htt p://creativecommons.org/License s/by-nc/4.0/

Manuscript source: Invited manuscript

Specialty type: Medicine, research and experimental

Country/Territory of origin: Brazil

Peer-review report's scientific quality classification

Grade A (Excellent): 0 Grade B (Very good): B, B Grade C (Good): 0 Grade D (Fair): 0 Grade E (Poor): 0

Received: October 27, 2020 Peer-review started: October 27, 2020

First decision: December 27, 2020 Revised: January 10, 2021 Accepted: February 4, 2021 Article in press: February 4, 2021 Published online: April 6, 2021

P-Reviewer: Lutz P S-Editor: Gao CC L-Editor: Filipodia P-Editor: Liu JH



Core Tip: Tertiary peritonitis is a major cause of death among surgical patients. However, there is a lack of recent studies compiling the most important data on this issue. In this sense, this review provides a broad overview on that condition, from pathogenesis to treatment, compiling the most updated information on this issue.

Citation: Marques HS, Araújo GRL, da Silva FAF, de Brito BB, Versiani PVD, Caires JS, Milet TC, de Melo FF. Tertiary peritonitis: A disease that should not be ignored. World J Clin Cases 2021; 9(10): 2160-2169

URL: https://www.wjgnet.com/2307-8960/full/v9/i10/2160.htm DOI: https://dx.doi.org/10.12998/wjcc.v9.i10.2160

INTRODUCTION

Peritonitis is the major cause of severe sepsis in surgical intensive care units (ICUs) worldwide, especially when it comes to its most serious forms^[1]. Although remarkable advances in the management of the peritoneal cavity have been achieved as a consequence of greater availability of diagnostic and therapeutic resources, tertiary peritonitis (TP) remains an important cause of death among inpatients, being associated with mortality rates ranging from 30% to 60%^[2].

Intra-abdominal infections (IAIs) are commonly classified into non-complicated and complicated IAIs on the basis of the extent of the infection site. Whereas in noncomplicated IAIs the infection is limited to a single organ and the integrity of the anatomical structures is maintained, complicated IAIs reach the peritoneum, leading to a local or diffuse peritonitis^[3]. The peritonitis, in its turn, can be classified into primary, secondary, or tertiary. Among the causes of primary peritonitis stand out the bacterial translocation, hematogenous dissemination, or iatrogenic abdominal contaminations that are not accompanied by macroscopic repercussions in the gastrointestinal tract (GIT)^[4]. The secondary peritonitis (SP) occurs when the infectious process extends in a localized or generalized manner, accompanied by anatomical GIT rupture, resulting from traumatic, surgical, or ischemic processes^[5]. Lastly, a peritonitis that keeps up 48 h after successful surgical treatment of an SP is classified as a TP, which initially manifests as local irritation and has nosocomial pathogens as causal agents^[4].

Various pathogens are associated with the onset of the TP. The inflammation is favored by the peritoneum capacity to allow the activation, differentiation, and proliferation of immune cells, which leads to complex immune responses against invading microorganisms^[6]. Because TP is a life-threatening condition, an accurate and rapid diagnosis is crucial for the appropriate management of the disease^[7]. Such diagnosis is made on the basis of clinical manifestations related to the peritoneal and systemic inflammation and can be supported by laboratory findings, imaging, and some score systems including Mannheim Peritonitis Index (MPI), Acute Physiology And Chronic Health Evaluation II (APACHE II), and Simplified Acute Physiology Score (SAPS)^[7-11]. The management of affected individuals is made through measures aimed at infection control, which range from antimicrobial therapy to percutaneous drainage or open surgical intervention^[12,13].

This review aims to provide an updated overview on TP, from its pathophysiology to its management, as well as to discuss the complications, prognosis, and risk factors associated with this condition.

PATHOGENESIS

The peritoneum is essential to provide an immunocompetent cavity system that is able to promote the activation, differentiation, proliferation, and recruitment of components of the immune system^[14]. Nonetheless, certain clinical scenarios predispose the colonization of that environment by some microorganisms. In that context, the main pathogens related to the TP are enterococci (15%-35%), coagulasepositive staphylococci (5%-30%), Candida spp (10%-30%), and Escherichia coli (10%-15%), whereas the prevalence of *Pseudomonas spp*, Enterobacter spp, Bacteroides spp, Klebsiella spp, and Staphylococcus aureus are often lower than 10%^[6]. Infections or



surgical traumas to the peritoneum trigger an immune response with an initial predominance of monocytes, which produce pro-inflammatory cytokines such as tumor necrosis factor alpha, interleukin (IL)-1 β , and interferon- γ aiming to recruit other cells in order to establish a robust immune response. In this process, antiinflammatory cytokines including IL-4, IL-10, IL-1RA, and IL-13 are also released to control the level of inflammation and protect the host against an exacerbated inflammatory response^[15]. These cytokines tend to inhibit the action of monocytes, including their ability to present antigens by reducing the expression of human leukocyte antigen-DR isotype. If there is a decrease of more than 30% in the human leukocyte antigen-DR isotype expression by monocytes, then an "immunological paralysis" can be found, a phenomenon that is believed to be the basis for the development of the TP^[16]. In addition, neutrophils seem to affect the microbicidal function of other immune cells, hindering the occurrence of an effective type 1 T helper response and, therefore, playing a role in the above-mentioned immunological phenomenon^[17].

CLINICAL MANIFESTATIONS AND DIAGNOSIS

The distinct innervations of the parietal and visceral layers of the peritoneum determine the manifestations in patients with peritonitis. Parietal peritonitis manifests as a somatic, acute, constant, local pain and potentially affects abdominal wall muscles. As a result, patients tend to present with abdominal stiffness as a protective reaction. On the other hand, inflammation in the visceral peritoneum often leads to a referred, colicky pain in the medial aspect of the abdomen^[8]. Along with the clinical picture of acute abdomen, the TP is commonly accompanied by elevation in body temperature as well as imaging and laboratory findings, being associated with progressive multiple organ failure and prolonged systemic inflammation^[18,19].

The first step in the approach of patients with clinical manifestations compatible with peritonitis should be the characterization of the clinical severity through appropriate score systems. Moreover, the hospital service should be prepared for a potential immediate intervention^[19]. Relaparotomy is the most commonly used method to diagnose and treat the TP. This procedure may be necessary more than once after the initial surgery and it is considered as a late diagnostic method. Therefore, the identification of clinical features associated with an increased risk of developing TP may lead to an earlier diagnosis^[20]. Clinical scoring systems are frequently mentioned in studies as important tools used in the ICU admission, being useful in the evaluation of the severity and clinical outcomes of the TP^[21]. The MPI is a scoring tool based on clinical parameters that aims to predict mortality and risk of post-surgical complications in patients with peritonitis^[9]. It takes into consideration specific factors of the disease such as the characteristics of the peritoneal fluid (clear, purulent, or fecal) and the degree of the peritonitis^[22]. That index used to be applied only in SP, but it also proved to be effective in the prediction of the development of TP^[7]. In addition, a study found that scores equal to or less than 32 for that index are associated with a low risk of death, whereas scores greater than 32 are associated with a high risk for this outcome^[9]. Other disease-independent scores such as the APACHE II and SAPS II can be used in order to stratify patients based on the risk of death and disease severity. They are obtained from physiological parameters and may help in the decision making in the management of each patient in addition to serving as parameters for the effectiveness of the treatment provided^[10,11]. The APACHE II is one of the most wellknown and used systems in ICUs, and it is based on 12 physiological variables such as blood pressure, heart rate, temperature, age, and biochemical parameters, predicting mortality and multiple organ failure. A study evaluating this system found that a score equal to or greater than 15 is associated with higher mortality rates than scores below that cutoff^[23]. A study including 122 patients demonstrated that individuals who progressed to TP had mean values of APACHE II ($12.0 \pm 6.3 vs 15.7 \pm 4.8, P < 0.001$) and MPI ($25.2 \pm 8.8 vs 28.7 \pm 8.0, P = 0.035$) scores significantly higher than those who had only SP. Moreover, that study showed higher effectiveness associated with the combined use of these score systems compared to the use of MPI alone (P < 0.001)^[21]. The SAPS II is a tool that assists in predicting mortality from 17 variables that are collected in ICU admission, being a prognostic method for TP^[24,25]. A study conducted by Weiss et al^[26] that included 356 IAI patients demonstrated that the medians of MPI (25.9 vs 31.4, P < 0.001), APACHE II (12.4 vs 20.7, P < 0.001), and SAPS II (31.9 vs 45.6, P < 0.001) were significantly higher in TP patients compared with SP individuals^[26].

The serum level of C-reactive protein is another parameter commonly used in that



context^[27]. Such protein was shown to be increased in the serum of post-surgical patients, but it is not specific for abdominal infections and can be just a consequence of other repercussions from the initial surgery^[28]. A study that included 69 patients within the first days after a surgery to treat SP observed significantly higher values of C-reactive protein (265 mg/dL vs 217 mg/dL, P < 0.05) as well as of SAPS II (45.1 vs 28.4; P < 0.005) and MPI (28.6 vs 19.8; P < 0.001) among individuals who progressed to TP compared to those with SP^[7].

Clinical suspicion of peritonitis can be elucidated with complementary data from imaging exams. Simple radiographic examination is not very effective in the identification of recurrent peritonitis due to the insignificant presence of abdominal air during the post-surgical period. In contrast, ultrasound examination and computerized tomography are often used and have satisfactory performances in the diagnosis/screening of intra-abdominal acute infections, with the latter having a higher potential for this purpose^[2]. Both methods aid in the detection and drainage of abdominal fluid collections^[29].

Complementarily, laboratory parameters and microbiological monitoring play pivotal roles in the diagnosis of the TP. Routine microbiological screening is able to identify rapidly infections by nosocomial pathogens and serve as a basis for the search for an infectious focus and for the appropriate antimicrobial choice^[30]. Otherwise, laboratory investigation in this setting is made on the basis of the evaluation of leukocytes and procalcitonin, besides the aforementioned C-reactive protein. These parameters can be altered as a consequence of the inflammatory response due to the initial surgery as well; however, considerably high and rising values may indicate a recurrent infection^[31]. In the aforementioned study by Weiss et al^[1], these parameters were also evaluated, and procalcitonin and temperature elevations showed to be the most sensitive clinical/laboratory parameters to diagnose that condition (sensitivity = 64.5% and 63.4%, respectively). Although these parameters can increase the accuracy of the diagnosis, their usefulness may be reduced in patients who present with sepsis, multiple organ failure, and recurrent inflammations. Of note, even the accuracy of the clinical examination can be reduced due to non-infectious confounding factors such as surgical and reperfusion damages as well as therapies with steroidal antiinflammatory drugs^[1].

There are three practical stratifications for TP according to the different levels of clinical evidence suggesting its diagnosis. A microbiologically confirmed TP is characterized by detectable nosocomial pathogens in the peritoneal fluid or blood 48 h after the treatment of the SP. An SP-like clinical presentation with a documented persistent inflammation (more than 500 leukocytes/ μ L of peritoneal fluid) and lack of microbiological confirmation after the aforementioned post-surgical period characterizes a probable TP. In contrast, if there is no documented evidence of peritoneal inflammation in that clinical scenario, the condition is defined as a possible TP^[4]. Figure 1 summarizes the stratification of patients with IAIs.

Because the delimitation between SP and TP can be difficult in clinical practice, some authors argue that the stratification into three clinical entities for peritonitis may be unnecessary. They suggest the exclusion of the term "tertiary peritonitis" and propose a subclassification of SP in which the presence or absence of anatomic rupture and clinical severity should be considered as distinct phenotypes of a single condition^[6,32].

TREATMENT

The management of TP involves establishing an effective antimicrobial therapy covering multidrug-resistant pathogens as well as performing procedural approaches in order to control the source of infection. Previous antimicrobial therapies and exposure to the hospital environment are associated with changes in the pattern of microbiological colonization of the patients; and, therefore, IAIs in these circumstances are more likely to involve nosocomial bacteria^[12]. Of note, fungi are not uncommon pathogens among patients with bowel involvement, nosocomial infection, previous exposure to antibiotics, immunocompromising conditions, or recurrent infections^[13].

Source control and drainage

Except for primary peritonitis, surgical intervention and/or percutaneous drainage are often required for the treatment of IAIs, and the latter procedure should be the first choice. Open surgical interventions allow surgeons to identify and correct dehiscence or anatomical changes, to debride infected necrotic tissues, and to drain fluids^[13].



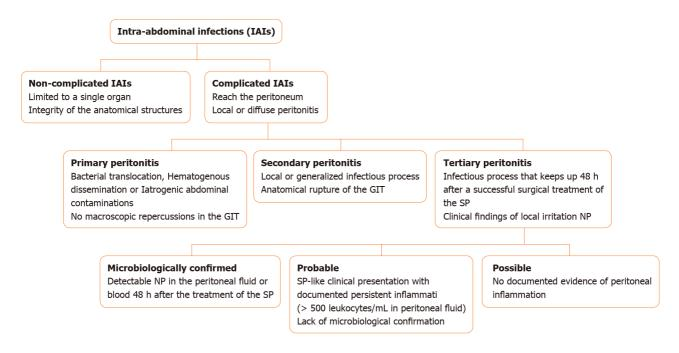

Figure 1 Stratification of intra-abdominal infections. GIT: Gastrointestinal tract; NP: Nosocomial pathogens; SP: Secondary peritonitis.

Sample collections for microbiological analysis including gram stain and cultures should be performed during the procedure. The microbiological analysis is especially important for patients who were previously exposed to antibiotics or who are at a high risk of infection with resistant organisms. Gram staining provides early guidance that aids in the choice of antibiotics and may be the only source of information if cultures do not achieve satisfactory growth^[33].

Indication for surgical treatment should be aggressive and aims to eliminate the source of infection, to reduce the peritoneal contaminants, and to avoid a continued peritonitis. The cavity approach should be performed through the former surgical incision, whose length should be extended if necessary. The reduction of peritoneal contamination is done through aspiration of the infectious content, purulent exudates, food debris, or fecal particles, in a radical debridement scheme^[34]. Most patients progress with mechanical obstruction and substantial distention of the small intestine, making decompression an important part of the surgical treatment as well as the washing of the abdominal cavity^[35]. Of note, the main goal is to solve the intraperitoneal infectious process in the first re-intervention, thus avoiding new reinterventions, since there is an increase in mortality in patients who undergo multiple re-interventions^[36].

Another important measure associated with the definitive resolution of IAI is to avoid planned relaparotomy. A randomized trial including 232 patients compared planned relaparotomy (after 36-48 h of the last approach) vs on-demand approaches (when there are parameters of clinical deterioration). Their results demonstrated that the former group did not experience a statistically significant reduction in the occurrence of unfavorable primary outcomes (morbidity and mortality) associated with severe peritonitis. However, there was a significant reduction in the prevalence of secondary outcomes such as the frequency of relaparotomies and percutaneous drainages as well as the length of hospital and ICU stay^[37]. The negative result of programmed relaparotomies seems to be related to a delay in the diagnosis of persistent infection and the onset of multiple organ dysfunction syndrome before the re-approach.

Adjuvant therapy

In addition to the mandatory surgical treatment in the management of TP, pharmacological therapy has great importance in mitigating the infectious process. Given the increasing prevalence of infections caused by multidrug-resistant organisms, studies have been evaluating the appropriate selection of antimicrobial drugs and the duration of treatment^[38]. Resistance to multiple drugs is not exclusive to nosocomial pathogens; and, otherwise, it can also be seen in community-acquired infections, mainly by extended-spectrum beta-lactamase microorganisms. However, infections by pathogens from a hospital multidrug-resistant microbiota represent a



greater challenge for the pharmacological approach in TP^[39]. It has to be emphasized that the presence of risk factors related to the patient also leads to the prescription of more aggressive adjuvant therapies.

Given the above, knowing the nosocomial microbiota is crucial to guide the spectrum of the adjuvant therapy. Multidrug-resistant bacteria can be both grampositive or gram-negative microorganisms^[40]. In addition, fungal infections in patients with TP can also be observed, with *Candida albicans* being the most commonly found pathogen, besides other opportunistic fungi.

Along with the growing number of infections caused by multidrug-resistant pathogens, new drugs and antibiotic schemes have been made available. Among the new drugs and therapeutic combinations stand out some cephalosporins (ceftolozane and ceftazidime) associated with beta-lactamase inhibitors (tazobactam and avibactam) and fluorocyclines (eravacycline). However, their use should be carefully selected in order to prevent the development of bacterial resistance^[41]. These new options have been added to the widely used regimens against aerobic and anaerobic gram-negative bacilli such as meropenem, imipenem-cilastatin, doripenem, and piperacillin plus tazobactam, for individual use, and ceftazidime or cefepime associated with metronidazole if an infection by anaerobic microorganism is suspected^[42]. In addition, antienterococcal antibiotics are recommended in empirical schemes for patients with nosocomial IAIs, especially those with postoperative infections who were previously treated with cephalosporins. In this scenario, ampicillin or vancomycin can be added for enterococcal coverage^[13]. In IAI cases with a documented infection by methicillin-resistant Staphylococcus aureus or an increased risk of colonization by this pathogen due to failure of previous treatment and previous exposure to various antibiotics, an empirical antimicrobial scheme including vancomycin should be instituted^[2]. Furthermore, echinocandins were shown to be superior to other drugs in controlling peritonitis by Candida spp in critical patients, whereas the use of azoles is indicated in patients in clinical remission^[42].

Furthermore, the duration of antimicrobial therapies directly influences the development of multidrug-resistant organisms. Moreover, a series of studies conducted in countries such as France and the United States (STOP-IT 2015) observed no benefit with the use of prolonged antimicrobial therapy for the control of the infectious focus in patients with peritonitis^[43,44]. The most updated guidelines of the Surgical Infection Society indicate the use of antibiotics for no more than 96 h in patients with a controlled infectious focus. On the other hand, patients who have not undergone a procedure aiming for the definitive control of the infectious focus should have their therapy extended for 5-7 d (Table 1)^[45].

CLINICAL COMPLICATIONS, PROGNOSIS, AND RISK FACTORS

Since late diagnosis increases the likelihood of negative outcomes in TP, it is a condition that requires great attention from the medical team. This disease should not be ignored and requires effective and targeted treatment according to the clinical characteristics of each patient in order to avoid clinical complications^[2,46].

Some independent factors can increase mortality in TP patients, such as advanced age [odds ratio (OR): 1.06, 95% confidence interval (CI): 1.03-1.1, P < 0.001], cerebrovascular disease (OR: 4.3, 95%CI: 1.40-13.1, P = 0.01), malignant disease (OR: 2.9, 95%CI: 1.3-6.5, P = 0.01), hemodialysis dependence (OR: 3.8, 95%CI: 1.3-11.2, P = 0.02), and liver disease (OR: 4.2, 95%CI: 1.6-15.1, P = 0.03)^[2,21]. Individuals with TP have higher rates of multiple organ failure and a higher mortality rate than patients with SP^[1,7,21,47]. A recent study by Ballus *et al*^[48] assessed 343 patients with peritonitis who underwent abdominal surgery. Among them, 185 progressed to TP, from which 48% (n = 90, P = 0.02) died. Besides, patients with TP are at a higher risk of developing severe sepsis/septic shock^[48].

Among other characteristics associated with a poorer prognosis stand out delayed intervention, inability to obtain satisfactory surgical control, immunosuppression, organ dysfunction, severe peritoneal involvement or diffuse peritonitis, hypoalbuminemia, and low nutritional status^[13].

The ICU admission itself predisposes the occurrence of certain infections due to the mechanisms used in the treatment of the patient. In this sense, it is not uncommon to observe cases of pneumonia associated with artificial respiration, contamination through central venous access, or urinary tract infection due to vesical catheterization^[26,45]. Therefore, patients with TP are at an increased risk of acquiring additional infections since their period of stay in the ICU tends to be longer than

Zaishideng® WJCC | https://www.wjgnet.com

Table 1 Adjuvant therapy in tertiary peritonitis					
Microorganisms	Antimicrobial drugs	Treatment duration (for all regimens)			
Gram-negative bacilli and multidrug-resistant pathogens	Meropenem or imipenem-cilastatin or piperacillin-tazobactam or doripenem; Anaerobic microorganisms: Ceftazidime or cefepime associated with metronidazole; New schemes: Ceftolozana or ceftazidime + tazobactam or avibactam; Fluorocyclines	Patients with controlled infectious focus: No more than 96 h. Patients who not yet undergone definitive control of the infectious focus: 5-7 d			
Enterococcus spp	Include ampicillin or vancomycin				
MRSA	Include vancomycin				
Candida spp	Critical patients: Echinocandins; Patients in clinical remission: Azoles				

MRSA: Methicillin-resistant Staphylococcus aureus

individuals with SP (21.8 \pm 14.9 d vs 8.5 \pm 7.9 d)^[18]. Bacterial resistance is another point that makes recovery difficult and increases the severity of the condition and the length of hospital stay^[47].

The aforementioned study by Ballus et al^[48] found that some factors may contribute to the development of TP in ill individuals, such as a long stay in ICU (P = 0.01), the necessity of urgent surgery in hospital admission (P = 0.006), the use of parenteral nutrition in ICU patients (P = 0.002), and initial infection in the stomach or duodenal sites (P = 0.011). On the other hand, patients who had localized peritonitis at ICU admission had lower chances of developing TP (P = 0.001).

CONCLUSION

Although advances have been achieved in our knowledge of TP, much has to be done aiming for a better understanding of this condition. Unfortunately, this review evidences a limited number of current studies on that condition. In this sense, given the high complexity of TP and the absence of a meaningful reduction in its mortality rates throughout the years, it has to be emphasized the importance of conducting original studies that aim for a better comprehension of the condition and for improvements in its management. Of note, an effective diagnosis is essential for an appropriate and rapid therapy, which should include both procedural approaches aiming for the definitive control of the infectious focus and the use of antimicrobial drugs, leading to a lower frequency of complications and unfavorable outcomes.

REFERENCES

- 1 Weiss G, Steffanie W, Lippert H. [Peritonitis: main reason of severe sepsis in surgical intensive care]. Zentralbl Chir 2007; 132: 130-137 [PMID: 17516319 DOI: 10.1055/s-2006-960478]
- Evans HL, Raymond DP, Pelletier SJ, Crabtree TD, Pruett TL, Sawyer RG. Tertiary peritonitis (recurrent diffuse or localized disease) is not an independent predictor of mortality in surgical patients with intraabdominal infection. Surg Infect (Larchmt) 2001; 2: 255-63; discussion 264 [PMID: 12593701 DOI: 10.1089/10962960152813296]
- 3 Clara L, Rodríguez VM, Saúl P, Domínguez C, Esteban M. [Intra-abdominal infections. Update and recommendations]. Medicina (B Aires) 2018; 78: 417-426 [PMID: 30504109]
- Calandra T, Cohen J; International Sepsis Forum Definition of Infection in the ICU Consensus Conference. The international sepsis forum consensus conference on definitions of infection in the intensive care unit. Crit Care Med 2005; 33: 1538-1548 [PMID: 16003060 DOI: 10.1097/01.ccm.0000168253.91200.83]
- Hartl W, Kuppinger D, Vilsmaier M. [Secondary peritonitis]. Zentralbl Chir 2011; 136: 11-17 5 [PMID: 21337289 DOI: 10.1055/s-0030-1262603]
- Martín-López A, Castaño-Ávila S, Maynar-Moliner FJ, Urturi-Matos JA, Manzano-Ramírez A, 6 Martín-López HP. [Tertiary peritonitis: as difficult to define as it is to treat]. Cir Esp 2012; 90: 11-16 [PMID: 21269607 DOI: 10.1016/j.ciresp.2010.11.005]
- Chromik AM, Meiser A, Hölling J, Sülberg D, Daigeler A, Meurer K, Vogelsang H, Seelig MH, Uhl 7 W. Identification of patients at risk for development of tertiary peritonitis on a surgical intensive care unit. J Gastrointest Surg 2009; 13: 1358-1367 [PMID: 19352781 DOI: 10.1007/s11605-009-0882-y]
- Ross JT, Matthay MA, Harris HW. Secondary peritonitis: principles of diagnosis and intervention. BMJ 2018; 361: k1407 [PMID: 29914871 DOI: 10.1136/bmj.k1407]



- 9 Budzyński P, Dworak J, Natkaniec M, Pędziwiatr M, Major P, Migaczewski M, Matłok M, Budzyński A. The usefulness of the Mannheim Peritonitis Index score in assessing the condition of patients treated for peritonitis. Pol Przegl Chir 2015; 87: 301-306 [PMID: 26247501 DOI: 10.1515/pjs-2015-0058]
- 10 Al-Khafaji A, Angus DC, Knaus WA. The Acute Physiology and Chronic Health Evaluation II. Article of Knaus et al with expert commentary by Dr Derek Angus. J Crit Care 2007; 22: 85-88 [PMID: 17371751 DOI: 10.1016/j.jcrc.2006.11.001]
- 11 Le Gall JR, Lemeshow S, Saulnier F. A new Simplified Acute Physiology Score (SAPS II) based on a European/North American multicenter study. JAMA 1993; 270: 2957-2963 [PMID: 8254858 DOI: 10.1001/jama.270.24.2957]
- Sitges-Serra A, López MJ, Girvent M, Almirall S, Sancho JJ. Postoperative enterococcal infection 12 after treatment of complicated intra-abdominal sepsis. Br J Surg 2002; 89: 361-367 [PMID: 11872065 DOI: 10.1046/j.0007-1323.2001.02023.x]
- Solomkin JS, Mazuski JE, Bradley JS, Rodvold KA, Goldstein EJ, Baron EJ, O'Neill PJ, Chow AW, 13 Dellinger EP, Eachempati SR, Gorbach S, Hilfiker M, May AK, Nathens AB, Sawyer RG, Bartlett JG. Diagnosis and management of complicated intra-abdominal infection in adults and children: guidelines by the Surgical Infection Society and the Infectious Diseases Society of America. Clin Infect Dis 2010; 50: 133-164 [PMID: 20034345 DOI: 10.1086/649554]
- 14 Holmes C, Lewis S. Host defense mechanisms in the peritoneal cavity of continuous ambulatory peritoneal dialysis patients. 2. Humoral defenses. Perit Dial Int 1991; 11: 112-117 [PMID: 1854866]
- Bone RC, Grodzin CJ, Balk RA. Sepsis: a new hypothesis for pathogenesis of the disease process. 15 Chest 1997; 112: 235-243 [PMID: 9228382 DOI: 10.1378/chest.112.1.235]
- Buijk SE, Bruining HA. Future directions in the management of tertiary peritonitis. Intensive Care 16 Med 2002; 28: 1024-1029 [PMID: 12185420 DOI: 10.1007/s00134-002-1383-6]
- 17 Leliefeld PH, Wessels CM, Leenen LP, Koenderman L, Pillay J. The role of neutrophils in immune dysfunction during severe inflammation. Crit Care 2016; 20: 73 [PMID: 27005275 DOI: 10.1186/s13054-016-1250-4]
- Nathens AB, Rotstein OD, Marshall JC. Tertiary peritonitis: clinical features of a complex 18 nosocomial infection. World J Surg 1998; 22: 158-163 [PMID: 9451931 DOI: 10.1007/s002689900364]
- Doklestić SK, Bajec DD, Djukić RV, Bumbaširević V, Detanac AD, Detanac SD, Bracanović M, 19 Karamarković RA. Secondary peritonitis - evaluation of 204 cases and literature review. J Med Life 2014; 7: 132-138 [PMID: 25408716]
- Koperna T, Schulz F. Relaparotomy in peritonitis: prognosis and treatment of patients with persisting intraabdominal infection. World J Surg 2000; 24: 32-37 [PMID: 10594200 DOI: 10.1007/s002689910007
- Panhofer P, Izay B, Riedl M, Ferenc V, Ploder M, Jakesz R, Götzinger P. Age, microbiology and 21 prognostic scores help to differentiate between secondary and tertiary peritonitis. Langenbecks Arch Surg 2009; 394: 265-271 [PMID: 18343942 DOI: 10.1007/s00423-008-0301-y]
- Sartelli M. A focus on intra-abdominal infections. World J Emerg Surg 2010; 5: 9 [PMID: 20302628 22 DOI: 10.1186/1749-7922-5-9]
- Bahtouee M, Eghbali SS, Maleki N, Rastgou V, Motamed N. Acute Physiology and Chronic Health 23 Evaluation II score for the assessment of mortality prediction in the intensive care unit: a single-centre study from Iran. Nurs Crit Care 2019; 24: 375-380 [PMID: 30924584 DOI: 10.1111/nicc.12401]
- 24 Allyn J, Ferdynus C, Bohrer M, Dalban C, Valance D, Allou N. Simplified Acute Physiology Score II as Predictor of Mortality in Intensive Care Units: A Decision Curve Analysis. PLoS One 2016; 11: e0164828 [PMID: 27741304 DOI: 10.1371/journal.pone.0164828]
- Agha A, Bein T, Fröhlich D, Höfler S, Krenz D, Jauch KW. ["Simplified Acute Physiology Score" 25 (SAPS II) ina the assessment of severity of illness in surgical intensive care patients]. Chirurg 2002; 73: 439-442 [PMID: 12089827 DOI: 10.1007/s00104-001-0374-4]
- 26 Weiss G, Meyer F, Lippert H. Infectiological diagnostic problems in tertiary peritonitis. Langenbecks Arch Surg 2006; 391: 473-482 [PMID: 16909293 DOI: 10.1007/s00423-006-0071-3]
- Malangoni MA. Evaluation and management of tertiary peritonitis. Am Surg 2000; 66: 157-161 27 [PMID: 10695746]
- Mishra SP, Tiwary SK, Mishra M, Gupta SK. An introduction of Tertiary Peritonitis. J Emerg 28 Trauma Shock 2014; 7: 121-123 [PMID: 24812458 DOI: 10.4103/0974-2700.130883]
- Wasnik AP, Maturen KE, Kaza RK, Al-Hawary MM, Francis IR. Primary and secondary disease of 29 the peritoneum and mesentery: review of anatomy and imaging features. Abdom Imaging 2015; 40: 626-642 [PMID: 25189130 DOI: 10.1007/s00261-014-0232-8]
- 30 Roehrborn A, Thomas L, Potreck O, Ebener C, Ohmann C, Goretzki PE, Röher HD. The microbiology of postoperative peritonitis. Clin Infect Dis 2001; 33: 1513-1519 [PMID: 11568851 DOI: 10.1086/323333]
- Sartelli M, Abu-Zidan FM, Labricciosa FM, Kluger Y, Coccolini F, Ansaloni L, Leppäniemi A, 31 Kirkpatrick AW, Tolonen M, Tranà C, Regimbeau JM, Hardcastle T, Koshy RM, Abbas A, Aday U, Adesunkanmi ARK, Ajibade A, Akhmeteli L, Akın E, Akkapulu N, Alotaibi A, Altintoprak F, Anyfantakis D, Atanasov B, Augustin G, Azevedo C, Bala M, Balalis D, Baraket O, Baral S, Barkai O, Beltran M, Bini R, Bouliaris K, Caballero AB, Calu V, Catani M, Ceresoli M, Charalampakis V, Jusoh AC, Chiarugi M, Cillara N, Cuesta RC, Cobuccio L, Cocorullo G, Colak E, Conti L, Cui Y, De Simone B, Delibegovic S, Demetrashvili Z, Demetriades D, Dimova A, Dogjani A, Enani M, Farina



F, Ferrara F, Foghetti D, Fontana T, Fraga GP, Gachabayov M, Gérard G, Ghnnam W, Maurel TG, Gkiokas G, Gomes CA, Guner A, Gupta S, Hecker A, Hirano ES, Hodonou A, Hutan M, Ilaschuk I, Ioannidis O, Isik A, Ivakhov G, Jain S, Jokubauskas M, Karamarkovic A, Kaushik R, Kenig J, Khokha V, Khokha D, Kim JI, Kong V, Korkolis D, Kruger VF, Kshirsagar A, Simões RL, Lanaia A, Lasithiotakis K, Leão P, Arellano ML, Listle H, Litvin A, Lizarazu Pérez A, Lopez-Tomassetti Fernandez E, Lostoridis E, Luppi D, Machain V GM, Major P, Manatakis D, Reitz MM, Marinis A, Marrelli D, Martínez-Pérez A, Marwah S, McFarlane M, Mesic M, Mesina C, Michalopoulos N, Misiakos E, Moreira FG, Mouaqit O, Muhtaroglu A, Naidoo N, Negoi I, Nikitina Z, Nikolopoulos I, Nita GE, Occhionorelli S, Olaoye I, Ordoñez CA, Ozkan Z, Pal A, Palini GM, Papageorgiou K, Papagoras D, Pata F, Pędziwiatr M, Pereira J, Pereira Junior GA, Perrone G, Pintar T, Pisarska M, Plehutsa O, Podda M, Poillucci G, Quiodettis M, Rahim T, Rios-Cruz D, Rodrigues G, Rozov D, Sakakushev B, Sall I, Sazhin A, Semião M, Sharda T, Shelat V, Sinibaldi G, Skicko D, Skrovina M, Stamatiou D, Stella M, Strzałka M, Sydorchuk R, Teixeira Gonsaga RA, Tochie JN, Tomadze G, Ugoletti L, Ulrych J, Ümarik T, Uzunoglu MY, Vasilescu A, Vaz O, Vereczkei A, Vlad N, Walędziak M, Yahya AI, Yalkin O, Yilmaz TU, Ünal AE, Yuan KC, Zachariah SK, Žilinskas J, Zizzo M, Pattonieri V, Baiocchi GL, Catena F. Physiological parameters for Prognosis in Abdominal Sepsis (PIPAS) Study: a WSES observational study. World J Emerg Surg 2019; 14: 34 [PMID: 31341511 DOI: 10.1186/s13017-019-0253-21

- Blot S, De Waele JJ, Vogelaers D. Essentials for selecting antimicrobial therapy for intra-abdominal 32 infections. Drugs 2012; 72: e17-e32 [PMID: 22480338 DOI: 10.2165/11599800-00000000-00000]
- 33 Baron EJ, Miller JM, Weinstein MP, Richter SS, Gilligan PH, Thomson RB Jr, Bourbeau P, Carroll KC, Kehl SC, Dunne WM, Robinson-Dunn B, Schwartzman JD, Chapin KC, Snyder JW, Forbes BA, Patel R, Rosenblatt JE, Pritt BS. A guide to utilization of the microbiology laboratory for diagnosis of infectious diseases: 2013 recommendations by the Infectious Diseases Society of America (IDSA) and the American Society for Microbiology (ASM)(a). Clin Infect Dis 2013; 57: e22-e121 [PMID: 23845951 DOI: 10.1093/cid/cit278]
- Hudspeth AS. Radical surgical debridement in the treatment of advanced generalized bacterial 34 peritonitis. Arch Surg 1975; 110: 1233-1236 [PMID: 1103791 DOI: 10.1001/archsurg.1975.01360160071012]
- 35 Hau T, Ahrenholz DH, Simmons RL. Secondary bacterial peritonitis: the biologic basis of treatment. Curr Probl Surg 1979; 16: 1-65 [PMID: 387340 DOI: 10.1016/s0011-3840(79)80011-8]
- 36 Koperna T, Schulz F. Prognosis and treatment of peritonitis. Do we need new scoring systems? Arch Surg 1996; 131: 180-186 [PMID: 8611076 DOI: 10.1001/archsurg.1996.01430140070019]
- van Ruler O, Mahler CW, Boer KR, Reuland EA, Gooszen HG, Opmeer BC, de Graaf PW, Lamme 37 B, Gerhards MF, Steller EP, van Till JW, de Borgie CJ, Gouma DJ, Reitsma JB, Boermeester MA; Dutch Peritonitis Study Group. Comparison of on-demand vs planned relaparotomy strategy in patients with severe peritonitis: a randomized trial. JAMA 2007; 298: 865-872 [PMID: 17712070 DOI: 10.1001/jama.298.8.865]
- Eisner R, Lippmann N, Josten C, Rodloff AC, Behrendt D. Development of the Bacterial Spectrum 38 and Antimicrobial Resistance in Surgical Site Infections of Trauma Patients. Surg Infect (Larchmt) 2020; 21: 684-693 [PMID: 31944899 DOI: 10.1089/sur.2019.158]
- Steinbach CL, Töpper C, Adam T, Kees MG. Spectrum adequacy of antibiotic regimens for 39 secondary peritonitis: a retrospective analysis in intermediate and intensive care unit patients. Ann Clin Microbiol Antimicrob 2015; 14: 48 [PMID: 26541549 DOI: 10.1186/s12941-015-0110-4]
- 40 Karlowsky JA, Hoban DJ, Hackel MA, Lob SH, Sahm DF. Resistance among Gram-negative ESKAPE pathogens isolated from hospitalized patients with intra-abdominal and urinary tract infections in Latin American countries: SMART 2013-2015. Braz J Infect Dis 2017; 21: 343-348 [PMID: 28399424 DOI: 10.1016/j.bjid.2017.03.006]
- 41 Bassetti M, Righi E. New antibiotics and antimicrobial combination therapy for the treatment of gram-negative bacterial infections. Curr Opin Crit Care 2015; 21: 402-411 [PMID: 26263298 DOI: 10.1097/MCC.00000000000235]
- Pappas PG, Kauffman CA, Andes DR, Clancy CJ, Marr KA, Ostrosky-Zeichner L, Reboli AC, 42 Schuster MG, Vazquez JA, Walsh TJ, Zaoutis TE, Sobel JD. Executive Summary: Clinical Practice Guideline for the Management of Candidiasis: 2016 Update by the Infectious Diseases Society of America. Clin Infect Dis 2016; 62: 409-417 [PMID: 26810419 DOI: 10.1093/cid/civ1194]
- 43 Montravers P, Lepape A, Dubreuil L, Gauzit R, Pean Y, Benchimol D, Dupont H. Clinical and microbiological profiles of community-acquired and nosocomial intra-abdominal infections: results of the French prospective, observational EBIIA study. J Antimicrob Chemother 2009; 63: 785-794 [PMID: 19196742 DOI: 10.1093/jac/dkp005]
- 44 Sawyer RG, Claridge JA, Nathens AB, Rotstein OD, Duane TM, Evans HL, Cook CH, O'Neill PJ, Mazuski JE, Askari R, Wilson MA, Napolitano LM, Namias N, Miller PR, Dellinger EP, Watson CM, Coimbra R, Dent DL, Lowry SF, Cocanour CS, West MA, Banton KL, Cheadle WG, Lipsett PA, Guidry CA, Popovsky K; STOP-IT Trial Investigators. Trial of short-course antimicrobial therapy for intraabdominal infection. N Engl J Med 2015; 372: 1996-2005 [PMID: 25992746 DOI: 10.1056/NEJMoa1411162
- 45 Mazuski JE, Tessier JM, May AK, Sawyer RG, Nadler EP, Rosengart MR, Chang PK, O'Neill PJ, Mollen KP, Huston JM, Diaz JJ Jr, Prince JM. The Surgical Infection Society Revised Guidelines on the Management of Intra-Abdominal Infection. Surg Infect (Larchmt) 2017; 18: 1-76 [PMID: 28085573 DOI: 10.1089/sur.2016.2611



- Hranjec T, Watson CM, Sawyer RG. Peritonitis: Definitions of Primary, Secondary, and Tertiary. 46 In: Vincent JL, Hall JB. Encyclopedia of Intensive Care Medicine; 2012: 1723-1729 [DOI: 10.1007/978-3-642-00418-6_84]
- 47 Ballus J, Lopez-Delgado JC, Sabater-Riera J, Perez-Fernandez XL, Betbese AJ, Roncal JA. Surgical site infection in critically ill patients with secondary and tertiary peritonitis: epidemiology, microbiology and influence in outcomes. BMC Infect Dis 2015; 15: 304 [PMID: 26223477 DOI: 10.1186/s12879-015-1050-5]
- 48 Ballus J, Lopez-Delgado JC, Sabater-Riera J, Perez-Fernandez XL, Betbese AJ, Roncal JA. Factors Associated with the Development of Tertiary Peritonitis in Critically Ill Patients. Surg Infect (Larchmt) 2017; 18: 588-595 [PMID: 28353418 DOI: 10.1089/sur.2016.018]





Published by Baishideng Publishing Group Inc 7041 Koll Center Parkway, Suite 160, Pleasanton, CA 94566, USA Telephone: +1-925-3991568 E-mail: bpgoffice@wjgnet.com Help Desk: https://www.f6publishing.com/helpdesk https://www.wjgnet.com

