World Journal of Clinical Cases

World J Clin Cases 2021 February 26; 9(6): 1247-1498





Contents

Thrice Monthly Volume 9 Number 6 February 26, 2021

EDITORIAL

1247 Interactive platform for peer review: A proposal to improve the current peer review system

MINIREVIEWS

1251 Animal models of cathartic colon

Meng YY, Li QD, Feng Y, Liu J, Wang EK, Zhong L, Sun QL, Yuan JY

ORIGINAL ARTICLE

Case Control Study

1259 New indicators in evaluation of hemolysis, elevated liver enzymes, and low platelet syndrome: A casecontrol study

Kang SY, Wang Y, Zhou LP, Zhang H

Retrospective Study

1271 Analysis of hospitalization costs related to fall injuries in elderly patients

Su FY, Fu ML, Zhao QH, Huang HH, Luo D, Xiao MZ

1284 Effect of alprostadil in the treatment of intensive care unit patients with acute renal injury

Jia Y, Liu LL, Su JL, Meng XH, Wang WX, Tian C

Clinical Trials Study

1293 Etomidate vs propofol in coronary heart disease patients undergoing major noncardiac surgery: A randomized clinical trial

Dai ZL, Cai XT, Gao WL, Lin M, Lin J, Jiang YX, Jiang X

Observational Study

1304 Healthy individuals vs patients with bipolar or unipolar depression in gray matter volume

Zhang YN, Li H, Shen ZW, Xu C, Huang YJ, Wu RH

1318 Impact of metabolism-related mutations on the heart rate of gastric cancer patients after peritoneal lavage

Yuan Y, Yao S, Luo GH, Zhang XY

CASE REPORT

1329 Efficacy of afatinib in a patient with rare EGFR (G724S/R776H) mutations and amplification in lung adenocarcinoma: A case report

He SY, Lin QF, Chen J, Yu GP, Zhang JL, Shen D



World Journal of Clinical Cases

Contents

Thrice Monthly Volume 9 Number 6 February 26, 2021

1336 Esophageal superficial adenosquamous carcinoma resected by endoscopic submucosal dissection: A rare case report

Liu GY, Zhang JX, Rong L, Nian WD, Nian BX, Tian Y

1343 Do medullary thyroid carcinoma patients with high calcitonin require bilateral neck lymph node clearance? A case report

Gan FJ, Zhou T, Wu S, Xu MX, Sun SH

1353 Femoral epithelioid hemangioendothelioma detected with magnetic resonance imaging and positron emission tomography/computed tomography: A case report

Zhao HG, Zhang KW, Hou S, Dai YY, Xu SB

1359 Noninvasive tools based on immune biomarkers for the diagnosis of central nervous system graft-vs-host disease: Two case reports and a review of the literature

Lyu HR, He XY, Hao HJ, Lu WY, Jin X, Zhao YJ, Zhao MF

1367 Periodontally accelerated osteogenic orthodontics with platelet-rich fibrin in an adult patient with periodontal disease: A case report and review of literature

Xu M, Sun XY, Xu JG

1379 Subtalar joint pigmented villonodular synovitis misdiagnosed at the first visit: A case report

Zhao WQ, Zhao B, Li WS, Assan I

1386 Wilson disease — the impact of hyperimmunity on disease activity: A case report

Stremmel W, Longerich T, Liere R, Vacata V, van Helden J, Weiskirchen R

1394 Unexplained elevation of erythrocyte sedimentation rate in a patient recovering from COVID-19: A case report

Pu SL, Zhang XY, Liu DS, Ye BN, Li JQ

1402 Thoracic pyogenic infectious spondylitis presented as pneumothorax: A case report

Cho MK, Lee BJ, Chang JH, Kim YM

1408 Unilateral pulmonary hemorrhage caused by negative pressure pulmonary edema: A case report

Park HJ, Park SH, Woo UT, Cho SY, Jeon WJ, Shin WJ

1416 Osseous Rosai-Dorfman disease of tibia in children: A case report

Vithran DTA, Wang JZ, Xiang F, Wen J, Xiao S, Tang WZ, Chen Q

1424 Abdominopelvic leiomyoma with large ascites: A case report and review of the literature

Wang YW, Fan Q, Qian ZX, Wang JJ, Li YH, Wang YD

1433 Unusual presentation of granulomatosis with polyangiitis causing periaortitis and consequent subclavian steal syndrome: A case report

Cho U, Kim SK, Ko JM, Yoo J

1439 Postoperative discal pseudocyst and its similarities to discal cyst: A case report

Fu CF, Tian ZS, Yao LY, Yao JH, Jin YZ, Liu Y, Wang YY

World Journal of Clinical Cases

Contents

Thrice Monthly Volume 9 Number 6 February 26, 2021

- 1446 Treatment of oral lichen planus by surgical excision and acellular dermal matrix grafting: Eleven case reports and review of literature
 - Fu ZZ, Chen LQ, Xu YX, Yue J, Ding Q, Xiao WL
- 1455 Nonalcoholic fatty liver disease as a risk factor for cytomegalovirus hepatitis in an immunocompetent patient: A case report
 - Khiatah B, Nasrollah L, Covington S, Carlson D
- 1461 Early reoccurrence of traumatic posterior atlantoaxial dislocation without fracture: A case report Sun YH, Wang L, Ren JT, Wang SX, Jiao ZD, Fang J
- 1469 Intrahepatic cholangiocarcinoma is more complex than we thought: A case report Zeng JT, Zhang JF, Wang Y, Qing Z, Luo ZH, Zhang YL, Zhang Y, Luo XZ
- 1475 Congenital hepatic fibrosis in a young boy with congenital hypothyroidism: A case report Xiao FF, Wang YZ, Dong F, Li XL, Zhang T
- 1483 Polidocanol sclerotherapy for multiple gastrointestinal hemangiomas: A case report Yao H, Xie YX, Guo JY, Wu HC, Xie R, Shi GQ
- 1490 Gastrointestinal stromal tumor with multisegmental spinal metastases as first presentation: A case report and review of the literature

III

Kong Y, Ma XW, Zhang QQ, Zhao Y, Feng HL

Thrice Monthly Volume 9 Number 6 February 26, 2021

ABOUT COVER

Editorial Board Member of World Journal of Clinical Cases, Dr. Quach is an Associate Professor of Gastroenterology at the University of Medicine and Pharmacy at Hochiminh City, Viet Nam, where he received his MD in 1997 and his PhD in 2011. Dr. Quach has published more than 100 reviews and original papers in local and international journals. He has received several awards, including Outstanding Presentation at the Biannual Scientific Congress of Vietnamese Nationwide Medical Schools, Medal of Creativeness from the Vietnamese Central Youth League, etc. Currently, he serves as a Vice President of the Vietnam Association of Gastroenterology and Secretary General of the Vietnam Federation for Digestive Endoscopy. (L-Editor: Filipodia)

AIMS AND SCOPE

The primary aim of World Journal of Clinical Cases (WJCC, World J Clin Cases) is to provide scholars and readers from various fields of clinical medicine with a platform to publish high-quality clinical research articles and communicate their research findings online.

WJCC mainly publishes articles reporting research results and findings obtained in the field of clinical medicine and covering a wide range of topics, including case control studies, retrospective cohort studies, retrospective studies, clinical trials studies, observational studies, prospective studies, randomized controlled trials, randomized clinical trials, systematic reviews, meta-analysis, and case reports.

INDEXING/ABSTRACTING

The WJCC is now indexed in Science Citation Index Expanded (also known as SciSearch®), Journal Citation Reports/Science Edition, Scopus, PubMed, and PubMed Central. The 2020 Edition of Journal Citation Reports® cites the 2019 impact factor (IF) for WJCC as 1.013; IF without journal self cites: 0.991; Ranking: 120 among 165 journals in medicine, general and internal; and Quartile category: Q3. The WJCC's CiteScore for 2019 is 0.3 and Scopus CiteScore rank 2019: General Medicine is 394/529.

RESPONSIBLE EDITORS FOR THIS ISSUE

Production Editor: Ji-Hong Liu; Production Department Director: Xiang Li; Editorial Office Director: Jin-Lei Wang.

NAME OF JOURNAL

World Journal of Clinical Cases

ISSN

ISSN 2307-8960 (online)

LAUNCH DATE

April 16, 2013

FREQUENCY

Thrice Monthly

EDITORS-IN-CHIEF

Dennis A Bloomfield, Sandro Vento, Bao-Gan Peng

EDITORIAL BOARD MEMBERS

https://www.wjgnet.com/2307-8960/editorialboard.htm

PUBLICATION DATE

February 26, 2021

COPYRIGHT

© 2021 Baishideng Publishing Group Inc

INSTRUCTIONS TO AUTHORS

https://www.wjgnet.com/bpg/gerinfo/204

GUIDELINES FOR ETHICS DOCUMENTS

https://www.wjgnet.com/bpg/GerInfo/287

GUIDELINES FOR NON-NATIVE SPEAKERS OF ENGLISH

https://www.wjgnet.com/bpg/gerinfo/240

PUBLICATION ETHICS

https://www.wignet.com/bpg/GerInfo/288

PUBLICATION MISCONDUCT

https://www.wjgnet.com/bpg/gerinfo/208

ARTICLE PROCESSING CHARGE

https://www.wjgnet.com/bpg/gerinfo/242

STEPS FOR SUBMITTING MANUSCRIPTS

https://www.wjgnet.com/bpg/GerInfo/239

ONLINE SUBMISSION

https://www.f6publishing.com

© 2021 Baishideng Publishing Group Inc. All rights reserved. 7041 Koll Center Parkway, Suite 160, Pleasanton, CA 94566, USA E-mail: bpgoffice@wjgnet.com https://www.wjgnet.com



Submit a Manuscript: https://www.f6publishing.com

World J Clin Cases 2021 February 26; 9(6): 1408-1415

DOI: 10.12998/wjcc.v9.i6.1408 ISSN 2307-8960 (online)

CASE REPORT

Unilateral pulmonary hemorrhage caused by negative pressure pulmonary edema: A case report

Hyung Joon Park, Seung Ho Park, Un Tak Woo, Sang Yun Cho, Woo Jae Jeon, Woo Jong Shin

ORCID number: Hyung Joon Park 0000-0002-3114-5355; Seung Ho Park 0000-0003-3664-2251; Un Tak Woo 0000-0002-3492-2199; Sang Yun Cho 0000-0002-6593-1960; Woo Jae Jeon 0000-0002-9662-4197; Woo Jong Shin 0000-0002-3786-2267.

Author contributions: Park HI made administrative, technical, or material support and did the literature searches; Woo UT and Park SH had full access to all of the laboratory data of the patient and the accuracy of the data analysis; Jeon WJ was involved in case report manuscript design, analysis, and interpretation of picture and laboratory data and drafted the manuscript; Cho SY and Shin WJ were involved in critical revision of the manuscript for important intellectual content; All of the authors have reviewed the manuscript and accepted it in the current form for publication.

Informed consent statement:

Written informed consent was obtained from the guardian for publication of this report and any accompanying images.

Conflict-of-interest statement: The authors declare that they have no conflict of interest.

CARE Checklist (2016) statement:

The authors have read the CARE Checklist (2016), and the

Hyung Joon Park, Seung Ho Park, Un Tak Woo, Sang Yun Cho, Woo Jae Jeon, Woo Jong Shin, Department of Anesthesia and Pain Medicine, Hanyang University, Guri Hospital, Guri 11923, Gyeonggi-do, South Korea

Corresponding author: Woo Jong Shin, MD, PhD, Professor, Department of Anesthesia and Pain Medicine, Hanyang University, Guri Hospital, 153 Gyeongchoon-ro, Guri 11923, Gyeonggi-do, South Korea. swj0208@hanyang.ac.kr

Abstract

BACKGROUND

Unilateral pulmonary hemorrhage is typically reported in young and healthy men with upper respiratory tract obstruction during anesthesia in special situations. Negative pressure in the lungs is created, resulting in negative pressure pulmonary edema (NPPE).

CASE SUMMARY

A 78-year-old male patient diagnosed with spinal stenosis was admitted to receive a unilateral laminectomy with bilateral decompression. The patient had been diagnosed with hypertension four years earlier and asthma more than 70 years earlier. We experienced a unilateral alveolar hemorrhage associated with NPPE that occurred in a longstanding asthma patient who bit the intubated endotracheal tube for a short period during posture change at the end of surgery. Because diffuse alveolar hemorrhage accompanied by NPPE was caused in this case by airway obstruction in an older patient with asthma without known risk factors, anesthesiologists should be careful not to induce airway irritation during anesthesia awakening in asthma patients.

CONCLUSION

Because diffuse alveolar hemorrhage accompanied by NPPE can occur, anesthesiologists should take care not to induce airway irritation.

Key Words: Airway; Anesthesia; Asthma; Hemorrhage; Pulmonary edema; Case report; Surgery

©The Author(s) 2021. Published by Baishideng Publishing Group Inc. All rights reserved.

manuscript was prepared and revised according to the CARE Checklist (2016).

Open-Access: This article is an open-access article that was selected by an in-house editor and fully peer-reviewed by external reviewers. It is distributed in accordance with the Creative Commons Attribution NonCommercial (CC BY-NC 4.0) license, which permits others to distribute, remix, adapt, build upon this work non-commercially, and license their derivative works on different terms, provided the original work is properly cited and the use is non-commercial. See: htt p://creativecommons.org/licenses /by-nc/4.0/

Manuscript source: Unsolicited manuscript

Specialty type: Medicine, research and experimental

Country/Territory of origin: South Korea

Peer-review report's scientific quality classification

Grade A (Excellent): 0 Grade B (Very good): B Grade C (Good): C Grade D (Fair): 0 Grade E (Poor): 0

Received: October 1, 2020 Peer-review started: October 1,

First decision: November 26, 2020 Revised: November 28, 2020

Accepted: January 6, 2021 Article in press: January 6, 2021 Published online: February 26, 2021

P-Reviewer: Bao Y S-Editor: Gao CC L-Editor: Filipodia P-Editor: Wang LYT



Core Tip: In this case, because diffuse alveolar bleeding occurred after negative pressure pulmonary edema without risk factors, anesthesiologists should be careful not to induce irritation during anesthesia awakening in asthma patients.

Citation: Park HJ, Park SH, Woo UT, Cho SY, Jeon WJ, Shin WJ. Unilateral pulmonary hemorrhage caused by negative pressure pulmonary edema: A case report. World J Clin Cases 2021; 9(6): 1408-1415

URL: https://www.wjgnet.com/2307-8960/full/v9/i6/1408.htm

DOI: https://dx.doi.org/10.12998/wjcc.v9.i6.1408

INTRODUCTION

Diffuse alveolar hemorrhage (DAH) is characterized by damage to the alveolar microvessels and accumulation of red blood cells in the alveoli. DAH is a syndrome in which respiratory failure occurs due to hemoptysis, anemia, and hypoxemia^[1,2]. Pulmonary imaging may be important in the diagnosis. The most frequent causes of DAH are forms of systemic vasculitis such as anti-glomerular basement antibodies, granulomatosis with polyangiitis, microscopic polyangiitis, capillaritis, vasculitis, or complications that can occur in patients with diseases such as Wegener's granulomatosis, Goodpasture's syndrome, and systemic lupus erythematosus^[3]

DAH may also be associated with surgery and anesthesia. It has been reported that, especially in young, healthy, and muscular men with upper respiratory tract obstruction during anesthesia, negative pressure in the lungs is created, resulting in negative pressure pulmonary edema (NPPE) and, in rare cases, bilateral pulmonary hemorrhage[3]. It has also been reported that one-sided alveolar or pulmonary hemorrhage may occur in cases of the development of negative intrathoracic pressure owing to upper respiratory tract obstruction or administration of a large amount of fluid to a patient in the lateral position or in the presence of a disease such as right atrial failure [34]. DAH, although often spontaneously resolving, can sometimes lead to fatal complications.

In the case we report here, we attempted to remove the patient's endotracheal tube under deep anesthesia at the end of surgery in order to avoid irritation of the airway in a patient who had lived with asthma for many years. However, we report this case with a literature review and informed consent to publication was obtained from the guardian because we experienced a unilateral DAH associated with NPPE that occurred after a short period of airway obstruction after the patient bit the intubated endotracheal tube during posture change.

CASE PRESENTATION

Chief complaints

A 78-year-old male patient who complained of low back pain was diagnosed with spinal stenosis.

History of present illness

He was admitted to receive a unilateral laminectomy with bilateral decompression.

History of past illness

No other past history was reported.

Personal and family history

The patient had been diagnosed with hypertension four years earlier and asthma more than 70 years earlier and was prescribed fluticasone furoate and vilanterol inhalers for the treatment of asthma; However, these medications were not used consistently.

Physical examination

Physical examination of the patient was not significant.



Laboratory examinations

The results of pulmonary function tests were forced vital capacity 2.53 L (61%), forced expiratory volume at 1 s 1.37 L (52%), and forced expiratory volume at 1 s/forced vital capacity 54.

Imaging examinations

Chest radiographs showed subsegmental atelectasis in the left lower lobe and mild cardiomegaly (Figure 1). Transthoracic echocardiography performed prior to surgery showed concentric left ventricular hypertrophy, trivial mitral regurgitation, and a mild relaxation abnormality with other findings within normal limits. As premedication, hydrocortisone 100 mg was administered on the morning of surgery. Lung sounds confirmed after the patient entered the operating room were normal, and anesthesia was initiated after prophylactic administration of salbutamol inhalants.

Anesthesia and follow-up

General anesthesia was induced with thiopental 250 mg and fentanyl 100 mcg, and the patient was intubated without special difficulty after administration of rocuronium 50 mg. Anesthesia was maintained at 50% N₂O and 5%-7% desflurane. The operation was performed with the patient in the prone position, and there were no special events during the operation. The arterial blood gas analysis performed during the operation showed FiO₂ 0.5 to pH 7.420, pO₂ 242.5, pCO₂ 36.7, and base excess-0.6, and hemoglobin level was 12.2 g/dL. At the end of the operation, sugammadex 200 mg was administered for reversal of muscle relaxation, the patient's position was changed from prone to supine under deep anesthesia, and the bispectral index score at that time was in the 40s. Subsequently, several aspiration attempts were made to remove the secretions from the trachea and oral cavity in order to manage the tracheal tube, but the patient was clenching his teeth and did not open his mouth. At this time, airway obstruction occurred for several minutes, making ventilation difficult. Oxygen saturation decreased by 40% on pulse oximetry, even though 50% of oxygen was provided and the concentration of inhalation anesthetics were not reduced. An additional 200 mg sugammadex was administered owing to severe airway obstruction caused by the patient clenching his teeth. After a few minutes, the patient stopped clenching his teeth, but a large amount of bloody discharge from the endotracheal tube was observed.

FINAL DIAGNOSIS

The final diagnosis of the presented case is unilateral pulmonary edema and diffuse alveolar hemorrhage.

TREATMENT

Following the presentation of unilateral pulmonary edema with diffuse alveolar hemorrhage in the operating room, furosemide 40 mg was administered immediately based on suspected NPPE due to airway obstruction. The patient was ventilated with 100% oxygen, but the oxygen saturation was maintained at 90% or less. Chest imaging (Figure 2) performed after transfer to the intensive care unit revealed haziness of the entire right lung, and bronchoscopy showed bloody secretions with red bubbles in the right lung(Figure 3). However, no active bleeding or endobronchial lesions were found. Arterial blood gas analysis performed after transfer to the intensive care unit showed pH 7.30, pO₂ 72.9, pCO₂ 40.6, and HCO₃ 20.1, (FiO₂ 1.0) with hemoglobin of 11.4 g/dL. On the day of surgery, norepinephrine and vasopressin were used because the patient's blood pressure decreased in the intensive care unit. Tranexamic acid and methylprednisolone were administered for pulmonary hemorrhage and pulmonary edema. Extubation was performed on the eighth postoperative day.

OUTCOME AND FOLLOW-UP

1410

The patient was transferred to the general ward on the tenth postoperative day. On the subsequent chest radiography, most of the radiologic haziness of the right lung had

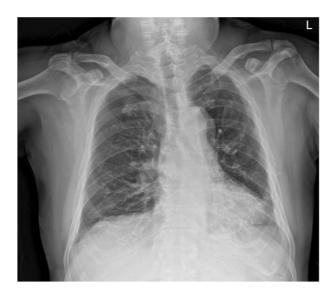

Figure 1 Preoperative chest radiograph. Chest radiographs showed subsegmental atelectasis in the left lower lobe and mild cardiomegaly.

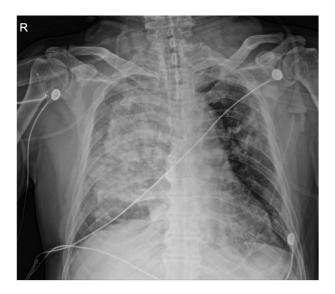

Figure 2 Postoperative chest radiograph at the intensive care unit. Immediate postoperative chest X-ray revealed diffuse haziness of the entire right lung field.

1411

disappeared (Figure 4). The patient was discharged without any pathologic changes and clinical complications after a week after moving to the general ward.

DISCUSSION

The patient in this case had been diagnosed with asthma many years previously. To remove the endotracheal tube gently without irritating the airway following the surgery, we changed the patient's posture under deep anesthesia. During this process, the patient severely bit the tube, and we were unable to provide ventilation for several minutes. NPPE occurred owing to severe negative intrathoracic pressure due to airway obstruction caused by the severe biting of the endotracheal tube, and a large quantity of bloody secretion was released into the intubation tube. At first, NPPE was suspected, and treatment was actively performed, including fluid restriction, diuretic administration, exhalation positive breathing, and 100% oxygen administration. Chest imaging performed after transfer to the intensive care unit showed diffuse haziness in the right lung field and persistent hemoptysis. Bronchoscopy findings showed no abnormal airway damage with the exception of bloody secretion in the bronchus or

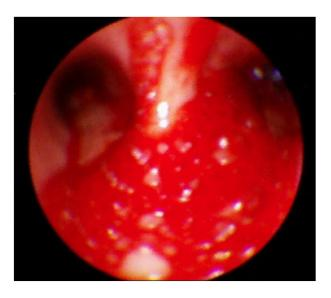

Figure 3 Postoperative bronchoscopic examination. Postoperative bronchoscopy showed bloody secretions with red bubbles in the right lung.

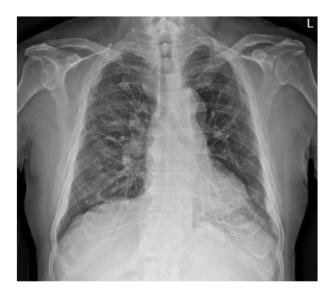

Figure 4 Postoperative chest radiographic examination on the eighth postoperative day. After recovery, most of the radiologic haziness of the right lung had disappeared in the chest radiograph.

1412

airways.

According to Mondoni *et al*^[5], early bronchoscopy helps detect bleeding sources. They suggested that if there is rebleeding, the bronchoscopy must be performed again to examine the damaged airway area. Hemoptysis caused by damage to the airways due to temporary negative pressure is reported to naturally cease over time. Bhavani-Shankar et all reported airway bleeding and hemoptysis caused by temporary intrathoracic negative pressure resulting in airway damage from airway obstruction due to various causes. This may be misdiagnosed as pulmonary edema. The authors suggested that hemoptysis may be caused by aspiration pneumonitis, airway injury, polyps, arteriovenous malformation, and tumors.

de Prost et al[7] reported that NPPE was a rare (5%, 6/112) cause of DAH. Contou et al[1] surveyed 149 patients over 36 years (1980-2015) in whom DAH was suggested and found that 18 cases (12%) of DAH occurred in 15 patients through NPPE. According to the study, almost 17 cases (94%) showed acute respiratory failure with no other organ failure or circulatory failure. Hemoptysis was found in 17 out of 18 cases (94%) and was the most common symptom, but in only one case was more than 200 mL per day observed. Anemia was observed in ten cases (56%), and the average hemoglobin reduction was 1.5 g/dL. It was reported that nine cases (50%) satisfied the DAH triad (hemoptysis, anemia, and pulmonary infiltrates). In this case, hemoptysis was the main symptom and anemia was not severe. The authors reported that 16 cases (89%) showed alveolar or interstitial opacity of both lungs. Only two cases (11%) demonstrated alveolar or interstitial opacity in the right lung. In the present case, diffuse opacity was observed in the right lung.

Schwartz et al^[8] reported pulmonary hemorrhage after NPPE in surgical patients for the first time, and Goldenberg et al[9] reported two patients with tricuspid and pulmonary insufficiency among six post-laryngospasm NPPE patients. Dolinski et al^[3] reported pulmonary hemorrhage in patients with mild tricuspid regurgitation due to increased pulmonary artery pressure after NPPE. In this case, the patient had evidence of trivial mitral regurgitation in the transthoracic echocardiography performed before surgery, but the clinical symptom was not specific. It is thought that a more detailed examination is needed to determine whether this mild mitral regurgitation was the cause of unilateral DAH in this case, but such an examination was not performed in this patient. In 2016, Han et al^[10] reported negative pressure pulmonary hemorrhage that occurred after laryngospasm in the postoperative period. In 2016, Choe et al[11] reported DAH after transfemoral cerebral angiography in patients taking clopidogrel, and there is a potential for DAH associated with neuro-intervention in patients with hemoptysis and respiratory failure. It was argued that patients who are taking anticoagulants should carefully taper off the medicine prior to surgery and then begin it again during or after surgery. In addition, the author stated that it is better to protect less damaged lungs through active lung management such as oxygen therapy, bronchodilators, endotracheal intubation, and mechanical ventilation management in the treatment of patients with DAH.

NPPE by acute upper respiratory tract obstruction has been reported in about 11% of cases^[12]. Risk factors for postoperative obstruction include obesity, short neck, obstructive sleep apnea, upper respiratory surgery, hypertrophy, and difficulty in tracheal intubation. While any factor that can cause gastrointestinal obstruction can cause NPPE, the most common cause of NPPE during anesthesia is postoperative laryngospasm. It is reported that NPPE occurs within a few minutes of airway obstruction and improves quickly after a day or two with active treatment. Steroids, diuretics, and bronchodilators are known to help, but their actions in these cases are not clear^[12].

Papaioannou et al[13] reported that hemoptysis caused by NPPE, which occurs during obstruction of the upper airways, such as cases of laryngospasm, may be caused by negative-pressure tracheobronchial injury or alveolar-capillary disruption. It is also said that tension applied to the pulmonary-capillary wall may be caused by alveolarcapillary membrane rupture. The authors stated said that administration of succinylcholine 80 mg and administration of an unconsciousness inducing agent can prevent airway obstruction caused by laryngospasm^[13]. Both laryngospasm and biting were possible causes of the patient's airway obstruction in the present case. The authors chose sugammadex for muscle relaxation reversal instead of succinylcholine in this case, focusing more on the visible biting rather than laryngospasm as the cause of airway obstruction, and the patient quickly stopped biting and was able to undergo ventilation.

Young male athletes are known to be at risk. The syndrome occurs rarely in patients with endotracheal intubation but may also occur if the patient bites the endotracheal tube during waking[14]. Additional causes include excessive endotracheal or laryngeal aspiration as well as abnormal positioning of the mask. However, there are few reports of pulmonary hemorrhage accompanied by NPPE due to upper respiratory tract obstruction^[1,8]. Schwartz et $al^{[8]}$ reported that at the end of surgery, negative intrathoracic pressure caused by upper airway obstruction after extubation causes hypoxic respiratory failure. The authors noted that postanesthetic laryngospasm, strangulation, hanging, foreign body airway obstruction, and obstructive sleep apnea may be factors associated with NPPE.

Contou et al^[1] reported that the mechanisms of development of NPPE were negative pressure formation in the thoracic cavity, increased hydrostatic pressure in systemic and pulmonary capillaries, and mechanical stress in the alveolar capillaries. According to Contou et al[1], first -2 to -5 cmH₂O intrathoracic negative pressure (-100 cmH₂O in severe cases) increases venous return from peripheral blood vessels to the right atrium, simultaneously increasing pulmonary blood flow, increasing transmitral capillary pressure, and increasing pulmonary capillary and alveolar cavity pressure and stress. The hydrostatic pressure rises. These changes increase the transcapillary pressure gradient, and the fluid exudes into the interstitial space. The authors also reported that elevated central venous pressure interferes with lymphatic blood

Second, according to Contou et $al^{[1]}$, the systemic pressure increases owing to the

secretion of norepinephrine due to hypoxemia, hyper carbon dioxide, and anxiety, which increases the amount of pulmonary blood flow. These effects reduce right ventricular dilatation, ventricular wall movement, and cardiac output. As the vascular resistance of the whole body increases, the resistance of the left ventricular wall increases, and the left ventricle prevents the blood flow. Lastly, the authors reported that effusion from capillaries due to physical alveolar-capillary membrane damage caused alveolar edema and bleeding.

Unilateral pulmonary edema is a very rare complication. This complication is mainly reported in cases of heart disease such as severe mitral insufficiency or congestive heart failure, and there are few reports in patients without heart disease. The syndrome can be caused by prolonged lying on the lateral side or by excessive administration of fluids in this position and can occur after treatment in cases such as pleural effusion or pneumothorax, or after re-expansion. MacLeod syndrome, unilateral pulmonary agenesis, talc pleurodesis, trauma, epilepsy, upper airway obstruction, pulmonary venous obstruction from mediastinal fibrosis, post-lobectomy, unilateral mainstem intubation, nitrogen mustard, heroin-related pulmonary edema, and pregnancy may all be causes of the syndrome[15]. The patient in the present case was not in the lateral position and had no specific trigger except for asthma from which he had been suffering for a long time.

As such, negative unilateral pulmonary edema and unilateral pulmonary hemorrhage may result from many causes. In patients with acute respiratory failure with hemoptysis and unilateral alveolar opacity, if clinical findings are not consistent with pneumonia, then it is important to determine the presence of heart disease. Rapid initiation of active treatment is important.

In summary, DAH is mainly caused by airway obstruction after surgery in young and healthy male athletes. The patient in the present case demonstrated acute respiratory failure accompanied by hemoptysis and alveolar opacity on the right side with no bronchial damage. We suggest that biting was the possible cause of the patient's airway obstruction in the present case, and negative unilateral pulmonary edema with unilateral alveolar hemorrhage may result from airway obstruction. It is known that in older individuals, there is a high possibility that there will not be enough negative pressure to destroy the pulmonary capillaries, but the patient in this case was an elderly male patient who had been diagnosed with asthma 70 years earlier, considered to be at increased risk, and with damaged sensitivity to the endothelial tissue of the bronchioles.

CONCLUSION

In a 78-year-old man treated with asthma for a long time, change to the supine position at the end of general anesthesia resulted in severe hypoxic respiratory failure and increased airway pressure after acute upper respiratory obstruction due to severe endotracheal tube biting. The patient experienced a large amount of bloody secretions. Ultimately, the patient was discharged without complications after appropriate treatment for negative pressure pulmonary hemorrhage that occurred after endotracheal tube biting. Anesthesiologists should take care not to induce airway irritation during the emergence from anesthesia because DAH accompanied by NPPE was caused in this case by airway irritation in an older patient with asthma without known risk factors.

REFERENCES

- Contou D, Voiriot G, Djibré M, Labbé V, Fartoukh M, Parrot A. Clinical Features of Patients with Diffuse Alveolar Hemorrhage due to Negative-Pressure Pulmonary Edema. Lung 2017; 195: 477-487 [PMID: 28455784 DOI: 10.1007/s00408-017-0011-8]
- Hao D, Basnet S, Melnick S, Kim J. Negative pressure pulmonary edema-related diffuse alveolar hemorrhage associated with Sevoflurane and cigarette smoking. J Community Hosp Intern Med Perspect 2019; 9: 247-251 [PMID: 31258867 DOI: 10.1080/20009666.2019.1608140]
- Dolinski SY, MacGregor DA, Scuderi PE. Pulmonary hemorrhage associated with negative-pressure pulmonary edema. Anesthesiology 2000; 93: 888-890 [PMID: 10969326 DOI: 10.1097/00000542-200009000-00042]
- Attias D, Mansencal N, Auvert B, Vieillard-Baron A, Delos A, Lacombe P, N'Guetta R, Jardin F, Dubourg O. Prevalence, characteristics, and outcomes of patients presenting with cardiogenic unilateral pulmonary edema. Circulation 2010; 122: 1109-1115 [PMID: 20805429 DOI:

10.1161/CIRCULATIONAHA.109.934950]

- Mondoni M, Carlucci P, Cipolla G, Fois A, Gasparini S, Marani S, Centanni S, Sotgiu G. Bronchoscopy to assess patients with hemoptysis: which is the optimal timing? BMC Pulm Med 2019; **19**: 36 [PMID: 30744616 DOI: 10.1186/s12890-019-0795-9]
- 6 Bhavani-Shankar K, Hart NS, Mushlin PS. Negative pressure induced airway and pulmonary injury. Can J Anaesth 1997; 44: 78-81 [PMID: 8988828 DOI: 10.1007/BF03014328]
- de Prost N, Parrot A, Cuquemelle E, Picard C, Antoine M, Fleury-Feith J, Mayaud C, Boffa JJ, Fartoukh M, Cadranel J. Diffuse alveolar hemorrhage in immunocompetent patients: etiologies and prognosis revisited. Respir Med 2012; 106: 1021-1032 [PMID: 22541718 DOI: 10.1016/j.rmed.2012.03.015]
- Schwartz DR, Maroo A, Malhotra A, Kesselman H. Negative pressure pulmonary hemorrhage. Chest 1999; **115**: 1194-1197 [PMID: 10208229 DOI: 10.1378/chest.115.4.1194]
- Goldenberg JD, Portugal LG, Wenig BL, Weingarten RT. Negative-pressure pulmonary edema in the otolaryngology patient. Otolaryngol Head Neck Surg 1997; 117: 62-66 [PMID: 9230325 DOI: 10.1016/s0194-5998(97)70208-0]
- Han IS, Han BM, Jung SY, Yoon JR, Chung EY. Negative Pressure Pulmonary Hemorrhage after Laryngospasm during the Postoperative Period. Acute Crit Care 2018; 33: 191-195 [PMID: 31723885 DOI: 10.4266/acc.2016.00689]
- Choe YS, Kim NY, Lee AR. Diffuse Alveolar Hemorrhage in Patients Undergoing Neurointervention: A Case Report. Anesth Pain Med 2016; 6: e33979 [PMID: 27843786 DOI: 10.5812/aapm.33979]
- 12 Casoni GL, Tomassetti S, Coffa A, Ravaglia C, Poletti V. Negative pressure pulmonary hemorrhage induced by a candy. Am J Emerg Med 2010; 28: 112.e3-112. e5 [PMID: 20006220 DOI: 10.1016/j.ajem.2009.02.027]
- 13 Papaioannou V, Terzi I, Dragoumanis C, Pneumatikos I. Negative-pressure acute tracheobronchial hemorrhage and pulmonary edema. J Anesth 2009; 23: 417-420 [PMID: 19685125 DOI: 10.1007/s00540-009-0757-0]
- 14 Liu EH, Yih PS. Negative pressure pulmonary oedema caused by biting and endotracheal tube occlusion--a case for oropharyngeal airways. Singapore Med J 1999; 40: 174-175 [PMID: 10402898]
- Agarwal R, Aggarwal AN, Gupta D. Other causes of unilateral pulmonary edema. Am J Emerg Med 2007; **25**: 129-131 [PMID: 17157714 DOI: 10.1016/j.ajem.2006.05.025]

1415



Published by Baishideng Publishing Group Inc

7041 Koll Center Parkway, Suite 160, Pleasanton, CA 94566, USA

Telephone: +1-925-3991568

E-mail: bpgoffice@wjgnet.com

Help Desk: https://www.f6publishing.com/helpdesk

https://www.wjgnet.com

