

Encysted Spermatic Cord Hydrocele in Adults: A Case Report and Reviewof the Literature

Yetişkinlerde Spermatik Kord Hidrosel: Olgu Sunumu ve Literatürün Gözden Geçirilmesi

Barış Esen¹, Serdar Sarıdemir², Gulbin Guleryuz Bolsu³, Ayşe Ceren Doğanözü⁴

¹Haymana Devlet Hastanesi, Üroloji ²¹Haymana Devlet Hastanesi, Genel Cerrahi ³¹Haymana Devlet Hastanesi, Radyoloji ⁴¹Haymana Devlet Hastanesi, Anestezi Ve Reanimasyon

Dergiye Ulaşma Tarihi: 04,06,2020 Dergiye Kabul Tarihi: 17,07,2020 Doi: 10.5505/aot.2020.70037

ÖZET

Spermatik kord hidrosel (SCH), testisler fetal gelişim sırasında skrotuma inerken, processus vaginalis'in (PV) kapanması esnasında bir anormallikten kaynaklanır. Testis üzerindeki spermatik kord boyunca kapalı bir sıvı toplanmasıdır. İki tür SCH vardır. "Encysted" tipi hem proksimal hem de distal uçlarda kapalıdır ve periton boşluğu ile iletişim kurmaz. Füniküler tip iç inguinal halkada proksimal kaynaklıdır ve distal olarak kapalıdır, bu nedenle periton boşluğu ile iletişim kurar. Literatürde olguların çoğu pediyatrik hastalarda bildirilmiştir ve erişkinlerde SCH oldukça nadirdir. Burada inguinal şişlik ve aralıklı kasık ağrısı ile başvuran 51 yaşında bir erkekte encysted tipte bir SCH olan bir olguyu sunuyoruz.

Anahtar Kelimeler: Hidrosel, Kord hidrosel, Encysted hidrosel, Füniküler hidrosel

ABSTRACT

Spermatic cord hydrocele (SCH) is caused by an aberration in the closure of the processus vaginalis (PV) as the testicles descend into scrotum during fetal development. It is an enclosed fluid collection along the spermatic cord above the testicle. There are two types of SCH. The "encysted" type is closed at both proximal and distal ends and does not communicate with the peritoneal cavity. Funicular type is patent proximally at the internal inguinal ring and closed distally, thus communicates with the peritoneal cavity. In the literature, most of the cases were reported in pediatric patients and SCH in adults is extremely rare. Herein we present a case with an encysted type of SCH in a 51-year-old male presenting with inguinal swelling and intermittent groin pain.

Keywords: Hydrocele, Cord hydrocele, Encysted hydrocele, Funicular hydrocele

Case Report

A 51-year-old male presented with swelling in the left inguinal region and intermittent dull aching pain for the last 2 months. The patient noted that his pain had progressed for the last 2 weeks. Patient had no previous malignancy or systemic disease. There was no history of abdominal pain, vomiting, fever or constination. Abdominal examination and bowel sounds were normal. Genitalia examination was normal. Transillumination test and cough impulse tests were negative. Local physical examination revealed a globular, soft and mobile swelling along the spermatic cord. The swelling was completely separate from the testicle. All baseline blood

tests, testicular tumor markers and systemic evaluation were normal.Ultrasound (US) examination showed a 72*11-mm,septated and well demarcated anechoic cystic lesion along spermatic cord (Figure 1).The anechoic mass was avascular when evaluated by color Doppler US. No bowel wall signature or peristalsis was observed. There was no scrotal hydrocele in the US examination.

Left inguinal exploration was performed. A cystic structure that was attached to spermatic cord was observed (Figure 2A and 2B). After careful dissection of the cyst from the spermatic cord, it was shown that both ends of the cyst were closed. The encysted type SCH with a size of 6.5*1,5*1 cm was enblockly excised (Figure 2C). Aspiration of



the contents of the cyst revealed an amber colored fluid. Biochemical analysis of the fluid revealed lower total protein (3.8 g/dl) and albumin (2.9 g/dl) levels than blood serum. Other biochemical results (such as electrolytes, cre, urea, alt, ast, uric acid levels) were almost similar with blood serum. Histopathological examination of the cyst wall was consistent with a benign cystic structure. No postoperative complication was observed. Patient was symptom-free at postoperative 1. month.

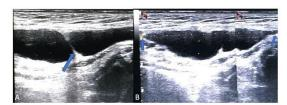

Figure 1: Longitudinal scan of left inguinal spermatic cord and encysted spermatic cord hydrocele. A: <u>Septation</u> of spermatic cord hydrocele (arrow). B: Proximal and distal ends of spermatic cords were enclosed. (arrows)

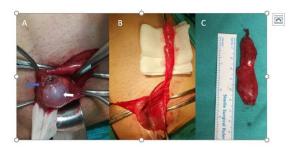

Figure 2: Intraoperative images of the spermatic cord hydrocele and the spermatic cord. A:

Spermatic cord hydrocele (white arrow) was attached to the spermatic cord (blue arrow). B:

Spermatic cord hydrocele was dissected from the spermatic cord. C: Excised specimen (Both ends were closed - indicating encysted type of SCH)

Discussion

Embryologically, peritoneum bulges into the inguinal canal during third month of gestation and forms PV. As testicles descend into scrotum between 28 and 32 weeks of gestation, they carry two layers of peritoneum and forms a canal between scrotum and peritoneum which is defined as PV. Near the time of birth,

processus should close at both ends; just above the testicle and at the internal inguinal ring. The processus between the two constrictions should undergo involution(1). However, as many as 20% of the population PV remains intact but mostly remains asymptomatic throughout life(1). If there is a widely patent PV containing intraperitoneal contents (bowel, omentum etc.), it is called "indirect inguinal patent hernia". If PV contains intraperitoneal fluid, it is defined as hydrocele". "communicating If PV is obliterated distally but stays patent through internal inguinal ring, it is defined as "funicular type SCH". "Encysted type of SCH" occurs if PV between two constrictions does not undergo involution.

Spermatic cord hydrocele usually presents as an inguinal bulge which can be difficult to differentiate from other lesions in the groin such as incarcerated inguinal hernia, paratesticular masses (cyst or tumour), inguinal lymphadenopathy, primary tumors spermatic cord or an ectopic testis. In funicular SCH, bulging may increase with straining or crying and may resolve spontaneously. An encysted SCH does not change in its size and shape with increased intraabdominal pressure. US features of SCH were reported in a case series of 27 children by Rathaus et al. Oval, anechoic, well demarcated and avascular masses were observed in all cases. Internal septation was observed in 4/27 (16%) of patients. The authors emphasized that no abdominal contents should be identified in the lesion.(2) US can differentiate between encysted type and funicular type of SCH by evaluating continuity of the lesion with peritoneum at the internal inguinal ring. Most data about SCH have come from case reports in pediatric patients and data about SCH in adults is scarce.



Table 1: Summary of Reported Adult Cases With Spermatic Cord Hydrocele

Author- year	Number of cases	Age	Presentingsymptoms	Site of thelesion	Size (cm)	Type of SCH	Treatment
Busigo et. al. (2007)(3) Wani et al. (2009)(4) Manimarian et. Al.	1	1. 56 2. 65 3. 69 36	 None-Incidental None-Incidental None-Incidental Inguinal swelling-pain Inguinal swelling-pain	 Bilateral Right Right Right Left	1. na 2. 4*2.5*1,2 3. na 5*2.3*1 4 cm in diameter	 na Funicular na Encysted Encysted	Follow-up Surgicalexcision of cyst Surgical excision of cyst Surgical excision of cyst Left high orchidectomy
(2014)(6) Garg K.M. (2016)(5)	3	1. 23 2. 26 3. 32	Inguinal swelling Inguinal swelling Inguinal swelling swelling-pain	1. na 2. na 3. Left	1. na 2. na 3. 2.5*2	 Encysted Encysted Funicular 	Surgical excision of cyst Surgical excision of cyst Surgical excision of cyst and propylene mesh placement
Mahapatra et. al. (2015)(7)	1	22	Inguinal swelling	Left	2.6*2.2*1.5	Encysted	Surgical excision of cyst
Currentcase (2020)	1	51	Inguinal swelling- pain	Left	6.5*1.5*1	Encysted	Surgical excision of cyst

na: non-applicable

2007, Busigo reported et al. adultcaseswith SCH. Allthreecases had pasthistories of malignancies and none complaints of pain. Theage of thepatientswere 56, 65 and 69 years, respectively. These patients were suspected for possible metastatic disease or any other inguinal mass and scans. monitored with serial CTprogression was observed during follow up and no further surgery was required. (3) Wani et al.

Reported an other adult case of SCH in a 36-year-old male, presenting with groin pain and swelling. They performed right inguinal exploration and excised the encysted hydrocele of spermatic cord.(4) In another case series, 3 adult patients with SCH were reported by Garg K.M. Patients were 23, 26 and 32 years old, respectively. All patients had complaints of groin pain. 2 cases had encysted type and 1 case had funicular type of SCH. Excision of



SCH was performed in patients with encysted type of SCH. The patient with funicular type of SCH underwent a repair of posterior wall of inguinal canal by propylene mesh placement besides excision of the SCH.(5) Manimarian et al. reported a SCH in a 60-year-old patient, mimicking incarcerated inguinal hernia. The patient suffered from intermittent dullaching pain for 3 days. Left inguinal exploration was performed and a cystic structure which was attached to spermatic cord was observed. Left testis was found to be small and atrophic and left high orchidectomy was done along with resection of the cyst.(6) Mahapatra et. al. Reported an other 22-year-old adult case with an encysted type of SCH. Patient was treated with excision of the SCH without any complications.(7) Here in, we present a case with encysted type of SCH in 51-year-old male who presented with left inguinal swelling and pain. Similar with previous case reports,

patient underwent left inguinal exploration and the cyst was excised totally. All reported adult cases with SCH in the literature were summarized in Table 1.

Inconclusion, SCH is a rare clinical entity and data about SCH in adults is scarce. In literature, 10 adult SCH cases were reported previously. Age at diagnosis ranged between 22-69 years. US is an useful diagnostic tool to differentiate SCH from other causes of inguinal swelling. Encysted type of SCH can be differentiated from funicular type by using US. In symptomatic patients, encysted type of SCH can be treated with surgical excision. In funicular type, a repair of posterior wall of inguinal canal should be considered to avoiding uinalhernia after excision of SCH.

CONFLICTS OF INTEREST:

Theauthorsdeclarenoconflict of interest.

References

- Martin LC, Share JC, Peters C, Atala A. Hydrocele of the spermatic cord: embryology and ultrasonographic appearance. Pediatr Radiol. 1996;26(8):528-30.
- Rathaus V, Konen O, Shapiro M, Lazar L, Grunebaum M, Werner M. Ultrasound features of spermatic cord hydrocele in children. Br J Radiol. 2001;74(885):818-20.
- 3. Busigo JP, Eftekhari F. Encysted spermatic cord hydroceles: a report of three cases in adults and a review of the literature. Acta Radiol. 2007;48(10):1138-42.
- 4. Wani I, Rather M, Naikoo G, Gul I, Bhat Z, Baba A. Encysted hydrocele of cord in an adult misdiagnosed

- as irreducible hernia: a case report. Oman Med J. 2009;24(3):218-9.
- Garg KM. Spermatic Cord Hydrocele In Adults: Experience of Three Cases. IOSR Journal of Dental and Medical Sciences (IOSR-JDMS). 2016;15(11):78-9.
- D M, M KT, Khan DM. Encysted Spermatic Cord Hydrocele in a 60-year-old, Mimicking Incarcerated Inguinal Hernia: A Case Report. J Clin Diagn Res. 2014;8(2):153-4.
- Bibekananda Mahapatra AP, Abhishek Mahadik, Qurratulain Chougle. Encysted hydrocele of the cord presenting as a groin swelling in an adult: a case report. International Journal of Research in Medical Sciences. 2015;3(9):2475-7.