## SMALL INTESTINE

#### **OBJECTIVES:**

By the end of this lecture,
The student should
describe the microscopic
structure of the three
regions of the small
intestine:

- 1- Duodenum.
- 2- Jejunum.
- 3- Ileum



Please be sure to **check** Histology Edits before you start, to know about any additions/changes.

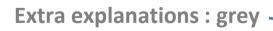







## SMALL INTESTINE (complete digestion and absorbtion )

#### To increase surface area the mucosa has:

- 1.Plicae circulares عكس المعدة, Also don't disappear like stomach
- 2. Villi.

300 times •

- 3.Intestinal crypts (crypts of Lieberkühn).
- **4. Microvilli** (Brush border). Simple columnar absorbitive cell, increase surface area for

Villi Plicae Microvilli

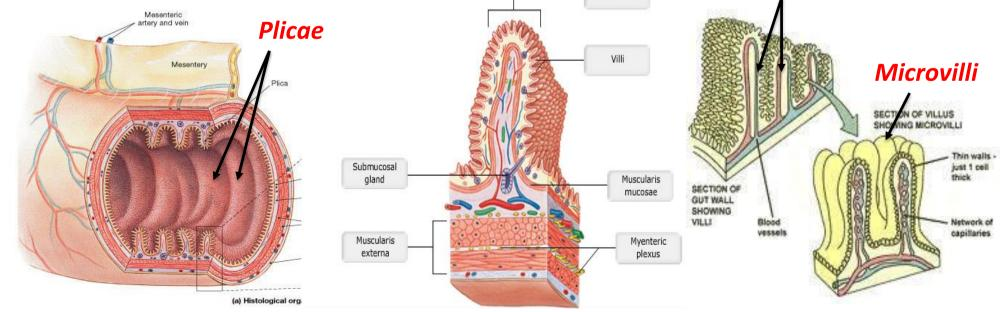

## INTESTINAL VILLI

Each Villus is a finger-like projection of small intestinal mucosa and it is formed of:

1.Central core of loose C.T. containing:

Lymphocytes.

Fibroblasts.

Smooth muscle cells.

Capillary loops. (For absorption).

Lacteal (blindly ending lymphatic channels).

2. Villus-covering epithelium.

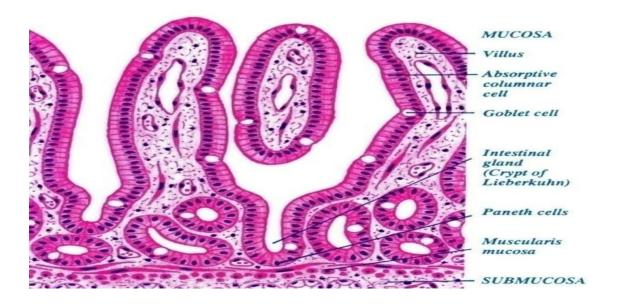

## CELLS COVERING THE VILLI

#### **CELLS COVERING THE VILLI**

#### 1. Surface columnar absorptive cells:

They have brush border (microvilli). They are covered with *thick glycocalx* that has digestive enzymes.

2.Goblet cells: IncThey have Junction complex. (tight, adhering and desmosome junctions). rease toward the ileum. To secrete mucus for protection.

3.Enteroendocrine (EE) cells: (DNES cells). diffuse neuroendocrine system.

#### **EE (DNES)** cells all of them columnar cells

**EE cells:** secrete Hormones

EC cells: secrete endorphin and serotonin.

S cells: secrete secretin.

D cells: secrete somatostatin.

A cells: secrete glucagon.

Mo cells: secrete motilin.

CCK-PZ cells: secrete cholecystokinin (pancreozymin)

# Surface absorptive cell Gobiet cell Entercendocrine cell Paneth cell

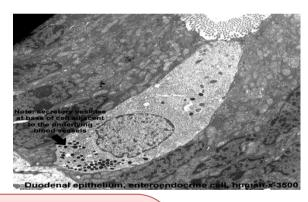

#### M CELLS (MICROFOLD CELLS)

They are mainly found within the intestinal epithelium overlying lymphatic nodules of lamina propria.

Each is a dome-shaped cell with a basal concavity that contains intraepithelial lymphocytes and macrophages.

They phagocytose and transport antigens present in the intestinal lumen to the underlying lymphoid tissue cells to initiate the immune response to these antigens leading to the *secretion of IgA*. So this cell recognize the toxicity food not allergy food.

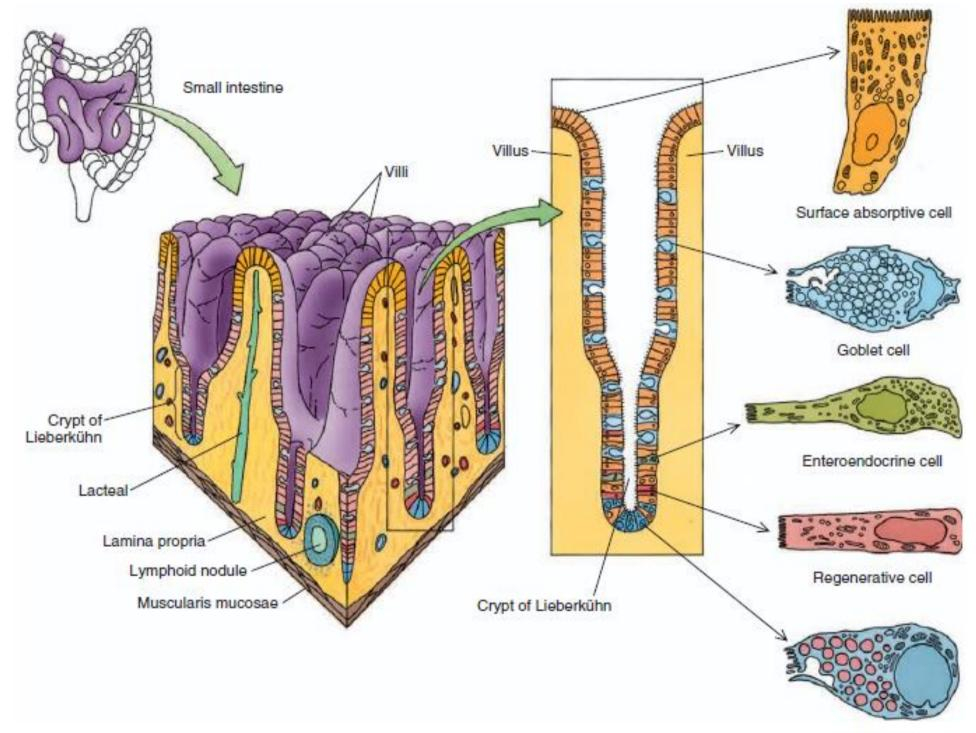

Paneth cell

# INTESTINAL GLANDS (CRYPTS)

Simple tubular glands that open between villi. Composed of 5 cell types:

# 1. Columnar absorptive cells.

2.Goblet cells: secrete mucus.

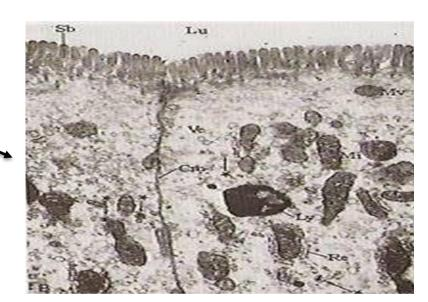

3.Enteroendocrine (EE) (DNES) cells: secrete hormones.

4.Paneth cells: secrete Lysozyme (antibacterial).

are found in the base of the crypts.

So the lumen of small intestine is sterile due to HCl from Stomach and presence of Paneth.

**5.Stem cells:** are *regenerative* cells. are found in the base of the crypts.

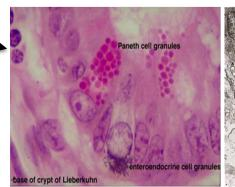

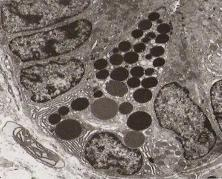

## DUODENUM

#### Notes:

• All the parts of the small intestine except for what is stated otherwise (regional differences)

#### 1.Mucosa:

Shows villi and crypts.

A-Epithelium: simple columnar epithelium with goblet cells.

**B-Lamina propria: C.T.** 

C-Muscularis mucosae: 2 layers of smooth muscle cells.

#### 2.Submucosa:

Connective tissue containing blood vessels & nerves.

Contains Brunner's glands (secrete mucus).to help in neutralization

### 3. Muscularis Externa:

2 smooth muscle layers:

Inner circular layer.

Outer longitudinal layer.

### 4. Serosa or Adventitia:

Duodenum is invested by a serosa or adventitia.

But the jejunum and ileum only serosa

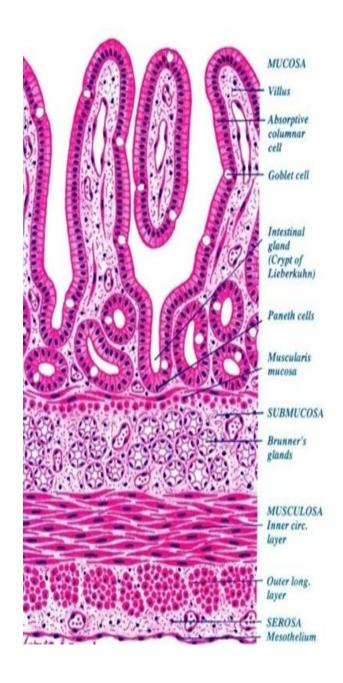

#### REGIONAL DIFFERENCES OF SMALL INTESTINE

## **Duodenum:**

Its *submucosa has Brunner's glands*.\_\_\_\_
It is invested by serosa or adventitia.

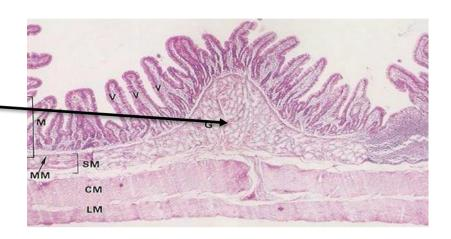

## Jejunum:

has *neither* Brunner's glands nor Peyer's patches. It is invested by serosa.

## Ileum:

Its lamina propria, opposite the attachment of the mesentery, has lymphoid nodules (Peyer's patches) that extend to the submucosa. It is invested by serosa.

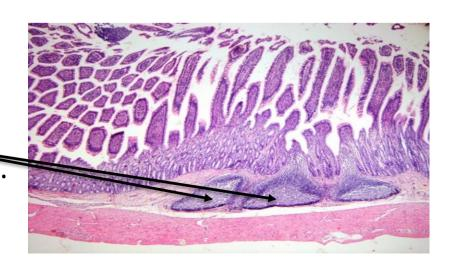



- 1. Which One of these structures is not involved in increasing surface area of the mucosa?
- A- Plicae circulares.
- B- Lymphoid nodules.
- C- Villi.
- D- Microvilli.
- 2- Which one of these layers is does not participate in mucosa of duodenum?
- A- Serosa.
- B- Epithelium.
- C- Lamina propria.
- D- Muscularis mucosae.
- 3- Only part that contain submucosal glands in the GIT?
- A- Esophagus.
- B- Stomach.
- C- Duodenum.
- D- A and C.



# **MCQs**

- 4- One of these glands is present in the crypts and the villi?
- A- Paneth cells.
- B- Stem cells.
- C- Goblet cells.
- D- Brunner's gland.
- 5. Where can we find the Brunner's gland?
- A- Submucosa of duodenum.
- B- Jejunum .
- C- Ileum.
- D- Mucosa of esophagus.
- 6. Which of the following structures is not found in colon?
- A-Mucosa.
- B-Submucosa.
- C-Peyer's patches
- D-Muscularies externa.





## Where does submucosa GLANDS exists in GIT?

ONLY in esophagus and duodenum

# What is the type of epithelium of mucosa of duodenum?

Simple columnar epithelium with goblet cells

#### Mention two features about Paneth cells?

Exists only in duodenum
Secretes antibacterial agents (Lysozymes)

#### What does submucosa of duodenum contain?

Brunner's glands, and It secretes mucus

#### Mention a feature about jejunum?

Has neither brunner's glands nor peyer's patches

#### Where are Peyer's patches located?

In anti-mesentery of ileum (origin in lamina properia and extend to submucosa)



## Motivation Corner

### **DONE BY:**

Ghanem Alghamdi.

Mona Al-Qahtani.

# "The best way to predict the future is to create it."

- PETER DRUCKER

## Thank you for checking our work

For any correction, suggestion or any useful information do not hesitate to contact us: **Histology434@gmail.com**