

Radiology of urinary system diseases

Lecture 8

Objectives



- To know the principle disease entities of the urinary system organs and how they look in imaging.
- To correlate the clinical manifestations with radiological images

Color Index:

• Important

Doctor's Notes

Extra

A Fomale slides

male slides

Team Leaders



Omar Aldosari



Leena Alnassar



Shahd Alsalamh

Done by:

Fahad Alsultan

Renal Colic

>> Categories

- Renal colic (KUB for ER then CT without contrast)
- 2. Infections (US then CT)
- 3. Urosepsis (CT with contrast)
- 4. Masses (US then CT with contrast)
- 5. Renal failure (different causes Have different imaging modalities)
- 6. Trauma (CT with contrast)

>>> Renal colic

- Caused by renal calculi calcium oxalate stones
- Most urinary calculi are calcified
- Classic presentation: (sudden onset of severe flank pain radiating inferiorly and anteriorly +/- nausea and vomiting colicky type,radiates to the groin area and in men to the penis
- Diagnosis often made clinically
- Imaging: to confirm and evaluate calculi

Questions to ask

Are urinary stones present?
If so, what is the level and size?

Depending on the size the management will be different either conservative (medically) or interventional (surgery)

Is obstructions present?
If so, what is the level
and severity?

Severity: is it completely occluding the ureter and causing severe hydronephrosis? is their turbid urine? is their pyonephrosis? (we can see it on US and CT). If yes, it can cause severe sepsis which is fatal if it's ignored

Is urgent intervention required?

Think about intervention(percutaneous nephrostomy or ureteric stent) if the patient have the following symptoms

Urosepsis

2 Solitary kidney

3 Severe pain

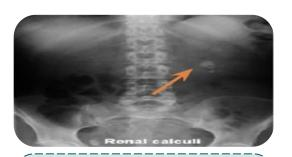

- KUB: to assess total stone burden, size, shape, location.
- Often US or CT is required in conjunction. multiple renal stones on left pelviureteric junction



Radiolucent uric acid stones are not seen. Here you only see the bowel gas (air=black)

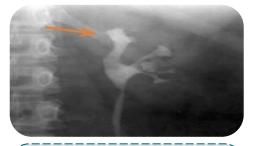

Radiolucent uric acid stones
Here in the IVP we see filling
defect due to mild obstruction
and dilation of the superior
calyces (arrow) causing mild
hydronephrosis

Renal, Bladder Calculus

>> Renal Calculus (US)

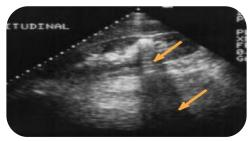

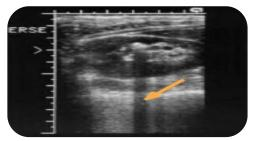

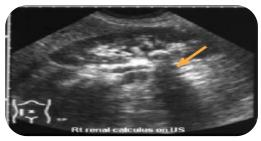

Renal stones in US (hyperechoic structure) with a **shadow behind.**The shadow is important because we can't say its stone without the shadow.

NO signs of obstruction = No dilation

>> Renal Calculus (CT), X-ray

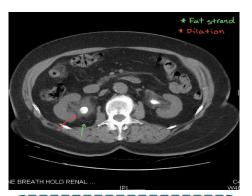

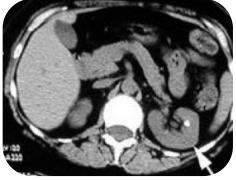

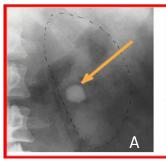

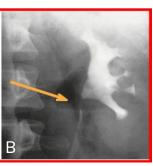

Bilateral pelvic ureteral obstruction caused by hyperdense structure (stone) with dilatation of pelvicalyceal system and fat strands around caused by inflammation

Non obstructive renal stone with no dilation of renal calyceal system "pelvicalyceal" A) rounded calcification is seen overlying the left kidney in the anteroposterior plain film.

B) Post contrast film in the same patient. As the contrast medium and the calculus have the same radiographic density, the calculus is hidden by the contrast medium

Calcification has the same density of contrast so it is **important** to start study with non contrast first

VERY Important!

Causes of dilated calyces=hydronephrosis

Due to obstruction, with dilatation down to a specific point of hold-up

Within the lumen

Within the wall of the collecting system =attached to the wall

Extrinsic compression =from outside

Due to papillary atrophy or destruction

- Calculus
- Blood clot
- Sloughed papilla
- Intrinsic pelviureteric junction obstruction
- Transitional cell tumour
- Infective stricture (e.g. tuberculosis or schistosomiasis)
- Retroperitoneal fibrosis
- Pelvic tumour (e.g. cervical, ovarian or rectal carcinoma)
- Aberrant renal artery or retrocaval ureter
- Reflux nephropathy
- Papillary necrosis
- Tuberculosis

Bladder Calculus

>>> Bladder Calculus

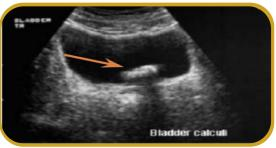

US: hyperechoic structure with shadow behind blader stone

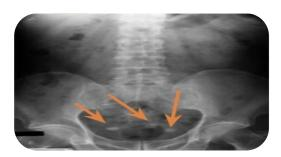

Multiple radiopaque opacities in the bladder. An example of bladder calculi in KUB

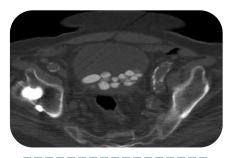

In CT: axial section; multiple bladder stones

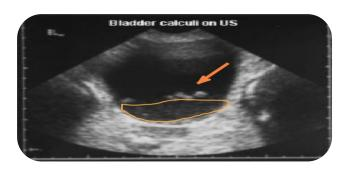

- 1- Bladder stone with some **turbulent urine** that could be infected due to inflammation
- 2- Stones will appear white=hyperechoic, The reason of the absence of shadow is (the urine in the bladder is dark and the shadow is dark).
- 3- Fluid (urine) will appear black

>>> Urosepsis

- Risk factors: if the UTI(pyelonephritis, cystitis, prostatitis) left untreated and immunocompromised patients
- Establish a clinical diagnosis: Pyelonephritis, cystitis, prostatitis.
- Urosepsis and obstructed ureter is urologic emergency, so we have to relive obstruction by treating the underlying cause and insert stent or perform nephrostomy
- Renal US is performed to rule out:
 - Renal obstruction
- Renal or perirenal abscess which has to be evacuated or drained

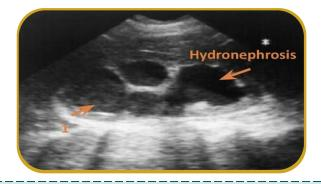

Left pyonephrosis

We see severe dilated pelvic calyces with echogenic turbid content which should be black, but here the echogenicity (not completely black) means there is pus

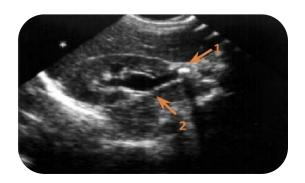

right UPJ stone causing hydronephrosis

1=stone 2=showing dilated calyces

Infections

>> Acute Pyelonephritis

- Life threatening infection & medical emergency, it cause urosepsis and septic shock.
- Ascent through lower urinary tract.
- Early diagnosis and management has significant impact on patient outcome.
- **Presentation:** (Fever, loin pain, nausea/vomiting), Diagnosed mainly clinically. Colicky pain in lumbar region
- Predisposing factor:
 - Stones
 - Reflux
 - obstruction=pregnancy
 - Diabetes
 - Obesity, female anatomy (short urethra).
- Pregnant women are more prone to acute pyelonephritis, why? because they have short urethra.
- the changes in the hormones slows the flow of the urine, as a result, bacteria have more time to grow in the urine before being flushed out. Also, as the uterus grows, the increased weight can block the flow of urine from the bladder, causing an infection.
- The diagnosis of pyelonephritis is based on clinical diagnosis but we do CT just to confirm the diagnosis and to exclude other diseases.
- In case of Acute Pyelonephritis, the functions of the kidney are decreased; that's why it doesn't take the contrast and we can confirm that the patient has pyelonephritis. The correlation always with clinical picture will rule out other infections.

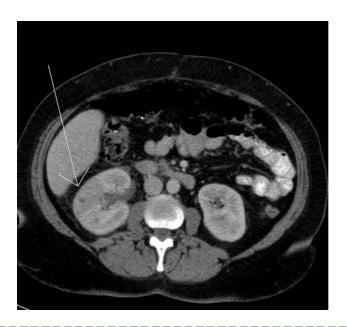

CT with contrast injection pyelonephritis Wedge shape hypoperfused lesion.

Congested right kidney with fat strands appearing grey in color(clear strands should be almost black), there is no differentiation between cortex and medulla cause the area is not taking the contrast as it is a hypofunctional hypoperfused lesion

Infections

>> Cystitis

- Presentation: (Fever, suprapubic pain, frequent urination, In addition to lower urinary tract infection symptoms(frequency,burning,foul smell urine,turbid)
- As upper UTI, more common in females because of short urethra
- E-coli is the most common causative organism

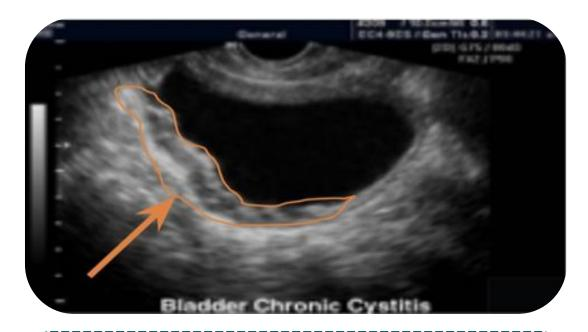

US showing thick bladder wall with little turbid urine.(normally bladder is thin with unechogenic content and the urine should be black in both US and CT

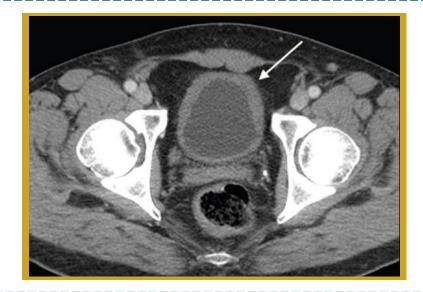

CT with contrast showing Thick urinary bladder wall Normally it's 3mm here it's 5-6mm and fat strands

Renal masses

>> Renal Masses

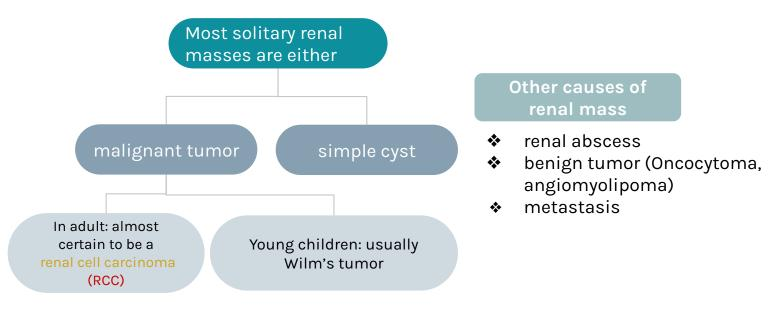

>> Multiple renal masses include:

Metastases

Multiple simple cysts

Polycystic disease

Malignant lymphoma

Inflammatory masses

Approach to renal mass

Most renal masses are simple cysts

we find them by coincidence when we do the US for other reasons And we usually ignore them and dont follow up

Use US to characterize the mass:

- Simple cyst: STOP.
- Solid mass or atypical cyst: CT with IV contrast.
- -US and CT characterize > 90% of masses > 1.5 cm
- -Biopsy is rarely warranted

Renal masses

>> Renal Carcinoma

- If US indicates that the mass is solid=serious indication, we must do CT with IV contrast can characterize the tumor in greater details.
- Delineate extent will show
 - 1. Degree of the vascularity.
 - 2. Presence/absence of the necrotic tissue center.
 - 3. Presence/absence of local invasion of adjacent structures

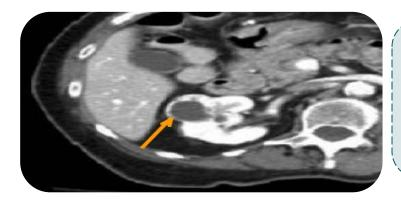

CT with IV contrast in the corticomedullary phase showing mass occupying the anterior part of right kidney with anterior thickened wall and necrotic center.malignant renal tumor

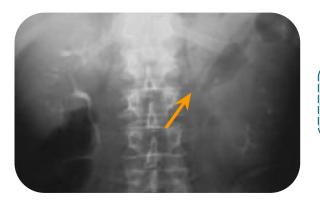

Distortion of left Pelvicalyceal System in IVP.

Completely irregular, contrast filling some of the calyces, no smooth passage of contrast in proximal ureter

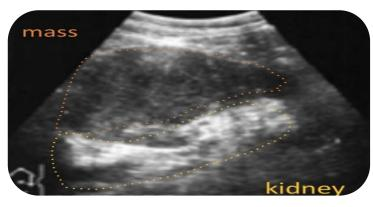

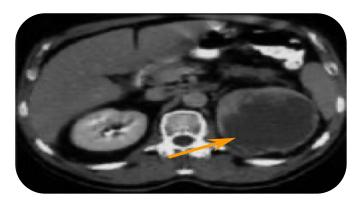

- Solid left renal mass in a patient with micro hematuria.
- US shows echogenic structure in the left kidney with hypoechoic on the center
- CT with contrast shows in left kidney a mass with cystic content, and thick irregular wall enhanced with contrast and necrotic center.

Renal masses Cont

>> Renal Cyst

US will determine if the lesion is cystic or solid There are **two types of renal cysts:**

Simple cyst

Spherical, Echo-free fluid collection within a thin surrounding wall and will show good sound wave transmission.

regular in US= anechogenic structure inside = black no thickening, no calcification, no septation

Complicated cyst

Will show the presence of echoes within the cyst, Will have a thick wall, And/or calcification in the wall. it's not only a simple fluid.

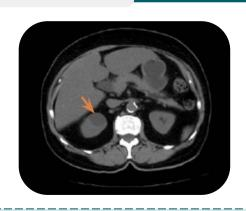

CT showing round hypodense lesion Of anterior part of the right kidney,no calcification or thickening of the wall, density is about 0-15 Hf units.simple cyst

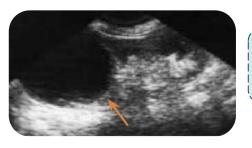

Simple Cyst on US

Anechoic content no
thickening

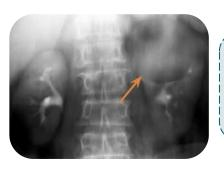

Left renal mass on IVP Regular round mass in upper pole of left kidney

Renal adenocarcinoma

- 90% of all renal malignancies.
- 15-30% metastatic at diagnosis.
- Hematogenous and lymphatic spread.
- 10% have venous invasion so there is thrombosis either in renal vein or IVC

Treatment:

- Radical Nephrectomy.
 - Mostly it's the treatment of choice
- Partial Nephrectomy.

Case: 70 y/o female presented with painless hematuria:

CT with contrast showing Upper pole malignant mass lesion of the Left anterior part of the Kidney with heterogeneous enhancement.

Right kidney is well differentiated, no fat strands and check lymph nodes for metastasis

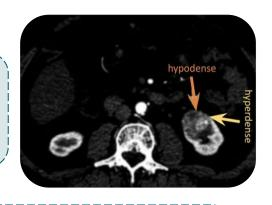

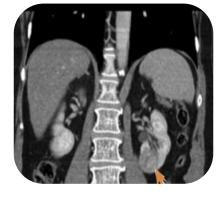

On the frontal section of CT we see the heterogenous mass with bulging and fat strands around

Renal masses Cont

>>> Renal Angiomyolipoma

- Benign hamartomatous tumor composed of fat, smooth muscle and vessels.
- Usually asymptomatic.
- Occasionally present with hemorrhage when large or multiple and we have to embolize it to control this hemorrhage.
- Fat detected in 96% by CT
- Diagnostic key to angiomyolipoma is detection of fat surrounding the kidney.
- Angio= vessels, myo= muscle, lipo= fat & oma= benign tumor.
- Embolization is a minimally invasive treatment that occludes, or blocks, one or more blood vessels or vascular channels of malformations (abnormalities).

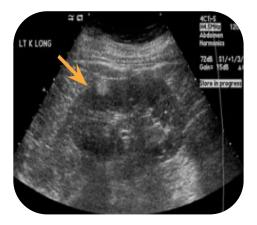

Example of angiomyolipoma in US showing sagittal section of kidney showing Round hyperechogenic mass in the upper pole of the cortex of the left kidney.

(fat is hyperechoic)

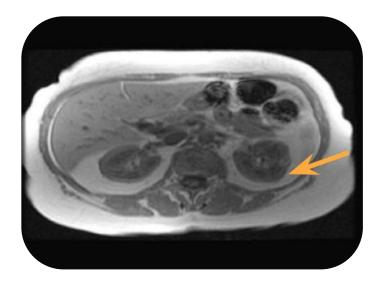

MRI: hypersignal lesion

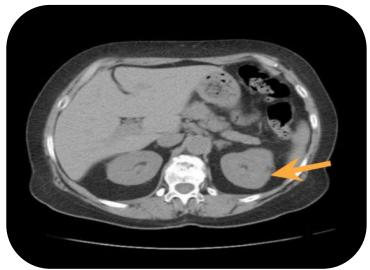

CT: Hypodense lesion (so contains fat) of the left kidney on the cortex

Renal masses Cont

>>> Transitional Cells Carcinoma (TCC)

- Most common malignancy of ureter and bladder.
- <10% of renal malignancies.
- Typically present with gross hematuria.
- CT for staging and surgical planning and diagnosis
- Treatment: radical nephrectomy.

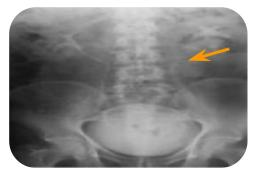

IVP (left radiograph) and retrograde pyelogram (right radiograph) TCC proximal left ureter.

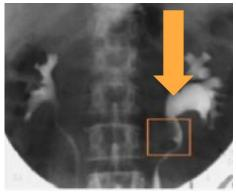

IVP shows distortion of part of the ureter with ureteropelvic junction obstruction and dilatation. TCC was discovered here in left proximal ureter as filling defect. We did IVP and we saw the right kidney is ok but on the left kidney we can see ureteropelvic junction obstruction and dilatation, so we inject the contrast retrograde pyelogram and we saw there is filling defect in left proximal ureter, so this is Transitional Cells Carcinoma.

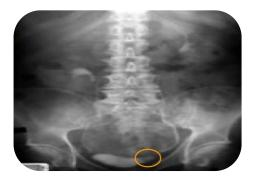

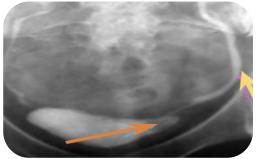

Small TCC of bladder in patient with hematuria Small bladder mass with dilation of the ureter

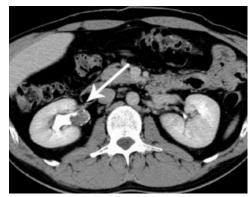

CT + contrast in the excretion phase Large TCC on the right renal pelvic seen as filling defect (the arrow) of proximal ureter caused by the tumor preventing the passage of the contrast. remember the phases(arterial 30-40s,venous 80s, corticomedullary 3m, excretory 8-10m)

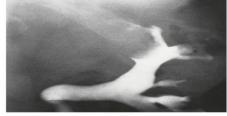

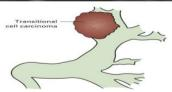

Filling defect in the margins and not obstruct the lumen so CT urography is done to see contrast in collecting system.

TTC

Renal failure

>>> Renal Failure

Acute and Chronic Renal Failure

Clinical categories

Prerenal (dehydration, shock, cardiac failure)

Renal (parenchyma, diabetes, GN, drugs, renovascular e.g. chronic renal artery stenosis, renal vein thrombosis).

Postrenal (obstruction)

IV contrast

contraindicated if creatinine >200 mmol/dl (Patient will go into ARF so if needed dialysis is organized after the session

Use US to assess

Renal size than 7

(If kidney is less cm=atrophic kidney

Parenchymal thickness

Thickness should be more than 1.5-2 cm. if there is cortical thinning than suggests loss of renal function

US guided renal biopsy is important to establish diagnosis If patient comes with high creatinine and low creatinine renal clearance. by taking part of the kidney with biopsy needle percutaneously under ultrasound guidance.

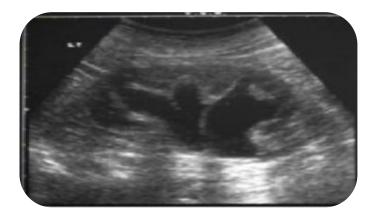

Hydronephrosis post-renal Caused by long standing obstruction Atrophic less than 7 cm, echogenic kidney

- No differentiation between the cortex and medulla (Undifferentiated kidney = non functioning kidney).
- The arrow is pointing at a simple cyst.

GU Trauma

>> Penetrating Trauma (gunshot, stab)

Unstable

Stable

Do surgery or angiography
To stop the bleeding

Do CT with IV contrast used to grade the trauma

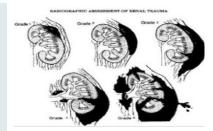

>> Radiographic assessment of renal trauma

Grade 1

Subcapsular Hematoma, only contusion (a bruise) of the kidney

Grade 2 laceration in the cortex <1cm

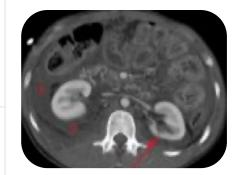

Grade 1-2 injury CT showing some hematoma

Grade 3 >1 cm but not extending into collecting system

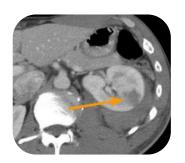

Grade 3 injury
Laceration Not
extending to the
collecting system,
discontinuation of
renal cortex

Grade 4 Laceration with hematoma Extend to pelvicalyceal system the patient will have hematuria

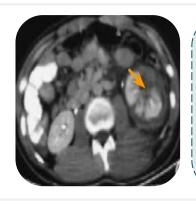

Grade 4 injury
Deep laceration with
perirenal hemorrhage,
hematoma around kidney

Grade 5

Shattered kidney completely around the kidney

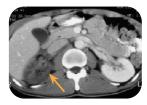

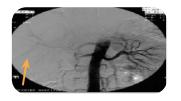

Grade 5 injury Thrombosed renal artery

In CT scan, the kidney is non enhanced at all, there is thrombosis of the right renal artery which completely cut down. In angiography, we don't see the right kidney at all

GU Trauma

>>> Bladder Injury

Bladder injury is either extraperitoneal or intraperitoneal. In trauma patient
we see blood at urethral meatus we should do retrograde cystography
"Inject contrast by retrograde catheter" then can see whether the contrast
extra or intra peritoneal.

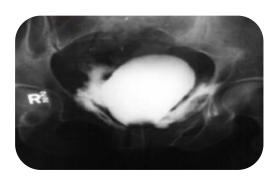

Extraperitoneal bladder rupture
Contrast around urinary bladder

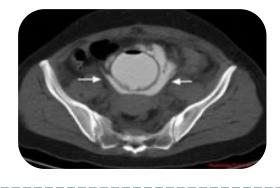

CT showing extraperitoneal bladder rupture with contrast extravasation around the urnary bladder

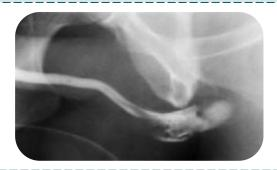

Traumatic rupture of bulbous urethra

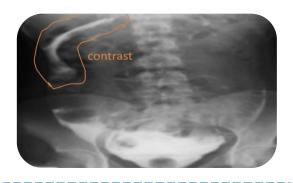

Intraperitoneal bladder rupture contrast in peritoneum

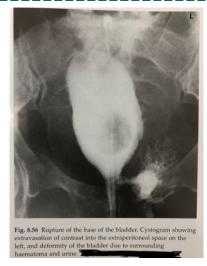

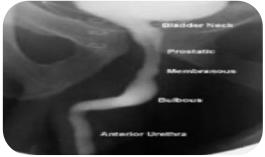

Normal retrograde urethrogram

Summary

Renal calculi

- The diagnosis of renal calculi is often made clinically, common symptoms of renal calculi include: sudden onset of flank pain radiating to the ipsilateral groin and sometimes associated with hematuria, nausea and vomiting.
- The diagnosis of renal calculi is confirmed and evaluated using various imaging techniques (KUB, CT, US)
- Renal calculi can be radiopaque (visible on x-ray and CT) or radiolucent (invisible)

Infections

- Acute pyelonephritis: Mainly due to an ascending bacterial infection (eg. E.coli, enterococcus and proteus), Individuals are usually presented with fever, loin pain, nausea and vomiting, on CT with contrast a wedge shaped hypoperfused lesion is seen in acute pyelonephritis.
- Cystitis: Infection of the urinary bladder, symptoms include fever, suprapubic pain and polyuria, More common in females, The wall of urinary bladder is thick and regular on CT and US
- Urosepsis: sepsis due to UTI, Renal US is performed to rule out renal obstruction or renal/perirenal abscess.

Renal masses

Most solitary renal masses are either malignant tumor or simple cyst (benign), US and CT characterise >90% of renal masses >1.5cm (biopsy is rarely warranted), US will determine if the lesion is cystic or solid. If solid, CT with IV contrast can characterise the mass in greater detail.

- Renal cysts
- There are two types of renal cysts
 - o Simple cyst: Spherical, anechogenic, no
 - thickening wall, regular wall
 - Complicated cyst: Echogenic, thick wall +/- calcification in the wall
- Renal Adenocarcinoma
 - 90% of all renal malignancies, Exophytic renal mass with cystic content and irregular wall, Treatment: radical or partial nephrectomy
- Renal Angiomyolipoma
 - Benign hamartomatous tumor composed of fat, smooth muscle and vessels, Usually asymptomatic, Detected by CT.
- Transitional cell carcinoma
 - Most common malignancy of ureter and bladder, Usually seen as filling defect, CT for staging and surgical planning, Treatment: Radical nephrectomy.

Acute and chronic renal failure

Acute	Kidney is enlarged in size	Oedematous	Obstruction	
Chronic	Kidney is small in size	No darkness in the cortex	Bright echo pattern	cysts can be seen

GU trauma

- Unstable: Surgery or angiography
- Stable: CT with contrast to grade the trauma

quiz

1- Young adult presented with right flank pain and blood in urine

. Ultrasound exam was performed.

Which of the following is most likely the diagnosis:

- a. Bladder calculi
- b. normal US
- c. Hydronephrosis
- d. renal cyst

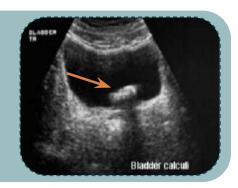

2- 60 years old male presented to the emergency with gross hematuria CT was done which of the following is correct:

- a. TTC
- b. Renal stone
- c. Pyelonephritis
- d. Normal CT

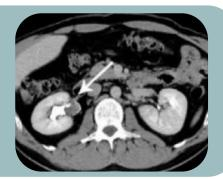

3-which level of creatinine is contraindicated to give IV contrast in renal failure patient?

- a. >200 mmol/dl
- b. 133 mmol/dl
- c. 150 mmol/dl
- d. 50 mmol/dl

4- Which of the following is a common site of urinary stone obstruction?

- a. Junction of mid-distal ureter
- b. Vesicoureteric junction
- c. Proximal ureter
- d. Mid ureter
- 5- A CT was done to a patient after transurethral resection of bladder tumor and the CT shows:
 - a. Renal injury
 - b. Bladder injury
 - c. TCC
 - d. Renal mass

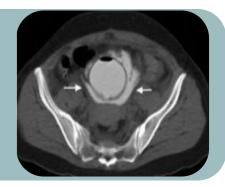

6- A 43 years old Pakistani gentleman came to the ER with a stab wound to the right kidney. A CT was performed. What's most likely the diagnosis

- a. Grade 1-2 injury
- b. Renal calculi
- c. Grade 4 injury
- d. Normal CT

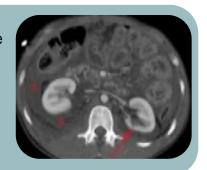

Answe 1) A 2) A 3) A 4) B 5) B 6) A