# Spontaneous lung pneumatocele in an adult with community-acquired pneumonia Jyoti Bajpai, Surya Kant, Ajay Kumar Verma, Darshan Kumar Bajaj

Department of Respiratory Medicine, King George's Medical University, Lucknow, India

Correspondence to Surya Kant, FCCP (USA), MNAMS, FIMSA, FNCCP, FIAB, FCAI, Department of Respiratory Medicine, King George's Medical University, Lucknow, Uttar Pradesh, 226003, India; Mob: 9415016858; Office: 05222255167; e-mail: skantpulmed@gmail.com

Received 15 February 2017 Accepted 13 March 2017

Introduction

The Egyptian Journal of Internal Medicine 2017, 29:141–143

Pulmonary pneumatoceles are thin-walled, air-filled cystic lesions occurring in lung parenchyma. They occur as a sequelae to bacterial infections of the lung, especially bronchopneumonia. They are commonly seen in infants and children. In this article, we report a rare case of pneumatoceles in a 40-year-old adult following staphylococcal community-acquired pneumonia.

## Keywords:

community acquired pneumonia, Cyst, pneumatocele, staphylococcus

Egypt J Intern Med 29:141–143 © 2017 The Egyptian Journal of Internal Medicine 1110-7782

Pulmonary pneumatoceles are acquired, thin-walled, air spaces in lung parenchyma [1]. Infection plays the most important role in the pathogenesis of pneumatoceles, but noninfectious causes such as hydrocarbon ingestion, trauma, and positive-pressure ventilation have also been observed [2]. Pneumatoceles are common in infants and young children with pneumonia, but unusual in adults [3]. The most common presentation is multiple, thin-walled, cavitatry cysts; however, a single emphysematous lesion has also been observed. Pneumatocele sequelae are pneumothorax and secondary infection. Seventy percent cases of pneumatocele occur in infants, and *Staphylococcus* spp. is the most common causal agent followed by pneumococcus [4].

# Case summary

A 40-year-old male farmer presented to our emergency department with a 4-week history of fever and cough. His fever was of intermittent type and high grade associated with chills and rigors. His cough was productive and associated with yellowish-colored sputum. The patient also reported breathlessness since the past 7 days and one episode of mild hemoptysis on day of presentation.

General examination was unremarkable except for mild pallor. He was febrile and tachypneic on admission. On chest auscultation, amphoric breath sounds were present. The right interscapular and infrascapular area had coarse crackles in the left hemithorax. Rest of the systemic examination was not significant. His white blood cell count was 14 230/mm<sup>3</sup> (neutrophil, 95%, lymphocyte, 5%) and platelet count 82 000/mm<sup>3</sup>. Routine viral markers for HIV, HCV, and HbsAg were nonreactive. His arterial blood gas analysis was consistent with type 1 respiratory failure. On admission, a chest radiograph (Fig. 1) revealed consolidation in the right upper lobe of the lung with multiple cavities in the right middle lobe and multiple cysts in left middle lung. The differential diagnosis of such a radiograph would be multiple pneumatoceles, bulla, or lung abscess in hemithorax. Our case did not reveal any bowel sounds in the thorax, and moreover it was on right side; therefore, a possibility of bowel herniation was less. In view of the clinical picture, our first diagnosis was staphylococcal pneumonia with multiple pneumatoceles. Sputum examination demonstrated gram-positive cocci in clusters. Intravenous ceftriaxone plus saulbactum and azithromycin were administered for 3 days, but the patient did not respond symptomatically. Therefore, we started treatment with piperacillin tazobactam and vancomycin for the next 14 days. The patient improved with antibiotics and intravenous fluids. After 2 weeks of therapy, his chest radiography (Fig. 2) showed radiological improvement.

# Discussion

Pneumatoceles mostly occur in 61% of cases of staphylococcal pneumonia. The most important mechanism behind the formation of pneumatoceles is perforation of an abscess into the bronchial wall, thus allowing air to enter the abscess cavity. A check-valve mechanism due to obstruction by inflammation and edema creates tension produced by the trapped air. Pneumatoceles usually appear within the first week of pneumonia, and disappear by an average of 6 weeks.

This is an open access article distributed under the terms of the Creative Commons Attribution-NonCommercial-ShareAlike 3.0 License, which allows others to remix, tweak, and build upon the work noncommercially, as long as the author is credited and the new creations are licensed under the identical terms.



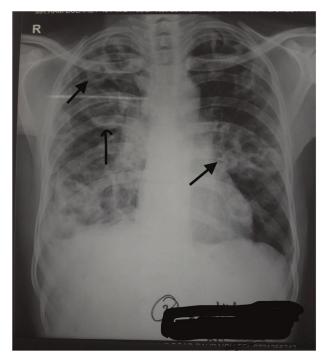

Chest Xray PA view showing fully developed Pneumatocele in both lung. (black arrow)

#### Figure 2

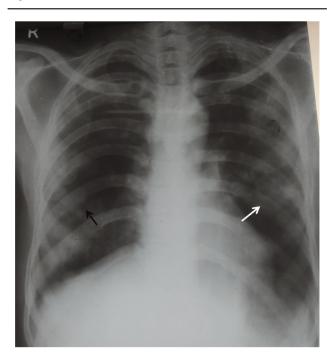

Chest X-ray PA view after two week of therapy demonstrating resolved air filled cyst suggestive of Pneumatocele (white arrow)

Surgical intervention only when is necessary pneumatoceles grow large enough to cause cardiorespiratory distress by compression or by rupture into the pleural space. Staphylococcal pneumonia with pneumatoceles is common in children but uncommon in adults.

The initial event in the formation of pneumatocele is inflammation and narrowing of the bronchus, leading to the formation of an endobronchial ball valve that leads to distal dilatation of the bronchi and alveoli. The obstruction is believed to be caused by inflammatory exudates within the airway lumen or wall, allowing air to enter the cystic space but not to leave it. Pulmonary pneumatoceles are formed initially by drainage of necrotic lung parenchyma and subsequent enlargement of the pneumatocele caused by check-valve bronchiolar obstruction, which is due to either pressure from the adjacent pneumatocele or intraluminal inflammatory exudates. They can be single but are more often multiple, thin-walled, air-filled, cyst-like cavities or 'ring shadows' greater than 1 cm in diameter with walls less than 4 mm and of uniform thickness [5]. The majority of pneumatoceles are due to pneumonia, and the most common agents are Staphylococcus aureus (most common), Streptococcus pneumonia, Haemophilus influenza, Escherichia coli, group A streptococci, Klebsiella pneumonia, and adenovirus. In addition to infection, they are also seen in trauma, positivepressure ventilation, especially in preterm neonates, and hydrocarbon ingestion.

Pulmonary pneumatoceles resolve spontaneously within antibiotics is the first-line therapy. Invasive approaches should only be reserved for patients who develop complications. The clinical course of our patient improved gradually with antibiotic treatment. Physiological immune response of circulating leukocytes to various stressful events is often characterized by an increase in neutrophil counts and a decline in lymphocyte counts [6]. In this case, neutrophilia with relative lymphopenia could be a marker of bacteremia.

## Acknowledgements

We thank Dr A. K. Pradhan, DM Assistant Professor, Department of Cardiology, King George's Medical University, Lucknow, India for persistent support and motivation.

# Financial support and sponsorship Nil.

# **Conflicts of interest**

There are no conflicts of interest.

#### References

- 1 McGarry T, Giosa R, Rohman M, Huang CT. Pneumatocele formation in adult pneumonia. Chest 1987; 92:717–720.
- 2 Van Hoorebeke E, Jorens PG, Wojciechowski M, Salgado R, Desager K, Van Schil P, et al. An unusual case of traumatic pneumatocele in a nine-yearold girl: a bronchial tear with clear bronchial laceration. Pediatr Pulmonol 2009; 44:826–828.

- 3 Oviawe O, Ogundipe O Pneumatoceles associated with pneumonia: incidence and clinical course in Nigerian children. Trop Geogr Med 1985; 37: 264–269.
- 4 Colling J, Allaouchiche B, Floccard B, Pilleul F, Monneuse O, Tissot E. Pneumatocele formation in adult *Escherichia coli* pneumonia revealed by pneumothorax. J Infect 2005; 51:109–111.
- 5 Armstrong P. Basic patterns in lung diseases. In: Armstrong P, Wilson AG, Dee P, Hansell DM, editors. Imaging of diseases of the chest. 3rd ed. Spain: Mosby; 2000. p. 115.
- 6 Wyllie DH, Bowler IC, Peto TE. Relation between lymphopenia and bacteraemia in UK adults with medical emergencies. J Clin Pathol 2004; 57:950–955.