# Crayfish Notebooking Pages



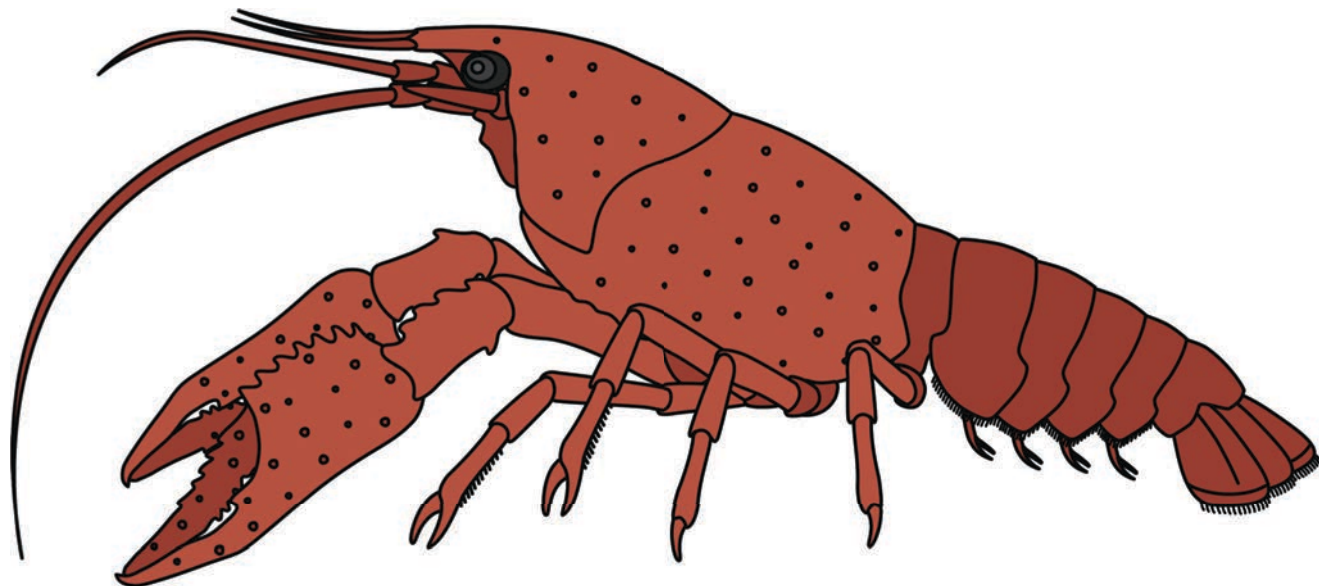

© 2019 Stacey Jones at Simple Living. Creative Learning

[PINTEREST](#) | [WEBSITE](#) | [FACEBOOK](#)

All rights reserved. No part of this book may be reproduced, stored or transmitted in any form by any means without prior permission of the publisher.

This workbook is licensed for personal/family use only.

YOU MAY:

- Use these files for personal use only.
- Use in your personal classroom
- Download the files to your personal computer.
- Print as many copies as you would like to use for your personal use.
- Direct other to our website: <https://simplelivingcreativelearning.com>

YOU MAY NOT:

- Edit any of these printables.
- Share the files with anyone else.
- Store or sell them on any website.
- Claim them as your own.
- Print and sell or distribute them to others

Graphics and Font:



# Crayfish



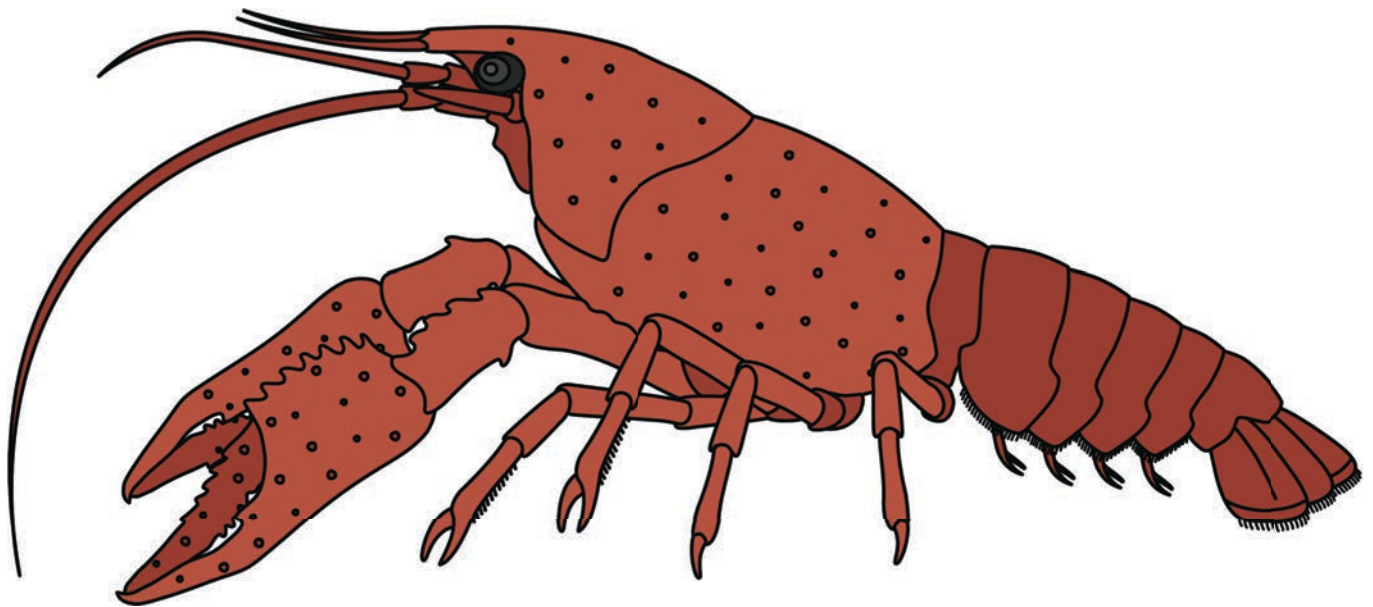

# The Anatomy of a Crayfish



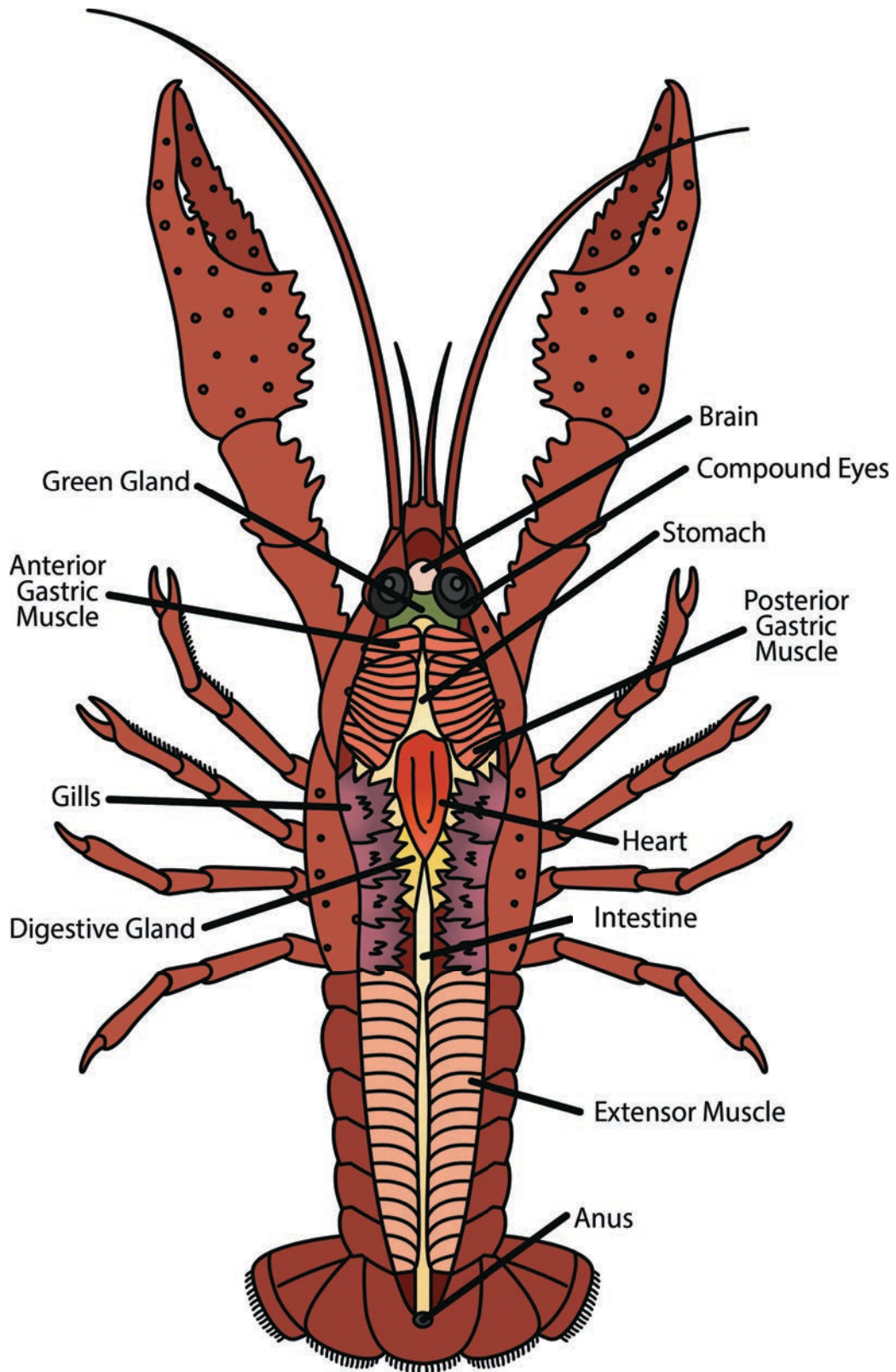

# The Anatomy of a Crayfish



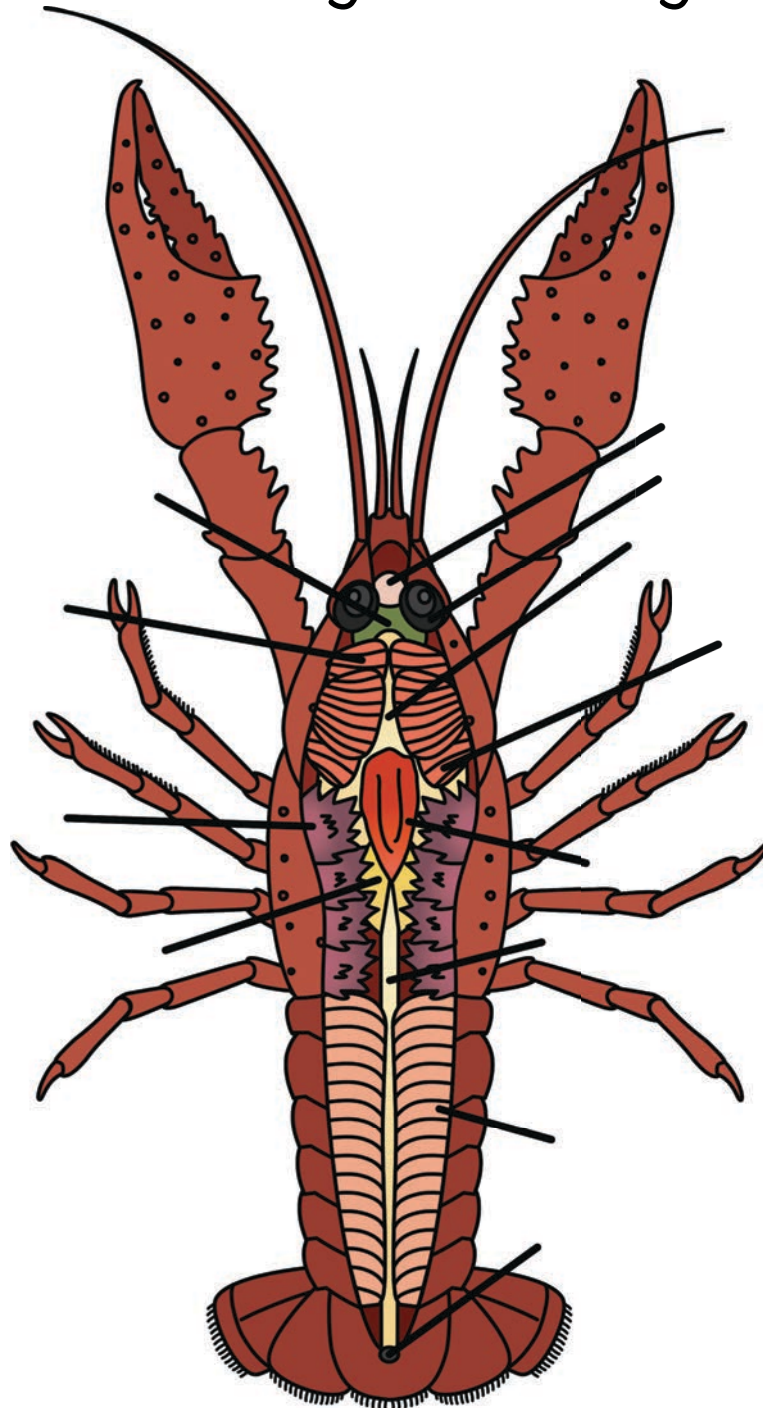

green gland

anterior gastric muscle

brain

compound eyes

stomach

gills

digestive gland

anus

extensor muscle

intestine

heart

posterior gastric  
muscle



# The Anatomy of a Crayfish



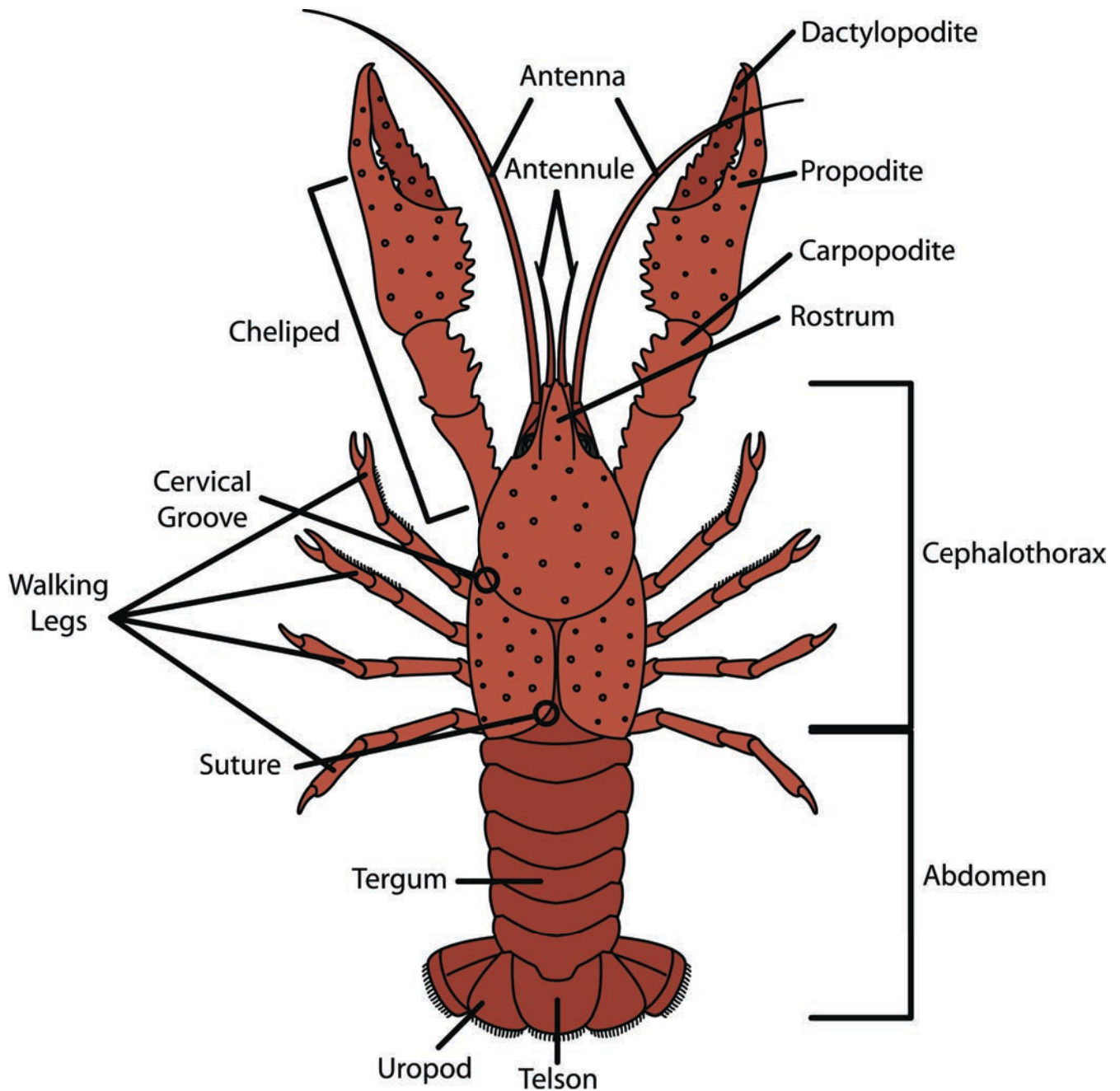

# The Anatomy of a Crayfish



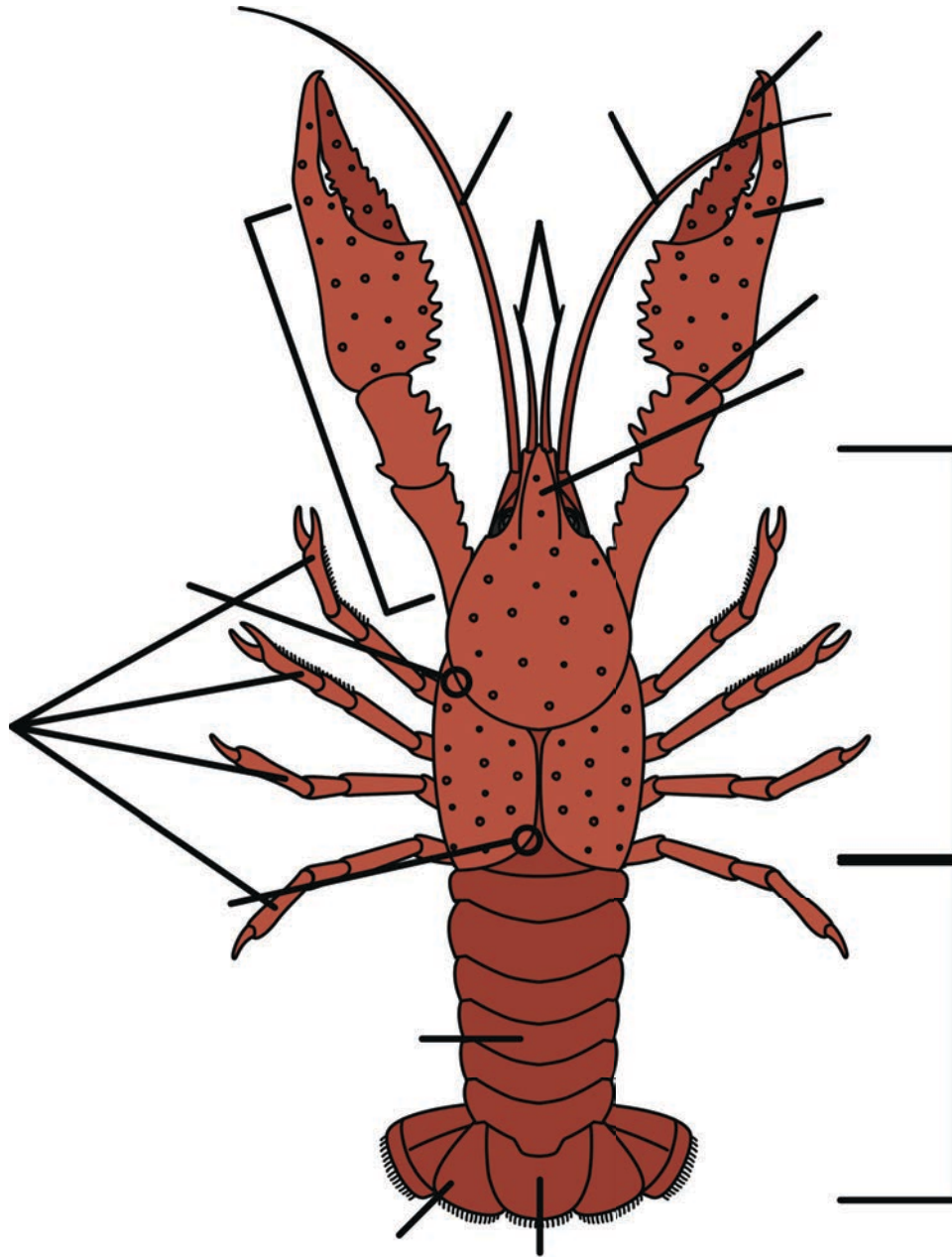

cheliped

cervical  
groove

walking legs

suture

telson

dactylopodite

propodite

carpopodite

tergum

antenna

rostrum

cephalothorax

abdomen

uropod

antennule

# The Anatomy of a Crayfish





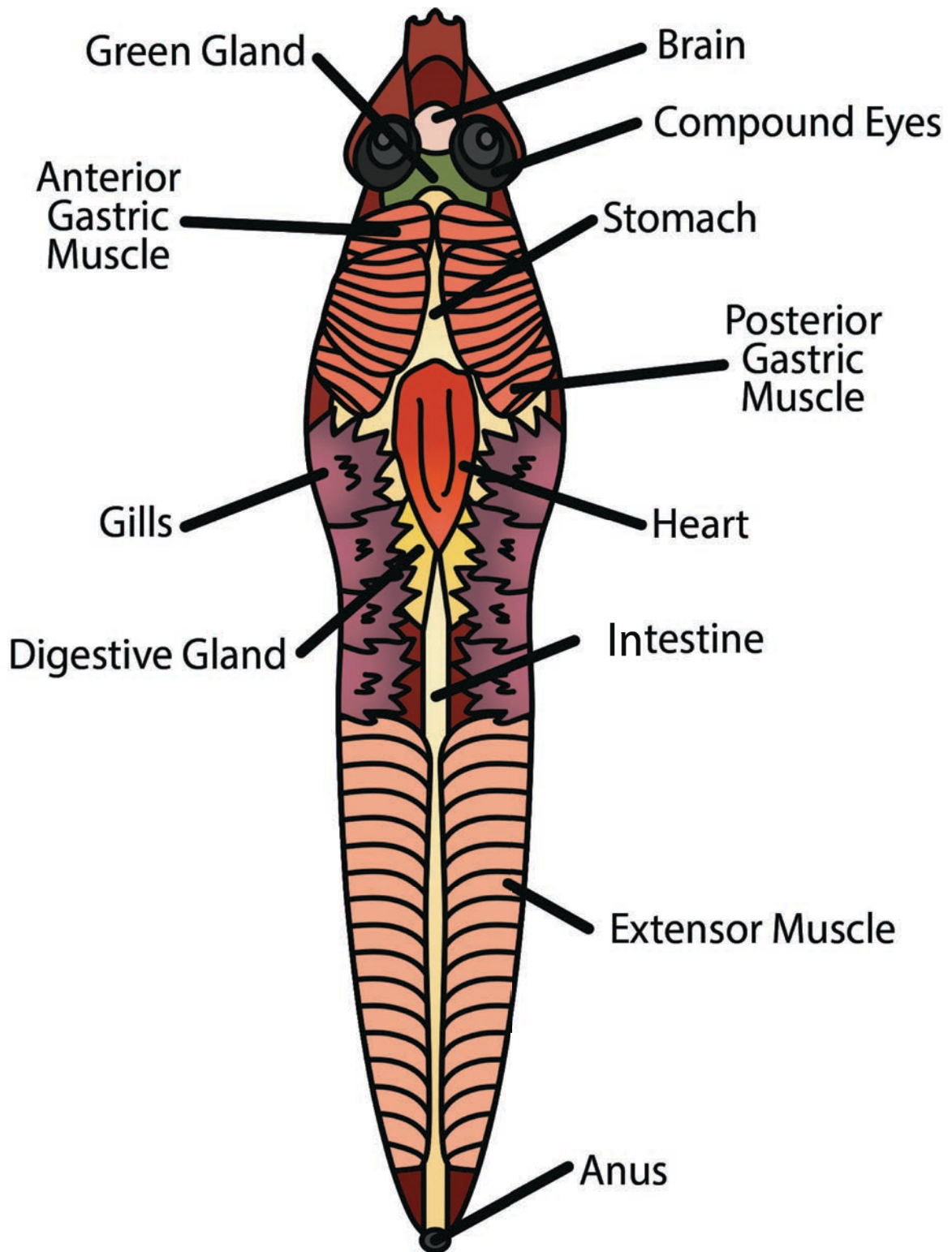

# The Anatomy of a Crayfish



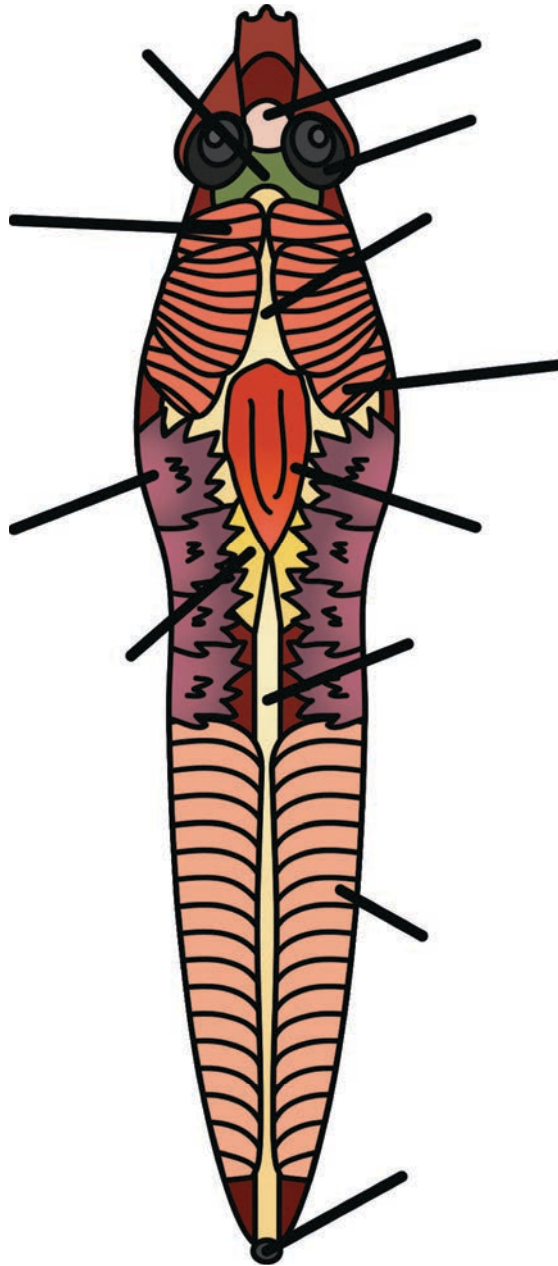

green glad

brain

compound  
eyes

stomach

posterior  
gastric muscle

gills

heart

intestine

extensor  
muscle

anus

digestive  
gland

anterior  
gastric muscle

# The Anatomy of a Crayfish



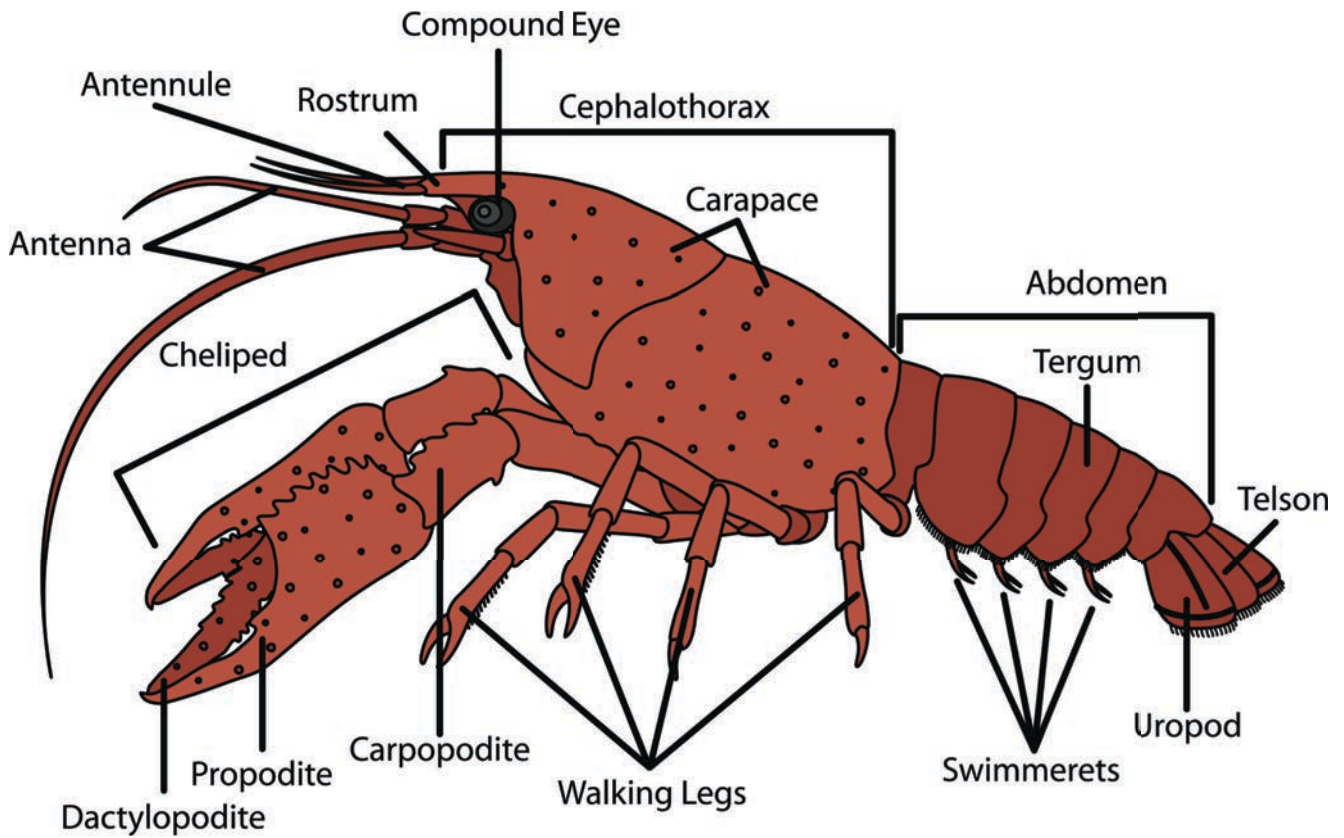

# The Anatomy of a Crayfish



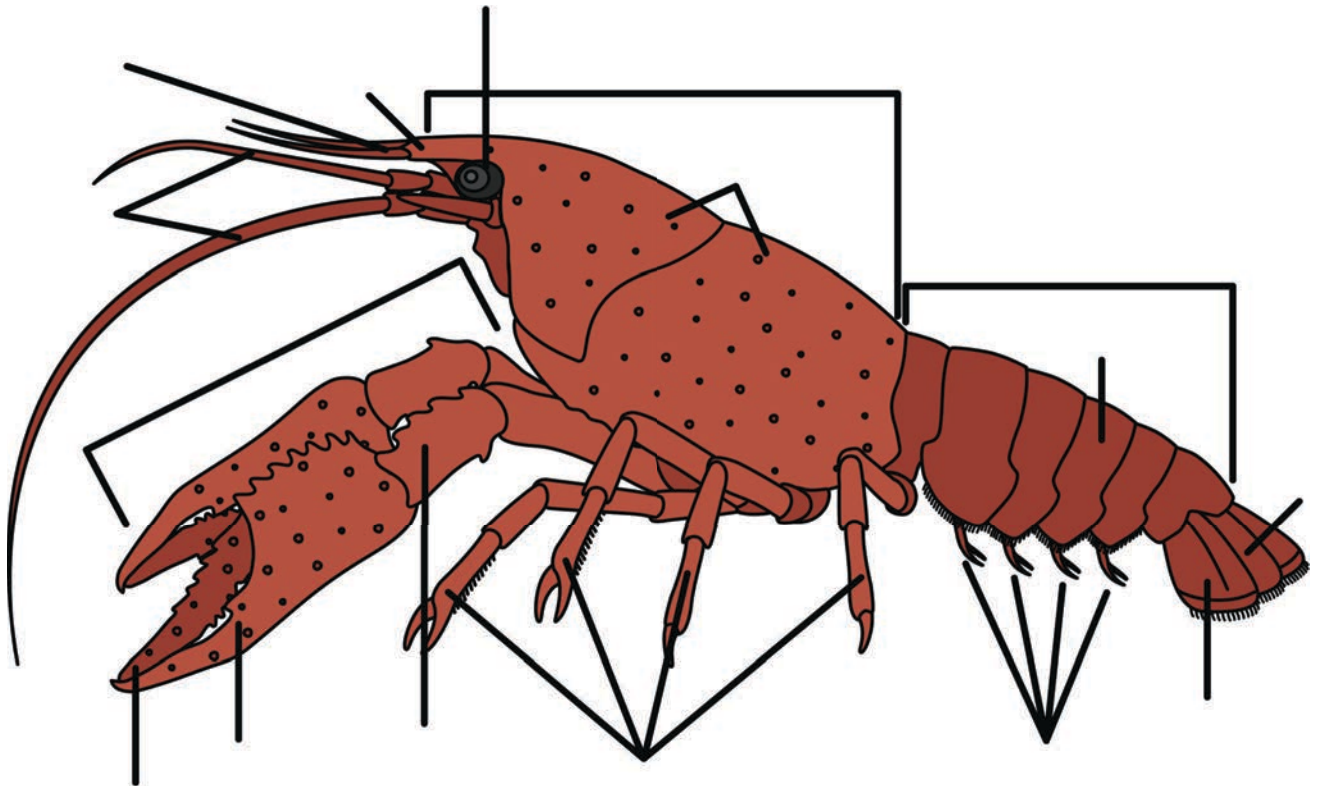

antennule

rostrum

compound  
eye

cephalothorax

carapace

antenna

cheliped

abdomen

tergum

telson

dactylopodite

propodite

carpopodite

walking legs

swimmerets

uropod

# The Anatomy of a Crayfish





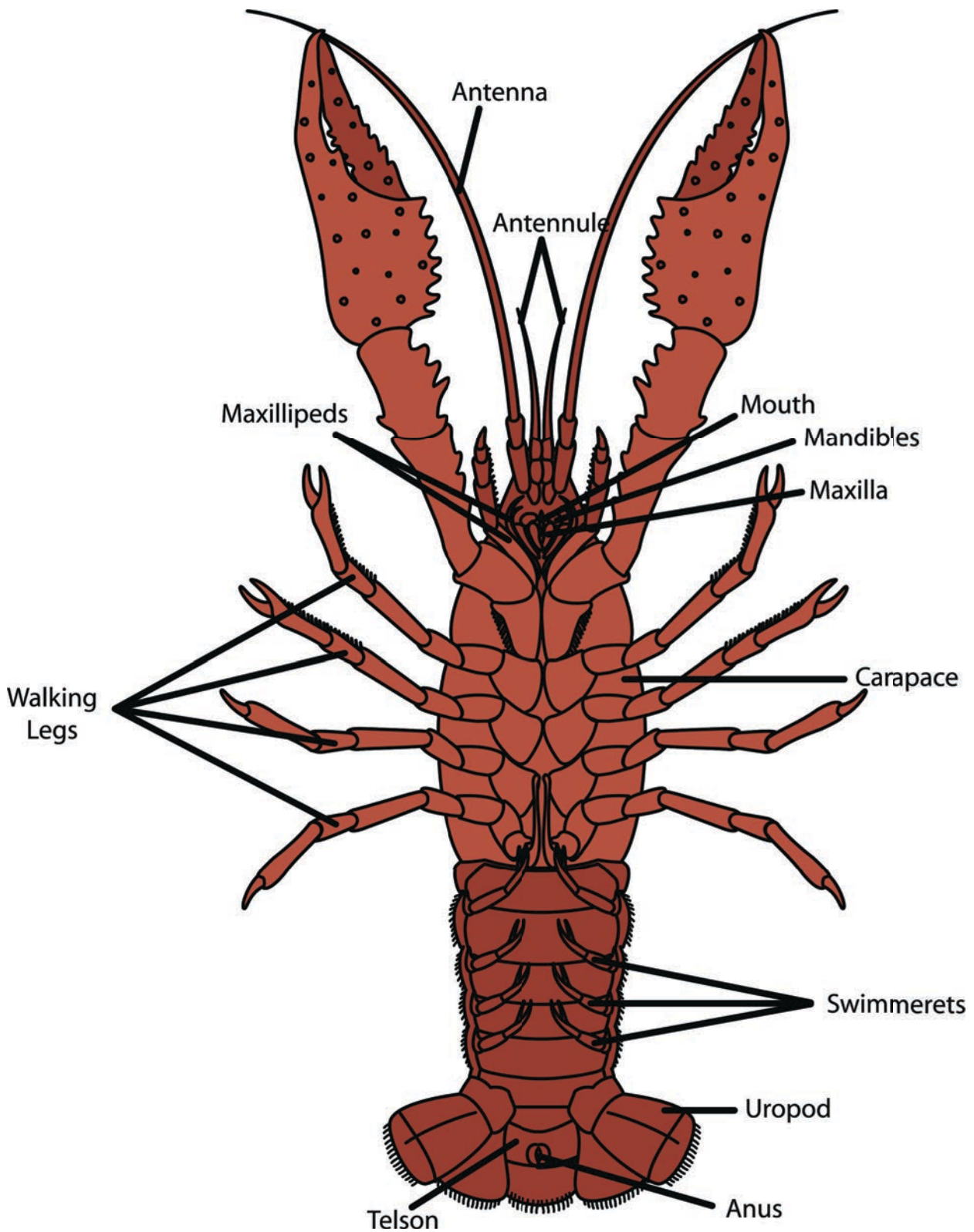

# The Anatomy of a Crayfish



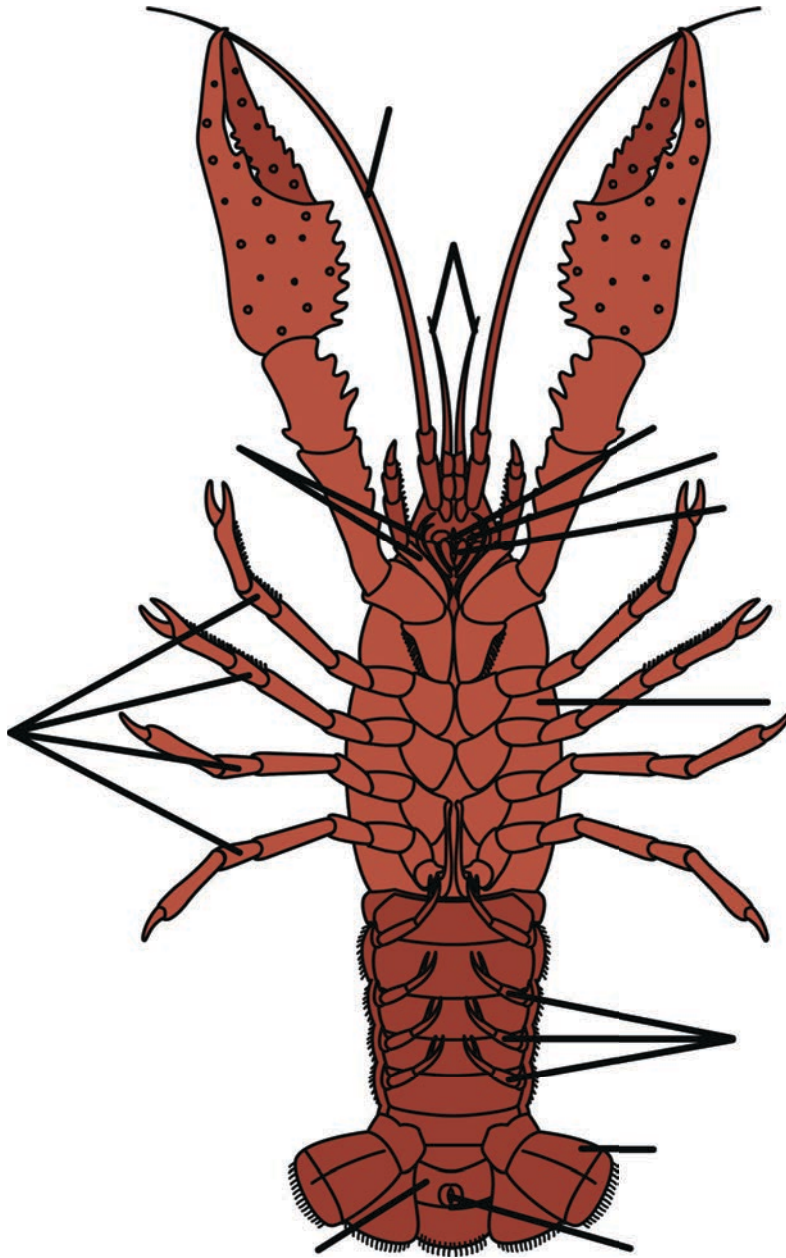

antennule

maxillipeds

mouth

mandibles

maxilla

antenna

walking legs

carapace

swimmerets

uropod

anus

telson











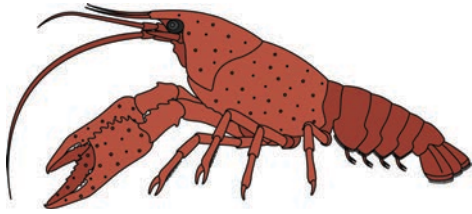

# Anatomy of a Crayfish

Green Gland

Brain

Compound Eyes

Stomach



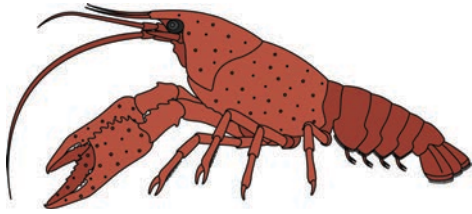

# Anatomy of a Crayfish

Posterior Gastric Muscle

Heart

Intestine

Extensor Muscle





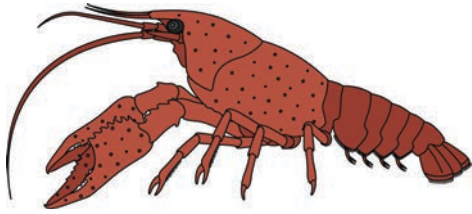

# Anatomy of a Crayfish

Anterior Gastric Muscle

Gills

Digestive Glands

Anus



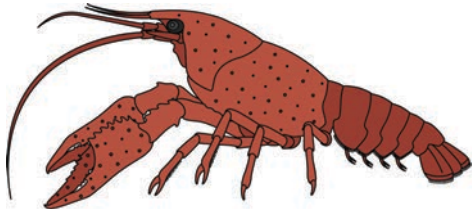

# Anatomy of a Crayfish

Antenna

Antennule

Dactylopodite

Propodite



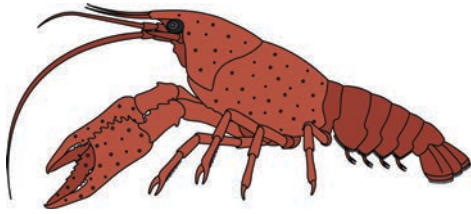

# Anatomy of a Crayfish

Carpopodite

Rostrum

Cephalothorax

Abdomen





# Anatomy of a Crayfish

Cheliped

Cervical Groove

Suture

Tergum





# Anatomy of a Crayfish

Walking Legs

Uropod

Telson

Swimmerets







# Anatomy of a Crayfish

Carapace

Maxillipeds

Mouth

Mandibles



# Anatomy of a Crayfish

Maxilla



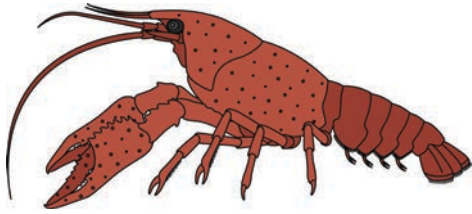

# Anatomy of a Crayfish



# Crayfish Anatomy

---

---

---

---

---

---

---

---

---

---

---

---



---

---

---

---

---

---

---

---

---

---

---





---

---

---

---

---

---

---

---

---

---

---

---

---



---

---

---

---

---

---

---

---

---

---

---

---

# Crayfish Notebooking Pages

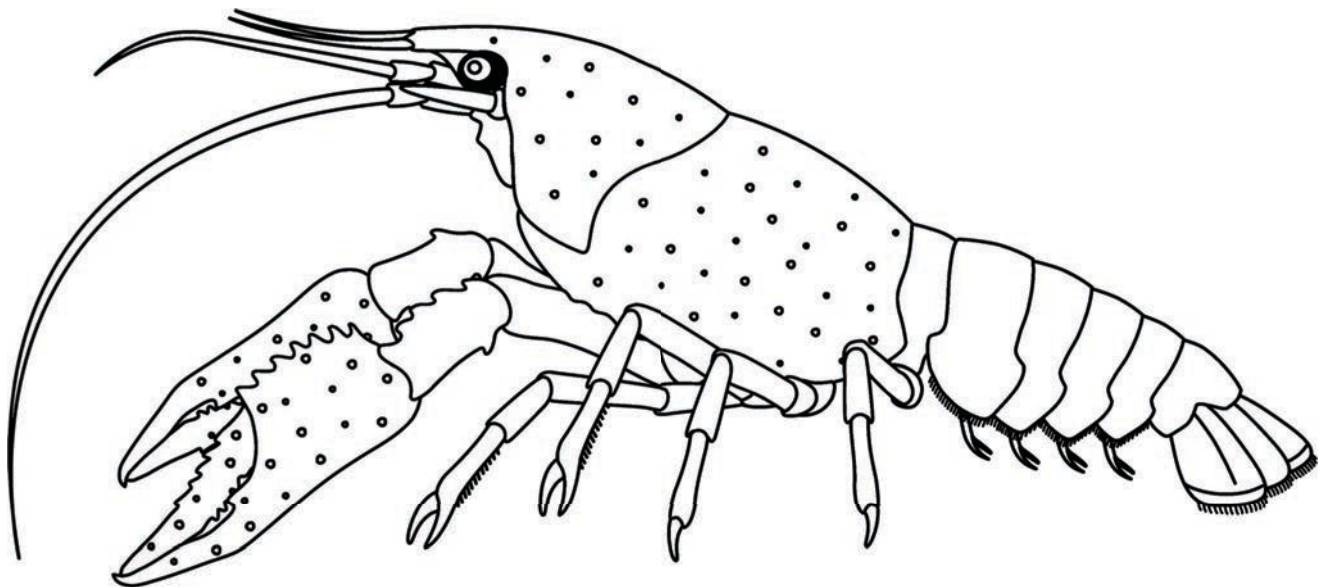

# Crayfish

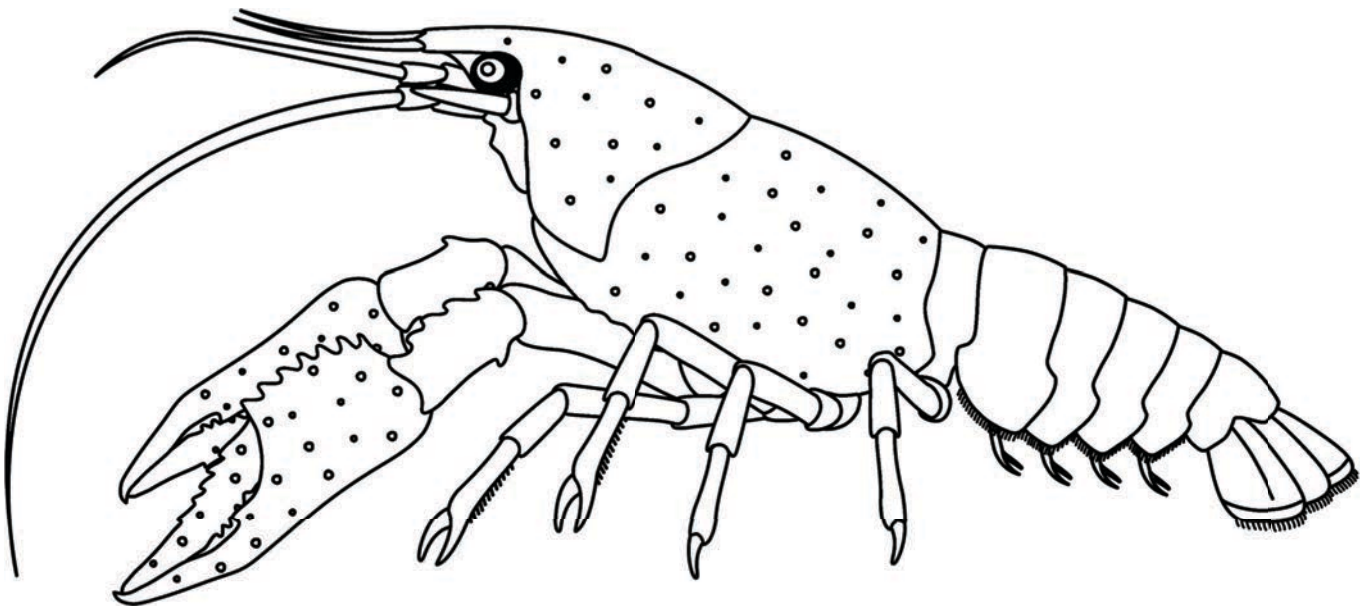

# The Anatomy of a Crayfish

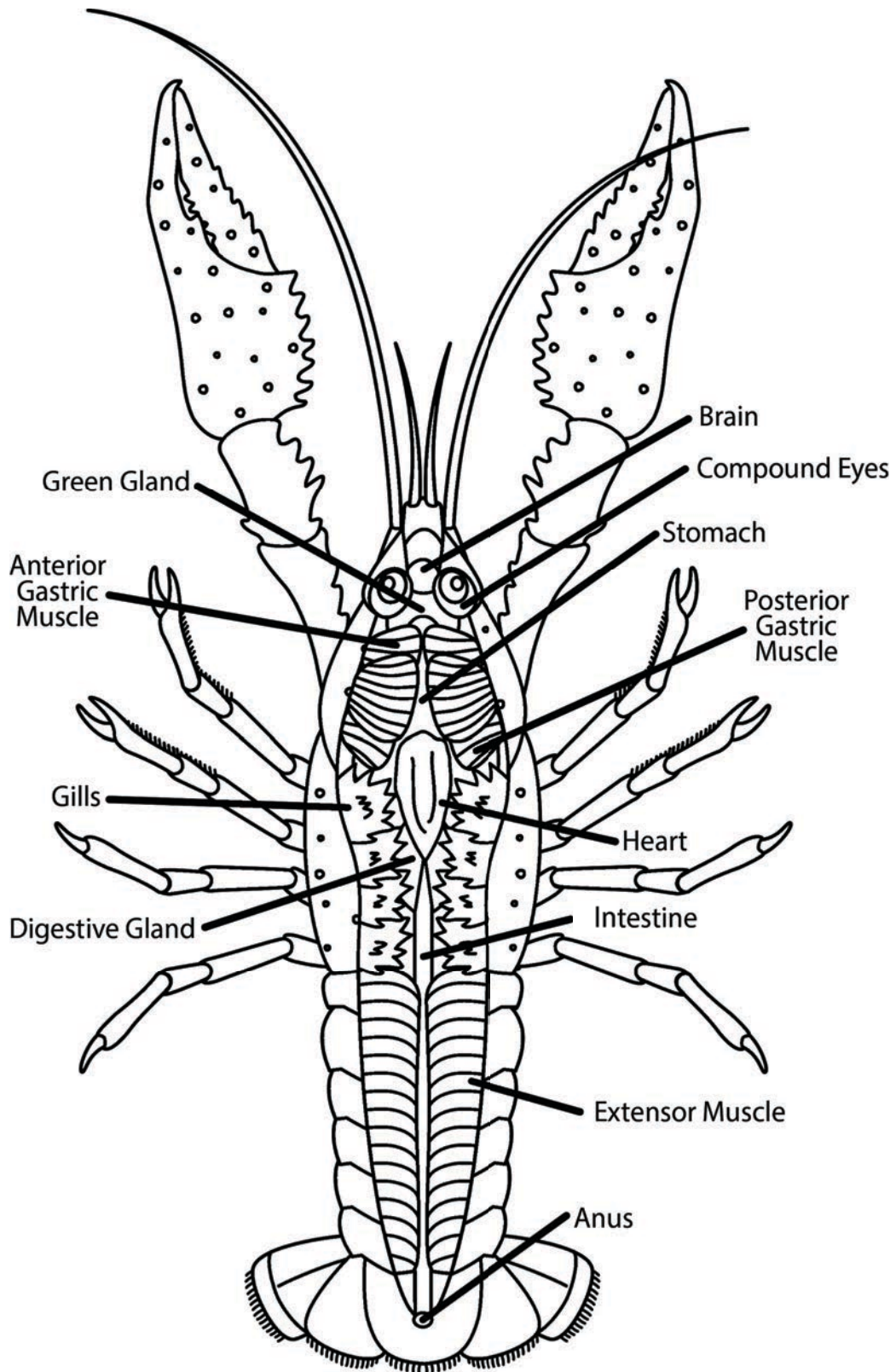

# The Anatomy of a Crayfish

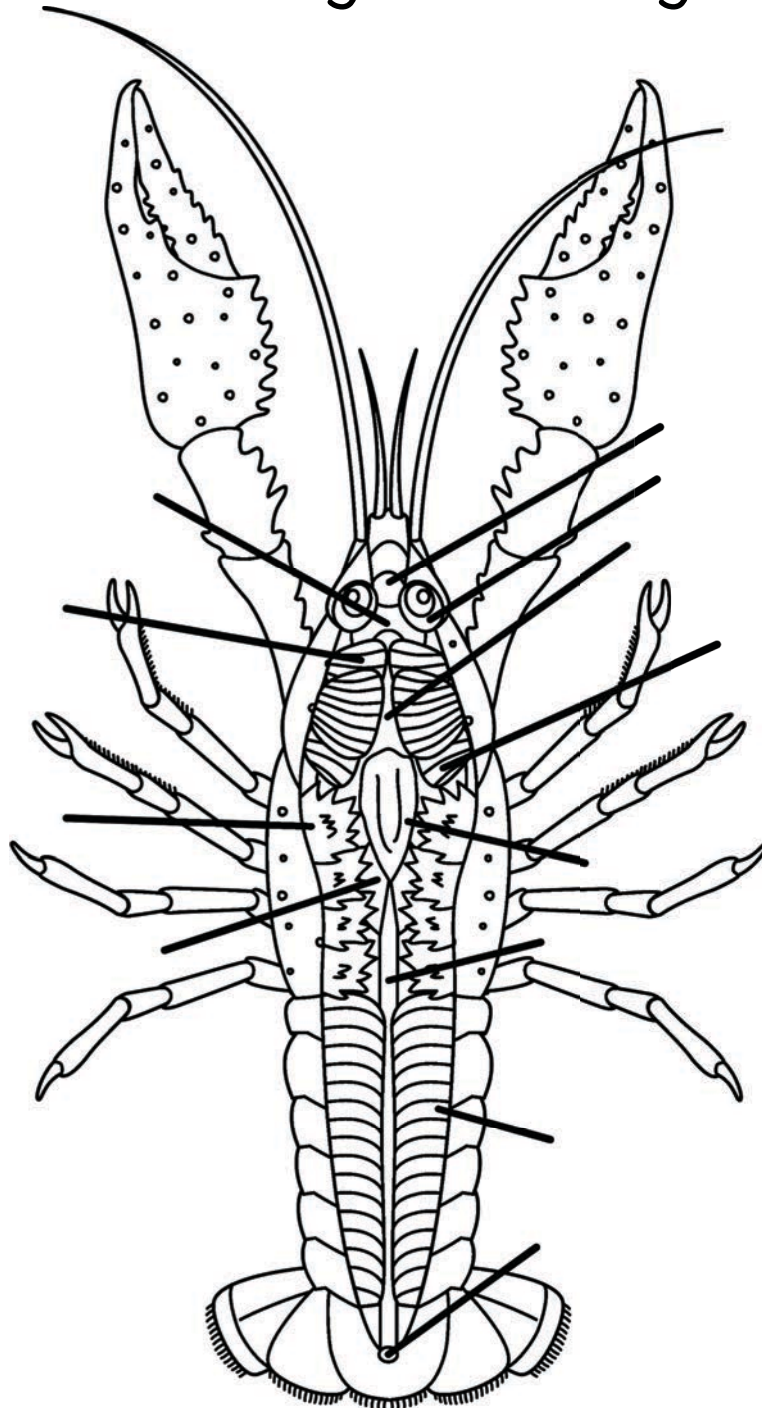

- |             |                          |       |                 |           |
|-------------|--------------------------|-------|-----------------|-----------|
| green gland | anterior gastric muscle  | brain | compound eyes   | stomach   |
| gills       | digestive gland          | anus  | extensor muscle | intestine |
| heart       | posterior gastric muscle |       |                 |           |

# The Anatomy of a Crayfish



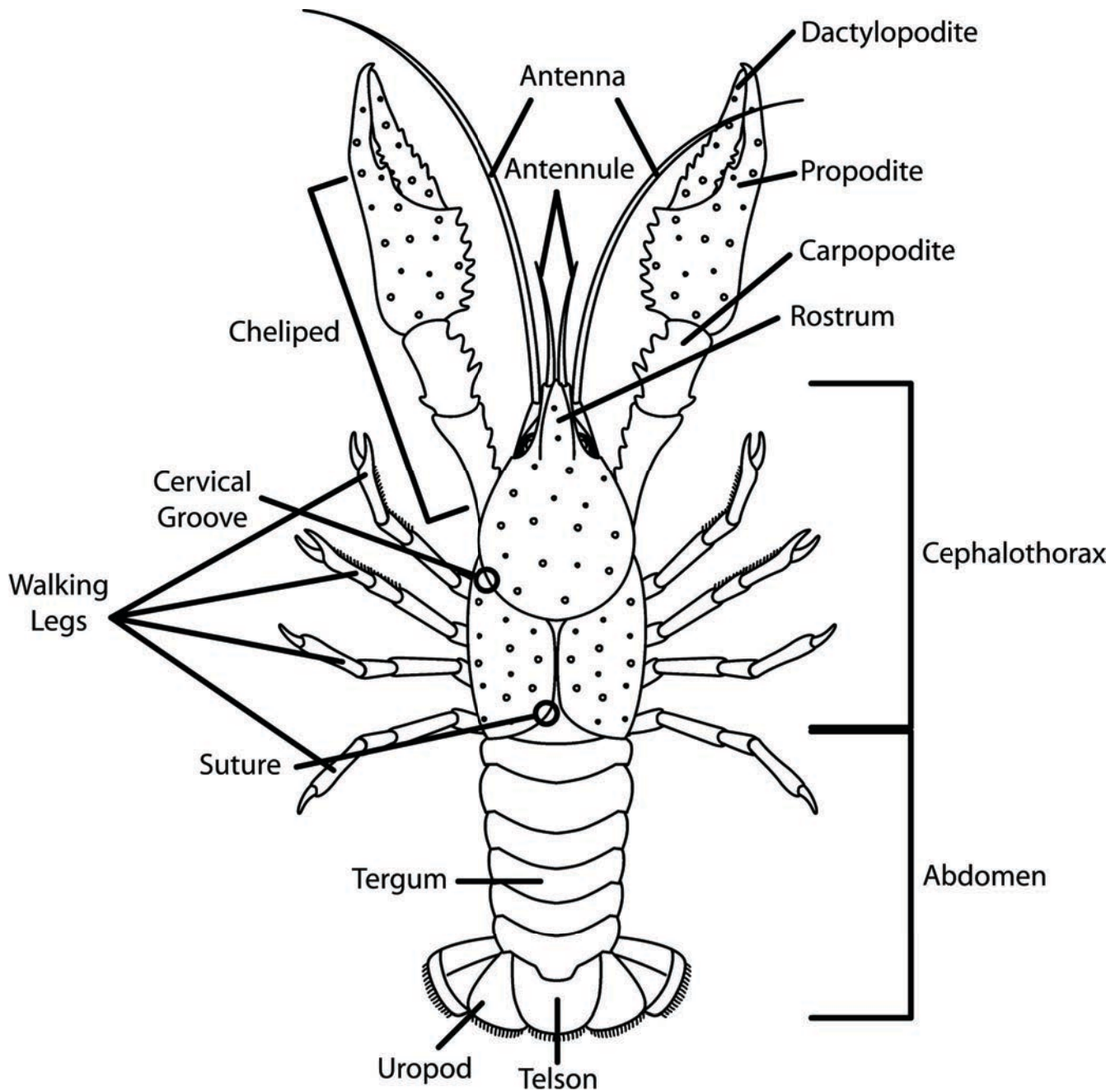

# The Anatomy of a Crayfish



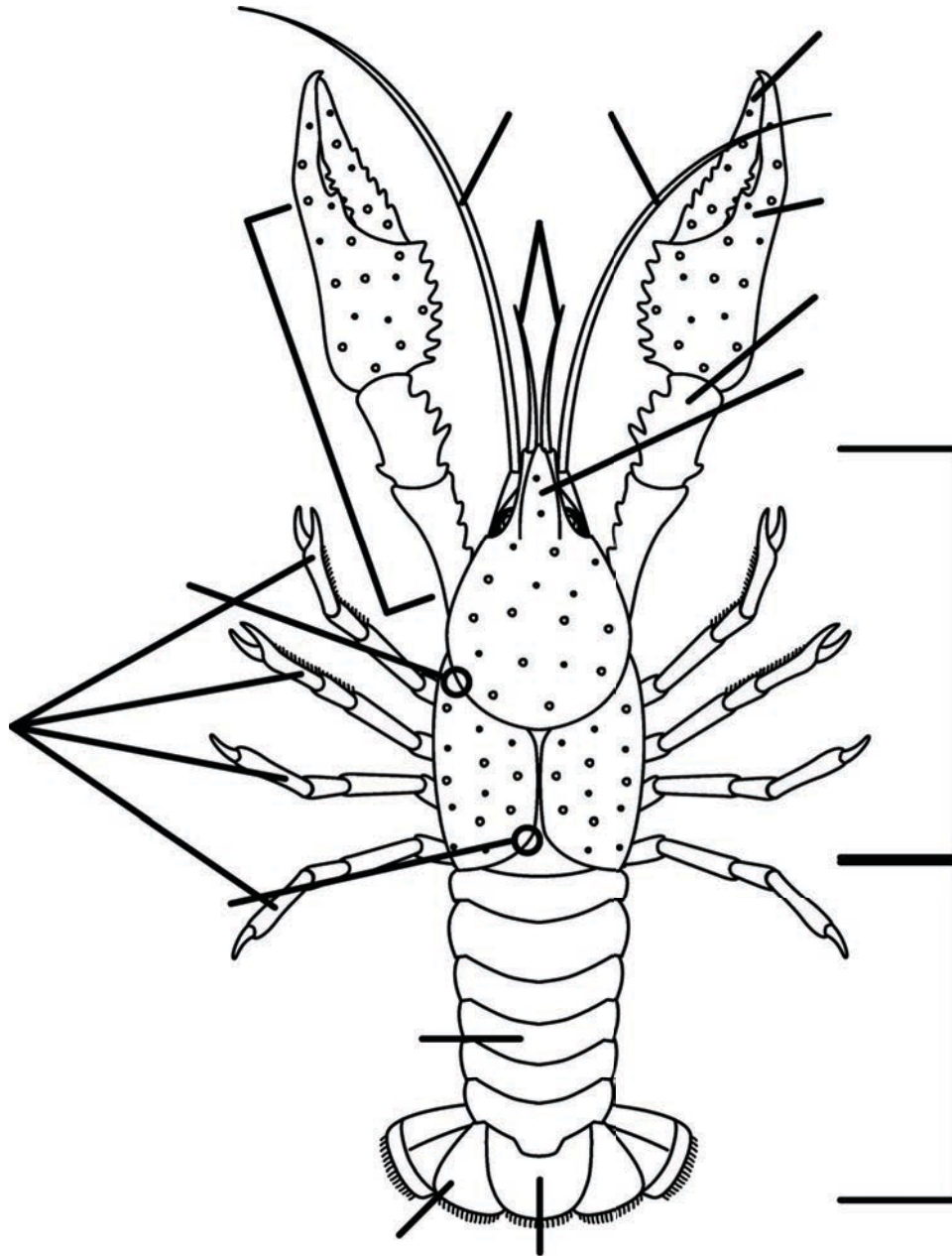

cheliped

cervical  
groove

walking legs

suture

telson

dactylopodite

propodite

carpopodite

tergum

antenna

rostrum

cephalothorax

abdomen

uropod

antennule



# The Anatomy of a Crayfish



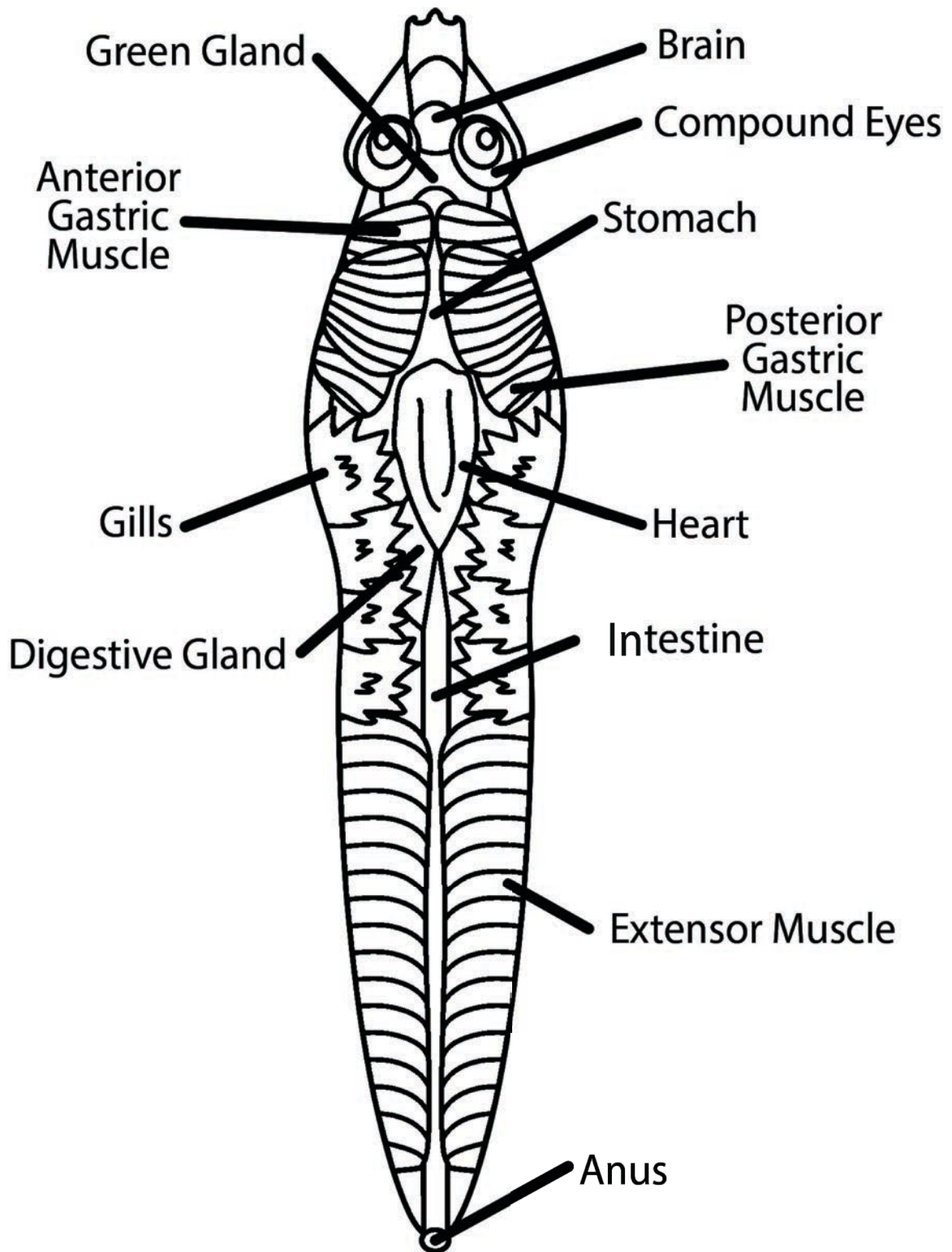

# The Anatomy of a Crayfish



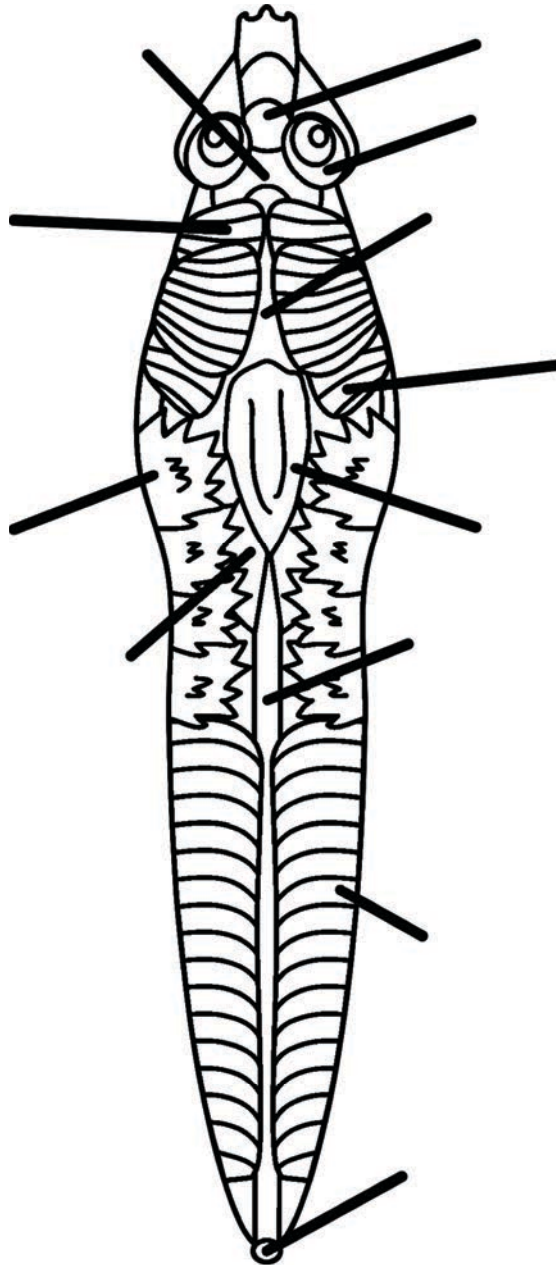

green glad

brain

compound  
eyes

stomach

posterior  
gastric muscle

gills

heart

intestine

extensor  
muscle

anus

digestive  
gland

anterior  
gastric muscle

# The Anatomy of a Crayfish



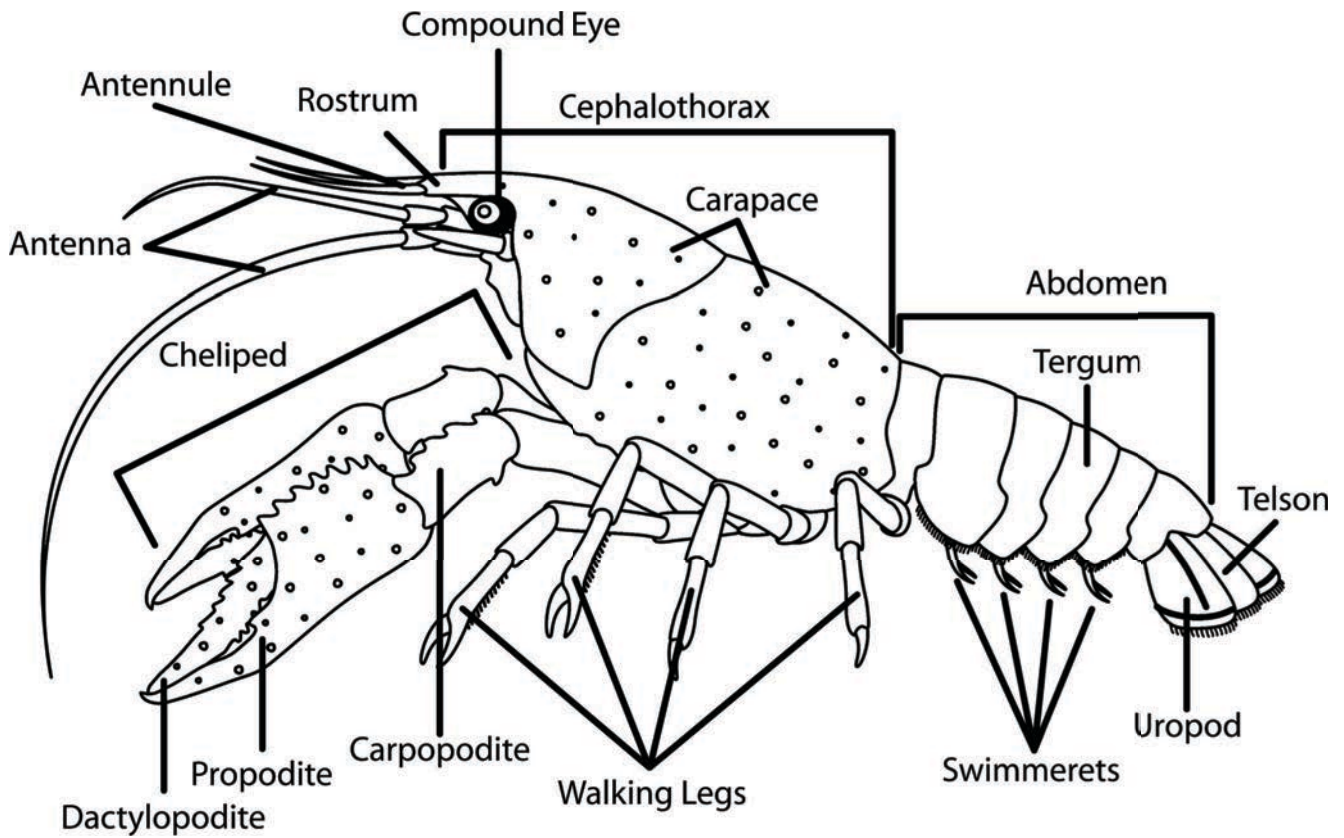

# The Anatomy of a Crayfish



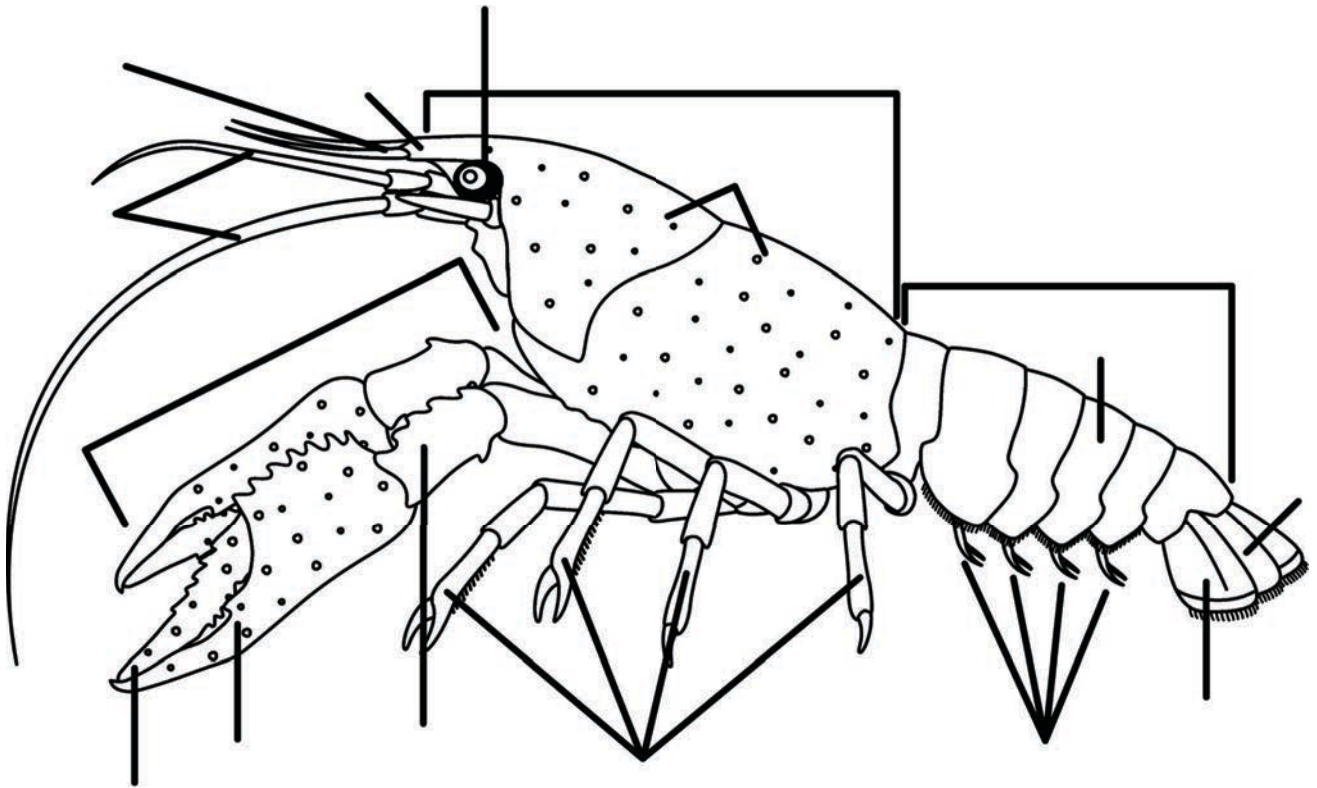

antennule

rostrum

compound  
eye

cephalothorax

carapace

antenna

cheliped

abdomen

tergum

telson

dactylopodite

propodite

carpopodite

walking legs

swimmerets

uropod



# The Anatomy of a Crayfish



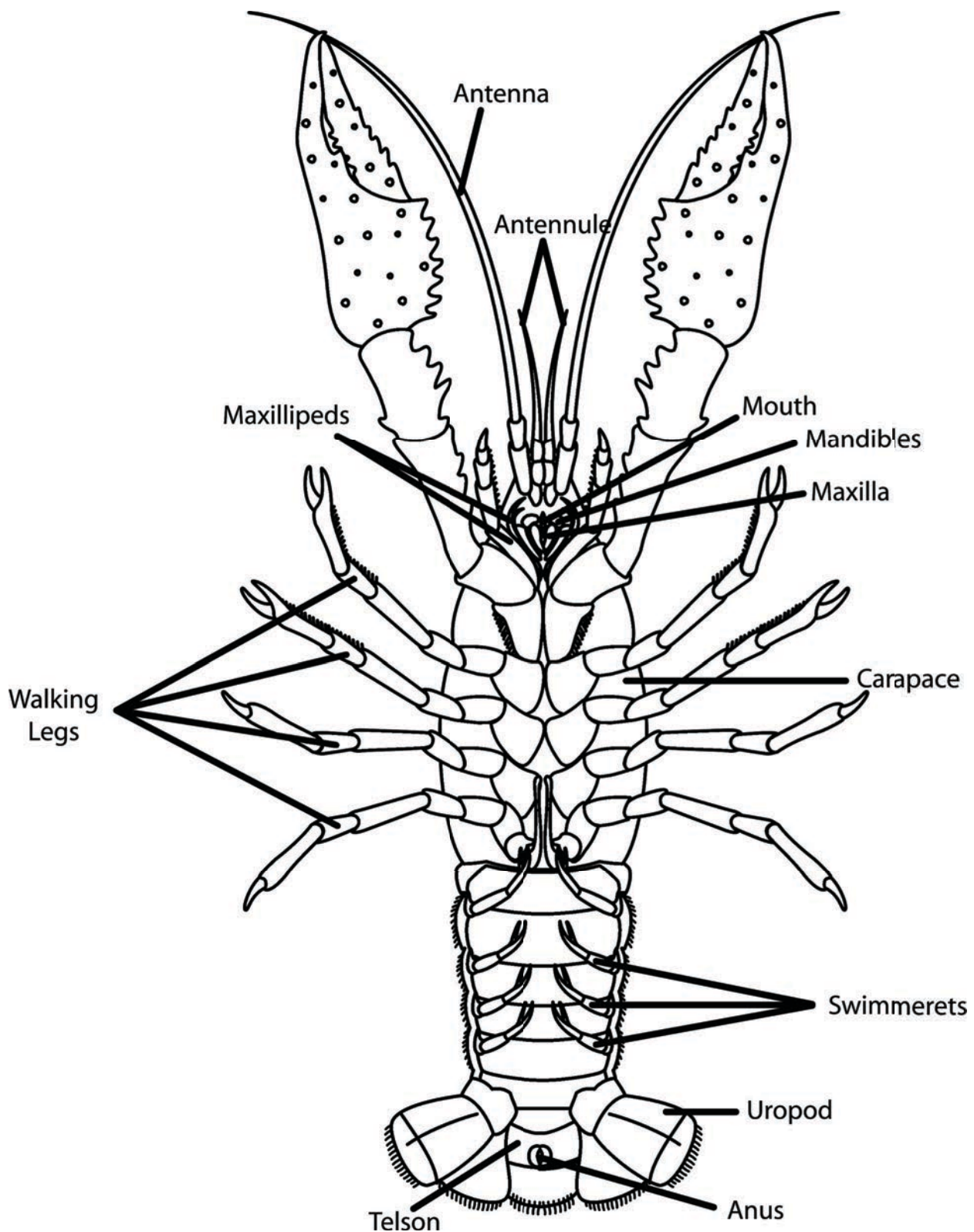

# The Anatomy of a Crayfish



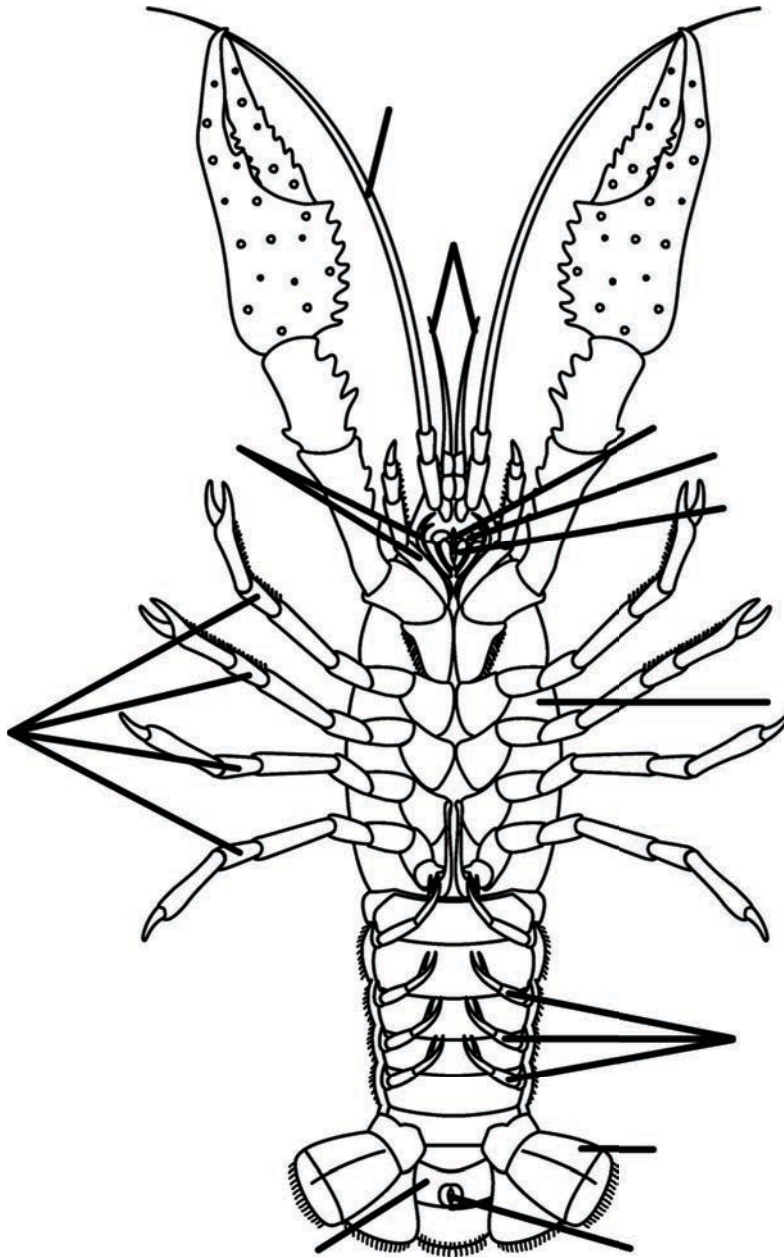

antennule

maxillipeds

mouth

mandibles

maxilla

antenna

walking legs

carapace

swimmerets

uropod

anus

telson



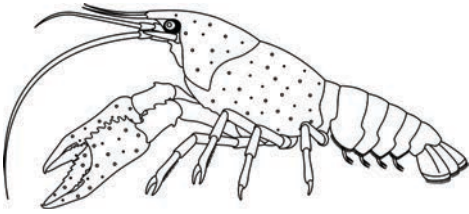

# Crayfish



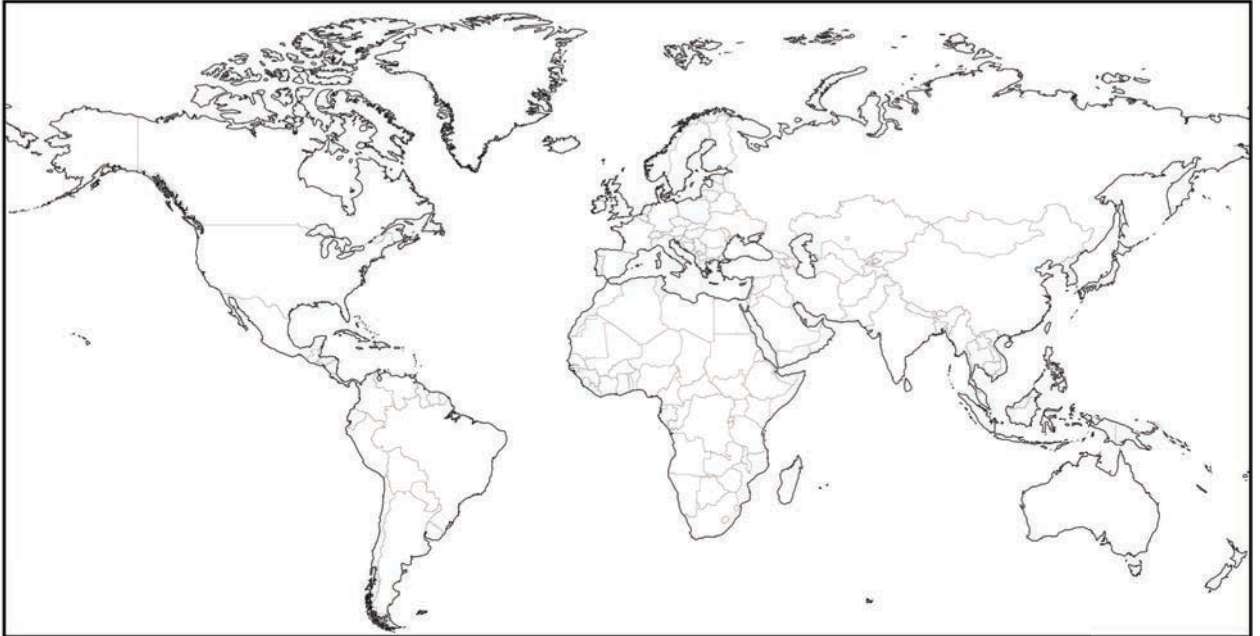

---

---

---

---

---

---

---

---

---

---

---



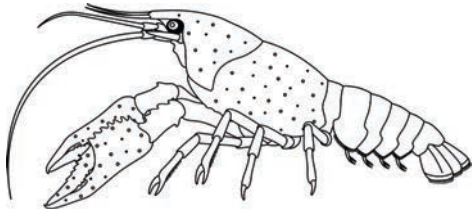

# Crayfish

Order: \_\_\_\_\_

Family: \_\_\_\_\_

Genus: \_\_\_\_\_

Species: \_\_\_\_\_

Diet:

Special Abilities:

---

---

---

---

---

---

---

---

---

---

---

---

---

---

---

---

---

---

---

---

---

---

---

---



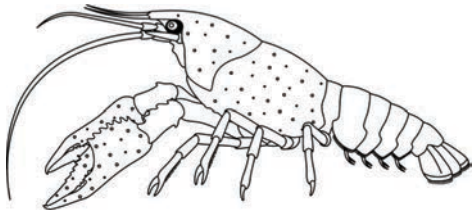

---

---

---

---

---

---

---

---

---

---

---

---

---



---

---

---

---

---

---

---

---

---

---

---

---



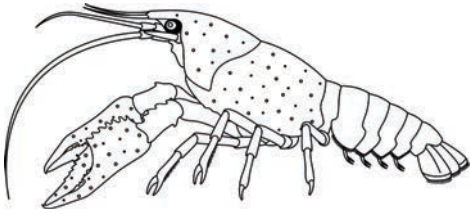

# Anatomy of a Crayfish

Green Gland

Brain

Compound Eyes

Stomach



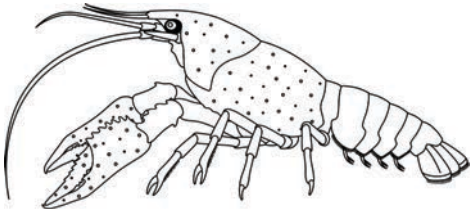

# Anatomy of a Crayfish

Posterior Gastric Muscle

Heart

Intestine

Extensor Muscle



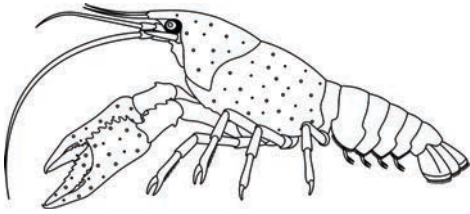

# Anatomy of a Crayfish

Anterior Gastric Muscle

Gills

Digestive Glands

Anus





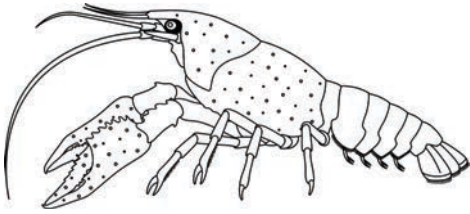

# Anatomy of a Crayfish

Antenna

Antennule

Dactylopodite

Propodite



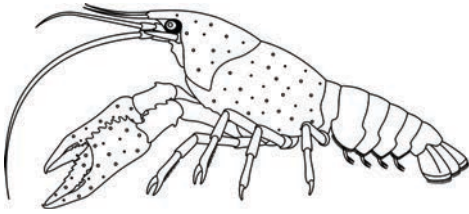

# Anatomy of a Crayfish

Carpopodite

Rostrum

Cephalothorax

Abdomen



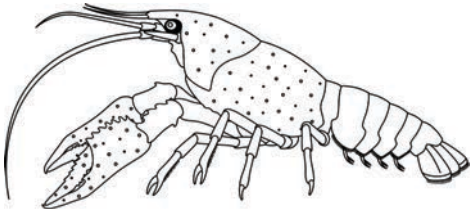

# Anatomy of a Crayfish

Cheliped

Cervical Groove

Suture

Tergum



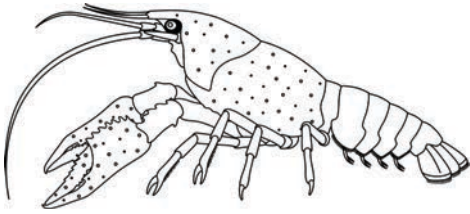

# Anatomy of a Crayfish

Walking Legs

Uropod

Telson

Swimmerets



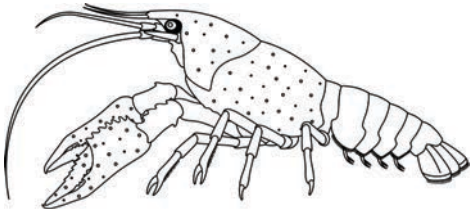

# Anatomy of a Crayfish

Carapace

Maxillipeds

Mouth

Mandibles





# Anatomy of a Crayfish

Maxilla





# Anatomy of a Crayfish



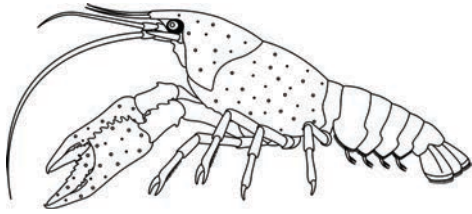

# Crayfish Anatomy

---

---

---

---

---

---

---

---

---

---

---

---



---

---

---

---

---

---

---

---

---

---



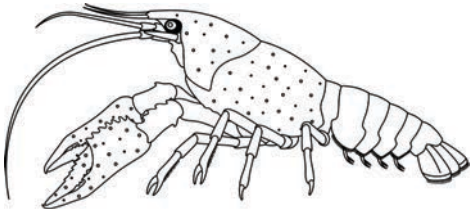

---

---

---

---

---

---

---

---

---

---

---

---

---



---

---

---

---

---

---

---

---

---

---

---

---