CAVITY PERPARATION

Class II cavity:

Preparations involving the proximal surfaces of posterior teeth are termed Class II., the following surfaces are involved:

- Two surface cavity for posterior teeth fig 1A
- Three surface cavity for posterior teeth fig 1B
- Four surface (or more) cavity for posterior teeth fig 1C.

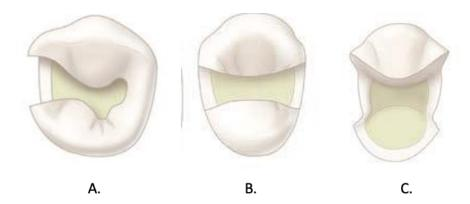

Fig 1: A: two surface cavity, B: three surface cavity, C: four surface cavity

Step 1: Outline Form and Initial Depth:

Establishing the outline form means placing the preparation margins in the positions they will occupy in the final preparation, the typical features of establishing proper outline form and initial depth are:

- Width of the facio-lingual walls of the cavity should be ¼ I.C.D.
- Preserving marginal ridge strength (2mm thickness mar

- ginal ridge).
- The depth of the preparation into dentin should be 1.5-2mm.

The extent of the caries lesion affects the outline form of the proposed tooth preparation because the **objective** is to extend to sound tooth structure also Ideal outline includes all pits & fissures even if its sound to prevent them from caries in the future (extension for prevention).

Step 2: resistance form:

Is the shape of the cavity that enables both the tooth and restoration to withstand occlusal forces without fracture, this includes:

• Factors prevent fracture of the tooth

- The facio-lingual width of the preparation should not exceed ½ I.C.D (intercuspal distance).

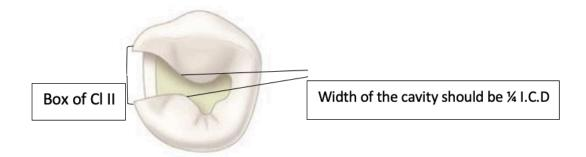

Fig2: Cl II cavity preparation occlusal view

- Removal of unsupported enamel by making the margin (90⁰-110⁰) because less than 90⁰ the tooth is more subjected to fracture fig 3.

- Smooth pulpal floor & gingival seat to prevent stress concentration area.
- Mesial & distal walls of the cavity should be parallel and slightly diverge occlusally to be within the enamel rod direction and prevent any unsupported enamel at the marginal ridge.
- All internal line angle should be rounded to prevent stress concentration area fig3.
- Box shape of Cl II fig 2.
- Rounded gingival cavo-surface line angle

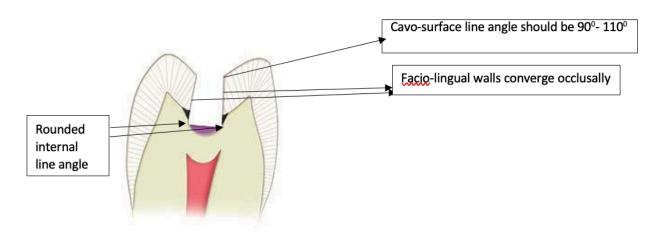

Fig 3: resistance factors which prevent fracture of the tooth

• Preventing fracture of restoration

- The margins or Cavosurface line angle should be (90⁰-110⁰) if more than this lead to fracture of restoration.

- Facio-lingual width should be ¼ I.C.D because large surface area exposed to more force and fracture occur.

- Occlusal amalgam should have thickness of (1.5-2.0 mm) to resist fracture during function.
- The pulpal floor & gingival seat should be smooth to prevent concentration area on restoration.
- Rounded axio-pulpal line angle.

Step3. Retention form: is the shape of the cavity that permits the restoration to resist displacement through the tipping or lifting force. To provide retention the cavity have the following:

- Opposing walls should be parallel to each other or converge occlusally (5⁰) fig3.
- Pulpal floor & gingival seat of the cavity should be flat.
- Dove-tail preparation to increase retention fig4.
- The occlusal convergence of the box (from proximal view) fig5.
- Retentive grooves or locks in the axiofacial and axiolingual line angle fig5.

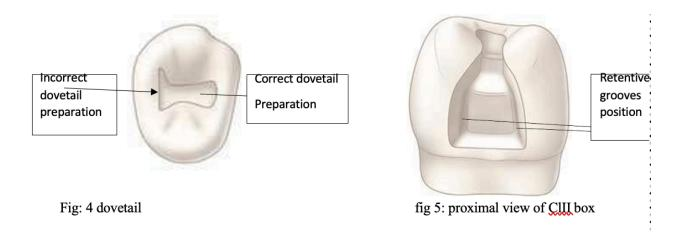

step 4: Convenience Form:

Convenience form is the shape or form of the preparation that provides for adequate observation, accessibility, and ease of operation in preparing and restoring the tooth.

Step5: Removal of remaining caries

Deep dentinal caries can be removed by using spoon excavator or large round bur with slow speed hand piece.

Step6: Finishing enamel walls:

Involve making the wall smooth and removing of unsupported enamel.

Step7: Clean the preparation:

Removal of all debris by washing the cavity and drying it.

Clinically:

Proximal outline form:

The objectives for extension of proximal margins are to:

- Include all caries, faults or existing restorative material.

- Remove unsupported enamel.
- Establish not more than 0.5 mm clearance with the adjacent proximal surface.

Proximal box preparation:

The initial procedure in preparing the outline form of the proximal box is the isolation of the proximal enamel by the proximal **ditch cut** fig 7A this is a very important procedure in conservative tooth preparation.

Place the bur over the DEJ in the pulpal floor near the remaining marginal ridge, allow the end of the bur to cut the ditch gingivally then move the bur facially & lingually along the DEJ this lead to create axial wall fig 7 B, the ditch should extended gingivally just beyond the caries or the proximal contact area, the location of final proximal margins (facial, lingual, gingival) should be established with hand instruments (chisel, hatchets, gingival margin trimmers) then remove the weakened enamel along the gingival wall by using the gingival margin trimmer in scraping motion.

Ideally the minimal clearance of the completed gingival margin with the adjacent tooth is 0.5 mm fig 7C.

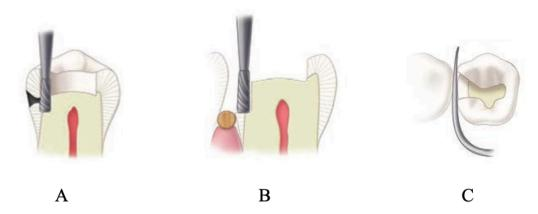

Fig 7: A.-The proximal ditch is extended gingivally to the desired level of the gingival wall (i.e., floor). B, box formation. C, clearance of the gingival wall with the adjacent teeth.

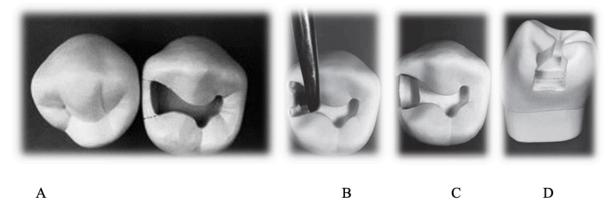

Fig 8: A.-The proximal ditch is extended gingivally to the desired level of the gingival wall (i.e., floor). B, box formation. C, clearance of the gingival wall with the adjacent teeth D, proximal view of the tooth.