Noninfectious Penile Lesions

JOEL M. H. TEICHMAN, MD, and JASON SEA, MD, University of British Columbia, Vancouver, British Columbia, Canada IAN M. THOMPSON, MD, University of Texas Health Science Center, San Antonio, Texas DIRK M. ELSTON, MD, Geisinger Medical Center, Danville, Pennsylvania

Family physicians commonly diagnose and manage penile cutaneous lesions. Noninfectious lesions may be classified as inflammatory and papulosquamous (e.g., psoriasis, lichen sclerosus, angiokeratomas, lichen nitidus, lichen planus), or as neoplastic (e.g., carcinoma in situ, invasive squamous cell carcinoma). The clinical presentation and appearance of the lesions guide the diagnosis. Psoriasis presents as red or salmon-colored plaques with overlying scales, often with systemic lesions. Lichen sclerosus presents as a phimotic, hypopigmented prepuce or glans penis with a cellophane-like texture. Angiokeratomas are typically asymptomatic, wellcircumscribed, red or blue papules, whereas lichen nitidus usually produces asymptomatic pinhead-sized, hypopigmented papules. The lesions of lichen planus are pruritic, violaceous, polygonal papules that are typically systemic. Carcinoma in situ should be suspected if the patient has velvety red or keratotic plaques of the glans penis or prepuce, whereas invasive squamous cell carcinoma presents as a painless lump, ulcer, or fungating irregular mass. Some benign lesions, such as psoriasis and lichen planus, can mimic carcinoma in situ or squamous cell carcinoma. Biopsy is indicated if the diagnosis is in doubt or neoplasm cannot be excluded. The management of benign penile lesions usually involves observation or topical corticosteroids; however, neoplastic lesions generally require surgery. (Am Fam Physician. 2010;81(2):167-174. Copyright © 2010 American Academy of Family Physicians.)

> he diagnosis and management of penile cutaneous lesions can be challenging for some physicians because of a lack of familiarity and patient embarrassment. Despite these challenges, primary care physicians are capable of diagnosing and managing many penile lesions, and determining which patients require subspecialist referral. Noninfectious lesions may be classified as inflammatory and papulosquamous, or neoplastic.

> Because many penile cutaneous lesions are diagnosed on physical examination, primary care physicians should be proficient in the genitourinary examination.¹ The key to narrowing a differential diagnosis is defining the predominant characteristic of the lesions (*Table 1*). Most papules are benign, whereas ulcers or irregularly shaped masses may suggest malignancy. However, there are exceptions to both rules. Lesions localized to the penis usually involve different diagnostic and treatment considerations than lesions with extended or systemic findings. Biopsy is usually reserved for an unclear diagnosis, or if neoplasm is a consideration. Management

options for noninfectious lesions are summarized in *Table 2*.

Inflammatory and Papulosquamous Lesions PSORIASIS

Psoriasis may occur at any age, with bimodal peaks at 16 to 22 years of age and at 57 to 60 years of age.^{2,3} The prevalence of psoriasis in the United States is 1 to 2 percent,4 with genital involvement occurring in up to 40 percent of patients.^{3,5-7} Psoriasis presents as red or salmon-colored, papulosquamous, circinate plaques (Figure 1), often associated with white or silvery scales.^{2,5} Pruritus and psychosocial distress are common. Exacerbating factors include stress, excessive alcohol and tobacco use, acute infections (particularly streptococcal), and some medication use (e.g., beta blockers, lithium).8 Extragenital psoriasis occurs on the extensor surfaces of elbows and knees, scalp, lumbosacral region, umbilicus, and nails. Psoriatic arthritis occurs in up to 25 percent of patients.

Psoriasis is usually clinically apparent in the presence of nail pitting or confirmatory

American Family Physician 167

Downloaded from the American Family Physician Web site at www.aafp.org/afp. Copyright © 2010 American Academy of Family Physicians. For the private, noncommercial use of one individual user of the Web site. All other rights reserved. Contact copyrights@aafp.org for copyright questions and/or permission requests.

lesions elsewhere on the body.³ Punch or shave biopsy is indicated if lesions are atypical. Treatment depends on whether the disease is localized or disseminated.^{3,5,7,9} First-line localized treatment includes mild to midstrength topical corticosteroids.^{3,6,8,9} Once-daily application of corticosteroids is sufficient because genital skin is permeable, and corticosteroid receptors remain saturated for almost 24 hours. As a general rule, no more than 50 g of ultrapotent or 100 mg of potent topical corticosteroids should be applied over a long-term period⁹ because continuous use may cause skin atrophy. Lesions may reappear when corticosteroid use is discontinued.¹⁰ To avoid overdose,

Lesion	Characteristic symptoms	Typical clinical appearance	Differential diagnosis
Inflammatory and pap	oulosquamous lesions		
Angiokeratomas	Asymptomatic	Red or blue papules; may appear only on the glans penis or also on the scrotum, groin, thighs, and abdominal wall	Pearly papules
Lichen nitidus	Asymptomatic	Pinhead-sized, hypopigmented papules; often extragenital	Herpes simplex virus, pearly papules
ichen planus	Pruritus, soreness	Flat-topped, polygonal, violaceous papules; often extragenital	Secondary syphilis
Lichen sclerosus	Phimosis, painful erections, obstructive voiding, itching, pain, bleeding	Hypopigmented, thinned, phimotic prepuce; texture similar to cellophane; isolated to prepuce and glans penis	Carcinoma in situ, leukoplakia, scleroderma
Psoriasis	Pruritus	Red or salmon-colored, papulosquamous, circinate plaques that are often associated with white or silvery scales; usually systemic	Carcinoma in situ
Infectious lesions			
Genital herpes	Primary disease: constitutional symptoms followed by genital vesicles Recurrent disease: prodromal local paresthesias, pruritus, burning sensation, hypersensitivity	Vesicles on an erythematous base that become a pustule before crusting over; heals without scarring; isolated to dermatome	Lichen nitidus
Human papillomavirus lesions	Asymptomatic	Exophytic, flesh-colored, warts; lobulated or irregular surface; may appear on perineum and perianal area; diagnosis confirmed by culture, DNA detection with polymerase chain reaction, or biopsy	Squamous cell carcinoma
Primary syphilis lesions	Painless	Ulcer (chancre); isolated; darkfield microscopy is needed for diagnosis	Zoon balanitis
Scabies	Pruritus that is worse at night; family members or other close contacts are affected	Genital burrows; may become superinfected and crusted; may appear on fingers	Psoriasis
		Detection of mite, egg, or pellet confirms diagnosis	
Neoplastic lesions			
Carcinoma in situ (erythroplasia of Queyrat, Bowen disease)	Pruritus, pain	Variable appearance; plaque or ulcer isolated to glans penis, prepuce, and other areas of the penis; biopsy needed for diagnosis	Psoriasis, lichen sclerosus, Zoon balanitis, invasive penile cancer, lichen planus, herpes simplex virus, syphilis, group B streptococcal balanitis, candidiasis, Reiter syndron
Invasive squamous cell carcinoma	Delayed presentation, usually painless	Exophytic or endophytic appearance; presentation varies; local or metastatic; biopsy is needed for diagnosis	Giant condyloma (human papillomavirus)

Table 1. Differential Diagnosis of Penile Lesions

Diagnosis	Primary management option	Alternate option	
Inflammatory and	papulosquamous lesions		
Angiokeratoma	Observation	Surgery, cryoablation, electrocautery, laser ablation	
Lichen nitidus	Observation	Topical corticosteroids, vitamin A analogues, cyclosporine (Sandimmune), itraconazole (Sporanox), phototherapy	
Lichen planus	Topical corticosteroids	Circumcision for isolated prepuce lichen planus	
Lichen sclerosus	Topical corticosteroids	Circumcision for isolated prepuce lichen sclerosus	
Psoriasis	Topical corticosteroids	Vitamin D ₃ analogues, tacrolimus (Protopic), or pimecrolimus (Elidel)	
Neoplastic lesions	i		
Carcinoma in situ	Circumcision for isolated prepuce lesions	Mohs micrographic surgery Topical imiquimod (Aldara)	
Invasive squamous cell carcinoma	Circumcision for isolated prepuce lesions Mohs micrographic surgery for nonisolated lesions	Partial or radical penectomy Laser therapy, radiation, and brachytherapy have been attempted as alternatives	

Table 2. Management Options for Noninfectious Penile Lesions

daily ultrapotent topical corticosteroid use should be limited to two weeks, followed by weekend dosing.¹⁰ If long-term therapy is required, tacrolimus (Protopic) or pimecrolimus (Elidel) may be appropriate, without the risk of atrophy.¹¹ Vitamin D₃ analogues are a first-line option for localized disease, and are usually applied once or twice daily. Patients with refractory disease should be referred to a dermatologist.

LICHEN SCLEROSUS

Penile lichen sclerosus, also known as balanitis xerotica obliterans, occurs in males of all ages.¹² The average age at diagnosis is 42 years.¹³⁻¹⁵ The estimated prevalence may be as high as one in 300 males.^{16,17} Lichen sclerosus is associated with squamous cell carcinoma in 4 to 6 percent of patients.^{6,14,18} Many physicians consider genital lichen sclerosus in males to be a precancerous condition that is similar to its counterpart in females.^{12,16}

Lichen sclerosus appears as a hypopigmented lesion with a skin texture similar to crinkled paper or cellophane. It primarily affects the glans penis and prepuce (*Figure 2*). Bullae, erosions, or atrophy may be prominent. Patients typically present with phimosis, painful erections, obstructive voiding, itching, pain, and bleeding.^{16,19} Because the progression of the lesions may lead to obstruction, urinary retention may be the initial complaint.^{16,18,20} Almost all parts of the body can be affected, although they may be asymptomatic.^{12,16,20} Lichen sclerosus should

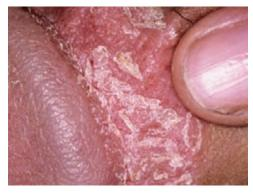

Figure 1. Psoriasis. Salmon-colored papulosquamous plaque with silvery scales.

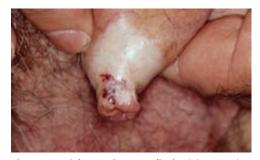

Figure 2. Lichen sclerosus (balanitis xerotica obliterans). Hypopigmented lesion, atrophy, and phimosis.

be differentiated from carcinoma in situ (*Figure 3*), leukoplakia, and scleroderma.^{16,20}

The goal of treatment is to reduce symptoms and prevent malignant transformation.¹³ Lichen sclerosus can be treated with moderate to ultrapotent fluorinated topical corticosteroids. Biopsy is indicated if squamous cell carcinoma is suspected.²⁰ Surgery

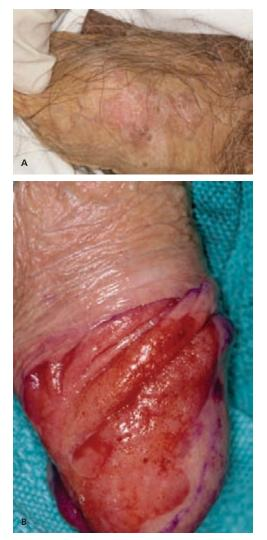

Figure 3. Carcinoma in situ. (*A*) Bowen disease presenting as erythematous plaque with soft, white scales; appearance is similar to psoriasis. (*B*) Characteristic raised, beefy red, velvety plaque.

is needed in patients with persistent disease or a history of squamous cell carcinoma.¹⁸ Circumcision may be indicated in patients with lichen sclerosus limited to the glans penis and prepuce. Severe cases may require reconstructive surgery,^{16,19} although conservative management may be appropriate if the risks of surgery outweigh the potential benefits.¹⁶ Systemic agents, such as retinoids, are reserved for severe cases of lichen sclerosus and when local therapy fails.¹⁹ Longterm follow-up is appropriate to monitor for malignant transformation.¹⁸

ANGIOKERATOMAS

The prevalence of angiokeratomas is unknown, but is believed to be less than

1 percent.²¹ These lesions occur more often in men than women, and are more common in white persons. Angiokeratomas are benign, well-circumscribed, red or blue papules measuring 1 to 6 mm that typically occur in patients older than 40 years.²²⁻²⁵ The diagnosis is usually made by characteristic appearance, although it may be misdiagnosed as penile cancer or pearly papules. Angiokeratomas may affect only the glans penis, or they may also affect the scrotum, groin, thighs, and abdominal wall²⁶ (Figure 4). Patients with angiokeratomas may experience rare intermittent bleeding, pain, or pruritus.27 Angiokeratomas affecting the penile shaft, suprapubic region, and sacrum are associated with Fabry disease and should prompt referral.28 Treatment is indicated if the patient is symptomatic or if the lesions bleed. Options include surgery, cryoablation, electrocautery, and laser ablation.^{22,29,30} Treatment may be difficult in patients with extensive lesions.

LICHEN NITIDUS

Lichen nitidus is uncommon. The diagnosis is made on examination. Patients with lichen nitidus present with discrete, slightly elevated, hypopigmented papules measuring approximately 1 mm^{31,32} (*Figure 5*). These lesions should be distinguished from pearly papules, which have a ring-like distribution on the coronal sulcus (*Figure 6*). Lichen nitidus papules may occur on the penis, as well as the upper limbs and abdomen.^{31,33} Patients are typically asymptomatic and do

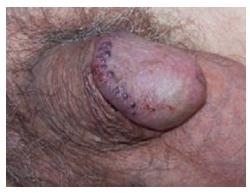

Figure 4. Angiokeratomas. Multiple blue papules; lesions may be red with a verrucous appearance.

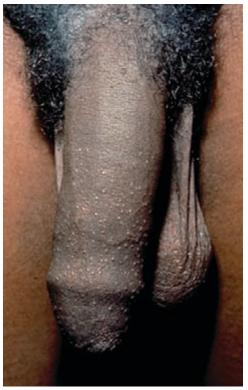

Figure 5. Lichen nitidus. Multiple pinheadsized, slightly elevated, discrete, hypopigmented papules.

not require treatment.^{31,33} Patients rarely experience pruritus.^{32,33} The course of lichen nitidus is variable and can resolve spontaneously.³¹ When treatment is indicated for cosmesis, options include corticosteroids, vitamin A analogues, cyclosporine (Sandimmune), itraconazole (Sporanox), and phototherapy.³³ Laser ablation should be avoided because of the potential for scarring.³¹

LICHEN PLANUS

Lichen planus is also uncommon. It is typically systemic, affecting mucous membranes, nails, acral sites, and the scalp.³⁴ One fourth of patients with lichen planus have lesions on the genitalia, and most patients also have extragenital involvement.³⁵ Lichen planus lesions are raised, violaceous, flat-topped, polygonal papules³⁶ (*Figure 7*). Fine white streaks (Wickham striae) may appear on the surface of the lesions. In uncircumcised patients, the lesions assume a lacy, white, reticulated pattern. Patients with lichen planus often

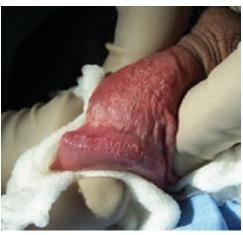

Figure 6. Pearly papules. Distribution of multiple, small, dome-shaped, skin-colored papules with ring-like distribution on the coronal sulcus.

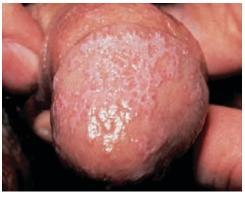

Figure 7. Lichen planus. Raised, violaceous, flat-topped, polygonal papules.

complain of pruritus and soreness. Lesions may be associated with ulceration.³⁴ Ulcerated or indurated lesions may suggest squamous cell carcinoma and require a biopsy.³⁷

The response to treatment of lichen planus is variable.^{37,38} Daily potent topical corticosteroids are usually effective but carry a risk of atrophy; however, weekend dosing of ultrapotent topical corticosteroids may be effective. For isolated lichen planus of the prepuce, circumcision is indicated when medical management fails.³⁹

Neoplastic Lesions CARCINOMA IN SITU

Penile carcinoma in situ is a premalignant lesion restricted to the skin. It typically

affects uncircumcised men older than 60 years. Velvety plaques of the glans penis are known as erythroplasia of Queyrat. Keratotic plaques are known as Bowen disease (*Figure 3A*), which occurs on the penile shaft, scrotal skin, or perineum.^{6,19} Human papilloma virus (HPV) is the primary etiology of penile carcinoma in situ, although other factors may include smegma and trauma from friction, heat, and inflammation.⁴⁰ Penile carcinoma in situ progresses to squamous cell carcinoma in approximately 5 to 30 percent of patients.^{41,42}

Pruritus and pain occur in approximately 50 percent of patients with penile carcinoma in situ.⁴¹ Lesions usually appear as raised, beefy red, velvety, irregularly shaped plaques that may ulcerate (*Figure 3B*). The lesions are generally 2 to 35 mm in size and occur on the glans penis, urethral meatus, frenulum, coronal sulcus, and prepuce. In uncircumcised men, the lesions may be encrusted without a velvety appearance. Lesions on the shaft may appear erythematous; display fissuring; and have soft, white scales. Biopsy is needed for the diagnosis of penile carcinoma in situ; shave biopsy is generally adequate.

Lesions restricted to the prepuce are treated with circumcision. Mohs micrographic surgery is indicated for other penile carcinoma in situ lesions.⁴⁰ Treatment with fluorouracil, curettage, local excision, or laser ablation is associated with significant recurrence rates. Radiation may be an option for patients who are not surgical candidates or who refuse surgery. Imiquimod (Aldara) is an immune response modifier that has also been studied as a treatment option for penile carcinoma in situ.⁴⁰

Penile carcinoma in situ can be difficult to distinguish from other lesions, such as psoriasis. The differential diagnosis includes Zoon balanitis, a condition of unknown etiology usually affecting men 50 to 62 years of age.^{6,43,44} Zoon balanitis lesions generally appear as bright red or brown, shiny patches with red specks or as pinpoint red spots.^{6,40,44} Characteristic patches are sharply demarcated, glistening red, and occur on the glans penis, inner prepuce, or coronal sulcus^{44,45} (*Figure 8*). Lesions tend to bleed and may

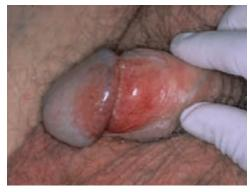

Figure 8. Zoon balanitis. Characteristic well-demarcated red patch.

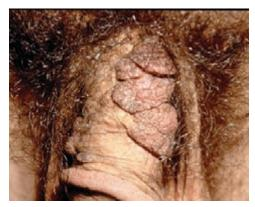

Figure 9. Giant condyloma. Appearance is similar to exophytic squamous cell carcinoma.

erode. Although Zoon balanitis is benign, the lesions may mimic carcinoma in situ; therefore, biopsy is needed.^{6,19,36}

INVASIVE SQUAMOUS CELL CARCINOMA

Penile cancer is rare, with a prevalence of two or three cases per 100,000 men. The peak incidence is in men older than 70 years.⁴² Squamous cell carcinoma accounts for 95 percent of penile cancers.^{40,42} Risk factors include some types of HPV infection, lichen sclerosus, smegma, smoking, older age, poor hygiene, presence of foreskin, and phimosis.^{6,19,40} Giant condyloma (*Figure 9*) may be difficult to distinguish from squamous cell carcinoma, and biopsy is indicated if the diagnosis is in doubt.

The presentation of squamous cell carcinoma is variable because patients commonly delay seeking medical care, with average delays of six months or longer.^{42,46,47}

SORT: KEY RECOMMENDATIONS FOR PRACTICE

Clinical recommendation	Evidence rating	References	Comments
Daily application of topical ultrapotent corticosteroid therapy for penile lesions should be limited to two weeks, followed by weekend dosing. Long-term follow-up should monitor for atrophy.	С	9-11	Observational studies and consensus guidelines
Lichen sclerosus (balanitis xerotica obliterans) requires long-term follow- up to monitor for malignant transformation.	С	18	Observational studies and expert opinion
Biopsy is appropriate for a penile lesion if the diagnosis is unclear, or if carcinoma in situ or squamous cell carcinoma are possible.		18, 20	Case series and expert opinion

A = consistent, good-quality patient-oriented evidence; B = inconsistent or limited-quality patient-oriented evidence; C = consensus, diseaseoriented evidence, usual practice, expert opinion, or case series. For information about the SORT evidence rating system, go to http://www.aafp. org/afpsort.xml.

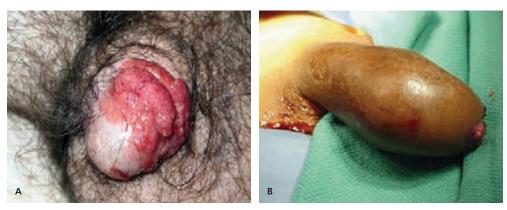

Figure 10. Squamous cell carcinoma. (*A*) A painless lump with wart-like growth is common. (*B*) A large mass under the prepuce may cause phimosis; the lesion is not visible unless the prepuce is retracted.

In the early stages, squamous cell carcinoma can present as a painless lump or ulcer that progresses to thickened skin and a wart-like growth, sometimes associated with foul discharge (*Figure 10A*). Rashes and changes in skin coloration may occur.⁴⁸ Exophytic or fungating squamous cell carcinoma typically appears as a large, irregularly shaped mass, whereas endophytic squamous cell carcinoma commonly presents as ulcerative and infiltrating lesions.^{42,49} Exophytic lesions occasionally lead to phimosis with the mass not visible until the prepuce is retracted (*Figure 10B*).

The diagnosis of squamous cell carcinoma is confirmed with biopsy. The lesion size determines whether incisional or excisional biopsy should be performed.⁴² Treatment options have not been compared in randomized trials because of the rarity of the disease. In general, low-grade and low-stage tumors can be treated with organ-sparing techniques, such as Mohs micrographic surgery. Lesions restricted to the prepuce are generally best treated by circumcision.⁴² Partial penectomy, laser therapy, radiation, and brachytherapy have been attempted as alternatives to radical penectomy.^{6,40,49} However, penile amputation is the standard treatment for higher-stage tumors (i.e., T2 to T4).^{42,49} Patients should receive lifelong surveillance for recurrence.

The Authors

JOEL M. H. TEICHMAN, MD, FRCSC, is a professor in the Department of Urologic Sciences at the University of British Columbia Faculty of Medicine in Vancouver, Canada.

JASON SEA, MD, is a resident in the Department of Urologic Sciences at the University of British Columbia Faculty of Medicine.

IAN M. THOMPSON, MD, is a professor in and chair of the Department of Urology at the University of Texas Health Science Center in San Antonio.

DIRK M. ELSTON, MD, is an associate professor in the Departments of Dermatology and Pathology at the Geisinger Medical Center in Danville, Pa.

Address correspondence to Joel M. H. Teichman, MD, FRCSC, St. Paul's Hospital, Division of Urology, Burrard Bldg. C307, 1081 Burrard St., Vancouver, BC, Canada V6Z 1Y6. Reprints are not available from the authors.

Author disclosure: Nothing to disclose.

REFERENCES

- Teichman JM, Weiss BD, Solomon D. Urological needs assessment for primary care practice: implications for undergraduate medical education. J Urol. 1999;161(4):1282-1285.
- Griffiths CE, Barker JN. Pathogenesis and clinical features of psoriasis. *Lancet*. 2007;370(9583):263-271.
- 3. Farber EM, Nall L. Genital psoriasis. *Cutis.* 1992;50(4): 263-266.
- Gudjonsson JE, Elder JT. Psoriasis: epidemiology. Clin Dermatol. 2007;25(6):535-546.
- MacDonald A, Burden AD. Psoriasis: advances in pathophysiology and management. *Postgrad Med J.* 2007;83(985):690-697.
- 6. Buechner SA. Common skin disorders of the penis. *BJU Int*. 2002;90(5):498-506.
- 7. Quan MB, Ruben BS. Pustular psoriasis limited to the penis. *Int J Dermatol*. 1996;35(3):202-204.
- 8. Menter A, Griffiths CE. Current and future management of psoriasis. *Lancet*. 2007;370(9583):272-284.
- van de Kerkhof PC, Vissers WH. Established treatments of psoriasis. Curr Drug Targets Inflamm Allergy. 2004;3(2):145-156.
- Lebwohl M. A clinician's paradigm in the treatment of psoriasis. J Am Acad Dermatol. 2005;53(1 suppl 1): S59-S69.
- 11. Kalb RE, et al. Treatment of intertriginous psoriasis: from the Medical Board of the National Psoriasis Foundation. J Am Acad Dermatol. 2009;60(1):120-124.
- 12. Val I, Almeida G. An overview of lichen sclerosus. *Clin Obstet Gynecol.* 2005;48(4):808-817.
- 13. Funaro D. Lichen sclerosus: a review and practical approach. *Dermatol Ther.* 2004;17(1):28-37.
- 14. Tasker GL, Wojnarowska F. Lichen sclerosus. *Clin Exp Dermatol.* 2003;28(2):128-133.
- Peterson AC, et al. Heroic measures may not always be justified in extensive urethral stricture due to lichen sclerosus (balanitis xerotica obliterans). Urology. 2004;64(3):565-568.
- Yesudian PD, Sugunendran H, Bates CM, O'Mahony C. Lichen sclerosus. Int J STD AIDS. 2005;16(7):465-473.
- Wallace HJ. Lichen sclerosus et atrophicus. Trans St Johns Hosp Dermatol Soc. 1971;57(1):9-30.
- Neill SM, Tatnall FM, Cox NH, for the British Association of Dermatologists. Guidelines for the management of lichen sclerosus. *Br J Dermatol.* 2002;147(4):640-649.
- 19. Bunker CB. Topics in penile dermatology. *Clin Exp Dermatol*. 2001;26(6):469-479.
- 20. Pugliese JM, Morey AF, Peterson AC. Lichen sclerosus: review of the literature and current recommendations for management. *J Urol.* 2007;178(6):2268-2276.
- 21. Schiller PI, Itin PH. Angiokeratomas: an update. *Derma-tology.* 1996;193(4):275-282.
- Malalasekera AP, Goddard JC, Terry TR. Angiokeratoma of Fordyce simulating recurrent penile cancer. *Urology*. 2007;69(3):576,e13-e14.
- Leis-Dosil VM, et al. Angiokeratoma of the glans penis: clinical, histopathological and dermoscopic correlation. *Dermatol Online J.* 2007;13(2):19.
- 24. Fordyce J. Angiokeratoma of the scrotum. J Cutan Dis. 1896;14:81-89.

- Imperial R, Helwig EB. Angiokeratoma. A clinicopathological study. Arch Dermatol. 1967;95(2):166-175.
- Bechara FG, Huesmann M, Stücker M, Altmeyer P, Jansen T. An exceptional localization of angiokeratoma of fordyce on the glans penis. *Dermatology*. 2002;205(2):187-188.
- Gioglio L, Porta C, Moroni M, Nastasi G, Gangarossa I. Scrotal angiokeratoma (Fordyce): histopathological and ultrastructural findings. *Histol Histopathol.* 1992;7(1):47-55.
- Orteu CH, Jansen T, Lidove O, et al., for the FOS Investigators. Fabry disease and the skin: data from FOS, the Fabry outcome survey. *Br J Dermatol*. 2007;157(2):331-337.
- Lapidoth M, Ad-El D, David M, Azaria R. Treatment of angiokeratoma of Fordyce with pulsed dye laser. *Dermatol Surg.* 2006;32(9):1147-1150.
- Gorse SJ, James W, Murison MS. Successful treatment of angiokeratoma with potassium tritanyl phosphate laser. Br J Dermatol. 2004;150(3):620-622.
- Davis DA, Skidmore RA, Woosley JT. Lichen nitidus. Urology. 1996;47(4):573.
- 32. Wright S. Successful treatment of lichen nitidus. Arch Dermatol. 1984;120(2):155-156.
- Kim YC, Shim SD. Two cases of generalized lichen nitidus treated successfully with narrow-band UV-B phototherapy. Int J Dermatol. 2006;45(5):615-617.
- 34. Porter WM, Bunker CB. The dysfunctional foreskin. Int J STD AIDS. 2001;12(4):216-220.
- 35. Altman J, Perry HO. The variations and course of lichen planus. *Arch Dermatol*. 1961;84:179-191.
- 36. Horan DB, Redman JF, Jansen GT. Papulosquamous lesions of glans penis. *Urology.* 1984;23(1):1-4.
- 37. Rosen T, Brown TJ. Genital ulcers. Evaluation and treatment. *Dermatol Clin*. 1998;16(4):673-685, x.
- Cribier B, Frances C, Chosidow O. Treatment of lichen planus. An evidence-based medicine analysis of efficacy. Arch Dermatol. 1998;134(12):1521-1530.
- Porter WM, Dinneen M, Hawkins DA, Bunker CB. Erosive penile lichen planus responding to circumcision. *J Eur Acad Dermatol Venereol.* 2001;15(3):266-268.
- 40. Singh S, Bunker C. Male genital dermatoses in old age. *Age Ageing*. 2008;37(5):500-504.
- 41. Gerber GS. Carcinoma in situ of the penis. J Urol. 1994;151(4):829-833.
- 42. Mosconi AM, Roila F, Gatta G, Theodore C. Cancer of the penis. Crit Rev Oncol Hematol. 2005;53(2):165-177.
- 43. Murray WJ, et al. Plasma cell balinitis of Zoon. *Br J Urol.* 1986;58(6):689-691.
- Retamar RA, Kien MC, Chouela EN. Zoon's balanitis: presentation of 15 patients, five treated with a carbon dioxide laser. *Int J Dermatol.* 2003;42(4):305-307.
- Weyers W, Ende Y, Schalla W, Diaz-Cascajo C. Balanitis of Zoon: a clinicopathologic study of 45 cases. Am J Dermatopathol. 2002;24(6):459-467.
- Lucky MA, Rogers B, Parr NJ. Referrals into a dedicated British penile cancer centre and sources of possible delay. Sex Transm Infect. 2009;85(7)527-530.
- Gursel EO, Georgountzos C, Uson AC, Melicow MM, Veenema RJ. Penile cancer. Urology. 1973;1(6):569-578.
- 48. Blanco-Yarosh M. Penile cancer: an overview. Urol Nurs. 2007;27(4):286-290.
- 49. Culkin DJ, Beer TM. Advanced penile carcinoma. *J Urol.* 2003;170(2 pt 1):359-365.