

# A MRI Diagnosis of Congenital Urogenital Anomalies in 27 Years Old Man

#### D'Amato D<sup>\*</sup>, Ranalli T, Tatulli D, Bocchinfuso F, Manenti G, Valente F and Bizzaglia M

Diagnostic and Interventional Radiology, Policlinico Tor Vergata, University of Rome "Tor Vergata", Rome, Italy

\***Corresponding author:** D'Amato D, Diagnostic and Interventional Radiology, Policlinico Tor Vergata, University of Rome "Tor Vergata", Viale Oxford 181, Rome, Italy, Tel: +393207034690, E-mail: ieia89@hotmail.it

**Citation:** D'Amato D, Ranalli T, Tatulli D, Bocchinfuso F, Manenti G, et al. (2019) A MRI Diagnosis of Congenital Urogenital Anomalies in 27 Years Old Man. J Adv Radiol Med Image 4(1): 102

Received Date: April 04, 2019 Accepted Date: August 26, 2019 Published Date: August 28, 2019

#### Abstract

Congenital anorchia is an uncommon clinical condition. Etiology and pathogenetic mechanisms are often unknown. Although some patients with anorchia present with ambiguous external genitalia or micropenis, most have a normal phenotype.

XY Disorders of Sex Development classifications are numerous and success rate in establishing a precise diagnosis is far lower than in XX karyotype.

We report the case of a young man, with 46 XY karyotype showing various uro-genital abnormalities.

A definitive diagnosis was not established due to the complex clinical presentation. Ultrasonography and Magnetic Resonance Imaging techniques were useful tools in the definition of uro-genital anomalies and gonadal development in this complex scenario.

Keywords: Anorchia; Cryptorchidism; Urogenital Anomalies; DSD; MRI

List of abbreviations: MRI: Magnetic Resonance Imaging; US: Ultrasonography; DSD: Disorders of Sex Development, FSH: Follicle-Stimulating Hormone; HCG: Human Chorionic Gonadotropin; LH: Luteinizing Hormone; AMH Antimüllerian Hormone; LHRH LH-Releasing Hormone; SD: Standard Deviation

# Introduction

The disorders of sexual differentiation constitute a challenging area for both diagnostic and therapeutic impact. When presenting late in an adult the therapeutic as well as diagnostic issues may be different and difficult. Bilateral anorchia is rare. Adult disorders of sexual differentiation (DSD) are on the rise due to the diagnostic advances in laboratory and imaging sciences. Thus, presenting with not only the increase in number of cases but also certain diagnostic as well as therapeutic issues. The causes of non-palpable gonads (testes) in a male child are anorchia, inguinal testes, and intra-abdominal testes. Absence of testes in a 46, XY individual with a male phenotype (TRS) or "vanishing testis syndrome" occurs when because of the subsequent atrophy and disappearance in fetal life of an initially present and identified normal testis. The familial occurrence of anorchia [1,2] and its association with other anomalies [3] suggests a genetic origin, but the genetic cause remains unknown. However in a certain number of cases in the early stages of development this condition correlates with a vascular hypo-influx and a testicular torsion [4].

# Case Report

A 27-year-old man complaining impotence and infertility came to our Institution for hormonal, imaging and chromosomal assessments. His past medical history was unknown due to language barriers.

Physical examination showed micropenis with dorsal erect penile length being lower than 2 standard deviation (SD) smaller than the mean human penis size for age and non-palpable testicles. Scrotum was absent.

Furthermore phenotypic appearance of the patient did not show other physical anomalies that could suggest a syndromic disorder.

He performed some blood tests that showed serum basal level of testosterone <0.5 nmol/L (normal values 11-59 nmol/L) and that did not change after administration of human chorionic gonadotropin (hCG). Luteinizing hormone (LH) and follicle-stimulating hormone (FSH) circulating levels were above normal range and moreover administration of LH- releasing hormone (LHRH) induced and prolonged increase in this hormone levels. Serum antimüllerian hormone (AMH) and inhibin B levels were undetectable.

Ultrasonography on the pelvis was carried out showing absence of prostate gland and seminal vesicles. No testicles were detected in both inguinal canals.

Therefore; the patient performed pelvic Magnetic Resonance Imaging (MRI) examination with a 1.5-T scanner" (Intera, Philips, The Netherlands) using T2 weighted sequences in axial, coronal and sagittal planes.

MRI confirmed absent scrotum, testicles, epididymis, prostate gland and seminal vesicles. Furthermore, MRI showed absent corpus spongiosum with normal corpus cavernosum". Bladder and urethra were normally detectable.

No images compatible with undescended testicles were evident (Figures 1,2 and 3) Subsequently the patient underwent karyotype analysis showing an XY profile.

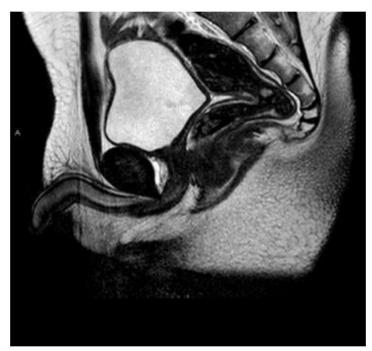

Absence of spongy body of urethra, with Absence of corpus spongiosum, with normal corpus cavernousum. MRI confirmed the absent scrotum sac, testicles, epididymis and related spermatic cords. Normal representation of bladder- urethral junction. Normal representation of remaining pelvic organs. **Figure 1:** Sagittal T2-weighted image of pelvic district

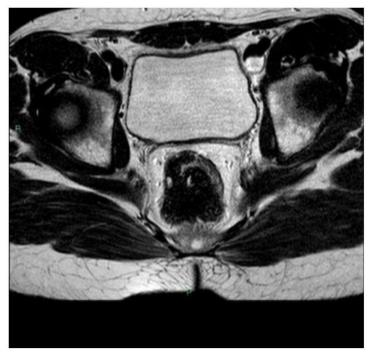

No images compatible with undescended testicles are evident. **Figure 2:** Axial T2- weighted image of the pelvic district

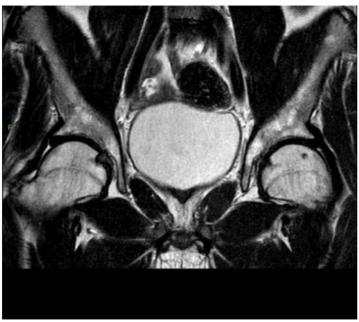

Prostate gland and seminal vesicles are not evident. Figure 3: Coronal T2 weighted image of pelvic district

The laboratory tests and the diagnostic investigations to which the patient has been subjected have led us to formulate the diagnostic suspicion of a condition falling within the spectrum of sexual disorders and in this case bilateral congenital anorchia.

# Discussion

Unilateral congenital anorchia affects one in 5,000 males and bilateral congenital anorchia affects one in 20,000 males [5-8].

The actual incidence may be higher, because one fifth of cryptorchid patients at age 12 months or older are found to have no palpable gonad [8]. Although some patients with anorchia present with ambiguous external genitalia [9] or micropenis [10], most have a normal phenotype.

Disorders of sex development (DSD) of XY karyotype are numerous, but paradoxically the success rate in establishing a precise diagnosis is far lower than in XX DSD.

SRY mutations are the most common cause of complete gonadal dysgenesis (Swyer syndrome), but a definite mutation of the gene can been founded in the 10-15% of cases. This observation suggested that a multitude of other genes must be involved in testicles determination [3-8,11,12]. Moreover some Authors observed that some disorders may be caused by the effects of environmental chemicals on the developing male reproductive tract [12-14]. Ultrasonography is the modality of choice in evaluation of orthotopic testicles. However ultrasound is not sensitive when looking for intra-abdominal testicles (ultrasound has sensitivity as high as 95-97% when locating an inguinal testicle). In this case MRI may be useful in identifying an intra-abdominal testis [15].

Various case reports with different characteristics and combinations of urogenital abnormalities have been described in literature [2,3,16-18].

We report about young man who complained impotence and infertility, who showed a combination of various uro-genital abnormalities and no other anomalies that could include them in a syndromic disorder. In addition patient's karyotype appeared to be 46 XY.

MRI is the best imaging modality for diagnosing genital tract developmental anomalies in male as the anatomic delineation is precise, because of its multiplanar capability, superior soft-tissue contrast and lack of ionizing radiation [19].

Diagnostic imaging is usually not necessary for determining the total absence of testicles and ductus deferens because diagnosis can be made by clinical examination, although absence can be confirmed by MRI that is fundamental to exclude any testicles in pelvis or abdomen [20]. Imaging plays an important role in evaluating the internal organs and urogenital anatomy in the disorders of sexual differentiation. Ultrasonography (US) and magnetic resonance imaging (MRI) are used for diagnosing a non-palpable testis, because they are basically non-invasive, do not involve radiation load, and have a detection rate that is similar to other diagnostic methods. Ultrasonography remains the primary modality for evaluation of the internal reproductive organs, while MR imaging may serve as a problem solving modality for clarifying the internal anatomy and searching for internal gonads [21-29].

T1 and T2 weighted MR imaging sequences with their multiplanar capability superior tissue characteristics can provide detailed anatomic information. MR imaging is more sensitive than US in the evaluation of the gonads [28].

MR imaging and US are considered equally sensitive in the evaluation of intrapelvic structures. However, MR imaging is more sensitive than US in detecting the gonads [28].

MRI is more sensitive than US, and does not entail either ionizing radiation or intravascular contrast medium. MRI is capable of producing multiplanar images and has the potential for tissue characterization. In addition, it allows global, multiplanar depiction of the anatomy of the retroperitoneum and inguinal region in a single study with the coronal plane and the axial plane. Fritzsche *et al.* first reported successful MRI localization before surgery for undescended testis in 15 (93.7%) of 16 non-palpable testes in 12 patients, in which there was one false negative finding. Kier *et al.* located five (62%) of eight non-palpable testes by using MRI and obtained three false- negative results. Miyano *et al.* located nine (81.8%) of 11 non-palpable testes by using MRI and obtained two false negative findings, which were confirmed by surgery [23-25].

Several pathogenetic factors are involved and in order to achieve a precise diagnosis a multidisciplinary endocrinological, urological, radiological and genetic approach is often needed. The clinical case we reported is part of primary male hypogonadism, where clinical and laboratory aspects can be traced back to congenital absence of gonads, prostate gland, seminal vesicles, epididymis, and spermatic cords.

Primary hypogonadism can be treated with several strategies in pre-puberal phase, however, in the case we examined, the diagnosis took place in post-puberty and the most appropriate approach is hormone replacement therapy [30].

It is very important to carry out this kind of therapeutic approach because chronic androgen deficiency can result in osteoporosis, muscle weakness, anemia, increase in visceral fat mass, depression as well as infertility. Treatment is also important for enhancing insulin sensitivity, improving lipid profile and consequently reducing cardiovascular risk [31-33].

Therefore, in relation to the impact of male hormones on different target tissues, it is essential to perform hematochemical blood tests such as hemoglobin, hematocrit, serum iron, total iron-binding capacity (TIBC), and/or transferrin tests, vitamin D levels, and instrumental examinations such as Bone Densitometry.

It is the general consensus to treat men with age-related hypogonadism only when clinical symptoms are present [34-36].

For our Patient the most appropriate type of formulation is decided by the endocrinologist specialist.

#### References

1. Josso N, Briard ML (1980) Embryonic testicular regression syndrome: variable phenotypic expression in siblings. J Pediatr 97: 200-4.

2. Naffah J (1989) Familial testicular regression syndrome. Bull Acad Natl Med173: 709-14.

3. De Grouchy J, Gompel A, Salomon-Bernard Y, Kuttenn F, Yaneva H, et al. (1985) Embryonic testicular regression syndrome and severe mental retardationin sibs. Ann Genet 28: 154-60.

4. Smith NM, Byard RW, Bourne AJ (1991) Testicular regression syndrome-a pathological study of 77 cases. Histopathology 19: 269-72.

5. Borrow M, Gough M (1970) Bilateral absence of testes. Lancet 1: 366.

6. Frey HL, Rajfer J (1982) Incidence of cryptorchidism. Urol Clin North Am 9: 327-9.

7. Zenaty D, Dijoud F, Morel Y, Cabrol S, Mouriquand P, et al. (2006) Bilateral Anorchia in infancy: occurence of microphallus and the effect of testosterone treatment. J Pediatr 149: 687-91.

8. Hasegawa T, Fukami M, Sato N, Katsumata N, Sasaki G, et al. (2004) Testicular dysgenesis without adrenal insufficiency in a 46,XYpatient with a heterozygous inactive mutation of steroidogenic factor-1. J Clin Endocrinol Metab 89: 5930-5.

9. Reuter AL, Goji K, Bingham NC, Matsuo M, Parker KL, et al. (2007) A novel mutation in the accessory DNA-binding domain of human steroidogenic factor 1 causes XY gonadal dysgenesis without adrenal insufficiency. Eur J Endocrinol 157: 233-8.

10. Mallet D, Bretones P, Michel-Calemard L, Dijoud F, David M, et al. (2004) Gonadal dysgenesis without adrenal insufficiency In a 46,XY patient heterozygous for the nonsense C16X mutation: a case of SF1 haploinsufficiency. J Clin Endocrinol Metab 89: 4829-32.

11. Correa RV, Domenice S, Bingham NC, Billerbeck AE, Rainey WE et al. (2004) A microdeletion in the ligand binding domain of Human steroidogenic factor 1 causes XY sex reversal without adrenal insufficiency. J Clin Endocrinol Metab 89: 1767-72.

12. Sharpe RM, Irvine DS (2004) How strong is the evidence of a link between environmental chemicals and adverse effects on human reproductive health? BMJ 328: 447-51.

13. Acerini CL, Hughes IA (2006) Endocrine disrupting chemicals: a new and emerging public health problem? Arch Dis Child 91: 633-41.

14. Younglai EV, Wu YJ, Foster WG (2007) Reproductive toxicology of environmental toxicants: emerging issues and concerns. Curr Pharm Des 13: 3005-19.

15. Rousso I, Iliopoulos D, Athanasiadou F, Zavopoulou L, G. Vassiliou, et al. (2006) Congenital bilateral anorchia: hormonal, molecular and imaging study of a case. Genet Mol Res 5: 638-42.

16. Brauner R, Picard-Dieval F, Lottmann H, Rouget S, Bignon-Topalovic J, et al. (2016) Familial forms of disorders of sex development may be common if infertility is considered a comorbidity. BMC Pediatr 16: 195.

17. Vasundhera C, Jyotsna VP, Kandasamy D, Gupta N (2016) Clinical, hormonal and radiological profile of 46XY disorders of sexual development. Indian J Endocrinol Metab 20: 300-7.

18. Latrech H, El Hassan Gharbi M, Chraïbi A, Gaouzi A (2014) A Embryonic testicular regression syndrome: report of 6 cases. Pan Afr Med J 18: 250.

19. Kamigaito T, Nishizawa S, Nakayama T, Okaneya T, Suzuki K, et al. (2008) Preoperative magnetic resonance imaging in the management of the nonpalpable testis. Hinyokika Kiyo 54: 107-9.

20. Ehammer T, Riccabona M, Maier E (2011) High resolution MR for evaluation of lower urogenital tract malformations in infants and children: feasibility and preliminary experiences. Eur J Radiol 78: 388-93.

21. Gambino J, Caldwell B, Dietrich R, Walot I, Kangarloo H (1992) Congenital Disorders of Sexual Differentiation: MR Findings. AJR AM J Roentgenol 158: 363-7.

22. Mansour SM, Hamed ST, Adel L, Kamal RM, Ahmed DM (2012) Does MRI add to ultrasound in the assessment of Disorders of sex development? Eur J Radiol 81: 2403-10.

23. Fritzsche PJ, Hricak H, Kogan BA, Winkler ML, Tanago EA (1987) Undescended testis: Value of MR imaging. Radiol 164: 169-73.

24. Kier R, McCarthy S, Rosenfield AT, Rosenfield NS, Rapoport S, et al. (1988) Nonpalpable testis in young boys: Evaluation with MR imaging. Radiology 169: 429-33.

25. Ivanov AV, Dewey C, Fahlenkamp D, Luning M (1994) MRI on non-tactile testes [MRT bei nichttastbaren Hoden]. Fortschr Rontgenstr 160: 249-53.

26. Chavhan GB, Parra DA, Oudjhana K, Miller SF, Babyn PS, et al. (2008) Imaging of Ambiguous Genitalia: Classification and Diagnostic Approach. Radiographics 28: 1891-904.

27. Kanemoto K, Hayashi Y, Kojima Y, Maruyama T, Ito M, et al. (2005) Accuracy of Ultrasonography and Magnetic Resonance Imaging in the Diagnosis of nonpalpable testis. Int J Urol 12: 668-72.

28. Biswas K, Kapoor A, Karak AK, Kripplani A, Gupta DK, et al. (2004) Imaging Intersex Disorders. J Pediatr Endo Met 17: 841-5.

29. Wong SC, Scott D, Lim A, Tandon S, Ebeling PR, et al. (2015) Mild Deficits of Cortical Bone in Young Adults With Klinefelter Syndrome or Anorchia Treated With Testosterone. J Clin Endocrinol Metab 100: 3581-9.

30. Oettel M, Hübler D, Patchev V (2003) Selected aspects of endocrine pharmacology of the aging male. Exp Gerontol 38: 189-98.

31. Foresta C, Calogero AE, Lombardo F, Lenzi A, Ferlin A, et al. (2015) Late-onset hypogonadism: beyond testosterone. Asian J Androl 17: 236-8.

32. Corona G, Rastrelli G, Monami M, Guay A, Buvat J, et al. (2011) Hypogonadism as a risk factor for cardiovascular mortality in men: a meta-analytic study. Eur J Endocrinol 165: 687-701.

33. Vescini F, Attanasio R, Balestrieri A, Bandeira F, Bonadonna S, et al. (2016) Italian association of clinical endocrinologist (AME) position statement: drug therapy of osteoporosis. J Endocrinol Invest 39: 807-34.

34. Isidori AM, Balercia G, Calogero AE, Corona G, Ferlin A, et al. (2015) Outcomes of androgen replacement therapy in adult male hypogonadism: recommendations from the Italian society of endocrinology. J Endocrinol invest 38: 103-12.

35. Abeyaratne MR, Aherne WA, Scott JES (1969) The vanishing testis. Lancet 2: 822-4.

36. Lin L, Philibert P, Ferraz-de-Souza B, Kelberman D, Homfray T, et al. (2007) Heterozygous missense mutations in steroidogenic factor 1 (SF1/Ad4BP, NR5A1) are associated with 46,XY disorders of sex development with normal adrenal function. J Clin Endocrinol Metab 92: 991-9.

37. Marcantonio SM, Fechner PY, Migeon CJ, Perlman EJ, Berkovitz GD (1994) Embryonic testicular regression sequence: a part of the clinical spectrum of 46,XY gonadal dysgenesis. Am J Med Genet 49: 1-5.

Submit your next manuscript to Annex Publishers and benefit from:

- **Easy online submission process**
- Rapid peer review process

\_ \_ \_ \_ \_ \_

- > Online article availability soon after acceptance for Publication
- > Open access: articles available free online
- > More accessibility of the articles to the readers/researchers within the field
- > Better discount on subsequent article submission

#### Submit your manuscript at

http://www.annexpublishers.com/paper-submission.php

- - - - -