Polyarticular Joint Pain in Adults: Evaluation and Differential Diagnosis

Zoë J. Foster, MD, Prisma Health – University of South Carolina, Columbia, South Carolina

Alvin Lee Day, MD, University of South Carolina School of Medicine, Columbia, South Carolina

Jesse Miller, MD, Penn State Health, State College, Pennsylvania

Polyarticular joint pain involves five or more joints and can be inflammatory or noninflammatory. Two of the most common causes of chronic polyarthritis are osteoarthritis, especially in older patients, and rheumatoid arthritis, which affects at least 0.25% of adults worldwide. The initial evaluation should include a detailed history of the patient's symptoms, with a focus on inflammation, location of pain, duration of symptoms, the presence of systemic symptoms, and any exposures to pathogens that could cause arthritis. Redness, warmth, or swelling in a joint is suggestive of synovitis and joint inflammation. A systematic approach to the physical examination that assesses for a pattern of joint involvement and presence of synovitis can help narrow the differential diagnosis. Laboratory tests, joint aspiration, and imaging studies should be used to confirm a suspected diagnosis. Rheumatoid factor and cyclic citrullinated peptide antibody tests are helpful when there is concern for rheumatoid arthritis. Although magnetic resonance imaging is highly sensitive in identifying erosive bony changes and inflammation, conventional radiography remains the standard for the initial imaging evaluation of rheumatoid arthritis. Point-of-care musculoskeletal ultrasonography can also be a useful tool to detect findings that support a diagnosis of inflammatory arthritis. (*Am Fam Physician*. 2023;107(1):42-51. Copyright © 2023 American Academy of Family Physicians.)

Arthritis, defined as joint inflammation, affects nearly 1 in 4 adults in the United States. Two of the most common causes of chronic polyarthritis are osteoarthritis, especially in older patients, and rheumatoid arthritis (RA), which affects at least 0.25% of adults worldwide.² Most people in the United States with arthritis have osteoarthritis, which is a noninflammatory condition. Although inflammatory arthritis is uncommon, studies show that adults presenting to primary care with musculoskeletal symptoms often report joint pain, stiffness, or swelling that could be consistent with inflammatory arthritis.3 The diagnosis of inflammatory arthritis in the primary care setting is challenging. When a patient presents with polyarticular pain (involving five or more joints), a systematic approach to the diagnosis including history, physical examination, laboratory analysis, and imaging is critical because the diagnosis is rarely made by any single measure.4

History

INFLAMMATION

The presence of inflammation in multiple painful joints largely differentiates inflammatory arthritis (common

This clinical content conforms to AAFP criteria for CME. See CME Quiz on page 15.

Author disclosure: No relevant financial relationships.

etiologies include RA, gout, and chronic calcium pyrophosphate deposition disease [pseudogout]) from osteoarthritis. Duration of symptoms can help narrow the differential diagnosis (*Figure 1, Table 1,*^{5,6} and *Table 2*^{5,7-10}). Inflammation can further be assessed by asking the patient about swelling, redness, and warmth.¹¹ Additional evidence of joint inflammation includes prolonged morning stiffness (one hour or more), pain at night, or gelling phenomenon (stiffness after inactivity).¹¹

Although inflammation may be localized to the joints, in rheumatic diseases, extra-articular or systemic features are often present. Rashes are a common extra-articular finding that can provide pathognomonic support for a diagnosis such as plaques in psoriasis or erythema chronicum migrans in Lyme disease. Constitutional findings such as fatigue, fever, malaise, or weight loss are also common. Other possible extra-articular features include dry eyes or mouth, dysphagia, gastrointestinal symptoms, interstitial lung disease, lymphadenopathy, mucosal ulceration, muscle weakness, ocular inflammation, photosensitivity, pleural or pericardial effusions, and Raynaud phenomenon¹¹ (*Table 1*^{5,6} and *Table 2*^{5,7-10}). Patients with more diffuse pain and muscle rather than joint involvement may have fibromyalgia (*Figure 1*).

DURATION

The differential diagnosis can vary depending on the duration of symptoms; however, there is no consensus on the time frame for acute vs. chronic arthritis. With that in mind,

Downloaded from the American Family Physician website at www.aafp.org/afp. Copyright © 2023 American Academy of Family Physicians. For the private, non-commercial use of one individual user of the website. All other rights reserved. Contact copyrights@aafp.org for copyright questions and/or permission requests.

POLYARTICULAR JOINT PAIN

using a symptom duration of six weeks or more is a reasonable cutoff for defining chronic symptoms because that is used in the classification criteria for RA, which is the most common autoimmune inflammatory arthritis in adults. 12-14 However, if the duration of symptoms is less than six weeks but the clinical scenario is suggestive of an early inflammatory polyarthritis, referral to a rheumatologist should not be delayed because early treatment in these cases can affect long-term outcomes.15

around the joint. Patients with joint inflammation may hold the joint in partial flexion to reduce the joint volume and thus pain in the joint.⁵

Spondyloarthropathies are more often associated with enthesitis, dactylitis, and inflammatory low back pain compared with RA. 7,8 Enthesitis indicates inflammation at the site where a tendon or ligament attaches to bone (an enthesis).²¹ Swelling, warmth, and pain may be noted on examination.

EXPOSURES

A detailed history should include questions about any potential exposures as a cause of joint pain.16 Travel history may reveal potential contact with ticks carrying Lyme disease or other regional pathogens.¹⁷ Sexual or blood exposure history can identify risk for HIV, hepatitis Cinfection, or other sexually transmitted infections that could cause arthropathy.16 Review of medication use, such as certain antimicrobials, dipeptidyl-peptidase-4 inhibitors, and isotretinoin, can reveal potential causes of vasculitis or drug-induced syndromes.¹⁸ Additionally, occupational history may lead to concern for chemical exposures and related conditions such as lead toxicity.19

JOINT INVOLVEMENT

Inflammatory arthritis tends to have specific joint predilection depending on the underlying etiology (Table 36,20). Assessing the pattern of joint involvement, including location, symmetry, and number of joints involved, helps narrow the differential diagnosis.5 This may be complicated by overlap between disease processes; therefore, identifying unique factors is paramount. For instance, RA is typically a symmetrical inflammatory polyarthritis with a predilection toward the metacarpophalangeal and proximal interphalangeal joints, whereas spondyloarthropathies (e.g., ankylosing spondylitis, psoriatic arthritis, inflammatory bowel disease-associated arthritis) tend to be more asymmetrical and affect only a few joints.

Physical Examination

Assessment for warmth, redness, and swelling in addition to joint pain is important on examination of a joint. Redness is frequently seen with crystalline and infectious arthritis. Patients with arthritis may also have limited range of motion in the joint as well as decreased muscle strength

BEST PRACTICES IN RHEUMATOLOGY

Recommendations From Choosing Wisely

Recommendation

Do not test for Lyme disease as a cause of musculoskeletal symptoms without a history of exposure and appropriate examination findings.

Sponsoring organization

American College of Rheumatology, American Academy of Pediatrics - Section on Rheumatology

Source: For more information on Choosing Wisely, see https://www.choosing wisely.org. For supporting citations and to search Choosing Wisely recommendations relevant to primary care, see https://www.aafp.org/pubs/afp/collections/ choosing-wisely.html.

FIGURE 1

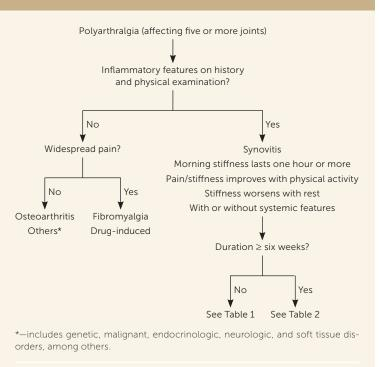

General approach to polyarticular pain.

TABLE 1

Differential Diagnosis for Acute Inflammatory Polyarthritis

Gonorrhea – bacteremic spread occurs in 0.5% to 3% of infected patients causing arthritis-dermatitis syndrome or purulent arthritis; rash, if present, is typically short-lived, painless pustules located on the distal extremities, often with only two to 10 lesions present Infectious endocarditis – systemic symptoms including fever/chills and weight loss; heart murmur in 85% of patients Lyme disease – associated with erythema chronicum migrans (bull's eye rash) Meningitis – arthritis is rare in meningitis; flulike symptoms, stiff neck, photophobia, rash Rheumatic fever – arthritis is an early manifestation; arthritis is more common in teens and young adults (80%) than in children (65%)
Gout – rare to have extra-articular manifestations in acute/early disease Pseudogout
Inflammatory bowel disease—associated arthritis Polymyalgia rheumatica Psoriatic arthritis Reactive arthritis Rheumatoid arthritis Systemic lupus erythematosus
Cutaneous manifestations (e.g., erythema nodosum) occur in about 25% of patients and are often an early finding; swelling usually occurs in the soft tissue around the joints and not in the joints themselves; hild lymphadenopathy
HIV – flulike illness, pruritic erythematous rash, mouth ulcers, swollen lymph nodes Parvovirus B19 – slapped cheeks appearance, fever, rhinitis, headache Viral hepatitis – jaundice, abdominal pain, elevated liver function test results
Autoinflammatory disease Inflammatory myositis Other spondyloarthropathies Sjögren syndrome

Dactylitis, or sausage digit, refers to diffuse fusiform swelling of a digit.²² In acute cases, there is redness and pain in addition to the swelling. Dactylitis most commonly occurs in the fingers and in the third and fourth toes in psoriatic arthritis.⁸

SMALL JOINTS

Many polyarticular processes involve small joints (i.e., fingers and toes or wrists in the case of RA), and a systematic approach to their evaluation is prudent. The initial inspection should assess for evidence of swelling, erythema, synovitis, or dactylitis. The presence of skin findings such as psoriatic plaques or dystrophic nails (e.g., nail pitting in psoriatic disease) should be noted. The fingers should be examined for bony enlargement at the proximal interphalangeal joints (Bouchard nodes) and distal interphalangeal joints (Heberden nodes) that indicate osteoarthritis. Rheumatoid nodules are often found where there are pressure points. Tophi are found in the soft tissues, including the helix of the ear and around articular structures. On palpation, synovitis will consist of boggy swelling over the joint²³ (Figure 2). Synovitis of the metacarpophalangeal joints can be detected on ballottement with a two-finger approach, which detects a dorsal boggy swelling between the palpating fingers²⁴ (Figure 3). Passive and resisted active range of motion tests can be performed to help localize pathology to intra-articular or extra-articular structures, respectively.11

LARGE JOINTS

The approach to large joints should begin with inspection, assessing for erythema, swelling, skin changes (e.g., overlying cellulitis, which might suggest an underlying septic joint), or obvious deformity.²⁵ Warmth, signs of periarticular involvement, or evidence of effusion or bursitis can be detected with palpation. Warmth in a joint is best assessed using the back of the examining hand. In a patient with no joint concerns, as the hand is moved from the shin to the patella, the examiner will note that the knee joint is cooler than the rest of the leg. Examination of strength and active and passive range of motion can help assess functional impairment. Special tests such as the log roll in the hip examination (passive internal and external rotation of the extended leg in a relaxed, supine patient) can help evaluate hip pathology (e.g., septic arthritis), and the

TABLE 2

Differential Diagnosis of Chronic Inflammatory Polyarthritis With Distinguishing Extra-Articular or Systemic Features

Diagnosis	Distinguishing extra-articular and systemic features	Age and sex predominance
Calcium pyrophosphate deposition disease (pseudogout)	Associated with hemochromatosis, hyperparathyroidism, hypomagnesemia, hypophosphatemia	Older adults, no sex predominance
Gout	Subcutaneous tophi possible in joints, ears, olecranon bursae, finger pads, tendons	Men 30 to 60 years of age
Inflammatory bowel disease—associated arthritis	History of inflammatory bowel disease, weight loss, fatigue	No specific age or sex
Polymyalgia rheumatica	Aching and weakness of the shoulder girdle; flulike symptoms	More common in women than men; onset typically between 50 and 70 years of age
Psoriatic arthritis	Psoriatic skin lesions (papular erythematous plaques topped with a silvery scale), nail lesions (including pits and onycholysis)	No specific age or sex
Reactive arthritis	Often associated with gastrointestinal or genitourinary infections	No specific age or sex
Rheumatoid arthritis	Can involve dermatologic (nodules, lymphedema); ophthalmologic (uveitis); pulmonary (interstitial lung disease, effusion); cardiovascular (effusion, arrhythmias); gastrointestinal (xerostomia); neurologic (peripheral nerve entrapment); and hematologic (lymphadenopathy, leukopenia) systems	Women 30 to 60 years of age Men older than 60 years
Sjögren syndrome	Sicca symptoms	Women 30 to 50 years of age
Systemic lupus erythematosus	Arthritis in proximal interphalangeal joints and knees; variable presentation	Young women of child- bearing age
Others (autoinflammatory disease, inflammatory myositis, other spondyloarthropathies, systemic sclerosis, systemic vasculitis)	_	_
Information from references 5 and 7-10.		

Lachman test in the knee examination can evaluate for anterior cruciate ligament injury, thus narrowing the differential diagnosis.

Workup

LABORATORY TESTING

The diagnosis of inflammatory arthritis is largely based on the history and physical examination, with laboratory findings or biomarkers serving to confirm the clinical impression.⁵ For example, in patients with musculoskeletal symptoms, Lyme disease testing should be performed only if there is a reported history of exposure or other consistent symptoms are present such as an erythema chronicum migrans (i.e., bull's eye rash).²⁶

Although elevations in erythrocyte sedimentation rate and C-reactive protein level are not diagnostically specific, they can be helpful to suggest inflammatory arthritis in the correct clinical context, for example, when synovitis and erythema are present on physical examination.¹¹ Conversely, even in septic arthritis, the lack of elevated erythrocyte sedimentation rate and C-reactive protein level is not sufficient to rule out infection if there is clinical concern.²⁷

Rheumatoid factor is not specific for RA and is present in other autoimmune and inflammatory diseases. Approximately 30% of people with established RA test negative for rheumatoid factor, and rheumatoid factor is present in more than 25% of healthy people older than 85 years. Cyclic citrullinated peptide antibody testing has a higher positive predictive value for RA than rheumatoid factor. When suspicion is high for RA, rheumatoid factor, cyclic citrullinated peptide antibody, erythrocyte sedimentation rate, and C-reactive protein tests should be ordered.

Likewise, antinuclear antibodies are a hallmark of many rheumatic conditions, including Sjögren syndrome, systemic lupus erythematosus, mixed connective tissue disease, and systemic sclerosis, but they may also be present in

Causes of Chronic Inflammatory Polyarthritis With Typical Musculoskeletal Patterns

Psoriatic arthritis

IBD-associated arthritis

Rheumatoid arthritis

Distal interphalangeal	CO ASIMO 22	Colonia 22	03.65mm. 22
Proximal interphalangeal	Χ	X	Χ
Metacarpophalangeal	X	X	X
Wrist	X	X	Х
Elbow	Χ		Χ
Glenohumeral	Χ		Χ
Cervical	Χ	Χ	
Vertebral		Χ	Χ
Sacroiliac		X	Χ
Hip	Χ	X	Χ
Knee	X	X	X
Ankle	Χ	X	X
Midfoot			
Metatarsophalangeal	X	X	X
Toe interphalangeal		X	Χ
Pelvic girdle			
Shoulder girdle			
Enthesitis		Χ	Χ
Dactylitis		Χ	Χ

Note: Other condictions, such as autoinflammatory diseases, inflammatory myositis, other spondyloarthropathies, systemic sclerosis, and systemic vasculitis, have a more varied presentation.

CPPD = calcium pyrophosphate deposition disease; IBD = inflammatory bowel disease.

Illustrations by Dave Klemm

Information from references 6 and 20.

^{*—} First metatarsophalangeal joint.

 $[\]dagger-$ Bilateral and includes periarticular structures.

Polyarticular gout	CPPD (pseudogout)	Polymyalgia rheumatica	Reactive arthritis
Oth Adaptive 2	0.0 Silanan 22	60. Silman 22	Oli dimen 22
X			
X	V	V	
X X	X X	X X	X
X	X	۸	^
^	X		
	X	X	X
			X
			Χ
	Χ		
X	X	X	Χ
X	X		X
Χ	X		
X*			
			X
		X _†	
		X _†	
			X
			Χ

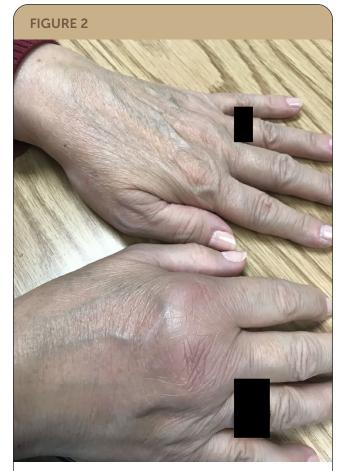

A patient with psoriatic arthritis presenting with second and third metacarpophalangeal joint synovitis in the right hand. There is mild erythema and swelling in the right hand compared with the unaffected left hand.

many nonrheumatic diseases, such as HIV and hepatitis C infection, autoimmune thyroid diseases, and autoimmune liver diseases.³⁰ Low titer antinuclear antibodies (1:40) are present in approximately 30% of healthy people.³¹ Presence of antinuclear antibodies itself, regardless of titer, does not necessarily indicate that an autoimmune disease is present.

Although psoriatic arthritis develops in about 24% of people with psoriasis, there are no specific validated tests for psoriatic arthritis.³²

JOINT ASPIRATION

In septic arthritis, which more often affects only one joint, Gram stain with culture of synovial fluid is the standard method for diagnosis although cultures may only be positive in up to 82% of cases. 33 A higher white blood cell count in synovial fluid increases the likelihood ratio of septic arthritis; patients with a synovial white blood cell count 25,000 per μL (25 \times 10 9 per L) or greater have a likelihood ratio of 2.9, compared with a likelihood ratio of 28.0 for those with a synovial white blood cell count greater than 100,000 per μL

FIGURE 3

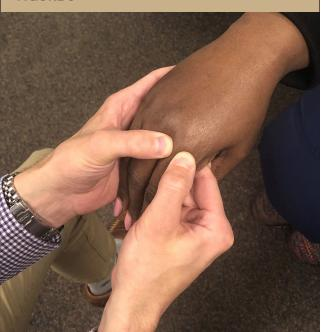

Metacarpophalangeal joint two-finger examination technique. The metacarpophalangeal joint is in flexion at approximately 45 degrees. The hand is palpated along the lateral and medial margins of the metacarpophalangeal joint. Synovitis will feel boggy and thickened compared with an unaffected joint, and palpation may elicit tenderness.

 $(100\times10^9$ per L). 33 In cases of noninflammatory arthritis, the white blood cell count typically ranges from 200 to 2,000 per μL (0.2 to 2×10^9 per L). Reactive arthritis is an inflammatory arthritis that typically occurs within one month of an infection (often genitourinary or gastrointestinal). 9 However, unlike septic arthritis, the synovial fluid in reactive arthritis is sterile.

Polyarticular gout can present a diagnostic dilemma, especially when involving atypical joints.³⁴ It is often associated with comorbidities and untreated disease.³⁵ Careful attention to a history of intermittent arthritis and a physical examination for tophi are imperative.³⁶ In gout and pseudogout, the presence of crystals in synovial fluid is considered the diagnostic standard. Therefore, effort should be made to obtain a synovial fluid specimen for analysis. Absence of crystals on analysis does not rule out gout or pseudogout if there is high clinical suspicion. In classic monoarticular gout, a clinical prediction rule can be used for diagnosis when aspiration is not possible^{37,38} (https://www.mdcalc.com/acute-gout-diagnosis-rule).

IMAGING

Imaging for polyarticular pain can be helpful in supporting a diagnosis. It is important to view imaging as an extension of the history and physical examination, not a replacement for it.

POLYARTICULAR JOINT PAIN

Classically, radiography has been the preferred standard for imaging and can show erosive changes from RA³⁹ (Figure 4). It is commonly used because it is cost-effective and widely available. Whereas radiography is not as sensitive to the

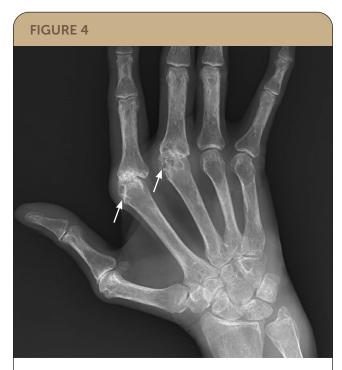

Marginal erosions of the second and third metacarpal heads (arrows) in rheumatoid arthritis.

early stages of rheumatologic disease, 40 ultrasonography can detect early changes and assess the surrounding synovium and soft tissue structures⁴¹ (Figure 5). Other benefits of ultrasonography are cost-effectiveness and lack of radiation.⁴¹ Magnetic resonance imaging is less commonly used but is highly sensitive for erosive changes and inflammation, in addition to being able to evaluate surrounding tissue,42 but its use is limited by availability and cost.

Radiographic findings suggestive of osteoarthritis include marginal osteophytes, subchondral sclerosis, subchondral cysts, and joint space narrowing (often asymmetrical in primary osteoarthritis).43 Early changes of RA include soft tissue swelling and juxta-articular osteopenia. The earliest erosions in the metacarpophalangeal joints occur where the joint capsule synovium directly contacts the bone, often referred to as a marginal erosion⁴⁴ (Figure 4). Late changes include diffuse osteoporosis, large subchondral erosions, uniform joint space loss, and joint subluxation.⁴⁵

Although the clinical findings of psoriatic arthritis can be similar to RA, some findings on radiography are distinct. Marginal erosions can be seen initially but may progress to also involve the central portion of the joint, 46 leading to a pencil-in-cup erosion (erosion/osteolysis causing a pointed phalanx that articulates with a cup- or saucer-shaped erosion on an adjacent phalanx). In addition to destructive changes, bone proliferation can also occur, which may be juxta-articular or along the shaft of the bone. 46,47

For patients with tophaceous or polyarticular gout, well-defined (rat bite) erosions with sclerotic margins and overhanging edges may be visible on radiography, although

FIGURE 5

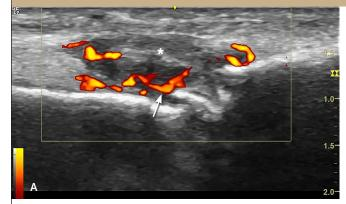

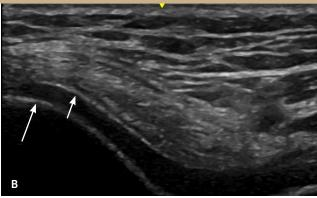

Ultrasound findings. (A) Metatarsophalangeal joint synovitis in rheumatoid arthritis. Arrow shows power Doppler signal within synovium indicating active synovitis. Asterisk marks area of synovial thickening. (B) Gout. Abnormal hyperechoic band representing monosodium urate deposition (short arrow) overlying the superficial margin of the femoral cortex (long arrow), known as a double contour sign.

SORT: KEY RECOMMENDATIONS FOR PRACTICE

Clinical recommendation	Evidence rating	Comments
Presence of redness, swelling, and warmth with prolonged morning stiffness, pain at night, or stiffness at rest helps confirm an inflammatory joint condition. ¹¹	С	Expert opinion
The pattern of joint involvement, including location, symmetry, and number of involved joints, helps narrow the differential diagnosis in inflammatory arthritis. ⁵	С	Expert opinion
Laboratory findings or biomarkers should be used to confirm the clinical impression, based on the history and physical examination. ⁵	С	Expert opinion/American College of Rheumatology Choosing Wisely recommendations
Unless history of exposure or symptoms consistent with Lyme disease are present, routine testing for Lyme disease in the setting of musculo-skeletal symptoms is not recommended. ²⁶	С	Expert opinion/American College of Rheumatology Choosing Wisely recommendations
Radiography should be performed before consideration of magnetic resonance imaging in patients presenting with polyarthritis. For physicians proficient with musculoskeletal ultrasonography, specific findings on ultrasonography can help support the diagnosis of inflammatory polyarthritis, especially in early disease. 39,41	С	Expert opinion

A = consistent, good-quality patient-oriented evidence; B = inconsistent or limited-quality patient-oriented evidence; C = consensus, disease-oriented evidence, usual practice, expert opinion, or case series. For information about the SORT evidence rating system, go to https://www.aafp.org/afpsort.

findings in early disease are often minimal or absent.¹⁰ Gout findings on ultrasonography include an abnormal hyperechoic band overlying the superficial margin of hyaline cartilage (double contour sign; *Figure 5*), as well as tophi, monosodium urate aggregates, and erosions.⁴⁸

This article updates previous articles on this topic by Pujalte and Albano-Aluquin 49 and Richie and Francis. 50

Data Sources: PubMed was searched using the key terms polyarticular arthritis, differential diagnosis, clinical laboratory techniques, gout, rheumatoid arthritis, septic arthritis, reactive arthritis, lupus, pseudogout, psoriasis, gonorrhea, and Lyme disease. ClinicalKey was searched using the term osteoarthritis. Essential Evidence Plus was searched using the terms osteoarthritis, septic or pyogenic, and polyarthritis. Search dates: July 2021, January 2022, and September 22, 2022.

The authors thank Karen McMullen of the University of South Carolina School of Medicine Library for her assistance with the literature search and in procuring articles. The authors also thank Dr. James Fant and Dr. Mark Greenberg from Prisma Health Rheumatology for their review and edits to the manuscript.

The Authors

ZOË J. FOSTER, MD, FAAFP, is program director of the Primary Care Sports Medicine Fellowship in the Department of Family and Preventive Medicine at Prisma Health – University of South Carolina, Columbia.

ALVIN LEE DAY, MD, RMSK, is a rheumatologist at Columbia (S.C.) Veterans Affairs Health Care System and an assistant professor of clinical internal medicine at the University of

South Carolina School of Medicine. At the time this article was written, Dr. Day was a clinical assistant professor in the Division of Rheumatology at Prisma Health – University of South Carolina.

JESSE MILLER, MD, is an assistant professor in the Department of Orthopedics and Rehabilitation and Division of Sports Medicine/Department of Family and Community Medicine at Penn State Health, State College, Pa. At the time this article was written, Dr. Miller was assistant program director of the Primary Care Sports Medicine Fellowship in the Department of Family and Preventive Medicine at Prisma Health – University of South Carolina.

Address correspondence to Zoë J. Foster, MD, FAAFP, Prisma Health - University of South Carolina, 3209 Colonial Dr., Columbia, SC 29203 (email: zoe.foster@uscmed.sc.edu). Reprints are not available from the authors.

References

- Barbour KE, Helmick CG, Boring M, et al. Vital signs: prevalence of doctor-diagnosed arthritis and arthritis-attributable activity limitation United States, 2013-2015. MMWR Morb Mortal Wkly Rep. 2017;66(9):246-253.
- 2. Cross M, Smith E, Hoy D, et al. The global burden of rheumatoid arthritis: estimates from the global burden of disease 2010 study. *Ann Rheum Dis.* 2014;73(7):1316-1322.
- Hider SL, Muller S, Helliwell T, et al. Symptoms associated with inflammatory arthritis are common in the primary care population: results from the joint symptoms survey. *Rheumatology (Oxford)*. 2019;58(11): 2009-2014.
- Alpay-Kanıtez N, Çelik S, Bes C. Polyarthritis and its differential diagnosis. Eur J Rheumatol. 2018;6(4):167-173.
- 5. Dao K, Cush JJ. Acute polyarthritis. Best Pract Res Clin Rheumatol. 2006;20(4):653-672.

POLYARTICULAR JOINT PAIN

- 6. Firestein GS, Budd RC, Gabriel SE, et al., eds. Firestein and Kelley's Textbook of Rheumatology. 11th ed. Elsevier; 2021.
- 7. Sparks JA. Rheumatoid arthritis. Ann Intern Med. 2019;170(1):ITC1-ITC16.
- 8. Ritchlin CT, Colbert RA, Gladman DD. Psoriatic arthritis [published correction appears in N Engl J Med. 2017;376(21):2097]. N Engl J Med. 2017;376(10):957-970
- 9. Selmi C, Gershwin ME. Diagnosis and classification of reactive arthritis. Autoimmun Rev. 2014;13(4-5):546-549.
- 10. Nakayama DA, Barthelemy C, Carrera G, et al. Tophaceous gout: a clinical and radiographic assessment. Arthritis Rheum. 1984;27(4):468-471.
- 11. American College of Rheumatology Ad Hoc Committee on Clinical Guidelines. Guidelines for the initial evaluation of the adult patient with acute musculoskeletal symptoms. Arthritis Rheum. 1996;39(1):1-8.
- 12. Helmick CG, Felson DT, Lawrence RC, et al.; National Arthritis Data Workgroup. Estimates of the prevalence of arthritis and other rheumatic conditions in the United States. Part I. Arthritis Rheum. 2008; 58(1):15-25.
- 13. Singh JA, Saag KG, Bridges SL Jr., et al. 2015 American College of Rheumatology guideline for the treatment of rheumatoid arthritis. Arthritis Rheumatol. 2016;68(1):1-26.
- 14. Aletaha D, Neogi T, Silman AJ, et al. 2010 rheumatoid arthritis classification criteria: an American College of Rheumatology/European League Against Rheumatism collaborative initiative. Arthritis Rheum. 2010;62(9):
- 15. Combe B, Landewe R, Daien CI, et al. 2016 update of the EULAR recommendations for the management of early arthritis. Ann Rheum Dis. 2017;76(6):948-959.
- 16. El-Gabalawy HS, Duray P, Goldbach-Mansky R. Evaluating patients with arthritis of recent onset: studies in pathogenesis and prognosis. JAMA. 2000;284(18):2368-2373
- 17. Herrero LJ, Taylor A, Wolf S, et al. Arthropod-borne arthritides. Best Pract Res Clin Rheumatol. 2015;29(2):259-274
- 18. Adwan MH. An update on drug-induced arthritis. Rheumatol Int. 2016; 36(8):1089-1097
- 19. Ludwig GD. Saturnine gout; a secondary type of gout. AMA Arch Intern Med. 1957;100(5):802-812.
- 20. Hochberg MC, Silman A, Smolen J, et al., eds. Rheumatology. 7th ed.
- 21. Kaeley GS, Eder L, Aydin SZ, et al. Enthesitis: a hallmark of psoriatic arthritis. Semin Arthritis Rheum. 2018;48(1):35-43.
- 22. Kaeley GS, Eder L, Aydin SZ, et al. Dactylitis: a hallmark of psoriatic arthritis. Semin Arthritis Rheum. 2018;48(2):263-273
- 23. Stone MA, White LM, Gladman DD, et al. Significance of clinical evaluation of the metacarpophalangeal joint in relation to synovial/bone pathology in rheumatoid and psoriatic arthritis detected by magnetic resonance imaging. J Rheumatol. 2009;36(12):2751-2757.
- 24. Omair MA, Akhavan P, Naraghi A, et al. The dorsal 4-finger technique: a novel method to examine metacarpophalangeal joints in patients with rheumatoid arthritis. J Rheumatol. 2018;45(3):329-334.
- 25. Chapter 3: The general musculoskeletal examination. In: Lawry GV, ed. Systematic Musculoskeletal Examinations. McGraw Hill; 2012. Accessed August 17, 2022. https://accessmedicine.mhmedical.com/content. aspx?bookid=384§ionid=41842862
- 26. Rouster-Stevens KA, Ardoin SP, Cooper AM, et al.; American College of Rheumatology Pediatric Rheumatology Core Membership Group. Choosing Wisely: the American College of Rheumatology's top 5 for pediatric rheumatology. Arthritis Care Res (Hoboken). 2014;66(5): 649-657.
- 27. Chan BY, Crawford AM, Kobes PH, et al. Septic arthritis: an evidence-based review of diagnosis and image-guided aspiration. AJR Am J Roentgenol. 2020;215(3):568-581.

- 28. Wu CY, Yang HY, Luo SF, et al. From rheumatoid factor to anticitrullinated protein antibodies and anti-carbamylated protein antibodies for diagnosis and prognosis prediction in patients with rheumatoid arthritis. Int J Mol Sci. 2021;22(2):686.
- 29. Tenstad HB, Nilsson AC, Dellgren CD, et al. Use and utility of serologic tests for rheumatoid arthritis in primary care. Dan Med J. 2020;67(2): A05190318
- 30. Shmerling RH. Autoantibodies in systemic lupus erythematosus—there before you know it. N Engl J Med. 2003;349(16):1499-1500.
- 31. Tan EM, Feltkamp TE, Smolen JS, et al. Range of antinuclear antibodies in "healthy" individuals. Arthritis Rheum. 1997;40(9):1601-1611.
- 32. Rida MA, Chandran V. Challenges in the clinical diagnosis of psoriatic arthritis. Clin Immunol. 2020;214:108390.
- 33. Margaretten ME, Kohlwes J, Moore D, et al. Does this adult patient have septic arthritis? JAMA. 2007;297(13):1478-1488.
- 34. Martins D, Tonon CR, Pacca RL, et al. Gout storm. Am J Case Rep. 2021; 22:e932683.
- 35. Pascual E, Andrés M, Vázquez-Mellado J, et al. Severe gout: strategies and innovations for effective management. Joint Bone Spine. 2017; 84(5):541-546.
- 36. Raddatz DA, Mahowald ML, Bilka PJ. Acute polyarticular gout. Ann Rheum Dis. 1983;42(2):117-122.
- 37. Janssens HJEM, Fransen J, van de Lisdonk EH, et al. A diagnostic rule for acute gouty arthritis in primary care without joint fluid analysis. Arch Intern Med. 2010;170(13):1120-1126.
- 38. Newberry SJ, FitzGerald JD, Motala A, et al. Diagnosis of gout: a systematic review in support of an American College of Physicians clinical practice guideline. Ann Intern Med. 2017;166(1):27-36.
- 39. Kgoebane K, Ally MMTM, Duim-Beytell MC, et al. The role of imaging in rheumatoid arthritis. SA J Radiol. 2018;22(1):1316.
- 40. Perez-Ruiz F, Dalbeth N, Urresola A, et al. Imaging of gout: findings and utility. Arthritis Res Ther. 2009;11(3):232.
- 41. Kaeley GS, Bakewell C, Deodhar A. The importance of ultrasound in identifying and differentiating patients with early inflammatory arthritis: a narrative review. Arthritis Res Ther. 2020;22(1):1
- 42. Forney MC, Winalski CS, Schils JP. Magnetic resonance imaging of inflammatory arthropathies of peripheral joints. Top Magn Reson Imaging. 2011;22(2):45-59
- 43. Altman RD, Gold GE. Atlas of individual radiographic features in osteoarthritis, revised. Osteoarthritis Cartilage. 2007;15(suppl A):A1-A56.
- 44. Schett G, Gravallese E. Bone erosion in rheumatoid arthritis: mechanisms, diagnosis and treatment. Nat Rev Rheumatol. 2012;8(11):656-664.
- 45. van der Heijde DM. Plain x-rays in rheumatoid arthritis: overview of scoring methods, their reliability and applicability. Baillieres Clin Rheumatol. 1996;10(3):435-453.
- 46. van der Heijde D, Sharp J, Wassenberg S, et al. Psoriatic arthritis imaging: a review of scoring methods. Ann Rheum Dis. 2005;64(suppl 2):
- 47. Taylor W, Gladman D, Helliwell P, et al.; CASPAR Study Group. Classification criteria for psoriatic arthritis: development of new criteria from a large international study. Arthritis Rheum. 2006;54(8):2665-2673
- 48. Gutierrez M, Schmidt WA, Thiele RG, et al.; OMERACT Ultrasound Gout Task Force group. International consensus for ultrasound lesions in gout: results of Delphi process and web-reliability exercise. Rheumatology (Oxford). 2015;54(10):1797-1805.
- 49. Pujalte GGA, Albano-Aluquin SA. Differential diagnosis of polyarticular arthritis. Am Fam Physician. 2015;92(1):35-41.
- 50. Richie AM, Francis ML. Diagnostic approach to polyarticular joint pain [published corrections appear in Am Fam Physician. 2006;73(7):1153, and Am Fam Physician. 2006;73(5):776]. Am Fam Physician. 2003;68(6): 1151-1160