Cardiac Auscultation

1. Auscultatory findings have modest sensitivity and specificity for cardiac hemodynamic parameters:
 - a) S3: ~ 95% specificity & 30%-50% sensitivity for EF<50% or LV filling pressures>15mmHg. S4 is less diagnostic
 - b) Crackles on pulm exam in pts w/ dyspnea is not specific for ↑ LV filling pressures; may be absent in chronic CHF
 - c) In VHD, auscultation helps establish disease, not severity. Severe AS may be missed on PE
2. Auscultatory skills are difficult to teach and skill levels are low: 20%-24% of cardiac findings recognized by trainees in internal or family medicine; & 35% after intensive training
3. Acoustic stethoscopes rely on transmission of sound from the pt's chest wall, through the stethoscope tubes, and to the ear: a process prone to sound loss and resonance effects
4. Electronic stethoscope has a receiver with filtering circuitry to ↓ ambient noise and amplification control to ↑ recognition of low-amplitude signals; with a choice of frequency range, providing better separation of high-frequency (100-500 Hz) and low-frequency (<200 Hz) signals than an acoustic stethoscope. Complex models allow storage & playback, external digital recording and transmission of heart sounds to other stethoscopes

Grade	Description
Grade 1	Murmur heard with stethoscope, but not at first
Grade 2	Faint murmur heard with stethoscope on chest wall
Grade 3	Murmur heard with stethoscope on chest wall, louder than grade 2 but without a thrill
Grade 4	Murmur associated with a thrill
Grade 5	Murmur heard with just the rim of the stethoscope held against the chest
Grade 6	Murmur heard with the stethoscope held away and in from the chest wall



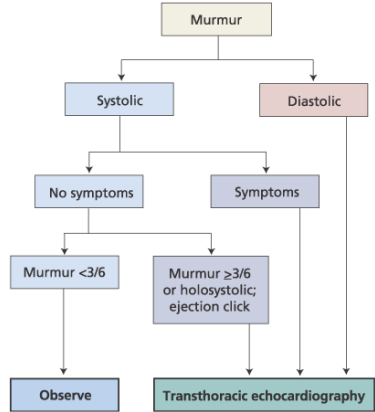

Maneuver	Hemodynamic Effect	Murmur Effect
Normal respiration	Transient increase in venous filling during inspiration	Increases right-sided murmurs
Passive leg elevation	Increases venous return (transient increase in LV size and preload)	Increases right-sided murmurs; decreases murmur of HOCM and MVP
Stand to squat	Increases venous return (transient increase in LV size and preload)	Increases right-sided murmurs; decreases murmur of HOCM and MVP
Squat to stand	Decreases venous return (transient decrease in LV size and preload)	Increases murmur of HOCM; moves midsystolic click of MVP closer to S ₁ and increases murmur of MVP; decreases AS murmur
Valsalva	Decreases venous return (transient decrease in LV size, preload, and relative systemic hypotension)	Increases murmur of HOCM; moves midsystolic click of MVP closer to S ₁ and decreases murmur of MVP
Isometric handgrip exercise	Increases afterload	Increases murmur of MR and VSD; decreases murmur of HOCM; decreases AS murmur
Inhaled amyl nitrate	Decreases afterload	Decreases murmur of MR and VSD; no change to AS murmur

Systolic Cardiac Sounds

Normal Physiologic Splitting



Audible Expiratory Splitting

Expiration

Inspiration

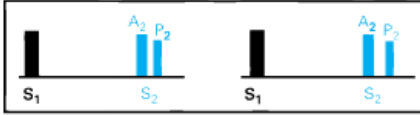

Wide physiologic splitting

PS; RBBB; MR; VSD. ASD if fixed splitting

Reversed splitting

LBBB, RV pacing; HOCM; Severe AS, CHF

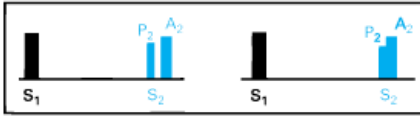

Narrow physiologic splitting (4 P2)

PH



Midsystolic Click of MVP




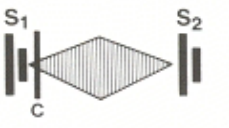
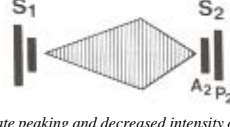
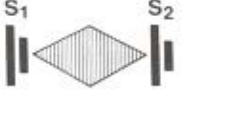

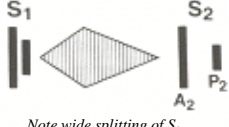
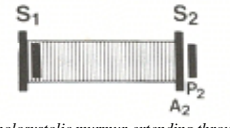
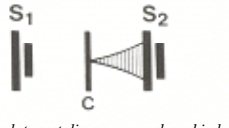
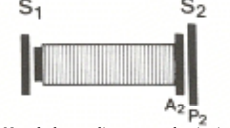
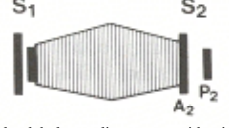
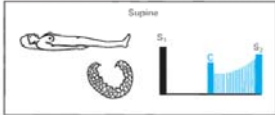

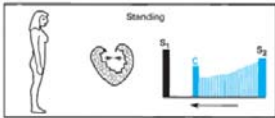

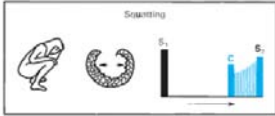

Ejection Clicks



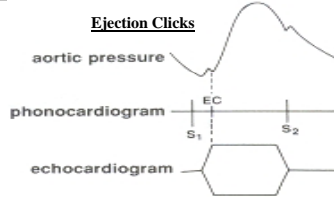

Ejection clicks are early systolic sounds found in association with

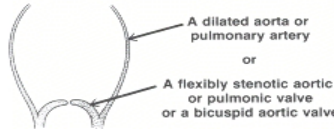

Systolic Cardiac Murmurs

<p>A Functional systolic ejection murmur</p>  <p><i>Note early peaking</i></p>	<p>B Mild aortic valvular stenosis</p>  <p><i>Note relatively early peaking and systolic ejection click</i></p>
<p>C Severe aortic stenosis</p>  <p><i>Note late peaking and decreased intensity of A₂</i></p>	<p>D Hypertrophic obstructive cardiomyopathy</p> 
<p>E Severe pulmonary valvular stenosis</p>  <p><i>Note late peaking with murmur extending through A₂ and delayed appearance of P₂</i></p>	<p>F Atrial septal defect</p>  <p><i>Note wide splitting of S₂</i></p>
<p>G Uncomplicated mitral regurgitation</p>  <p><i>Note holosystolic murmur extending through A₂</i></p>	<p>H Mitral valve prolapse</p>  <p><i>Note late systolic murmur ushered in by midsystolic click</i></p>
<p>I Tricuspid regurgitation due to pulmonary hypertension</p>  <p><i>Note holosystolic murmur beginning with T₁ and early, loud P₂</i></p>	<p>J Uncomplicated ventricular septal defect</p>  <p><i>Note loud, holosystolic murmur with mid-systolic accentuation and slightly delayed P₂</i></p>

Diastolic Cardiac Sounds & Murmurs

Diastolic Filling Sounds



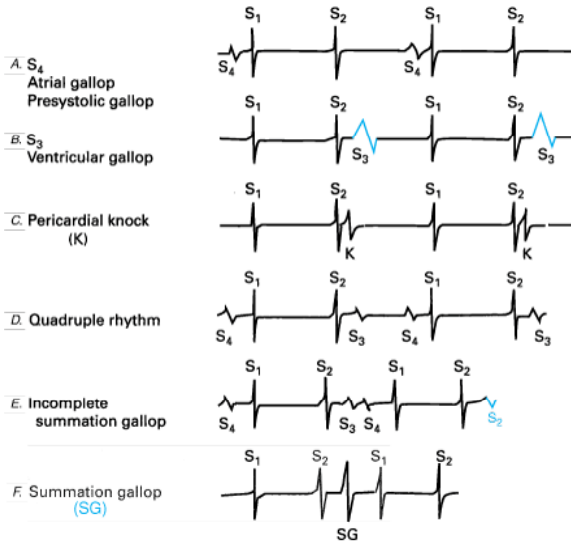

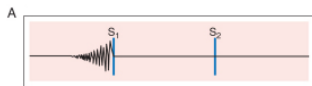

Presystolic accentuation of the murmur of mitral stenosis with sinus rhythm



Opening snap and mid-diastolic rumble of mitral stenosis



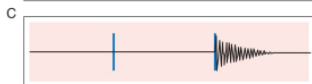

Early decrescendo diastolic murmur of aortic or pulmonic regurgitation



Diastolic filling sound (S_2) and mid-diastolic murmur associated with severe mitral regurgitation, tricuspid regurgitation, or atrial septal defect with significant left to right shunt



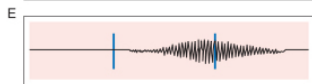

Continuous murmur of patent ductus arteriosus that envelops S_2

Carotid Pulses

A. Hyperkinetic Pulse



Normal



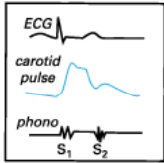

B. Bisferiens Pulse



F. Bifid pulse characteristic of IHSS



C. Hypokinetic Pulse



D. Parvus et Tardus Pulse

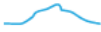

E. Dicrotic Pulse + Alternans



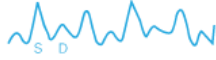

Apical impulse

CONTOUR



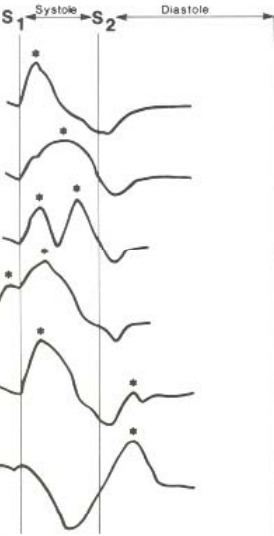

CAUSES

- 1. Normal
- 2. Sustained *Left ventricular hypertrophy*
- 3. Bifid or double
 - a. *Hypertrophic cardiomyopathy*
 - b. *LVH with atrial gallop*
 - c. *LV dysfunction (dilatation) with ventricular gallop*
- 4. Diastolic expansion *Constrictive pericarditis*

* Palpable portion of impulse

Jugular Vein Pressure



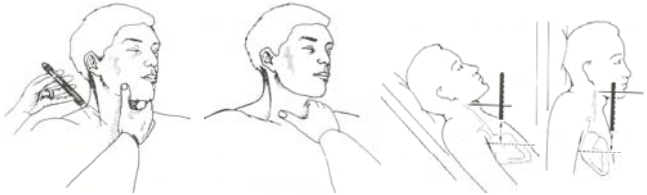

Positioning of the penlight with respect to the patient's neck. Placement of the right third finger over the left carotid artery

Proper technique to obliterate the venous pulse by digital compression

Measurement of the mean venous pressure with regard to the sternal angle of Louis



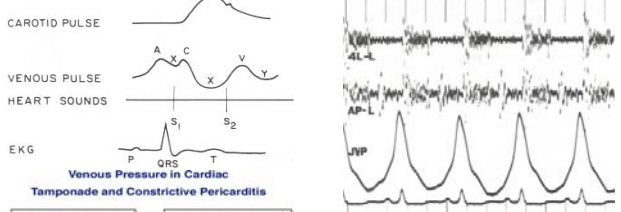

Venous Pressure in Cardiac Tamponade and Constrictive Pericarditis



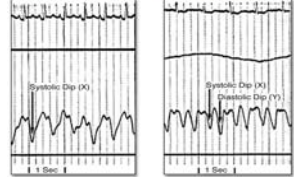

Phonocardiogram and jugular venous pulse tracing from a middle-aged man with pulmonary hypertension (pulmonary artery pressure 70 mm Hg) caused by cardiomyopathy. The jugular venous pulse tracing demonstrates a prominent a wave without a c or v wave being observed. The phonocardiograms (fourth left interspace and cardiac apex) show a murmur of tricuspid insufficiency and ventricular and atrial gallops

<p>A. Tricuspid Regurgitation</p>	<p>Normal</p>	<p>B. Tricuspid Stenosis</p>
<p>C. Constrictive Pericarditis</p>		<p>D. Atrial Septal Defect</p>
<p>E. Atrial Fibrillation</p>	<p>F. First Degree AV Block</p>	<p>G. Complete AV Block</p>