Painless Vision LOSS



KEY QUESTIONS

Binocular or monocular? Transient or persistent? Gradual or sudden onset? Partial or a complete loss of vision? If partial, what form did it take?





Refer following presentations to eyes.

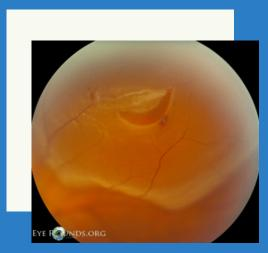

Retinal Detachment

HISTORY "Curtain coming down", floaters, flashing lights

EXAM Visual field defect. Afferent pupil defect. Loss of red reflex. Visual defect or mobile retina on fundoscopy.

MANAGEMENT Refer to eyes.

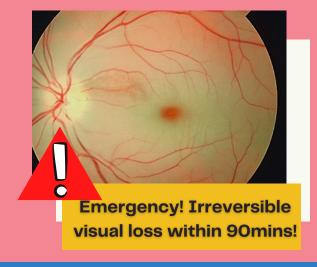

Central Retinal Artery Occlusion

HISTORY Sudden acute vision loss in one eye. Can be gradual or acute **EXAM** Cherry red spot with surrounding pale retina on fundoscopy MANAGEMENT Occular massage. IV acetazalomide. Refer to eyes.

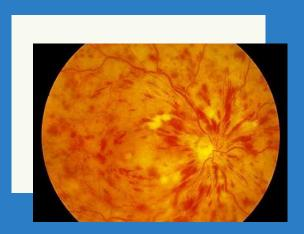

Central Retinal Vein Occlusion

HISTORY Can be acute or gradual visual loss. May experience intermittent episodes of visual loss. Risk factors: HTN, diabetes. **EXAM** "Blood and thunder", cotton wool spots on fundoscopy

MANAGEMENT Discuss with eyes



For all patients with visual loss:

- Look for red flags in the history
- ABCDE assessment
- Blood sugar
- Consider acute stroke think thrombolysis +/-CT Brain
- Formal assessment of acuity



RED FLAGS

History of trauma Associated headache **Amaurosis fugax**