

# Papilloedema is it or isn't it

PAPILLOEDEMA vs PSEUDOPAPILLOEDEMA

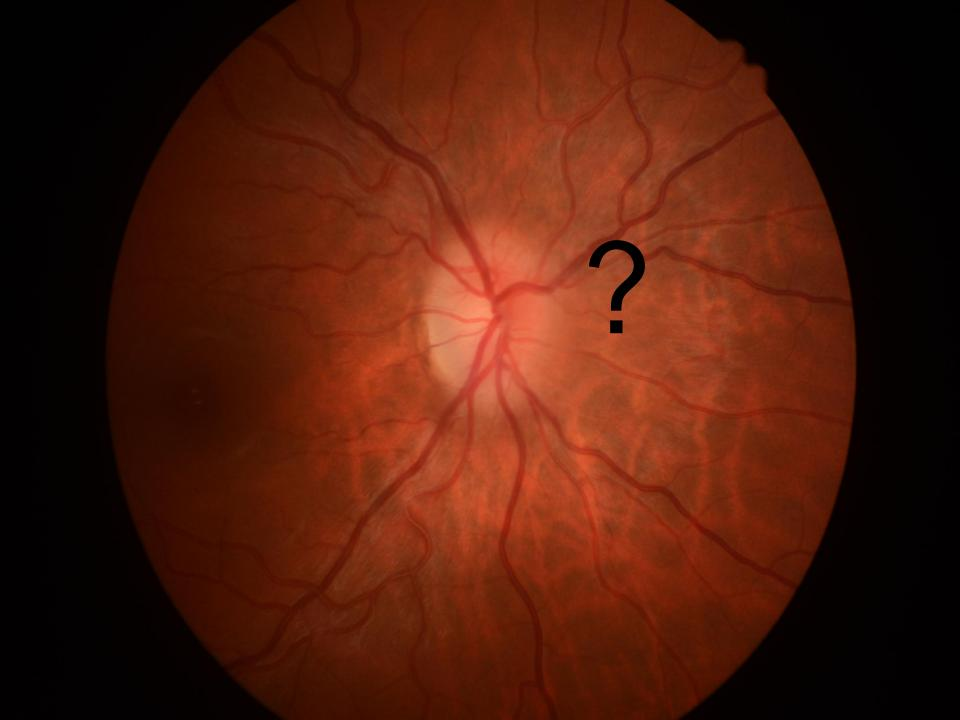





### Why is papilloedema important to me?

An interesting fact: 30% of brain tumours present with visual problems

- ◆ Brain tumours can cause papilloedema
- Brain tumours are very rare
- Most papilloedema is not caused by a brain tumour

# **Classification & incidence**



### PAPILLOEDEMA

Papilloedema is bilateral optic disc swelling that is secondary to elevated intra-cranial pressure (ICP). Can be unilateral. May be asymmetric.

All patients presenting with papilloedema should be suspected of having an intra-cranial mass until there is proof to the contrary. Not a Primary condition.

Incidence is 2.5 per 100,000 (1,2)



Anything which leads to raised ICP

Most common cause (80%) is Idiopathic Intracranial Hypertension (IIH)

- Primarily a disorder of women of child-bearing age
- Higher than average BMI is also a risk factor

Papilloedema optic nerve function



## SIGNS & SYMPTOMS (1, 2)

Visual Acuity In its early & acute stage it is unusual to have visual problems

Transient Visual Obscurations – Where the vision goes grey/disappears. 'dimming out'

Thought to be due to ischaemic effect of mechanical pressure on ONH blood supply

Papilloedema optic nerve function



Pupils No RAPD present until end stage

<u>Colour Vision</u> Not affected in the early stages

Diplopia Associated CN VI can cause horizontal diplopia

# Papilloedema



Optic Nerve Head Appearance Blurred disc margins Absence of physiological cup Vessels Obscuration- Swollen/Elevated RNFL Flame haemorrhages Absence of spontaneous venous pulsation (SVP)

SVP- Present or Absent (SVP + or SVP -) - present in 80-90% of normal population. Presence of SVP is reassuring. Absence of SVP is not diagnostic.

# OBSCURATION OF THE BLOOD VESSELS SECONDARY TO RNFL ELEVATION



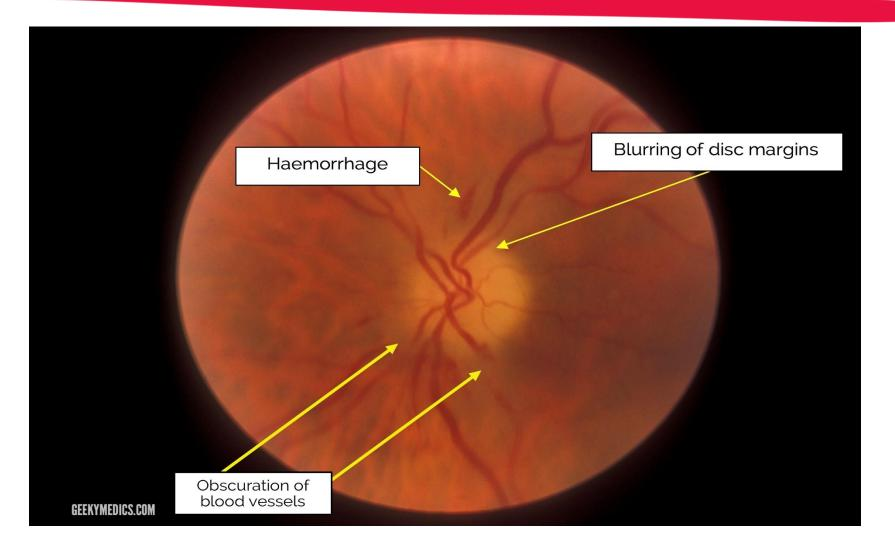

# Papilloedema optic Nerve function



## Visual Fields

Enlargement of the Blind Spot, may only occur in later stages

Followed by Inferior VF changes due to Superior Pole damage

VF deteriorates as the condition progresses

VF mostly useful as monitoring response to treatment

#### Progressive Visual Field Changes in Papilloedema



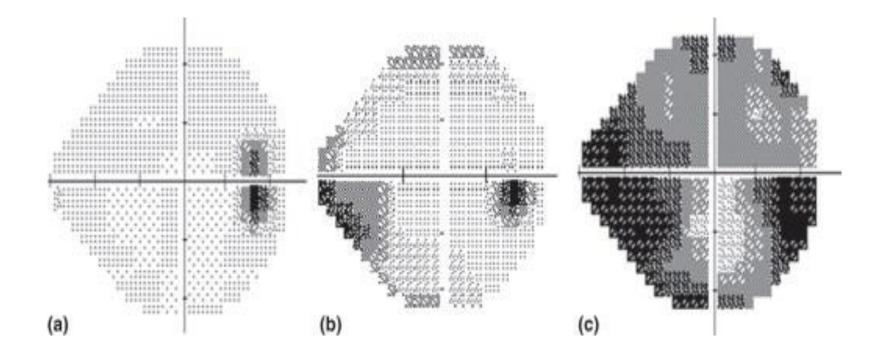





### OCT Findings in True Papilloedema

ONH Volume especially Central Thickness

Peripapillary RNFL Thickness-Especially Spectral Domain

Area of sub-retinal hyporeflective space

Angle between the RNFL and the Optic Nerve. 'Lazy V 'Sign

Forward Bowing of Bruch's Membrane/RPE seen with Enhanced Depth Imaging. INWARD vs DOWNWARD angulation



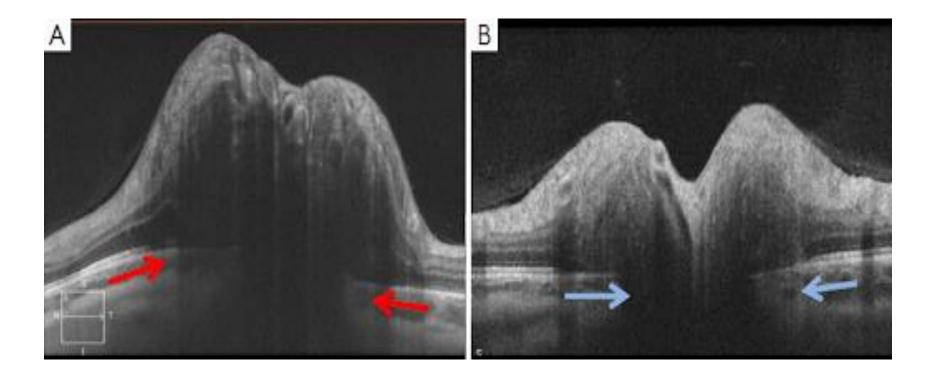

#### HYPO REFLECTIVE SPACE & LAZY V SIGN



LOLE

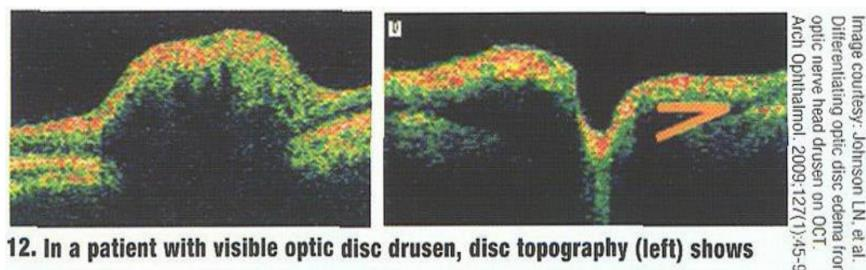

12. In a patient with visible optic disc drusen, disc topography (left) shows an elevated optic nerve head with a lumpy internal contour and abrupt end to the hyporeflective space. Compare this with the smooth internal contour and V-shaped hyporeflective space between the retinal pigment epithelial and photoreceptor layers in a patient with optic disc edema (right).

## MACULAR GANGLION CELL-INNER PLEXIFORM



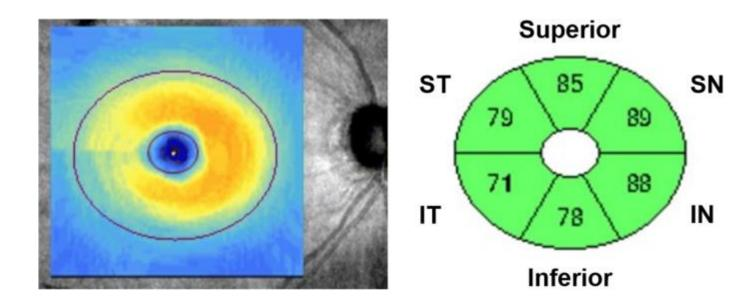



Poll Number 1.

- OCT findings indicative of Papilloedema would be all of these apart from
- a) Increased RNFL peri-papillary thickness
- b) Area of sub-retinal hyper reflective space
- c) Lazy-V Sign
- d) Forward-bowing of Bruchs Membrane/RPE

# Papilloedema



## Symptoms

### <u>Headaches</u>

Pulsatile Tinnitus/ 'Whooshing' Sound ('Ringing')

Nausea & Vomiting – usually 1st thing in the morning

Enough to wake you from your sleep

Worse upon physical exertion coughing/sneezing

Worse when moving from seated to standing

# Papilloedema



Transient Visual Obscurations (TVOs)

An Episodic loss of vision.

'Greying Out' or 'Dimming' of the vision

Associated with eye movement and body position changes

May last 1-2 secs- Full Monocular Field Loss



### Poll Number 2

- The typical headache characteristics associated with a papilloedema include all of these apart from
- a) Projectile vomiting mainly in the morning
- b) Worse with Valsalva manoeuvres
- c) Strong enough to wake you from your sleep
- d) Worse when you stand up

#### EARLY, ESTABLISHED, CHRONIC, ATROPHIC IMAGES



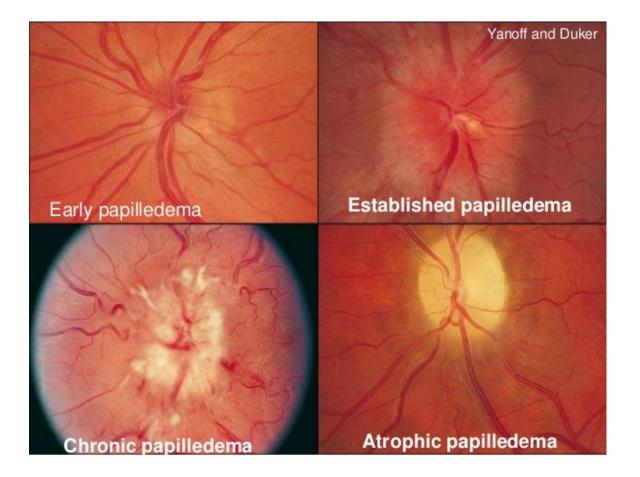

# Papilloedema



Papilloedema 4 Stages

Early Established Chronic Atrophic

Early Stage Visual Symptoms are absent Mild Disc Hyperaemia Indistinct/Blurred Disc Margins-Elevated (Nasal) Tortuous Vessels, possibly small haemorrhages 'C-Shaped Halo' Absence of SVP

#### C-Shaped Halo, Temporal Quadrant unaffected



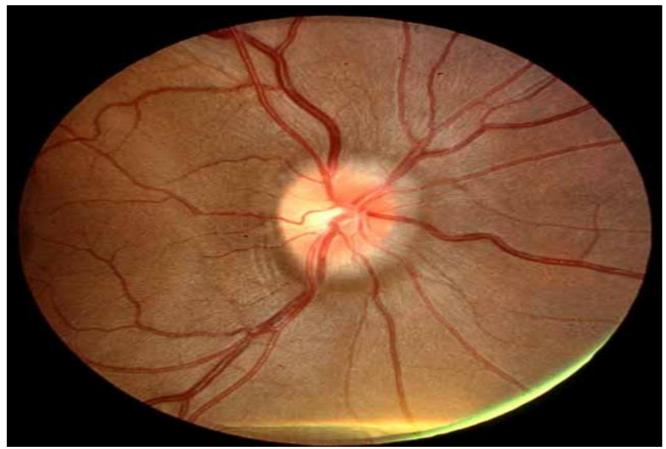

Figure 6. Grade I papilledema is characterized by a C-Shaped halo with a temporal gap.

# Papilloedema



### Established Visual symptoms are absent Transient Visual Obscuration Cup Filled Obliteration- filled up with exudates Severe Disc Hyperaemia Venous engorgement, peripapillary flame haemorrhages Cotton Wool Spots Circumferential Retinal Folds (Paton Lines) Hard exudates radiate outward

#### **Circumferential Paton's Lines**



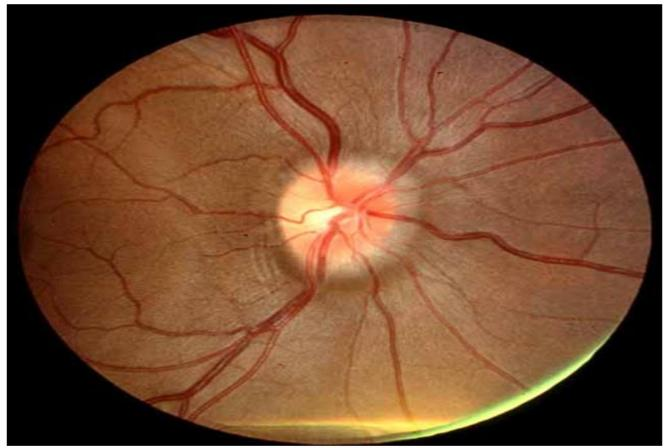

Figure 6. Grade I papilledema is characterized by a C-Shaped halo with a temporal gap.

#### NORMAL RNFL DISTRIBUTION- RADIAL OR VERTICAL



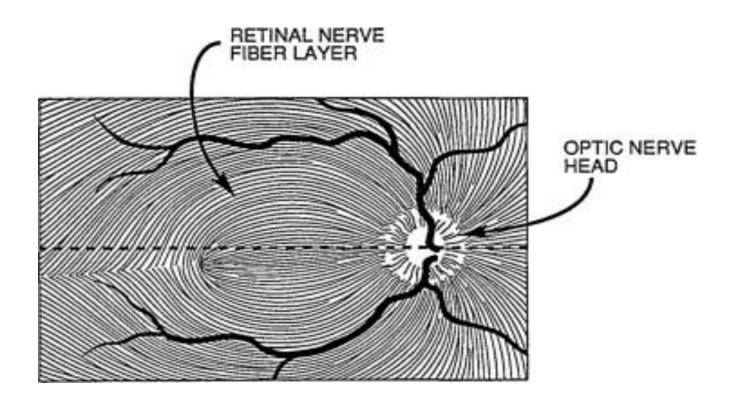

#### Paton's Lines



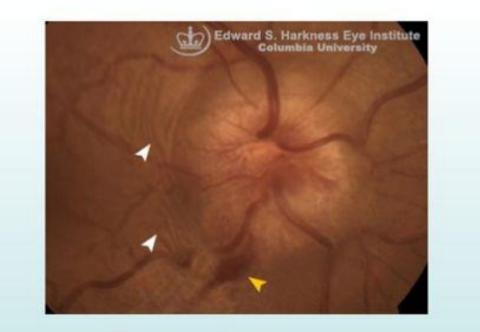

# Paton's Line

#### Circumferential retinal folds due to papilledema

# Papilloedema



### <u>Chronic</u>

Visual Acuities are variable Visual Fields show constriction Optic disc shows like a 'Champagne Cork' Appearance Pale Disc CWS & and Haemorrhages are absent

<u>Atrophic</u> Flat Disc, indistinct Margins Visual Fields Compromised Visual Acuity is severely impaired

#### EARLY, ESTABLISHED, CHRONIC, ATROPHIC IMAGES





# Papilloedema-obligatory signs



### Retinal Changes associated with Papilloedema

Macular changes = Oedema-Sub Retinal fluid Macular changes = lipid hard exudates = "Macular Star" Macular haemorrhages CWS & Exudates

'Paton's Line'- Chorio-retinal Folds around the disc, circumferential in nature





<u>SVP as a diagnostic sign in Papilloedema (3)</u> Present in 80%, absent in 20% <u>of normals</u>

Was it recorded as being present previously

However SVP +, or a SVP – can be VERY helpful to the ophthalmologist who is triaging referral –

Moorfields Data (5) MsSui Wong Study on I I H & SVP- to check the validity of dictum 'presence of SVP excludes raised ICP'. 13 of 106 had high ICP, 11 of 13 had SVP (86%)





## <u>SVP</u>

- Spontaneous pulsation of veins in or around the disc
- Caused by differential between IOP and ICP
- Some clinicians even advocate mild pressure on the globe through the upper eyelid
- Best seen via DIRECT OPHTHALMOSCOPY as 15x mag





## **HOSPITAL TESTS**

Ultrasound B Scan looking for Crescent shape (92% success rate in detecting Papilloedema) (4)

CT of the head to rule out Space Occupying Lesion CT Venogram – Checking Venous Sinuses for Thrombosis

Fluorescein Angiography – Papilloedema leaks

OCT RNFL thickness can be used for Baseline data OCT Bruchs membrane – looking for forward bowing BM/RPE

# Ultrasound b crescent sign



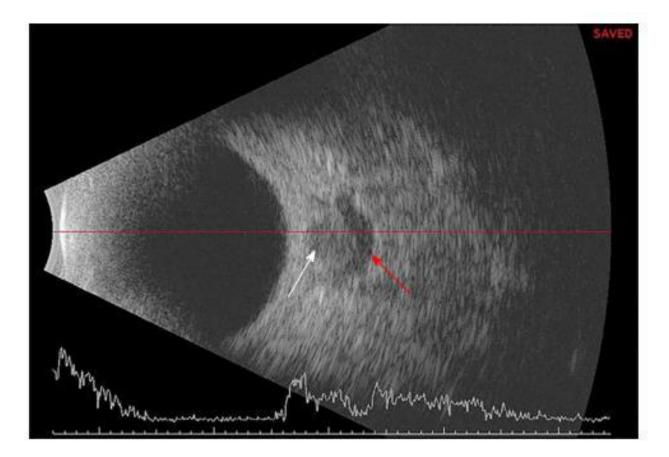



Poll 3

Which of the following Hospital screening tests would not be performed to screen for Papilloedema

- a) Ultrasound A & B
- b) CT scan & CT Scan Venogram
- c) Macular Pigment Density Test
- d) OCT ONH Analysis





### Moorfields data from Emergency Dept. James Acheson

Over a 6 month period there were 61 children who were referred for suspicious optic disc appearance. 3 had papilloedema 29 were asymptomatic So optometrists do tend to have a high rate of false positive referrals

DOPS 2019 Study found community optometrist 21% false diagnosis of papilloedema from fundus photography in comparison to hospital optometrists 7% false diagnosis (6)



### DOPSStudy

'Fundus Photography in isolation is highly sensitive but poorly specific for papilloedema detection.'

'Using this method alone to screen has the potential for harm as over diagnosis occurs'

## Pseudopapilloedema



### **PSEUDOPAPILLOEDEMA**

No set protocols exist for the differentiation of pseudopapilloedema & papilloedema

- Detailed history & symptoms Sore Neck, feeling dizzy, trouble walking
- Where available multi-modal non-invasive techniques: digital retinal photo ,OCT & visual fields.

## Pseudopapilloedema



Differential Diagnosis

**Optic Neuritis** 

Anterior Ischaemic Optic Neuropathy (AION)

Optic Nerve Head Drusen (OHND)

Tilted Optic Disc

Congenital Crowded Disc

## **Unilateral causes**



| Key Features           | Optic Neuritis                          | AION             | Papilloedema                            |
|------------------------|---|------------------|---|
| <u>LATERALITY</u>      | Unilateral                              | Unilateral       | Bilateral**<br>(can be<br>asymmetrical) |
| ΟΝΣΕΤ                  | Sudden                                  | Sudden           | Insidious                               |
| LOSS OF VISION         | Sudden                                  | Sudden           | Gradual if any                          |
| DISC SWELLING          | None unless<br>papillitis<br>(uncommon) | Present          | Marked                                  |
| VISUAL FIELD<br>DEFECT | No definitive<br>pattern                | Hemi-Altitudinal | Enlarged Blind<br>Spot                  |
| PUPILS                 | RAPD +VE                                | RAPD +VE         | RAPD - VE                               |

## Pseudopapilloedema



### **Optic Nerve Head Drusen**

It is the most common cause of **p**seudopapilloedema accounting for 75% of cases (2)

Bilateral in 75%

Nasal > Temporal, Peripheral > Central Location

Congenital occurring approx. 1-3% of General population Caucasians > Afro-Caribbean's



- 2 different types Visible & Hidden
- Hidden- located beneath the disc surface and cause disc elevation, become more visible in 2<sup>nd</sup>-3<sup>rd</sup> decade
- May get Haemorrhages assoc. with ONHD
- May get TVOs
- May have VF defects similar To Glaucoma, respecting the horizontal midline
- Anomalous branching of blood vessels
- Visible ONHD- cause anatomical/functional change RNFL

## ONHD-drusenoid disc 'moth-eaten'



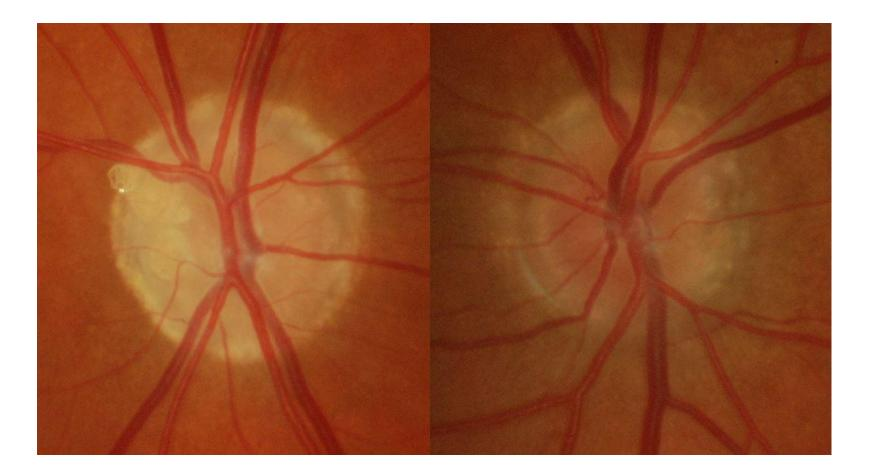

#### OPTIC NERVE HEAD DRUSEN ON ULTRASOUND B SCAN



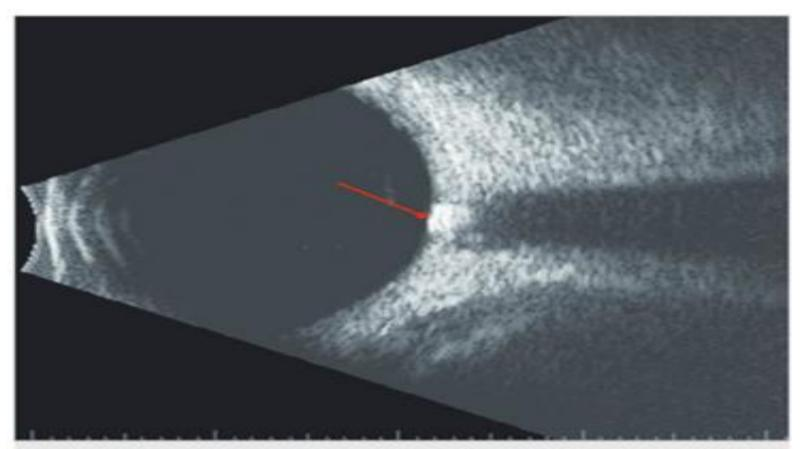

Fig. 4.15 Optic nerve head drusen on 8-scan echography. The calcified drusen appear as an ovoid echogenic lesion (arrow) with a posterior acoustic shadowing.

## Pseudopapilloedema



### **Tilted Optic Disc**

0.4 to 3.5% prevalence, bilateral 37.5 to 80% of cases

Oblique Insertion of the nerve to the globe.

Nasal portion is elevated, temporal area depressed.

Nasal margin is blurred and gives a swollen like appearance

High assoc. with moderate myopic correction / astigmatism

#### **Tilted discs**



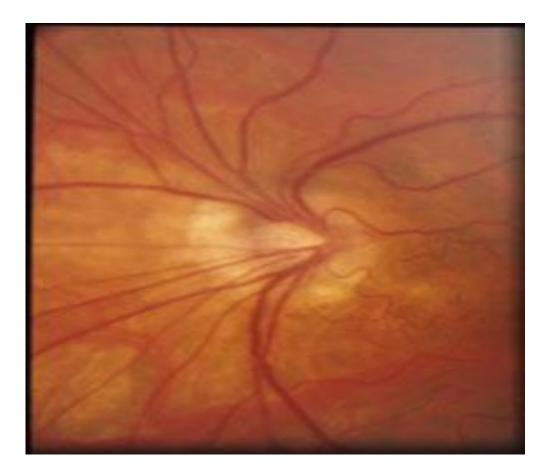

# Pseudopapilloedema



### **Congenital Crowded Disc**

Normal number of axons passing through a smaller posterior scleral foramen

Appearance is a densely packed or crowded ONH.

Smaller than average disc, often assoc with hyperopic corrections \*\*\* Measure disc as for glaucoma & record on referral\*\*\*

Falsely hyperaemic in appearance, with no physiological cupping superonasal & inferonasal blurred margins showing elevation

Sometimes loss of Physiological cup

## Small, crowded disc looks hyperaemic



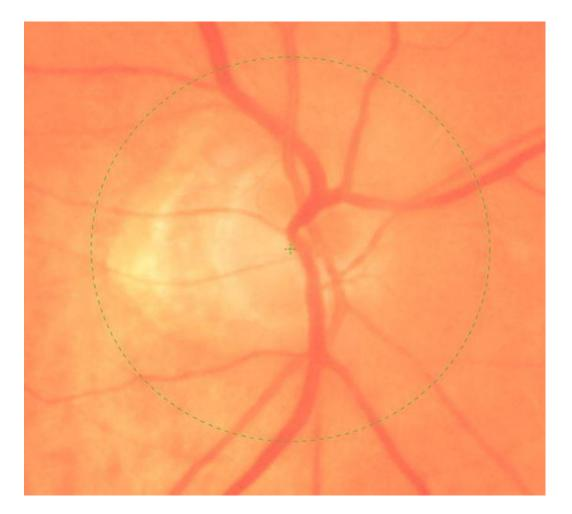

# **Differential diagnosis**



Ultrasound B:

Normal optic nerve appears as a low reflectivity

ONH drusen appear as a hyper-reflective calcified bodies, like calcium in the bones it glows on scans

True papilloedema shows elevated optic disc with absence of hyper-reflective bodies

Papilloedema- Crescent Sign- 92% sensitivity in diagnosing Papilloedema

#### Hyper-Reflective Bodies



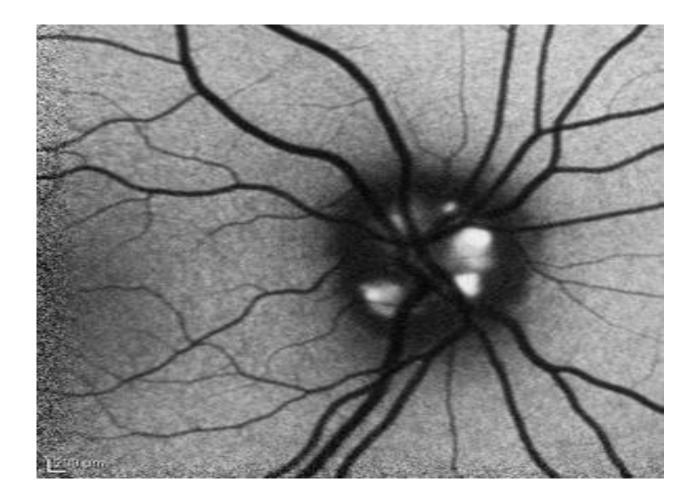



Poll Number 4

Which of the following tests would not be used to detect Optic Nerve Head Drusen

- a) Ultrasound B
- b) OCT with Enhanced Depth Imaging
- c) Ultrasound A
- d) Fundus Auto Fluorescence

## Recommendations



**Recommendations** 

Fundus cameras- **Sequential photos** are very useful, if px is asymptomatic

The true power of an OCT is Repeatability

The best study/control for your patient is the patient

OCT Software Data base- Normative age related database is European Caucasians

Asians, Afro-Caribbean, high -/+ Rx, or < 18yrs age

## Sequential photos



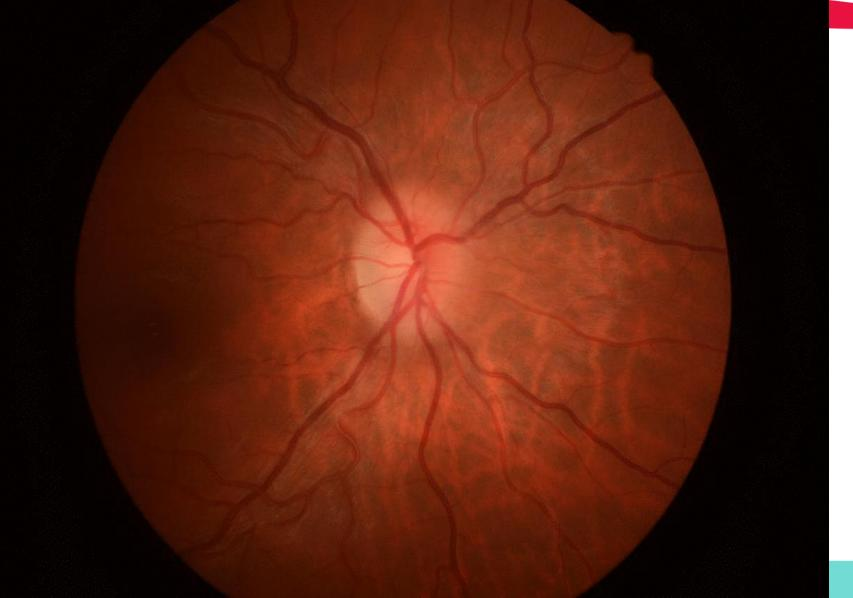

## OPTIC NERVE HEAD DISC DRUSEN DDX



| Key Features      | Optic Nerve Head Drusen         | Papilloedema                     |
|-------------------|---------------------------------|----------------------------------|
| Visual Symptoms   | None                            | Transient visual<br>obscurations |
| Visual Field      | Various – can mimic<br>glaucoma | Enlarged blind spot              |
| Diplopia          | None                            | Possible- CN VI                  |
| Headaches         | None                            | Worse upon wakening              |
|                   |                                 | S trong enough to wake           |
|                   |                                 | Postural changes more            |
|                   |                                 | Nausea/Vertigo                   |
| Optic Nerve Head  | Elevation / pallor              | S welling/Hyperaemia             |
|                   | Confined to Disc                | Overlap disc margin              |
| R etinal Features | None                            | Paton's Lines                    |

### PAPILLOEDEMA VS PSEUDOPILLOEDEMA



|                     | Papilloedema  | Pseudopapilloedema      |
|---------------------|---------------|-------------------------|
| Optic Nerve         | Elevated      | Elevated                |
| Disc Colour         | Hyperaemic    | Normal                  |
| Disc Margins        | Blurry        | S harp                  |
| P hysiological C up | Absent        | Absent in Crowded Discs |
| SVP                 | Absent        | Present in 80%          |
| Haemorrhages        | Peripapillary | Occasionally in ONHD    |
| CWS & Exudates      | Present       | Absent                  |



There is no ONE diagnostic tool that can confirm papilloedema. Use all the weapons in your arsenal

However we do have in practice Multi Modal Non Invasive Techniques to help us in our diagnosis.

Papilloedema is a condition which is usually diagnosed by exclusion, rather than confirmation

## CONCLUSION/CLINICAL PEARLS



**Headaches** – Does the patient have headaches that are worse when supine, but improves when they stand up? The headache is also worse when they cough, sneeze or bend down to tie shoelaces.

**Pulsatile Tinnitus-** 'Whooshing' Sound in their ears. 'Ringing', in time with their heartbeat.

**Transient Visual Obscurations-** are there 'Greying Out' or a 'Dimming' . Full Field Monocular loss. Lasts 1-2 secs

# CONCLUSION/CLINICAL PEARLS



- Elevated Disc- If PX is asymptomatic take a picture and / or OCT and return 5-10 days later, if the images are identical, unlikely to be papilloedema
- DON'T PANIC
- Don't be afraid to call the on-call ophthalmologist for advice.
  NHS Service is available 24/7. On Call service
- 90% of Papilloedema will be Symptomatic, so only 10% will be Asymptomatic.



Importance of **H&S** is vital when distinguishing Papilloedema from Pseudopapilloedema. Characteristics of the pxs symptoms (postural/valsalva headache, visual obscurations, pulsatile 'whooshing' tinnitus) to guide urgency of referral.

True papilloedema unlikely to be picked up routinely in a completely **asymptomatic** px.

Importance of disc photos and disc OCT in conjunction with a detailed H&S in referral to HES for triage process.



Poll Number 5

Which of these is the only true real sign of Papilloedema?

- a) Absent Physiological Cup
- b) Disc Haemorrhages
- c) Vessel Obscuration
- d) Absence of SVP



Which of these is the only true sign of Papilloedema

- a) Absence of Physiological Cup-This can occur in a small crowded disc
- b) Disc Haemorrhages this can occur with ONHD
- c) Vessel Obscuration- The most definite sign of Papilloedema
- d) Absence of SVP-ICP fluctuates throughout the day like IOP, so depending on when you see the patient

So the true sign to watch out for is Vessel Obscuration



Any further questions please do not hesitate to email

### Lorcan.butler@thebraintumourcharity.org

For printable practice resources on signs & symptoms of brain tumours in children, please visit

#### www.headsmart.org.uk

For further information/donations, please visit

www.thebraintumourcharity.org





Aetiology of Papilloedema in patients in the Eye Clinic setting Jama Network Open 2020 .3(6) Olivia M Crum et al

A Clinical Analysis of Pseudopapilloedema Population, Laterality, Acuity, Refractive Error, Ophthalmoscopic characteristics and coincident disease Jama Network Jan 1979 Rosenberg, M

Spontaneous Venous Pulsation and its role in differentiating Papilloedema from Pseudopapilloedema <u>www.neurology.org</u> 2010 Madill, S Princess Alexandra Eye Pavilion, Edinburgh





Accuracy of Crescent Sign on Ocular Ultrasound in diagnosing Papilloedema World journal of Ophthalmology 2017, Sep 26 7(3)108-111 Bhosale, A et al

The Clinical Validity of the Spontaneous Retinal Venous Pulsation Journal Neuro Ophthalmology 2012 Wong, S Moorfields Eye Hospital

Detection of Papilloedema Study (DOPS) rates of False Positive Papilloedema in the community Eye magazine (2019) Jul 33 (7) 1073-1080 Blanc R J et al

Epidemiology and risk factors for Idiopathic Intracranial Hypertension, Ophthalmology Clinic 54(1) Chen, J and Wall, M 2014





Spike in neuroimaging requests following the conviction of the Optometrist Honey Rose Eye magazine 2017; 32 489-490 Poostchi A et al

Detecting Optic Nerve Head Swelling on ultrasound and OCT in children and young people; an observational study Br J Ophthalmology 2018, 1-2-318-322 Dahlmann-Noor, A H et al