Peri-Papillary Atrophy

Maryke Neiberg, OD



Author's Bio

Dr. Maryke Neiberg is an associate professor and full-time faculty at Western University College of Optometry in Pomona, California. Any opinions expressed in this article are her own and she has no financial interest to disclose.

As optometrists, the optic nerve and rim tissue are of great interest to us. We look very carefully at the disc margins, color, and cup-to-disk ratio. We certainly look at the nerve fiber layer, and we may even pay special attention to the tissue directly surrounding the optic nerve. What can this area tell us?

To answer this question, we would have to know a little about the unique anatomy of this area. This area is significant in terms of its vascular supply. It shares its vascular supply with that of the prelaminar, laminar and retrolaminar optic nerve. This section of the optic nerve and the peri-papillary area is supplied by the circle of Zinn-Haller, which represents anastomosis of the short posterior cilliary arteries.¹ Usually, this area appears uniform in pigmentation with a clear demarcation between retina and optic nerve.

In some cases, the optic nerve is surrounded by an area of hyper and hypopigmentation that may encircle the disc margin, commonly more visible in the temporal disc area.² This pigment disturbance or mottling represents chorioretinal atrophy around the optic disc. This chorioretinal atrophy is known as peri-papillary or para-papillary atrophy (PPA), and is a relatively common finding. ³ Fluorescein or indocyanogreen angiopathy show characteristic filling patterns that can be used to further differentiate the peripapillary atrophy.

The clinical description of PPA should be distinguished from the physiological grey crescent that surrounds the optic nerve. The grey crescent represents a localized deposition of pigmentation demarcating the edge of the optic disc.⁷ Other crescents that can be noted around the optic nerve include the myopic crescent, which is a white sharply demarcated crescent to the temporal side of the optic disc, presents bilaterally and is generally associated with axial myopia. This type of crescent does not show pigment mottling that is typically associated with peripapillary atrophy. The choroid is absent in this area, the retina is transparent and the sclera appears as a white crescent. In pathological myopia, the atrophic crescent may increase in extent.

Contrasting with a scleral crescent, a choroidal crescent represents absent pigment epithelium in a temporal crescent at the disc. The bare choroid is present and its vessels are visible.³

In addition to the physiological grey crescent, tilted or mal-inserted nerves could also prompt a diagnosis of PPA. Malinsertion may add to the glaucomatous appearance of the nerve.^{8, 9} It is well known that tilted discs are associated with superior temporal visual field defects, but that other types of visual field defects could also accompany tilted discs.¹⁰ The glaucomatous looking nerve with visual field defects could present a diagnostic dilemma for the clinician, but repeated visual field evaluation will show a stable visual field with non-progression when the field defects are due to the tilted disc and not glaucomatous. Such obvious and frank mal-insertion affords the unique opportunity to observe the vascular circle of Zinn-Haller with fluorescein angiography in vivo.^{11, 12}

Mal-insertion might present so subtly that it remains subclinical.³ Histologically, however, there are three distinct types of PPA identifiable. The first two types are expressions of congenital misalignment and malposition. The first type is due to simple misalignment of the choroid and the retinal pigment epithelium (RPE)-this gives rise also to a choroidal crescent. The scleral stretching that accompanies the misalignment may resemble age related atrophic PPA.³ The second type is due to the mal-positioning of the embryonic fold between the RPE and the outer retina.³

The third histologically identifiable type of PPA is due to age related atrophy of the RPE and the rods. This presentation may be observed on a continuum of complete absence of the RPE, to loss of pigmentation of the RPE.³ Clinically, therefore, description of peri-papillary atrophy includes, and what can histologically be described as true tissue atrophy.³

Normal aging and vascular factors

The choriocapillaris plays a vital role in maintaining the RPE. The decreased coverage of Bruch's membrane by the choriocapillaris leads to RPE degeneration. The degree, to which the choriocapillaris is affected, is expressed by the extent to which the degeneration or the atrophy of the RPE is expressed. ¹³ The basal lamina thickens with age while the RPE degenerates and becomes atrophic. ¹³ The aging eye shows evidence of choroidal thinning, often with marked tessellation of the fundus. This type of degeneration of the choroid is more commonly associated with zone beta PPA.^{4, 6}

In addition to the blood supply from the choriocapillaris, the position of the central retinal artery trunk is thought to play a role in the development of PPA.^{6, 14} The quadrant that contains the vascular trunk often shows less peri-papillary atrophy. ¹⁴ Although vascular support from the central retinal trunk to the peri-papillary area has not been demonstrated, the position of the trunk is thought to provide mechanical support to the lamina cribrosa.¹⁵ Similarly, the cilio-retinal arteries may on occasion support the pre-laminar region of the optic nerve, but the presence or position of the cilio-retinal artery does not affect peri-papillary atrophy.^{6, 14, 16}

The macula and periphery of normally aging eyes present with degeneration of the Bruch's membrane complex. The atrophy from PPA is similar to these degenerative changes. When PPA is associated with macular degeneration, the risk for developing glaucoma is increased.⁴ The reverse seems to hold true too. The optic nerves of elderly patients with glaucoma seem to have an accelerated risk for developing PPA.⁴ The zone of peri-papillary retinal pigment epithelium atrophy becomes significantly wider after the age of 75 and is mostly associated with a loss of rods, not cones, at the termination of Bruch's membrane.¹³

PPA is generally associated with congenital events and that additional and progressive atrophy is known to occur with aging. ¹³ Two distinct zones can be observed surrounding the optic nerve. Each of these zones has diagnostic and clinical significance. Jonas et al., named the area closest to the disc where the sclera and choroidal vessels are visible, the beta zone (or zone beta).⁶ The smaller zone beta is characterized by the termination of photoreceptor layer and retinal pigment epithelium layers.³

Zone beta is always closer to the optic nerve; it extends from the peri-papillary scleral ring to the edge of zone alpha.⁶ They used the designation of zone alpha to describe the atrophic area of irregular pigment mottling, consisting of areas of hypo-and hyperpigmentation which *leads* into the retina.^{6, 3} Zone alpha represents photoreceptor and underlying pigment epithelium layer disruption.³ Angiography with sodium fluorescein or indocyanine green shows typical findings:

Zone beta shows no choroidal filling, indicative of the absence of the vascular choriocapilaris.^{4, 5, 6} Zone alpha shows decreased choroidal filling, and this finding is typical in open angle glaucoma.^{4, 5}

Zone alpha is more common than zone beta. A study of Chinese put the prevalence of zone alpha at 70% and that of zone beta at 20% of elderly subjects.¹⁷ The visual field defect caused by zone alpha is relative, while that of zone beta is absolute.^{3,18}

The decrease of vascular supply by the choriocapillaris is a significant factor in the genesis of PPA. Conversely, the damaging effect of hypertension was demonstrated in an animal study involving rhesus monkeys. The study showed that chronic arterial hypertension caused optic nerve head damage and atrophic changes in the temporal peri-papillary choroid.¹⁹ This makes a cogent case for the control of chronic arterial hypertension in our human patients.

Myopia

Peri-papillary atrophy is commonly observed together with high myopia, estimated to be present in about 20% of cases.²⁰ In highly myopic eyes, the scleral crescent may form a complete ring around the optic nerve. This additional scleral ring may accompany the alpha and beta zones and is indicative of the absence of Bruch's membrane.^{21, 22} A temporal myopic crescent is present in about a third of cases of patients with high myopia.^{20, 21} The congenital cause and presentation of peri-papillary atrophy is not always clinically appreciable, but would certainly be histologically identifiable.

High myopia and beta-peri-papillary atrophy occur together, but are not inherited from the same genes.³ They reflect the coinheritance of genes specific for beta peri-papillary atrophy and myopia.³ In addition to the congenital programing of beta-peri-papillary atrophy, environmental factors contribute to the total visible atrophy.³ Therefore, if the temporal crescent increases in size in a patient with physiologic myopia and glaucoma, it could be interpreted as a marker that the glaucoma is progressing.²³

In general, disc hemorrhage and open angle glaucoma is known to be increased in the elderly myopic population. ²⁴ Optic pits are also associated with beta peri-papillary atrophy in the same population. ²⁴

<u>Glaucoma</u>

Peripapillary atrophy is not a typical feature of the eye with **ocular hypertension**. It seems more resilient in terms of developing PPA.^{25, 28}

In the early stages of **open angle glaucoma**, the volume and area of temporal peri-papillary atrophy are closely related to the pathogenesis of the disease. ²⁵ The presence of PPA is not a clinically useful parameter to diagnose early openangle glaucoma nor to differentiate it from normal-tension glaucoma, but it is helpful to observe and follow when some of the other parameters are not available.^{6, 25}

The extent and development of the peri-papillary atrophy is known to be related to the severity of the glaucomatous optic nerve damage and of the visual field defects. The extent and development of the peri-papillary atrophy is useful for the assessment of progression of damage of the disk. ^{21, 27, 28} A large zone beta may encircle the disc and is known as "halo glaucomatosus". ⁶

If the PPA continues to deteriorate as measured by visual field, despite good control of intraocular pressure, this more likely is representative of the patient's vascular risk factors for progression of glaucoma.¹⁵ In patients with glaucoma, peri-papillary focal arteriolar narrowing appears to be related to the severity of the glaucoma and can be associated with a visual field defect in the corresponding hemifield.²⁵

Ocular Coherence Tomography is routinely used to evaluate the nerve fiber layer in patients with glaucoma. When significant peri-papillary atrophy is present, population derived normative age data should not be used in analysis, as this might lead to an overestimation of the glaucomatous damage.²⁹ Loss of the characteristic double hump pattern is seen, and the TSNIT graph shows irregular high spikes that make the pattern difficult to reliably interpret.³⁰

Spectral domain OCT is thought to be superior in analysis, showing less of the irregular measurement spikes seen with time domain OCT. ³¹ A recent study of PPA using spectral domain OCT showed that retinal thickness in patients with peri-papillary atrophy is thinner compared to patients without, but that the there was no statistical difference in the thickness of the respective nerve fiber layers.³²

Most of the peri-papillary atrophy associated with **normal-tension glaucoma** occurs inferior to the optic disc.³³ PPA significantly reflects visual field (functional) and optic nerve (structural) damage in normal tension glaucoma. The location of the visual field defects correspond significantly with the location of the PPA, and the topography of the nerve corresponds with zone beta. ³⁴ When beta zone PPA is present in normal tension glaucoma, it is certainly indicative of progression of visual loss. ¹²

Focal rim notching is known to commonly precede a disk hemorrhage, with the hemorrhage usually occurring adjacent to the notch. ³⁵ Peri-papillary atrophy precedes disk hemorrhage in 80% of cases. This type of disk hemorrhage is most commonly seen in females over the age of 60 with associated PPA.³⁶ This association is very significant, occurring irrespective of small neuroretinal rim area or volume. ³⁵

Acute angle closure does not show a direct relationship with PPA. The peri-papillary atrophic area does not enlarge despite an increase in the optic cup after angle closure.³⁶ This differentiates the mechanisms for development of optic disk damage between acute angle closure and primary open angle glaucoma.³⁷

While the effect of the choriocapillaris on the peri-papillary tissue in patients with glaucoma is undeniable, PPA does not progress after anterior ischemic optic neuropathy. ⁶ The disk itself shows defective filling, supporting the difference in pathologic mechanism.³⁸ Pseudoexfoliation without glaucoma is also not directly associated with PPA. ¹⁴

Ocular Disease

Several ocular diseases are associated with peri-papillary atrophy. These diseases are listed in Table 1. The etiology of PPA cannot be visually determined, and therefore, the etiology is clinically indistinguishable.³

Table 1. Ocular Diseases and Conditions that are Associated with Peripapillary Atrophy
Stargardt's Disease
Helicoid Peripapillary Atrophy (Sveinsson Chorioretinal Atrophy)
Vogt-Koyanagi-Harada
Idiopathic Multifocal Choroiditis
Multiple Evanescent White Dot Syndrome (MEWDS)
Serpiginous Choroiditis
Toxoplasmosis
Histoplasmosis
X-linked Retinitis Pigmentosa
Sympathetic Ophthalmia
Angioid Streaks
Glaucoma
Autosomal Dominant Optic Atrophy OPA 1

Conclusion

Peri-papilary atrophy is a fairly common condition that is highly associated with aging. It may also be genetically expressed in conjunction with myopia and may also be seen in conjunction with optic pits or tilted and mal-inserted disks. The mal-insertion may be clinically visible or subclinical.

There are several ocular and systemic diseases that are associated with PPA. The choriocapillaris supplies the perineural area and the condition, extent and progression of the peri-papillary atrophy directly reflects the circulatory or vascular risk factors of the patient.

The progression of peri-papillary atrophy is very closely associated with open angle glaucoma and normal tension glaucoma. Ocular hypertension, primary angle closure and pseudoexfoliation are not associated with the presence or progression of peri-papillary atrophy.

References

- 1. Onda E, Cioffi GA, Bacon DR, Van Buskirk EM. Microvasculatire of the human optic nerve. *Am J Ophthalmol* 1995 Jul; 120(1):92-102
- 2. Wadani F, Khandekar R, Asbali T, Gigan S. Review of retinal morphology around optic disc in peripapillary atrophy by using Spectralis Optical Coherent Tomography. *Oman J Ophthalmol*. 2012 Sep-Dec; 5(3): 204-205
- 3. Healey PR, Mitchell P, Gilbert CE et al. The inheritance of peripapillary atrophy. *Invest. Opthalmol.* Vis Sci. June 2007 48(6):2529-2534
- 4. Spaide RF. Age related choroidal atrophy. Am J Ophthalmol. 2009 May; 147(5):801-10
- 5. See JL, Nicoleta MT, Chaucan BC Rates of neuroretinal rim and peripapillary atrophy area change: a comparative study of glaucoma aptients and normal controls. *Ophthalmology*. 2009 May:116(5):840-7
- 6. Jonas JB. Clinical implications of peripapilary atrophy in glaucoma. Curr Opin Ophthalmol. 2005 Apr;16(2):84-8
- 7. Jonsson O, Damji KF, Jonasson F et al. Epidemiology of the optic nerve grey crescent in the Reyjavik Eye Study. *Br J Opthalmol*. 2005 Jan:89(1):36-9
- 8. Doshi A, Kreidle KO, Lombardi L et al. Nonprogressive glaucomatous cupping and visual field abnormalities in young Chinese males. *Ophthalmology* 2007 Mar:114(3):472-9
- 9. Vongphanit J, Mitchell P, Wang JJ. Population prevalence of tilted optic discs and the relationship of this sign to refractive error. *Am J Ophalmol*. 2002May; 133(5):679-85
- 10. Vuori ML, Mantyjarivi M. Tilted disc syndrome may mimic false visual field deterioration. *Acta Ophthalmol*. 2008 Sep;86(6):622-5
- 11. KO MK, Kim DS, Ahn YK. Peripapillary circle of Zinn-Haller revealed by fluorescein angiography. *Br J Ophthalmol*. 1997 Aug;81(8):663-7
- 12. Park KH, Tomita G, Onda E et al. In vivo detection of perineural circular arterial anastomosis (circle of Zinn-Haller) in a patient with large peripapillary choroiretinal atrophy. *Am J Ophthalmol*. 1996 Dec; 122(6):905-7
- 13. Curcio CA, Saunders PI, Younger PW, Malek G. Peripapillary atrophy: Bruch's membrane changes and photoreceptor loss. *Ophthalmology*. 2000 Feb; 107(2):334-43
- 14. Budde WM, JB Jonas. Influence of cilioretinal arteries in neuroretinal rim and peripapillary atrophy in glaucoma. Invest Ophthalmol Vis Sci. 2003;44:170-174
- 15. Ogawa T, Ogawa A, Sok. Target intraocular pressure and risk factors for progression of visual field loss in primary open angle glaucoma. *Nippon Ganka Gakkai Zasshi*. 2002 Aug;106(8):488-93
- Rankin SJ, Drance SM. Peripapillary focal retinal arteriolar narrowing in open-angle glaucoma. J Glaucoma. 1996 Feb; 5(1):22-28

- 17. Wang y, Xu L, Zhang L et al. Peripapillary atrophy in elderly Chinese in rural and urban Beijing. *Eye*. 2008 Feb; 22(2):261-6
- Jonas JB, Budde WM. Diagnosis and pathogenesis of glaucomatous optic neuropathy: Morphological aspects. Prog Retin Eye Res. 2000;19:1-40
- 19. Hayreh SS, Pe'er J, Zimmerman MB. Morphologic changes in experimental glaucoma in rhesus monkeys. *J Glaucoma*. 1999 Feb; 8(1):56-7120. Dichtl A, Jonas JB, Naumann GO. Histomorphometry of the optic disc in highly myopic eyes with absolute secondary angle closure glaucoma. *Br J ophthalmol*. 1998 Mar 82(3):286-9
- 20. Brasil OF, Brasil MV, Japiassu RM, Biancardii AL et al. Fundus changes evaluation in degenerative myopia. Arq Bras Oftalmol. 2006 Mar-Apr; 69(2): 286-9
- 21. Daugeliene L, Yamamoto T, Kitazawa Y. Risk factors for visual field damage progression in normal-tension glaucoma eyes. *Graefes Arch Clin Exp Ophthalmol*. 1999 Feb; 237(2): 105-8
- 22. Park KH, Tomita G, Liou SY, Kitazawa Y. Correlation between peripapillary atrophy and optic nerve damage in normal tension glaucoma. *Opthalmology*. 1996 Nov: 103 (11):1899-906
- 23. Makashova NV, Eliseva EG. Relationship of changes in visual functions and optic disk in patients with glaucoma concurrent with myopia. Vestn Oftalmol. 2007 Jan-Feb; 123 (1):9-12
- 24. Healy PR, Mitchell P. The prevalence of optic disk pits and their relationship to glaucoma. *J Glaucoma*. 2008 Jan-Feb:17(1):11-4
- 25. K, Wakamatsu Y, Ishibashi Y. Stereometry of temporal peripapillary atrophy in early stage open-angle glaucoma. *Nippon Ganka Gakkai Zasshi*. 1999 Jul; 103 (7):538-43
- 26. Pan YZ, Ren ZQ, Li M. Peripapillary atrophies in primary open-angle glaucoma and glaucoma-like normal disks. *Zhonghua Yan Ke Za Zhi.* 2006 Dec; 42(12):1078-83
- 27. Uhm KB, Lee DY, Kim JT et al. Peripapillary atrophy in normal and primary open angle glaucoma. *Korean J Ophthalmol*. 2007 Mar:18(2):122-8
- 28. Uchida H, Ugurlu S, Capriolo J. Increasing perippaillary atrophy is associated with progressive glaucoma. *Korean J Ophthalmol*. 1998 Jun;12(1);37-50
- 29. Bozkurt B, Irkec M, Gedik S et al. Effect of peripapillary chorioretianl atrophy on GDX parameters in patients with degenerative myopia. *Clin Experimental Ophthalmol*. 2002 Dec; 30(6):411-4
- 30. Suzanna R Jr, Vessani RM. New findings in the evaluation of the optic disk in glaucoma diagnosis. *Curr opin Ophthalmol*. 2007 Mar;18(20)122-8
- 31. Kim SY, Park HY, Park CK. The effects of peripapillary atrophy on the diagnostic ability of Stratus and Cirrus OCT in the analysis of optic nerve head parameters and disc size. *Invest Opthalmol Vis Sci.* 2012 Jul 3; 53(8):4475-84
- 32. Manunjath V, Shah H, Fujimoto JG, Duker JS. Analysis of peripapillary atrophy using spectral domain optical coherence tomography. Ophthalmology. 2011 Mar; 118(3);531-6
- 33. Tomais G, georgopoulos G, Koutsandrea C, Moschos M. Correlation of central corneal thickness and axial length to the optic disc and peripapillary atrophy among healthy individulas, glaucoma and ocular hypertension patients. *Clin Ophthalmol.* 2008 Dec; 2(4);981-8
- 34. Wang XH, Stewart WC, Jackson GJ. Difference in optic disks in low tension glaucoma patients with relatively low or high pressures. *Acta Ophthalmologica Scand*. 1996 Aug; 74(4):364-7
- 35. Ahn JK, Kang JH, Park KH. Correlation between a disk heamorrhage and peripapillary atrophy in glaucoma patients patients with unilateral disk hemorrhage. *J Glaucoma*. 2004 Feb; 13(1):9-14
- 36. Arnold AC. Fluorescein angiographic characteristics of the ooptic disk in ischemic and glaucomatous optic neuropathy. Curr Opin. Ophthalmol. 1995 Apr;6(2):30-5
- 37. Lee KY, Rensch F, Aung T et al. Peripapillary atrophy after acute primary angle closure. Br J Ophthalmol. 2007 Aug;91(8)1059-61
- 38. Law SK, Choe R, Caprioli J. Optic disk characteristics before the occurrence of disk hemorrhage in glaucoma patients. Am J Ophthalmol. 2002 Sep;132(3):411-3

- 39. Hwang JC., Zernant J, Allikmets R, Barile GR et al. Peripapillary atrophy in Stargart disease. *Retina*. 2009 Feb;29(2):181-6
- 40. Jonasson F, Hardason S, Olafson BM, Klintworth GK. Sveinsson chorioretinal atrophy/helicoid peripapillarychorioretinal degeneration: first histopathology report. *Ophthalmology*. 2007 Aug;114(8):1541-6
- 41. Jap A, Luu CD, Yeo I, Chee SP. Correlation between *peripapillary* atrophy and corticosteroid therapy in patients with Vogt-Harada disease. *Eye* 2008 Feb:2(22)240-5
- 42. MacLaren RE, Lightman SL. Variable phenotypes in patients diagnosed with idiopathic multifocal choroiditis. *Clin Experiment Ophthalmol.* 2006 Apr; 34(3):233-8
- 43. Bryan RG, Freund KB, Yannuzzi LA et al. Multiple Evanescent White Dot Syndrome in Patients with Multifocal Choroiditis. *Retina* 2002 Jun;22(3):317-22
- 44. Lim WK, Buggage RR, Nussenblatt RB. Serpigenous choroiditis. Surv Ophthalmol. 2005 May-Jun;50(3):231-44
- 45. Atmaca LS. Simsek T, Batiogullu F. Clinical features and prognosis in ocular toxoplasmosis. *Jpn J Ophthalmol*. 2004 Jul-Aug;48(4):386-91
- 46. Ciulla TA, Piper HC, Xiao M et al. Presumed ocular histoplasmosis syndrome: update on epidemiology, pathogenesis and photodynamic, antiangiogenic, and surgical therapies. *Curr Opin Ophthalmol* 2001 Dec; 12(6):442-9
- 47. Dandekar SS, Ebenezer ND, Grayson C, Chapple JP et al. An atypical phenotype of macular and peripapillary retinal atrophy caused by a mutation in RP2 gene. *Br J Ophthalmol.* 2004 Apr;88(4):528-32
- 48. ShirakiK, Kohno T, Moriwaki M et al. Fundus autofluoresscence in patients with pseudoxanthoma elsaticum. *Int Ophthalmol.* 2001; 24(5):243-8
- 49. Ganesh SK, Narayana KM, Biswas J. Peripapillary choroidal atrophy in sympathetic ophthalmia and management with triple agent immunosuppression. Ocul Immunol inflamm. 2003 Mar:11(1):61-5
- 50. Votruba M, Thisleton D, Bhattacharaya SS. Optic disk morphology of patients with OPA 1 autosomal dominant optic atrophy. *Br J Ophthalmol. 2003* Jan:87(1):48-53

Images for Peripapillary Atrophy

Peripapillary atrophy, glaucoma and attenuated blood vessels heighten concern over this patient's vascular risk factors

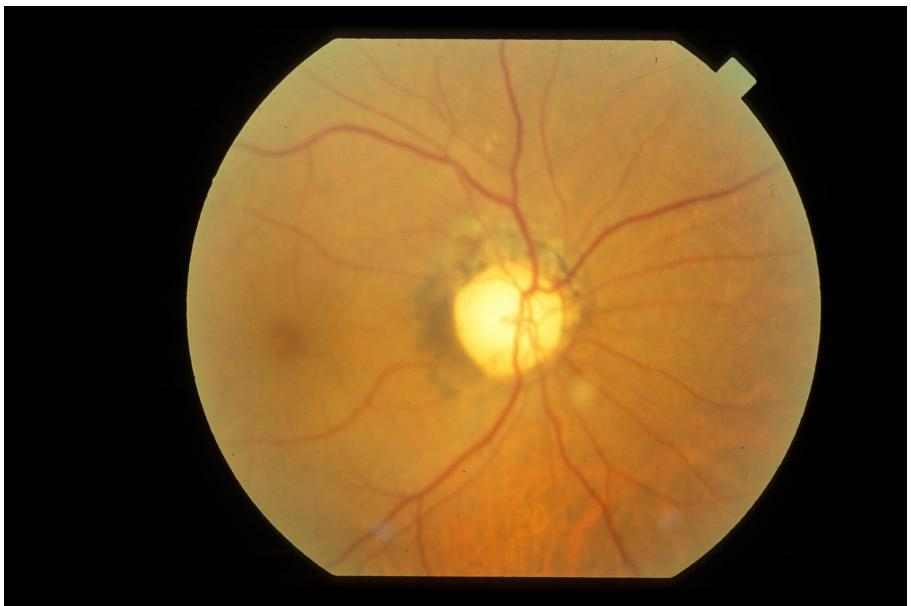

Significant temporal peripapillary atrophy can be seen at the temporal disc margin in this patient.

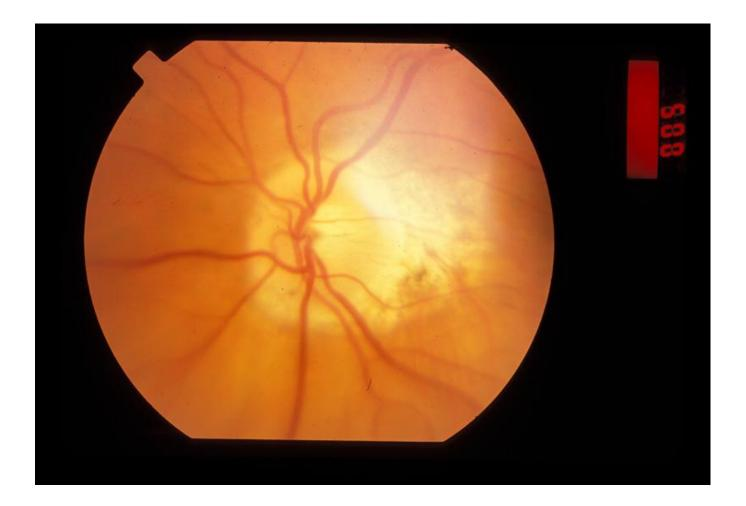

Presentation of helicoid peripapillary atrophy around the optic disc of this patient

