Downstream-from-Occlusion contrast injection to localize the vein of marshall

Maxime Beneyto (1)*, Franck Mandel, Pierre Mondoly (1), and Alexandre Duparc

Department of Electrophysiology and Pacing, Toulouse University Hospital, 1, avenue Poulhès, 31059 Toulouse Cedex 9, France

*Corresponding author. Tel: +33561322613; Fax: +33561322553. E-mail address: beneyto.maxime@gmail.com; Twitter: @#AFib #epAblation #CardioTwitter @BeneytoDr doi.org/10.1093/europace/euac189

We report six patients undergoing atrial fibrillation or perimitral flutter catheter ablation for whom vein of Marshal ethanol infusion was planned but conventional approaches did not allow to identify the vein of Marshall. The use of a novel technique, downstream-from-occlusion contrast injection (DOCI), eventually allowed vein of Marshall localization in five of them and subsequent ethanol infusion in four patients.

Vein of Marshall (VOM) ethanol infusion can increase the efficacy of catheter ablation for atrial fibrillation (AF) or perimitral flutter.^{1,2} Localizing the VOM can be challenging despite direct contrast injection in the coronary sinus (CS) or selective contrast injection using a left internal mammary artery catheter. 1,3 About 10% of ethanol infusion attempts are unsuccessful due to VOM dissection or inability to visualize then catheterize the VOM.3 Alternatives to obtain an equivalent effect to that of VOM ethanol infusion are limited.

We report six cases of catheter ablation in which we tried to overcome such situations by using a novel technique to identify the VOM. The median age was 72 years and two subjects were females. Four patients had AF and two had perimitral flutter, four patients had a relapse despite one to two previous catheter ablations. In all patients, standard approaches (direct contrast injection and selective contrast injection) failed to image the VOM, leading us to attempt downstream from occlusion contrast injection (DOCI). A Swan-Ganz 7F pulmonary artery catheter (Edwards Lifesciences, Irvine, CA, USA) was inserted through the sheath lumen into the CS and



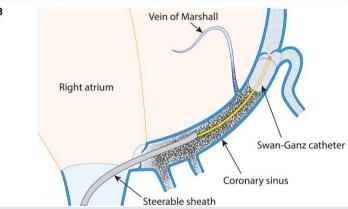

the balloon of the catheter was inflated about halfway into the CS to occlude it. Then, rather than infusing contrast at the tip of the Swan-Ganz catheter as would be done for the implantation of a left ventricular lead, we infused contrast through the sheath. By doing so, the opacification was obtained downstream from occlusion and revealed the end of the CS where the VOM was expected to lie (Panel A and B). If needed, several injections and fluoroscopic views were performed with the balloon inflated at further or closer positions into the CS.

Downstream from occlusion contrast injection was feasible in all subjects and allowed VOM visualization (see Supplementary material online, Video S1) in five patients. DOCI resulted in one VOM dissection which was not related to the opacification in itself but to VOM catheterization instead. This dissection remained asymptomatic and did not lead to tamponade. Among the five DOCI successes, VOM catheterization and ethanol infusion could be performed in four patients and resulted in sinus rhythm restoration in three of them. Mitral isthmus block could be ascertained in all patients.

In this case series, we described a new technique to localize the VOM in the setting of AF ablation with planned ethanol infusion. It relies on CS balloon occlusion and downstream contrast injection, which could be helpful in situations where conventional techniques have failed.

The study protocol was examined and passed all regulatory checks. Registration number RnIPH 2022-16.

Panel A: Picture of all devices in place during DOCI. Panel B: Depiction of the DOCI technique (contrast is represented as black dots). DOCI, downstream-from-occlusion contrast injection.

© The Author(s) 2022. Published by Oxford University Press on behalf of the European Society of Cardiology.

This is an Open Access article distributed under the terms of the Creative Commons Attribution-NonCommercial License (https://creativecommons.org/licenses/by-nc/4.0/), which permits non-commercial re-use, distribution, and reproduction in any medium, provided the original work is properly cited. For commercial re-use, please contact journals.permissions@oup.com

Supplementary material

Supplementary material is available at Europace online.

Conflict of interest: None declared.

References

- 1. Takigawa M, Vlachos K, Martin CA, Bourier F, Denis A, Kitamura T et al. Acute and mid-term outcome of ethanol infusion of vein of Marshall for the treatment of perimitral flutter. Europace 2020; 22:1252–60.
- 2. Valderrábano M, Peterson LE, Swarup V, Schurmann PA, Makkar A, Doshi RN et al. Effect of catheter ablation with vein of Marshall ethanol infusion vs catheter ablation alone on persistent atrial fibrillation: the VENUS randomized clinical trial. JAMA 2020; 324:1620.
- 3. Derval N, Duchateau J, Denis A, Ramirez FD, Mahida S, André C et al. Marshall bundle elimination, pulmonary vein isolation, and line completion for ANatomical ablation of persistent atrial fibrillation (Marshall-PLAN): prospective, single-center study. Heart Rhythm 2021;18:529–37.