2nd NERVE

Dr Mohsin Manzoor

DNB SS resident Neurology

 Optic nerve is the CNS fibre pathway connecting the retina and the brain.

RETINA

...extends anteroposteriorly from ora serata to optic disc .

...can be divided into 4 quadrants by a vertical and horizontal meridian intersecting at the level macula

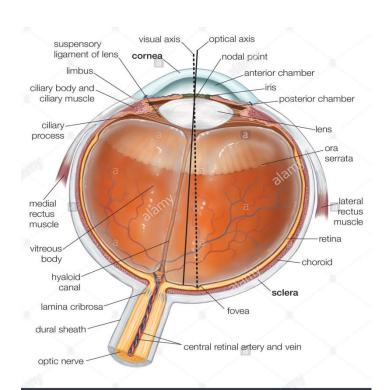

a alamy stock photo

BH202G www.alamy.com

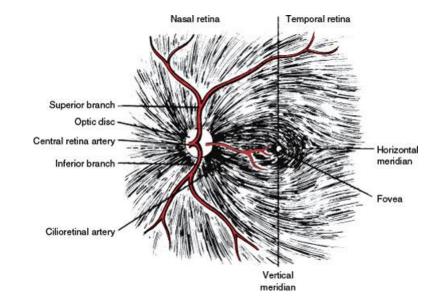

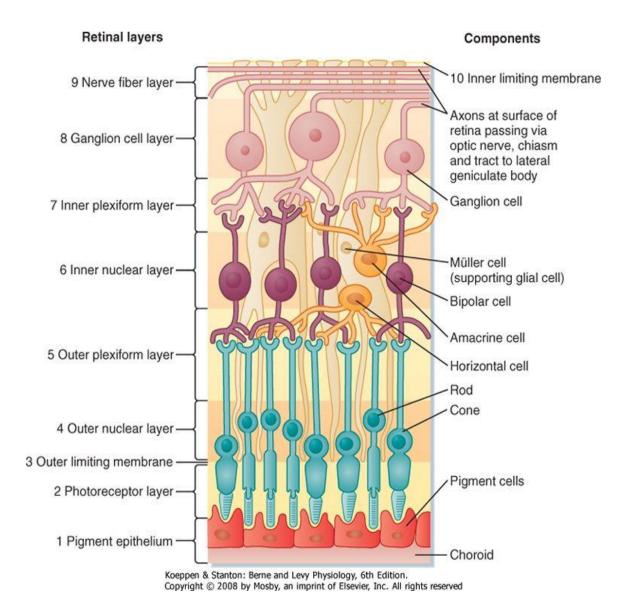

- Rods are more numerous than cones, are scattered throughout the retina but are absent in macula
- They mediate

....night vision

...peripheral vision

...perception of movement

- Cones are present throughtout the retina but are concentrated in macula.
- It is the site of greatest visual acquity and colour perception.

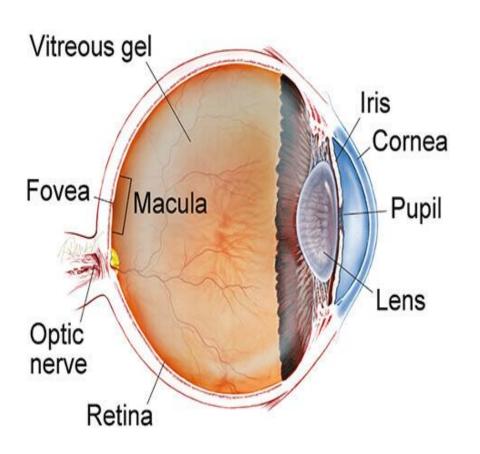

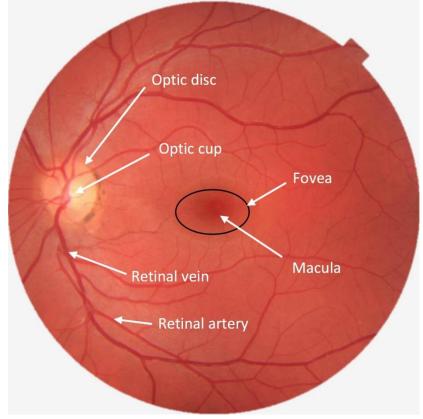

- Macula is responsible for centre 15 degree of vision, discrimination of colors and fine visual visual details.
- Optic disc head (blind spot) visible intraocular portion of optic nerve .
 - 1.5mm by 1.8mm vertical ellipse pink to yellow in colour

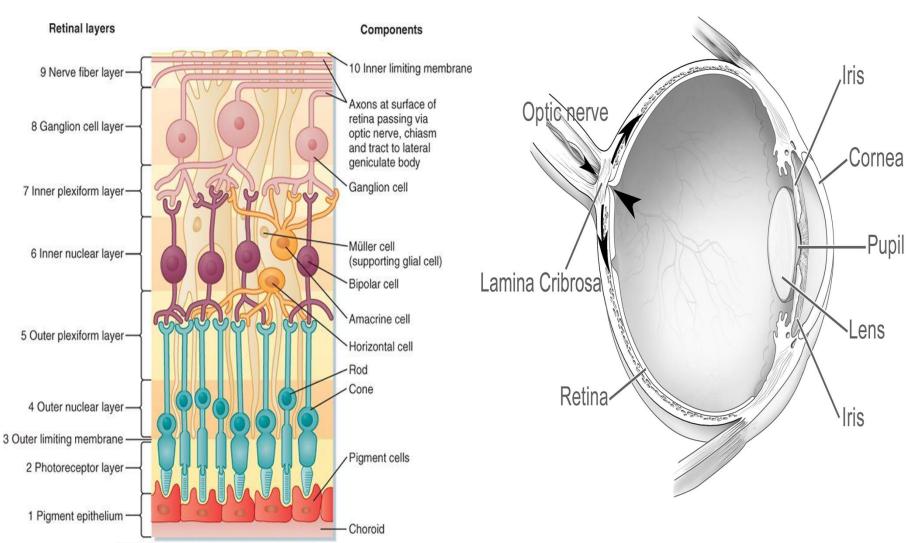

Koeppen & Stanton: Berne and Levy Physiology, 6th Edition. Copyright © 2008 by Mosby, an imprint of Elsevier, Inc. All rights reserved

- There are 1.2 million fibres in each optic nerve; 90% arise from macula.
- Early signs of optic nerve disease reflect macular function:

impaird color vision impaired acquity central scotoma

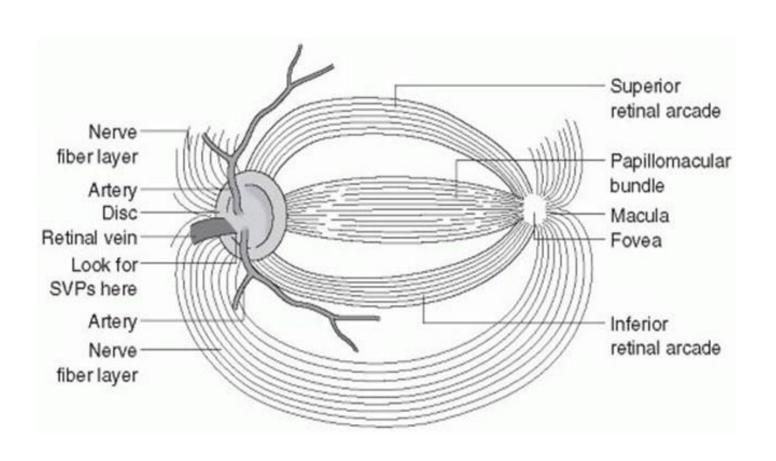

- Fibres from the temporal hemiretina are located in temporal half of optic nerve, while fibres from nasal hemiretina are located medially.
- Upper retinal fibres are located superiorly and lower retinal fibres are located inferiorly in the optic nerve ,this relationship is retained except in optic tract and lateral geniculate body.

- Optic nerve extends from the retina to the optic chiasm.it is 5cm long.
- It is divided into 4 parts:
-intraocular (1mm; the disc)
- ...intraorbital (about 25mm)
- ...intracanalicular (about 9mm)
- ...intracranial (12-16mm)

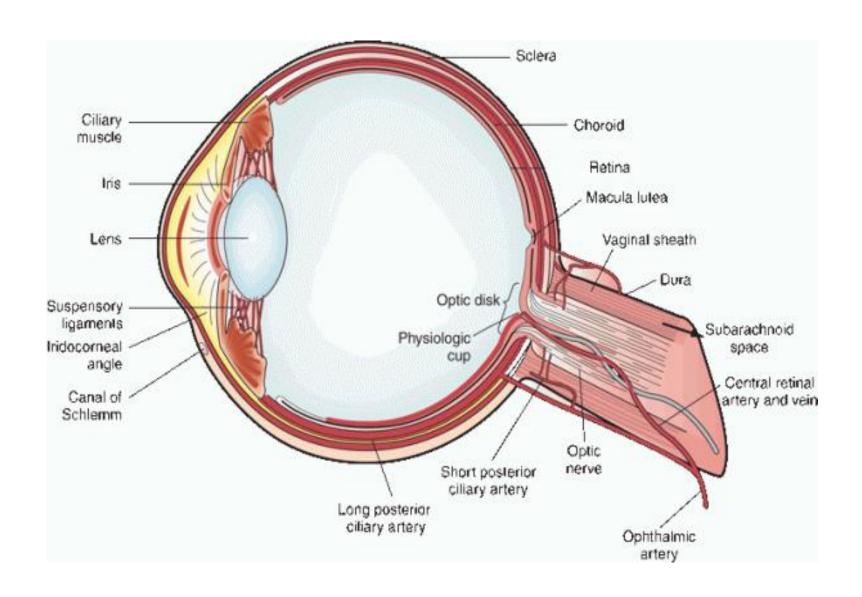

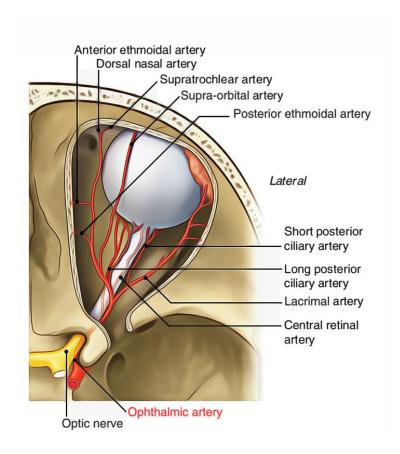

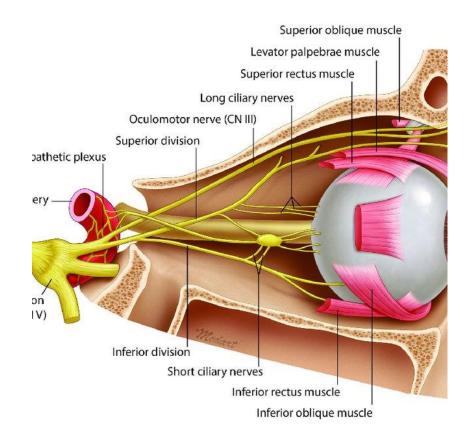

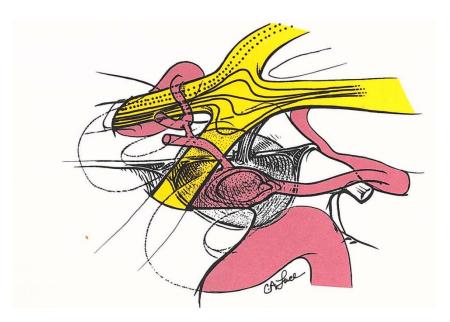

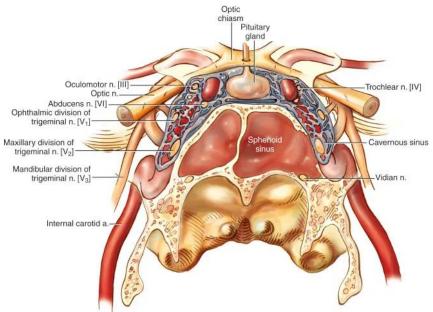

- In 80%, chiasma rests directly above the sella.
- In 10 % it sits forward over the tuberculam sella with short optic nerves and long optic tracts .(prefixed)
- In other 10%, it sits
 posteriorly over the dorsum
 sella with long optic nerves
 and short optic
 tracts(postfixed).

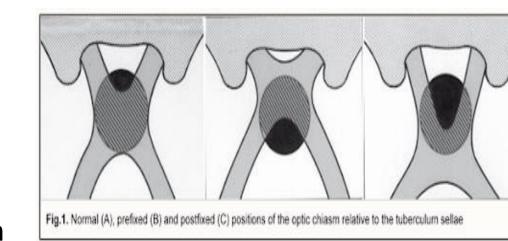

Optic chiasma

- There are some intracacies in chiasmial crossing
- Fibres from inferior nasal quadrant loop forward into opp optic nerve for short distance before turning back again forming
 WILBRANDS KNEE and then continue with the lateral aspect of optic tract.

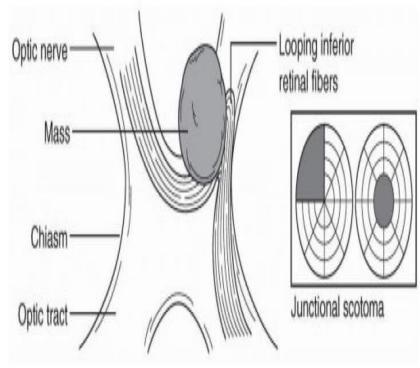

- Fibres from superior nasal retina remain dorsal in chiasma and become medial in optic tract.
- Inferior nasal fibres decussate anteriorly and inferiorly in the chiasma, while superior nasal fibres cross posteriorly and superiorly.
- Uncrossed fibres originating from temporal retina, maintain their dorsal and ventral position in chiasm

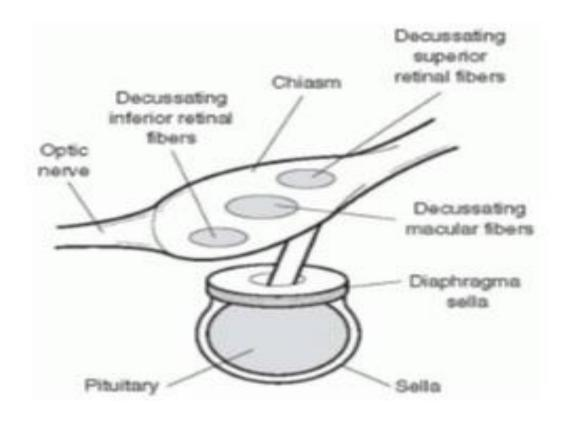

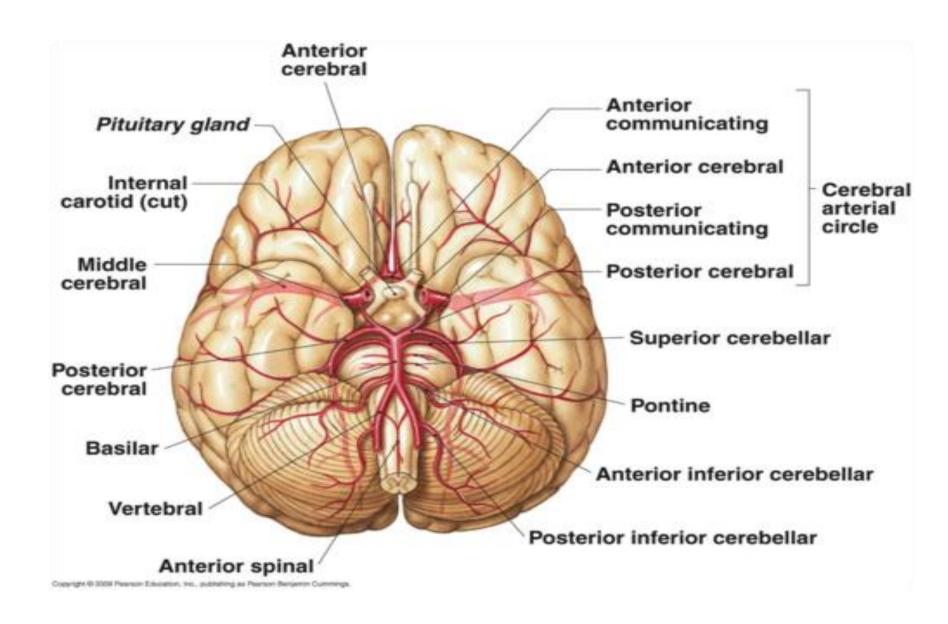

- About 55% of axons of optic tract arise from contralteral nasal retina and 45% from ipsilateral temporal retina.
- Retinotopic organization is maintained in optic tract, but the orientation changes.
- There is gradual inward rotation, so fibres from upper retina assume a medial position while those from inferior retina lie lateral.

- Macular fibres are also crossed and uncrossed.
- in optic tract, macular fibres ocupy a dorsal position.

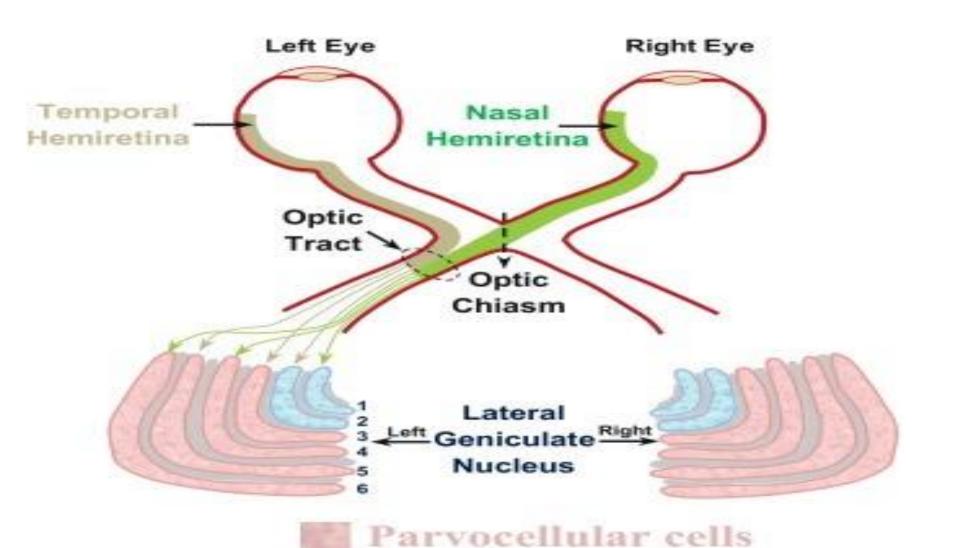

Koniocellular cells

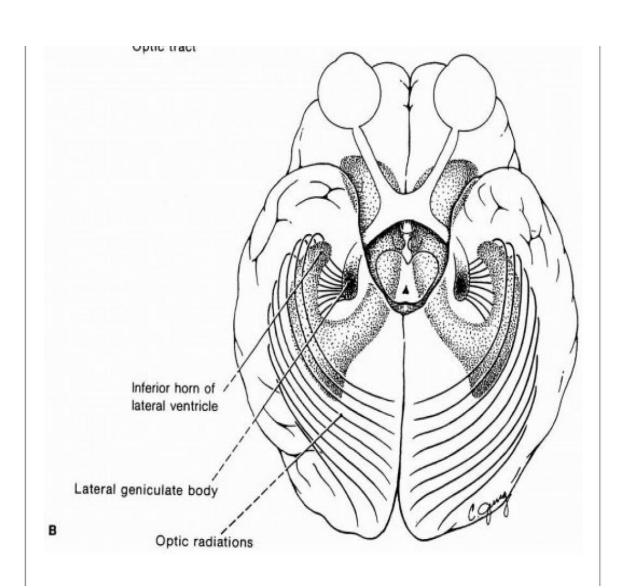

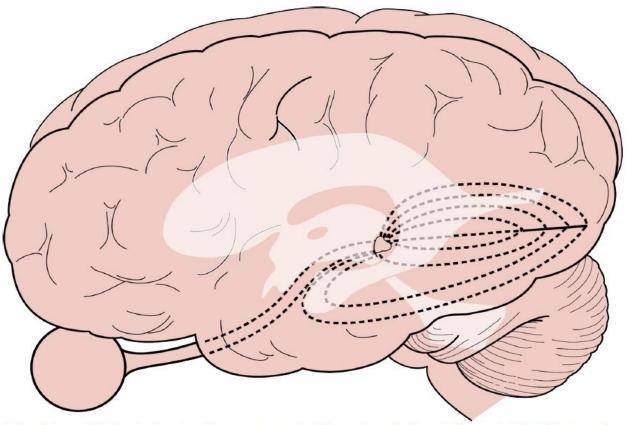

Lateral view of the brain showing the arrangement of the optic radiations in the parietal and temporal lobes, lateral to the ventricular system.

Visual system Optical radiation Optic nerve LON Optic chiasm Dorsal bundle Optic tract Central bundle LGN Meyer's loop

Optical radiation

Occipital pole

А

Occipital pole

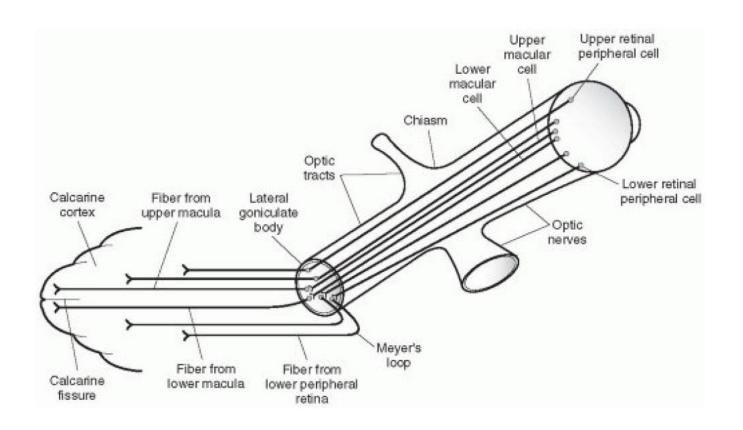

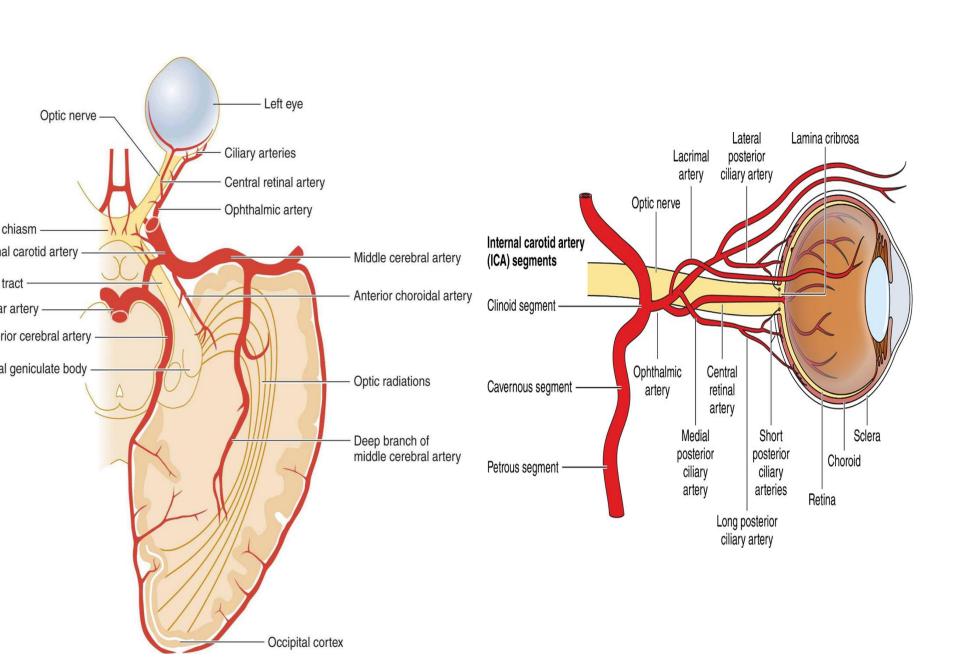

Clinical Examination

- Visual acquity
- Color vision
- Visual fields
- Pupil examination
- Fundus examination

Visual acquity

- Once refractory error is excluded, changes in VA are secondary to lesions in macular region or its projections.
- All compressive and noncompressive lesions of optic nerve causes a drop in VA
- Unilateral lesions of optic tract,LGB,optic radiation and striate viual cortex donot impair VA.

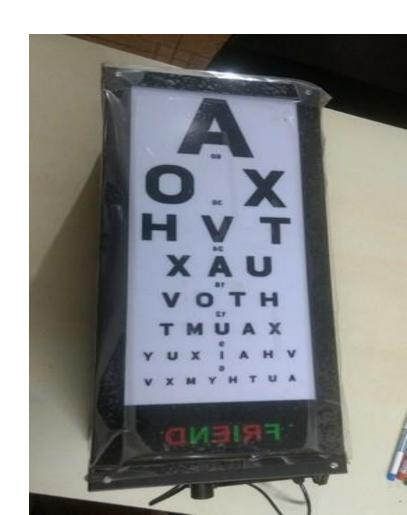

- Color visionby Ishihara or Hardy-Rand-Rittler pseudoisochromatic colour plates.
- Color viosion mainly reflects macular function
- As optic nerve and chiasmal lesions often affect macular fibres, color vision may be defective on the side of lesion.

VISUAL FIELDS

- 90-100 degree temporally
- 60 degree nasally
- 50-60 degree superiorly
- 60-75 degree inferiorly

- Bed sideconfrontation method
- Formal visual field testing....perimetry and tangent screen examination.
- Central fileds....Amsler grid, graph paper



FIGURE 13.15 • The Amsler grid for testing the central visual fields. (1) Test vision with one eye at a time, and use normal glasses for reading. (2) Hold chart at normal reading distance. (3) Stare at central dot and look for distortion or blind spots in the grid.

Visual Field Abnormalities

- Scotomas
- Hemianopias
- Altitudinal defects
- Concentric constriction of visual fields

 Neurological defects produce straight edged defects that respect horizontal or vertical meridian because....

....arching sweep of NFL axons above and below macula

.... Vascular supply of retina

....calcrine cortex organized into superior and inferior bank.

 Vertical medridian is respecteddivision of nasal and temporal hemiretina

- Scotomas (darkness)...is an area of impaired vision in the field with normal surrounding vision.
- Absolutes scotomano visual function within the scotoma
- Relative scotoma....visual function is depressed
- Positive scotoma....blackness, suggests disease of retina, esp macula and choroid or opacity in the media
- Negative scotoma....suggets optic nerve disease

 Central scotoma ...involves fixation point seen in optic nerve and macular disease.

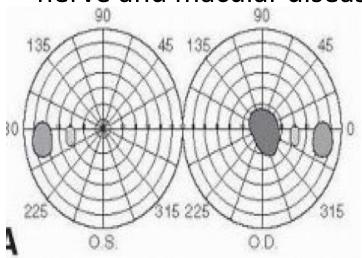

Paracentral scotoma
involes area adjacent to

 fixation point

- Caecocentral scotoma...extends from blind spot to fixation.
- Central, paracentral and caecocentral are all suggestive of process involving papillomacular bundle.
- Scotom involving blind spot implies optic neuropathy.

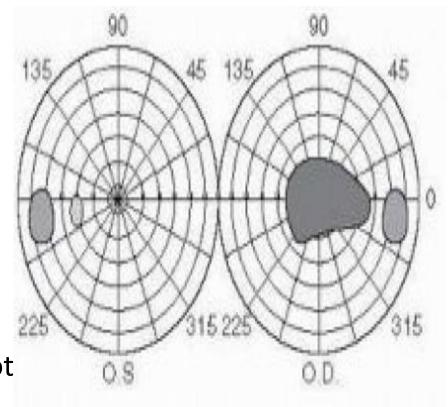

 Arcuate scotoma ...crescent defect arching out of blind spot

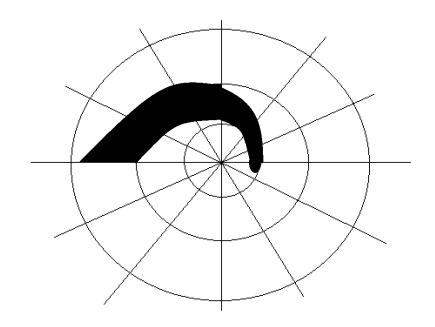

Junctional scotoma

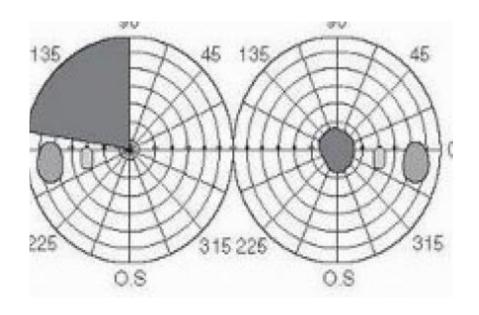

HEMIANOPIA

....homonymous or heteronymous

Homonymous hemianopia can be

a.complete

b.incomplete

i.congruous

ii.incongrous

(1) Lesion in left superior temporal retina causes a corresponding field defect in the left inferior nasal visual field. Right visual field Left visual field Left nasal retina (3) Chiasmal lesion causes (2) Total blindness right eye. Complete lesion of right bitemporal hemianopia. optic nerve. Right temporal retina Left optic nerve Right optic tract Lateral geniculate body (4) Right incongruous (5) Left homonymous hemianopia due to a superior quadrantanopia lesion of the left optic due to lesion of inferior tract (least common optic radiations in site for hemianopia). temporal lobe. Corpus colliculi Geniculocalcarine tract Left occipital lobe (6) Right homonymous inferior (7) Right congruous incomplete homonymous quadrantanopia due to involvement of optic radiations hemianopia. (upper-left optic radiation in this case). (8) Right homonymous hemianopia due to a lesion of the left hemisphere. The pupillary light reflex is not impaired if the lesion is beyond the tract.

Normal blind spots

- The close the optic radiations get to the occipital lobe, the closer lie corresponding visual fibres from both eyes.
- The more congruous the field defect, the most posterior the lesion is likely to be.
- Incongrous defect ...lesion is likely to be anteriorly.

Superior quantrantopsia

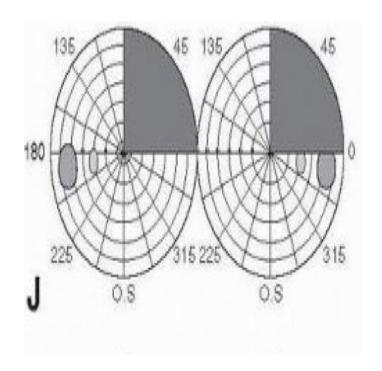

Inferior quadrantopsia

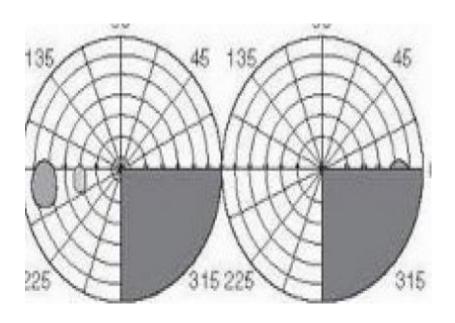

Macular sparing hemianopia

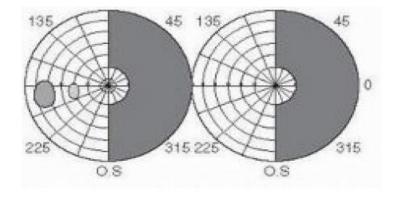

- PUPIL EVALUATION
- 1.Size....normal size is 2mm-6mm.
- 2.shape...normal shape is round, with smooth regular outline
- 3. Equality... difference of 2mm is considered significant

Mild degree of inequality occurs in 15-20% of normal individuals.

- Normally, the people of abducting eye may dilate and adducting eye constricts with extreme lateral gaze, causes physiologic anisocoria (Tournay pupillary phenomenon).
- Anisocoria due to horners is greater in dark because the affected pupil don't dilate
- Anisocoria due to parasympathetic denervation like Adie Tonic pupil is more evident in bright light because the affected pupil don't constrict.

Position...normally in the centre of iris.

