# **Journal of Clinical Case Reports**

Case Report Open Access

# Infant ALK-Positive Anaplastic Large Cell Lymphoma with Unfavourable Prognostic Features and Neutrophilia at Presentation

Andrea M Malone<sup>1\*</sup>, Lorna Storey<sup>1</sup>, Michael McDermot<sup>2</sup> and Owen P Smith<sup>1</sup>

<sup>1</sup>Departments of Haematology, Our Lady's Children's Hospital, Dublin 12, Ireland <sup>2</sup>Departments of Pathology, Our Lady's Children's Hospital, Dublin 12, Ireland

#### **Abstract**

Anaplastic large cell lymphoma (ALCL) is an uncommon form of non-Hodgkin lymphoma in younger patients, accounting for less than 15% of cases. It is exceedingly rare in infants, with a median age at diagnosis of 12 years. Various treatment strategies have been studied in pediatric ALCL, however the long-term event free survival is approximately 70% regardless of treatment approach. We present the case of six month old infant with anaplastic lymphoma kinase (ALK) positive ALCL with unfavourable prognostic features. We elected to treat with upfront brentuximab in addition to combination chemotherapy. This achieved a clinical and molelcular remission of the disease. The treament was well tolerated.

Keywords: ALCL; Child; Pediatric; Infant; MDD; ALK titre

#### Introduction

Anaplastic large cell lymphoma (ALCL) is an uncommon form of non-Hodgkin lymphoma in younger patients, accounting for less than 15% of cases. It is exceedingly rare in infants, with a median age at diagnosis of 12 years. Various treatment strategies have been studied in pediatric ALCL, however the long-term event free survival is approximately 70% regardless of treatment approach [1,2]. Outcomes for infants with this disease have been reported to be inferior to that of older children [3]. The emergence of novel biological agents on the therapeutic landscape in ALCL has provided opportunities for new treatment modalities in an effort to improve long term outcomes in pediatric patients, with agents targeting either CD30 or the anaplastic lymphoma kinase (ALK) protein being added to chemotherapy regimens for newly diagnosed patients. These agents have been studied in patients with recurrent ALCL [4]. Furthermore, the use of minimal residual disease technology to detect minimally disseminated disease (MDD) before therapy and minimal residual disease (MRD) after therapy has recently been shown to be of prognostic significance in pediatric ALCL [5,6]. Until recently, risk stratification of children with ALCL was based on clinical parameters alone [7]. Here, we describe a case of ALCL in an infant, with a high risk of relapse based on disease assessment by recently described biological parameters, meriting up front treatment with novel biological agents.

## **Case Report**

A 6-month-old girl presented with a 3-week history of fever, irritability, generalised lymphadenopathy and palpable splenomegaly. Laboratory data showed a leucocytosis of  $34.6\times10^9$ /l with a neutrophilia (66%), and an elevated LDH (1069 U/L (310-790)). Radiological investigations corroborated clinical findings and did not show any

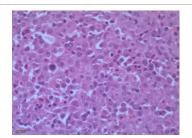

Figure 1: Histological examination of an axillary node showed total effacement of the lymph node, with a background of lymhocytic cells and plasma cells.

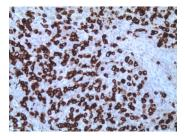

**Figure 2:** The CD30 immunostain showed strong cytoplasmic Golgi staining with CD68 highlighting background histiocytes.

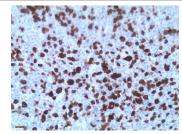

**Figure 3:** Anaplastic lymphoma kinase (ALK) stain is strongly positive in both nuclear and cytoplasmic regions. CD3 and CD5 are positive in the large ALK-positive cells within the effaced lymph node.

additional visceral abnormalities. Bone marrow cytomorphology showed granulocytic hyperplasia with left shift and a myeloid erythroid ratio of 15:1. Histological examination of an axillary node showed total effacement of the lymph node, with a background of lymhocytic cells and plasma cells (Figure 1). The CD30 immunostain showed strong cytoplasmic Golgi staining (Figure 2) with CD68 highlighting

\*Corresponding author: Andrea M Malone, Departments of Haematology, Our Lady's Children's Hospital, Dublin 12, Ireland, Tel: +353 1 409 6100; E-mail: andrea.malone@olchc.ie

Received April 13, 2016; Accepted April 25, 2016; Published April 27, 2016

Citation: Malone AM, Storey L, McDermot M, Smith OP (2016) Infant ALK-Positive Anaplastic Large Cell Lymphoma with Unfavourable Prognostic Features and Neutrophilia at Presentation. J Clin Case Rep 6: 778. doi:10.4172/2165-7920.1000778

**Copyright:** © 2016 Malone AM, et al. This is an open-access article distributed under the terms of the Creative Commons Attribution License, which permits unrestricted use, distribution, and reproduction in any medium, provided the original author and source are credited.

J Clin Case Rep ISSN: 2165-7920 JCCR, an open access journal

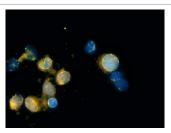

Figure 4: Interphase FISH analysis on a touch prep with an ALK probe shows a rearrangement involving this locus.

background histiocytes. Anaplastic Lymphoma Kinase (ALK) stain is strongly positive in both nuclear and cytoplasmic regions (Figure 3). CD3 and CD5 are positive in the large ALK-positive cells within the effaced lymph node. Interphase FISH analysis on a touch prep with an ALK probe shows a rearrangement involving this locus (Figure 4). NPM-ALK fusion—gene specific reverse transcriptase detected minimally disseminated disease (MDD) in the bone marrow and a low anti-ALK antibody titre (<1/750) was found in her blood.

The patient was induced with dexamethasone and vinblastine and demonstrated prompt resolution of lymphadenopathy and neutrophilia. As there is no gold standard for the treatment of very high-risk ALCL, we decided to administer multiagent chemotherapy with the addition of brentuximab vedotin, an antibody-drug conjugate containing an anti-CD30 monoclonal antibody linked to a tubulin inhibitor (monomethylauristatin E). We considered the use of crizotinib, a protein kinase inhibitor with activity against the ALK fusion protein, however it's capsule formulation precluded its use in an infant. MRD assessment after induction will aid further prognostication in this patient.

### Discussion

Over 90% of child and adolescent ALK-positive ALCL carry the translocation t (2;5) that results in the NPM-ALK chimeric fusion product and subsequent ALK expression [8,9]. Expression of ALKfusion genes is unique to the lymphoma cells, allowing the analysis of minimal disseminated disease (MDD) and minimal residual disease (MRD) in blood and bone marrow. MDD is generally defined as submicroscopic bone marrow involvement at diagnosis. Patients with ALK-positive ALCL produce antibodies to ALK and the anti-ALK antibody titre has been shown to inversely correlate with the risk of relapse [10]. The combination of a lympho-histiocytic histological variant (negative prognostic factor [11,12], positive MDD and a low ALK antibody titre stratifies our patient to have high-risk disease, with a progression free survival in the region of approximately 25% [5]. The availability of novel biological targeting agents hold promise for improved treatment outcomes in this group of high-risk patients with easily measurable biological parameters, and are currently being studied in children with newly diagnosed ALCL. ALK inhibitors have been shown to be effective in relapsed and refractory disease, however two cases of prompt disease relapse on withdrawal of crizotinib have been recently reported, demonstrating that quiescent neoplastic cells that evaded detection by PCR testing measuring levels of NPM-ALK have the ability to reappear abruptly and cause overt clinical relapse of disease. I Improvement in outcome in children with ALCL may also be achieved with the application of novel risk stratification approaches to treatment incorporating MRD and ALK antibody titres. Cancer in infancy is inherently a rare event; non-Hodgkin lymphoma and specifically ALCL is exceedingly rare.

#### References

- Rosolen A, Pillon M, Garaventa A, Burnelli R, d'Amore ES, et al. (2005) Anaplastic large cell lymphoma treated with a leukemia-like therapy: report of the Italian Association of Pediatric Hematology and Oncology (AIEOP) LNH-92 protocol. Cancer 104: 2133-2140.
- Laver JH, Kraveka JM, Hutchison RE, Chang M, Kepner J, et al. (2005) Advanced-stage large-cell lymphoma in children and adolescents: results of a randomized trial incorporating intermediate-dose methotrexate and high-dose cytarabine in the maintenance phase of the APO regimen: a Pediatric Oncology Group phase III trial. J Clin Oncology 23: 541-547.
- Mann G, Attarbaschi A, Burkhardt B, Niggli F, Klapper W, et al. (2007) Clinical characteristics and treatment outcome of infants with non-Hodgkin lymphoma. Br J Haematol 139: 443-449.
- Mosse YP, Lim MS, Voss SD, Wilner K, Ruffner K, et al. (2013) Safety and activity of crizotinib for paediatric patients with refractory solid tumours or anaplastic large-cell lymphoma: a Children's Oncology Group phase 1 consortium study. Lancet Oncol 14: 472-480.
- Mussolin L, Damm-Welk C, Pillon M, Zimmermann M, Franceschetto G, et al. (2013) Use of minimal disseminated disease and immunity to NPM-ALK antigen to stratify ALK-positive ALCL patients with different prognosis. Leukemia 27: 416-422.
- Damm-Welk C, Mussolin L, Zimmermann M, Pillon M, Klapper W, et al. (2014) Early assessment of minimal residual disease identifies patients at very high relapse risk in NPM-ALK-positive anaplastic large-cell lymphoma. Blood 123: 334-337.
- Le Deley MC1, Reiter A, Williams D, Delsol G, Oschlies I, et al. (2008) Prognostic factors in childhood anaplastic large cell lymphoma: results of a large European intergroup study. Blood 111: 1560-1566.
- Damm-Welk C, Klapper W, Oschlies I, Gesk S, Röttgers S, et al. (2009) Distribution of NPM1-ALK and X-ALK fusion transcripts in paediatric anaplastic large cell lymphoma: a molecular-histological correlation. Br J Haematol 146: 306-309.
- Perkins SL, Pickering D, Lowe EJ, Zwick D, Abromowitch M, et al. (2005) Childhood anaplastic large cell lymphoma has a high incidence of ALK gene rearrangement as determined by immunohistochemical staining and FISH: a genetic and pathological correlation. Br J Haematology 131: 624-627.
- Ait-Tahar K, Damm-Welk C, Burkhardt B, Zimmermann M, Klapper W, et al. (2010) Correlation of the autoantibody response to the ALK oncoantigen in pediatric anaplastic lymphoma kinase-positive anaplastic large cell lymphoma with tumor dissemination and relapse risk. Blood 115: 3314-3319.
- Lamant L, McCarthy K, d'Amore E, Klapper W, Nakagawa A, et al. (2011) Prognostic Impact of Morphologic and Phenotypic Features of Childhood ALK-Positive Anaplastic Large Cell Lymphoma: Results of the ALCL99 Study. JCO 29: 4669-4676.
- Gambacorti-Passerini C, Mussolin L, Brugieres L (2016) Abrupt Relapse of ALK-Positive Lymphoma after Discontinuation of Crizotinib. N Engl J Med 374: 95-96.