Clinical case

Hemopericardium, cardiac tamponade, and liver abscess in a young male

Vitorino Modesto dos Santos,* 🖂 Lister Arruda Modesto dos Santos[‡]

*Catholic University Medical Course and Armed Forces Hospital, Brasília-DF, Brazil; [‡]State Workers Hospital of São Paulo-SP, Brazil. Word received: 24-VII-2017; accepted: 05-X-2017

ABSTRACT. A previously healthy 18-year-old man was admitted with asthenia, fever, shivering, oppressive chest pain, and orthopnea of three-day duration. He had an infected finger wound and lymphangitis on his forearm, self-medicated with topical ointments unsuccessfully. He was febrile (39 °C), hypotensive, with low SpO₂ and oliguria, without peripheral edema, hepatojugular reflux or pericardial friction rub. He suddenly had jugular distention, muffled heart sounds and paradoxical pulse, indicating cardiac tamponade, further confirmed. Erythrocyte sedimentation rate, neutrophil-lymphocyte count ratio, C-reactive protein, and procalcitonin) were elevated. Despite of intensive care he had irreversible cardiac arrest. Autopsy revealed hemopericardium causing death by cardiac tamponade and pulmonary edema, in addition to fibrinous pericarditis, hepatic abscess, and acute tubular necrosis. Methicillin-resistant *Staphylococcus aureus* (MRSA) was found in tissue and blood samples. Eventual tuberculosis coinfection and pericardial involvement by malignancy were ruled out. The role of autopsy to better understand mechanisms of cardiac tamponade is commented.

Key words: Cardiac tamponade, hemopericardium, liver abscess, pericarditis.

RESUMEN. Un hombre previamente sano de 18 años ingresó al hospital con astenia, fiebre, temblores, dolor torácico opresivo y ortopnea, con duración de tres días. Presentaba una herida infectada en un dedo de la mano y linfangitis en el antebrazo, automedicadas con ungüentos tópicos sin mejora. Estaba febril (39 °C), con hipotensión, baja SpO₂ y oliguria, sin edema periférico, reflujo hepatoyugular o frote pericárdico. De súbito tuvo distensión yugular, sonidos amortiguados del corazón y pulso paradójico, indicando un taponamiento cardíaco, que fue confirmado. La velocidad de sedimentación de eritrocitos, la proporción de recuento de neutrófilos y linfocitos, la proteína C reactiva y la procalcitonina fueron elevados. A pesar de los cuidados intensivos tuvo paro cardíaco irreversible. La autopsia reveló hemopericardio causando muerte por taponamiento cardíaco y edema pulmonar, además de pericarditis fibrinosa, absceso hepático y necrosis tubular aguda. *Staphylococcus aureus* resistente a la meticilina (MRSA) se encontró en muestras de tejido y sangre. Eventual coinfección por tuberculosis o invasión pericárdica por malignidad fueron descartadas. Se comenta el papel de la autopsia para comprender mejor los mecanismos del taponamiento cardíaco.

Palabras clave: Taponamiento cardíaco, hemopericardio, absceso hepático, pericarditis.

INTRODUCTION

NCT

Neumol Cir Torax Vol. 76 - Núm. 4:325-328 Octubre-diciembre 2017

Cardiac tamponade is reported as a severe complication in nearly 15% of acute purulent pericarditis caused by community acquired infection by *Staphylococcus aureus*,¹⁻¹⁵ agent that has been described in up to 36% of purulent effusions in this group of patients.¹ Pericardial involvement more often occurs during bloodstream infections, but may origin as an extension of contiguous infectious foci; the main risk factors of this condition include immunosuppression, thoracic surgery, and percutaneous invasive procedure.^{1,2,4,9,14-16} Additionally to infections, malignancy, myocardial infarction, autoimmune diseases, uremia, hypothyroidism, radiation, drugs, and iatrogenesis can cause pericardial effusions.^{4,6,9,10,16-18} Purulent pericarditis is a severe condition with up to 40% of mortality even if treated.^{1,3,7,8,15}

The pericardial sac of normal people contains between 15 to 50 mL of serous fluid.¹⁸ An acute increasing from 100 to 150 mL of fluid is sufficient to cause cardiac tamponade, and one to two liters of fluid is needed to origin this condition if the accumulation is gradual.¹⁸ Cardiac tamponade is clinically suggested by hypotension, high jugular venous pressure, muffled heart sounds; but paradoxical pulse and electrocardiographic and echocardiographic findings have higher sensitivity and specificity for characterization of this condition.^{1,7,8,13,16}

Hemopericardium may be idiopathic, or due to pacemaker or catheter insertion, pericardiotomy, aortic

Este artículo puede ser consultado en versión completa en http://www.medigraphic.com/neumologia

dissection, malignancy, trauma, uremia, tuberculosis and drugs.^{2,16-19} Worthy of note is the overlapping of hemorrhagic with other type of pericardial effusion, as described in cardiac tamponade due to purulent pericarditis by *Staphylococcal* infection.^{6,17}

The modality of drainage procedure is not yet consensual and depends upon the type of effusion, general patient health, physician experience, and institutional resources.^{9,18} Despite of elevated rate of idiopathic cardiac tamponades (20%), pericardial tissue biopsy is not an essential procedure in the initial phase of diagnostic evaluations and management.⁹ Autopsy studies in patients with diagnosis of cardiac tamponade due to acute pericarditis have been scarcely reported; so, some physiopathological mechanisms can remain unclear.

CASE PRESENTATION

An 18-year-old male searched for medical attention complaining of asthenia, fever, shivering, oppressive thoracic pain and orthopnea that started three days prior to admission. His medical antecedents were unremarkable, without alcohol abuse or use of any illicit drugs. He had been fishing in a lagoon and suffered a contaminated injury in the right index finger that evolved with local inflammatory signs and lymphangitis over the ipsilateral forearm. Instead of proper medical orientation he decided control the wound utilizing topical treatment. Physical examination on admission showed 39 °C, hypotension, tachycardia, low SpO₂, and oliguria; so, underwent immediate broad spectrum antimicrobials and intensive care support. There was no peripheral edema, hepatojugular reflux or pericardial friction rub; the chest pain intensity did not change with chest positions, and the breath sounds were decreased. He evolved hypotense, with jugular distention, muffled heart sounds and paradoxical pulse. Routine laboratory tests revealed anemia, neutrophilic leukocytosis, thrombocytopenia, hypoalbuminemia, hyponatremia, hyperglycemia; elevated levels of transaminases, urea and creatinine; and urinalysis showed hematuria, high sodium concentration and granular casts. The determinations of erythrocyte sedimentation rate, neutrophil-lymphocyte count ratio, C-reactive protein, and procalcitonin revealed significant elevated levels; whereas the pro-BNP, and all the markers of myocardial necrosis were detected within the normal ranges. The electrocardiographic low voltage and PR segment depression suggesting pericardial effusion, and the echocardiogram showing huge pericardial effusion, collapse of the right chambers, and abnormal movement of interventricular septum indicated cardiac

tamponade. A sudden cardiopulmonary arrest occurred before the hospital care for more than four hours and, in spite of the routine resuscitation maneuvers, the death of the patient was inevitable. Pericardial puncture or other invasive procedures were not done before the patient's death. On postmortem study, the pericardial section revealed a massive hemopericardium, which caused the cardiac tamponade. The heart weighed 330 g (0.43% of the body weight). The aorta and coronary arteries as well as cardiac cavities and valves were all intact. There was associated fibrinous pericarditis, pulmonary edema, hepatic abscess, and acute tubular necrosis (figure 1). Pulmonary and renal abscesses were also found. Methicillin-resistant Staphylococcus aureus (MRSA) was isolated in abscesses, blood, and pericardial fluid.

DISCUSSION

Acute pericarditis accounts for nearly 5% of nonischemic emergency medical help.⁴ The early diagnosis may constitute a challenging task for primary health care workers. Cardiac tamponade due to purulent pericarditis may be fatal without pericardiocentesis; the echocardiography confirming this diagnosis can be life-saving in emergency attention.7,8,10-13 This clinical condition can be characterized by the following criteria: pericardial chest pain; pericardial rub; new widespread ST elevation or PR depression on ECG; and new or worsening pericardial effusion;18 nevertheless, pericardial effusion is not needed to establish the diagnosis of pericarditis.⁴ Additional data include elevated inflammatory biomarkers and images of pericardial inflammation by computed tomography and magnetic resonance.^{4,18} Pericarditis can be categorized in accordance with duration: acute-less than four to six weeks; incessant-more than four to six weeks and less than three months; chronic-more than three months; and recurrent-new episodes occurring at intervals of four to six weeks.4

The infection herein described was acquired in the community, and the agent invaded the blood stream through a skin wound.¹ The young patient had an infection by MRSA followed by sepsis that irreversibly evolved to lethal *exitus* due to cardiac tamponade. Specific causes are easily found in 90% of large effusions, but this occurred after his death;² the severity of clinical events with very short period for medical support led to this outcome. Based on the autopsy findings, the diagnoses of pericarditis, hemopericardium, and hepatic, renal and pulmonary abscesses, in addition to acute tubular necrosis were characterized. Immediately before death, clinical and complementary data were

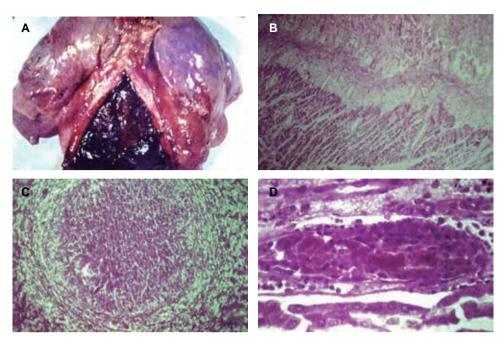

Figure 1. A) Overview of the heart and lungs at autopsy showing, by pericardial section, the partially clotted content of the huge hemopericardium, and edematous lungs; B) (Pericardial biopsy, H&E stain, medium power magnification): presence of edema, mild inflammatory infiltrates and surface fibrin, and absence of abscesses on the serous surface; C) (Liver sample, H&E stain, medium power magnification): histopathological characteristics of the hepatic abscess, which presented with the predominance of neutrophils; and D) (Renal medulla, H&E stain, medium power magnification): features of the acute tubular necrosis characterized by dilation and degenerative changes of tubular cells, and red blood cell casts.

strongly consistent with the diagnosis of pericarditis and voluminous pericardial effusion evolving to cardiac tamponade. The patient herein reported had an overlap of fibrinous pericarditis with hemopericardium;6,17 the fluid was hemorrhagic, but histologic features were consistent with fibrinous pericarditis. Tuberculosis and viruses are the main causes of pericarditis; a condition categorized as fibrinous, fibrinous purulent, unspecific chronic, hemorrhagic, granulomatous, caseous, constrictive, post-myocardial infarction, and Dressler's syndrome.^{2,4,16,19} Hemopericardium is usually associated with tuberculosis, malignant infiltration, and previous cardiac surgery;2,16,19 in the present case study the hemorrhagic fluid had a relationship with S. aureus infection.³ Worthy of note, this agent has been very often associated with blood borne dissemination, evolving to sepsis or shock with acute tubular necrosis, and also myocardial abscess.^{3,15} Hemorrhagic pericardial effusions found in tuberculosis can be due to eroded lesions into the pericardium;19 similar phenomenon might explain the hemopericardium in the present report. The hypothesis of a S. aureus coinfection with tuberculosis was an initial concern in this patient;¹³ however, histopathological and microbiological evaluations ruled out this possibility.

The presence of liver abscess might constitute additional concern about differential diagnosis with amebic infection associated with pericardial effusion by the Larrey's aperture.² Nevertheless, the autopsy study revealed the bacterial etiology and absence of protozoans; and there were neither open lesions on the hepatic surface, nor fistulous tract to pericardium.

CONCLUSIONS

Autopsies can play a significant role to better understanding the physiopathological mechanisms involved in acute pericarditis with effusion causing death by cardiac tamponade. Hemopericardium may be associated with benign and malignant causes of acute pericarditis. Testing biomarkers of bloodstream infection may have clinical value in these conditions. Case studies can enhance the suspicion index, contributing to early diagnosis of pericarditis.

Acknowledgements

The authors would like to thank Almir José Batista, the official photographer of the Armed Forces Hospital, in Brasília-DF, Brazil for the images that illustrate this study.

REFERENCES

- 1. Bagavathy K, Raju SK, Joseph R, Kumar A. Cardiac tamponade complicating purulent pericarditis due to community acquired methicilin resistant Staphylococcus aureus (CA-MRSA). Conn Med 2014;78(3):163-165.
- Bernadette NN, Kamgaing N, Monebenimp F, Simeu C. Human immunodeficiency virus infection in a child revealed by a massive purulent pericarditis mistaken for a liver abscess due to Staphylococcus aureus. Afr J Paediatr Surg 2015;12(1):71-73. doi: 10.4103/0189-6725.150988.
- Caksen H, Uzüm K, Yüksel S, Basrîüstünbas H, Oztürk MK, Narin N. Cardiac findings in childhood staphylococcal sepsis. Jpn Heart J 2002;43(1):9-11.
- 4. Dababneh E, Siddique M. *Pericarditis*. StatPearls. Treasure Island (FL): StatPearls Publishing; 2017.
- 5. Dionísio MT, António M, Silva PV, et al. Descending necrotizing mediastinitis presenting as cardiac tamponade. Rev Port Cardiol 2011;30(2):243-248.
- Durão D, Fernandes AP, Marum S, Marcelino P, Mourão L. Cardiac tamponade secondary to methicillin-resistant Staphylococcus aureus pericarditis. Rev Port Cardiol 2008;27(7-8):953-958.
- Gabler M. Cardiac tamponade secondary to purulent pericarditis diagnosed with the aid of emergency department ultrasound. Am J Emerg Med 2017;2017;35(8):1212.e1-1212.e3. doi: 10.1016/j. ajem.2017.04.068.
- Gunatilake SS, Yapa LG, Gallala M, Gamlath R, Rodrigo C, Wimalaratna H. Lemierre's syndrome secondary to community-acquired methicillin-resistant Staphylococcus aureus infection presenting with cardiac tamponade, a rare disease with a life-threatening presentation: a case report. Int J Emerg Med 2014;7:39. doi: 10.1186/s12245-014-0039-y.
- Kabukcu M, Demircioglu F, Yanik E, Basarici I, Ersel F. Pericardial tamponade and large pericardial effusions: causal factors and efficacy of percutaneous catheter drainage in 50 patients. Tex Heart Inst J 2004;31(4):398-403.
- Kurahara Y, Kawaguchi T. Cardiac tamponade with community-acquired methicillin-resistant Staphylococcus aureus pericarditis. Intern Med 2013;52(15):1753.
- 11. Lee JH, Noh YS, Lee YH, et al. Pleural and pericardial empyema in a patient with continuous ambulatory

peritoneal dialysis peritonitis. Korean J Intern Med 2013;28(5):626-627. doi: 10.3904/kjim.2013.28.5.626.

- Lutmer JE, Yates AR, Bannerman TL, Marcon MJ, Karsies TJ. Purulent pericarditis secondary to communityacquired, methicillin-resistant Staphylococcus aureus in previously healthy children. A sign of the times? Ann Am Thorac Soc 2013;10(3):235-238. doi: 10.1513/ AnnalsATS.201211-104BC.
- 13. Peter ID, Shehu AU, Ibrahim UA, et al. Pyopericardium with cardiac tamponade in a Nigerian child with acute osteomyelitis. J Cardiovasc Echogr 2017;27(2):71-73. doi: 10.4103/jcecho.jcecho_45_16.
- Shih HI, Wu CJ, Chi CY, et al. Metastatic complications of pericarditis and cardiac tamponade as a result of Staphylococcus aureus bacteremia developing during antimicrobial therapy. Intern Med 2013;52(3):389-391.
- Yoon JK, Rahimi MB, Fiore A, Schowengerdt K, Jureidini SB. Bacterial pancarditis with myocardial abscess: successful surgical intervention in a 14-month-old boy. Tex Heart Inst J 2015;42(1):55-57. doi: 10.14503/THIJ-13-3685.
- Montera MW, Mesquita ET, Colafranceschi AS, Oliveira-Junior AM, Rabischoffsky A, Ianni BM, et al. Sociedade Brasileira de Cardiologia. I Diretriz Brasileira de Miocardites e Pericardites. Arq Bras Cardiol 2013;100(4 suppl. 1):1-36.
- Barski L, Shalev L, Zektser M, Malada-Mazri H, Abramov D, Rafaely Y. *Large hemorrhagic pericardial effusion*. Isr Med Assoc J 2012;14(6):367-371.
- 18. Willner D, Bhimji S. *Pericardial effusion*. SourceStatPearls. Treasure Island (FL): StatPearls Publishing; 2017.
- 19. Hayase N, Inokuchi R, Nakamura K, et al. Sudden cardiac arrest caused by tuberculous pericarditis with hemorrhagic pericardial effusion. Intern Med 2012;51(22):3197-3201.

Corresponding author:

Vitorino Modesto dos Santos Armed Forces Hospital. Estrada do Contorno do Bosque s/n, Cruzeiro Novo, 70658-900, Brasília-DF, Brazil. Telephone: #55-61 39662103. Fax: #55-61 32331599. E-mail: vitorinomodesto@gmail.com

Disclosure of potential conflicts of interest: The author had full freedom of manuscript preparation and there were no potential conflicts of interest.