# Bones and Ligaments of Pelvis

## Median (sagittal) section



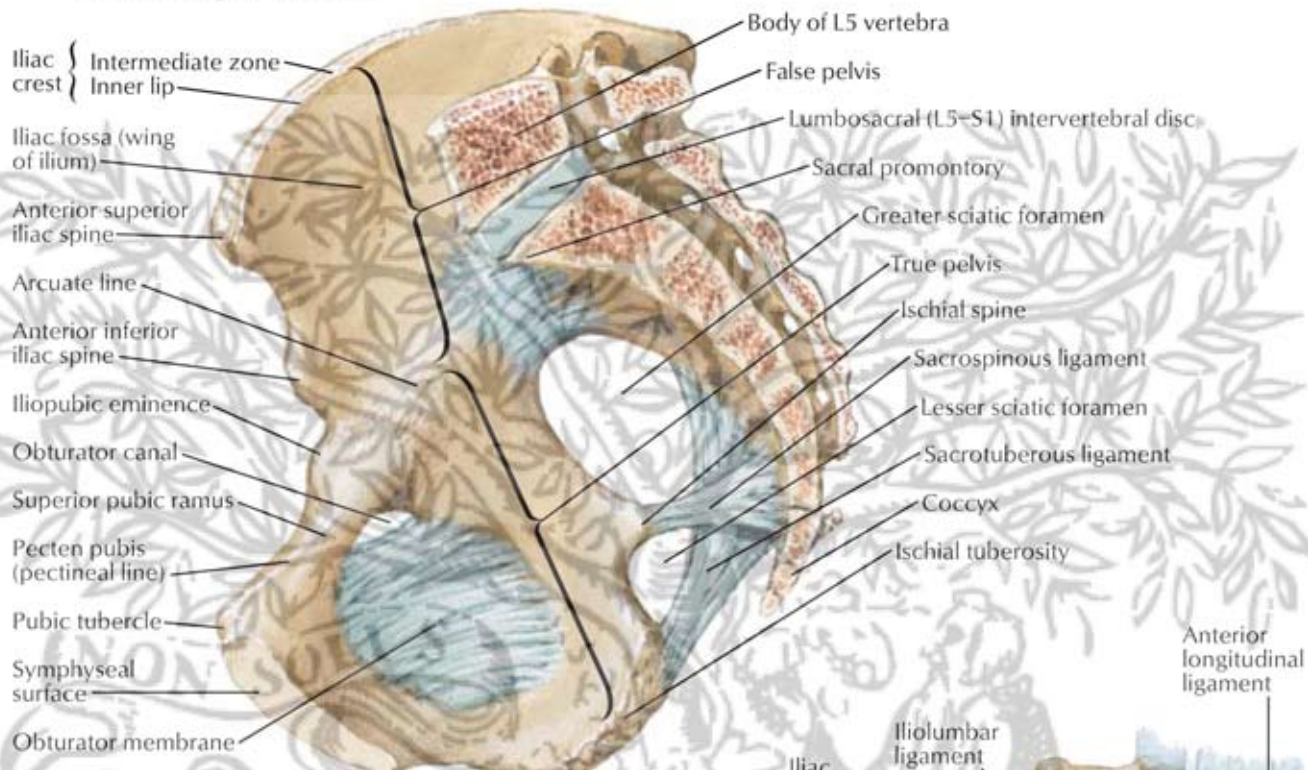

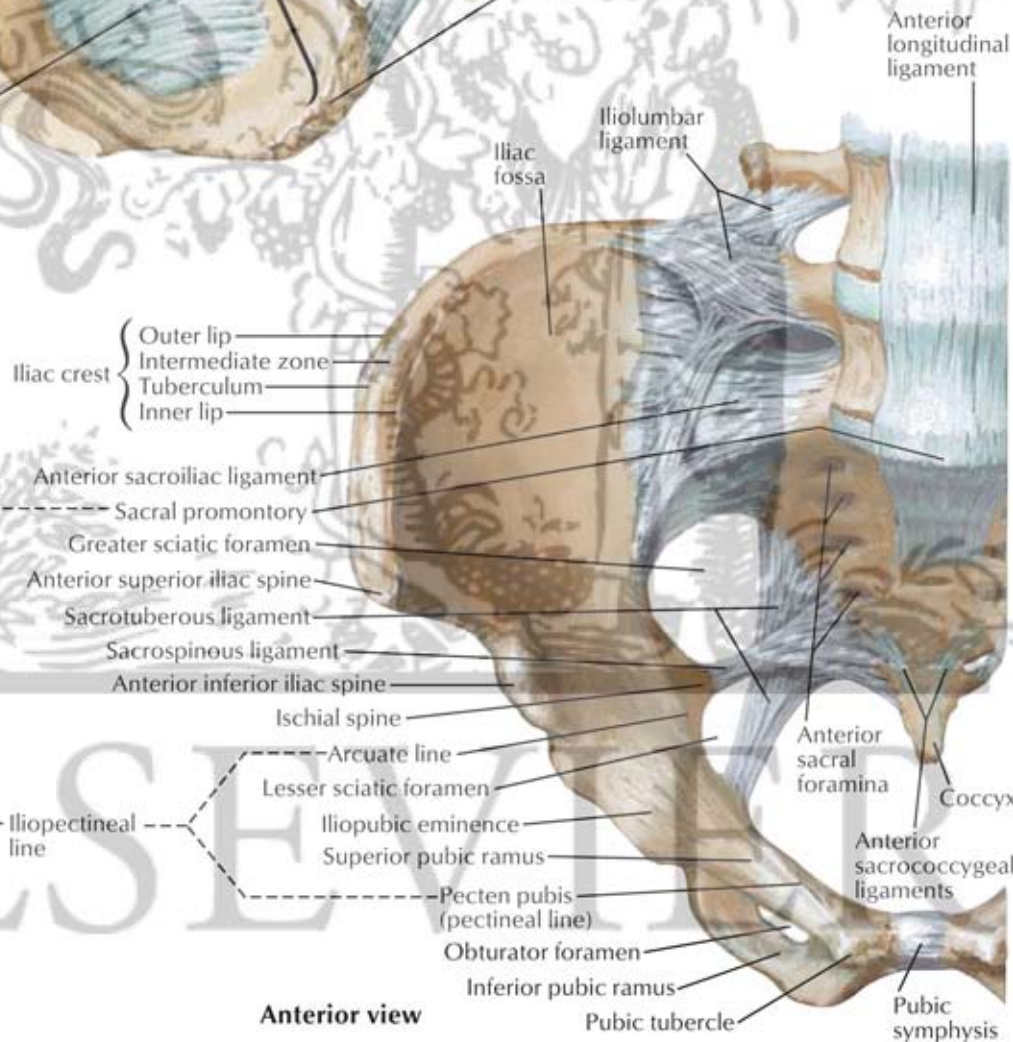

Linea terminalis

Iliopectineal line

*F. Netter M.D.*

## Anterior view