Right knee in flexion: anterior view



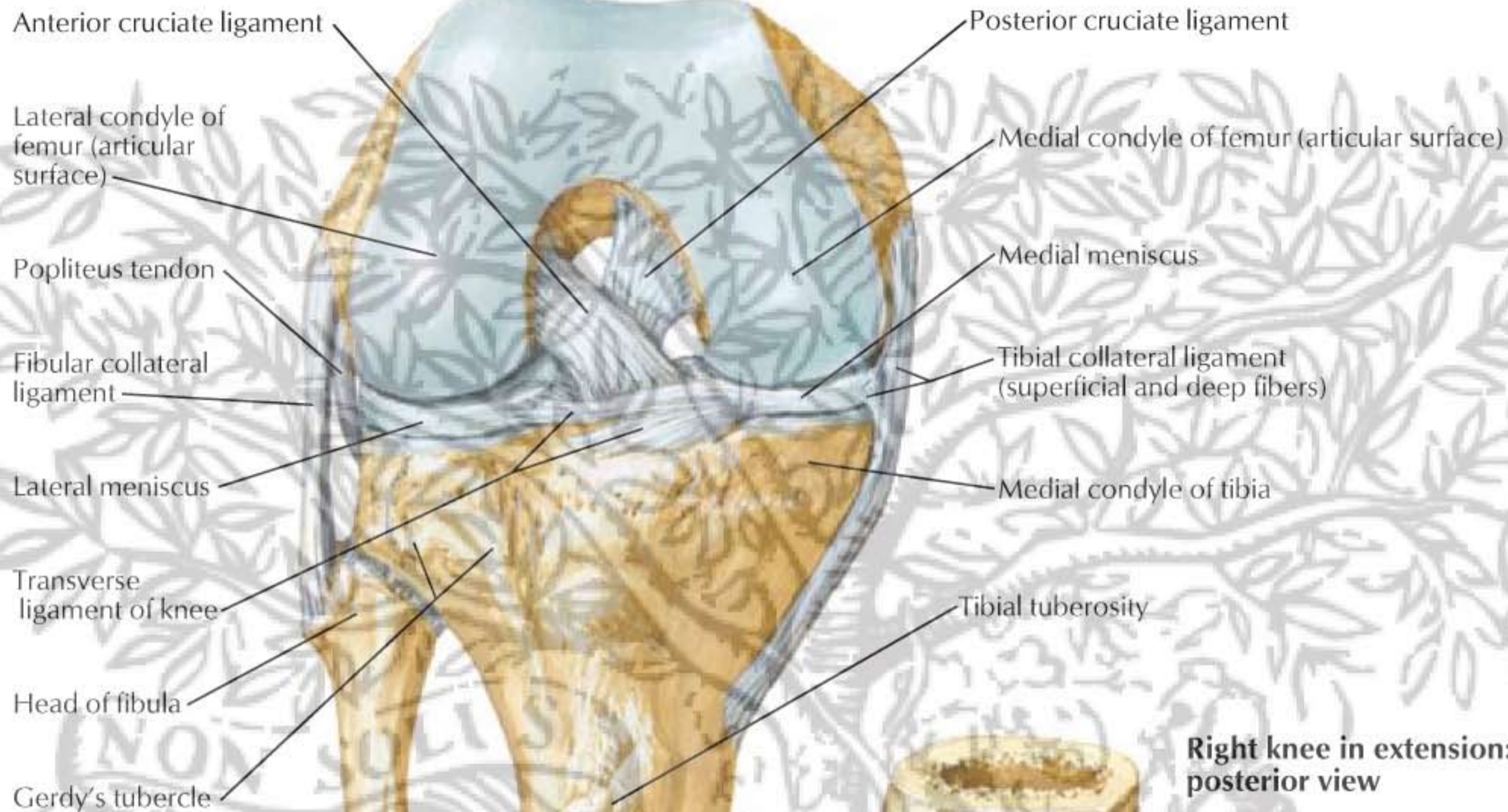

Right knee in extension: posterior view



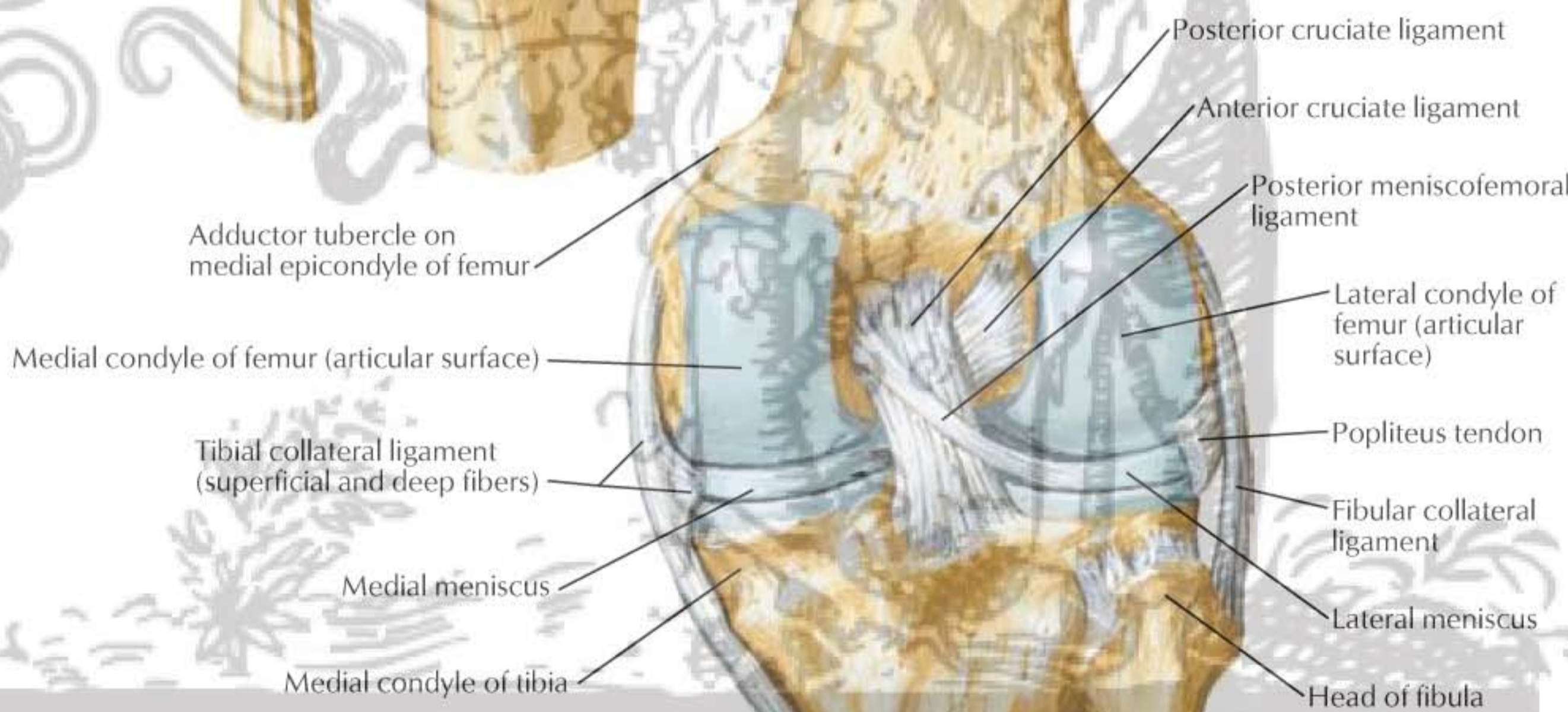

ELSEVIER

F. Netter M.D.