Case of the Quarter

Fulminant hepatic failure in autoimmune polyendocrine syndrome type-I

¹R Sinha, ²AR Chapman, ³GT Reid, ⁴PC Hayes

¹Clinical Research Fellow, Scottish Liver Transplant Unit, Royal Infirmary Edinburgh, Edinburgh; ²Core medical trainee, Royal Infirmary of Edinburgh; ³Specialist registrar in histopathology, Royal Infirmary of Edinburgh; ⁴Professor of hepatology, Royal Infirmary of Edinburgh, Edinburgh, UK.

ABSTRACT Fulminant hepatic failure is liver disease that causes encephalopathy within 8 weeks of onset of symptoms or within 2 weeks of onset of jaundice in a patient without prior evidence of liver disease. Autoimmune polyendocrine syndrome type-I is an autoimmune autosomal-recessive condition causing parathyroid and adrenal insufficiency, alopecia, chronic mucocutaneous candidiasis, ectodermal dystrophy and, rarely, hepatitis. Although the liver can be affected as a consequence of the autoimmune process, the spectrum of disease activity is varied. Autoimmune hepatitis develops in 10–20% of patients and successful liver transplantation has been reported in pediatric patients who failed immunosuppressive treatment. We report fulminant hepatic failure in an adult patient with autoimmune polyendocrine syndrome type-I who responded to medical treatment and did not require liver transplantation. We highlight the diagnostic scoring system for autoimmune hepatic failure.

Correspondence to R Sinha Scottish Liver Transplant Unit Royal Infirmary of Edinburgh Little France Edinburgh EH16 4SA UK

e-mail rohits78@gmail.com

۲

KEYWORDS autoimmune polyendocrine syndrome type-I, autoimmune hepatitis, fulminant hepatic failure, liver transplantation

DECLARATION OF INTERESTS No conflict of interest declared.

INTRODUCTION

Autoimmune polyendocrine syndrome-1 (APS-1) is an autoimmune autosomal-recessive condition causing parathyroid and adrenal insufficiency, alopecia, chronic mucocutaneous candidiasis, ectodermal dystrophy and, rarely, hepatitis. This condition is also known as autoimmune polyendocrinopathy candidiasisectodermal dystrophy (APECED), Whitaker's syndrome or Blizzard's syndrome. The syndrome was first described by Neufeld and Blizzard¹ in the 1960s as a rare syndrome presenting in childhood. We describe an unusual and aggressive autoimmune hepatitis, a rare presentation of APS-1 syndrome in a young woman, causing hyperacute fulminant hepatic failure (FHF), i.e. liver disease that causes encephalopathy within 8 weeks of onset of symptoms or within 2 weeks of onset of jaundice in a patient without prior evidence of liver disease.² This case highlights the importance of a multi-system approach to acute liver failure and illustrates the contribution of aggressive medical management in avoiding the need for liver transplantation.³

CASE REPORT

A 23-year-old woman presented to a local hospital with a 4-day history of worsening jaundice. She was transferred to the tertiary liver unit in Edinburgh with

۲

FHF. At the time of transfer, the patient had developed grade II encephalopathy with agitation and restlessness with a Glasgow Coma Scale of 10 (E3V4M5). There was no history of a preceding intercurrent illness, nor had any new hepatotoxic medications been commenced. Collateral history confirmed episodic alcohol consumption on weekends, amounting to less than 3 units per day, and no paracetamol, over-the-counter drug or herbal medication use.

She had previously been diagnosed with APS-I, (Addison's disease, hypoparathyroidism, alopecia and pernicious anaemia) at the age of four. She had been admitted several times for refractory hypocalcaemia resulting in tetany, despite the use of high dose calcium and vitamin D supplements. She had recently started taking a recombinant parathyroid hormone analogue (teriparatide) for resistant hypoparathyroidism. At presentation the patient was taking the following medications: calcitriol 2 mcg once daily, teriparatide (recombinant parathyroid hormone analogue) 20 mcg once daily, two Adcal D3 tablets (3000 mg calcium + 800 iU cholecalciferol) daily, fludrocortisone 250 mcg daily, hydrocortisone 30 mg daily in divided dose, Slow-K 1800 mg daily in divided doses and magnesium glycerophosphate 8 mmol daily in divided doses. Her endocrine replacement therapies were regularly monitored by the local endocrinology team. There was no concern regarding adherence as

LINICAL

TABLE I King's College Hospital criteria: assessment of acute liver failure for orthotopic liver transplantation

Category	Criteria
1	Aetiology: Paracetamol poisoning:
	pH <7.25 more than 24 hours after overdose
	and after fluid resuscitation.
2	Aetiology: Paracetamol poisoning:
	Co-existing prothrombin time >100 seconds
	or INR >6.5, and serum creatinine >300
	µmol/l or anuria, and grade 3-4
	encephalopathy.
3	Aetiology: Paracetamol poisoning:
	Serum lactate more than 24 hours after
	overdose >3.5 mmol/l on admission or >3.0
	mmol/l after fluid resuscitation.
4	Aetiology: Paracetamol poisoning:
	Two of the three criteria from category 2
	with clinical evidence of deterioration (e.g.
	increased intracranial pressure, $F_iO_2 > 50\%$,
	increasing inotrope requirements) in the
	absence of clinical sepsis.
5	Aetiology: Seronegative hepatitis, hepatitis A,
	hepatitis B or an idiosyncratic drug reaction.
	Prothrombin time >100 seconds or INR >6.5,
	and any grade of encephalopathy.
6	Aetiology: Seronegative hepatitis, hepatitis A,
	hepatitis B or an idiosyncratic drug reaction.
	Any grade of encephalopathy and any three
	from the following: unfavourable aetiology
	(idiosyncratic drug reaction, seronegative
	hepatitis), age >40 years, jaundice to
	encephalopathy time >7 days, serum bilirubin
	>300 µmol/l, prothrombin time >50 seconds
	or INR >3.5
7	Aetiology: Acute presentation of Wilson's
	disease or Budd-Chiari syndrome.A
	combination of coagulopathy and any grade of
	encephalopathy.

this condition was diagnosed at an early age and episodes of accidental missed doses resulted in symptoms such as tetany requiring hospital admission. There was no family history of liver disease. She had no known liver disease and her previous liver biochemistry was unremarkable. She was the younger of two children of non-consanguineous parents.

On examination, the patient was jaundiced and encephalopathic with asterixis. She had marked alopecia but there were no stigmata of chronic liver disease. Abdominal examination was unremarkable with no evidence of ascites. There was no enamel hypoplasia or nail dystrophy. She had FHF and, as per King's College Hospital criteria (Table 1), she fulfilled two criteria in category 6 (encephalopathy and bilirubin >300 μ mol/l). Initial investigation results are shown in Table 2. Her pre-treatment aggregate score

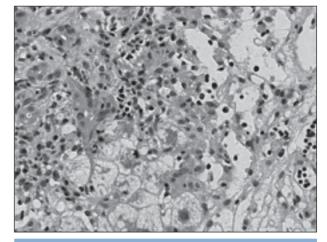

FIGURE I Initial liver biopsy, showing collapse, inflammation with some interface hepatitis consisting of lymphocytes and some plasma cells, but no eosinophils, swelling and degeneration of hepatocytes with some Mallory bodies, some fibrosis

on the International Autoimmune Hepatitis scoring system⁴ (Table 3) was 18.

In view of the syndrome and its association of mucocutaneous candidiasis – in the context of elevated white cell and differentials – a gastroscopy was performed which showed some evidence of reflux oesophagitis but no candidiasis. Although there was no evidence of mucocutaneous fungal infection, she received prophylactic anti-fungals as part of the FHF management protocol. Computed tomography of the brain found no intracranial causes of reduced conscious level and computed tomography of the abdomen found no evidence of disseminated malignancy. The patient required intubation to facilitate transjugular biopsy of the liver, with histology shown in Figure 1.

HISTOLOGY

Histological examination of a liver biopsy specimen (Figure 1) showed significant fibrosis and widespread destruction of hepatic parenchyma, approximately 40% by area. There were areas of collapse and hepatocyte loss, and in areas of surviving parenchyma there were numerous lymphocytes present and occasional plasma cells. No eosinophils were noted. Appearances were therefore suggestive of immunologically mediated, widespread destruction of liver parenchyma, consistent with acute autoimmune hepatitis. Having not fully met the criteria for transplantation, she was not listed for urgent liver transplantation and was instead treated with pulsed methylprednisolone (based on body weight) given the strong suspicion of autoimmune hepatitis shown by the liver biopsy.

She remained intubated because of encephalopathy and continued to be managed in the ITU. Liver parameters were very slow to resolve and she was

R Sinha, AR Chapman, GT Reid et al.

CLINICAL

۲

TABLE 2 Laboratory investigation on admission

Laboratory investigations	Result	Normal range
Haemoglobin	137 g/L	115–160 g/L
White cell count	12.1 × 10 [°] /L	4.0–11.0 x 10 ⁹ /L
Platelet count	266 x 10 [°] /L	150–400 × 10 ⁹ /L
Prothrombin time	24 secs	II-I4 secs
INR	2.2	1.0
Sodium	139 mmol/L	135–145 mmol/L
Potassium	2.7 mmol/L	3.6–5.0 mmol/L
Urea	2.9 mmol/L	2.5–6.6 mmol/L
Creatinine	54 µmol/L	60–120 μmol/L
Bilirubin	363 µmol/L	3–21 µmol/L
Alanine transaminase	1115 U/L	10–50 U/L
Aspartate transaminase	1922 U/L	10–30 U/L
Alkaline phosphatase	784 U/L	40–125 U/L
Albumin	32 g/L	30–45 g/L
Glucose	3.7 mmol/L	3.0–6.0 mmol/L
Caeruloplasmin	0.28 g/L	0.16–0.47 g/L
Alpha-I antitrypsin	1.66 g/L	I.I 2.I g/L
Ferritin	131 µg/L	Ι 5–200 μg/L
lgG	21.5 g/L	6–15 g/L
IgM	5.3 g/L	0.35–2.9 g/L
ANA	POSITIVE (1/160)	
Gastric parietal cell antibody	POSITIVE	
Anti-mitochondial antibody	NEGATIVE	
Anti ds-DNA	NEGATIVE	
Anti smooth-muscle antibody	NEGATIVE	
Anti liver kidney microsomal antibodies	NEGATIVE	
Viral serology hepatitis A, B, C, D and E	NEGATIVE	
Viral serology EBV, CMV, HIV	NEGATIVE	

۲

No paraprotein detected on electrophoresis.

extubated on day 11. Subsequently she was switched to intravenous hydrocortisone followed by oral prednisolone upon restoration of consciousness.

During her post intensive care recovery, she had profound bilateral leg weakness, right foot drop and significantly deranged electrolytes. She remained deeply jaundiced (bilirubin>300 μ mol/L) but gradual improvements in alanine transaminase, prothrombin time and albumin were noted, with no evidence of encephalopathy.

On day 28 she had a percutaneous liver biopsy for persistent hyperbilirubinemia and fluctuation in transaminses, despite preserved synthetic function. The introduction of a second immunosuppressive agent was considered but not commenced pending results. The biopsy was reassuring (Figure 2), with a reported disappearance of inflammatory activity, together with some collapse and necrosis in keeping

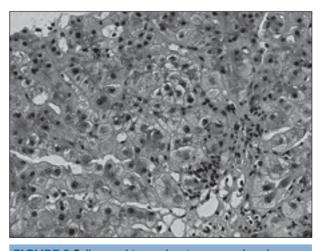

FIGURE 2 Follow-up biopsy, showing severe ductular cholestasis, hepatocellular cholestasis, cholestatic injury and mild fibrous expansion of portal tracts with porto-portal fibrosis and a ductular reaction

J R Coll Physicians Edinb 2015; 45: 136–40 © 2015 RCPE ۲

¢

CLINIC/

۲

with abnormal regenerative activity. She was discharged to a local tertiary-care hospital on dual immunosuppressive therapy of steroids and azathioprine. Her liver biochemical tests have normalised and she is currently on dual immunosuppressive agents, under regular medical review at a specialist hepatology clinic.

DISCUSSION

Fulminant hepatic failure or acute liver failure is characterised by hepatocellular necrosis resulting in impaired hepatic synthetic function in the absence of pre-existing liver disease. Based on the development of encephalopathy from the onset of jaundice, acute liver failure can be classified into the O'Grady system of hyper-acute (less than 7 days), acute (1–4 weeks) and sub-acute (4–12weeks), or the Bernau system of fulminant (0–2weeks) or sub-fulminant (2–12weeks).⁵ Survival is as low as 15%⁶ without liver transplantation and is inversely related to the interval between jaundice to onset of encephalopathy. The most common cause of acute liver failure is paracetamol toxicity, followed by viral hepatitis.

It is important to establish the cause of FHF in order to initiate appropriate treatment, to prognosticate and to guide consideration of liver transplantation. A liver screen comprising of a panel of blood investigation for viral hepatitis (A, B, C, D, E, CMV, EBV and HIV), autoantibodies, serum immunoglobins, caeruloplasmin, alpha-I antitrypsin, ferritin and alpha-fetoprotein forms part of the initial assessment for any acute liver injury presentation. A trans-abdominal ultrasound provides a further quick assessment in excluding focal hepatic lesions or underlying chronicity. Occasionally, computed tomography of the chest, abdomen and pelvis may be required if the suspicion of malignancy is high in order to search for liver infiltration or focal malignancy elsewhere.

Severe autoimmune hepatitis causing FHF is rare. Diagnosis is based on excluding other causes, on the presence of gamma globulin levels > 20 g/L, significant titers of autoantibodies, and the presence of a marked lymphoplasmocytic infiltrate on a histological examination of liver biopsy specimens.⁴

Autoimmune polyendocrine syndrome-I is a rare autosomal-recessive condition associated with mutations of the AIRE (Autoimmune Regulator) gene on chromosome 21,⁷ which is involved in central and peripheral immune tolerance mechanisms. Although rare, the prevalence is relatively higher in Iranian Jewish, Sardinian, Norwegian and Finnish populations. Mutations cause loss of central immune tolerance; failure to eliminate autoreactive T cells in the thymus, and their escape to the periphery. These patients are susceptible to mucocutaneous candidiasis and multiple endocrine and non-endocrine autoimmune diseases.

J R Coll Physicians Edinb 2015; 45: 136–40 © 2015 RCPE **TABLE 3** International Autoimmune Hepatitis score in adults

Category	Factor	Score
Gender	Female	+2
AlkP:AST (or	>3	-2
ALT) ratio	<1.5	+2
	>2.0	+3
γ-globulin of IgG	1.5–2.0	+2
(above normal	1.0–1.5	+1
limit)	<1.0	0
ANA, SMA or	>1:80	+3
anti-LKMI titres	1:80	+2
	1:40	+
	<1:40	0
AMA	Positive	-4
Viral markers	Positive	-3
that markers	Negative	+3
Hepatotoxic	Yes	-4
drugs	No	+
Alcohol	-	+1
Alconol	<25 g/day >60 g/day	-2
<u>C</u>	<u> </u>	
Concurrent immune disease	Any non-hepatic disease of immune nature	+2
Other	Anti-SLA/LP,actin,LCI,pANCA	+2
autoantibodies*	Interface hepatitis	+3
	Plasma cells	+1
Histologic	Rosettes	+1
features	None of above	-1
	Biliary changes	-3
	Atypical features	-3
HLA	DR3 or DR4	-5
Treatment	Remission alone	+1
response		+2
	Remission relapse	
Total score	Pre-treatment score	
	Definite diagnosis	>15
	Probable score	10–15
	Post-treatment	
	Definite diagnosis	>17
	Probable diagnosis	12–17

AlkP, alkaline phosphatase; ALT, alanine aminotransferase; AST, aspartate aminotransferase; IgG, immunoglobulin G; ANA, antinuclear antibody; SMA, smooth muscle antibody; LKMI, liver kidney microsome type 1; AMA, anti-mitochondrial antibody; SLA/LP, soluble liver antibody/liver pancreas; LCI, liver cytosol type 1; HLA, human leukocyte antigen.Adapted from International Autoimmune Hepatitis Group⁴

The diagnosis is classically based on the combination of any two of the following three major criteria: chronic mucocutaneous candidiasis, hypoparathyroidism, and autoimmune primary adrenocortical insufficiency (Addison's disease).The first endocrinopathy to manifest

is usually hypoparathyroidism followed by Addison's disease.⁸ Other autoimmune processes that may co-exist in APS-1 are primary gonadal failure, autoimmune thyroid disease, type I diabetes mellitus, pernicious anaemia, intestinal dysfunction, autoimmune hepatitis of varying severity and alopecia.⁹

6

To our knowledge this is the first presentation of acute FHF due to autoimmune hepatitis described in an adult with APS-1. The diagnosis of autoimmune hepatitis was confirmed on biopsy and with the use of the criteria of the International Autoimmune Hepatitis Group (Table 3).⁴ Only two orthotopic liver transplantations^{2.10} have been described, both in paediatric patients for acute or chronic liver failure. Of these patients only one survived.

Our patient was managed with single agent immunosuppression in an intensive care setting, with clinical, biochemical and histological improvement noted over a 4-week period. Due to the low prevalence of this condition, detection of liver involvement may be delayed. If medical therapy is unsuccessful, liver transplantation remains an option. In conclusion, this young woman had a first presentation of FHF on a background of APS-I without evidence of chronicity on liver biopsy and was successfully managed with immunosuppression and supportive therapy. Early recognition of acute liver failure using the King's College Hospital criteria and referral to a tertiary liver unit is key to the outcome. Furthermore, prognosis of FHF is also dependent on etiology, clinical presentation and course, biological status, gender and timing of liver transplantation."

REFERENCES

- I Neufeld M, Maclaren NK, Blizzard RM. Two types of autoimmune Addison's disease associated with different polyglandular autoimmune (PGA) syndromes. *Medicine* 1981; 60: 355–62.
- Trey C, Davidson CS. The management of fulminant hepatic disease. Prog Liver Dis 1970; 3: 282–98.
- 3 Smith D, Stringer M, Wyatt J et al. Orthotopic liver transplantation for acute liver failure secondary to autoimmune hepatitis in a child with autoimmune polyglandular syndrome type. *Pediatr Transplant* 2002; 6: 166–70.
- 4 Alvarez F, Berg PA, Bianchi FB et al. International Autoimmune Hepatitis Group Report: review of criteria for diagnosis of autoimmune hepatitis. *J Hepatol* 1999; 31: 929–38.
- 5 Bernal W, Wendon J. Acute liver failure. N Engl J Med 2013; 369: 2525–34. http://dx.doi.org/10.1056/NEJMra1208937
- 6 Gotthardt D, Riediger C, Weiss KH et al. Fulminant hepatic failure: etiology and indications for liver transplantation. *Nephrol Dial Transplant* 2007; 22: viii5–viii8.

- 7 The Finnish–German APECED Consortium. An autoimmune disease, APECED, caused by mutations in a novel gene featuring two PHD-type zinc-finger domains. Nat Genet 1997; 17: 399–403.
- 8 Ahonen P, Myllarniemi S, Sipila I, et al. Clinical variation of autoimmune polyendocrinopathy-candidiasis-ectodermal dystrophy (APECED) in a series of 68 patients. N Engl J Med 1990; 322: 1829–36.
- 9 Betterle C, Greggio NA, Volpato M. Clinical review 93: autoimmune polyglandular syndrome type I. J Clin Endocrinol Metab 1998; 83: 1049–55.

۲

- 10 Michele TM, Fleckenstein J, Sgrignoli AR et al. Chronic active hepatitis in the type I polyglandular autoimmune syndrome. *Postgrad Med J* 1994; 70: 128–31.
- 11 Ichai P, Samuel D. Etiology and prognosis of fulminant hepatitis in adults. Liver Transpl 2008; 14: S67-S79. http://dx.doi.org/10.1002/ lt.21612