

“Chinese weevils” (*Ulomoides dermestoides*) found incidentally during colonoscopy

A 70-year-old man underwent screening colonoscopy which revealed a nonspecific colitis characterized by several areas of “patchy” erythema (▶ Fig. 1), congestion, and subepithelial hemorrhage of the mucosa of the left colon. Surprisingly, many dead insects resembling small cockroaches were seen (▶ Fig. 2). These insects corresponded to the species *Ulomoides dermestoides*, colloquially known as “Chinese weevils.” They were present in larval and adult stages, and some adult insects were undigested and appeared to be “alive” (▶ Fig. 3). After the procedure, the patient informed us that he had consumed these bugs as part of an alternative therapy known as “coleotherapy,” which consists of the consumption of live Chinese weevils over a period of 140 days. This alternative therapy is purportedly useful in combating diseases such as “any type” cancer, asthma, psoriasis, diabetes, vitiligo, chronic skin diseases, arthritis, Parkinson’s disease, and depression. In a review of the subject, the word “coleotherapy” provided no results in PubMed; however there were recent publications that reported a cytotoxic effect and DNA damage to cellular components of epithelial cell line A549 human lung carcinoma by these insects, and decreased total leukocytes, polymorphonuclear leukocytes, and total proteins in an animal model for pleural damage with carrageenan after applying an “aqueous substrate” of these insects [1,2].

At the present time, there is no firm scientific evidence to justify the use of this alternative therapy. We suspect that the mucosal colonic inflammation was the result of the presence of the dead insects.

Endoscopy_UCTN_Code_CCL_1AD_2Aj

Competing interests: None

Leonardo Alberto Martínez-Rodríguez, Ambrosio Rafael Bernal-Méndez, Francisco Valdovinos-Andraca, Jorge Alberto Martínez-Lozano, Guido Grajales-Figueroa, Félix I. Téllez-Ávila

Departamento de Endoscopia Gastrointestinal del Instituto Nacional de Ciencias Médicas y Nutrición Salvador Zubirán, Ciudad de México, Mexico

References

- 1 Crespo R, Villaverde ML, Girotti JR et al. Cytotoxic and genotoxic effects of defence secretion of *Ulomoides dermestoides* on A549 cells. *J Ethnopharmacol* 2011; 136: 204–209
- 2 Santos RC, Lunardelli A, Caberlon E et al. Anti-inflammatory and immunomodulatory effects of *Ulomoides dermestoides* on induced pleurisy in rats and lymphoproliferation in vitro. *Inflammation* 2010; 33: 173–179

Bibliography

DOI <http://dx.doi.org/10.1055/s-0034-1391128>
Endoscopy 2015; 47: E114
 © Georg Thieme Verlag KG
 Stuttgart · New York
 ISSN 0013-726X

Corresponding author

Félix I. Téllez-Ávila, MD, MSc, PhD
 Endoscopy Department
 Instituto Nacional de Ciencias Médicas y Nutrición
 Salvador Zubirán
 Vasco de Quiroga #15. Col. Sección XVI.
 Del. Tlalpan. C.P. 14000
 Ciudad de México
 Mexico
 Fax: +52-55-4870900
 felixtelleza@gmail.com

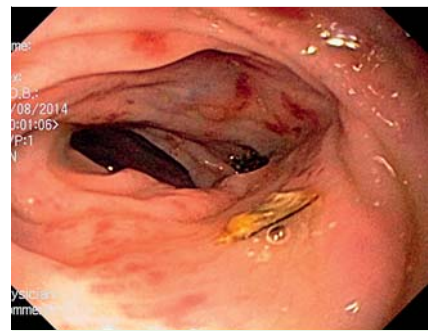

Fig. 1 Colonoscopy in a 70-year-old man showing a nonspecific colitis characterized by several areas of “patchy” erythema.

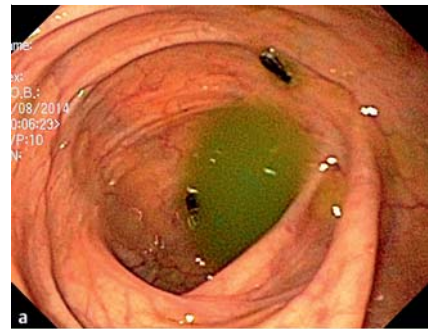

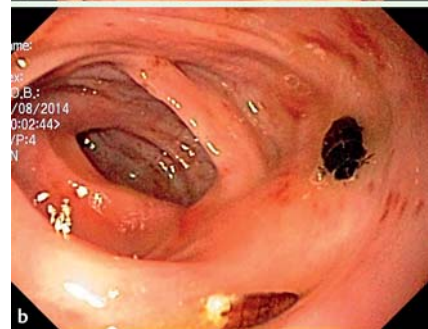

Fig. 2 a, b Dead insects resembling small cockroaches.

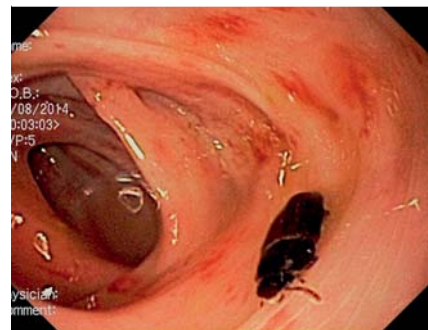

Fig. 3 Some adult insects were undigested and appeared to be “alive.”