Autor: Miguel Ángel Gómez Sánchez

Tema 12. Corazón. Pericardio



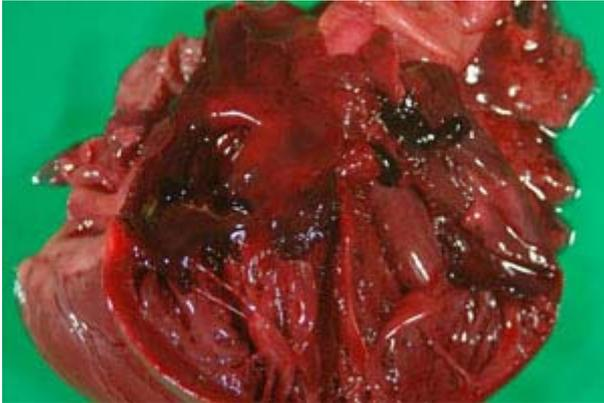

Autólisis, imbibición hemolítica, perro



Reblandecimiento e imbibición hemolítica, perro



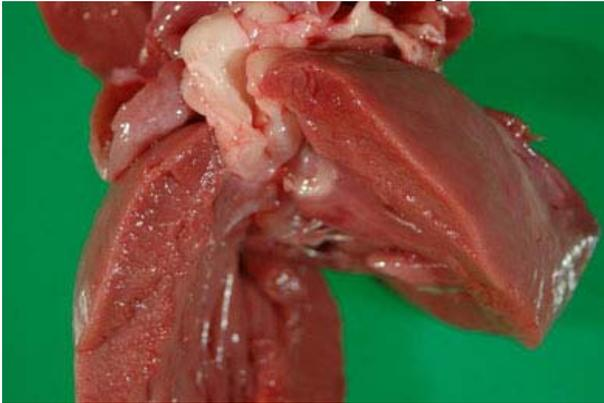

Estenosis arteria pulmonar e hipertrofia, perro



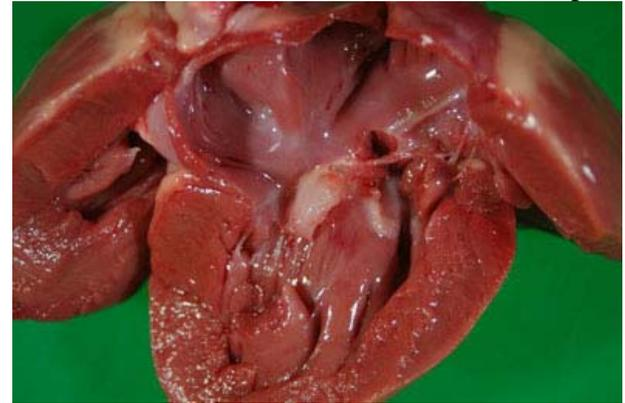

Anomalia de válvula mitral e hipertrofia, perro



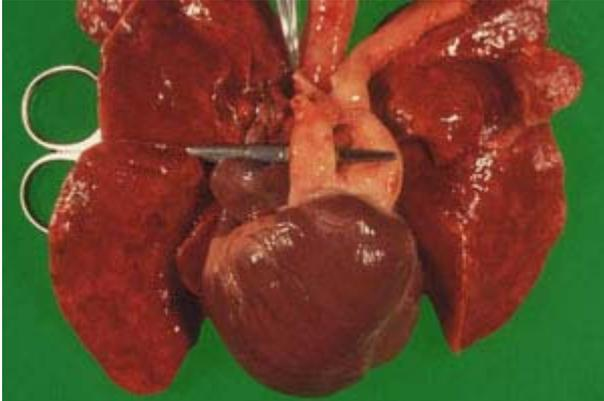

Persistencia del arco aórtico, perro



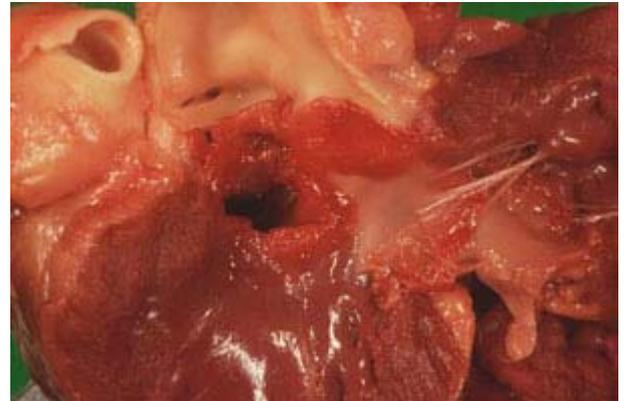

Persistencia del agujero interventricular, perro



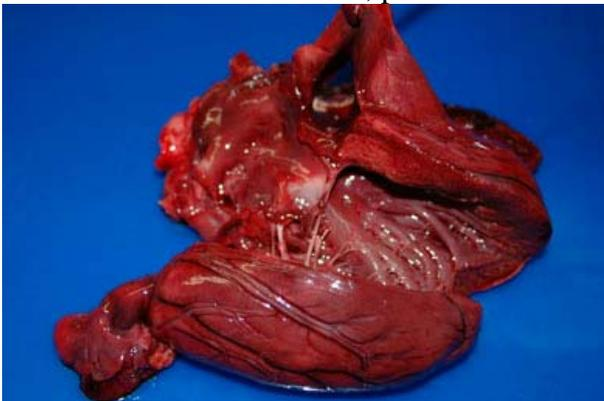

Persistencia del agujero interauricular, perro



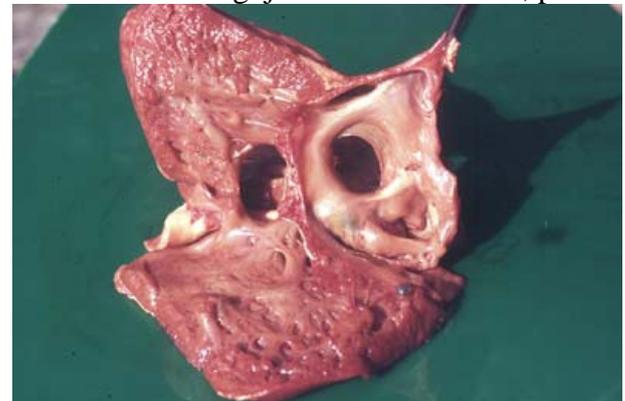

Persistencia agujero de Botal e interventricular, ternera

Autor: Miguel Ángel Gómez Sánchez



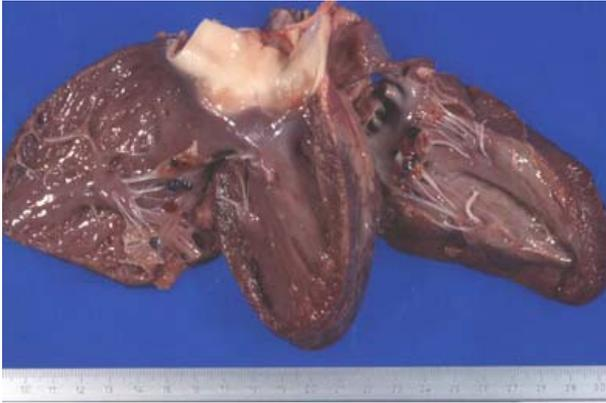

Quiste hemático, tricúspide y mitral, ternera



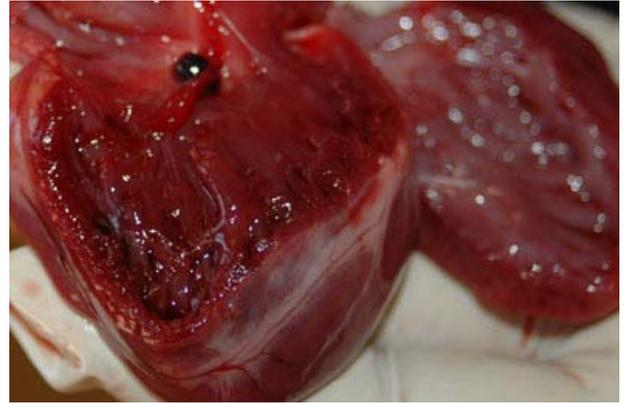

Quiste hemático, tricúspide, perro



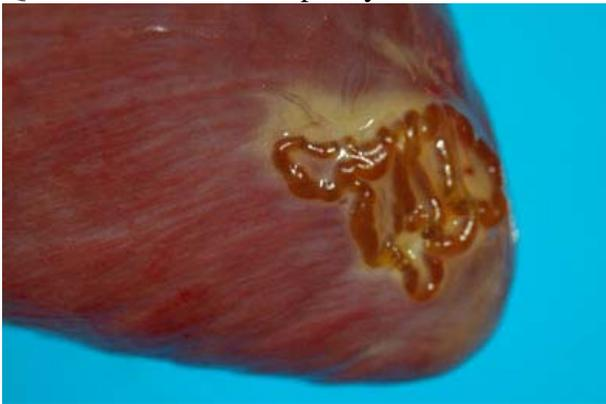

Linfangiectasia, yegua



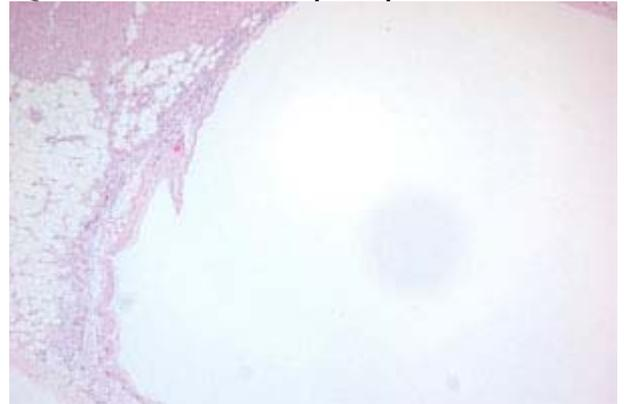

Histopatología de linfangiectasia, yegua



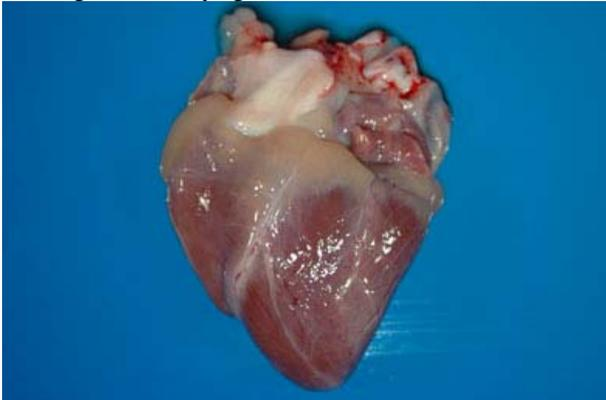

Diferentes grados de atrofia serosa, oveja



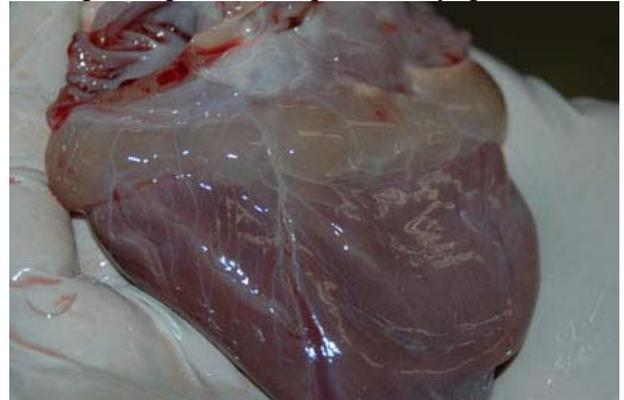

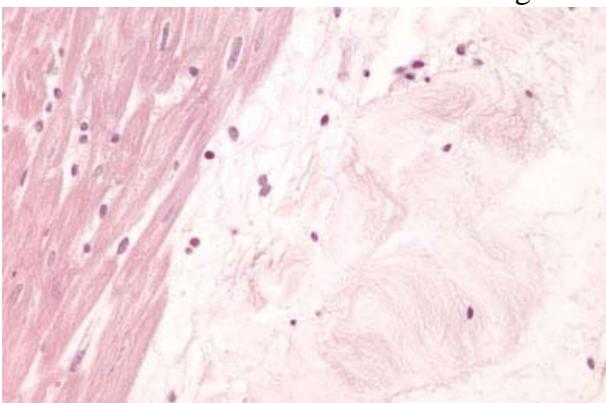

Histopatología de atrofia serosa, oveja



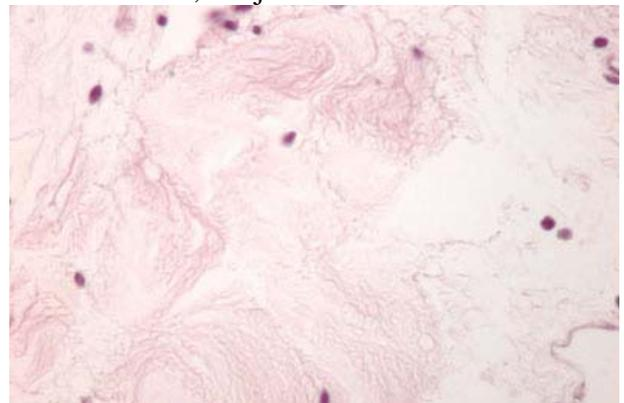

Autor: Miguel Ángel Gómez Sánchez



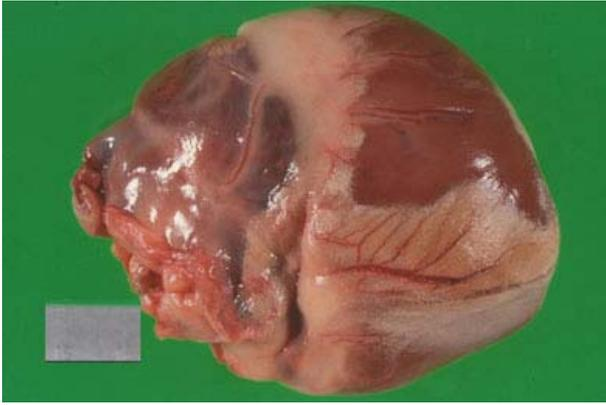

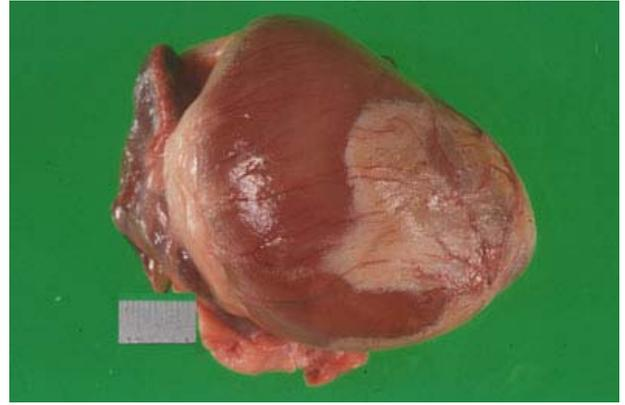

Lipomatosis *cordis*, perro



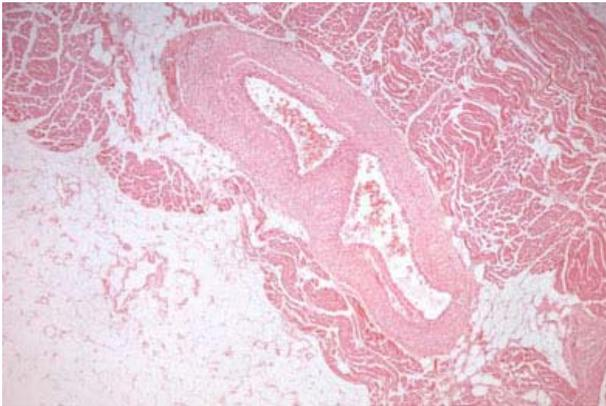

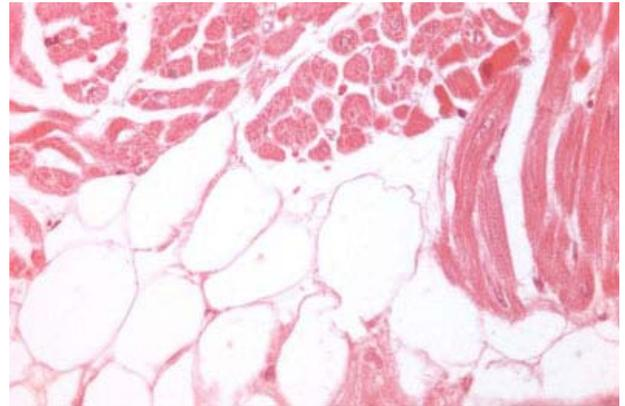

Histopatología de lipomatosis *cordis*



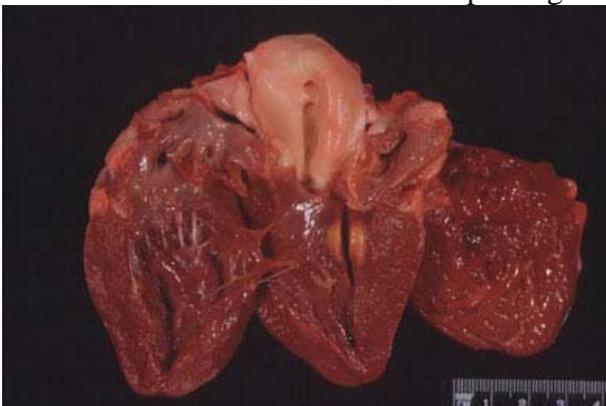

Lipomatosis *cordis* focal, cordero

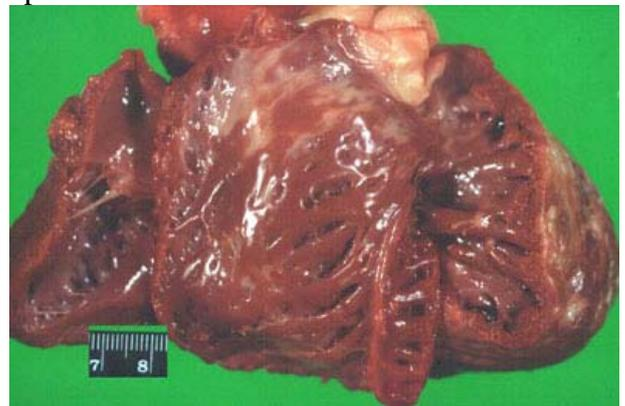

Fibrolipomatosis, perro

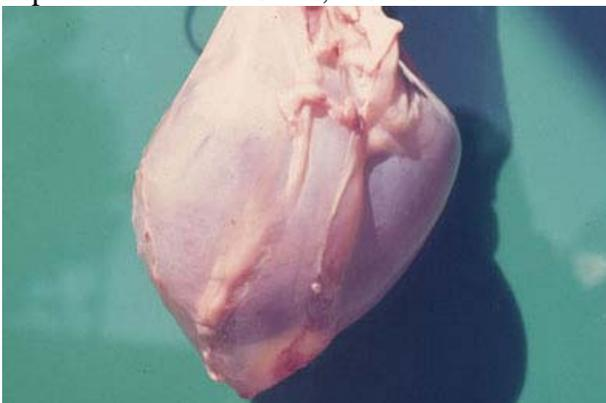

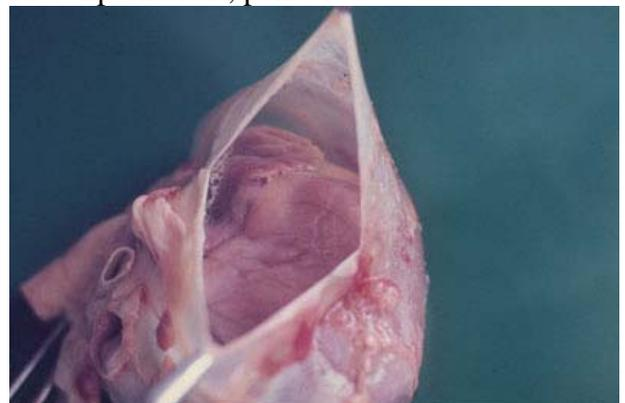

Hidropericardias y atrofia serosa, emaciación, cabra

Autor: Miguel Ángel Gómez Sánchez



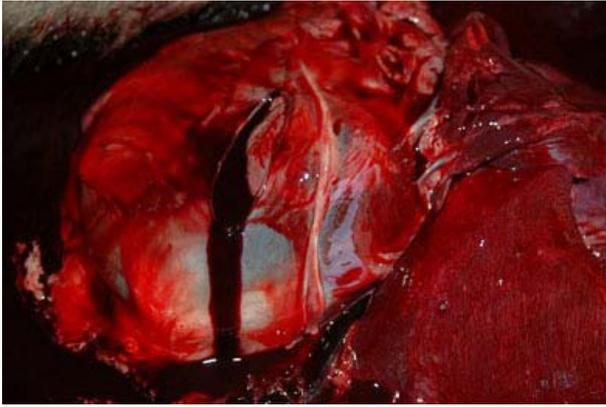

Hemopericardias, hemangiosarcoma, perro



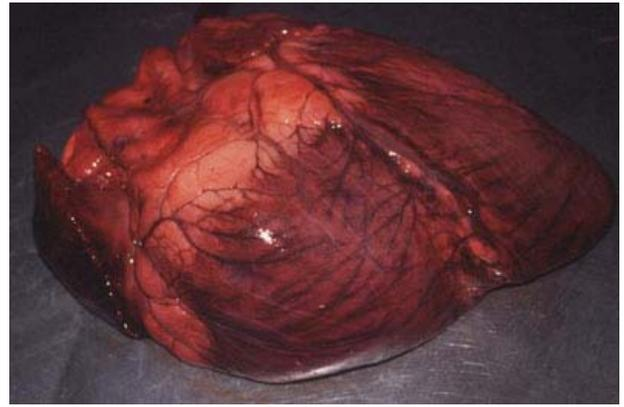

Hiperemia, toxemia de gestación, cabra



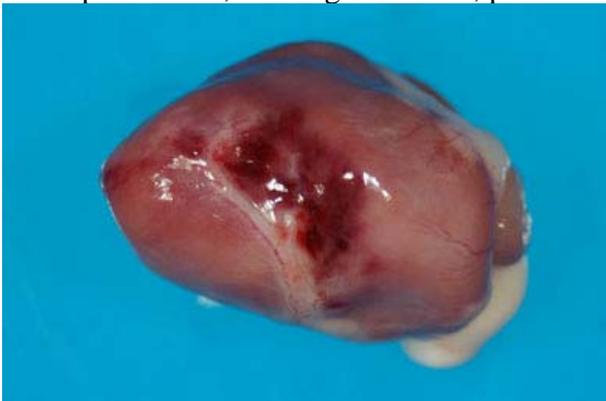

Edema y hemorragia, moquillo canino, perro



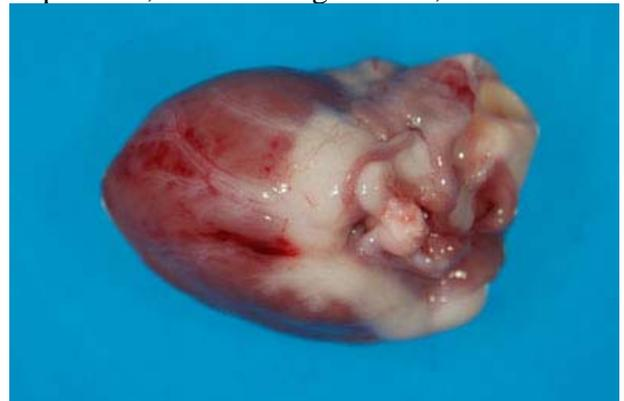

Edema y hemorragia, moquillo canino, perro



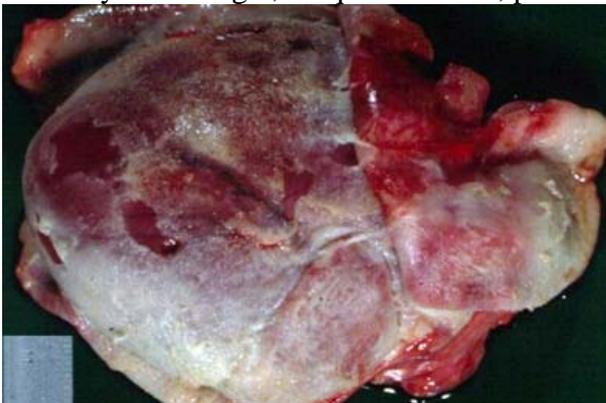

Pericarditis fibrinosa, poliserositis porcina, lechón



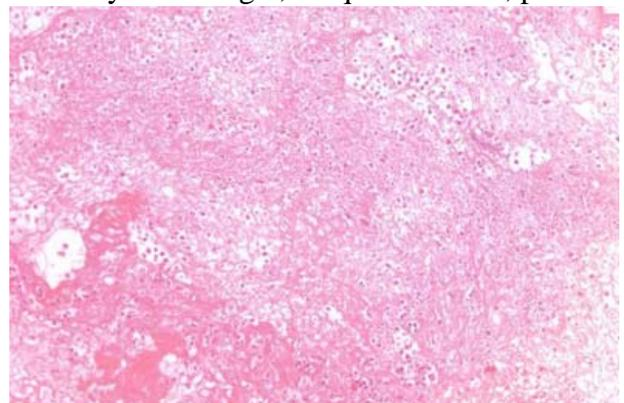

Exudado fibrinoso, poliserositis porcina



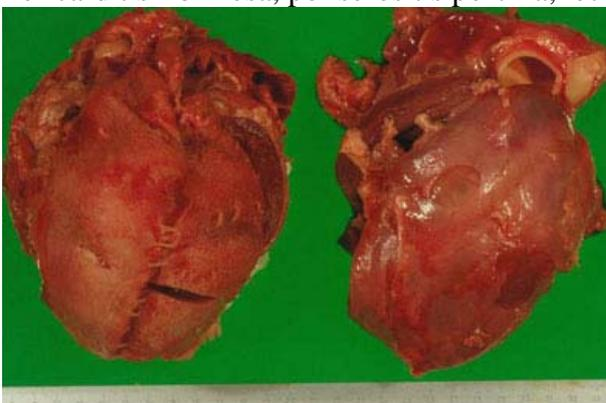

Evolución de pericarditis fibrinosa, cronificación, poliserositis porcina, lechón



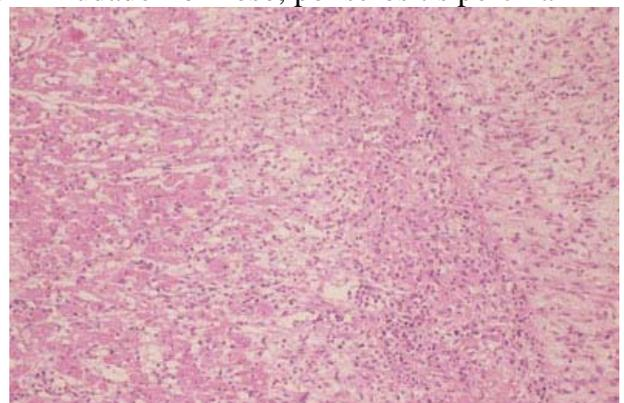

Autor: Miguel Ángel Gómez Sánchez



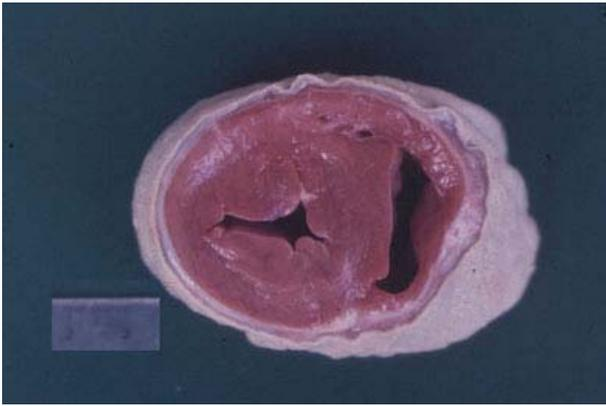

Pericarditis purulenta, cerdo



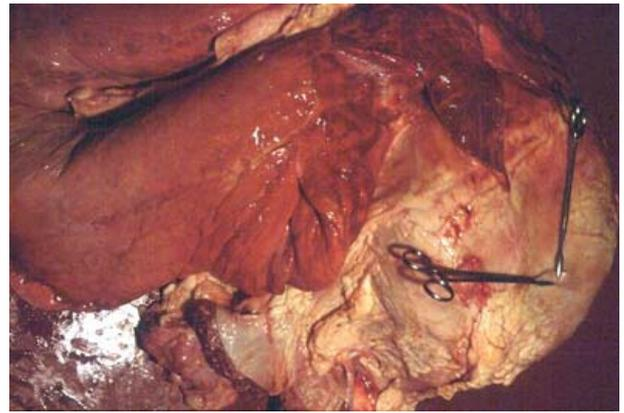

Pericarditis traumática, vaca



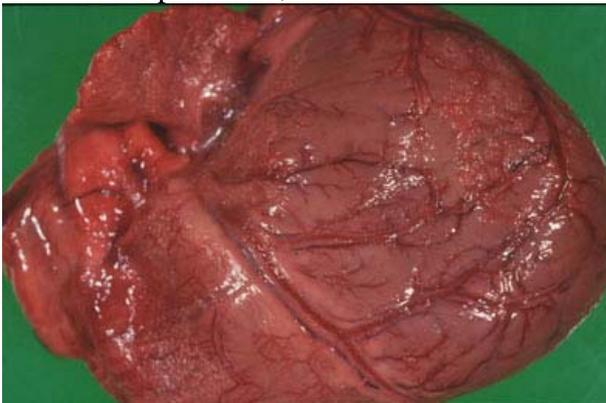

Pericarditis crónica “vellosa”, perro



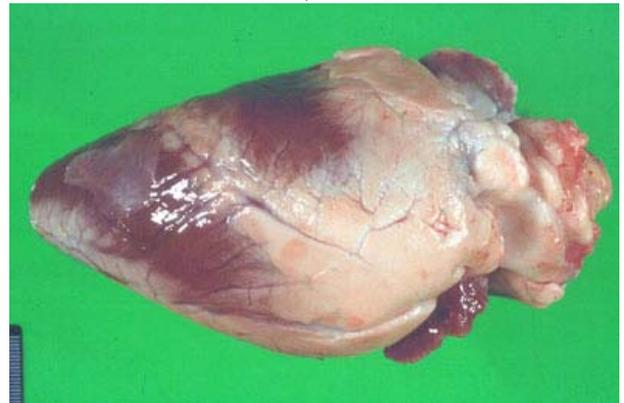

Pericarditis crónica adhesiva focal, cabra



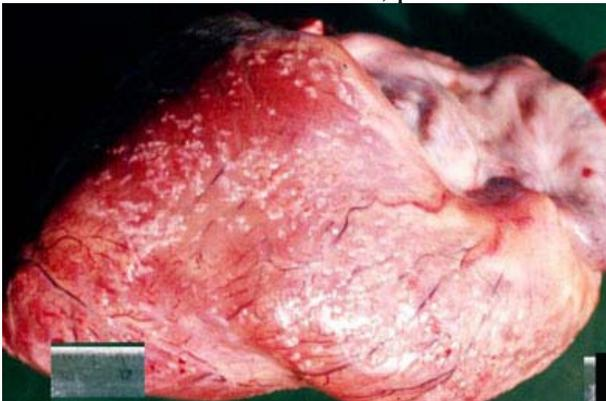

Pericarditis crónica, filariosis, perro



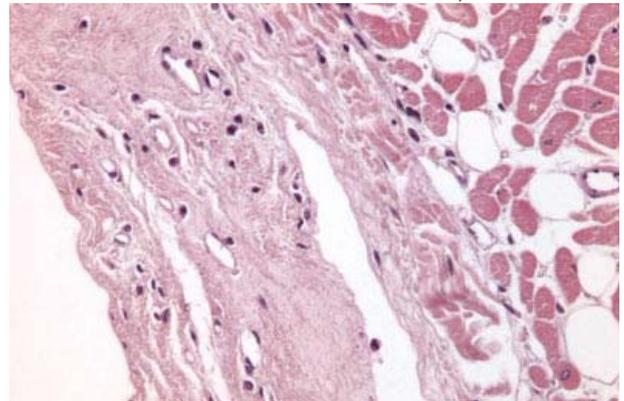

Histopatología de pericarditis crónica, filariosis, perro

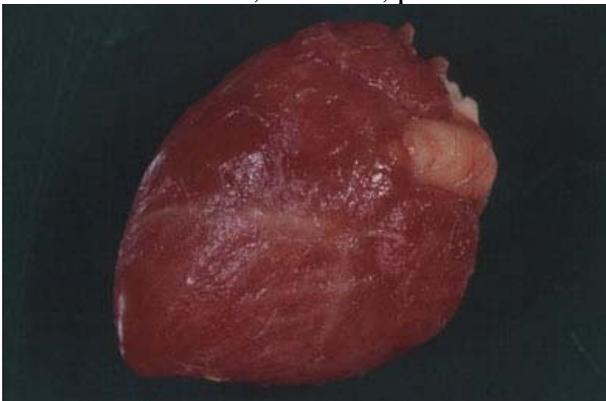

Pericarditis de origen micótico

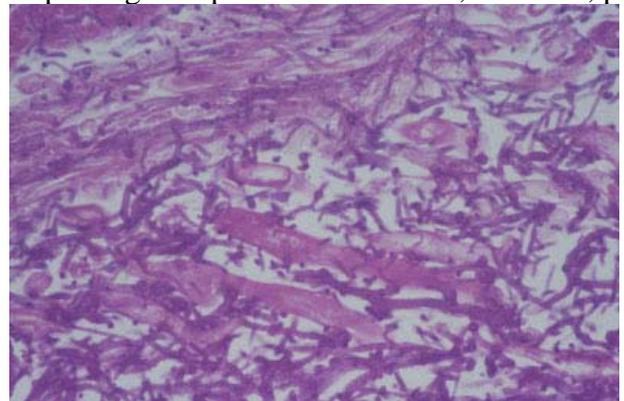

Hifas de *Aspergillus fumigatus*

Autor: Miguel Ángel Gómez Sánchez



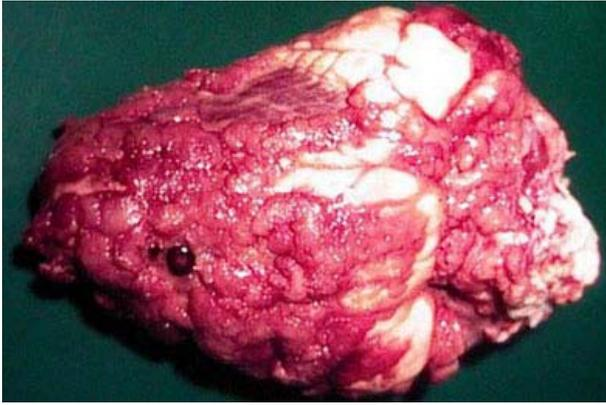

Pericarditis tuberculosa sarcomatosa, ternero



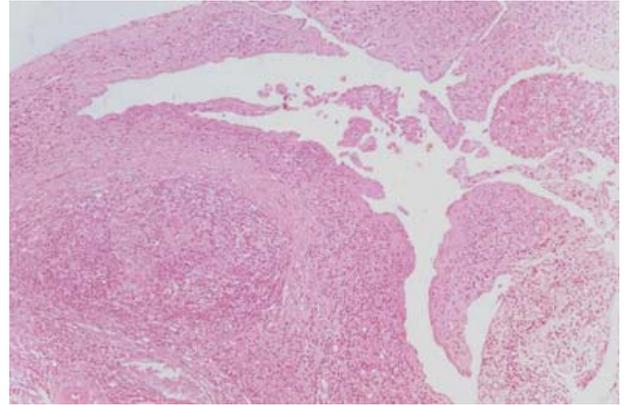

Histopatología de tuberculosis sarcomatosa



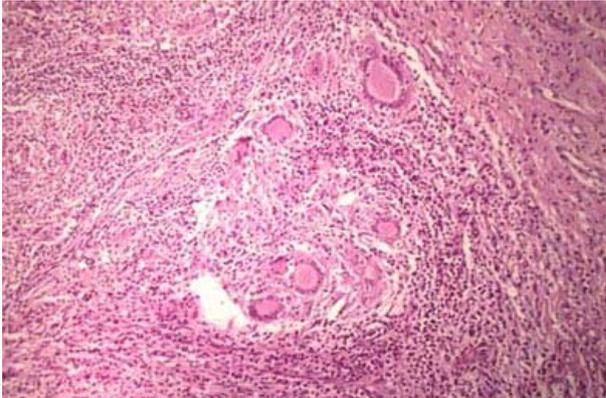

Histopatología de tuberculosis sarcomatosa



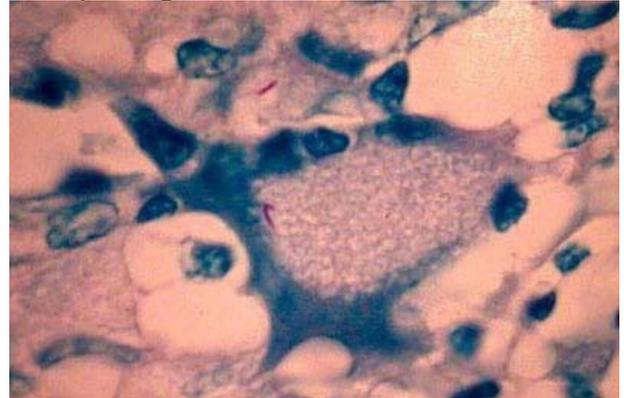

Bacilos acido-alcohol resistentes, Zhiel\_Neelsen



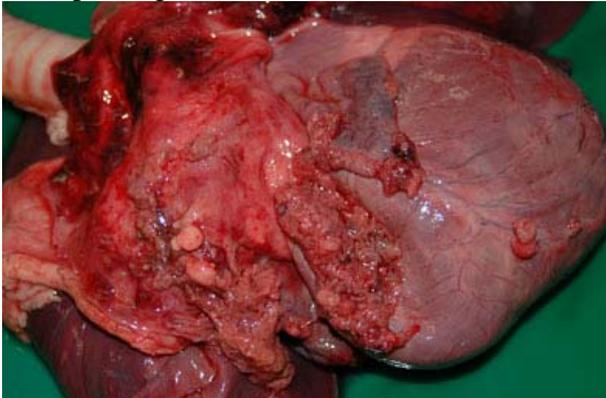

Mesotelioma, perro



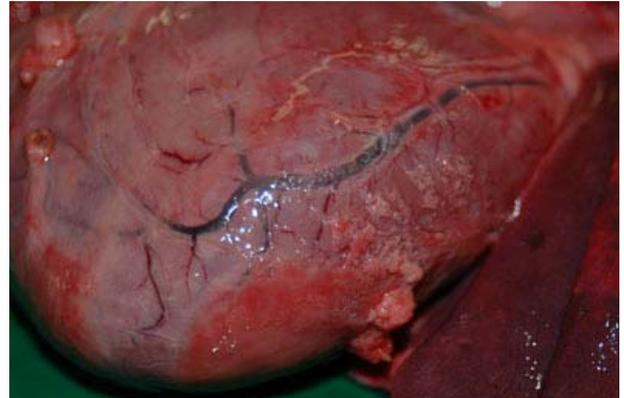

Mesotelioma, perro



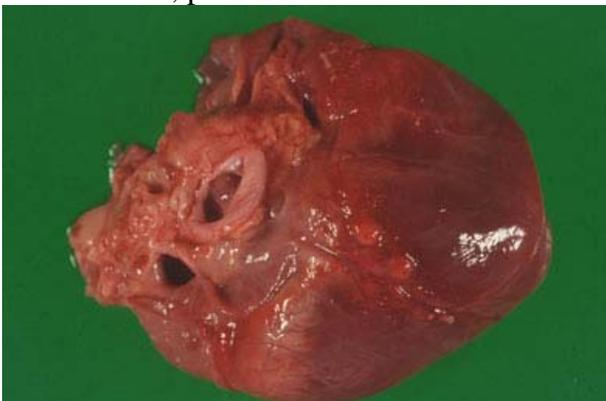

Leucosis porcina