SOMATOSENSORY PATHWAYS

Dr. Ayisha Qureshi MBBS, MPhil Professor

• FOR CONSCIOUS PERCEPTION:

- 1. Anterolateral system
- 2. Dorsal Column Medial Lemniscus system

• FOR UNCONSCIOUS PERCEPTION:

- 1. Spinocerebellar
- 2. Spino-olivary
- 3. Spinotectal
- 4. Spinoreticular

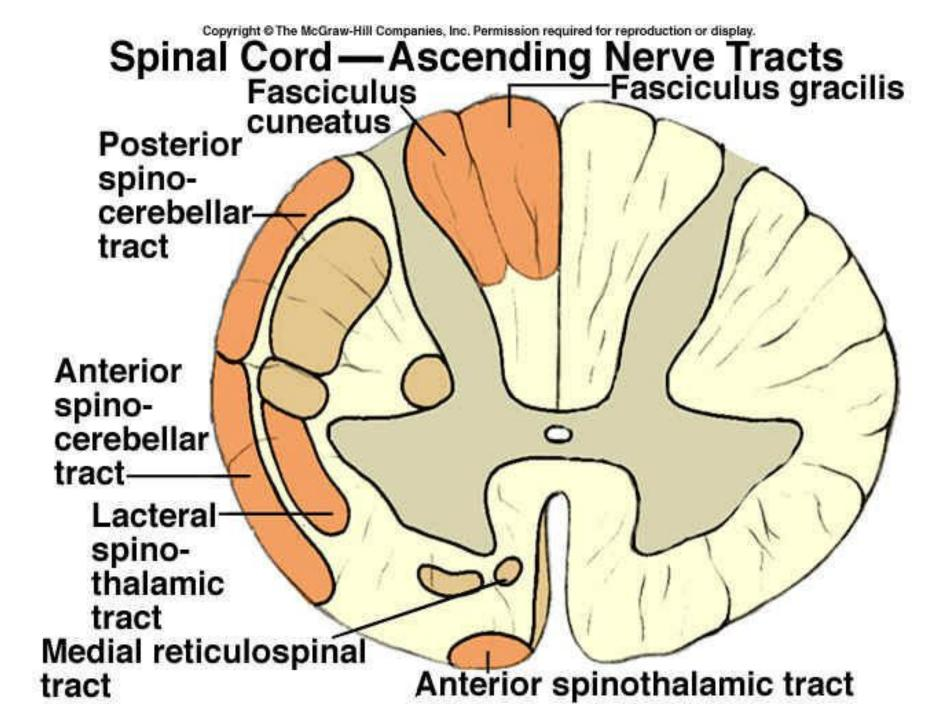

A Sensory Neuron

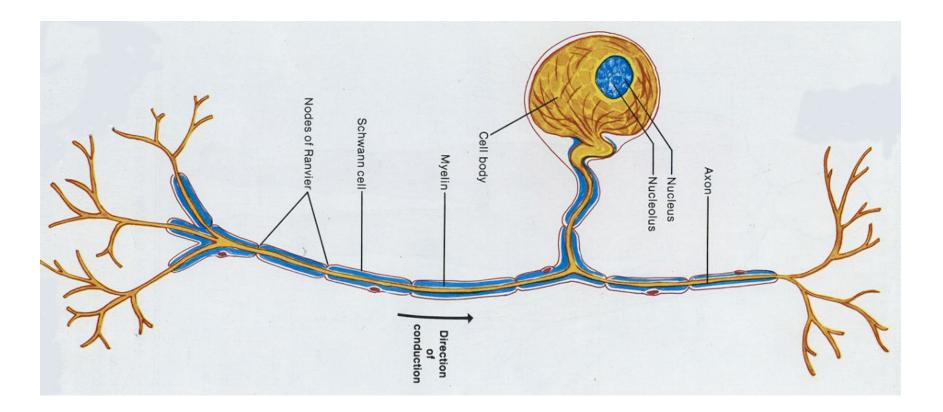

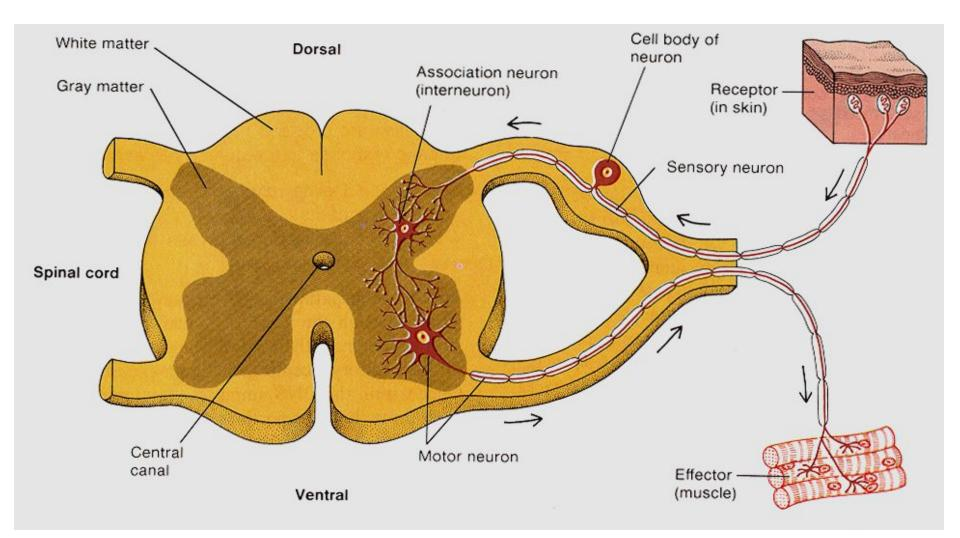

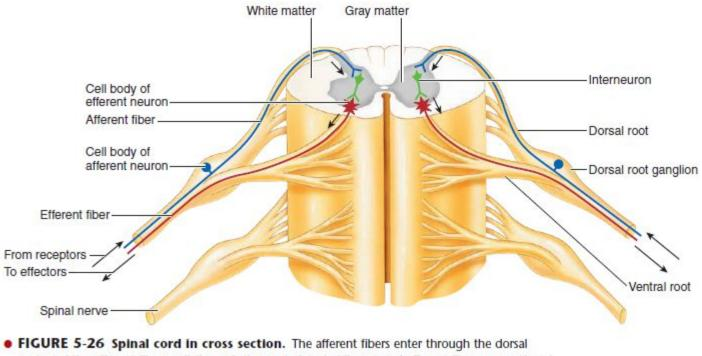

root, and the efferent fibers exit through the ventral root. Afferent and efferent fibers are enclosed together within a spinal nerve.

What do you understand by First, Second & Third Order neurons?

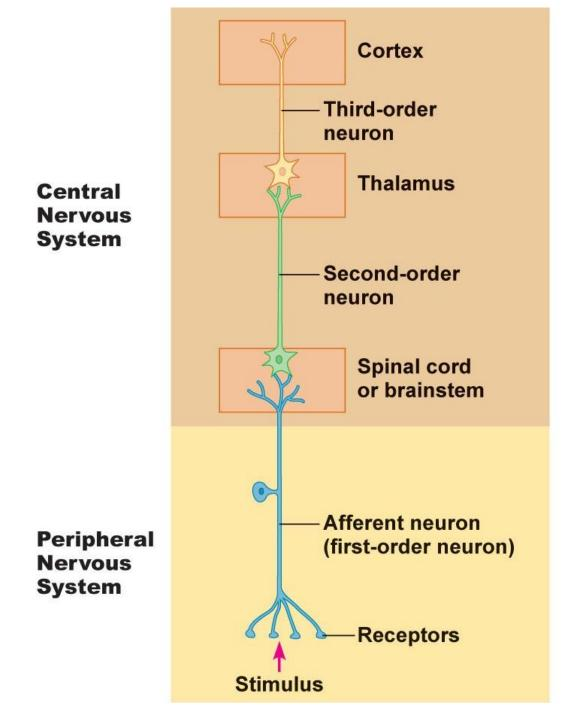

The pathways have to cross over at some time because the cerebral cortex works on a contralateral basis.

THE FIBERS OF THE SENSORY PATHWAYS SYNAPSE AND THEN CROSS!

(The crossing occurs at different levels for different pathways.)

THE DORSAL COLUMN-MEDIAL LEMNISCUS SYSTEM (DCML)

DCML is a <u>crossed</u> sensory system, which conveys information for <u>discriminative touch</u>, proprioception and <u>vibration</u> sense from the body to the sensory cortex.

• <u>Also called:</u>

The dorsal column-medial lemniscal system, as its name implies, is present mainly in the *dorsal columns* of the cord. Its is also called by the following names:

- Dorsal white column system
- The Lemniscal system
- **<u>Constituted</u>** of 2 tracts called:
 - Fasciculus Gracilis (Tract of GOLL)
 - Fasciculus Cuneatus (Tract of BURDACH)
- <u>Neurons:</u>
 - A-alpha fibers
 - A-Beta fibers

FUNCTIONS:

It carries the following sensations:

- Fine touch, tap, flutter (Meissner's)
- Tactile localization & discrimination (Meissner's,)
- Vibration & pressure (Pacinian Corpuscle, Ruffini's endings)
- Kinesthetic sense e.g. Joint and muscle position sense (Muscle Spindle & Golgi Tendon organs)
- Stereognosis (It is the ability to recognize an object by touch only with eyes closed)-It is the function of the various mechanoreceptors working together.

Fasciculus Gracilis

- Cells of origin: Dorsal root ganglia BELOW T6 (sacral, lumbar, lower thoracic segments).
- A- Alpha and A-Beta fibers.
- Axons ascend ipsilaterally and synapse in NUCLEUS GRACILE.

Fasciculus Cuneatus

- Cells of origin: Dorsal root ganglia T6 and above (Upper thoracic and cervical segments).
- A-alpha and A-beta fibers.
- Axons ascend ipsilaterally and synapse in NUCLEUS CUEATUS.

FASCICULUS GRACILIS & CUNEATUS

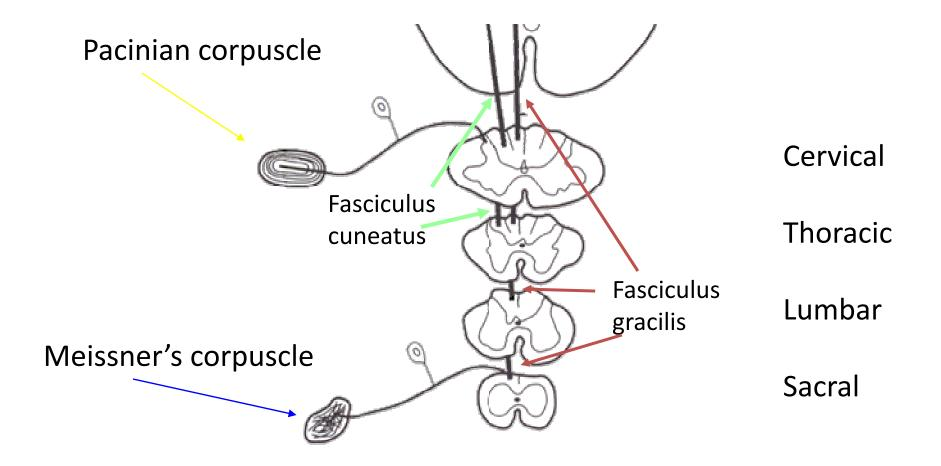

Fasciculus Gracilis + Cuneatus

\downarrow FIRST ORDER NEURON

Ascend in the Spinal cord (Dorsal column same side)

 \downarrow

Synapse with the Cuneate and Gracile Nuclei in the Medulla Oblongata

\checkmark SECOND ORDER NEURONS

INTERNAL ARCUATE FIBERS arise & cross over to form the SENSORY DECUSSATION

 \downarrow

Ascends as the MEDIAL LEMNISCUS through the pons & midbrain on the <u>contralateral</u> <u>side</u>

 \downarrow

Synapse on the Ventral Posterolateral (VPL) nucleus of THALAMUS

\checkmark THIRD ORDER NEURONS

Cerebral cortex (Primary Somatosensory Cortex in the Post central Gyrus)

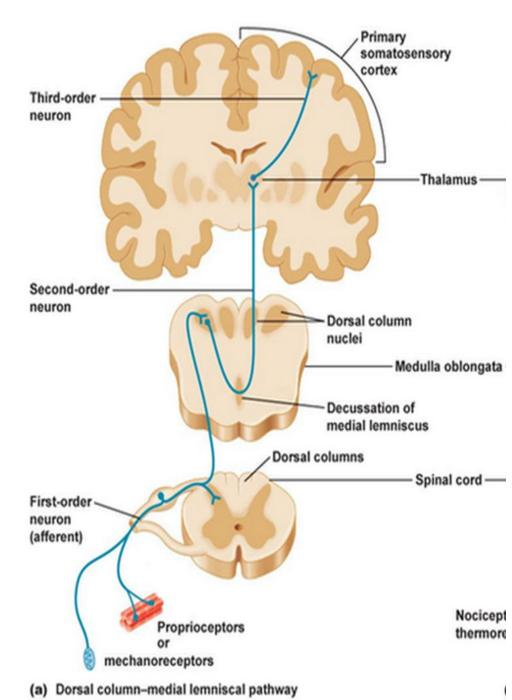

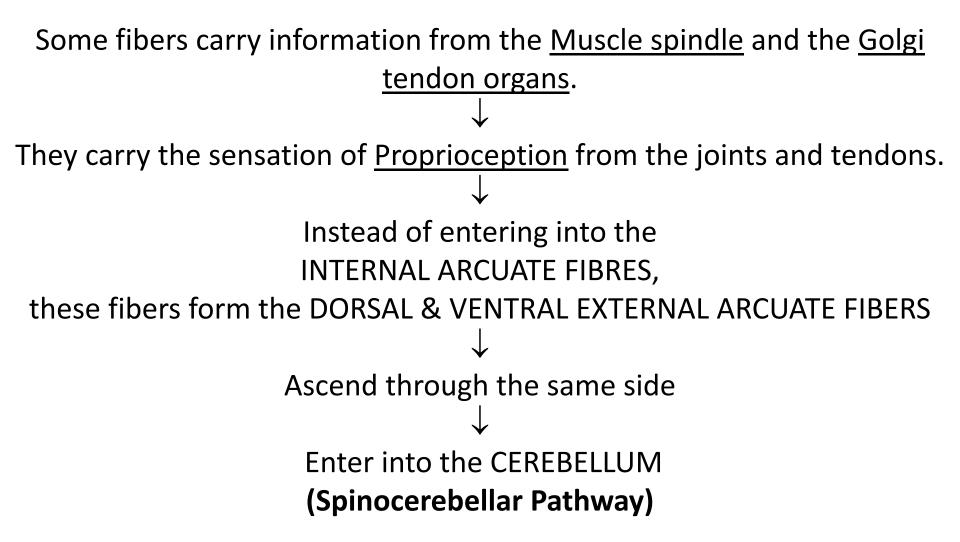

SENSORY INPUT FROM FACE?

- The sensory input from the face does not enter the spinal cord.
- Touch and proprioception from the head are relayed mostly via the main sensory and mesencepahlic nuclei of the Trigeminal Nerve directly into the BRAINSTEM.
- They then cross and join the medial lemniscus on its way to the thalamus.

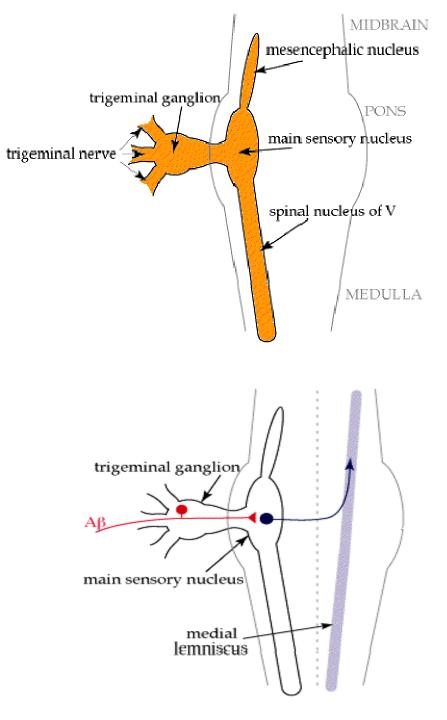

What happens when there is a lesion of the DCML system?

The lesion produces the following effects:

- 1. Loss of tactile localization and two-point discrimination.
- 2. Loss of vibratory and pressure sense.
- 3. Astereognosis (loss of appreciation of difference in weight and inability to identify objects placed in hand by feeling them, with eyes closed).
- 4. Loss of position and movement sense leading to impairment in the performance of voluntary motor functions.
- 5. Romberg's Test is positive.

(The effect produced will be seen either on the IPSILATERAL or CONTRALATERAL side depending on the level of the lesion.)

ROMBURG'S TEST

The test is carried out as follows:

Subject stands erect with feet together and eyes open. The examiner observes him for 30 seconds- 1 minute.

Now the patient closes the eyes and the examiner observes the patient for a full minute.

The essential feature is that the patient becomes more unsteady with eyes closed.

Romberg's test is positive if the patient sways or falls while the patient's eyes are closed.

Patients with a positive result are said to demonstrate Romberg's sign or *Rombergism*. They can also be described as *Romberg's positive*.



Patient stands feet together, eyes open and then closes both eyes for 20 to 30 sec without support; positive test with eyes open suggestive of cerebellar ataxia; with eyes closed suggestive of impaired proprioception (e.g. from pathology of dorsal columns).

A Quick Review to see if you know the basics of DCML!

Lesion of the DCML at the level of T8 on the left side causes what kind of impairment?

It causes absence of light touch, vibration and position sensation in the <u>left leg</u> and <u>lower left trunk</u>. It is because only Fasciculus Gracilis exists below T6 and the tract has not decussated/crossed over as yet. So the impairment is on the same side as the lesion.

Lesion of the DCML at the level of C3 on the left side produces what kind of impairment?

It causes absence of light touch, vibration and position sense in the lower and upper trunk and upper limb and chest below the level of the lesion on the <u>left</u> side. This is because both gracilis and cuneatus are present at this level but decussation has not occurred.

Lesion of the right medial lemniscus produces what impairment?

It causes absence of light touch, vibration and position on the entire l<u>eft</u> side, because crossing over has taken place in the sensory decussation and the medial lemniscus now consists of fibers from the opposite side of the body. Lesion of the right somatosensory cortex produces what impairment?

Absence of all sensations including the face on the entire left side.

Where would the sensory loss be if you cut the Left Gracile fasciculus?

The left leg and lower trunk.

Where would the sensory loss be if both dorsal columns are cut?

The entire body below the level of the cut (if below T6, then leg and if above T6, then trunk and leg with arms).

ANTEROLATERAL SYSTEM

It is a <u>crossed sensory system</u> that carries the sensation of pain, temperature, crude touch, itch and tickle.

Anterolateral System

FUNCTIONS:

- Pain- (Fast and Slow Pain) (Free nerve endings)
- Temperature- (cold & warmth) (Free nerve endings and Krause's End bulb)
- Crude touch (Merkel's discs)
- Pressure (Pacinian Corpuscle)
- Tickle & Itch (Free nerve endings)

NEURONS:

- A-delta fibers
- C unmyelinated fibers

TRACTS: There are 2 tracts in the Anterolateral System.

- Anterior Spinothalamic Tract: carries fibers for crude touch, tickle, itch and pressure.
- Lateral Spinothalamic Tract: carries fibers for pain and temperature.
- There is a double system of pain innervation in the Lateral Spinothalamic tract:
- 1. NEOSPINOTHALAMIC PATHWAY: For **FAST** pain carried by A-delta fibers
- 2. PALEOSPINOTHALAMIC PATHWAY: For **Slow** pain carried by C fibers.

Because of this double system of pain innervation, a sudden painful stimulus often gives a "double" pain sensation: a fast-sharp (also called First pain) that is transmitted to the brain by the A δ fibers, followed a second or so later by a slow (Second pain) that is transmitted by the C fibers.

Even though all pain receptors are free nerve endings, these endings use two separate pathways for transmitting pain signals into the central nervous system. The two pathways mainly correspond to the two types of pain-a *fast-sharp pain pathway* and a *slow-chronic pain pathway*.

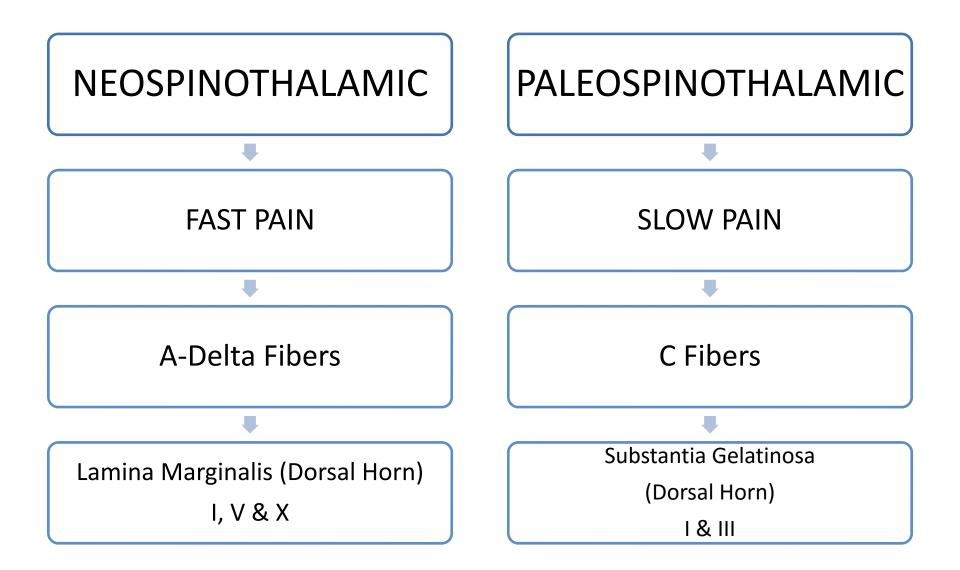

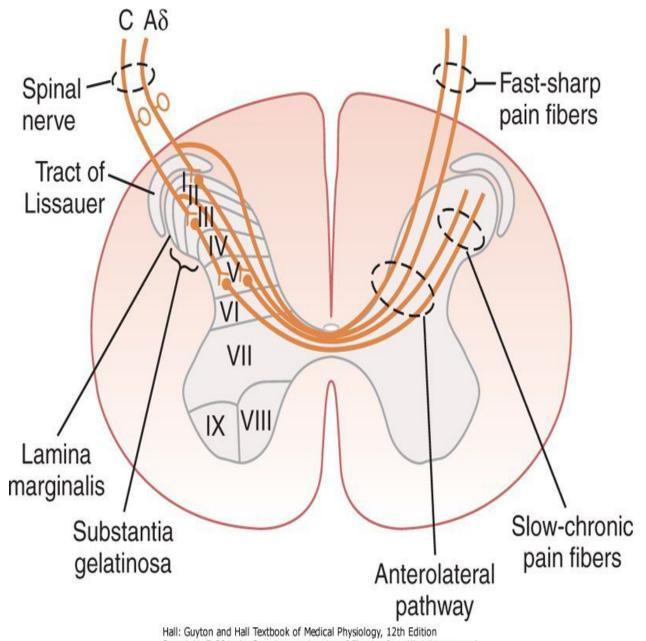

Copyright © 2011 by Saunders, an imprint of Elsevier, Inc. All rights reserved.

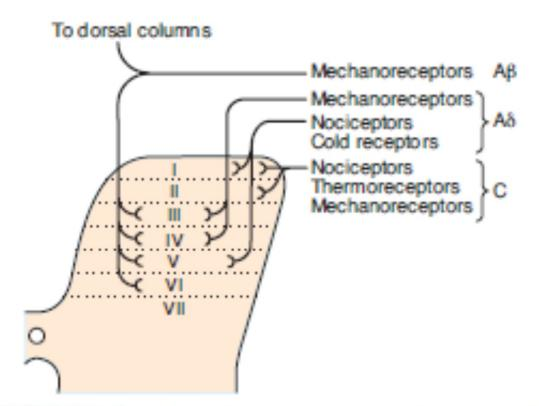

FIGURE 11–1 Schematic representation of the terminations of the three types of primary afferent neurons in the various layers of the dorsal horn of the spinal cord.

Receptors (Mechanoreceptors, Thermal & Pain receptors) **Fast** Pain carried by A-delta fibers (6-30 m/sec) ٠ **Slow** Pain carried by Type C fibers (0.5-2 m/sec) **First Order Neuron** Posterior root ganglion (Cell bodies) Fibers ascend or descend 1-2 spinal cord segments where they are called the **Tracts of** Lissaeur On entering the spinal cord, the pain signals take one of the two pathways after synapsing: **Neospinothalamic** pathway **Paleospinothalamic** pathway Lamina I of dorsal horn Lamina II & III of dorsal horn (Lamina marginalis) (Substantia Gelatinosa) Second order neurons Second order neurons Decussate immediately through the anterior commissure & then ascend in the anterior & lateral columns of the opposite side of the spinal cord.

Ascend through the brainstem (medulla, pons & midbrain) as the **Spinal Lemniscus**

(where fibers of Anterior & Lateral Spinothalamic tract ascend together in the lower part of medulla)

Thalamus (VPL nucleus)

Some fibers carrying the slow pain also relay to the Reticular area and Tectal area and Periacquiductal gray region giving rise to **SPINOTECTAL** and **SPINORETICULAR** tract

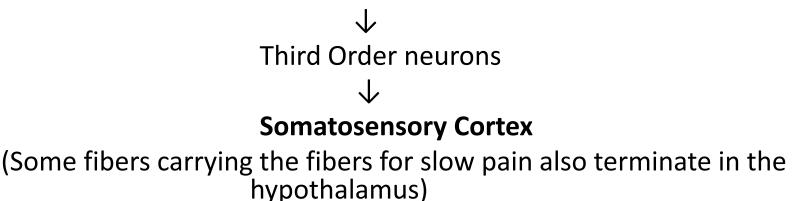

Spinothalamic: synapse in the thalamus Spinoreticular: synapse in the reticular formation Spinotectal: synapse in the tectum (colliculus)

To: Somatosensory areas

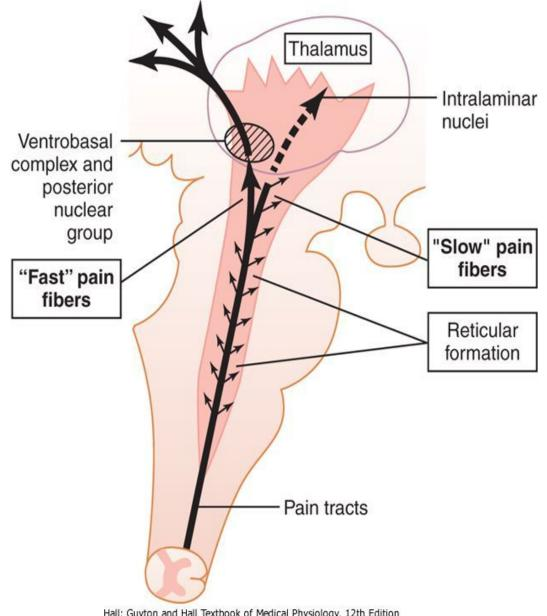

Hall: Guyton and Hall Textbook of Medical Physiology, 12th Edition Copyright © 2011 by Saunders, an imprint of Elsevier, Inc. All rights reserved.

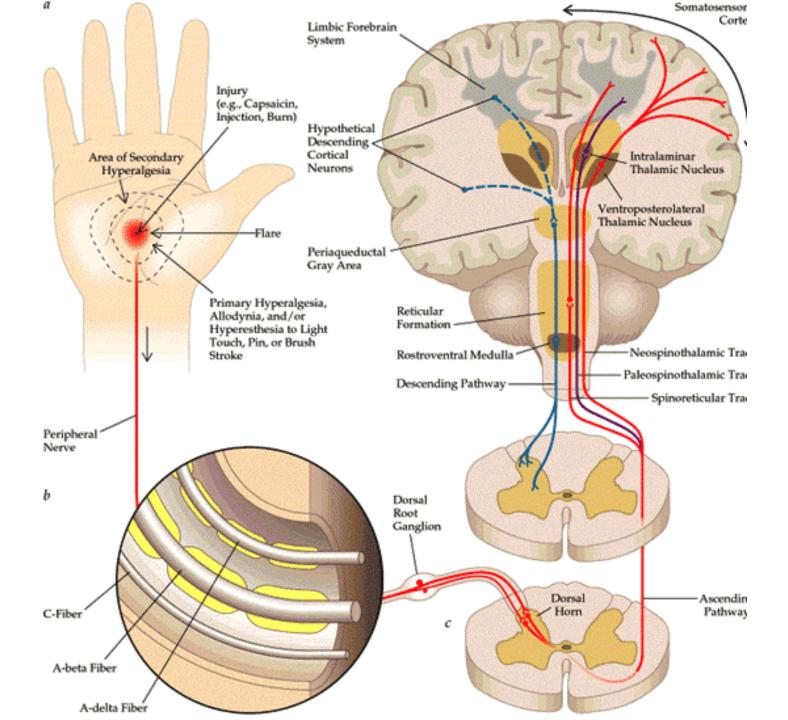

Pain and Temperature

• Anterolateral System

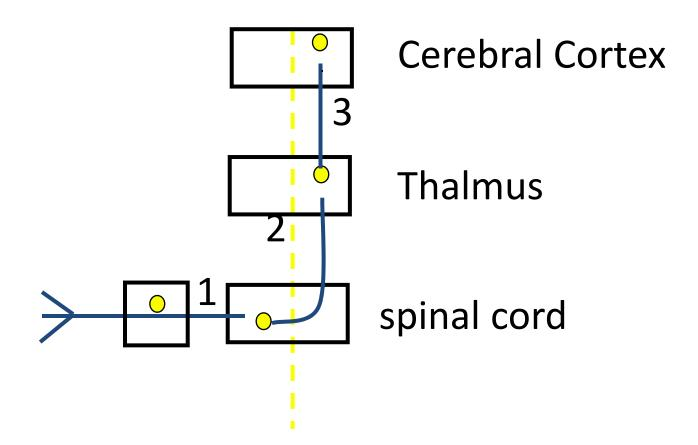

Effect of Lesion

Anterior Spinothalamic Tract:

- The destruction of this tract produces little if any tactile disturbances as touch is also carried in DCML.
- Bilateral lesion of this tract leads to loss of sensations of crude touch, itch and tickle below the lesion.
- The unilateral lesion of the tract causes loss of sensation below the level of the lesion on the opposite side.

Lateral Spinothalamic Tract:

- The bilateral section of the tract leads to total loss of pain and temperature sensations on both sides below the lesion.
- The unilateral lesion causes loss of pain (analgesia) and temperature (thermoanesthesia) below the level of the lesion on the opposite side.
- This contralateral sensory loss extends to a level one segment below that lesion.
- At some point there may be some return of pain & Temperature.

What are the differences between DCML & Anterolateral System?

- Differ in their names.
- Differ in the kind of information that they carry.
 - Differ in where they travel up the cord.
- Differ in whether or not they cross the spinal cord.

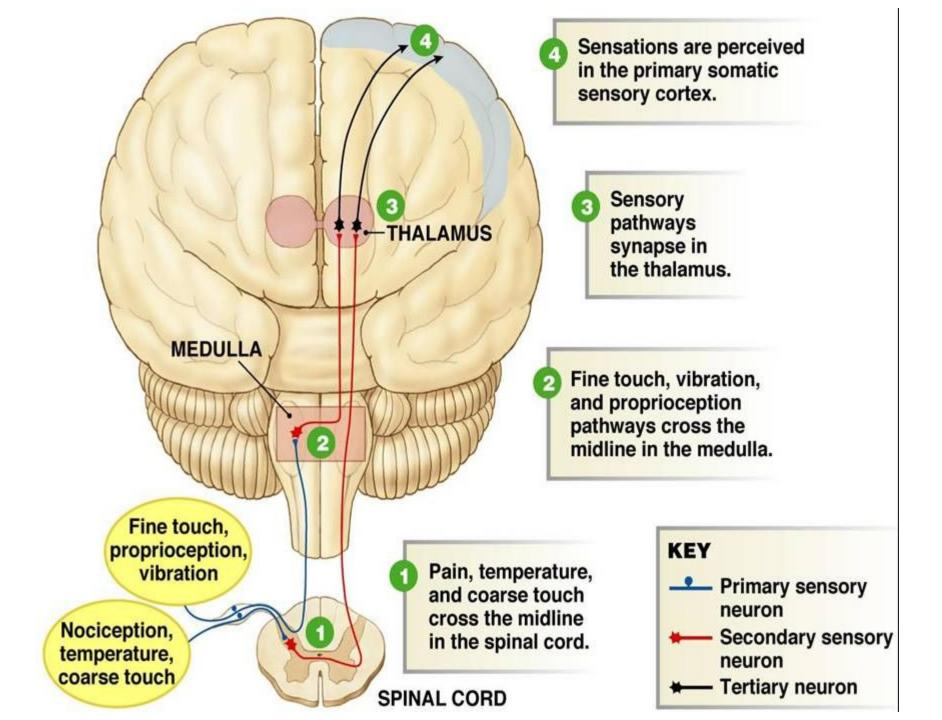

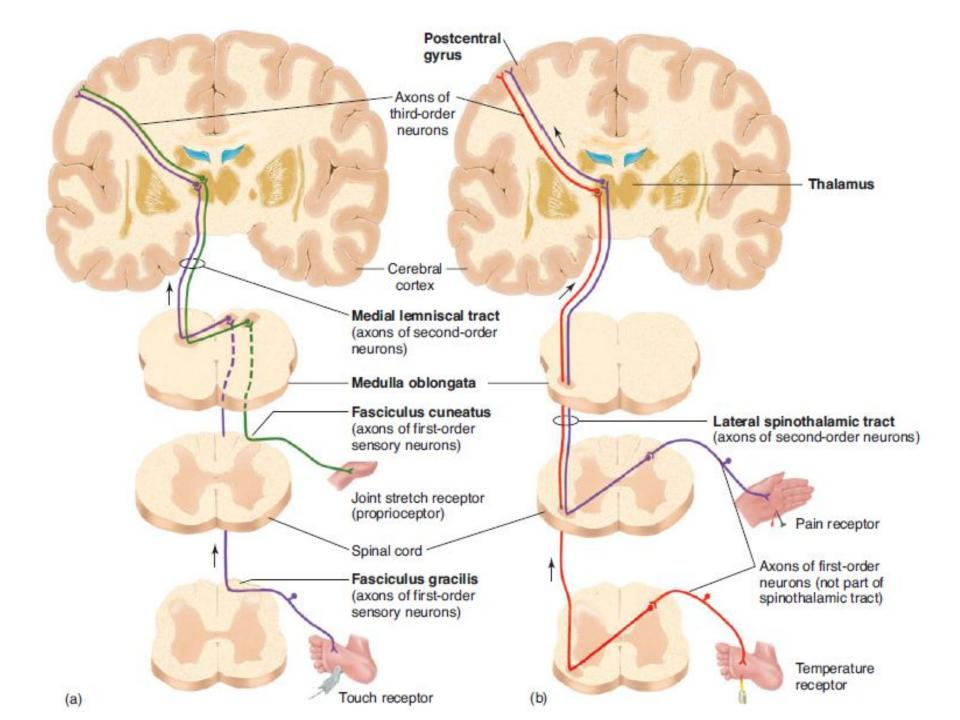

DIFFERENCES B/W DCML & ANTEROLATERAL SYSTEM ANTEROLATERAL SYSTEM DCML

- Large, myelinated fibers 1.
- Mechanoreceptors & Proprioceptors 2.
- 3. High velocity: upto 70 meters/ sec.
- 4. Spatial orientation is highly developed. High degree of localization.
- Travel in the Dorsal Column. 5.
- Comprises of Gracile & Cuneate Fasciculus. 6.
- Level of Crossing: SENSORY DECUSSATION 7. (Medulla Oblongata)
- 8. Ascends as MEDIAL LEMNISCUS
- 9. Terminates in Cerebral Cortex.
- 10. Transmits the sensations:
- Tactile localization & Two-point discrimination
- Pressure & Vibration
- Stereognosis ٠
- Proprioception

- 1. Small diameter, myelinated as well as unmyelinated fibers.
- 2. Free nerve endings & Mechnoreceptors
- 3. Low velocity: 1-15 m/sec
- Poor spatial orientation. Low degree of 4. localization.
- Travel in the Anterior & Lateral Column. 5.
- 6. Comprises of Spinotectal, Spinoreticular & Spinothalamic Tracts
- Level of Crossing: ANTERIOR 7. COMMISSURE (Spinal Cord)
- Ascends as SPINAL LEMNISCUS 8.
- 9. Terminates in Tectal Area, Reticular Area and Cerebral Cortex.
- 10. Transmits the sensations:
- Pain & Temperature
- Itch & Tickle
- Crude touch & pressure

The fibers of this pathway convey proprioceptive impulses to the cerebellum. It has 2 divisions:

- 1. Anterior Spinocerebellar Tract
- 2. Posterior Spinocerebellar Tract

THE SPINOCEREBELLAR TRACT

SPINOCEREBELLAR TRACTS

Anterior Spinocerebellar Tract

- Proprioceptive information from the entire lower limb.
- Fibers cross over but then cross back again in the cerebellar peduncles. This is called "Double Cross".
- Terminate in the cerebellum.

Posterior Spinocerebellar Tract

- Proprioceptive information and somatosensory information from cutaneous receptors of the trunk and lower limb.
- Ascends ipsilaterally to terminate in the cerebellum of the same side.

<u>REVIEW THE ASCENDING</u> <u>PATHWAYS AGAIN.</u>

