

Appendix 1 (as submitted by the authors): Supplementary figure



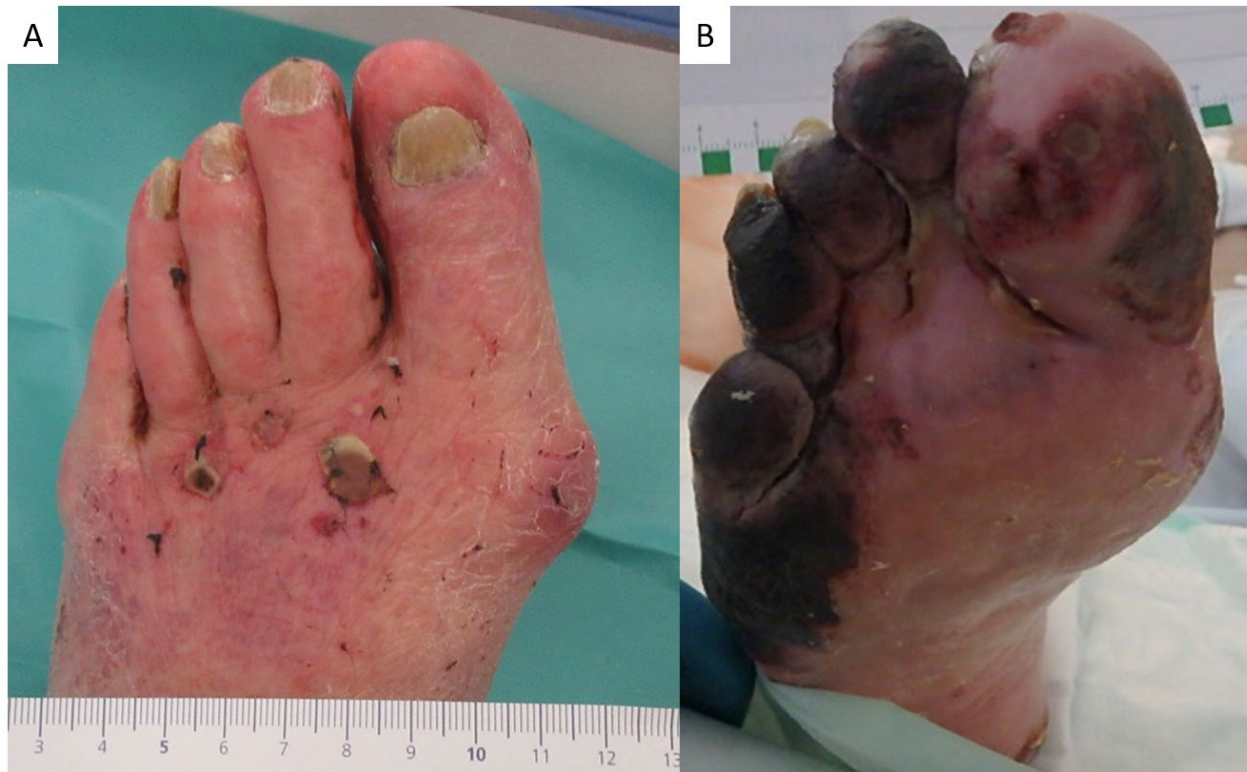

Panel A: Several small ulcers with interdigital necrosis and slight dot-like livid discolorations of patient's left foot a few days after initial presentation.

Panel B: Acral necrosis of all toes of the right foot two weeks after discharge.