

## Case performed by Dr. Feriduni – 1486 FU in 1 day

FUE performed on a 34-year old Caucasian male with

- NW II vertex, Class N
- Donor density of 84-96 FU/cm<sup>2</sup>
- Hair diameter of ~60-64 microns

### Treatment plan

- Follicular Unit Extraction Transplantation to rethicken the vertex area.

### Performed procedure

Procedure (September 25th, 2017)

Follicular Unit Extraction Transplantation with 1486 FU

\* 300 single hair FU

\* 1186 double, triple and quadruple hair FU

Parallel incisions in custom-sized blades technique (Cutting Edge blades of 0.7-0.85 mm).  
Extraction performed with a 0.8mm FUE punch with CIT Manual Punch Handle.

No microscopic preparation of the follicular unit grafts.

Dr. Bijan Feriduni







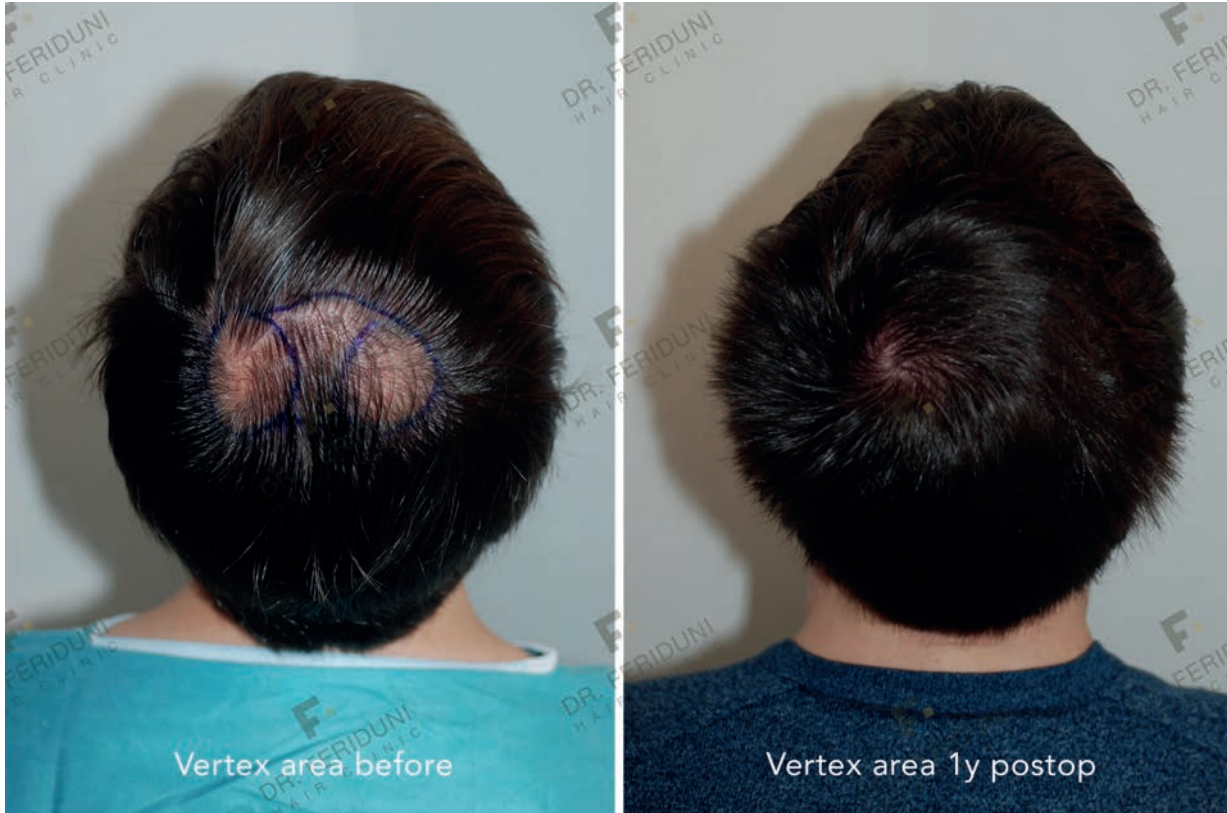

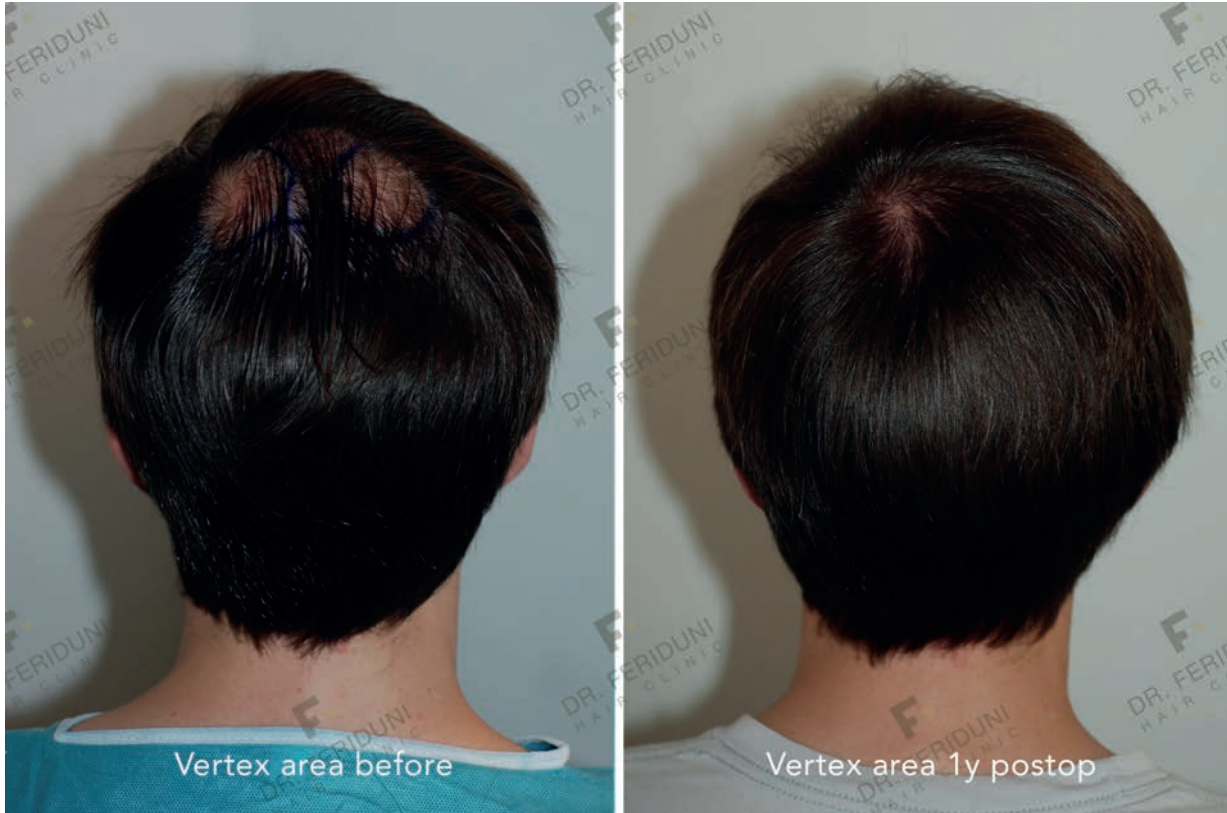

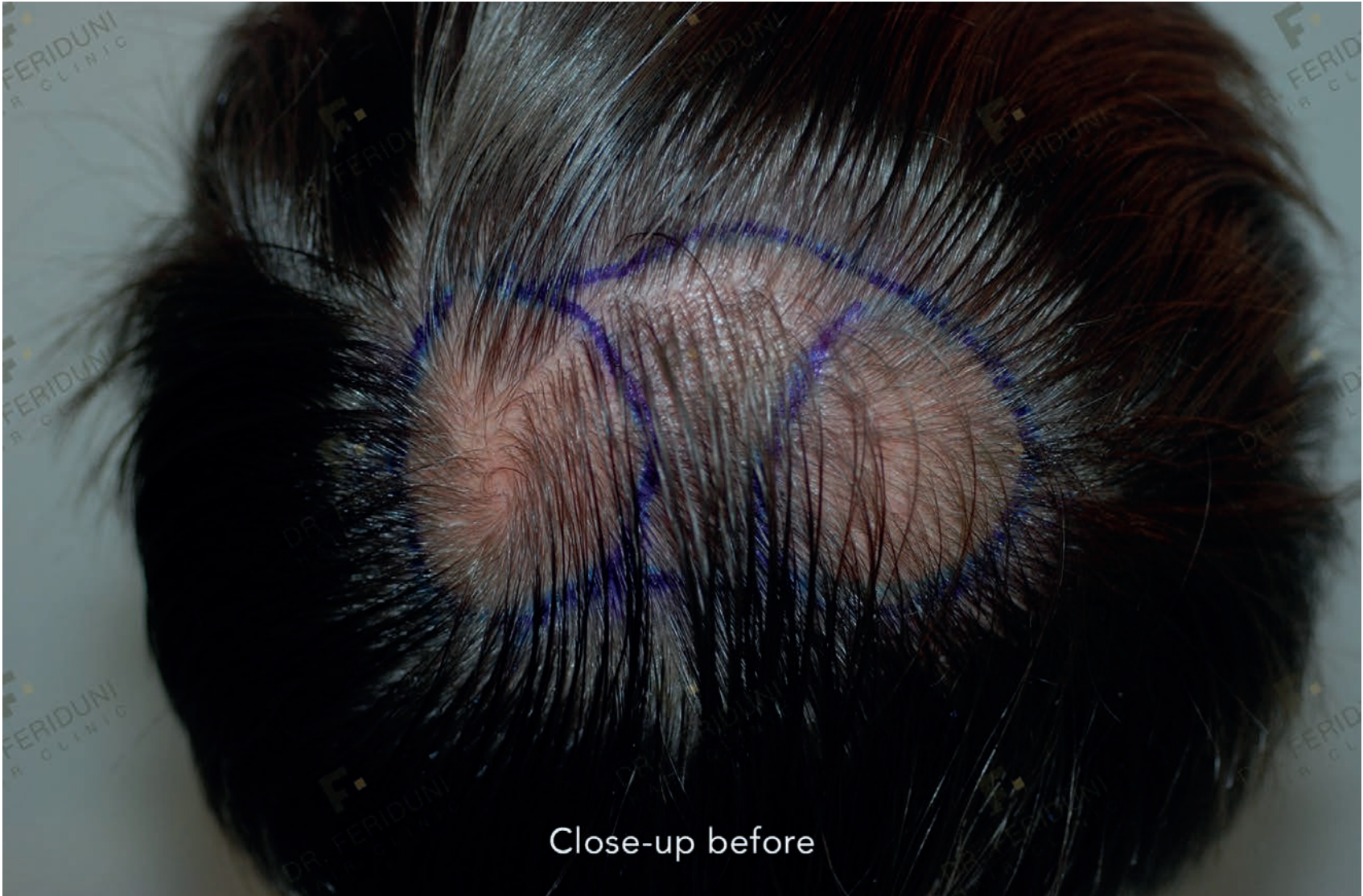

Close-up before



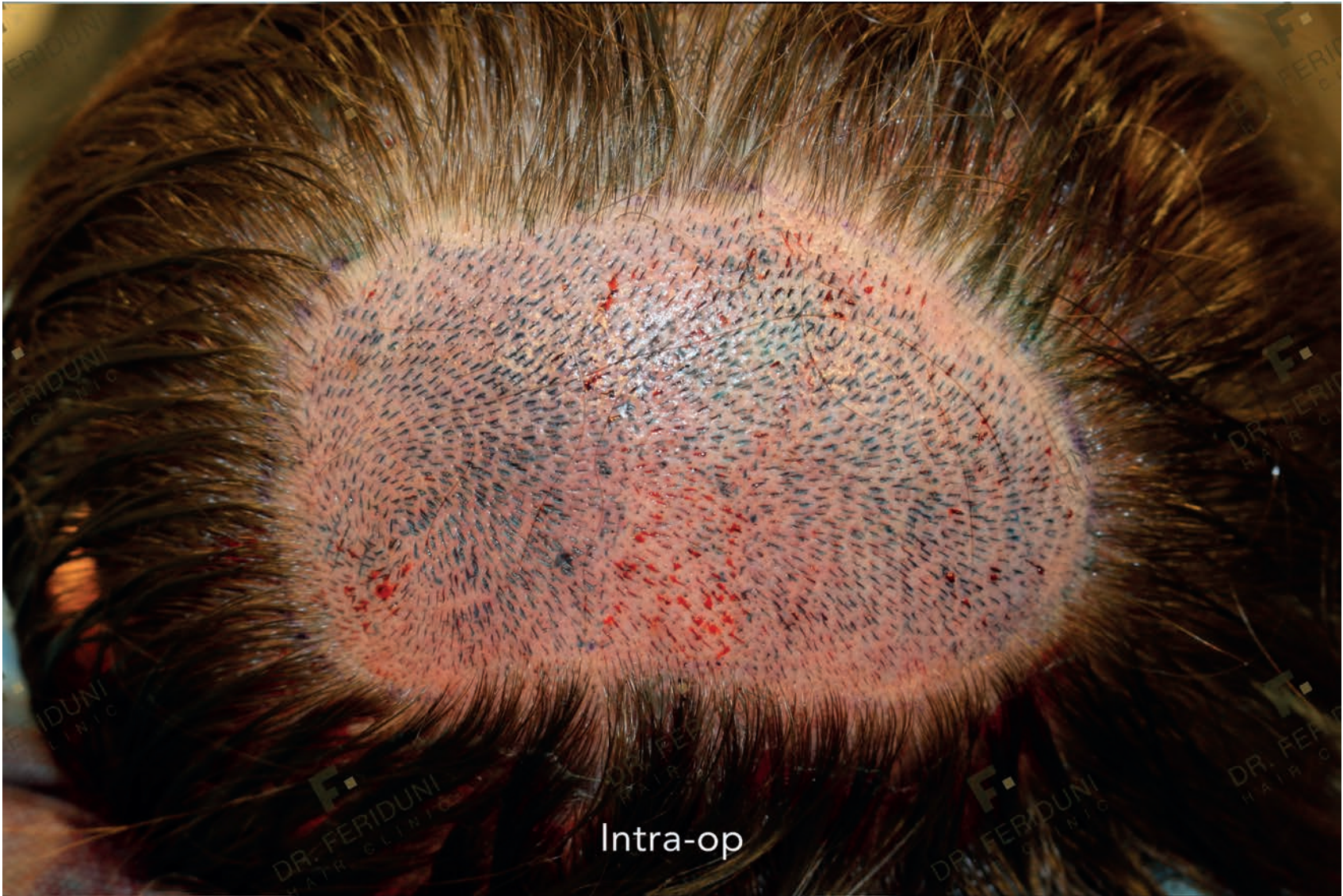

Intra-op



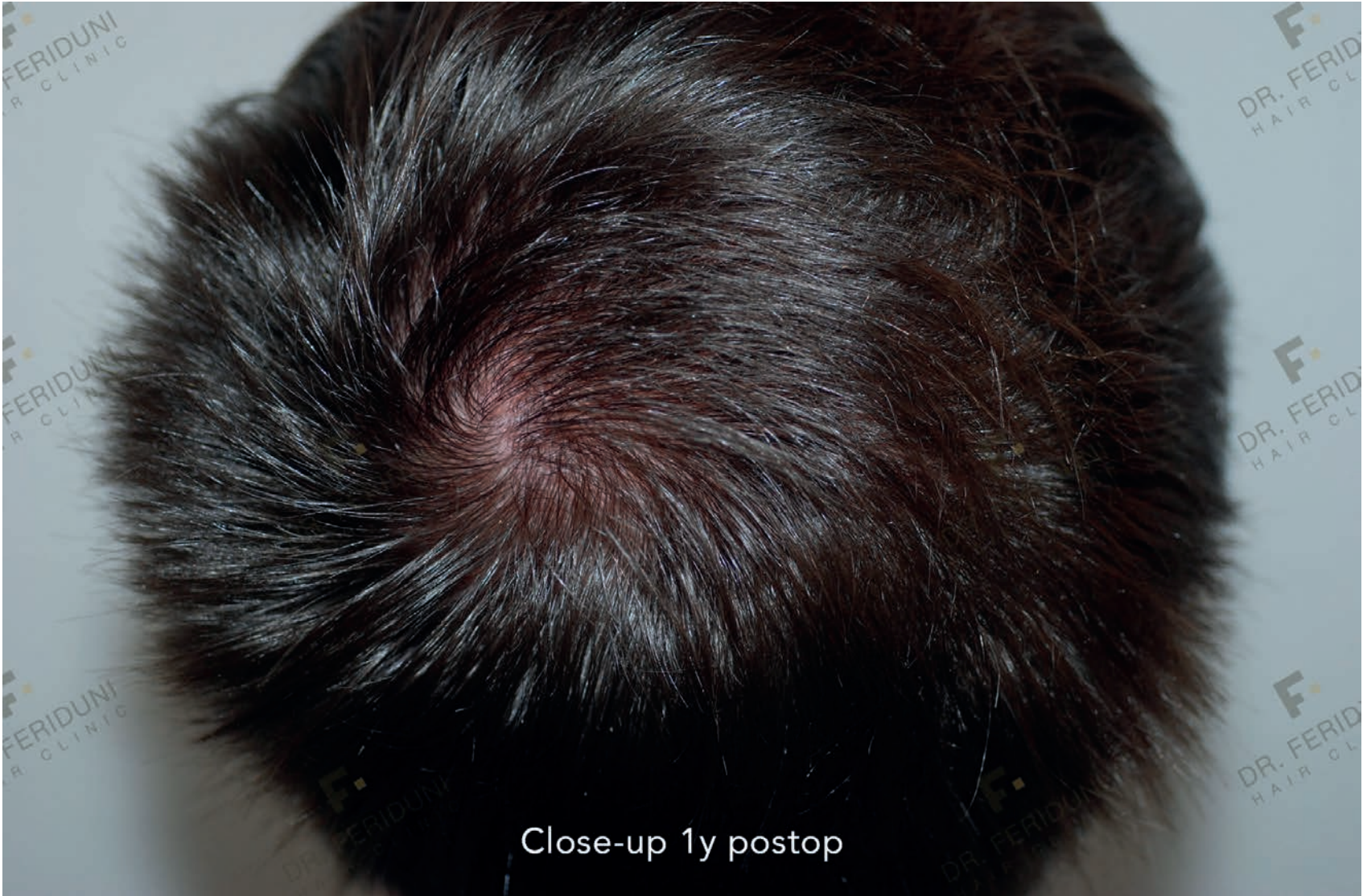

Close-up 1y postop

