

Preprints are preliminary reports that have not undergone peer review. They should not be considered conclusive, used to inform clinical practice, or referenced by the media as validated information.

Clinical application of modified hip joint lateral position in femoral neck fracture

Haitian Liu

Third Hospital of Hebei Medical University

Enpeng Gao

Third Hospital of Hebei Medical University

Lei Cao

Third Hospital of Hebei Medical University

Yongli Zheng

Third Hospital of Hebei Medical University

JinXu Wen

Third Hospital of Hebei Medical University

Lingde Kong

Third Hospital of Hebei Medical University

Wenjuan Wu

Third Hospital of Hebei Medical University

Zuzhuo Zhang (1287975058@QQ.COM)

Third Hospital of Hebei Medical University

Zhiwei Zhong

Third Hospital of Hebei Medical University

Research Article

Keywords: Modified lateral view of hip, Cross-table lateral view, Radiography, Femoral neck fracture

Posted Date: May 23rd, 2023

DOI: https://doi.org/10.21203/rs.3.rs-2918031/v1

Version of Record: A version of this preprint was published at Journal of Orthopaedic Surgery and Research on September 18th, 2023. See the published version at https://doi.org/10.1186/s13018-023-04183-9.

Abstract

Background

To show the femoral neck better in hip lateral view of X-ray, we design a modified hip lateral view, and then investigate the value in femoral neck fractures.

Methods

CT images of 10 normal hip joints for 3D reconstruction were selected, the Mimics Medical 21.0 were used, and rotating the proximal femur was to find the most suitable angle for showing the femoral neck well, designed the modified lateral view according to this angle. We collected 25 femoral neck fracture and 25 healthy cases for observation and control group. And two groups were all taken hip anteroposterior, cross-table lateral and modified lateral view, which were analyzed by two radiologists to score the anatomical structures of the articular surface, femoral head, subfemoral head region, femoral neck, basal region and intertrochanteric region. Friedman Test was used to analyze the score of femoral neck at different angles. T test and Wilcoxon signed ranks test were to compare inter-groups.

Results

The modified lateral view was designed as follows: the subjects were supine, with the sagittal axis biased toward the healthy side at an angle of approximately 20° to the long axis of the examination table, the hip joint flexed at 45°, the lower extremity abducted at 40°, the centerline inclined 45° toward the head, and the centerline aligned with the center of the groin. The modified lateral view showed the femoral head, subfemoral head region and femoral neck more clearly than the lateral cross-table view, but the cross-table lateral showed the femoral neck basal and intertochanteric region better. In addition, the time of taking the modified lateral view was significantly less than the cross-table lateral view (healthy group: $0.752min \pm 0.161$ vs $0.596min \pm 0.151$, P < 0.001; fracture group: $1.128min \pm 0.404$ vs $0.924min \pm 0.395$, P < 0.001).

Conclusions

The modified lateral view can obtain a standard sagittal image of femoral neck, which can show the dislocation and angulation of the sagittal femoral neck fracture clearly, and improve the accuracy of diagnosis. And it is more convenient and easier for patients to cooperate, which is worthy promoting and applying in clinical work.

Background

Femoral neck fracture is a common orthopedic traumatic disease, It is mostly associated with a fall, with other risk factors, including decreased bone mineral density, reduced level of activity and chronic medication use. Mostly seen in elderly people. Severe complications, including femoral head necrosis and fracture nonunion, will affect patients' functional independence and daily living [1–3].

The medial femoral circumflex artery and lateral femoral circumflex artery are mainly distributed on the femoral neck surface of the middle and upper segment, which are the main supplying vessels of femoral head. Femoral neck fractures are prone to damage these vessels, leading to femoral head necrosis and fracture nonunion [4–5]. Therefore, accurate diagnosis is very important for orthopedic clinicians and patients. X-ray photography has the advantages of simple operation, low radiation dose, mature technology and relatively low cost, which plays an important role in the diagnosis and postoperative evaluation of femoral neck fracture, and is the preferred imaging examination in hip joint disease examination [6–8]. Commonly used photography positions include hip anterior-posterior and cross-table lateral views [9–11]. The cross-table lateral view is complex, especially for patients with hip injuries. X-ray radiographs are two-dimensional images with tissues and structures overlapped. Therefore it is always inaccurate to diagnose the femoral neck fracture simply relying on the anterior-posterior view (AP) [12]. And the study of Chen et al. [13] also found that all of the Garden I femoral neck fractures diagnosed only by hip antero-posterior view were verified to be Garden II fractures under CT examination. In the clinical practice, we found that lateral view as the supplement of AP view could be better for diagnosing femur neck fracture. But conventional cross-table lateral view could not show the femur neck well. Although CT and MRI can be used for diagnosing femoral neck fracture more reliably, they are with high examination cost, inconvenience, or larger radiation dose than X-ray radiograph[14–16]. Therefore, it is necessary to make a definite diagnosis by X-ray imaging.

In order to reduce the difficulty of lateral hip photography, and clearly show the lateral femoral neck, we performed angle analysis using the skeletal 3D reconstruction technique of Mimics Medical 21.0 software to determine the best angle for observing the lateral position of femoral neck, then based on which, the modified lateral position of hip was designed, And we evaluated the effect of the modified lateral position and the conventional cross-table view in femoral neck projection.

Materials and methods

1. Postural design

CT data of 10 normal hips were collected for the establishment of 3D hip models. Hip scans were performed on all subjects using 128-row spiral CT (Siemens CT SOMATOM Definition Edge) with the following scan parameters: 120 kV, 320 mA, 512 × 512 matrix, layer thickness 1.0 mm. The imaging data is stored in dicom format. Each set of thin-layer CT data was imported into Mimics 21.0 software, and the 3D model of hip was reconstructed by threshold analysis, region growth, mask repair and other commands. Using the movement command in the software, the hip position was adjusted and the femur was rotated and analyzed. The display of the femoral neck area was simulated in the state of 45° of hip flexion (femur at an angle of 45° to the horizontal plane), and the femur was observed at 25°-60° of abduction, respectively, and scored every 5° (Fig. 1). Two imaging experts with senior titles evaluated them and scored according to their display of femoral neck (3-point scale: 3 points for well display, 2 points for partial display, and 1 point for poor occlusion), then screened the angle of femoral abduction when the femoral neck area was bestly displayed. According to the result a modified lateral view of hip was designed (Fig. 2A&B).

2. Image acquisition

In this study, healthy subjects and patients with femoral neck fractures were recruited to perform radiography in different positions. Inclusion criteria for the healthy group: Age range of 18–65 years; Body mass index (BMI) of 18–24; those who were informed and cooperated with the study. Inclusive criteria for the fracture group: Age range of 18-65 years; BMI of 18–24; femoral neck fracture diagnosed by AP or CT; those who knew about the study and cooperated with the study. Exclusion criteria: intertrochanteric fracture; patients with more underlying diseases and poor systemic condition that cannot be tolerated; multiple fractures, open fractures, pathological fractures, old fractures, etc; psychiatric disorders and communication disorders; those who refused to participate in the study.

All subjects underwent DR examinations of hip joint, including anteroposterior view cross-table lateral view and modified lateral view. A cross-table lateral view enables the healthy side of the subjects to bend the hip to avoid shielding the affected side of the hip, the affected side of the lower limb rotates 15 ° inward, and the centerline is aligned with the root of the femur (Fig. 2C). When it is difficult to diagnose the femoral neck fracture through the anteroposterior view, patients need to perform hip CT scanning. Two mid-level technologists recorded the examination time of photography in different positions of each subject and the success rate of the first photography in both positions. The examination time starts when the subject is lying on the table and ready for examination, and ends when the exposure button is pressed. The success rate of first-time photography indicates the number of examinations that met the diagnostic requirements on the first shot/total number of examinations.

3. Image evaluation

Two radiologist with senior titles performed diagnosis and evaluation the imagings of cross-table lateral view and modified lateral view of two groups in PACS (picture archiving and communication system), including the articular surface, femoral head, infracephalic area, femoral neck area, basal area and intertrochanteric area There are 4 grades of structure faintly visible, structure visible and structure clearly visible, which are given 1–4 points respectively. In case of disagreement, the final result shall be determined by the third imaging diagnostic expert with senior title. And record the superior rate (number of people with 4 points/total number of people) and display rate (number of people with 3 and 4 points/total number of people) of each part.

4. Statistical analysis

SPSS 21.0 statistical software was used to analyze the statistical results, and the values of continuous variables were expressed as mean ± standard deviation. In the scoring of 3d model, Friedman Test was used to analyze the score of femoral neck at different angles, P < 0.05 was statistically significant. The examination time of A Cross table lateral view position and modified lateral view of hip joint in the two groups were statistically analyzed by paired t-test, P < 0.05 with statistical significance. Wilcoxon Signed Ranks Test was used to statistically analyze the scoring results of A Cross table lateral view posture and modified hip lateral view posture of the two groups, P < 0.05 was statistically significant.

Result

A total of 50 subjects were recruited, including 25 in the healthy group and 25 in the femoral neck fracture group. The average age of the healthy group was $51.3 \pm 14.1 (24-65 \text{ years})$, including 15 males and 10 females. The average age of the femoral neck fracture group was $52.6 \pm 14.0 (14-75 \text{ years})$, including 12 males and 13 females.

1. Body position design and centerline tilt angle

CT images of 10 healthy cases, 7 males and 3 females (28-53 years, 41.1 ± 8.4), was collected for 3D model reconstruction. When hip abduction 40 ° in 3D models, the femoral neck was best displayed($\chi 2 = 48.991$, P < 0.001, Table 1). According to the results of the 3D model, we designed a modified lateral view: the subject was placed in a supine position, with the boby deflected sagittal axis to the healthy side at an angle of about 20 ° to the long axis of the examination bed, the hip flexed at 45 °, the lower extremity abducted at 40 °, the centerline tilted 45 ° to the cephalad side, and the centerline aligned to at the center of the groin for incidence (Fig. 2a, 2b). Siemens Ysiomax DR was used for X-ray image photography. Photographic parameters: tube voltage 80KV, photographic distance 100cm, filter grid (+), using ionization chamber automatic exposure technology. Precautions: Remove all items that may affect the image quality such as casts, dressings, plasters, belts, etc. before photography; Explain the requirements and methods of photography to patients, obtain the patient's cooperation as much as possible, and ask him/her to move by himself/herself for those who can move, and for those who cannot move, the operator should move gently, accurately and quickly to reduce the patient's pain.

Table 1
Number of Scores of Femoral Neck Display Effect at 5° Interval when

Abduction angle	25°	30°	35°	40°	45°	50°	55°	60°
3 score	0	0	6	10	8	4	1	0
2 score	1	7	4	0	2	5	4	2
1 score	9	3	0	0	0	1	5	8

2. Comparison results of practical operability of modified hip lateral view

The shooting time of the modified lateral view group was significantly lower than that of the cross-table lateral view group (normal group: 0.752min ± 0.161 vs 0.596min ± 0.151, P < 0.001; fracture group: 1.128min ± 0.404 vs 0.924min ± 0.395, P < 0.001), regardless of the normal or femoral neck fracture patients.

Although there was no statistical difference in the first-photograph success rate between the two views in normal groups, the success rate of modified lateral view was higher than that of cross-table lateral view (cross-table lateral view 88% vs modified lateral view 96%, P = 0.297); similarly, there was no statistical difference in the first-photograph success rate between the fracture groups, but the success rate in the modified hip lateral view group was higher than that in the cross-table lateral view (cross-table lateral view 80% vs modified lateral view 92%, P = 0.221).

3. Scoring results of a cross-table lateral view and modified lateral view

The results of the normal group showed that the total score of the modified hip lateral group was 471, which was significantly higher than that of the cross-table lateral view, which was 386 (18.84 ± 1.97 vs 15.44 ± 2.10 , P < 0.001); the results of the fracture group showed that the total score of the modified lateral hip group was 458, which was significantly higher than that of the cross-table lateral view, which was 376 (18.32 ± 1.82 vs 15.04 ± 2.30 , P < 0.001). In addition, in the normal group, the scores and display rates of cross-table lateral view and modified lateral view had significant statistical differences. The display rates of modified lateral view in femoral head, head neck junction and femoral neck were more than 96%, significantly higher than the images of cross-table lateral view (P < 0.001, Table 2). In the fracture group (Figs. 3 and 4), the display rate of the modified lateral view in the femoral head, head neck junction and femoral heat in the cross-table lateral view group (P < 0.001, Table 3).

Table 2

Display of cross-table and modified lateral views of the normal group in different parts of the hip joint (frequency)													
Anatomical site	A Cross-table lateral view							The modified lateral view					
	Level 4	Level 3	Level 2	Level 1	Superior rate	Display rate	Level 4	Level 3	Level 2	Level 1	Superior rate	Display rate	
Articular surface	2	2	6	15	8%	16%	18	5	2	0	72%	92%	< 0.001%
Femoral head	3	11	9	2	12%	56%	19	5	1	0	76%	96%	< 0.001*
Inferior cephalic region	2	9	11	3	8%	44%	20	5	0	0	80%	100%	< 0.001※
Femoral neck region	3	7	15	0	12%	40%	22	3	0	0	88%	100%	< 0.001%
Basal area	6	14	5	0	24%	80%	2	9	13	1	8%	44%	0.018%
Inter rotor area	10	11	4	0	40%	84%	0	0	8	17	0%	0%	< 0.001※

Table 3
Display of cross-table and modified lateral views of hip joint in fracture (frequency)

Anatomical site	A Cross-table lateral view							The modified lateral view					
	Level 4	Level 3	Level 2	Level 1	Superior rate	Display rate	Level 4	Level 3	Level 2	Level 1	Superior rate	Display rate	
Articular surface	3	2	6	14	12%	20%	17	5	2	1	68%	88%	< 0.001※
Femoral head	4	5	9	7	16%	36%	19	4	1	1	76%	92%	< 0.001※
Inferior cephalic region	0	7	13	5	0%	28%	21	3	1	0	84%	96%	< 0.001%
Femoral neck region	1	7	17	0	4%	32%	19	6	0	0	76%	100%	< 0.001※
Basal area	6	18	1	0	24%	96%	1	7	14	3	4%	32%	< 0.001 [%]
Inter rotor area	13	9	3	0	52%	88%	0	2	5	18	0%	8%	< 0.001%

However, the display rate of the modified lateral hip view in the normal and fracture groups was significantly lower than that of cross-table lateral view for the femoral neck basal area and intertrochanteric area (P < 0.001) (Table 2 and Table 3).

Discussion

1. Although CT and MRI have higher sensitivity in the diagnosis of femoral neck fracture, traditional X-ray examination is still the first choice with the economy and convenience. Hip anteroposterior and cross-table lateral views are routinely used clinically for hip trauma. As a two-dimensional plane projection, hip anteroposterior provides a lot of diagnostic information in the coronal plane. In the lateral direction, cross-table lateral view shows the whole proximal femur, however, the femoral neck was not fully displayed especially around the trochanters [13, 18]. Frog position and 45 ° DUNN views cannot be good choices for patients with femoral neck fracture, because of the limitation of hip abduction and external rotation [19]. Therefore, a better view for sagittal plane of the femoral neck is necessary, and will be of great value for the diagnosis and treatment of femoral neck fractures. In this study, the 3D modeling method of Mimics Medical 21.0 software was used to obtain the appropriate photography position and rotation angle of the modified lateral view by rotating the femur in 3D model. Then, subjects in the normal group and the fracture group were photographed in cross-table lateral view and modified lateral view. Further comparison and verification were made between the two positions. Although the modified lateral view showed poor anatomical structure around femoral trochanters, the display of articular surface, femoral head, subcephalic region, especially femoral neck was significantly better than that of lateral crosstable view in.

2. This study simulates the direction of X-ray projection in 3D model to help designing hip lateral view. The 3D model can realistically simulate that in all hip movement, as bending, extension, adduction, abduction, internal rotation, and external rotation, and can control the rotation angle, which is difficult to achieve by using the actual bone model to simulate the subject's body position. The design of modified lateral view was aimed to make the subjects move as little as possible, and be easy to cooperate for the fracture patients. Through clinical observation on patients with femoral neck fracture, most patients with femoral neck fracture were flexed in hip and knee, lying supine or with the affected side on the upper side on a flat bed when examinating, so the model was also simulated lying on the back and bending hip by 45 degree (Fig. 1A), which makes the centerline tilting 45° to the cephalad side to project the sagittal plane of the femoral neck on the horizontal plane; Secondly, the femur rotated outward in the plane of the femoral head-greater trochanter-condyles to simulate the lower limb abduction, and then the best display of the femoral neck was obtained at 40 degree (Fig. 1B); finally, considering of the femoral neck will project to the horizontal plane, the 45 degree X ray will produce different magnification in the direction of the sagittal axis of the part, therefore, the model was rotated 20° along the sagittal axis to eliminate the 20° angle between the femoral neck axis and the coronary axis (Fig. 1C, 1D). The design was completed to show the best posture for the femoral neck. This posture is highly acceptable for patients, and a good sagittal images of femoral neck can be obtained.

3. A Cross table lateral view is more complex, requiring the lower limb of the affected side of the subject to be straightened and pronated 15° internally. Most patients with femoral neck fracture report that it is difficult to straighten the affected lower extremoty, and pronation will aggravate the pain and makes it difficult to cooperate in maintaining the position. If both lower limbs of the trauma patients have fractures, it is almost impossible to complete the examination, and special support is required to fix the mobile plate for detection [20, 21]. The modified posture can be checked with a fixed detector without the cooperation of the other side of the body. The imaging technician only needs to assist the patient to form a rotation angle between the long axis of the body and the long axis of the table and control the tilt angle of the centerline and the incidence position. The patient's hip flexion, knee flexion and abduction can better maintain the posture by themselves, without the technician rushing to operate because he is worried about the patient's inability to adhere. This study shows that the average examination time for improved posture is less than that for cross-table lateral view, and the success rate of the first photography for improved posture is also higher than that for cross-table lateral view. Therefore, the improved lateral position can better cooperate with the fracture patients, reducing the difficulty of cooperation.

4. Penny R et al. [22] calculated the optimal rotation angle of the visualized femoral head neck junction based on CT sectional images and surface data, and concluded that internal rotation of the femur at 35 degrees would better show the femoral head-neck junction. However, their modification was established in the natural standing position of patients, which is not applicable to patients with femoral neck fracture. The rotation angle of the foot and the torsion of the tibia will affect the angle of the femur. Wan Chin Lee et al. [23] designed a modified axiolateral radiographic hip projection with patients lying flat, the knee flexed, the femur abducted to the bed surface with the bulbous canal tilted 30° to the head side. But it's difficult for patients with femur neck fracture to cooperate, and the display of sagittal view of the femoral neck is not improved. In this study, the modified lateral view was found to be better than the cross-table lateral view in displacement of sagittal view of femoral head and neck. And without the cover of the ischium, femoral head could be displayed clearly in modified lateral position. In the normal group, the display rate of the modified lateral view for the femoral neck can reach 100%, and the excellent rate of 80%, which is much higher than the display rate of the cross-table lateral view. The excellent rate of the fracture group is slightly lower because all the patients in the fracture group are traumatic fracture patients. Different fractures lead to morphological differences from the normal anatomical position, but in the sagittal direction, there are embedded fractures or femoral neck fractures with angled ends. The positive view shows that the femoral neck is shorter, resulting in obscuration and unclear observation, The modified lateral position can be clearly displayed. For the inlaid fracture in the coronal direction, the display of fracture morphology in the modified lateral view is not good. By taking a modified lateral view, the diagnostic efficiency of femoral neck fractures can be improved and the surgical plan can be planned in advance even when a CT scan is not performed. And the position could also be used for postoperative examination (Fig. 5), which will be helpful for the assessment of the surgical effect, which will be continuing to research in the follow-up study.

5. This study still has some limitations. Firstly, the design of postural angle was based on a limited sample size of cases retrospectively analyzed, and the abduction angle of the femur derived using bone 3D reconstruction may be biased; Secondly, the modified lateral view of hip requires 45 °of hip flexion, and although most patients with femoral neck fracture have reduced pain when maintaining hip flexion, it is still difficult for patients with fracture to cooperate; Finally, this study also lacks the ability showing the effect of postoperative reexamination of patients effect analysis.

In conclusion, the modified lateral view of hip photography method can obtain the standard sagittal images of the femoral neck, and the joint surface, femoral head, head neck junction, especially the femoral neck can be clearly displayed, which can clearly show the angular displacement of the sagittal fracture of the femoral neck, greatly improving the accuracy of diagnosis. The modified lateral view is more convenient to operate than the cross-table lateral view, and is not limited by the X-ray machine model, and patient can cooperate more easily, which is worthy of promotion and application in clinical research. The above experimental results can provide effective reference and theoretical basis for clinical photography of patients with femoral neck fracture.

Abbreviations

BMI Body mass index

Declarations

Acknowledgements

We would like to thank the anonymous reviewers for their helpful remarks.

Authors' contributions

Haitian Liu and Enpeng Gao drafted, reviewed and revised manuscript; Lingde Kong, Yongli Zheng, Jinxu Wen analyzed data and interpreted results of experiments; Wenjuan Wu, Zhe Guo and Zhiwei Zhong concepted and designed of research; Zuzhuo Zhang reviewed, edited and revised manuscript. All authors have approved the manuscript for submission.

Funding

This study was supported by grants from The Hebei Medical Science Research Project Plan (No. 20210341).

Availability of data and materials

All the data are available if qualified authors apply for them.

Ethics approval and consent to participate

This retrospective study has been approved by the ethical committee of the the Third Hospital of Hebei Medical University (No. W2021-032-1).

Consent for publication

Not applicable.

Competing interests

We declare that there are no competing financial interests or personal relationships that could have appeared to influence the work reported in this paper.

References

- 1. Cui L, Zhao S, Tian H, Guo W, Dong X. Curative efficacy of surgical procedures for older patients with femoral neck fracture: a network meta-analysis and systematic review. J Orthop Surg Res. 2022 Mar 2;17(1):127. doi: 10.1186/s13018-022-02914-y.
- 2. Ahmed M, Bux M, Hussain G, Kumar M, Ahmed N. Functional Outcome Of Delayed Presenting Fracture Neck Of Femur Managed By Cannulated Screw And Fibular Graft. J Ayub Med Coll Abbottabad. 2022 Jan-Mar;34(1):41-44. doi: 10.55519/JAMC-01-8122.
- 3. Slobogean GP, Sprague SA, Scott T, Bhandari M. Complications following young femoral neck fractures. Injury. 2015 Mar;46(3):484-91.
- 4. Montero-Odasso MM, Kamkar N, Pieruccini-Faria F, Osman A, Sarquis-Adamson Y, Close J, et al. Evaluation of Clinical Practice Guidelines on Fall Prevention and Management for Older Adults: A Systematic Review. JAMA Netw Open. 2021 Dec 1;4(12):e2138911. doi: 10.1001/jamanetworkopen.2021.38911.
- 5. McDonough CM, Harris-Hayes M, Kristensen MT, Overgaard JA, Herring TB, Kenny AM, et al. Physical Therapy Management of Older Adults With Hip Fracture. J Orthop Sports Phys Ther. 2021 Feb;51(2):CPG1-CPG81. doi: 10.2519/jospt.2021.0301.
- 6. Parker M, Johansen A. Hip fracture. BMJ. 2006 Jul 1;333(7557):27-30. doi: 10.1136/bmj.333.7557.27.
- 7. Novillo M, Díaz Dilernia F, García Barreiro G, Posadas-Martinez ML, Comba F, Buttaro M. Are lateral view radiographs necessary to properly classify femoral neck fractures? Intra and interobserver analysis using Garden's classification system. Rev Fac Cien Med Univ Nac Cordoba. 2021 Mar 29;78(1):41-44.
- 8. Sirisreetreerux N, Sa-Ngasoongsong P, Srianujata S, Woratanarat P, Laohajaroensombat S, Suphachatwong C. The Necessity of Hip Lateral Radiograph for Operative Decision in Two Common Hip Fractures. J Med Assoc Thai. 2016 Oct;99(10):1131-6.
- 9. Cahill DG, Yam MKH, Griffith JF. Imaging of the Acutely Injured Hip. Radiol Clin North Am. 2023 Mar;61(2):203-217. doi: 10.1016/j.rcl.2022.10.014.
- 10. Bhandari M, Chiavaras MM, Parasu N, Choudur H, Ayeni O, Chakravertty R, , et al. Radiographic union score for hip substantially improves agreement between surgeons and radiologists. BMC Musculoskelet Disord. 2013 Feb 25;14:70. doi: 10.1186/1471-2474-14-70.
- 11. Cazzato G, Oliva MS, Masci G, Vitiello R, Smimmo A, Matrangolo MR, et al. Femoral neck fracture: the reliability of radiologic classifications. BMC Musculoskelet Disord. 2022 Jan 25;22(Suppl 2):1063. doi: 10.1186/s12891-022-05007-3.
- O'Toole RV, Dancy L, Dietz AR, Pollak AN, Johnson AJ, Osgood G, et al. Diagnosis of femoral neck fracture associated with femoral shaft fracture: blinded comparison of computed tomography and plain radiography. J Orthop Trauma. 2013 Jun;27(6):325-30. doi: 10.1097/BOT.0b013e318271b6c8.
- 13. Chen W, Li Z, Su Y, Hou Z, Zhang Q, Zhang Y. Garden type I fractures myth or reality? A prospective study comparing CT scans with X-ray findings in Garden type I femoral neck fractures. Bone. 2012 Nov;51(5):929-32. doi: 10.1016/j.bone.2012.07.027.
- 14. Calisir C, Fishman EK, Carrino JA, Fayad LM. Fracture-dislocation of the hip: what does volumetric computed tomography add to detection, characterization, and planning treatment? J Comput Assist Tomogr. 2010 Jul;34(4):615-20. doi: 10.1097/RCT.0b013e3181d344fb.
- 15. Lang P, Genant HK, Jergesen HE, Murray WR. Imaging of the hip joint. Computed tomography versus magnetic resonance imaging. Clin Orthop Relat Res. 1992 Jan;(274):135-53.
- 16. Heikal S, Riou P, Jones L. The use of computed tomography in identifying radiologically occult hip fractures in the elderly. Ann R Coll Surg Engl. 2014 Apr;96(3):234-7. doi: 10.1308/003588414X13824511650533.
- Law GW, Padki A, Tay KS, Howe TS, Koh JSB, Mak MS, et al. Computed tomography-based diagnosis of occult fragility hip fractures offer shorter waiting times with no inadvertent missed diagnosis. J Orthop Surg (Hong Kong). 2020 Jan-Apr;28(2):2309499020932082. doi: 10.1177/2309499020932082.
- 18. Yamamoto Y, Hiejima Y. Usefulness of cross-table lateral view radiograph for the diagnosis of cam-type femoroacetabular impingement. Eur J Orthop Surg Traumatol. 2014 Apr;24(3):365-9. doi: 10.1007/s00590-013-1210-5.
- 19. Air ME, Harrison JR, Nguyen JT, Kelly BT, Bogner EA, Moley PJ. Correlation of Measurements of the Prearthritic Hip Between Plain Radiography and Computed Tomography. PM R. 2019 Feb;11(2):158-166. doi: 10.1016/j.pmrj.2018.06.001.
- 20. Uemura K, Atkins PR, Anderson AE, Aoki SK. Do Your Routine Radiographs to Diagnose Cam Femoroacetabular Impingement Visualize the Region of the Femoral Head-Neck Junction You Intended? Arthroscopy. 2019 Jun;35(6):1796-1806. doi: 10.1016/j.arthro.2018.12.031.
- 21. Clohisy JC, Carlisle JC, Beaulé PE, Kim YJ, Trousdale RT, Sierra RJ, et al. A systematic approach to the plain radiographic evaluation of the young adult hip. J Bone Joint Surg Am. 2008 Nov;90 Suppl 4(Suppl 4):47-66. doi: 10.2106/JBJS.H.00756.
- 22. Atkins PR, Kobayashi EF, Anderson AE, Aoki SK. Modified False-Profile Radiograph of the Hip Provides Better Visualization of the Anterosuperior Femoral Head-Neck Junction. Arthroscopy. 2018 Apr;34(4):1236-1243. doi: 10.1016/j.arthro.2017.10.026.
- 23. Lee WC, Luo FY, Tiong KK, Chia NW, Tham LM, Tan TJ. Accuracy of a modified axiolateral radiographic hip projection in suspected cases of hip fracture: experience and results from a regional trauma centre. Emerg Radiol. 2017 Feb;24(1):7-11. doi: 10.1007/s10140-016-1434-x.

Figures

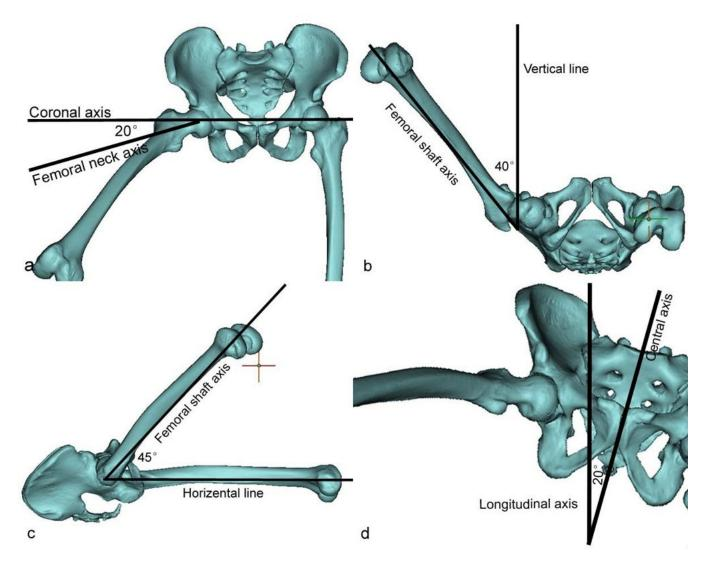

The hip 3D model was reconstructed with Mimics 21.0 software, and then rotate the model to get a good view for showing the femoral neck.

A, B and C are simulated hip flexion 45°, 40° and 20° in lateral view.D, simulating modified lateral view, center line inclined 45°, central axis of body (pelvis) rotates 20° to the opposite side.

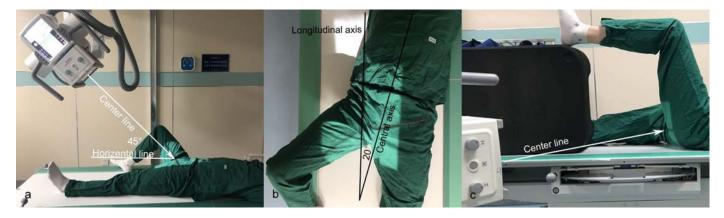

Figure 2

Modified lateral view and cross-table lateral view of hip.

A&B Modified lateral view: The hip flexor 45°, abduction 40°, the body rotation 20° to opposite, and the centerline tilting 45° to the head.

C Cross-table lateral view: The lower limb of opposite side raise up, and the center line horizontally passes through the hip.

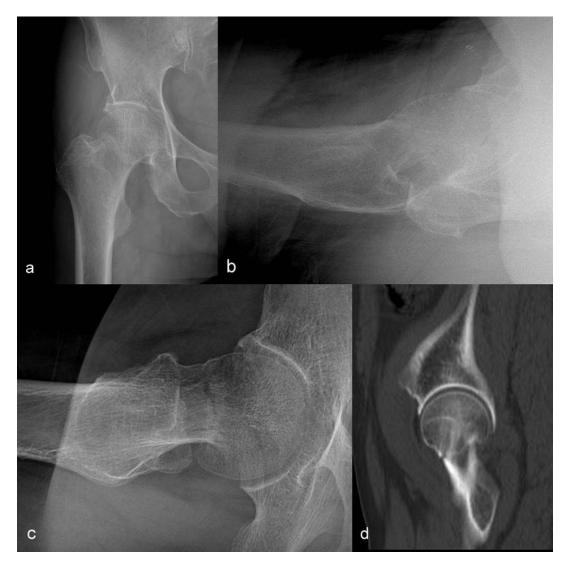

Case 1, a 73-year-old female patient, was admitted to hospital after injury.

A&B show the fracture line of femoral neck faintly anteroposterior projection(AP) and cross-table lateral view of hip.

C shows the fracture line of femoral neck clearly in the modified lateral view.

D is CT imaging, it confirms femoral neck fracture.

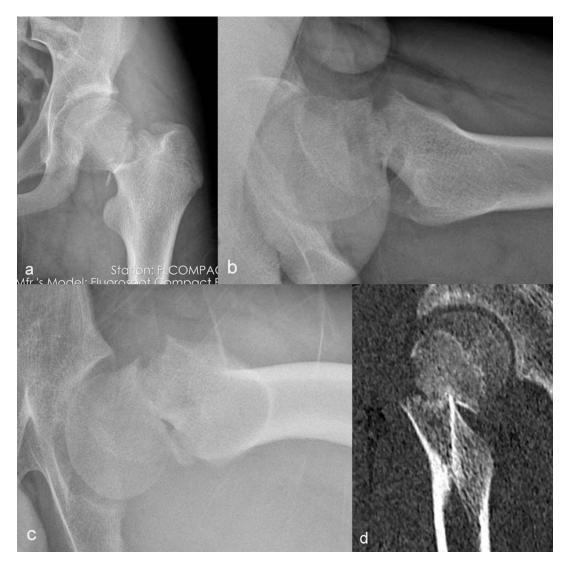

Case 2, A 18-year-old male, admitted to hospital one day after trauma.

- A, AP view, shows complete fracture of femoral neck.
- B, Cross-table lateral view, shows slightly angular dislocation at the broken end.
- C, Modifieded lateral view, shows obvious angular dislocation at the broken end.
- D, CT imaging, confirms that the broken end is obviously misaligned and angulated.

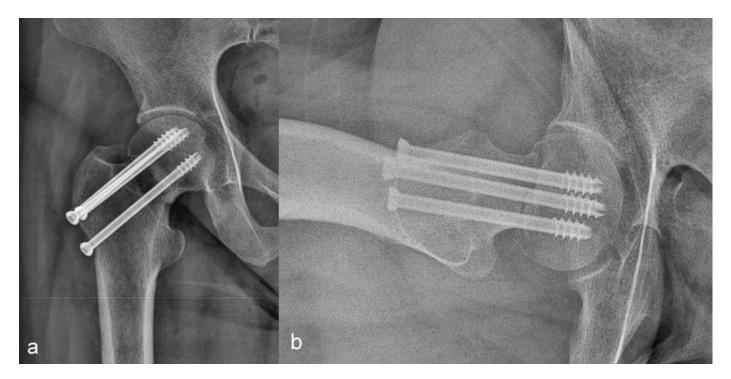

Case 3, a 75-year-old male, one month reexamination after internal fixation of femoral neck fracture.

A.Anteroposterior projection shows the broken end position and fracture line of femoral neck are not clearly displayed.

B.Modified lateral view shows the position of the fracture end is good.